人体 頭部の筋肉図 (斜めから)

小田 隆 Oda Takashi



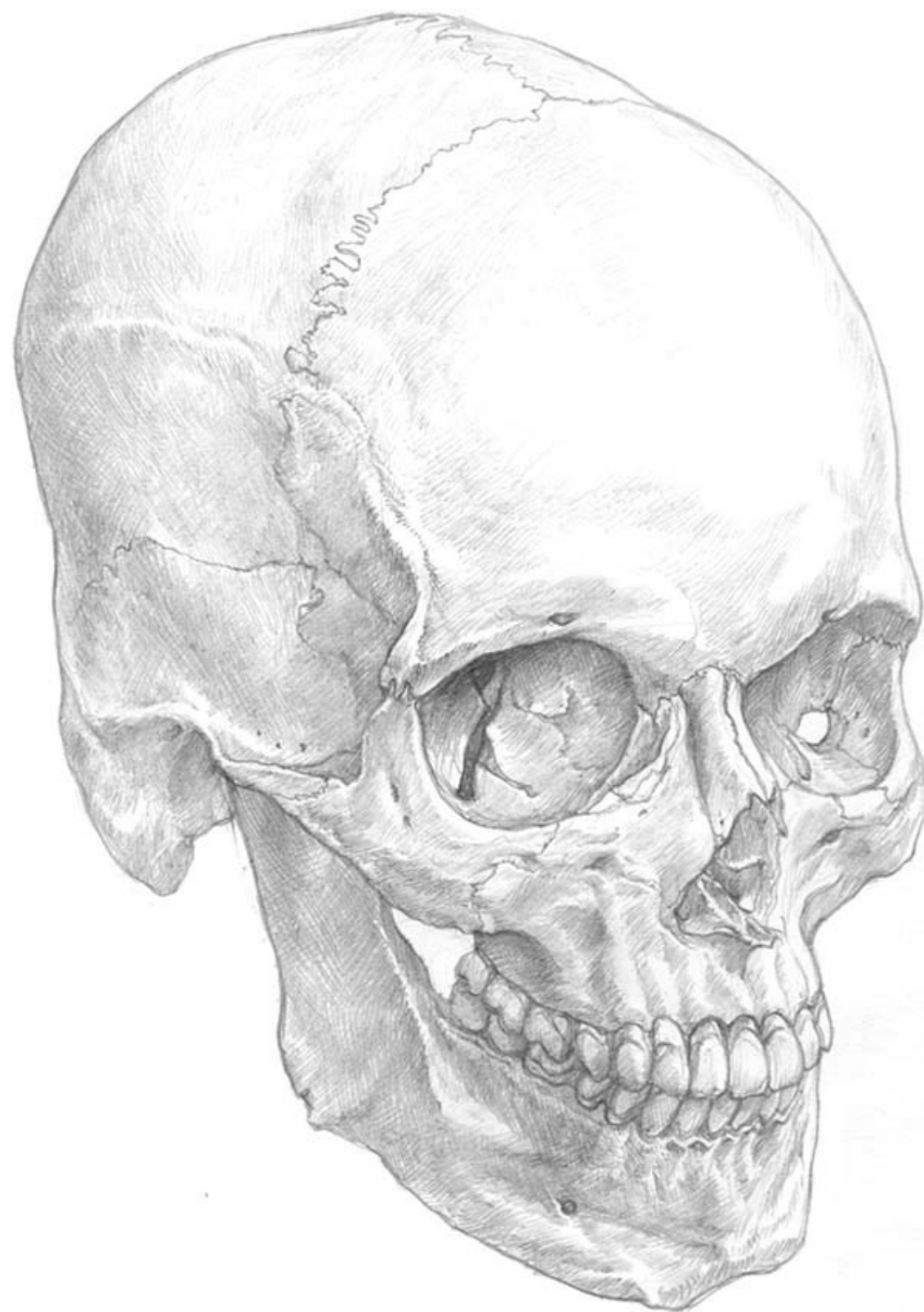

頭蓋骨 Skull



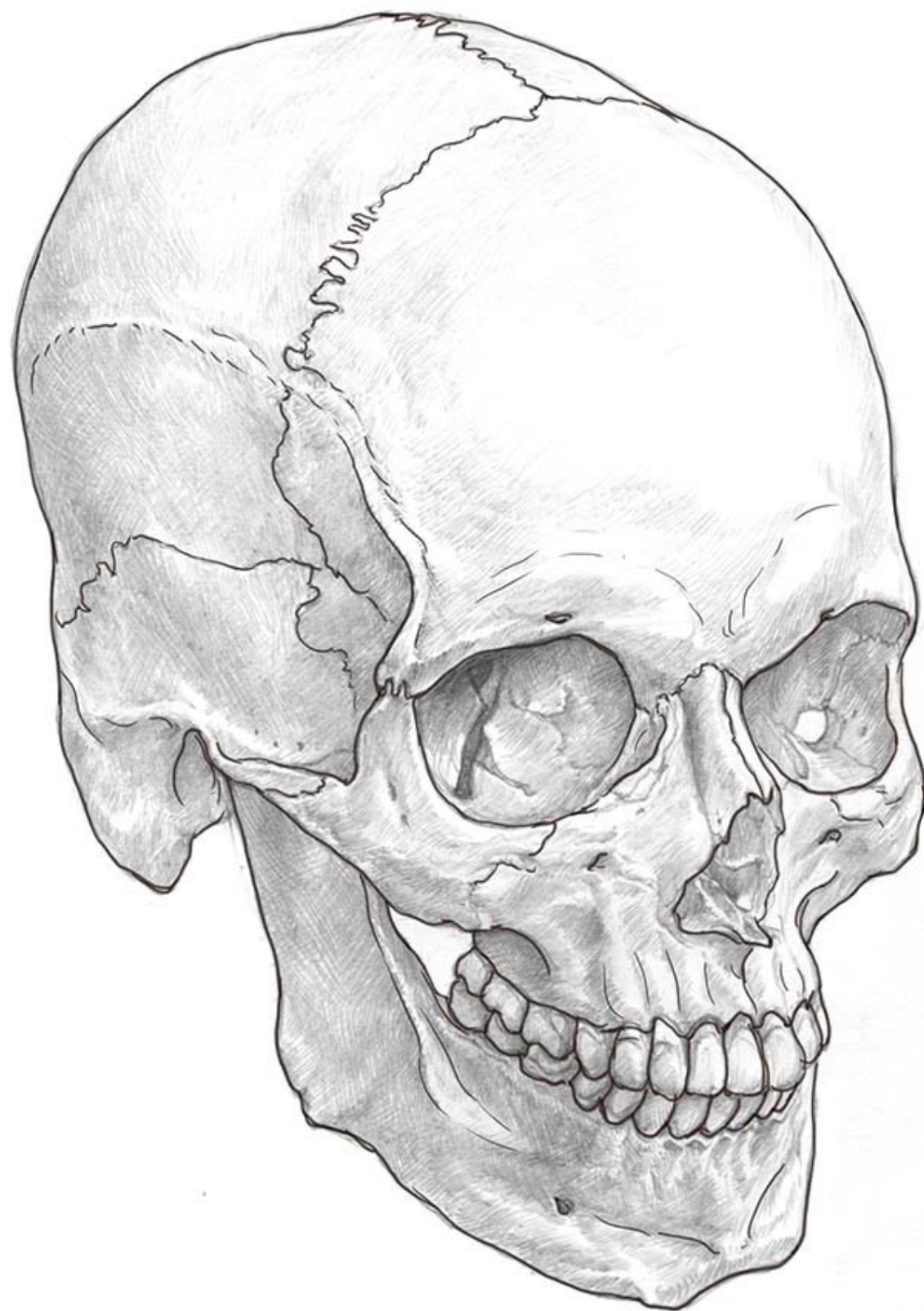

トレース



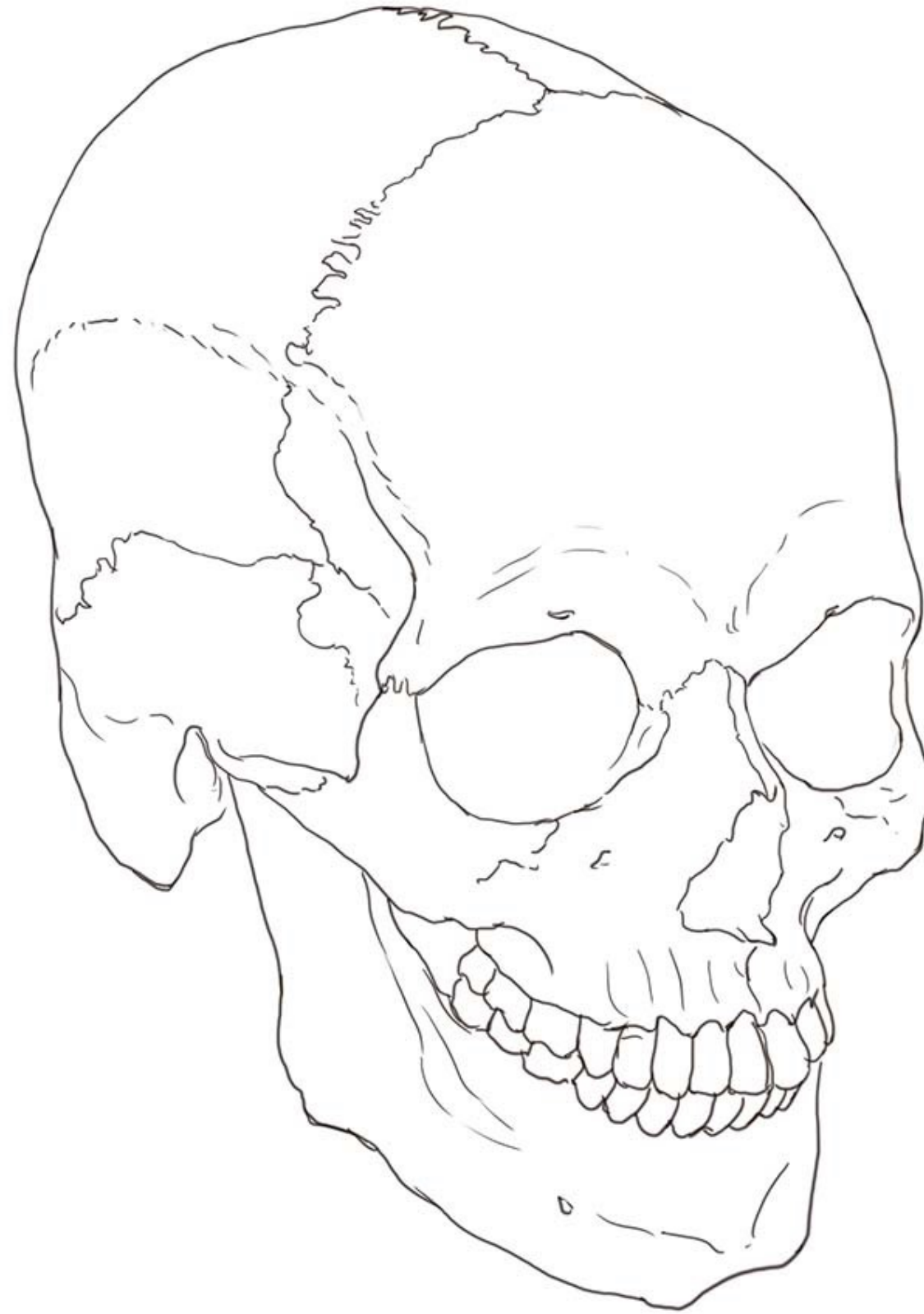

トレース



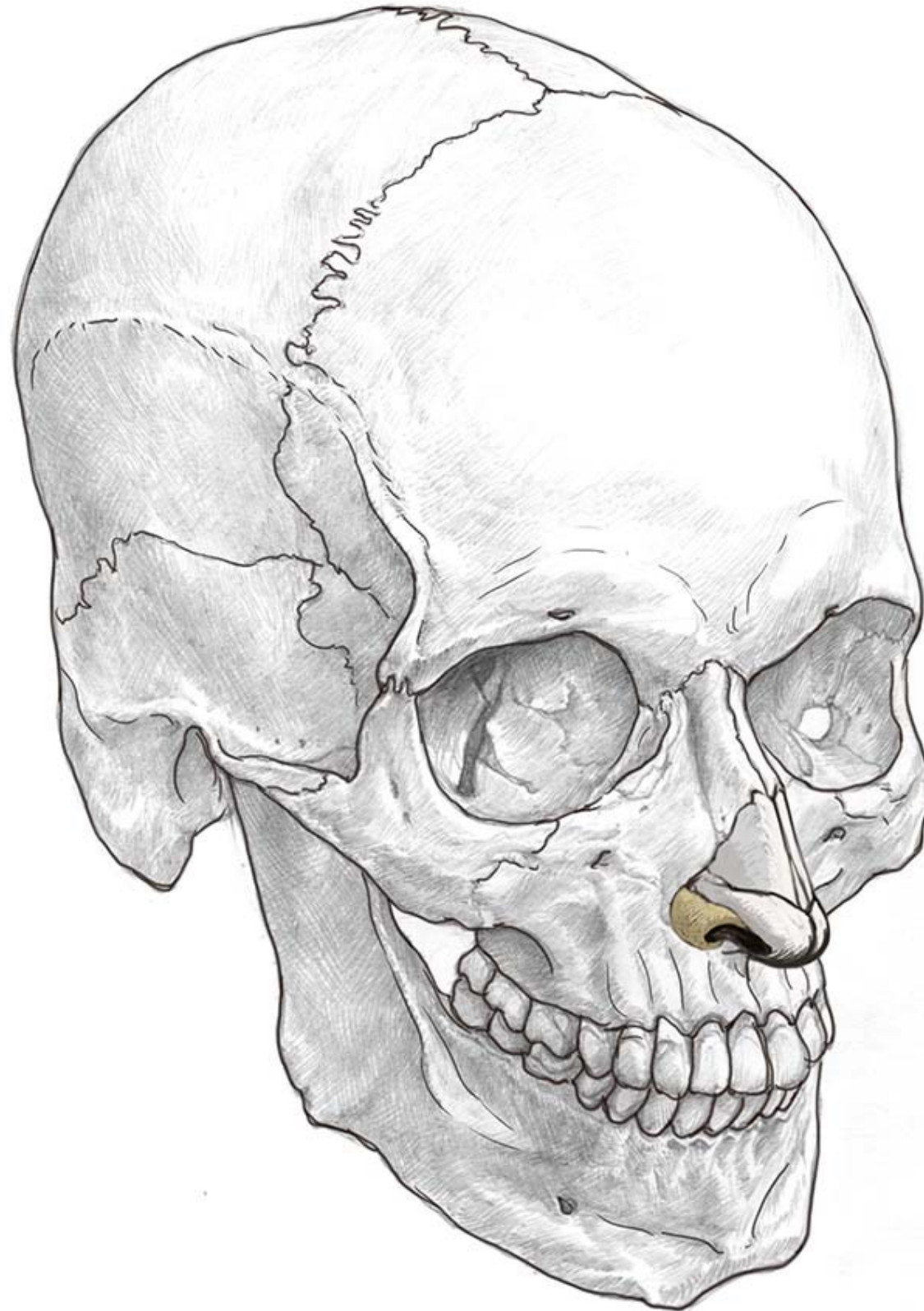

鼻軟骨 Nasal cartilage



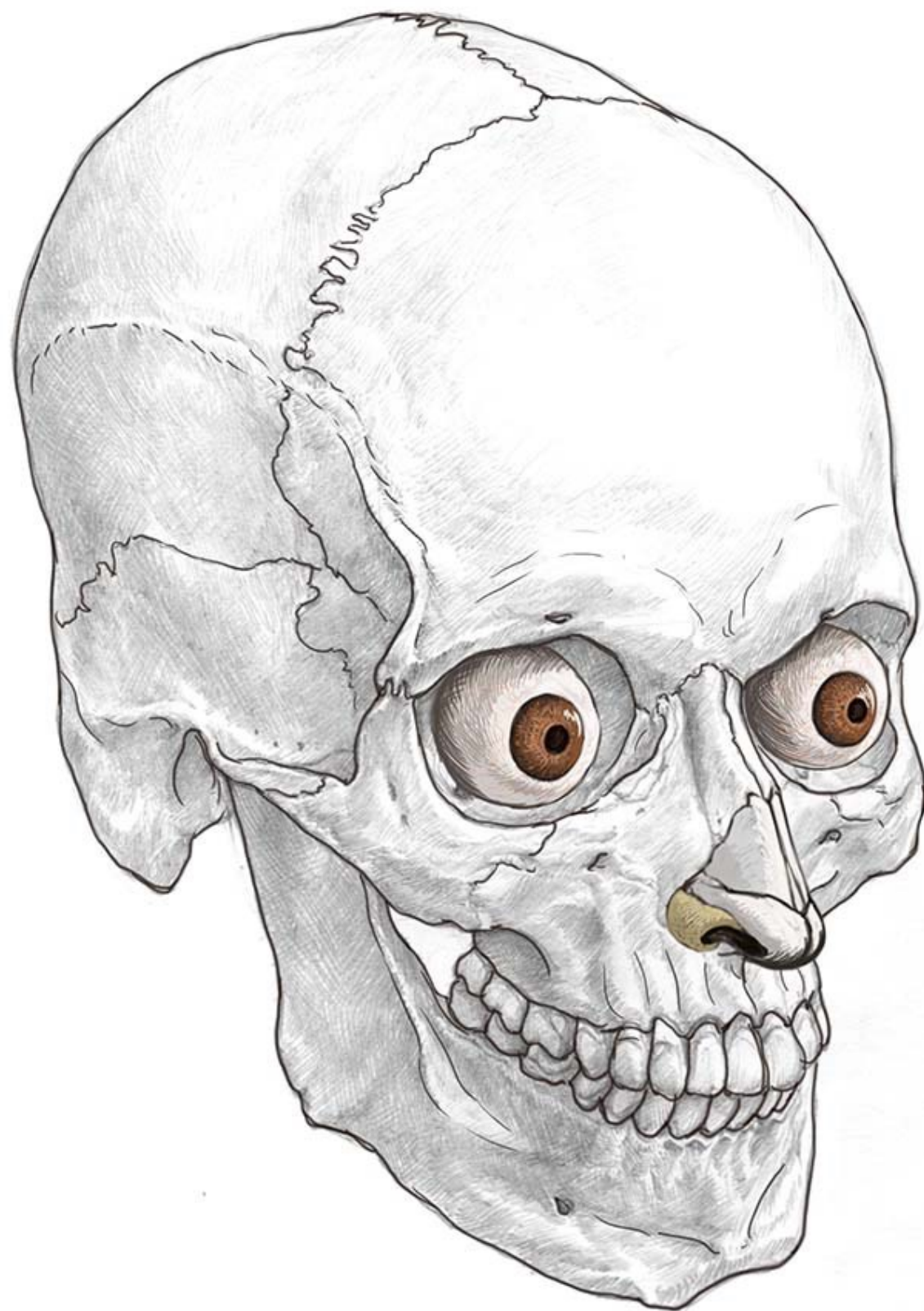

眼球 Eyeball



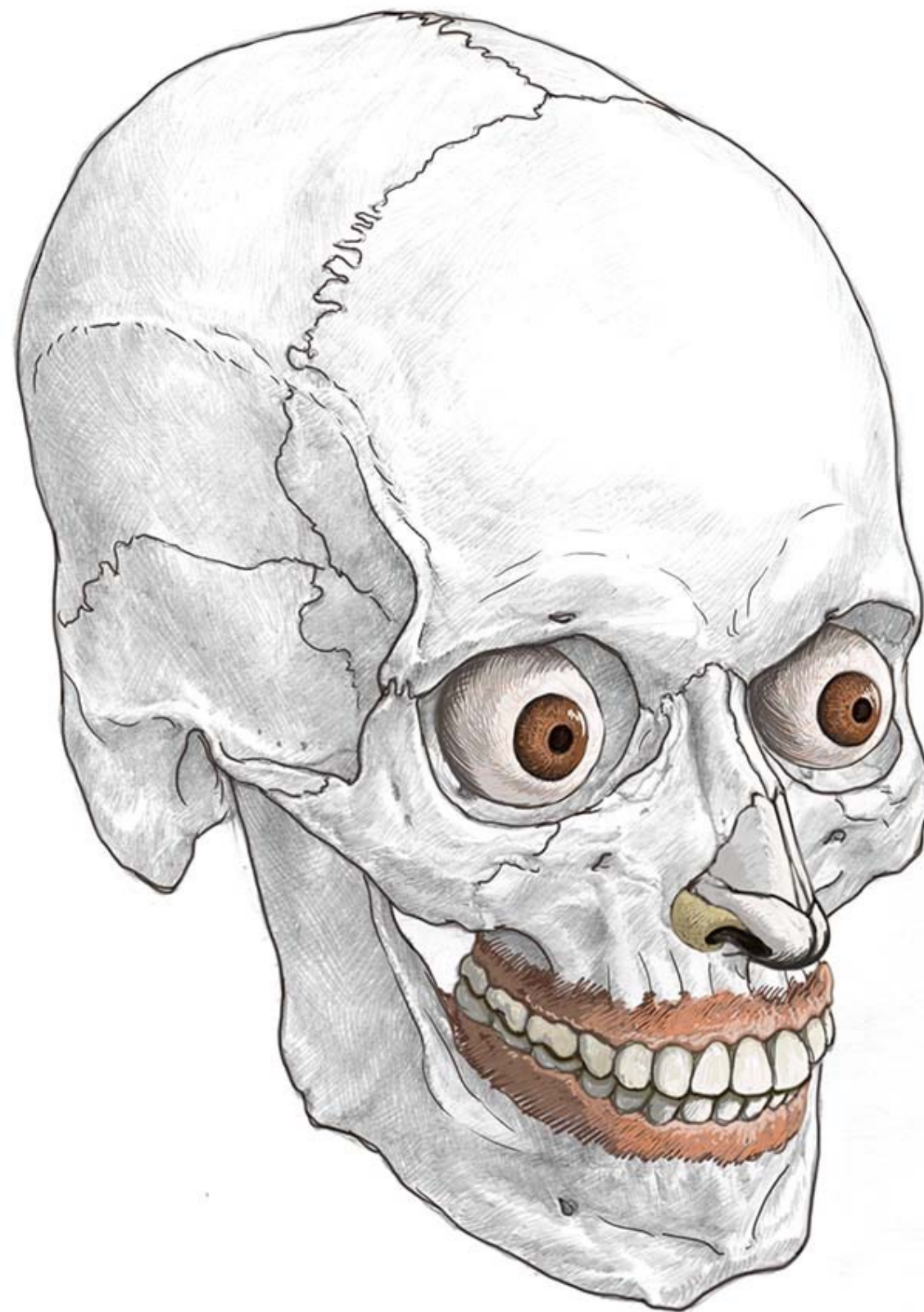

齒莖 Gum



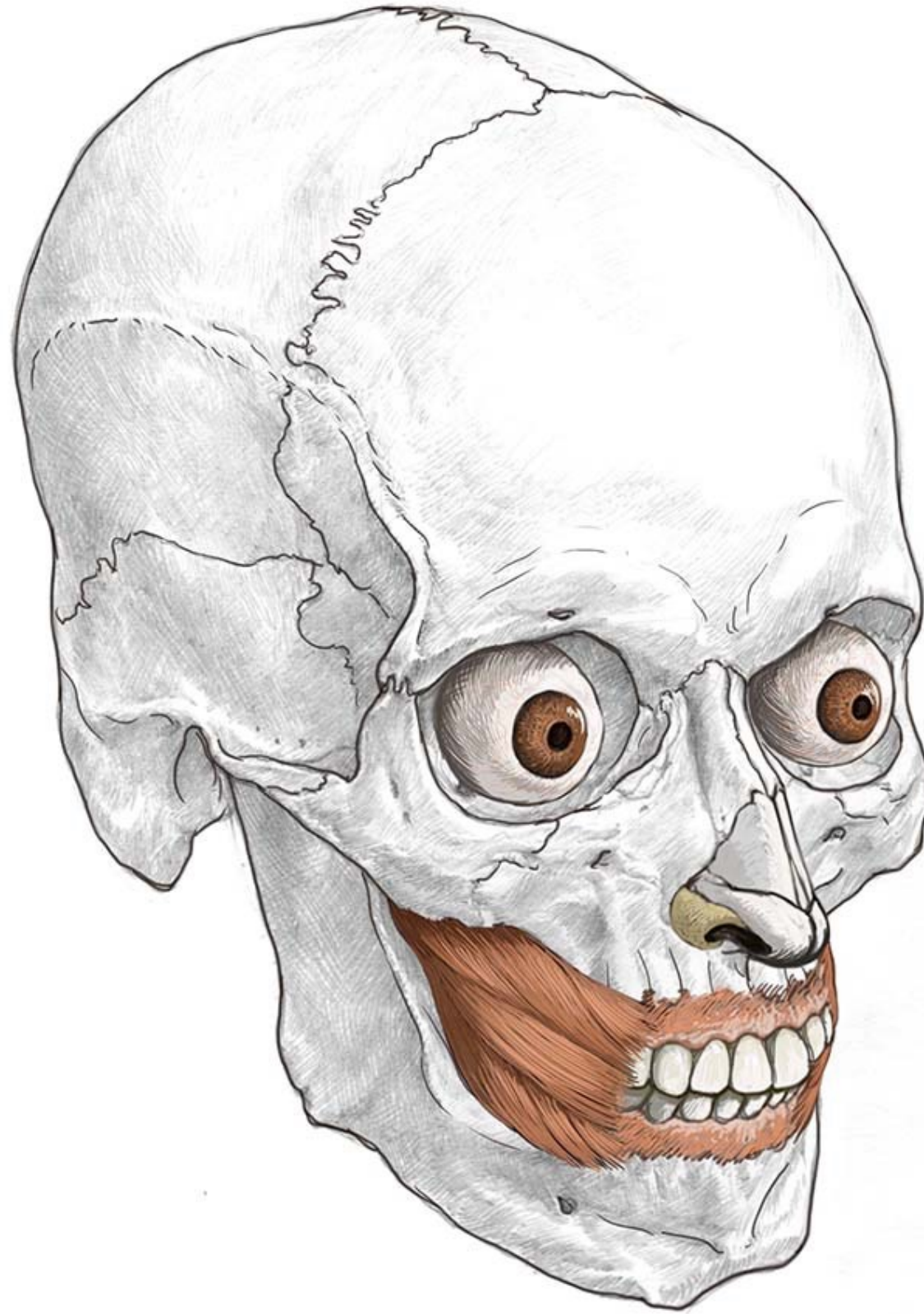

頬筋 Buccinator



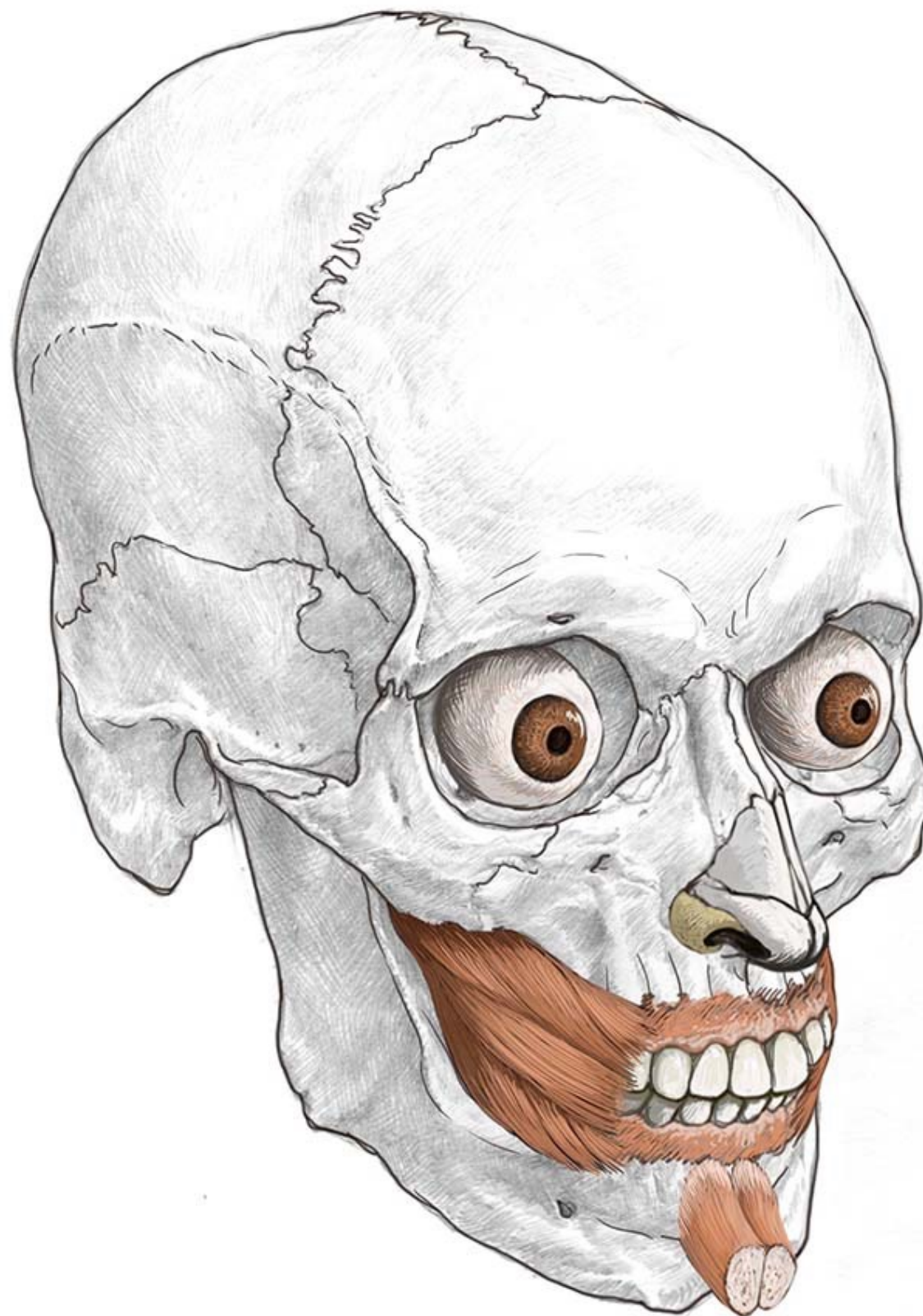

オトガイ筋 Mentalis

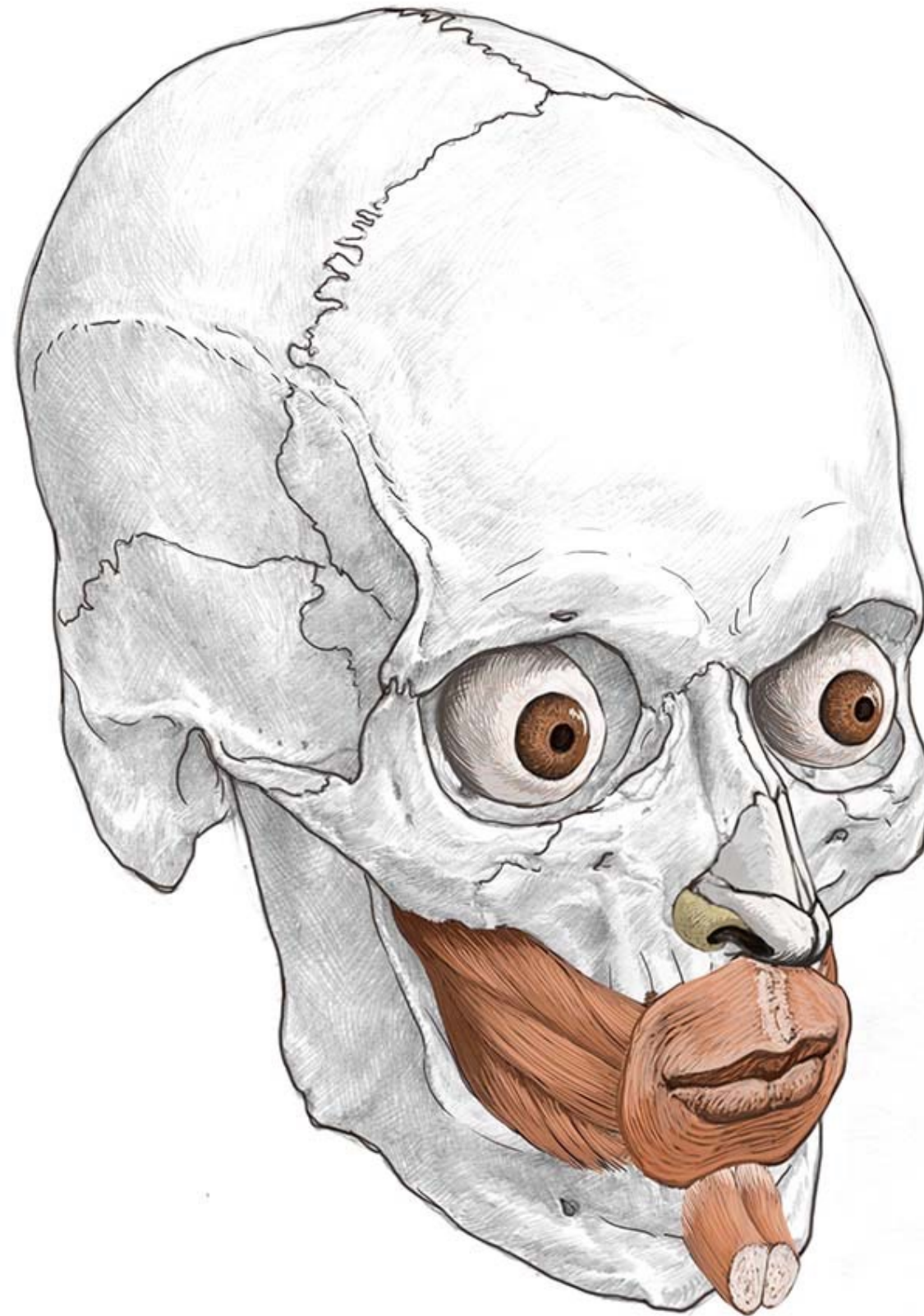

口輪筋 Orbicularis oris

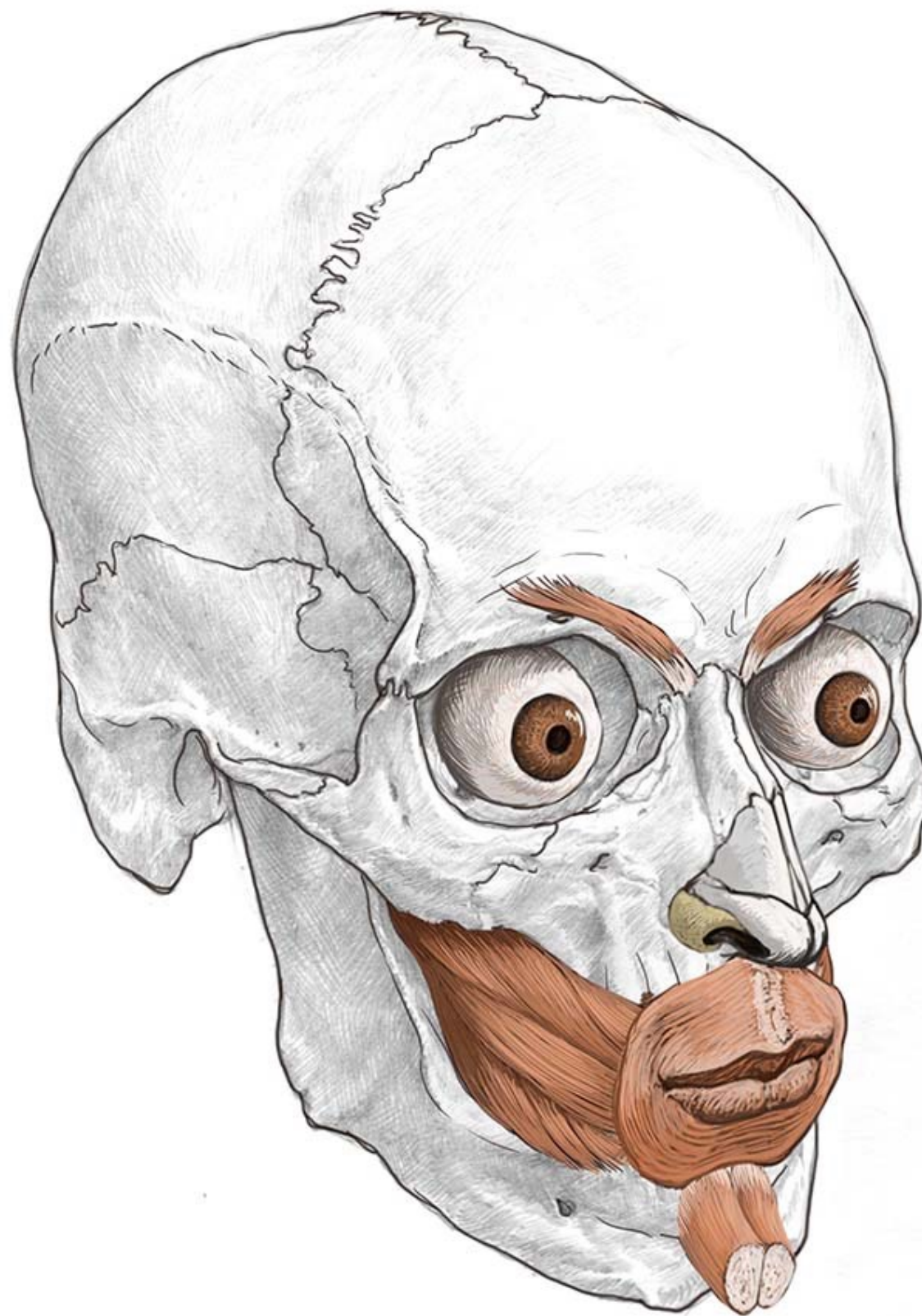

皺眉筋 *Corrugator supercilii*

鼻筋（鼻翼部）、鼻孔開大筋、小鼻孔压迫筋



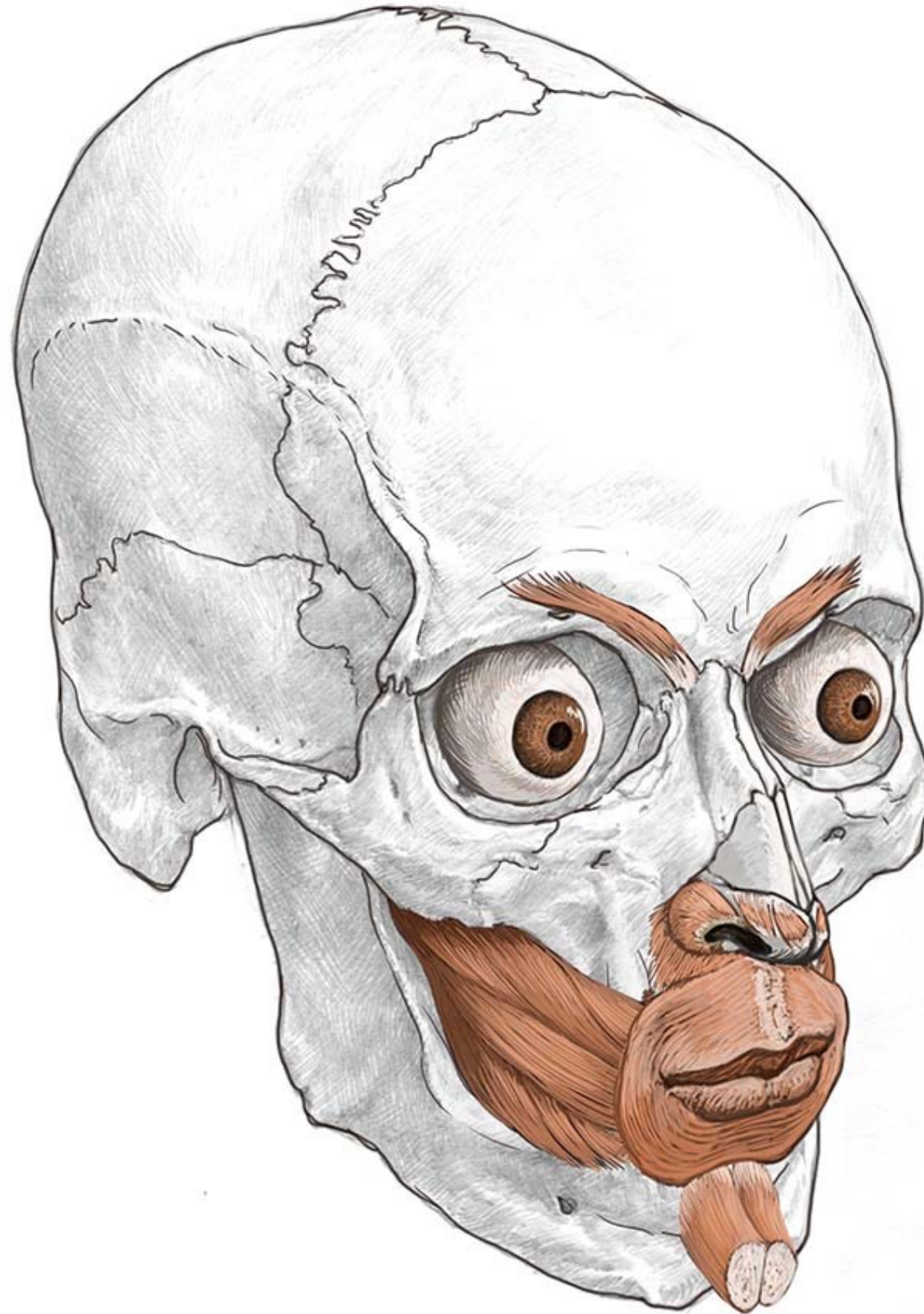

Nasalis, Open nostril, Nostril pressure muscle



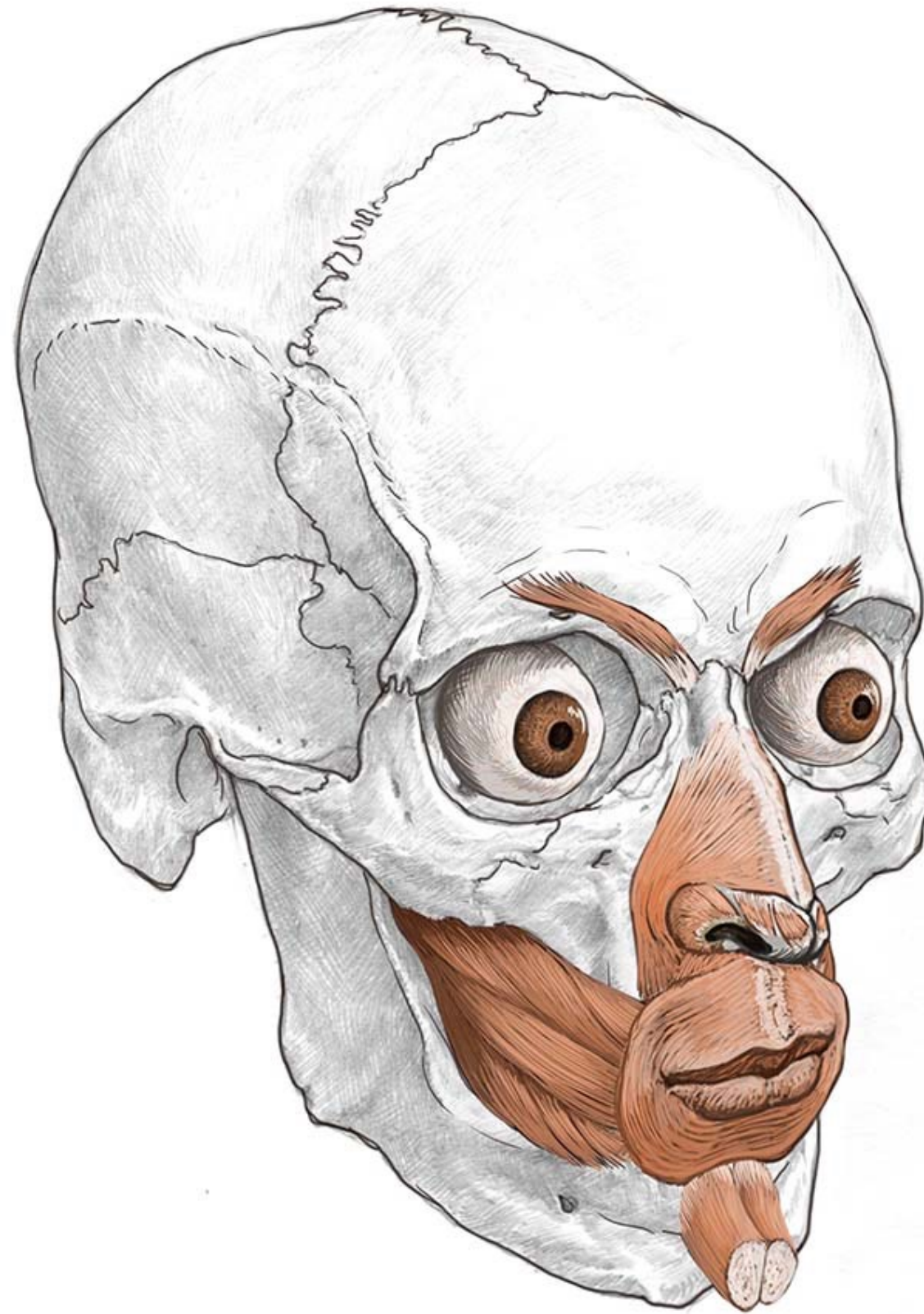

鼻筋 Nasalis



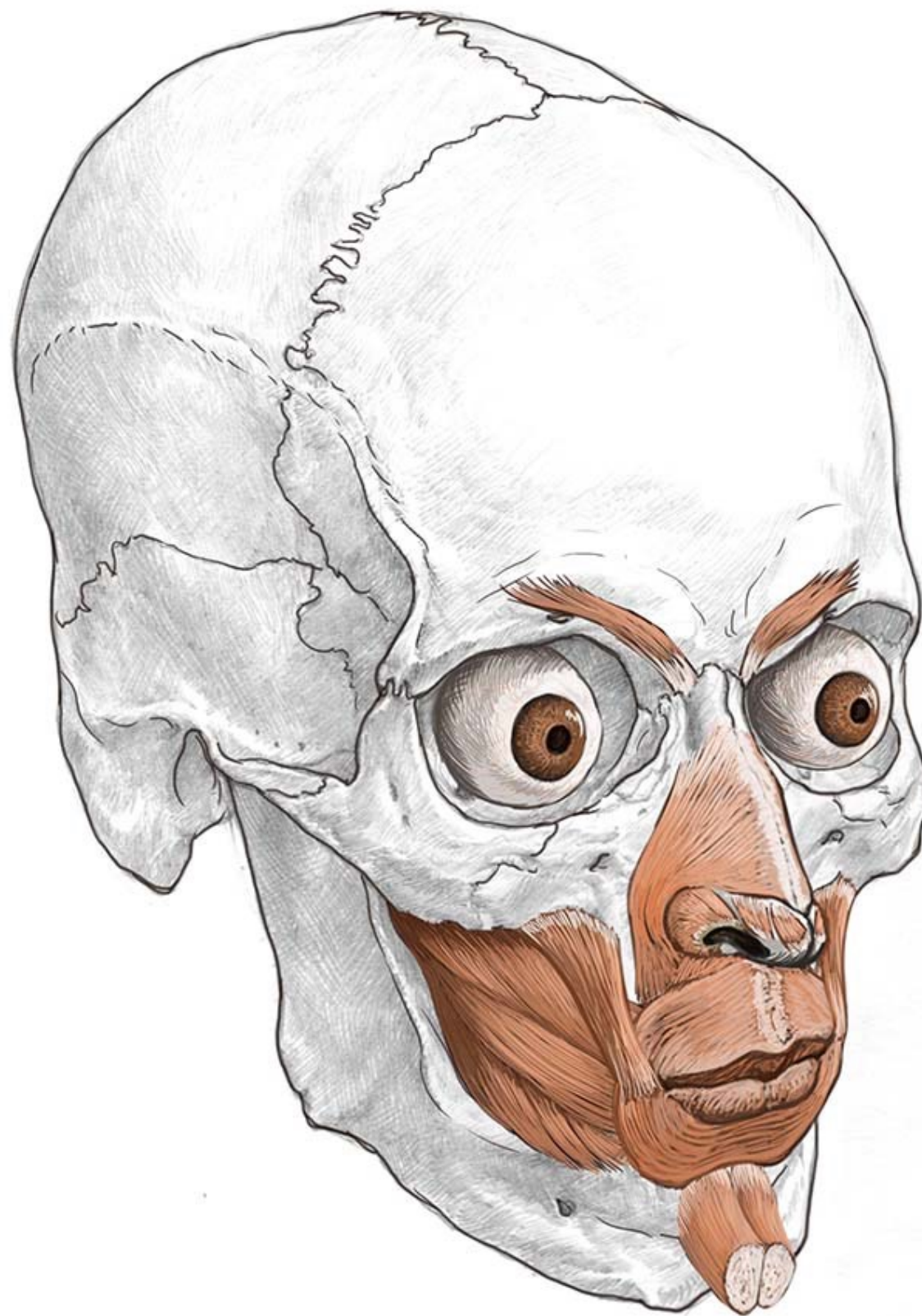

口角挙筋 Levator anguli oris



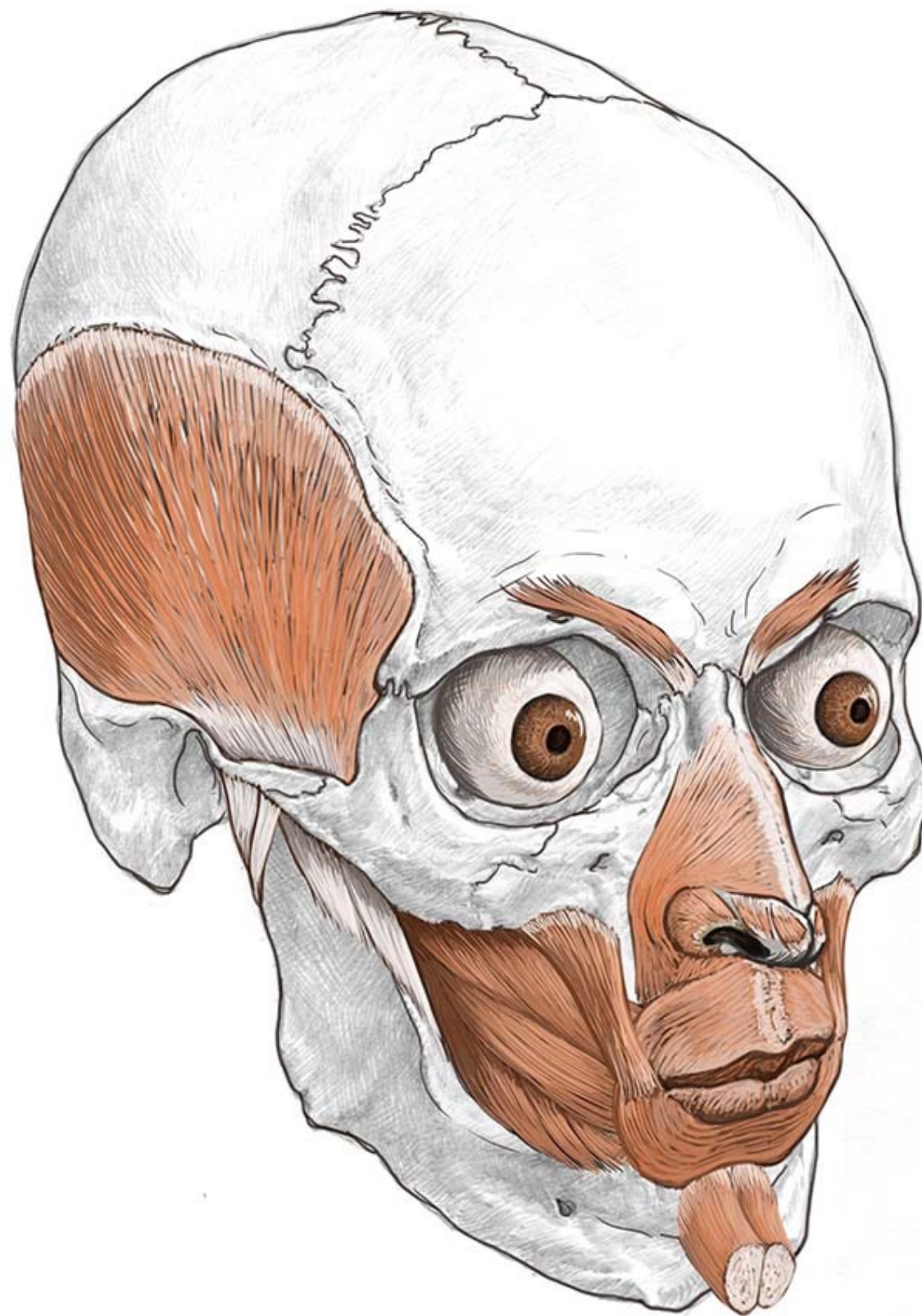

側頭筋 Temporalis



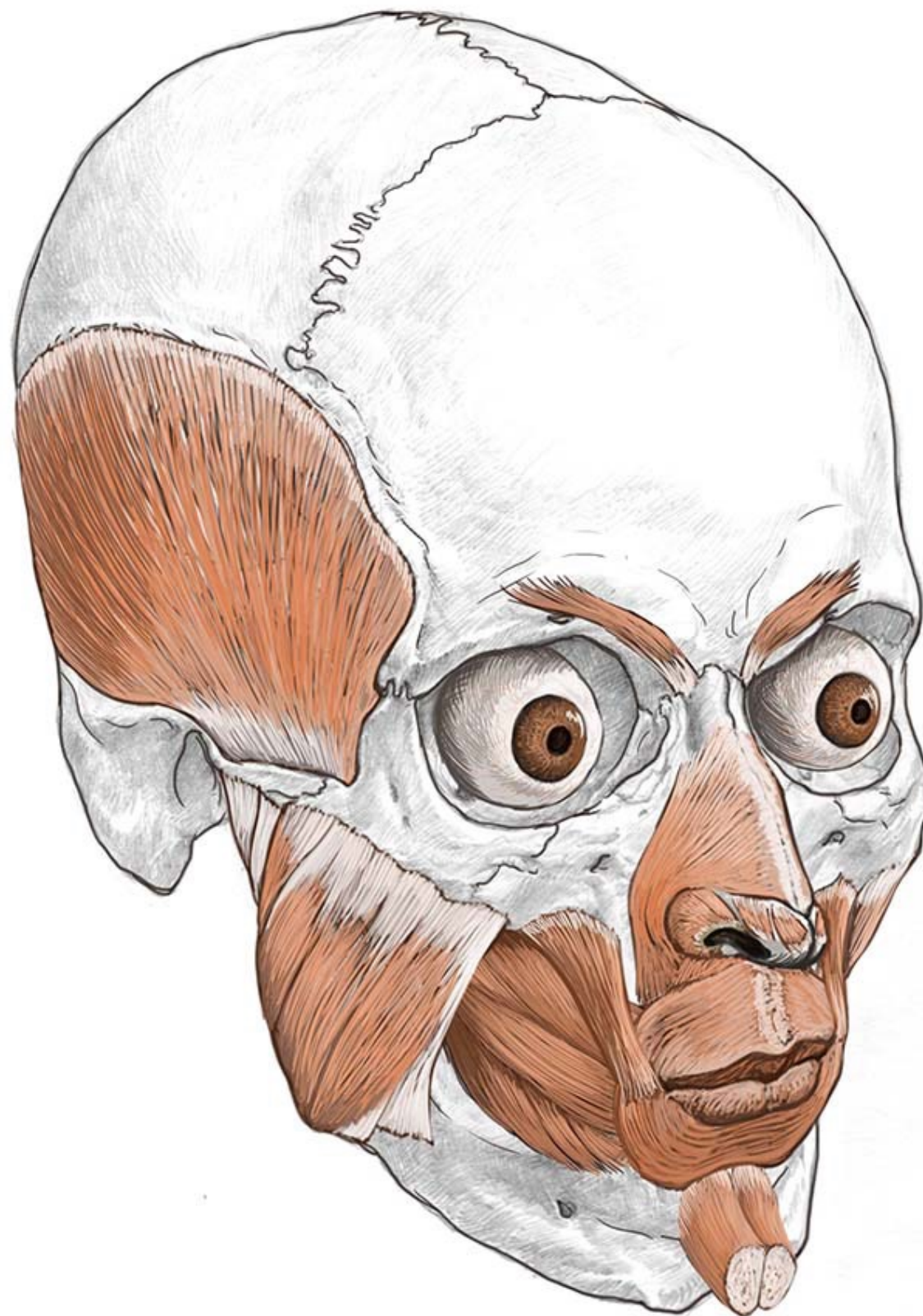

咬筋 Masseter



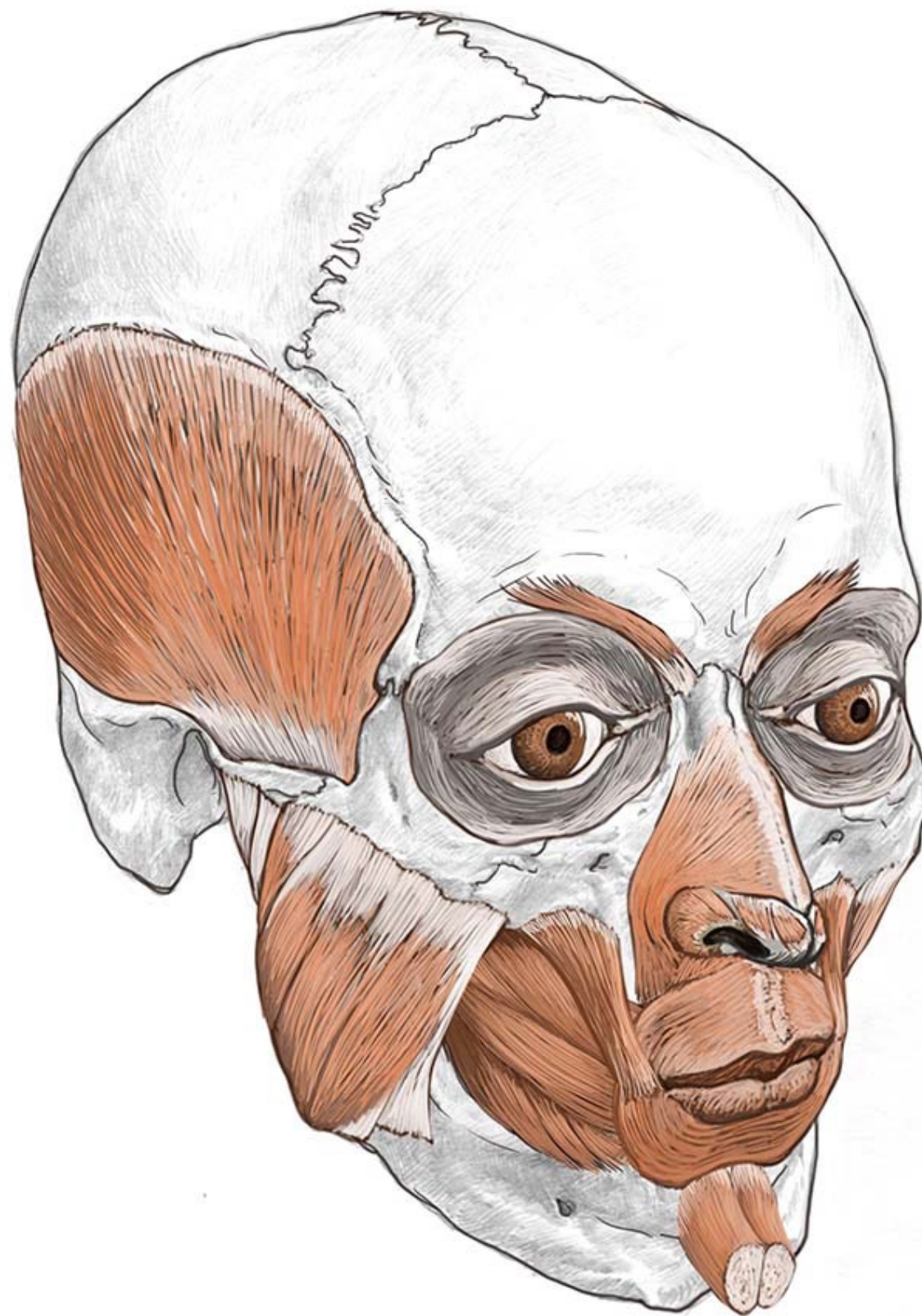

眼窩隔膜 Orbital septum



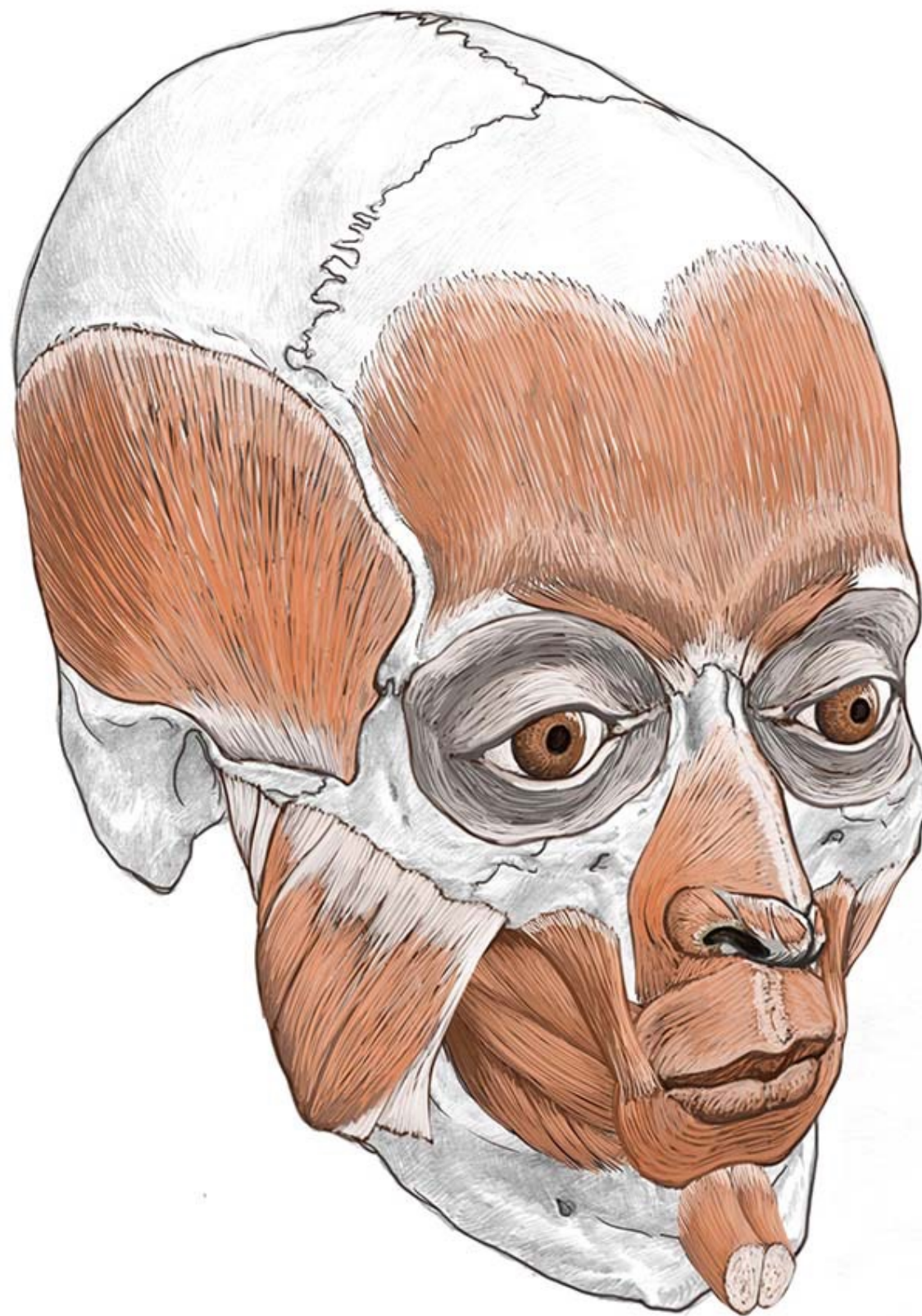

前頭筋 Frontalis



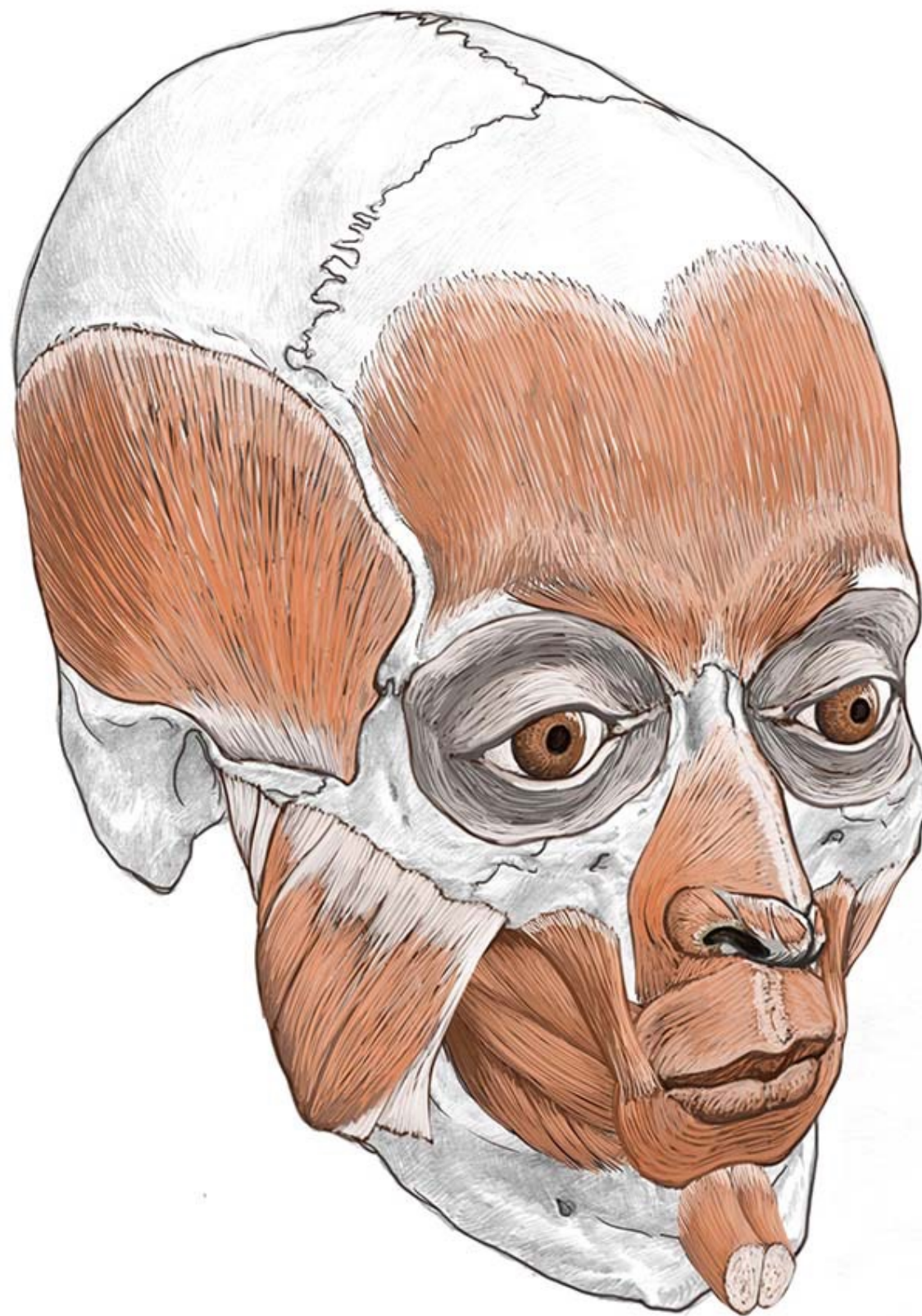

眉毛下制筋 Depressor supercilii



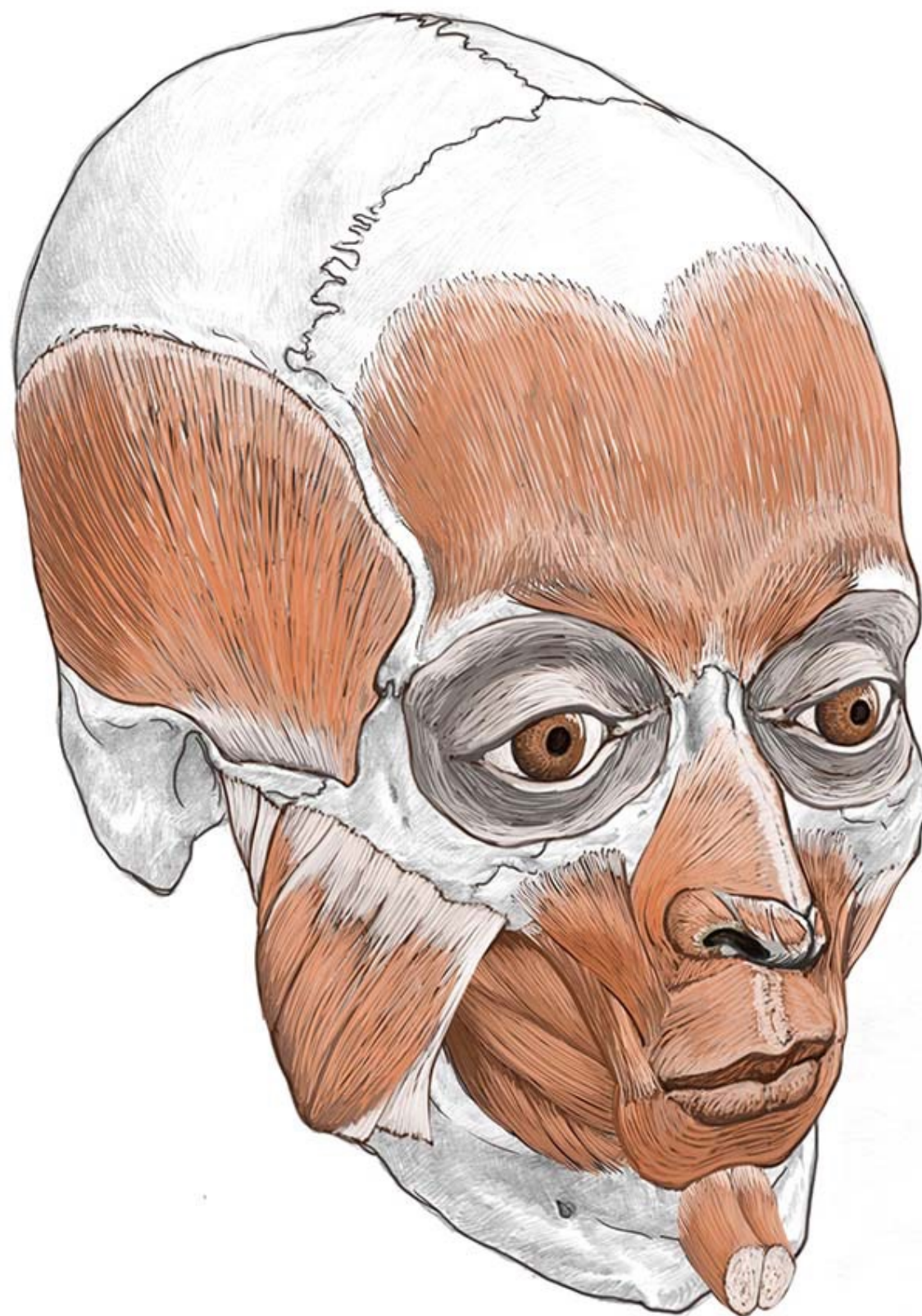

上唇挙筋 Levator labii superioris



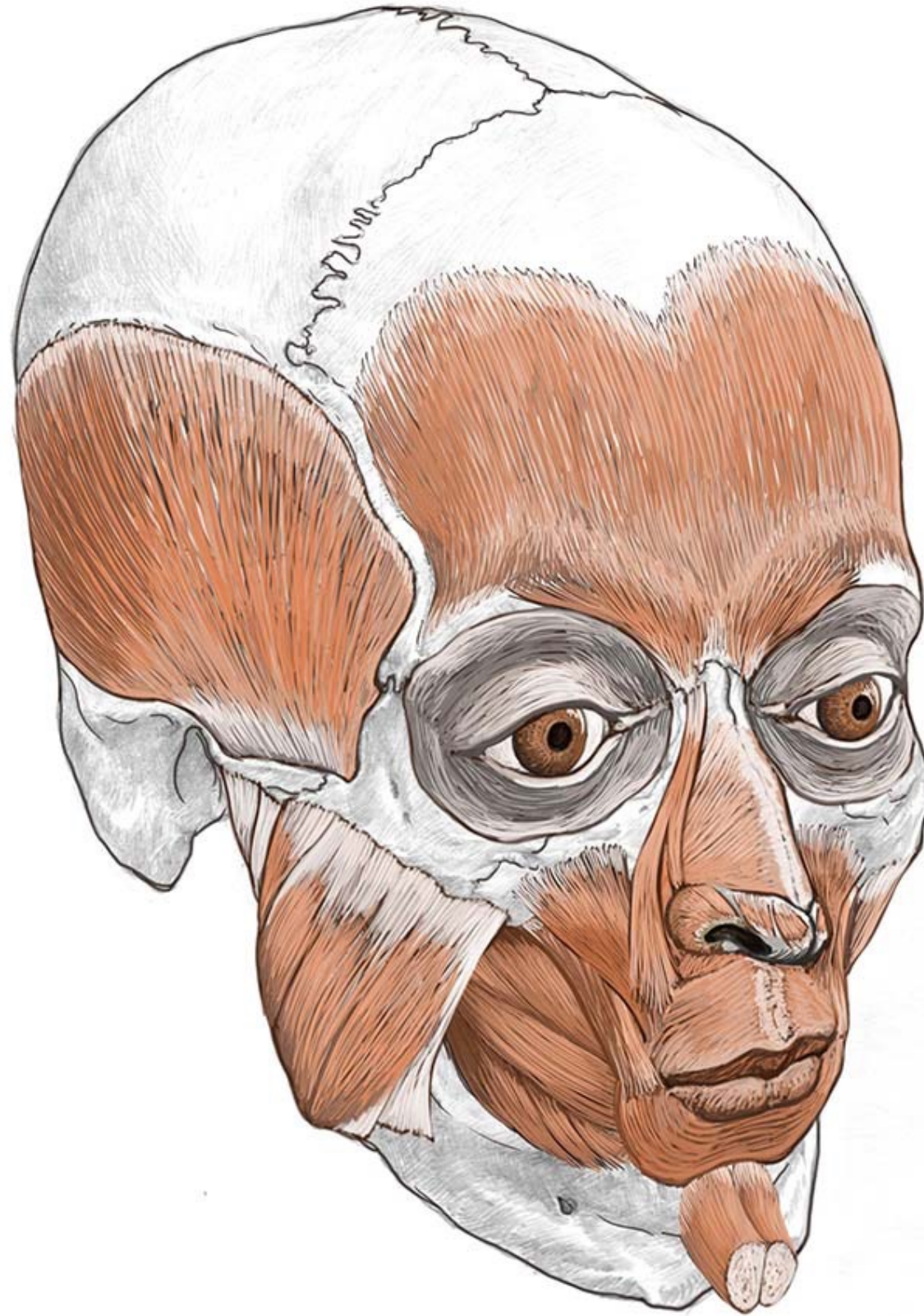

上唇鼻翼挙筋 Levator labii superioris alaeque nasi



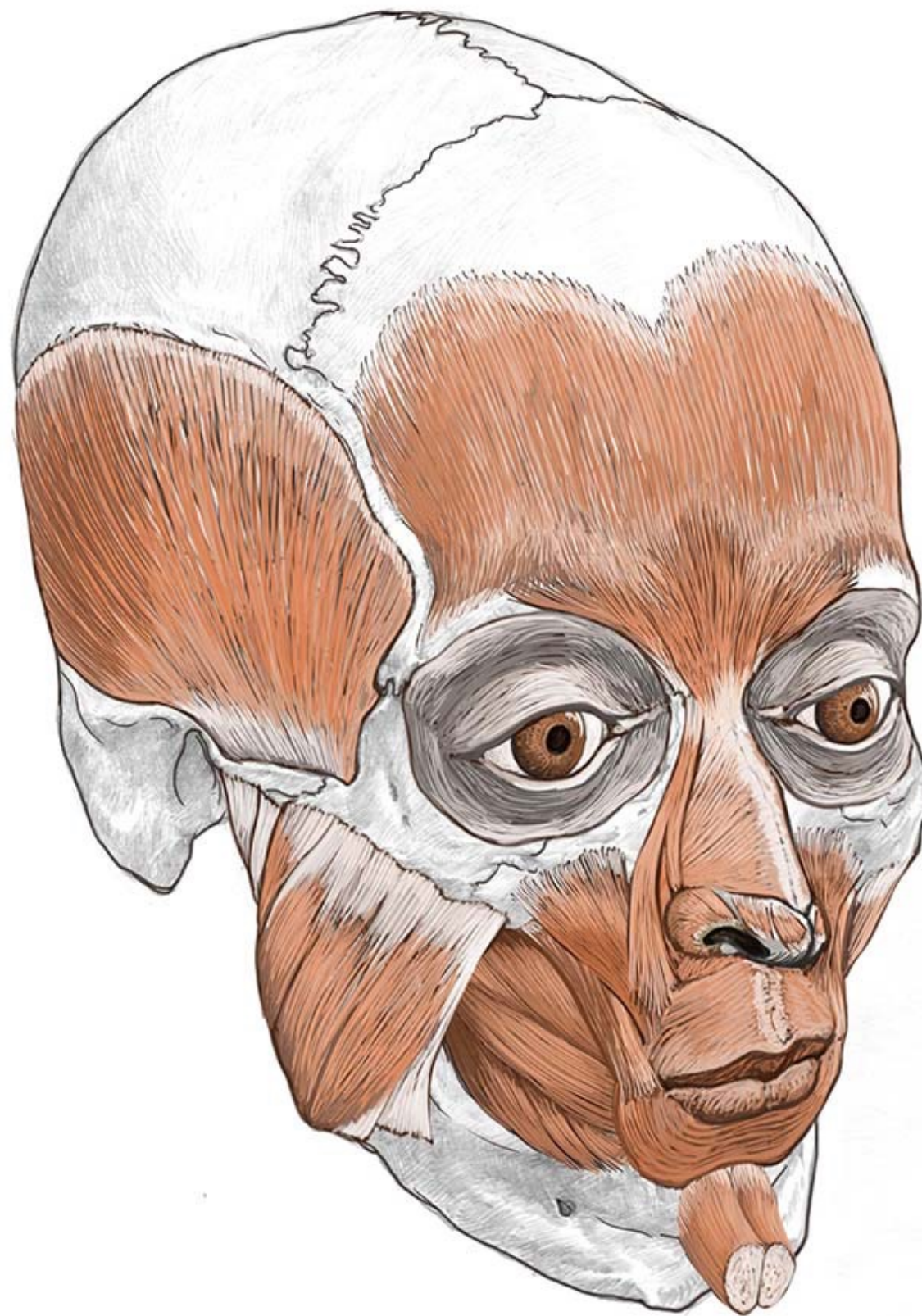

鼻根筋 Procerus



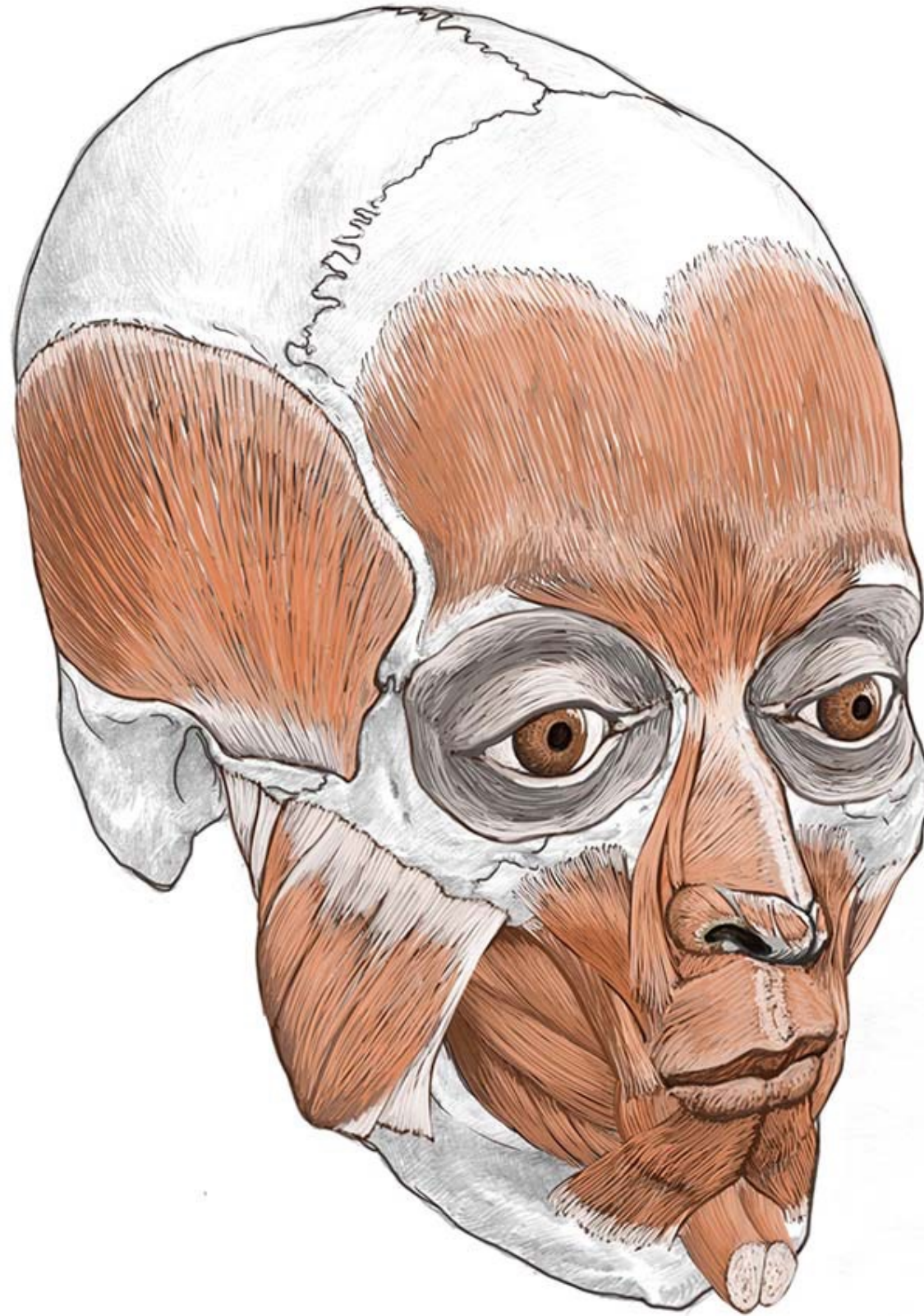

下唇下制筋 *Depressor labii inferioris*



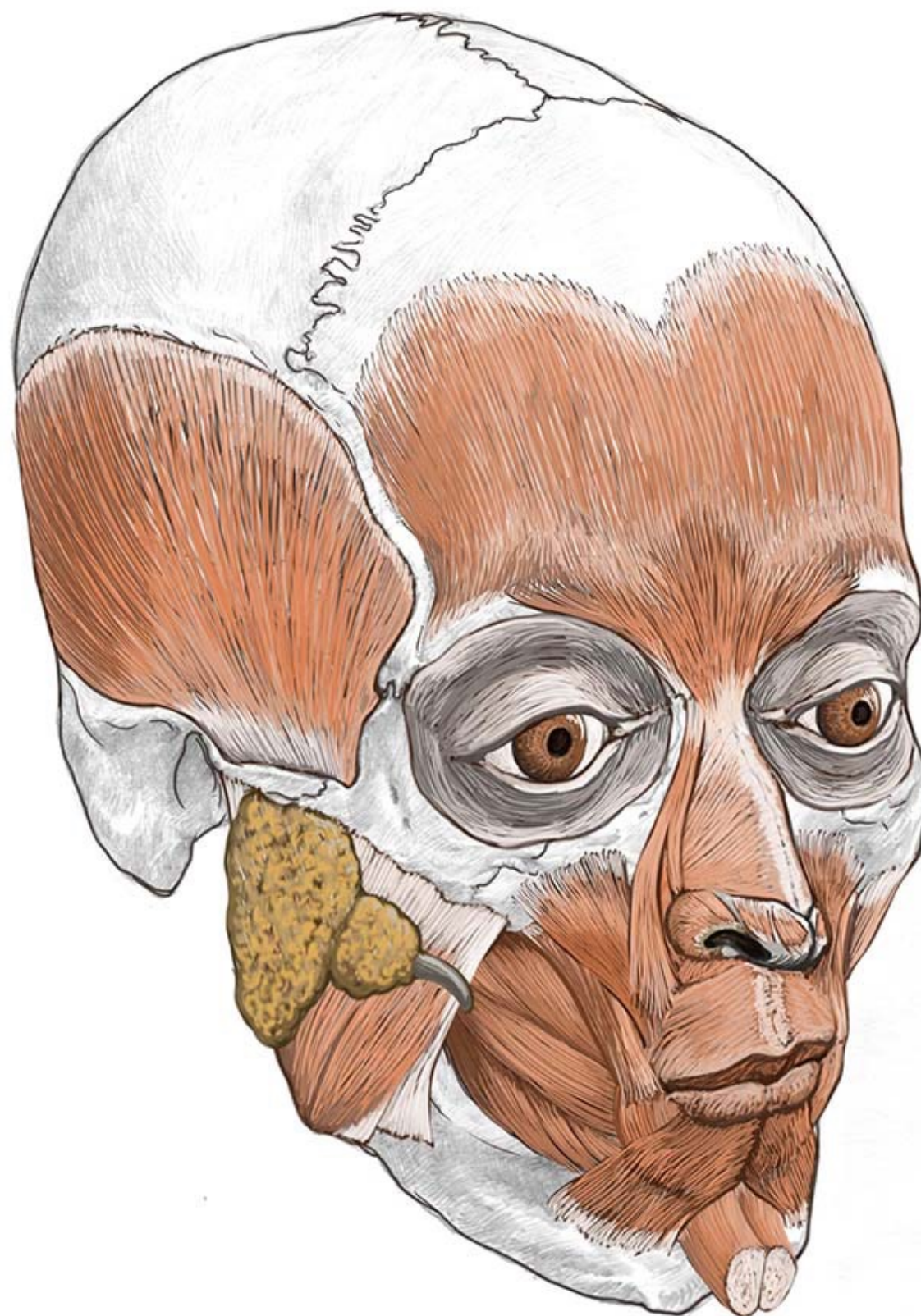

耳下腺 Parotid gland



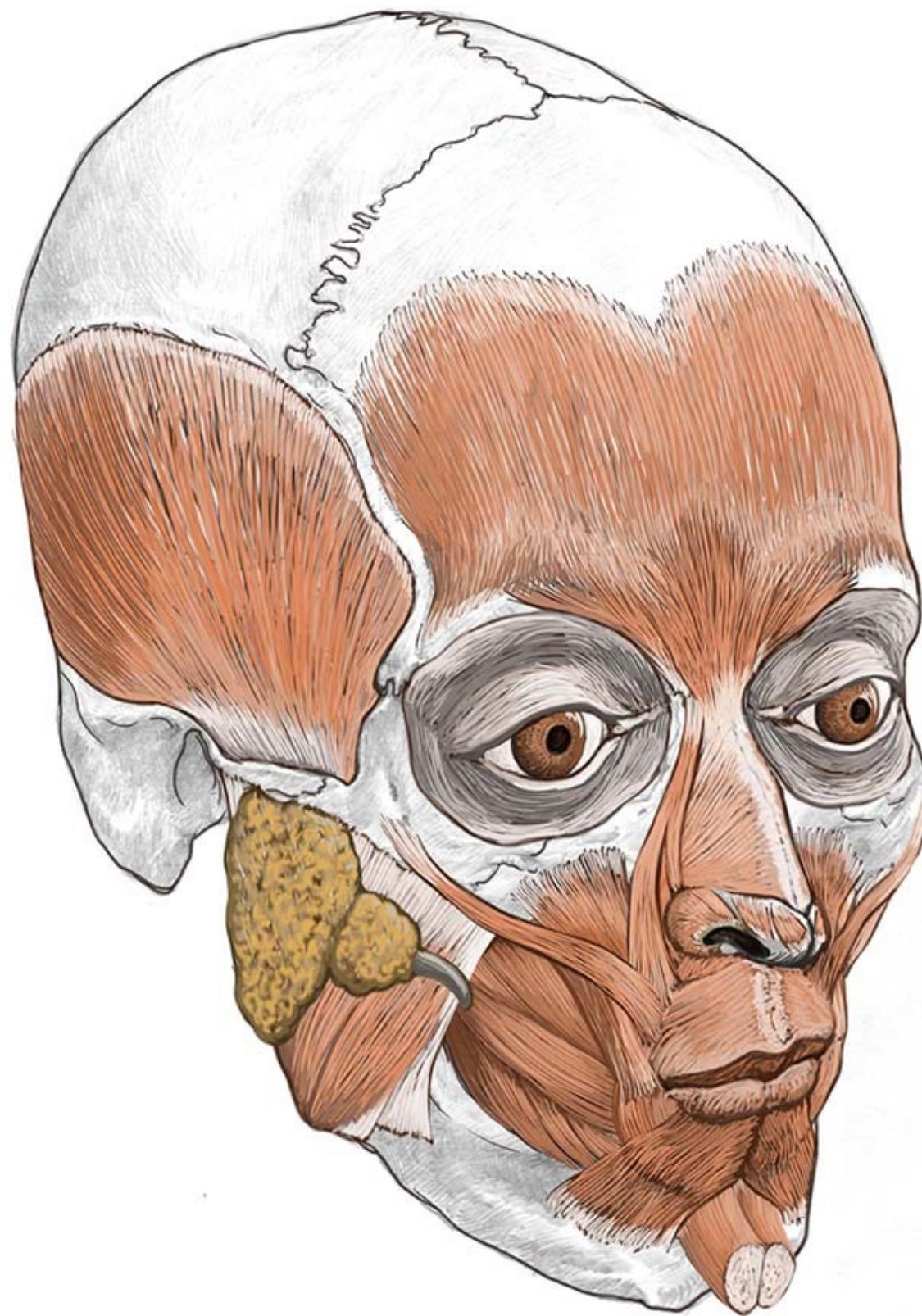

小頬骨筋 Zygomaticus minor



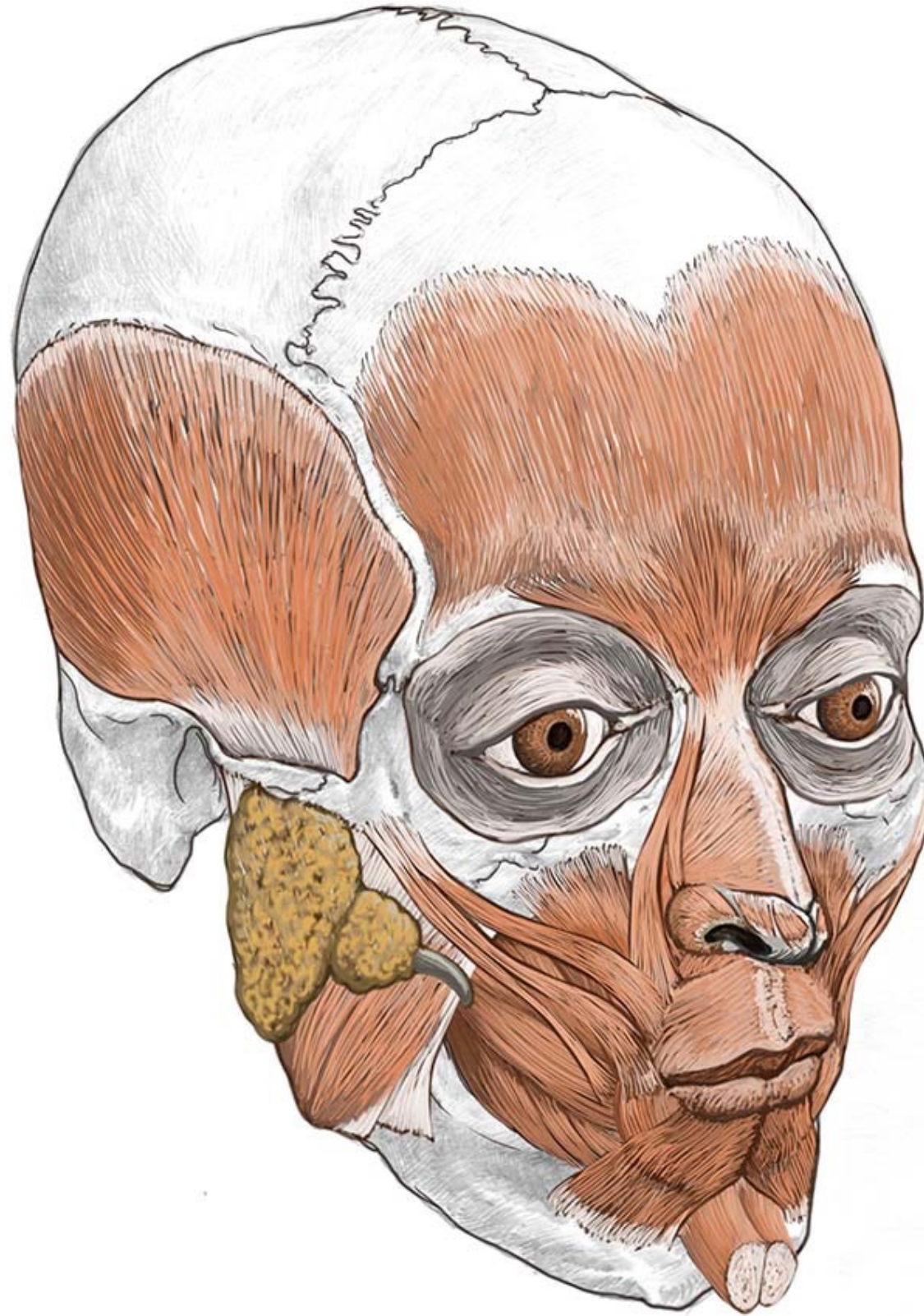

大頰骨筋 Zygomaticus major



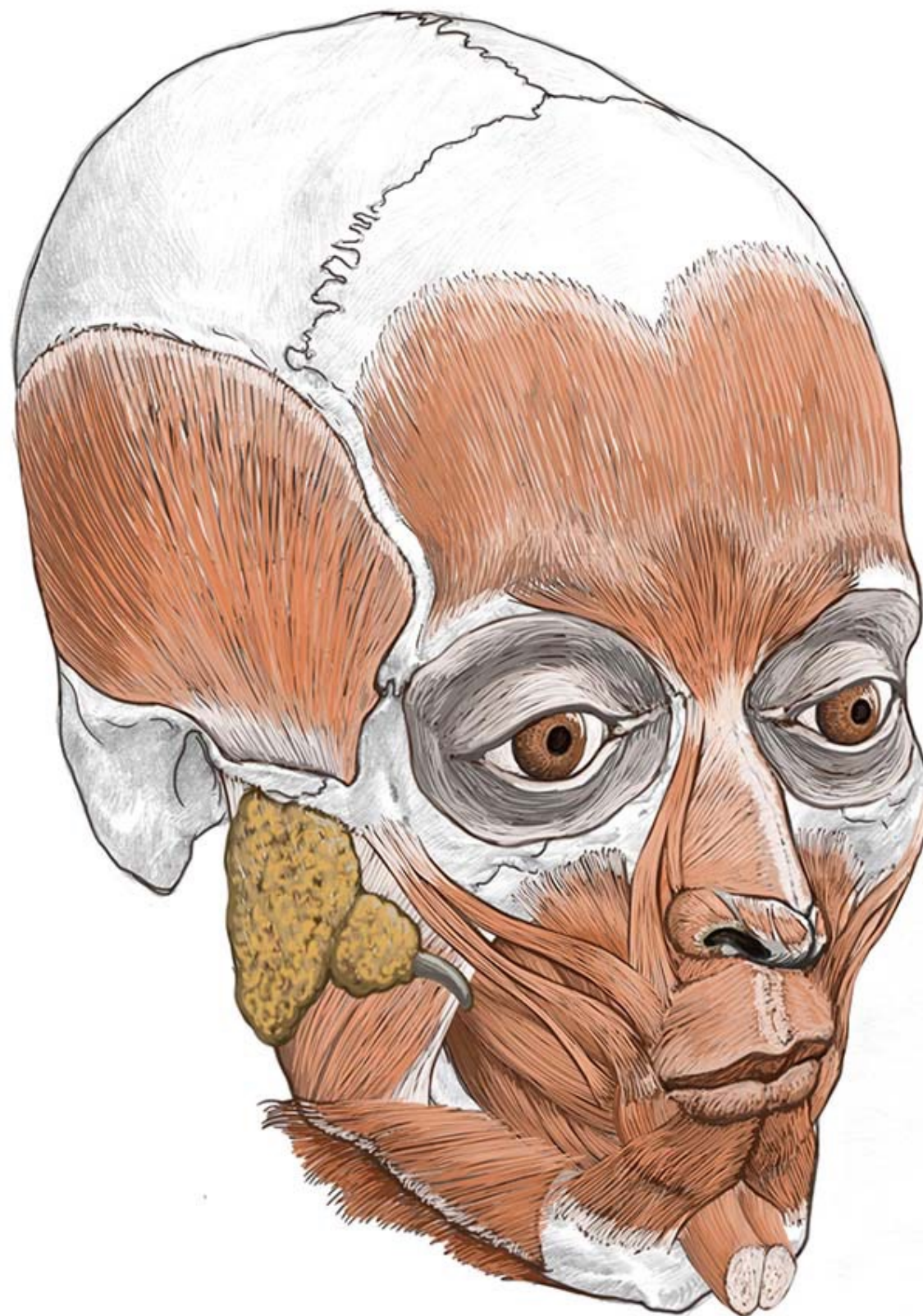

広頸筋 Platysma



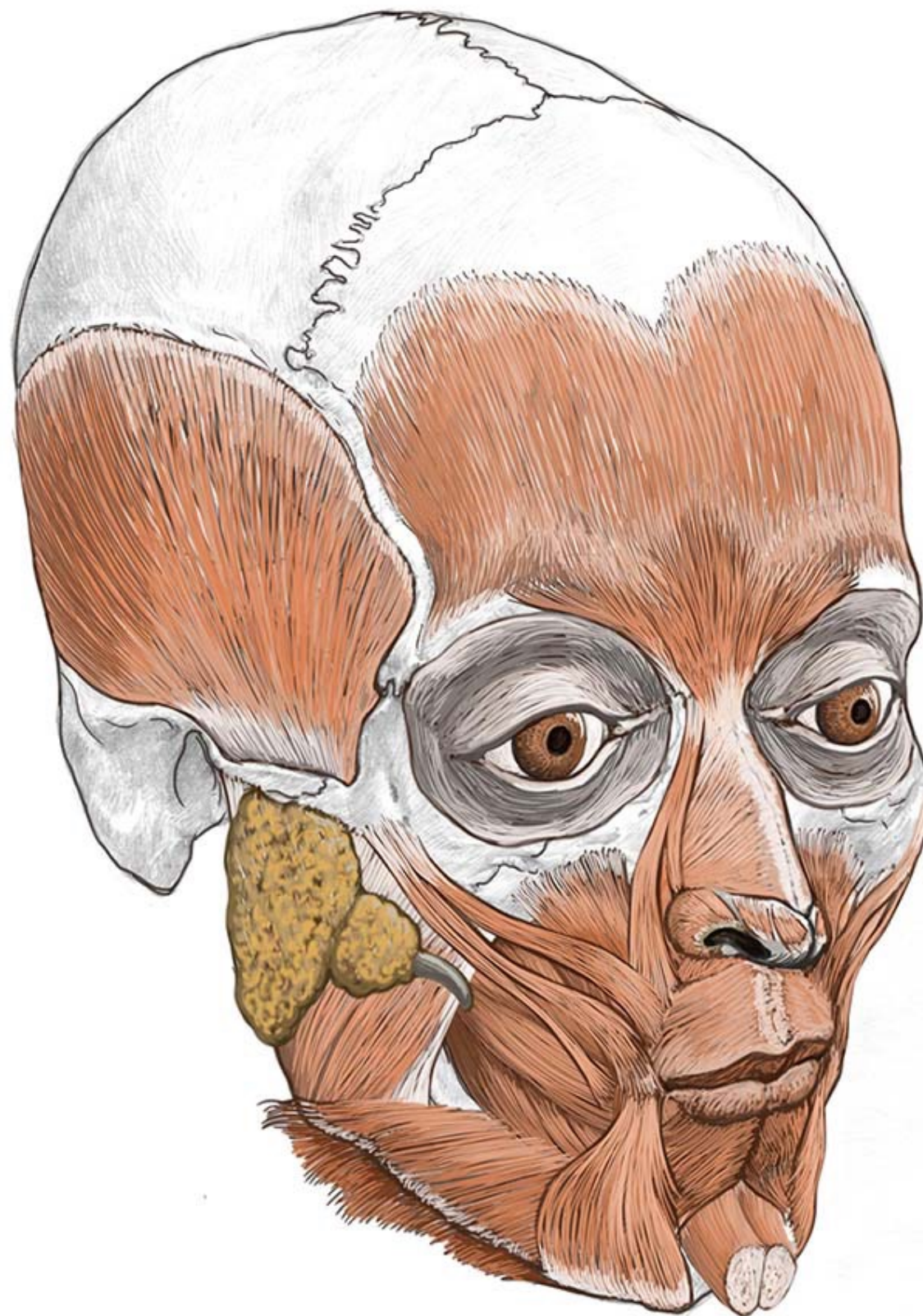

口角下制筋 *Depressor anguli oris*



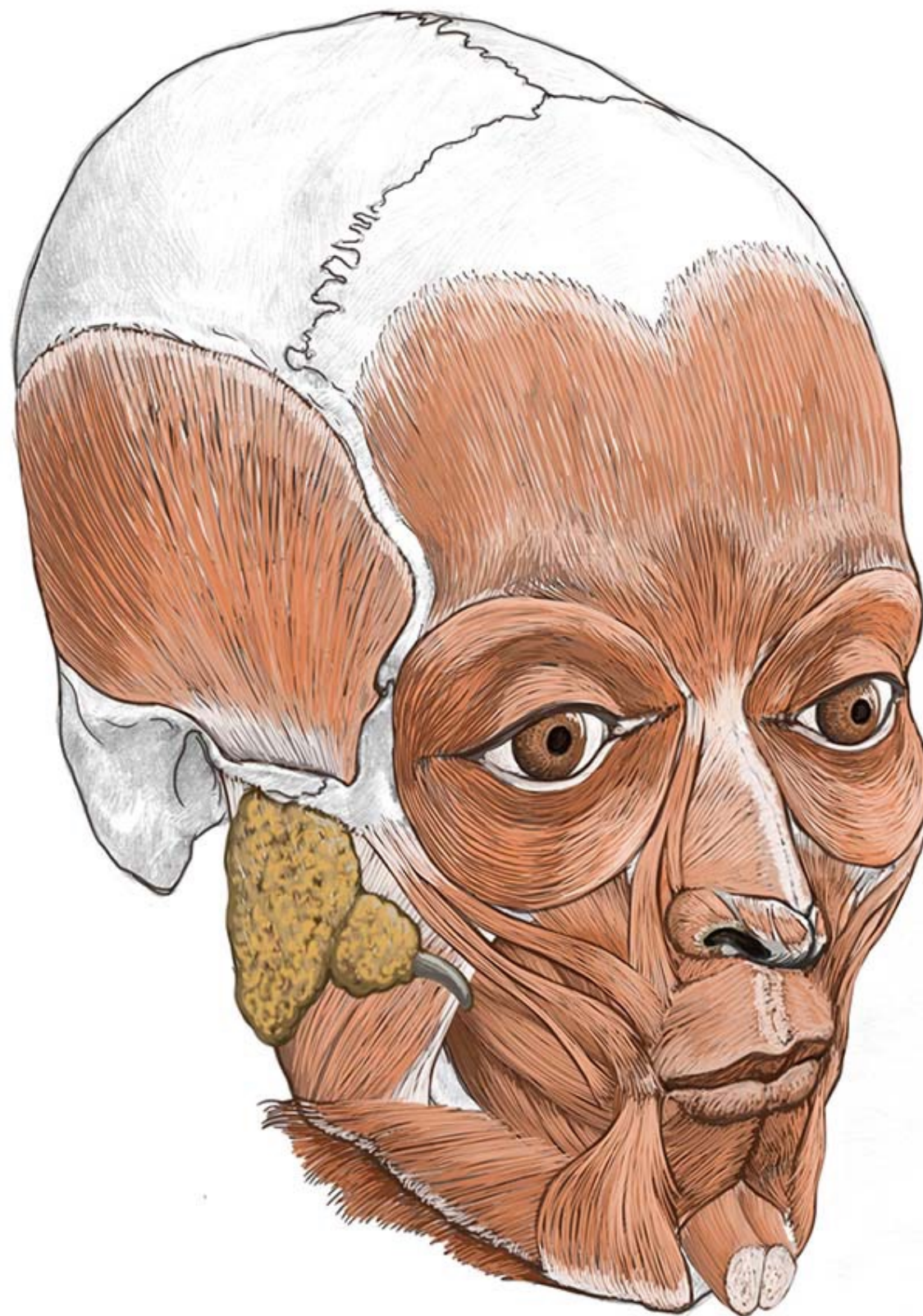

眼輪筋 Orbicularis oculi



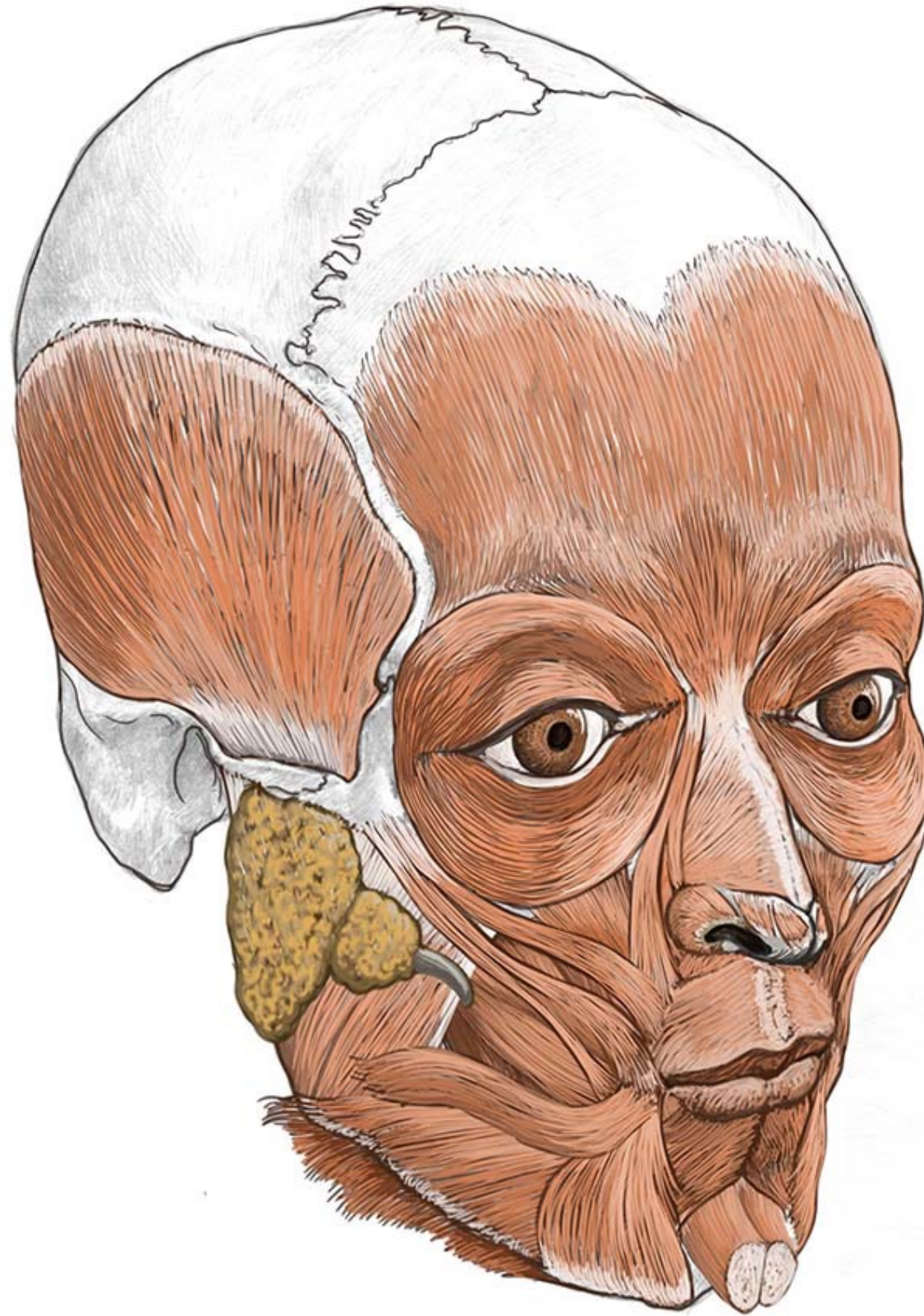

笑筋 Risorius



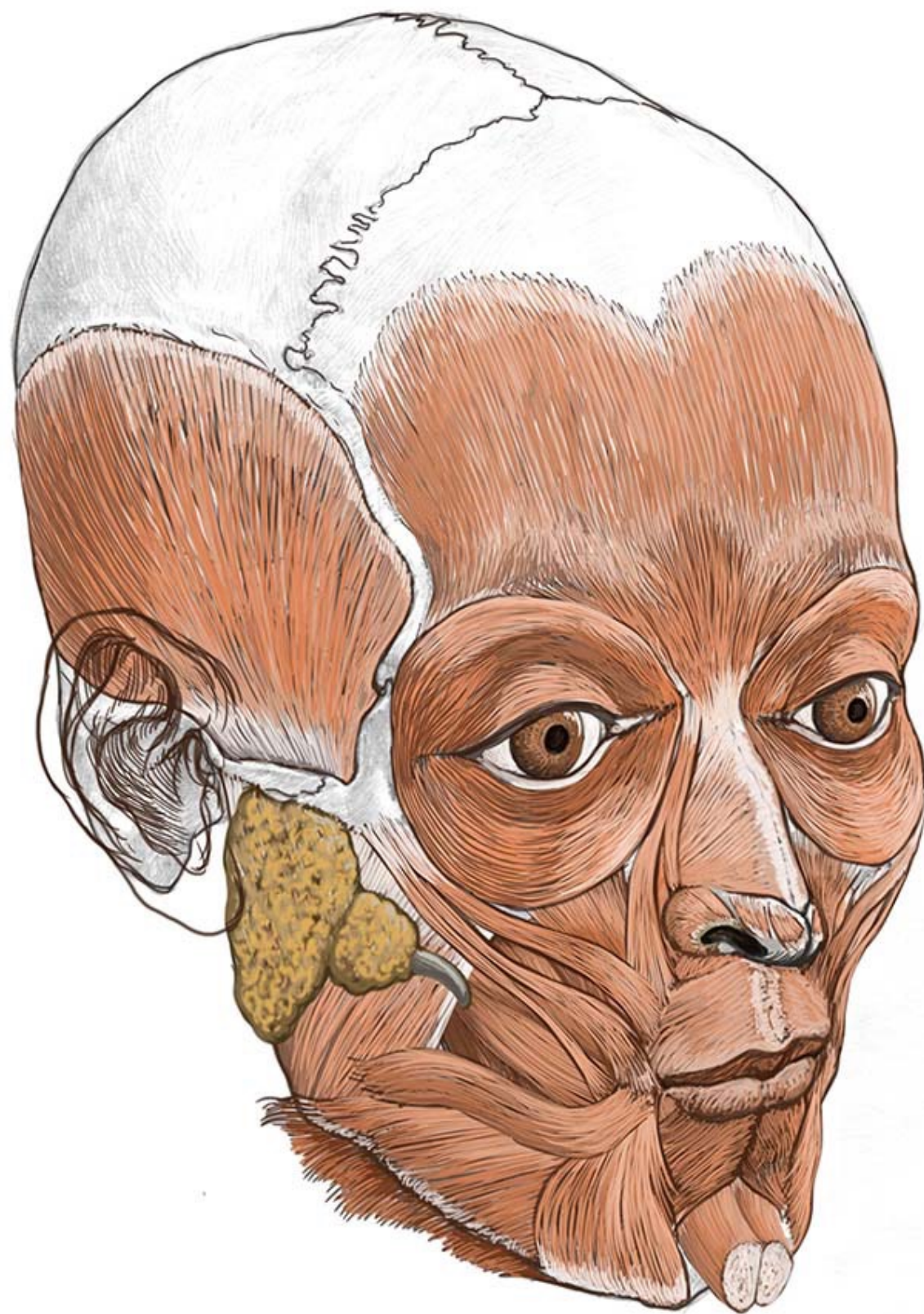

耳 Ear

