人体 顔面の筋肉図

制作：小田 隆

90%

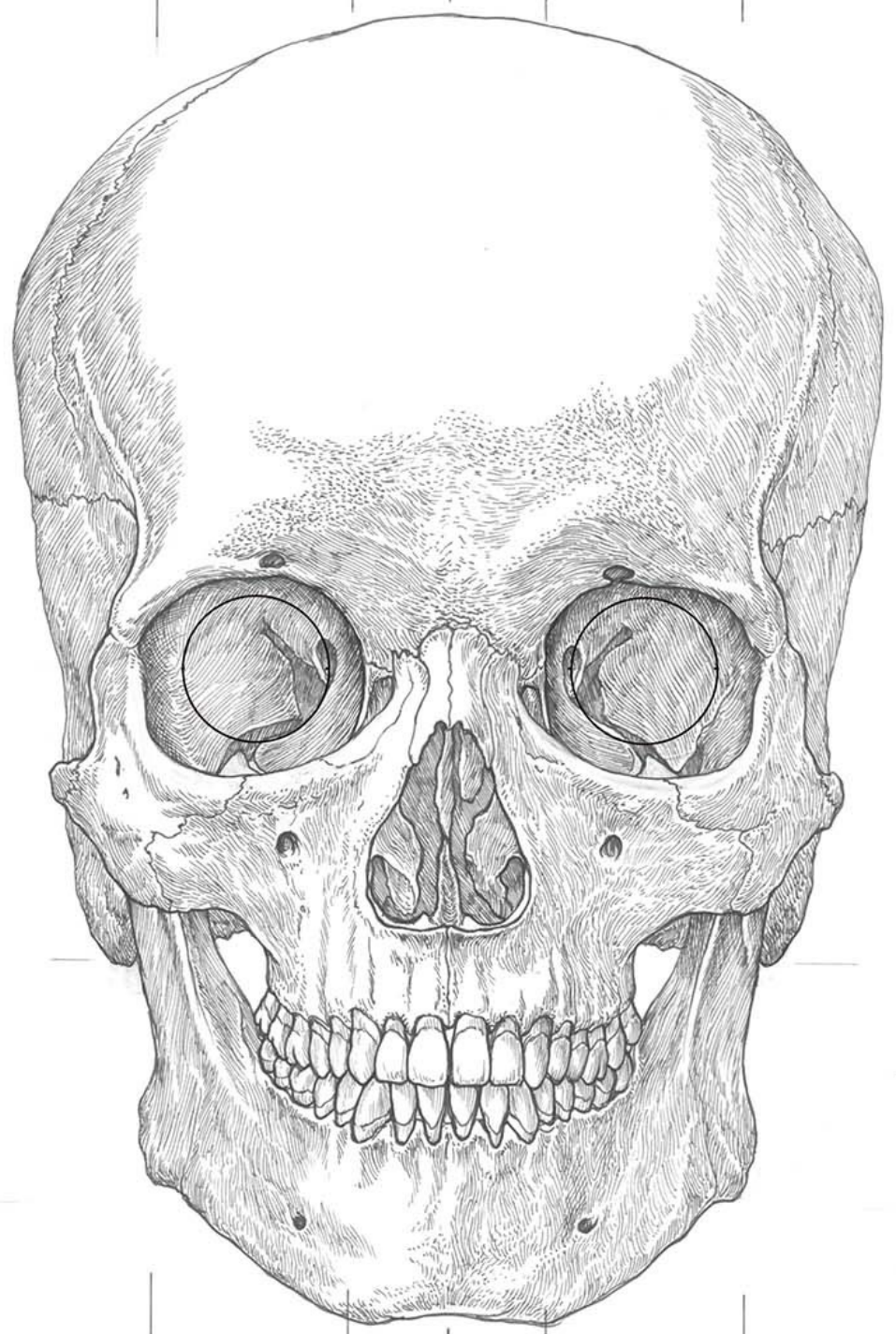

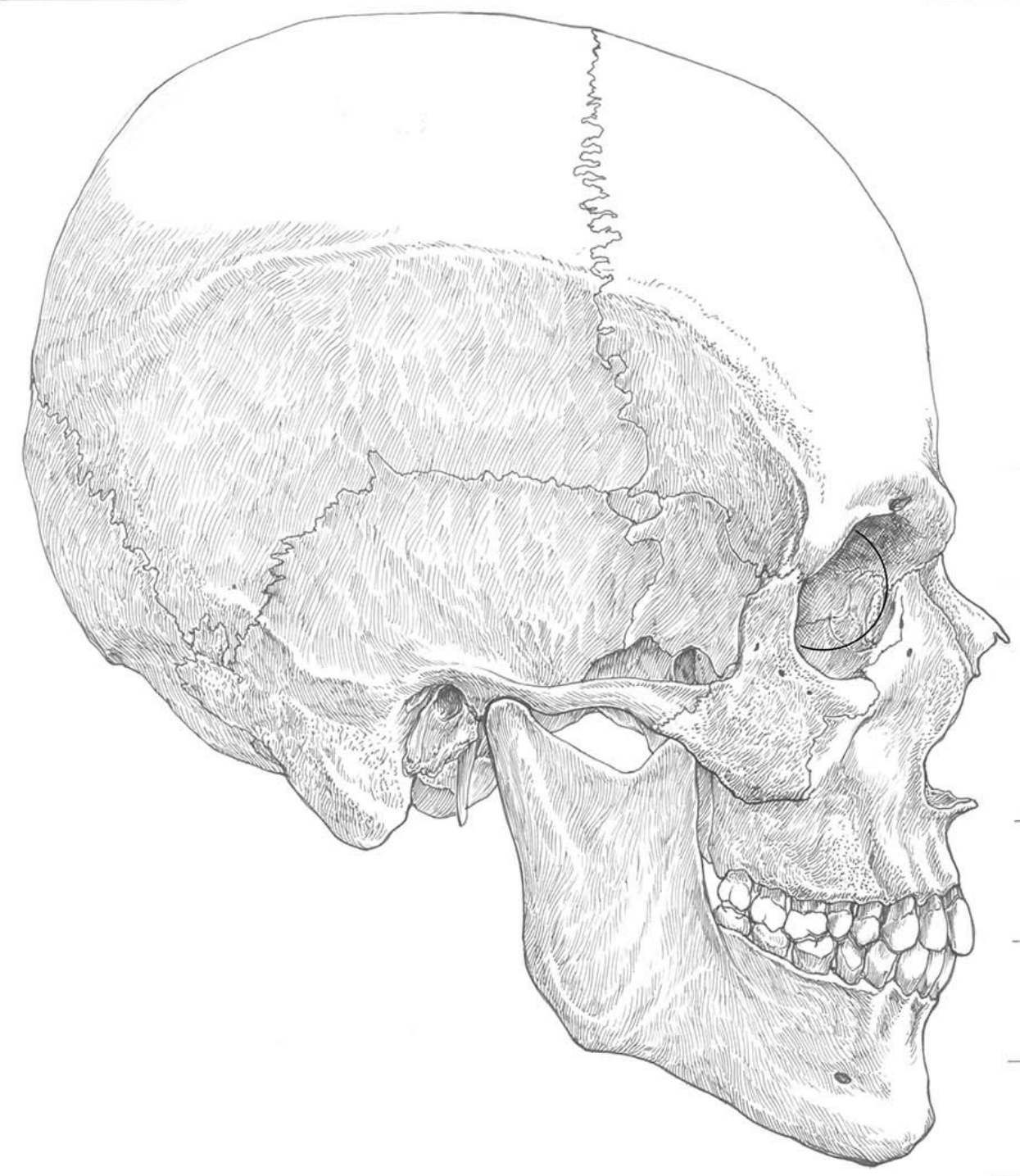

頭骨

90%

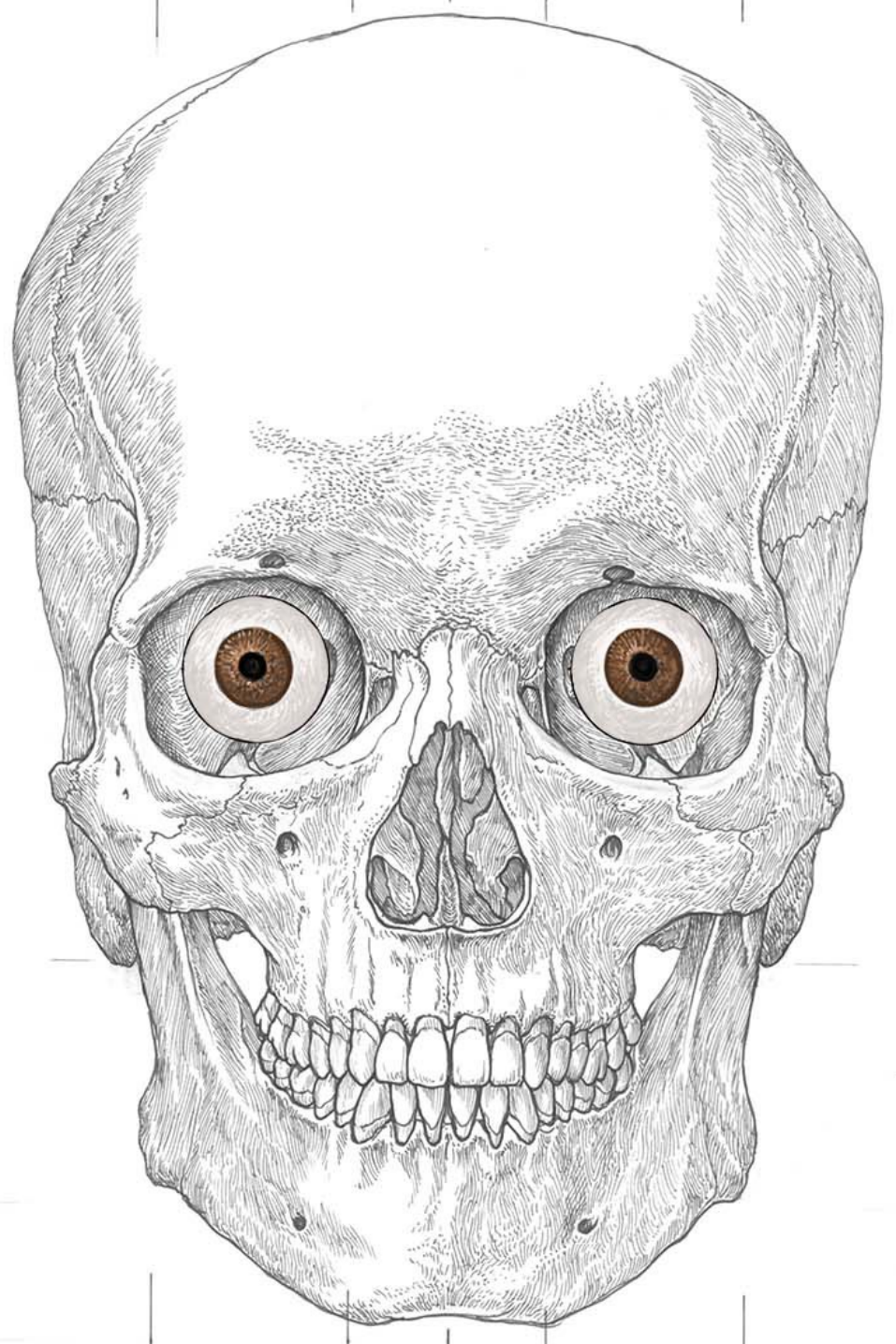

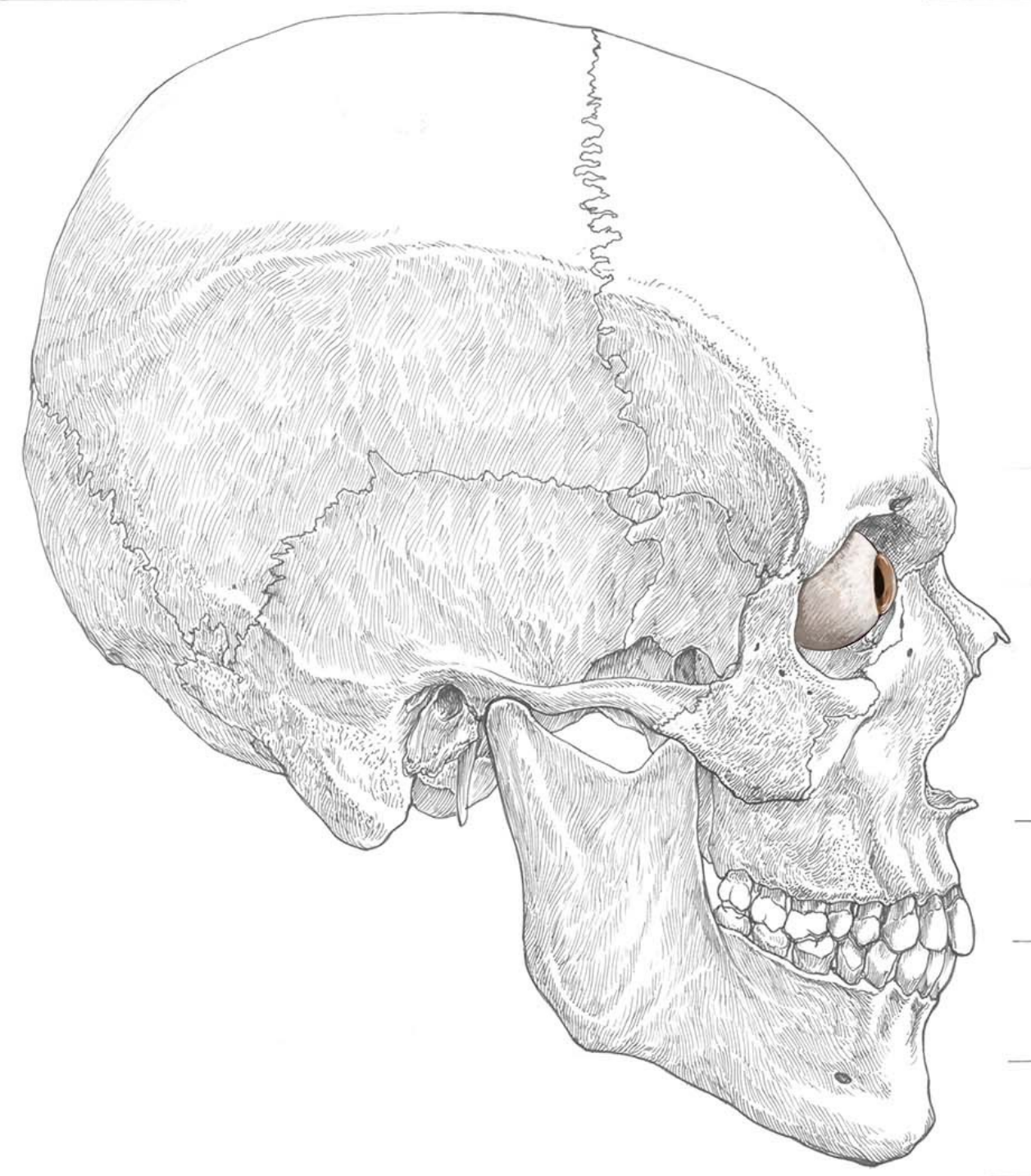

眼球

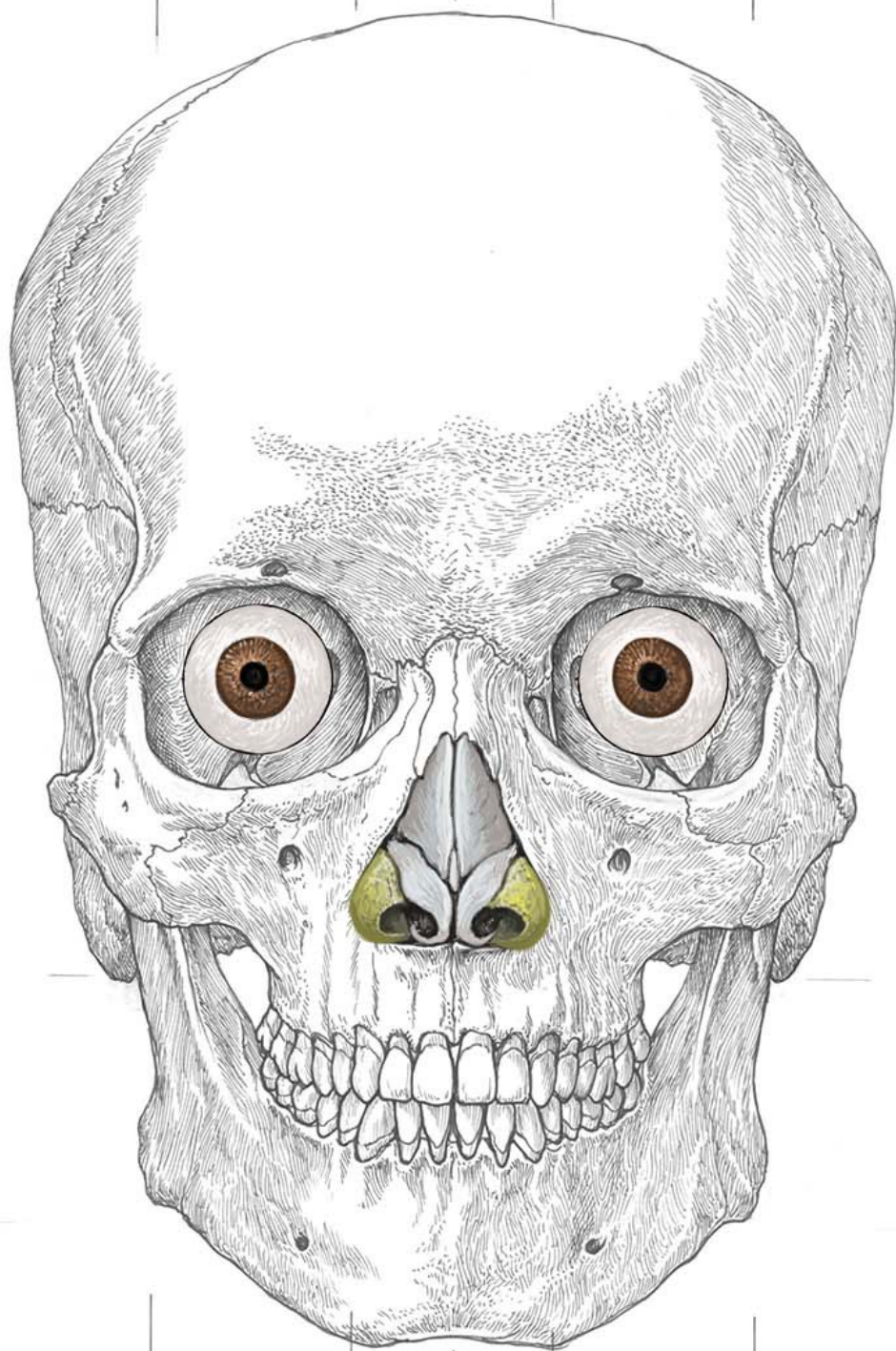

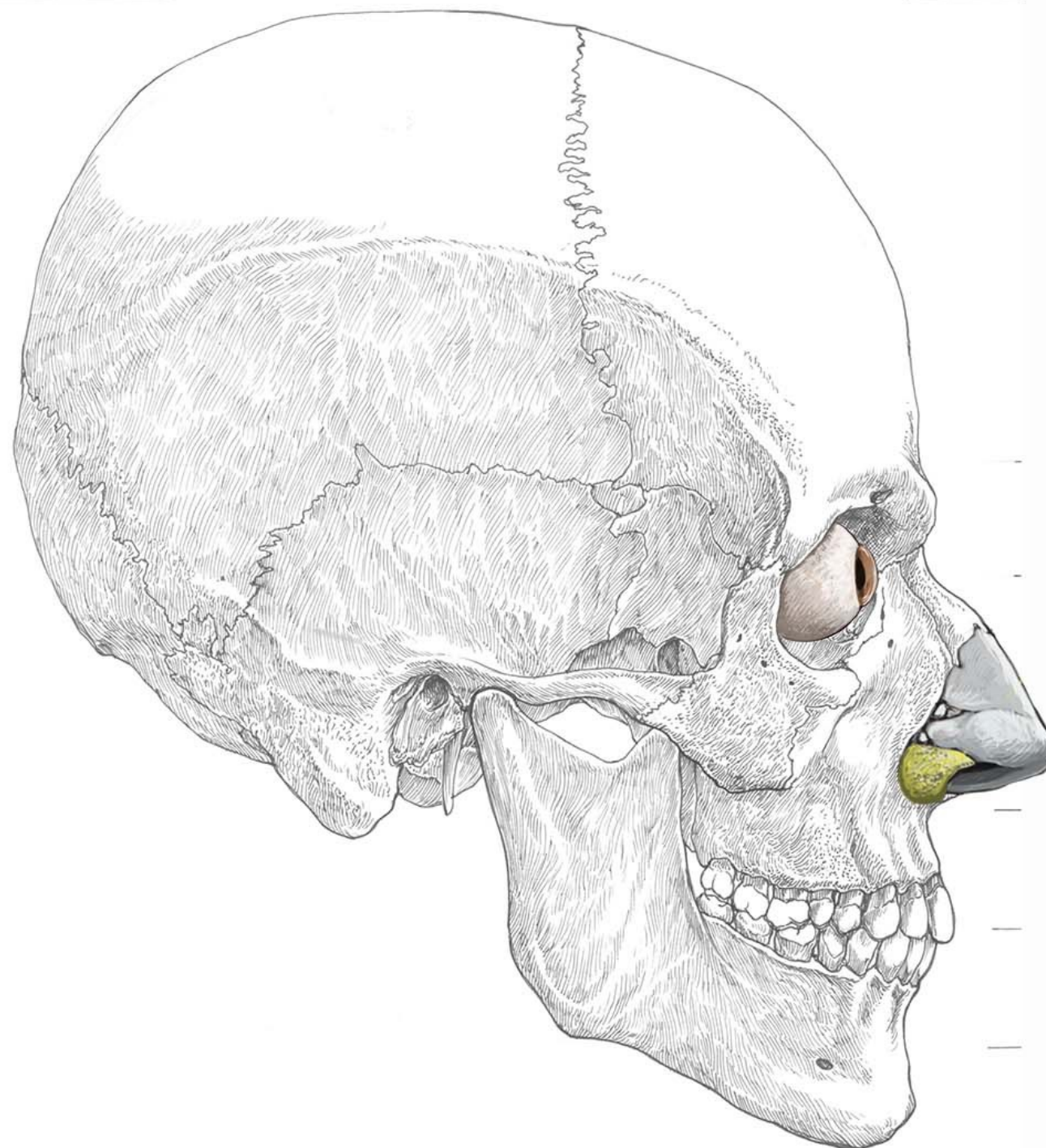

鼻軟骨

90%



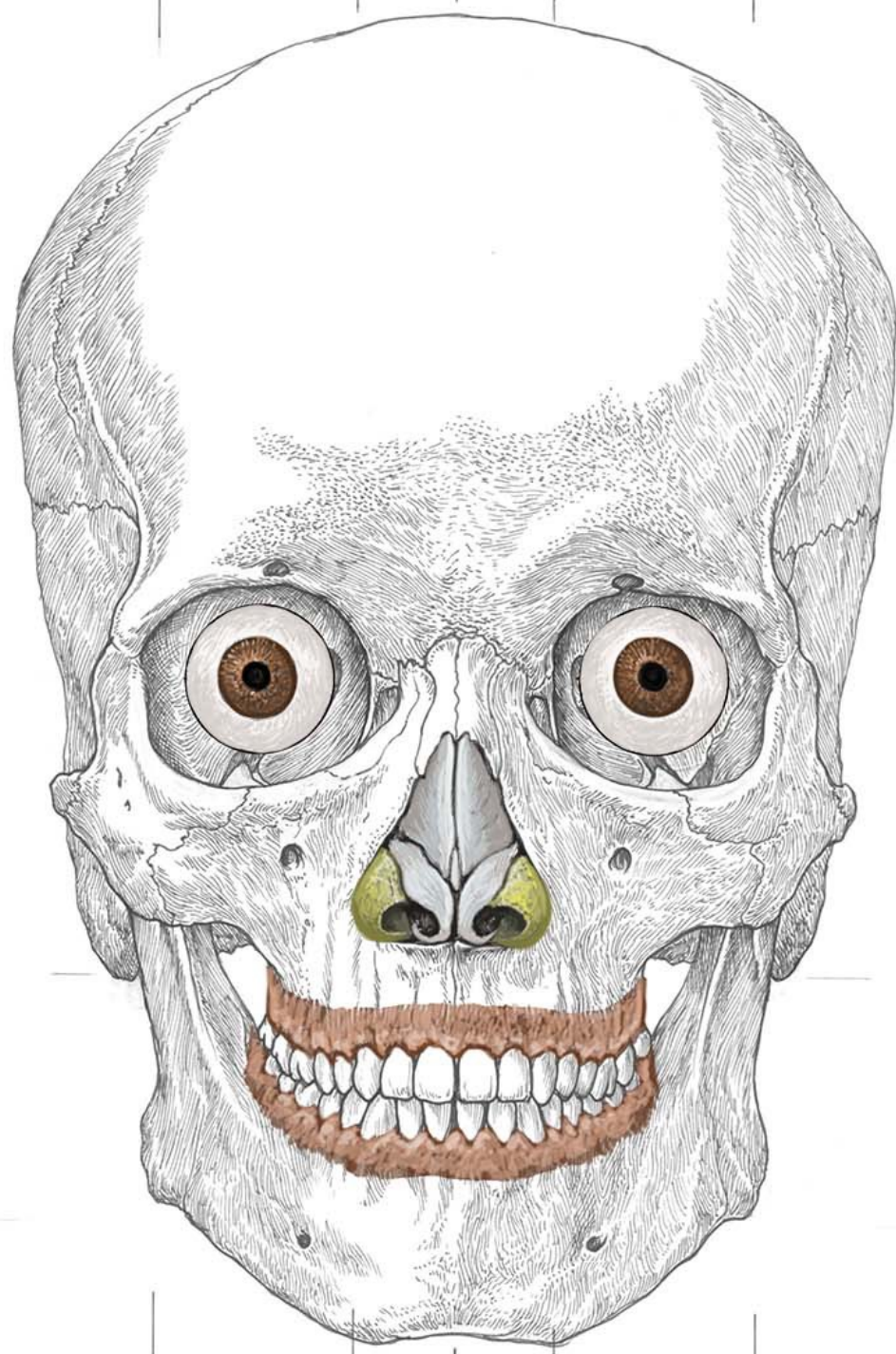

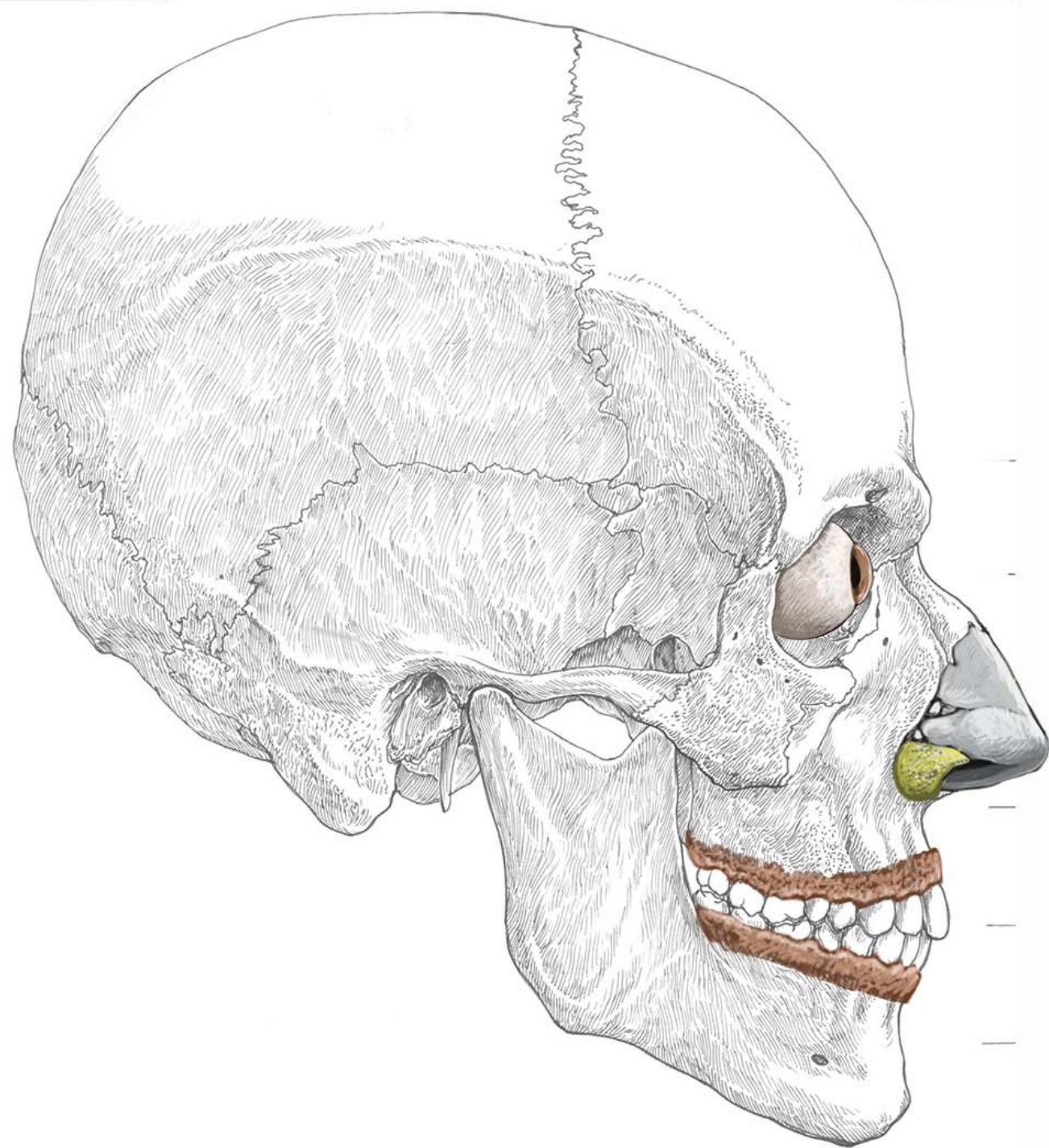

齒莖



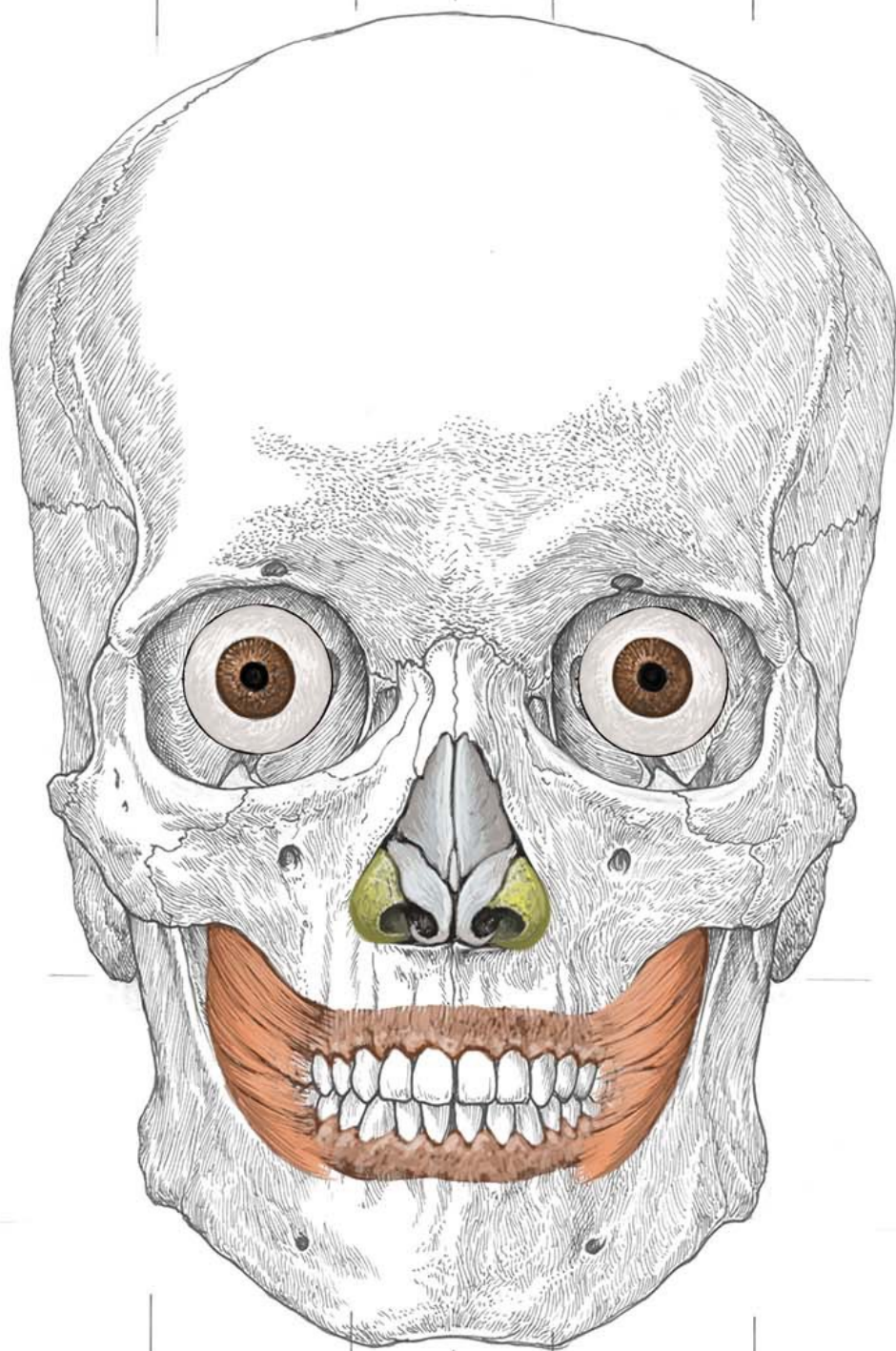

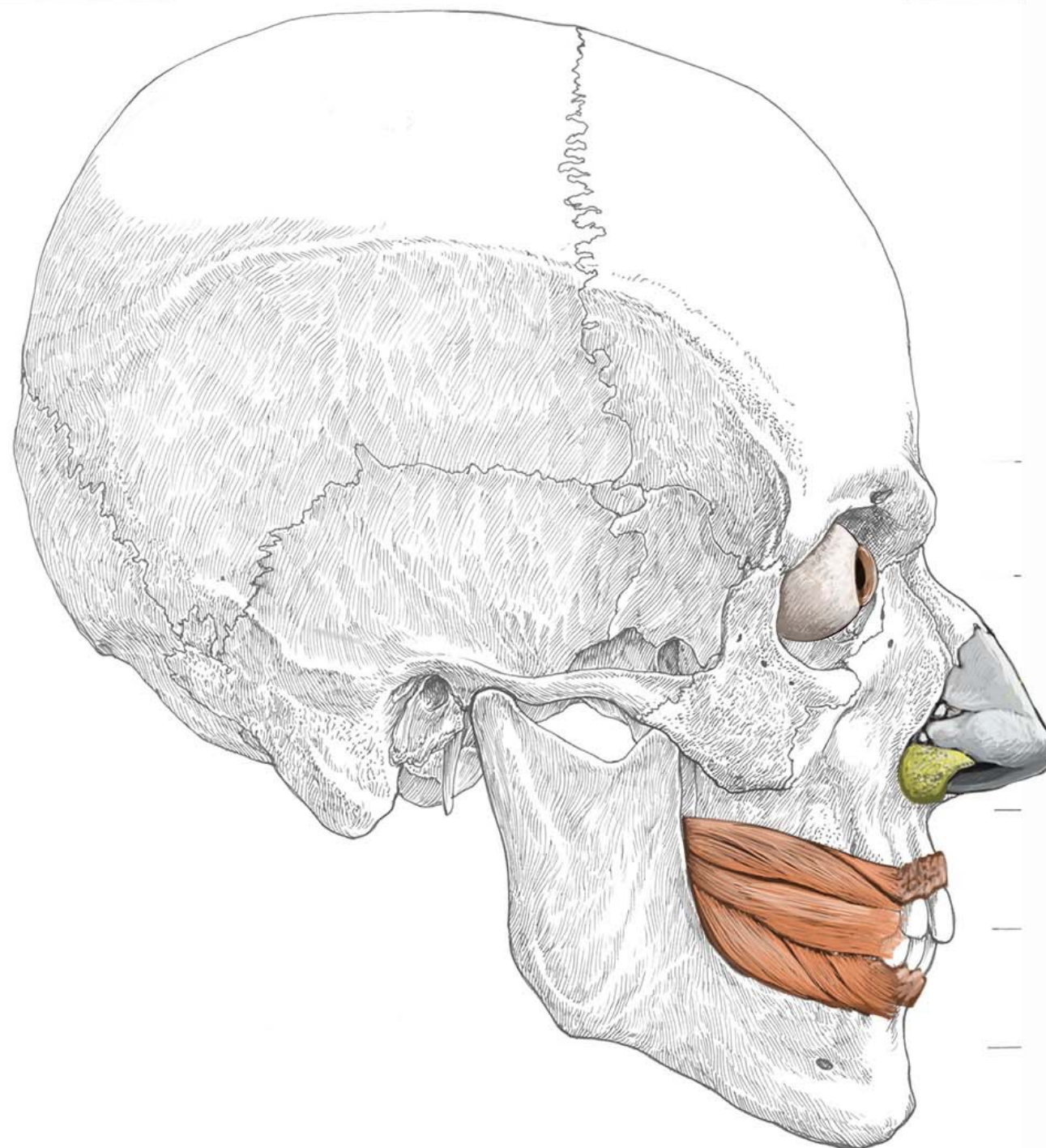

頰筋



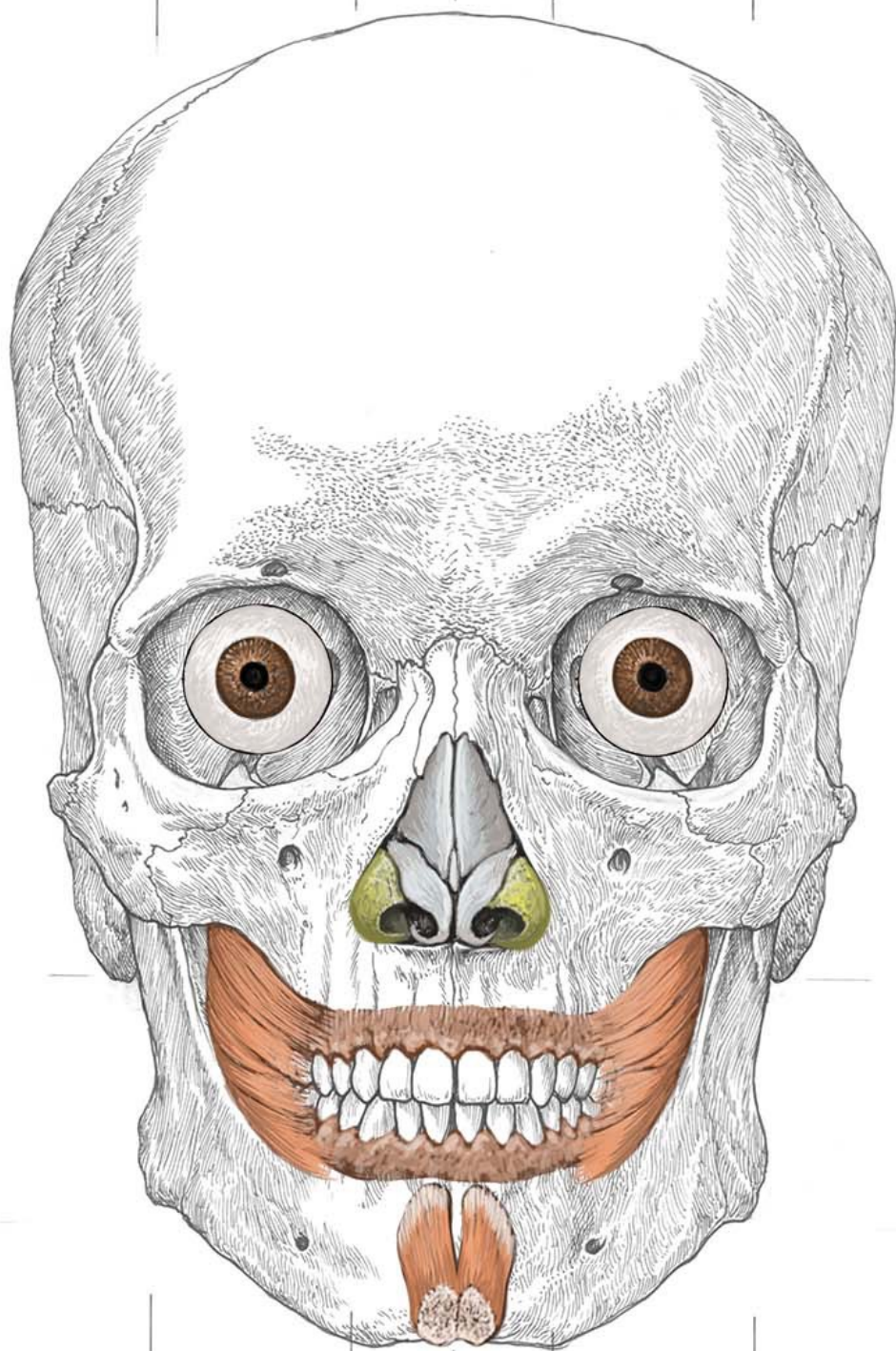

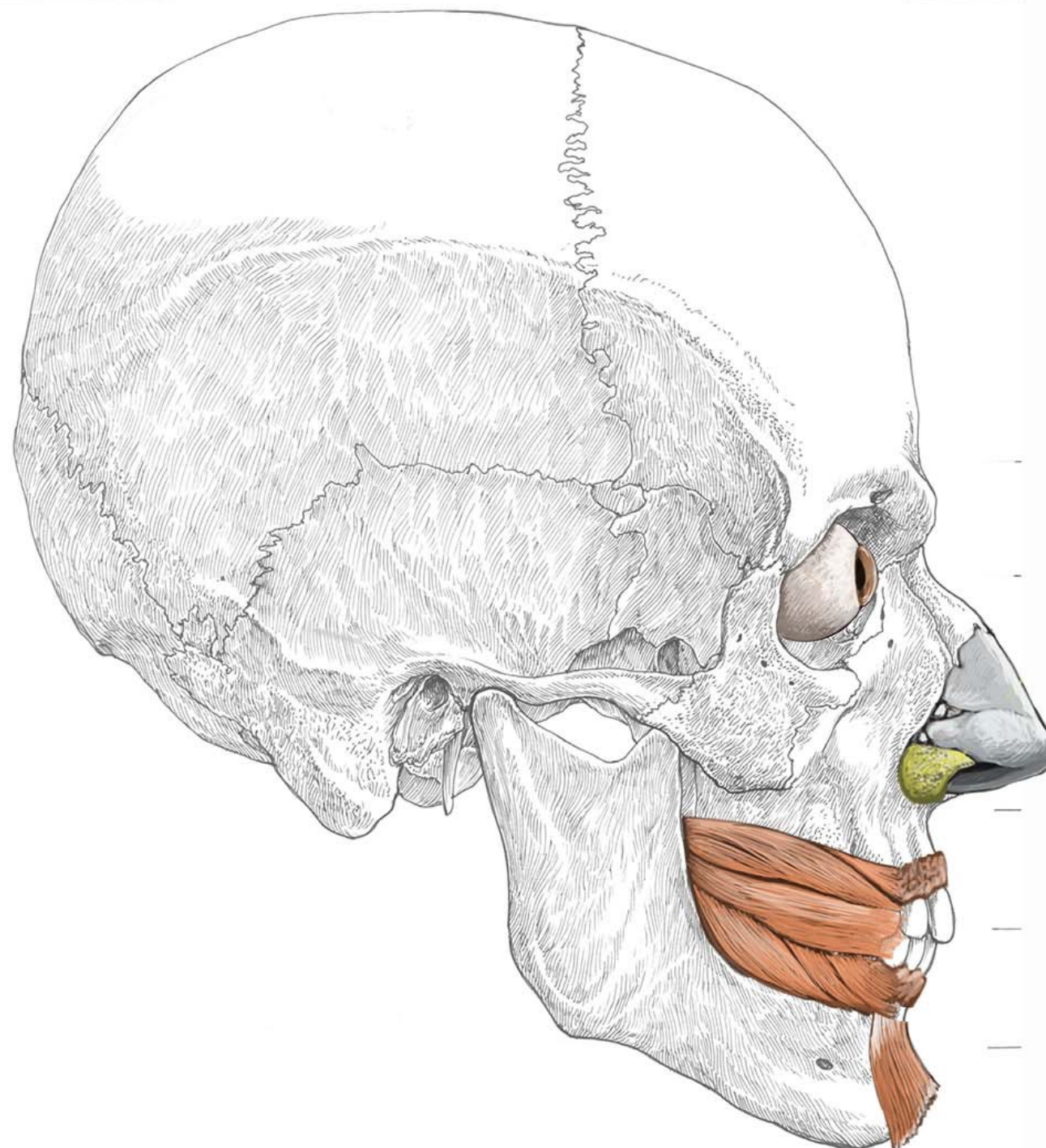

オトガイ筋



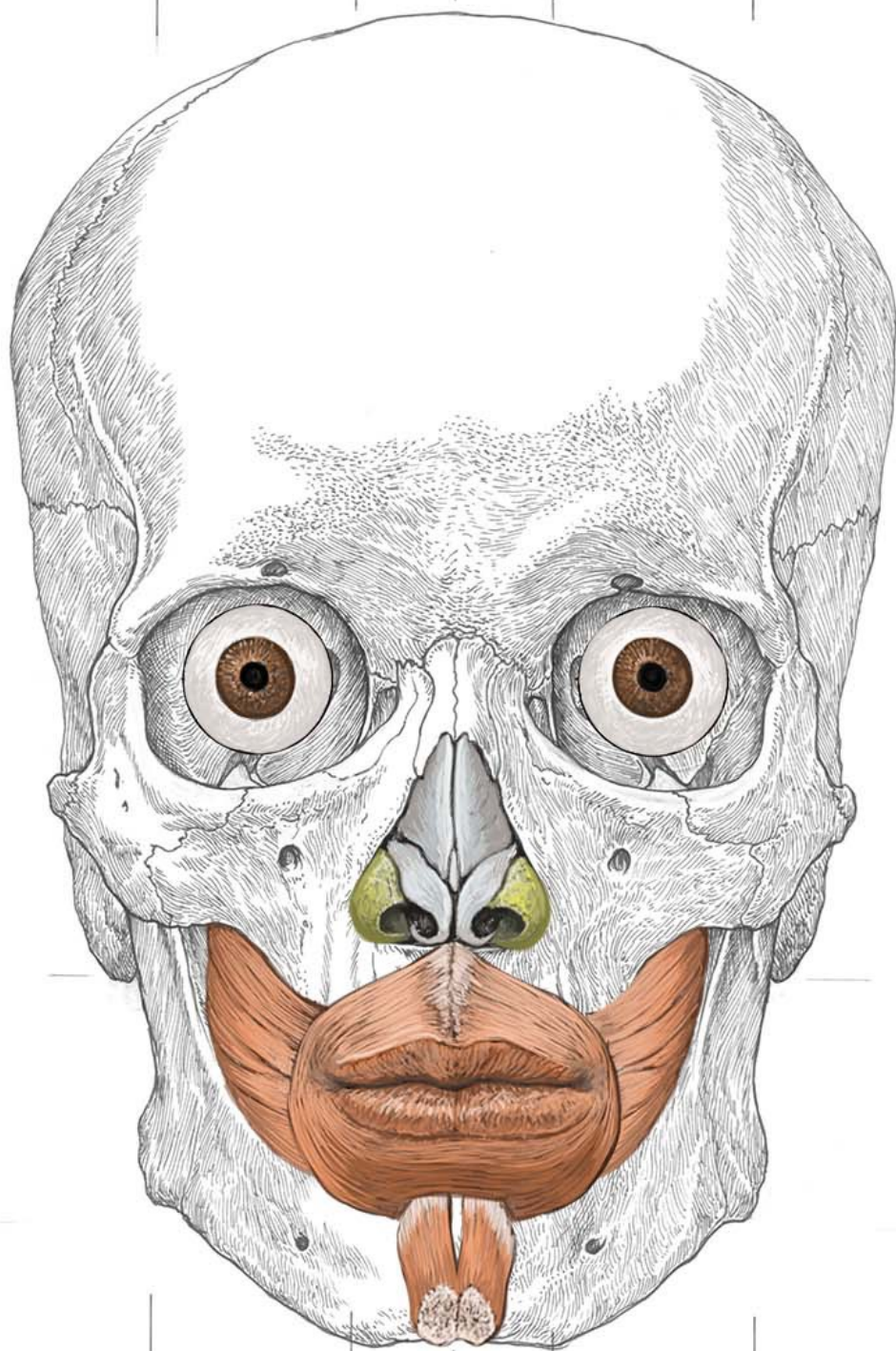

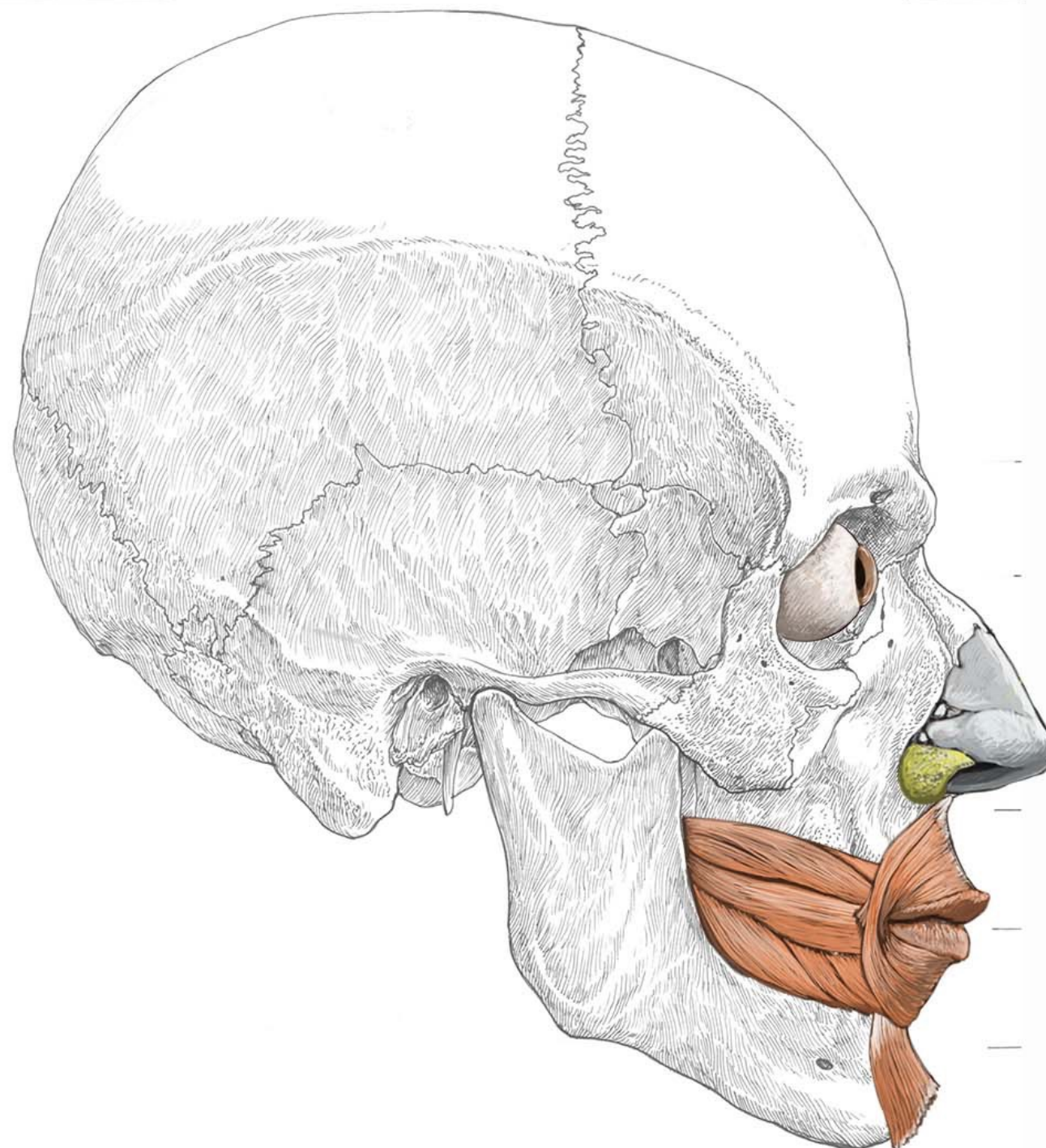

口輪筋

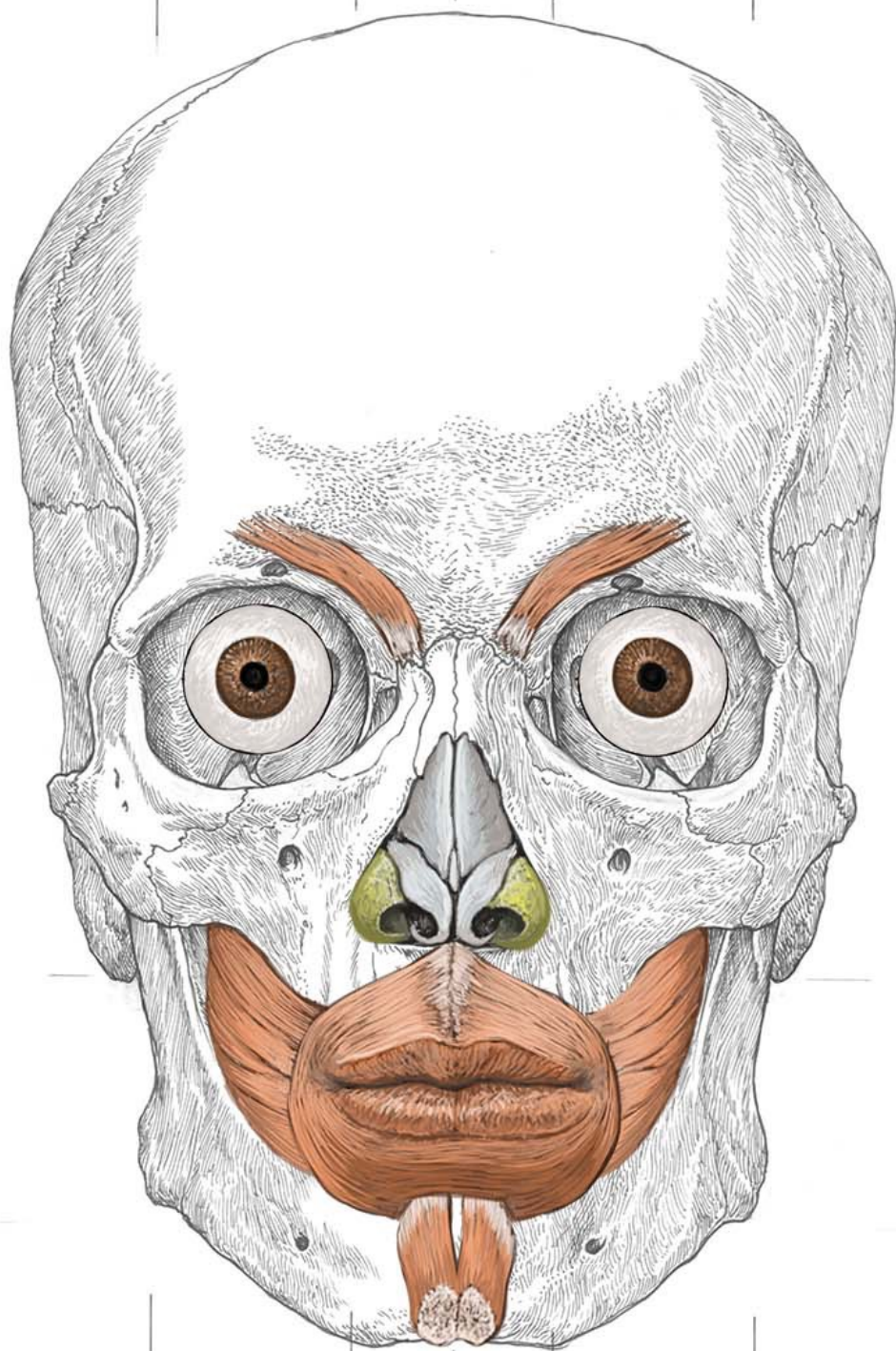

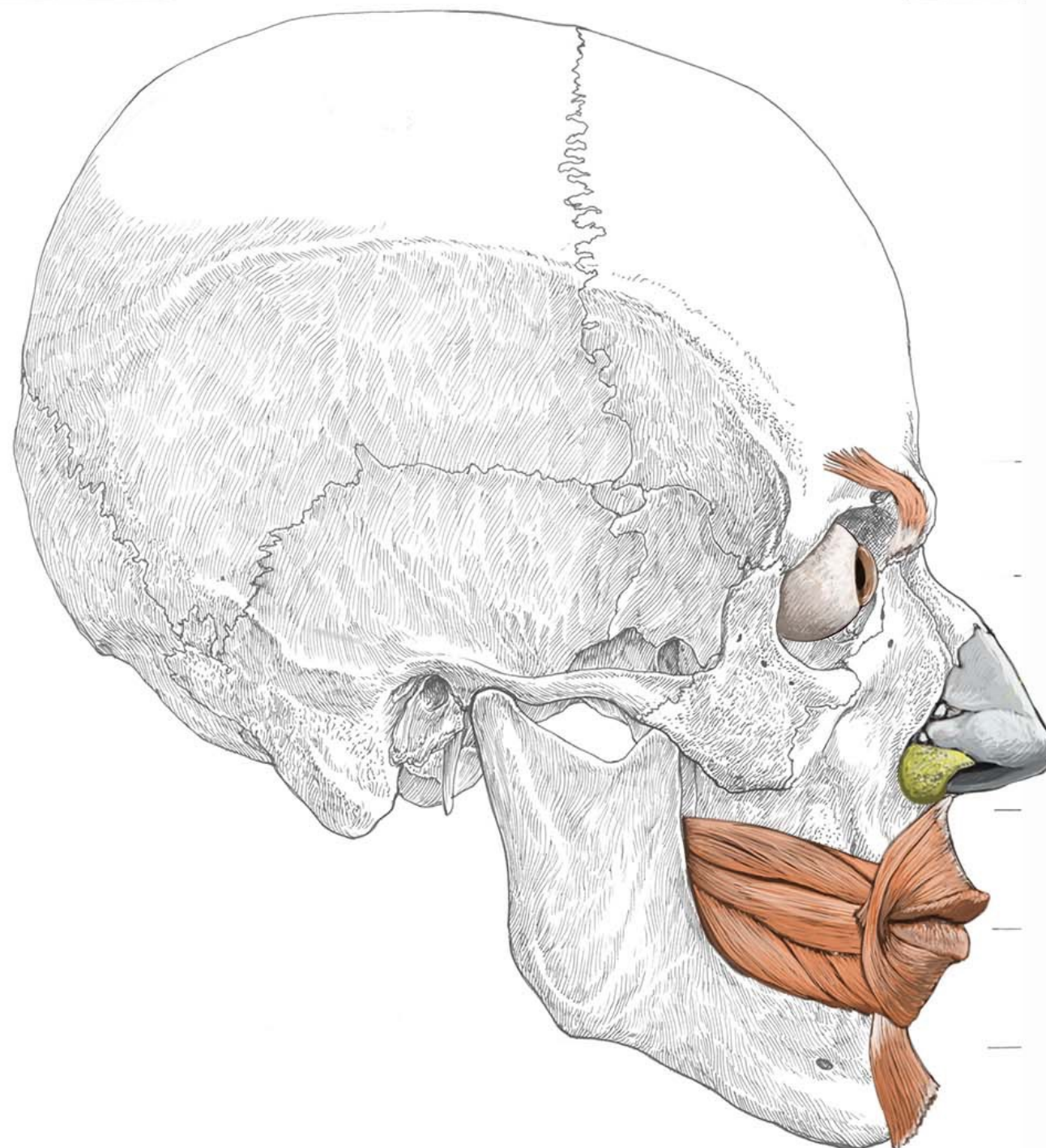

皺眉筋

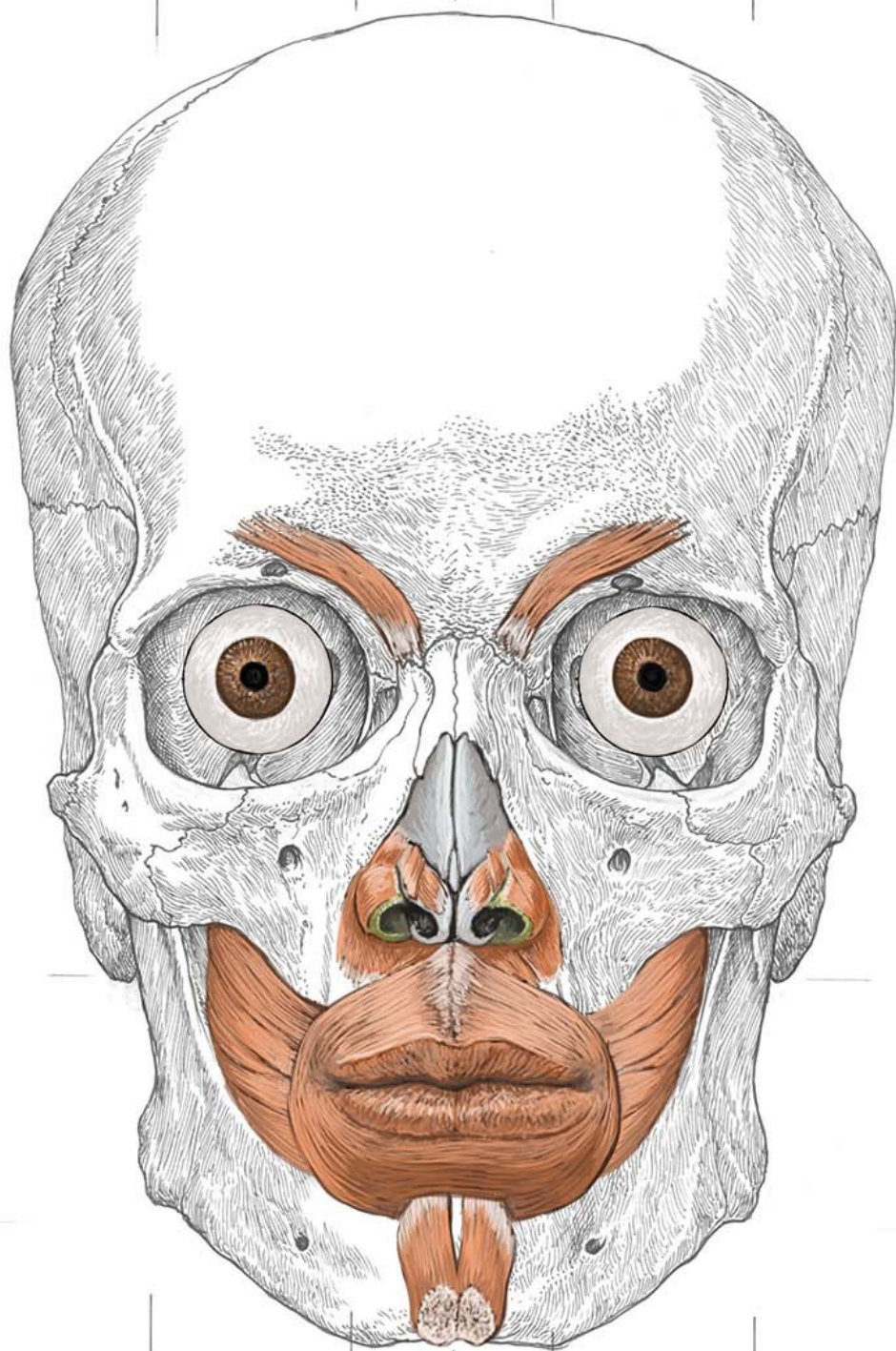

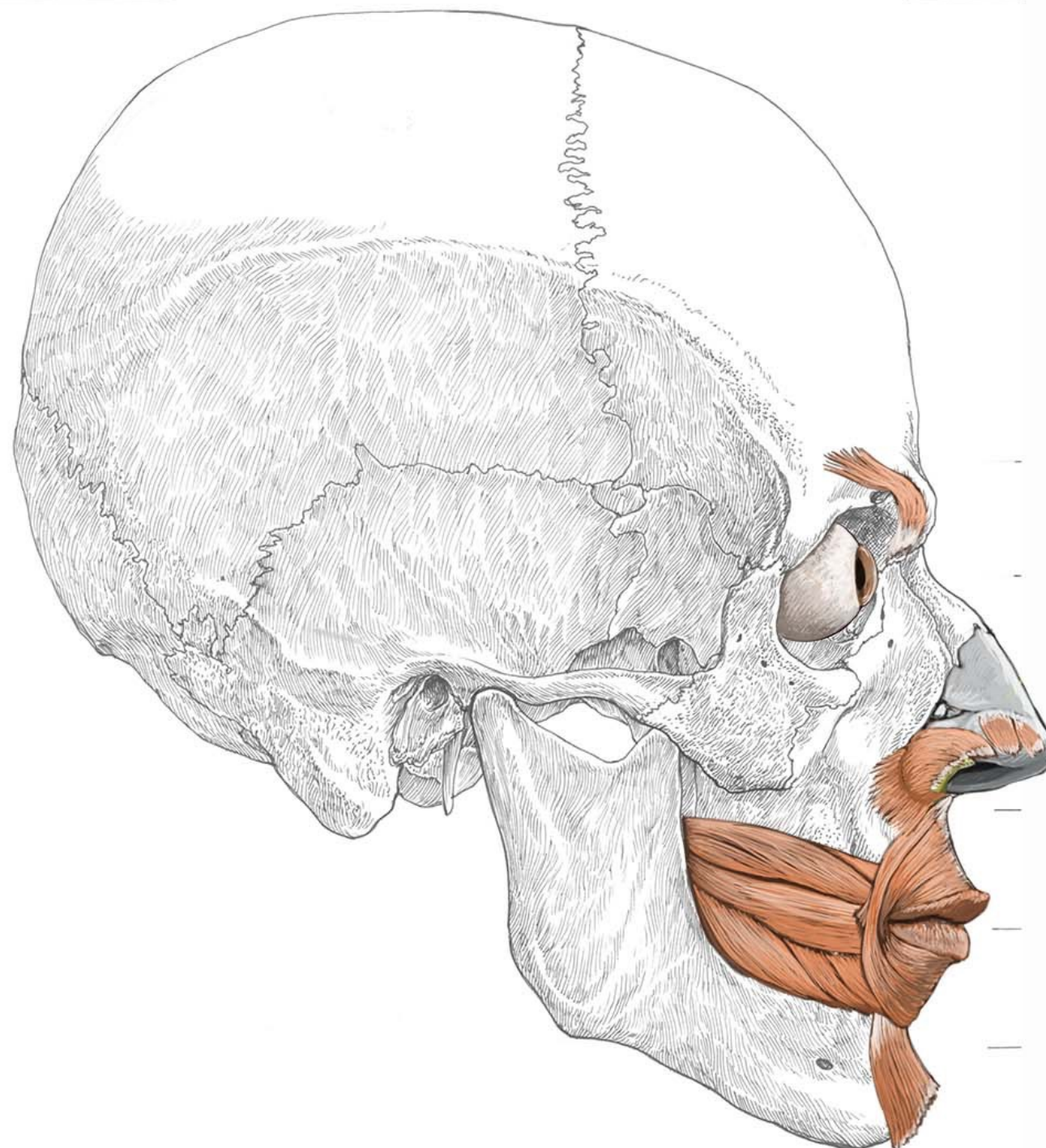

鼻筋（鼻翼部）、鼻孔開大筋肉、小鼻孔圧迫筋

90%



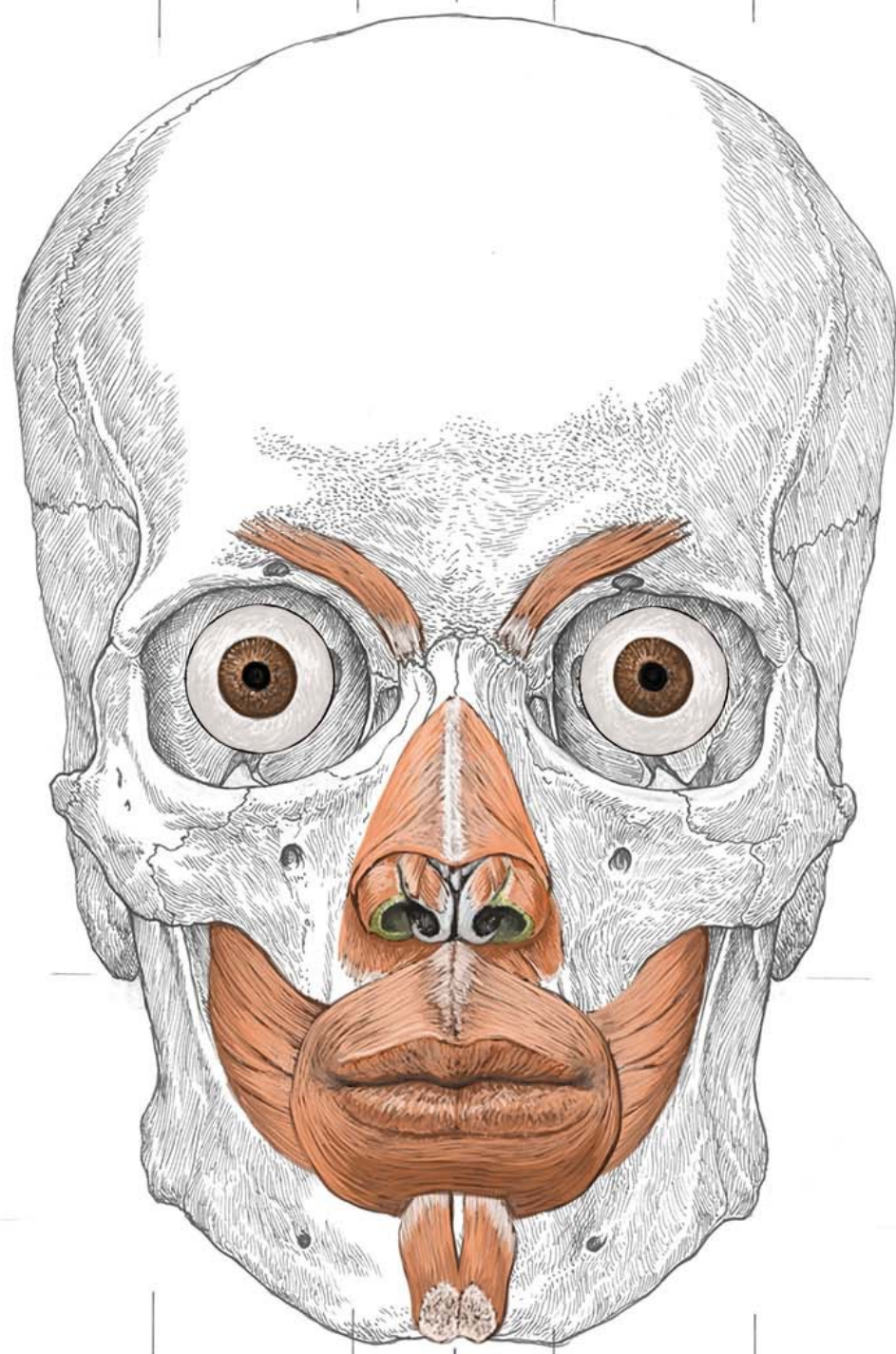

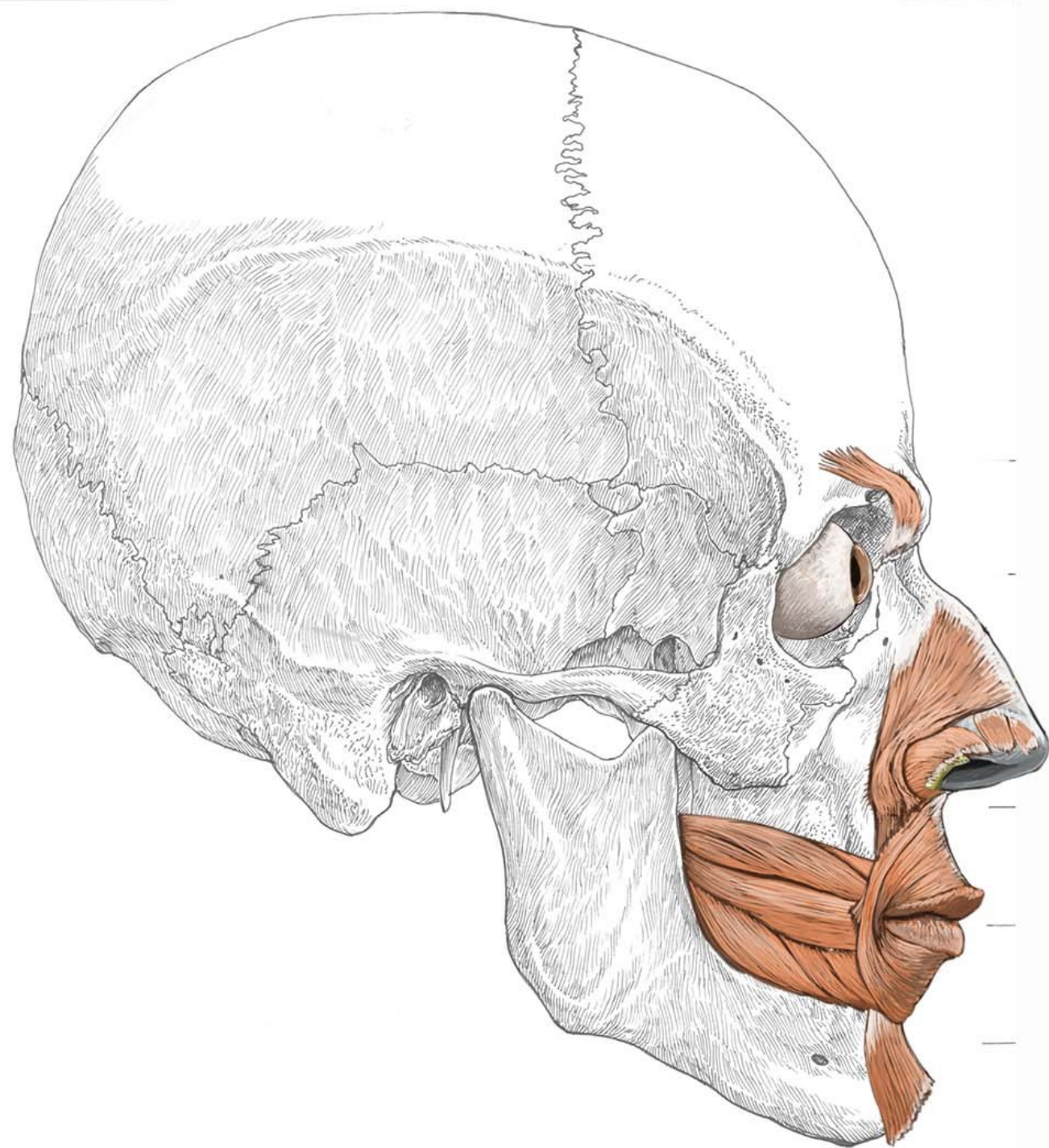

鼻筋



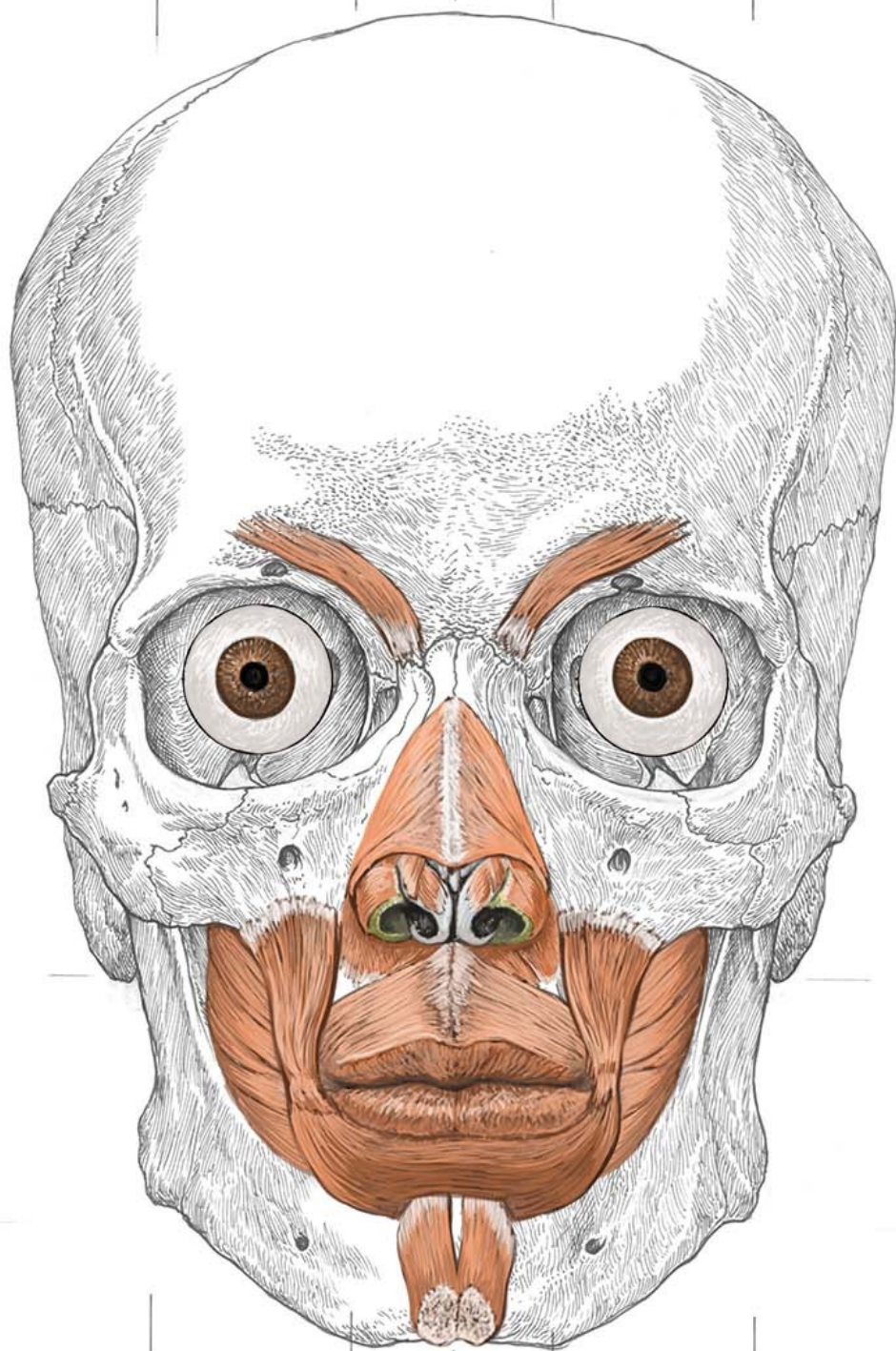

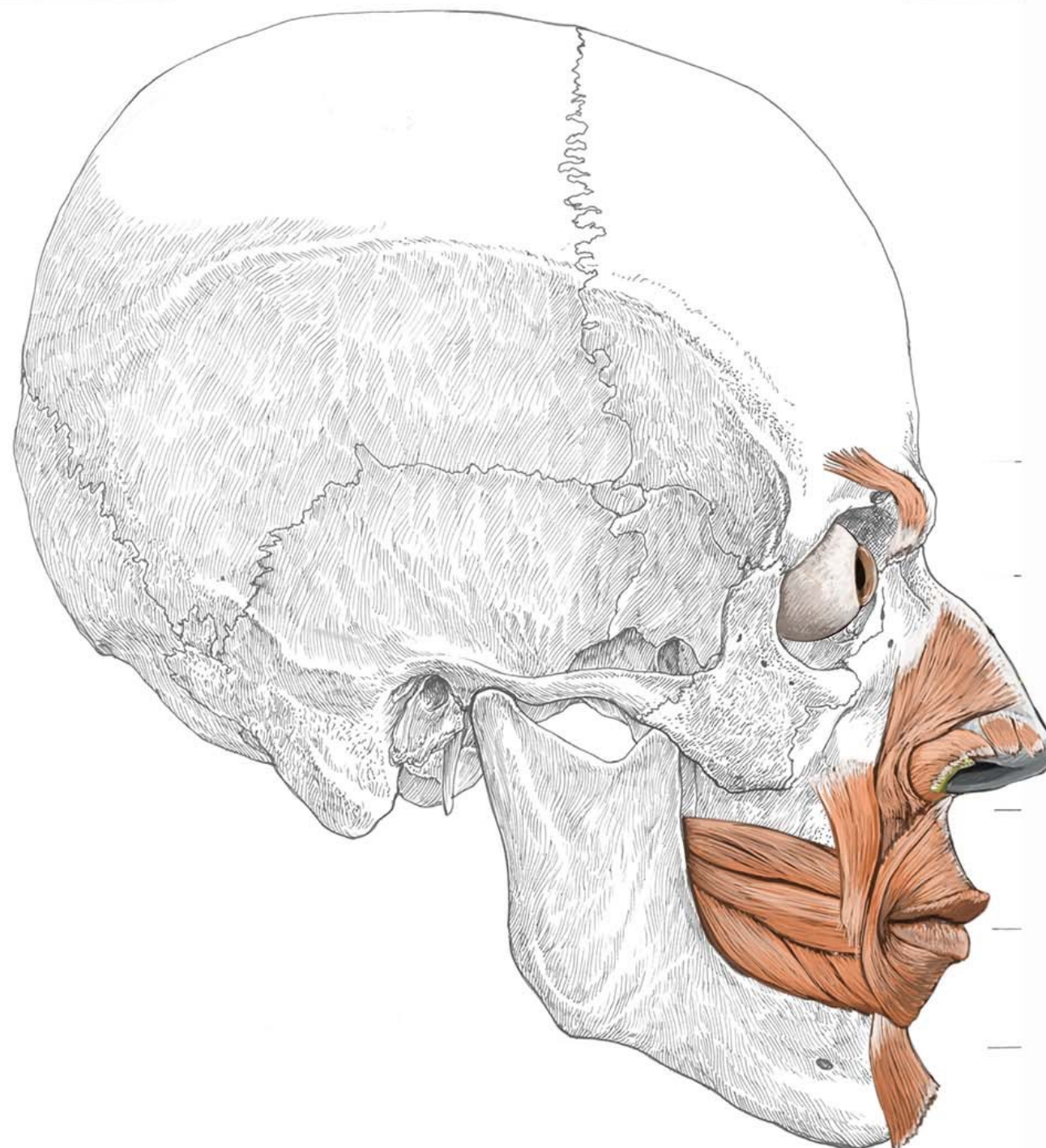

口角挙筋



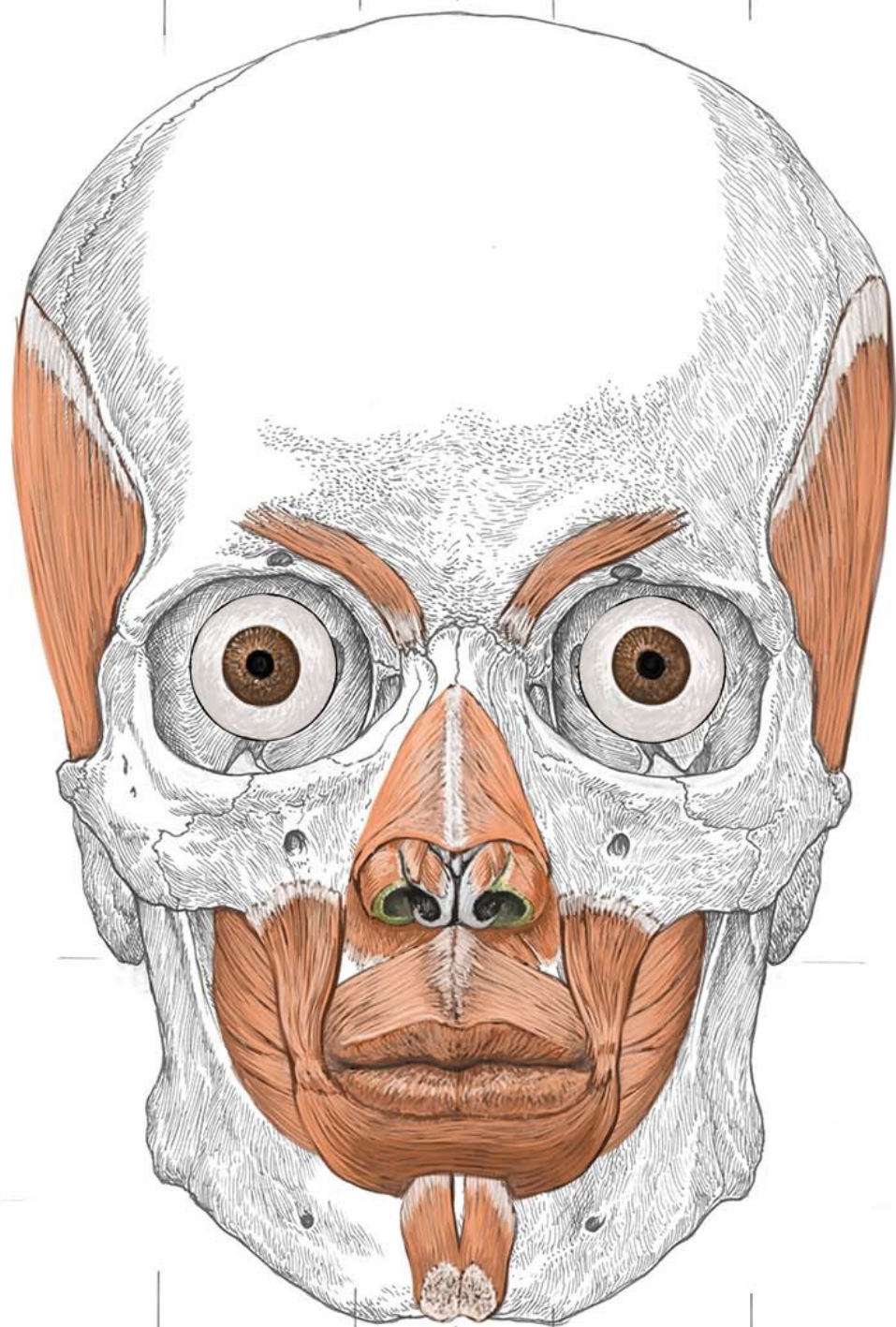

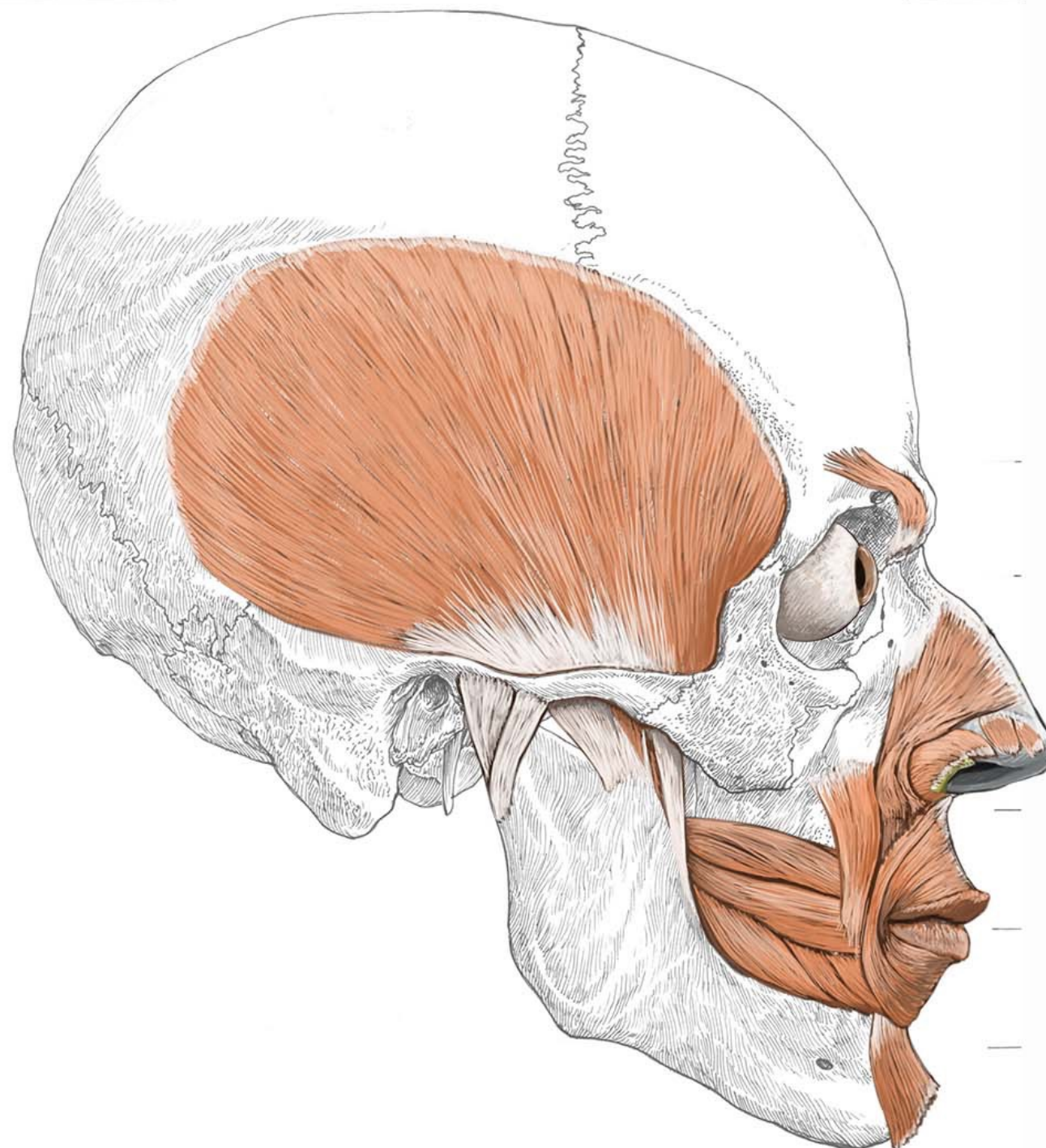

側頭筋



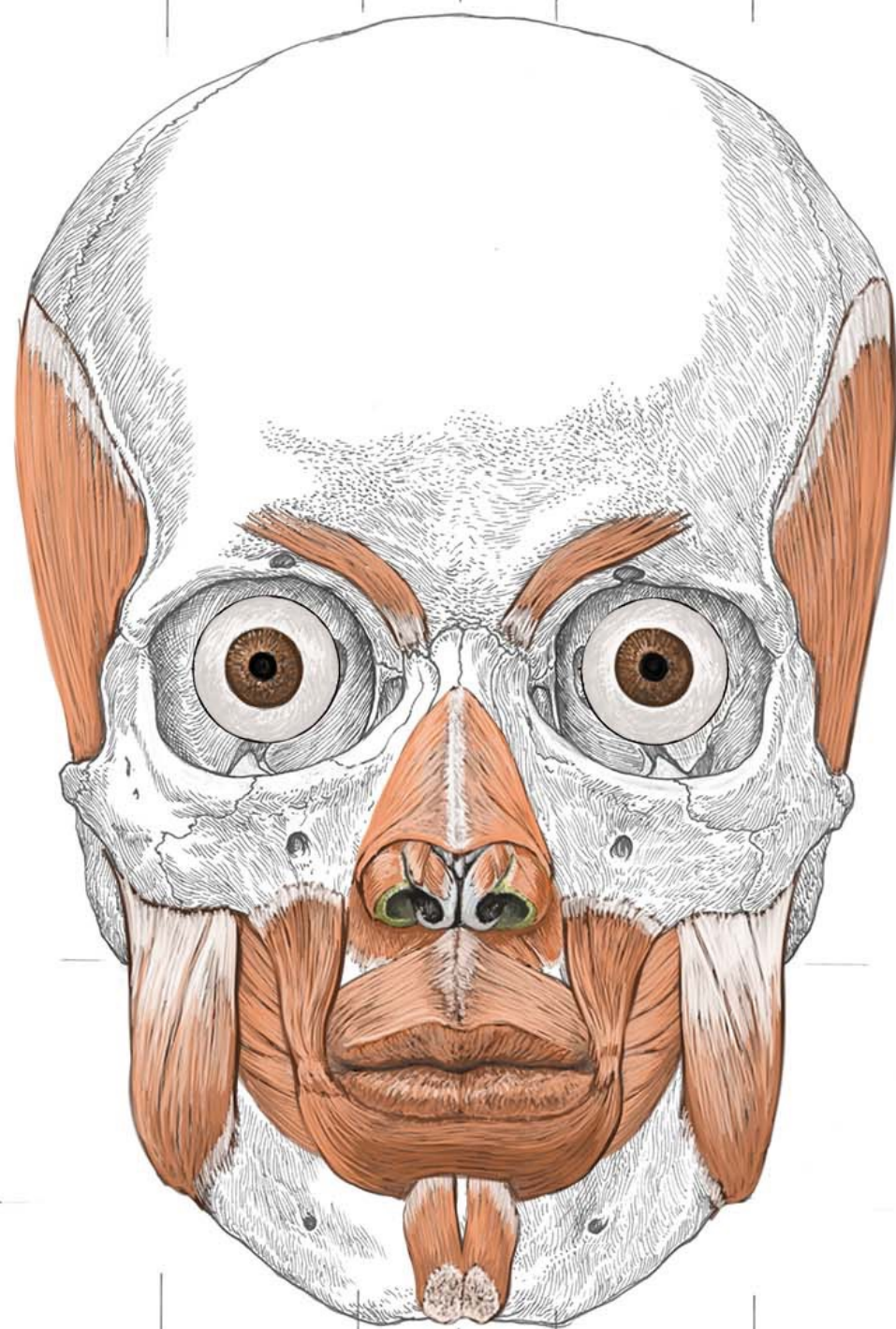

90%



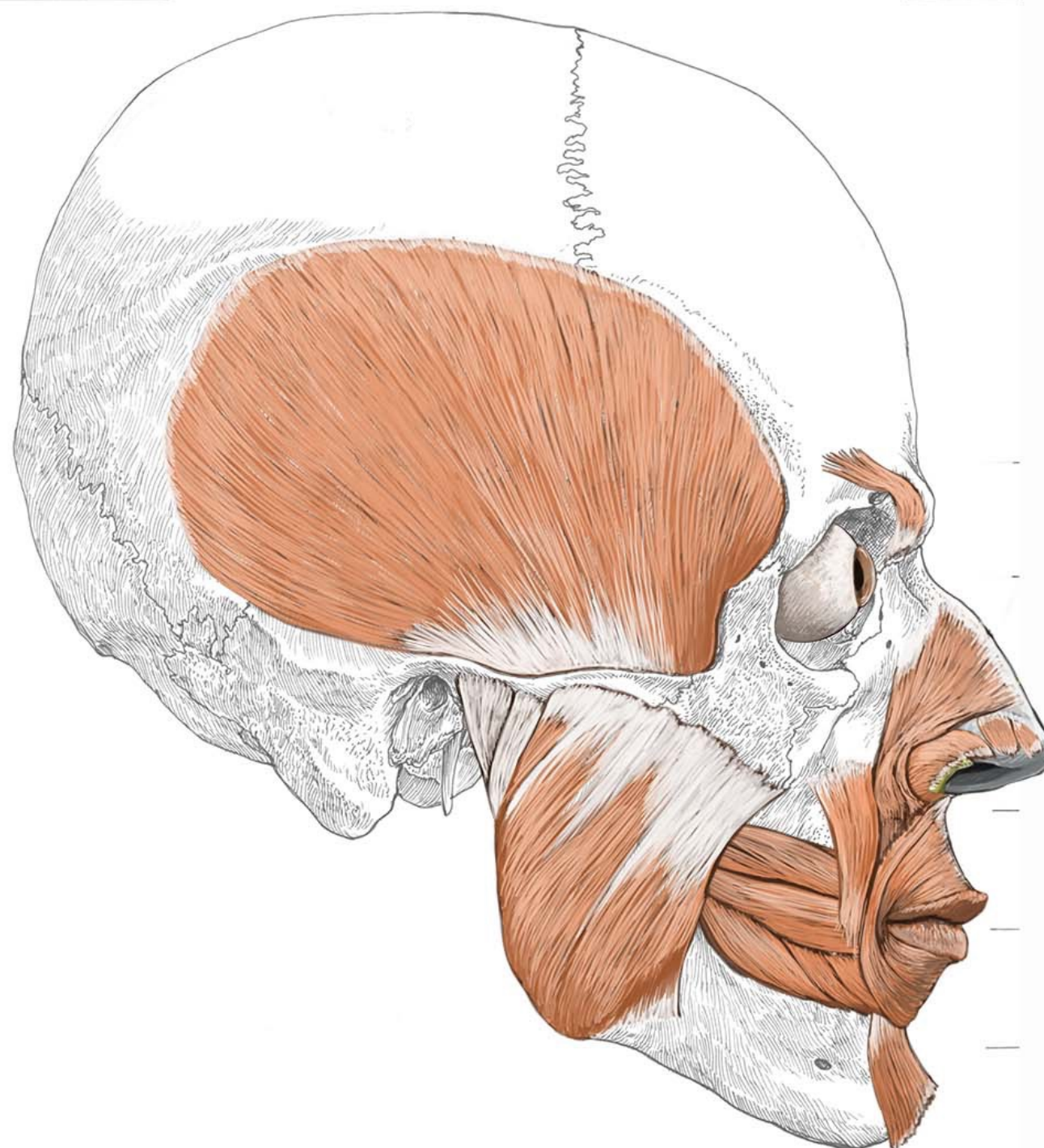

咬筋



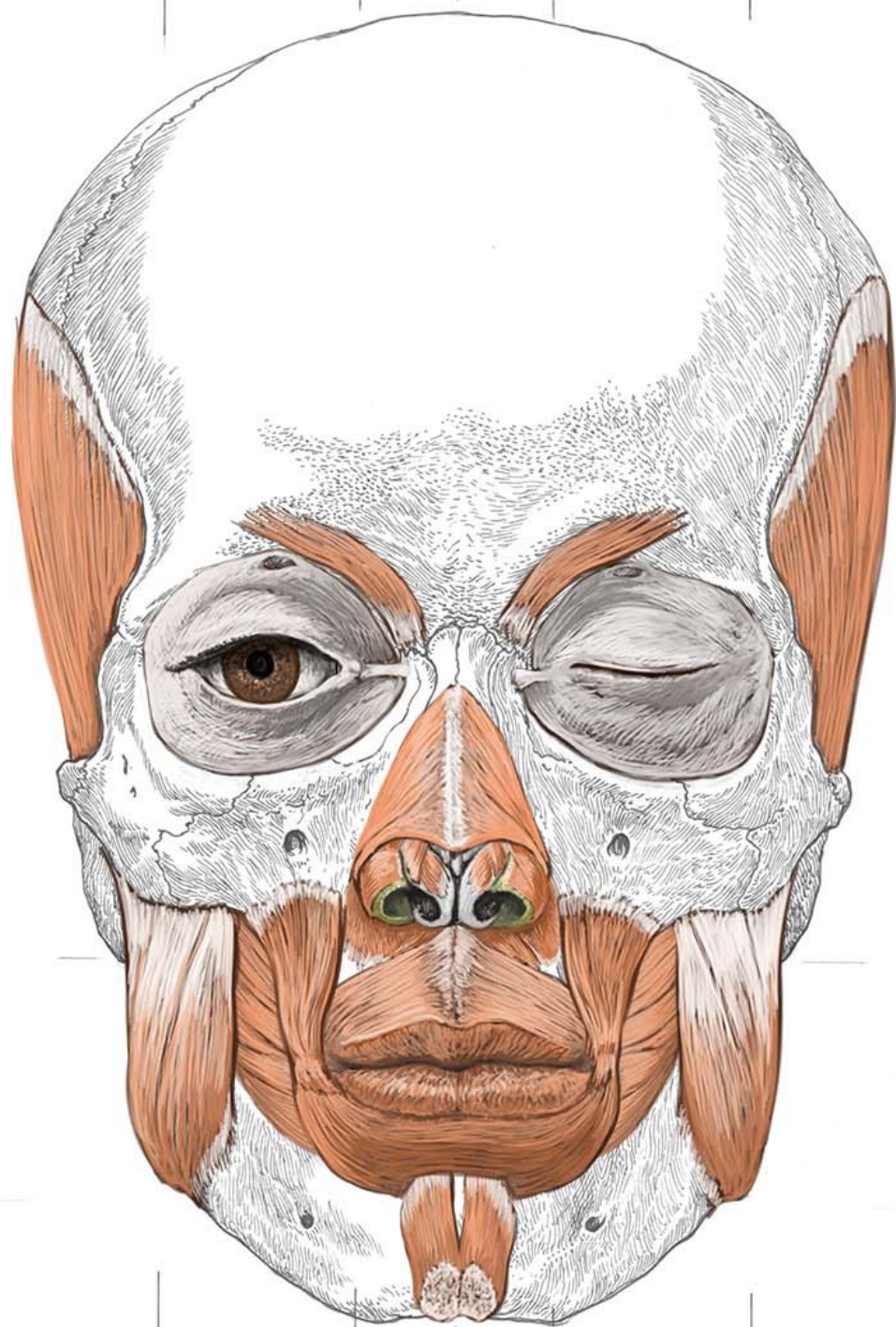

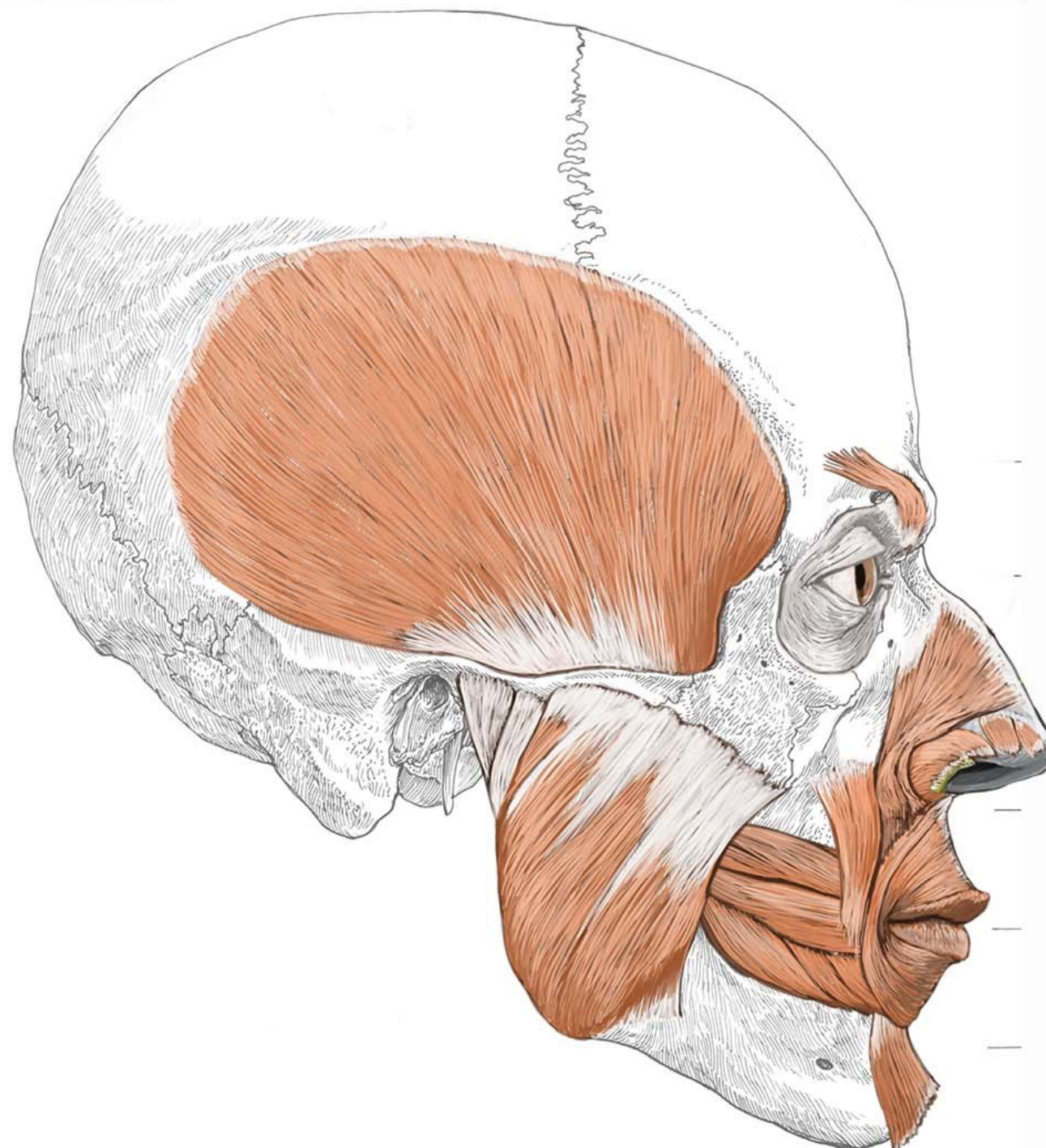

眼窩隔膜



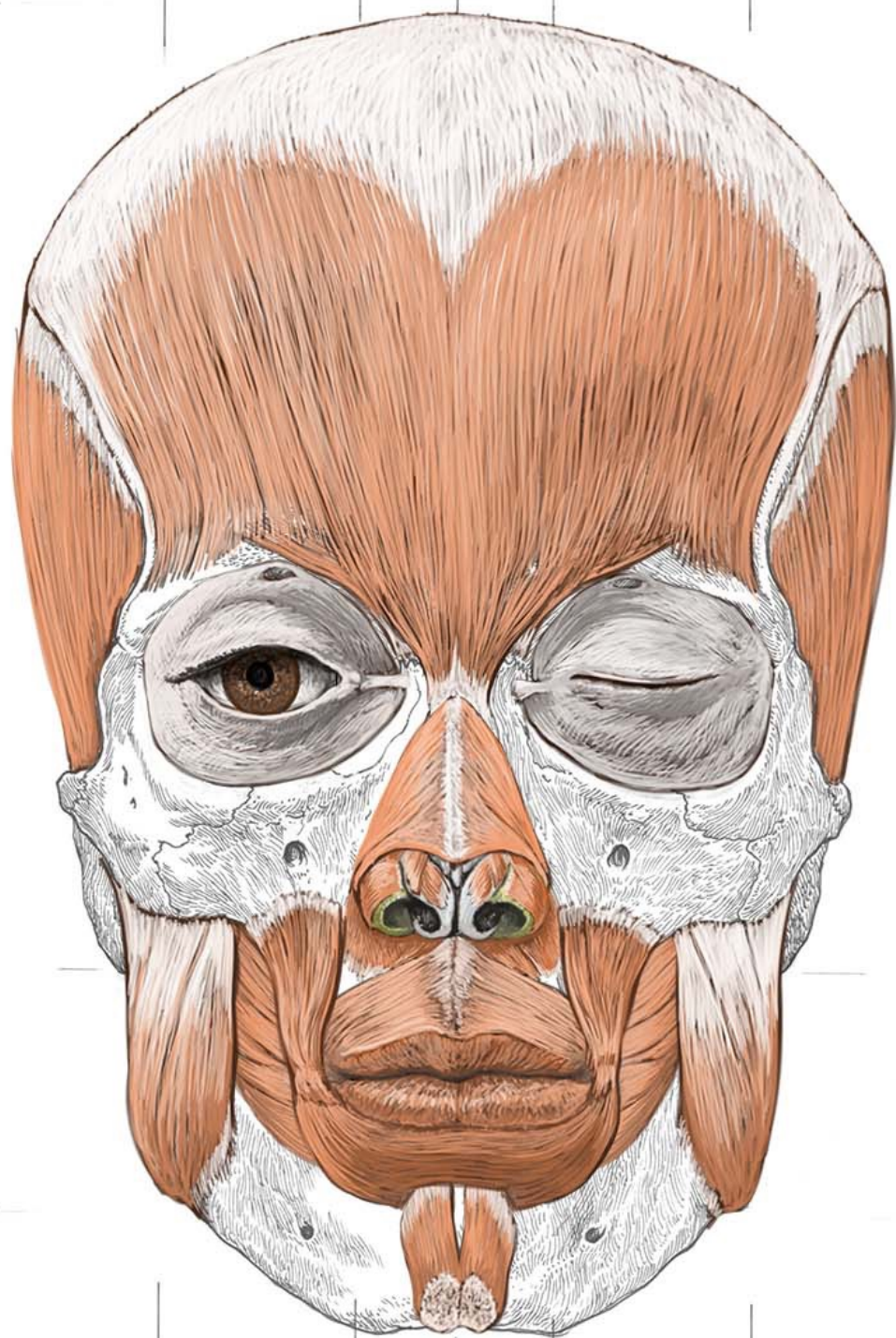

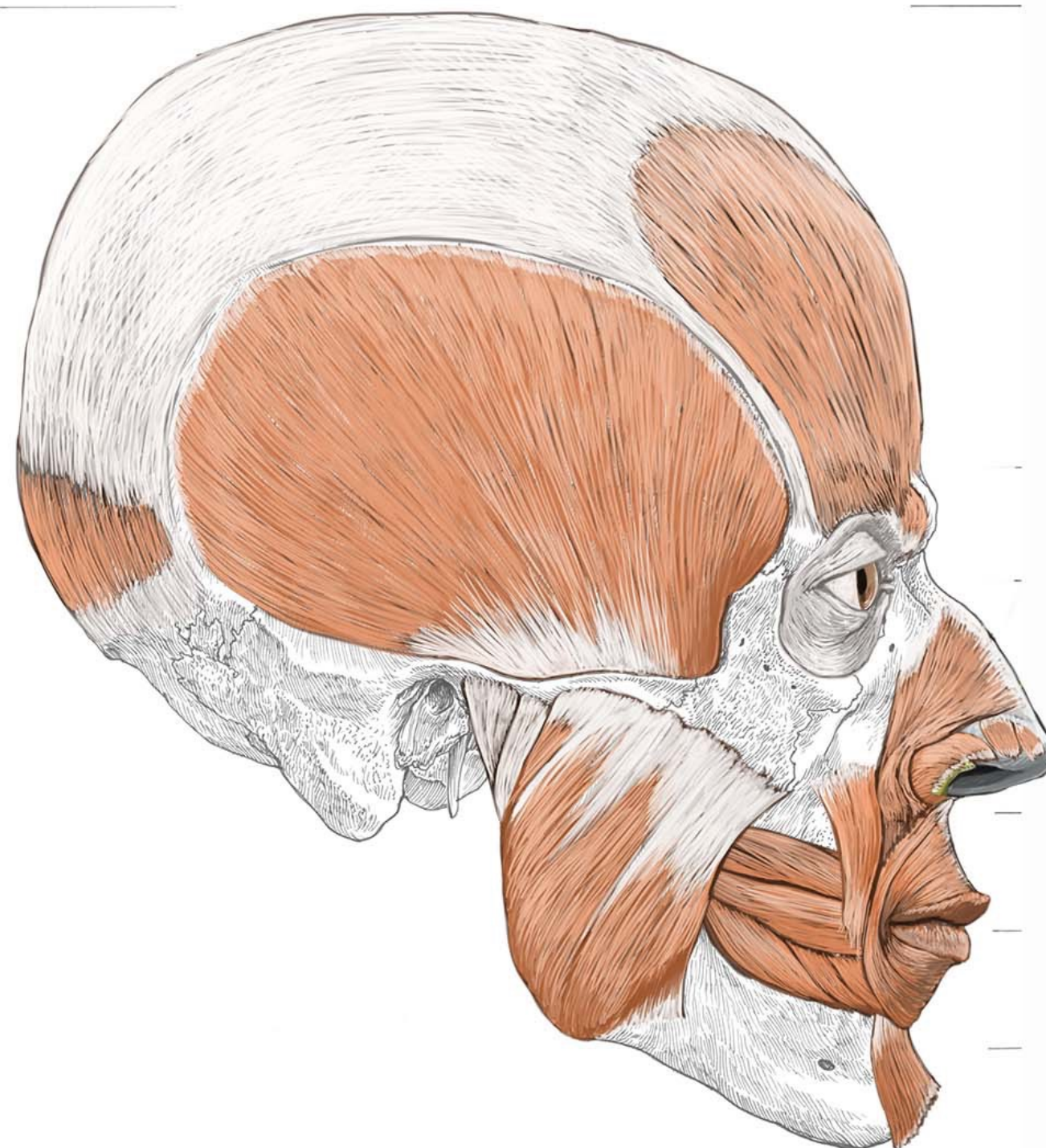

前頭筋



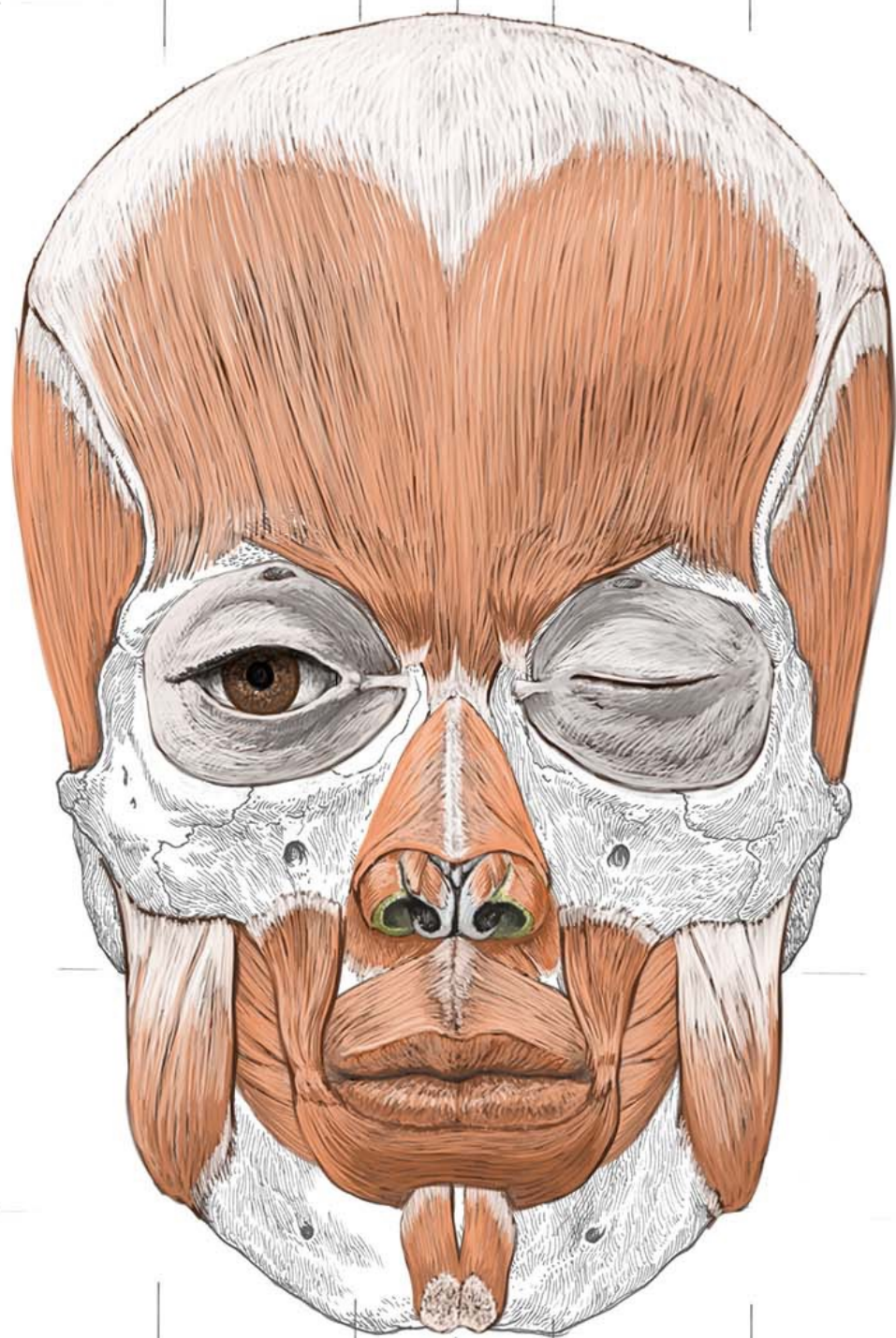

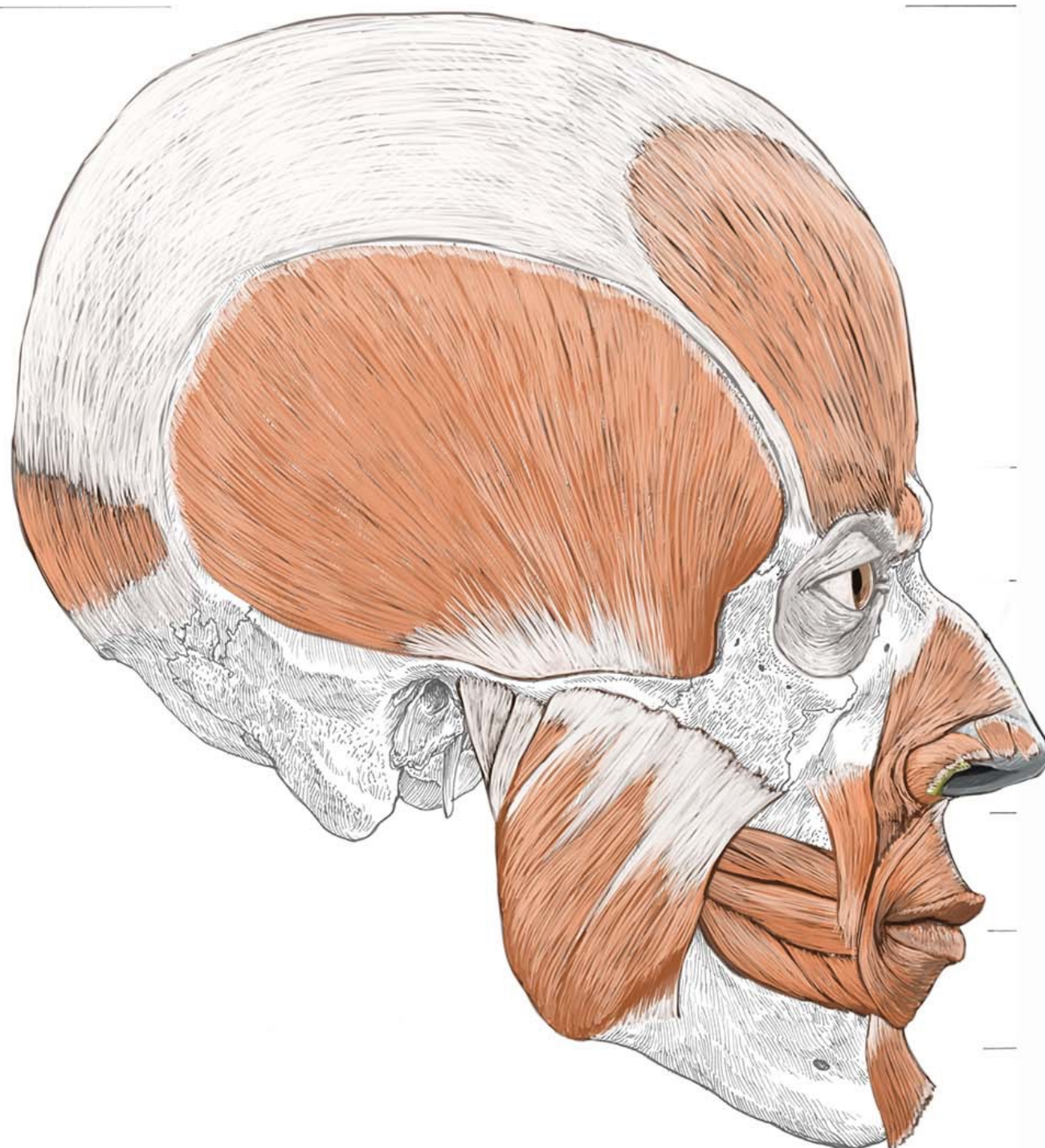

眉毛下制筋



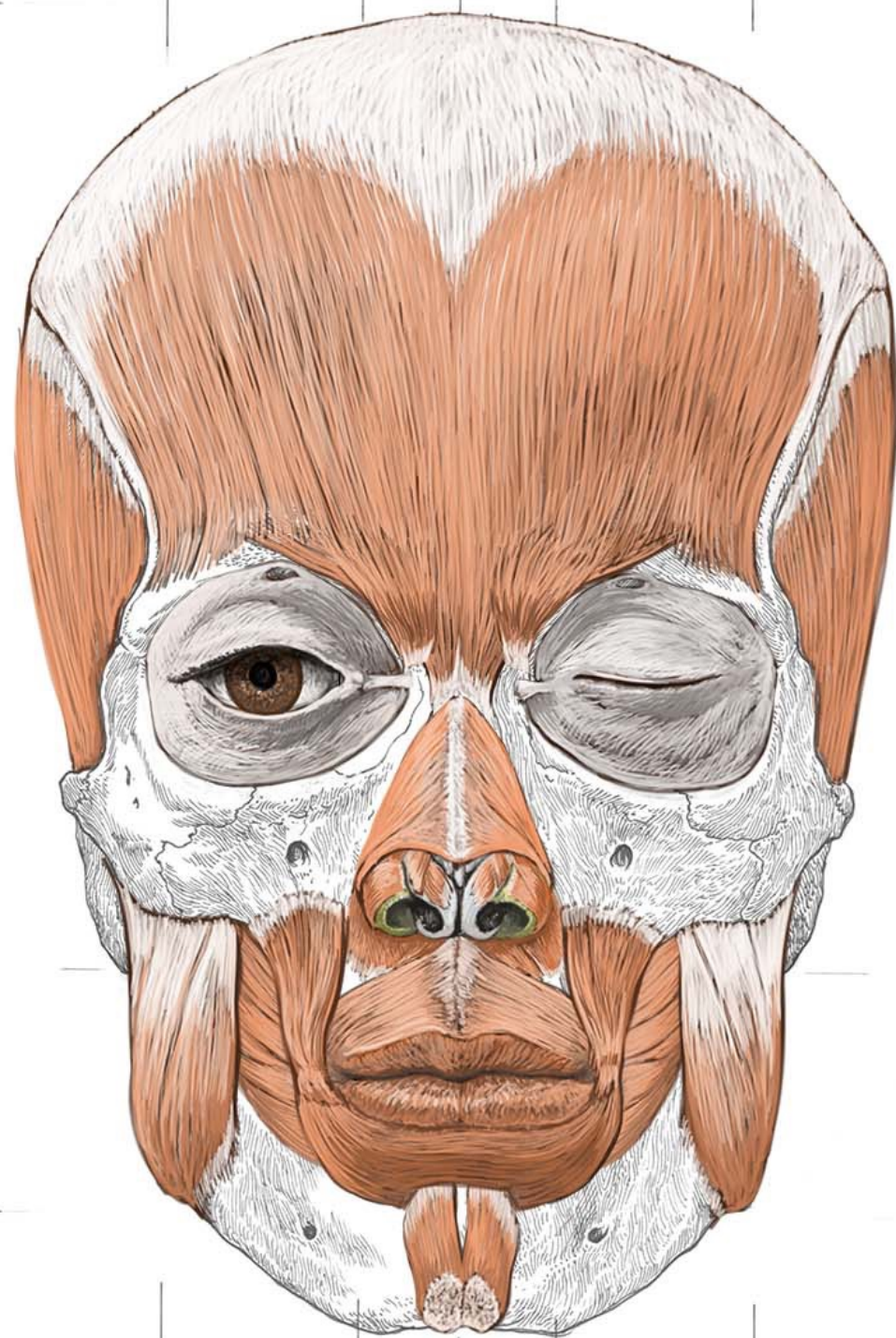

90%



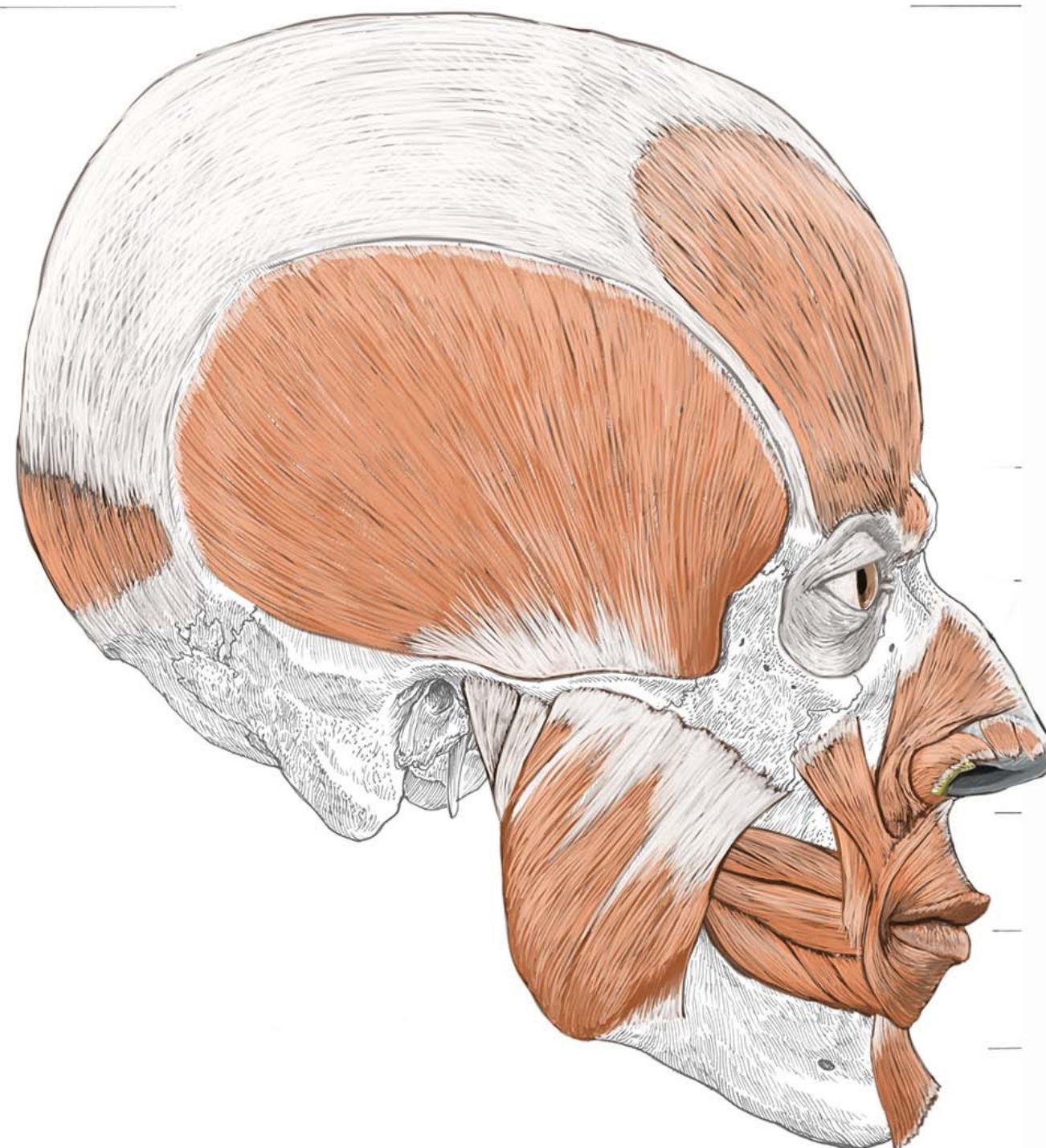

上唇挙筋



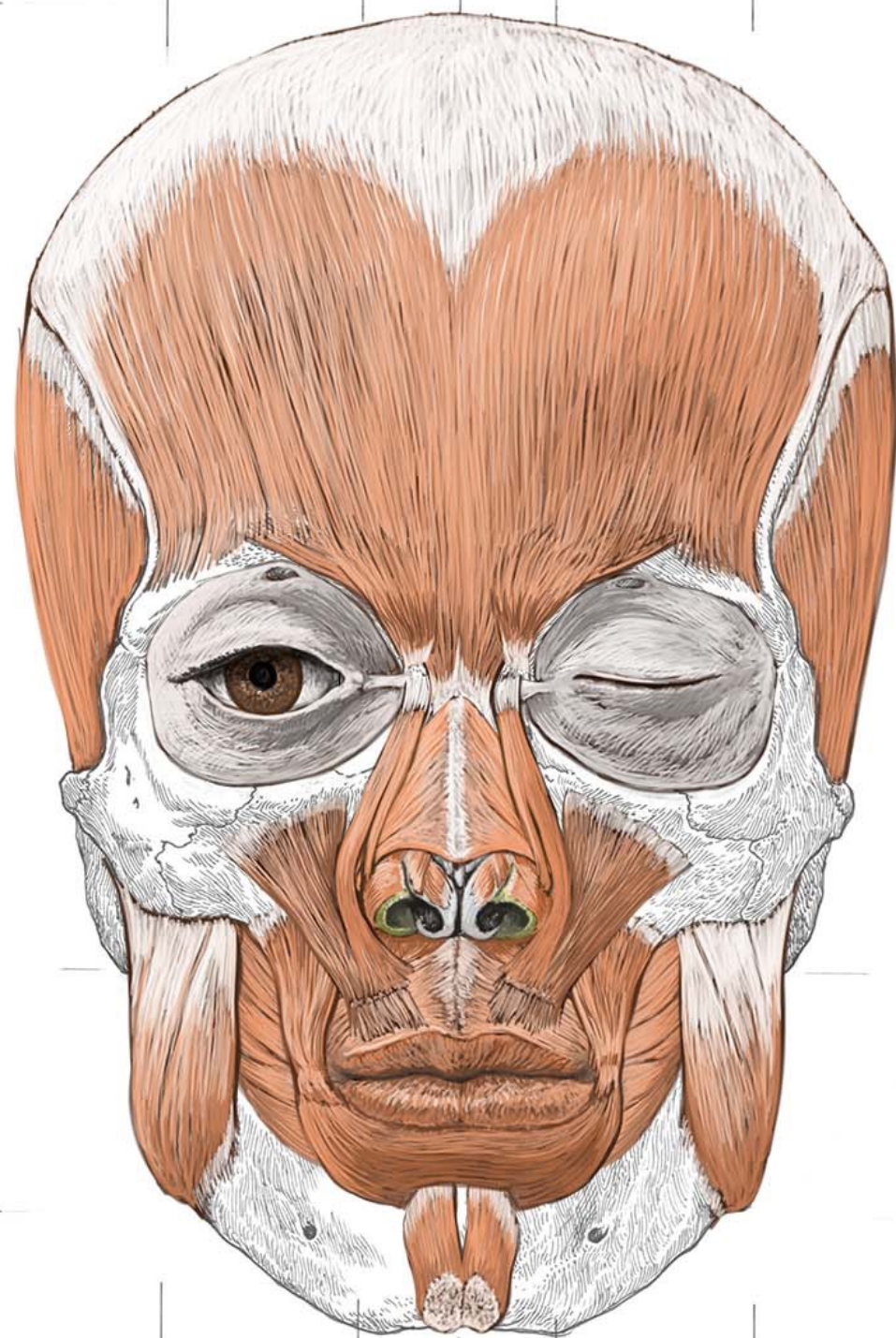

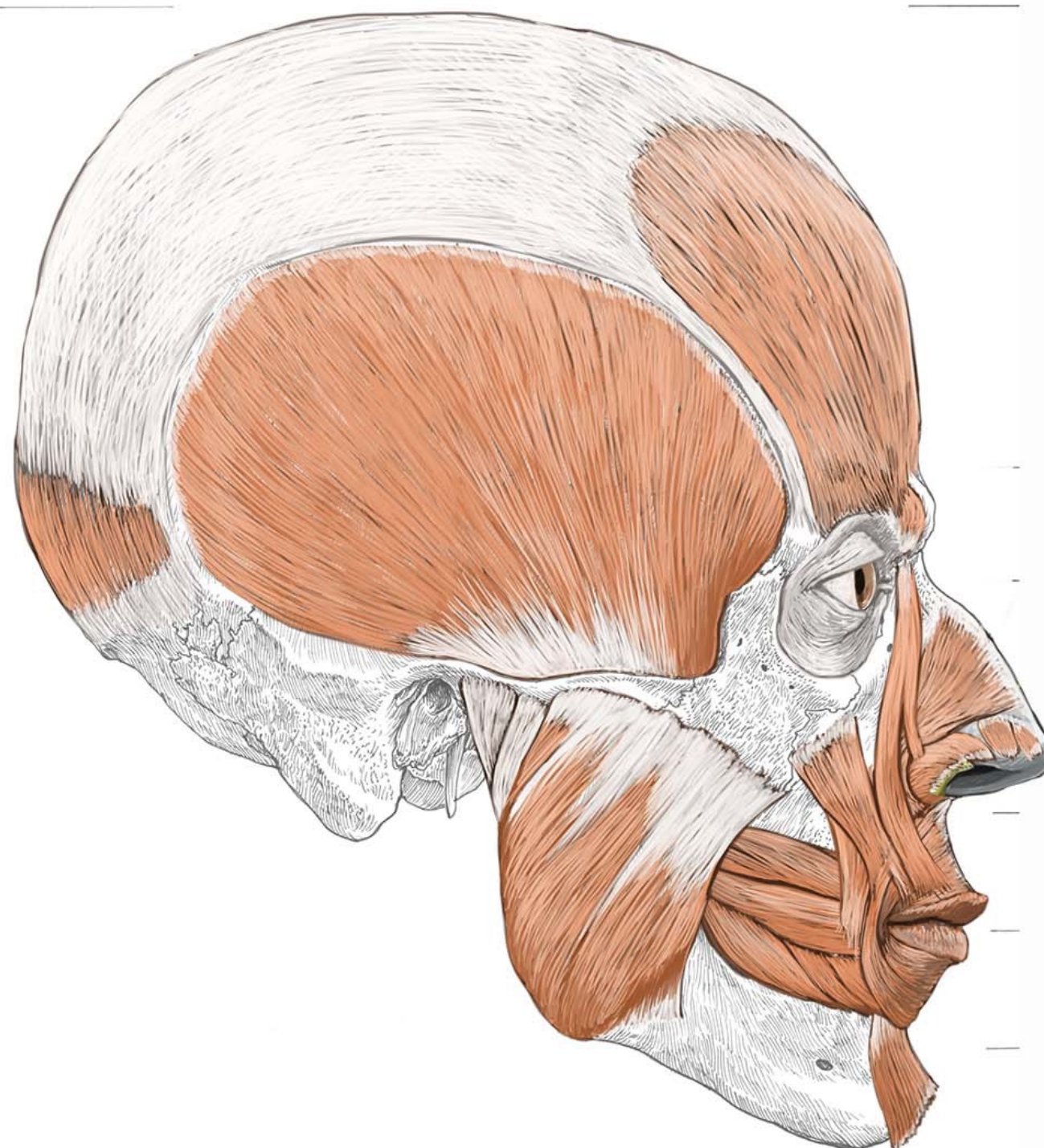

上唇挙筋、上唇鼻翼挙筋

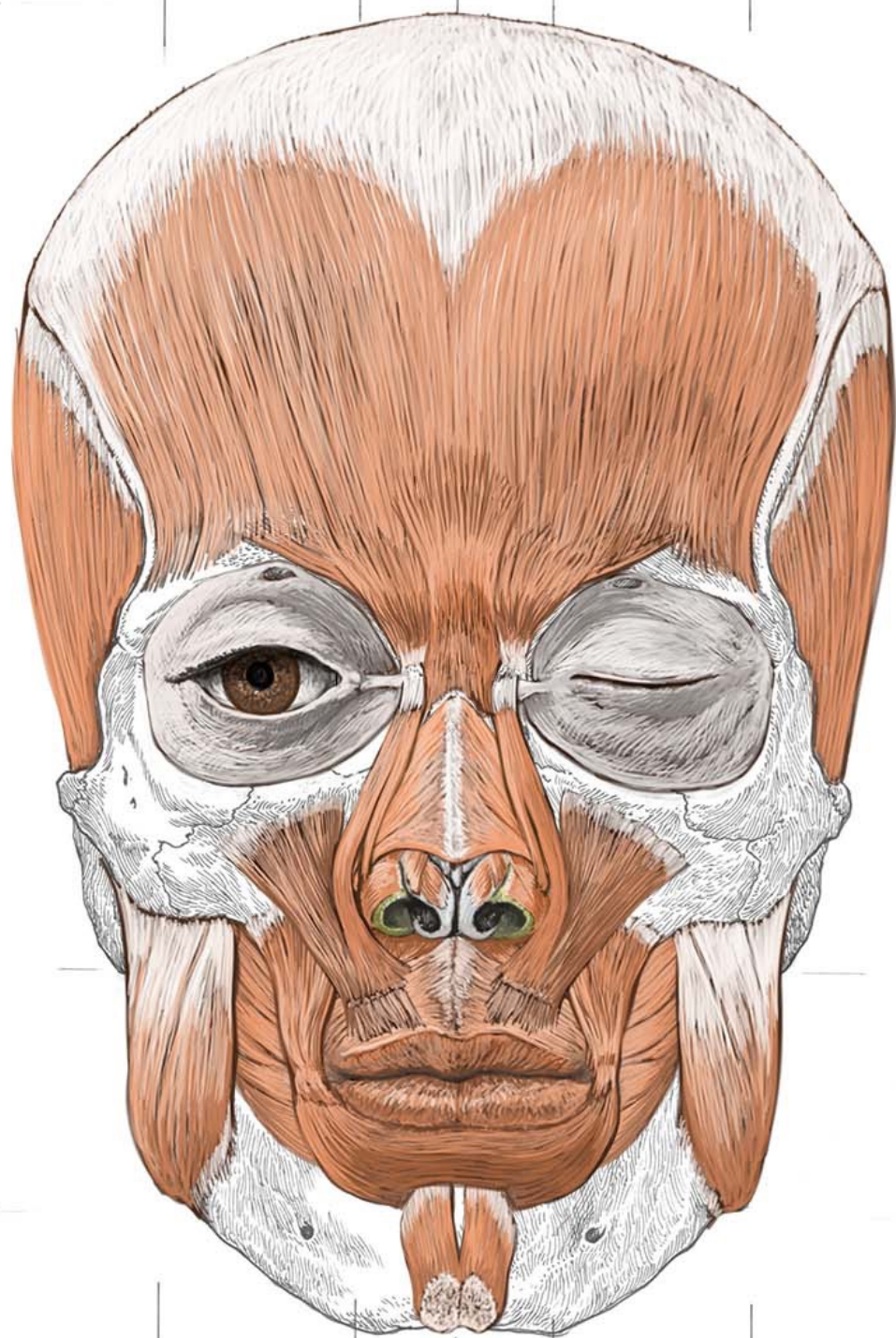

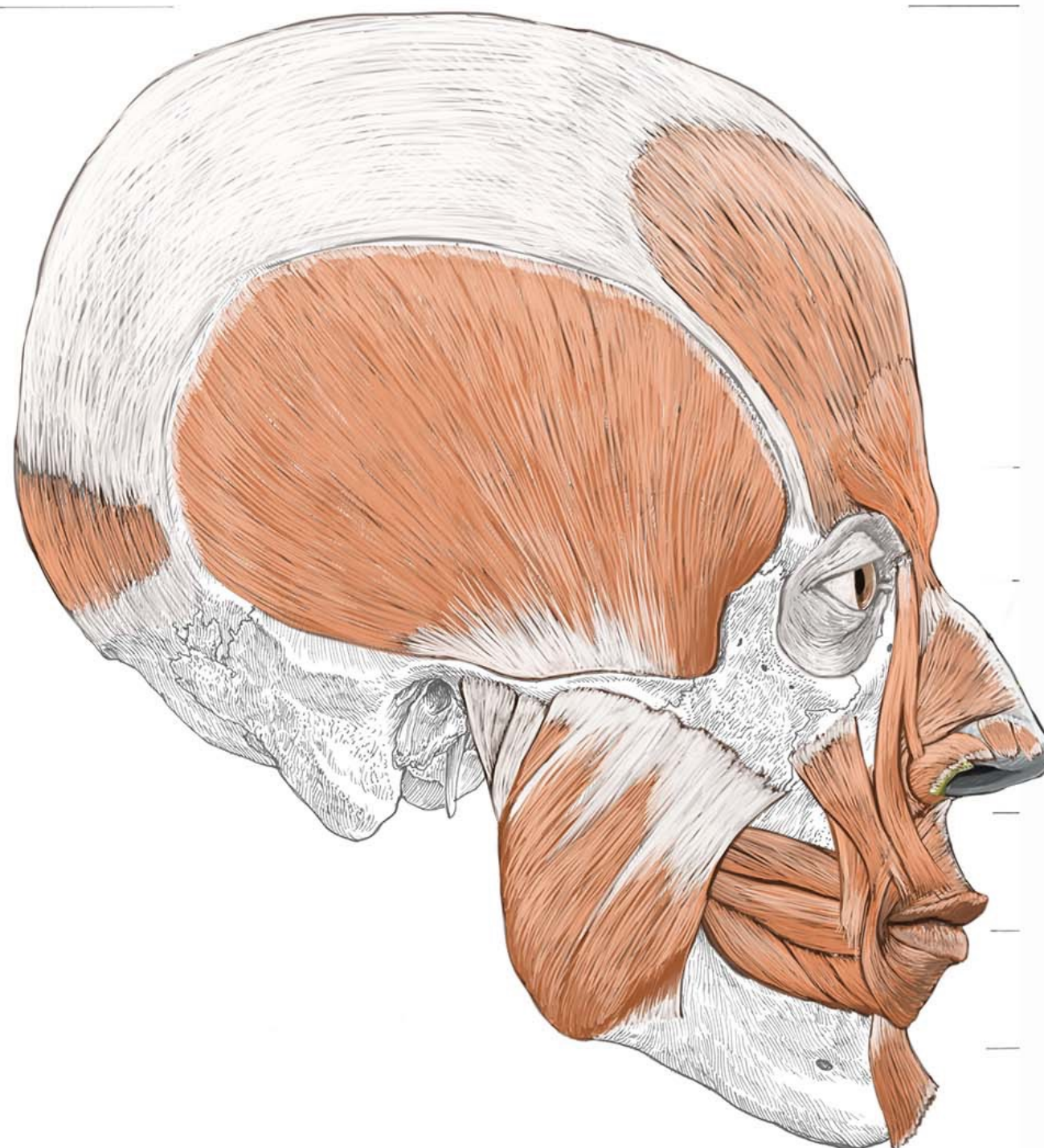

鼻根筋



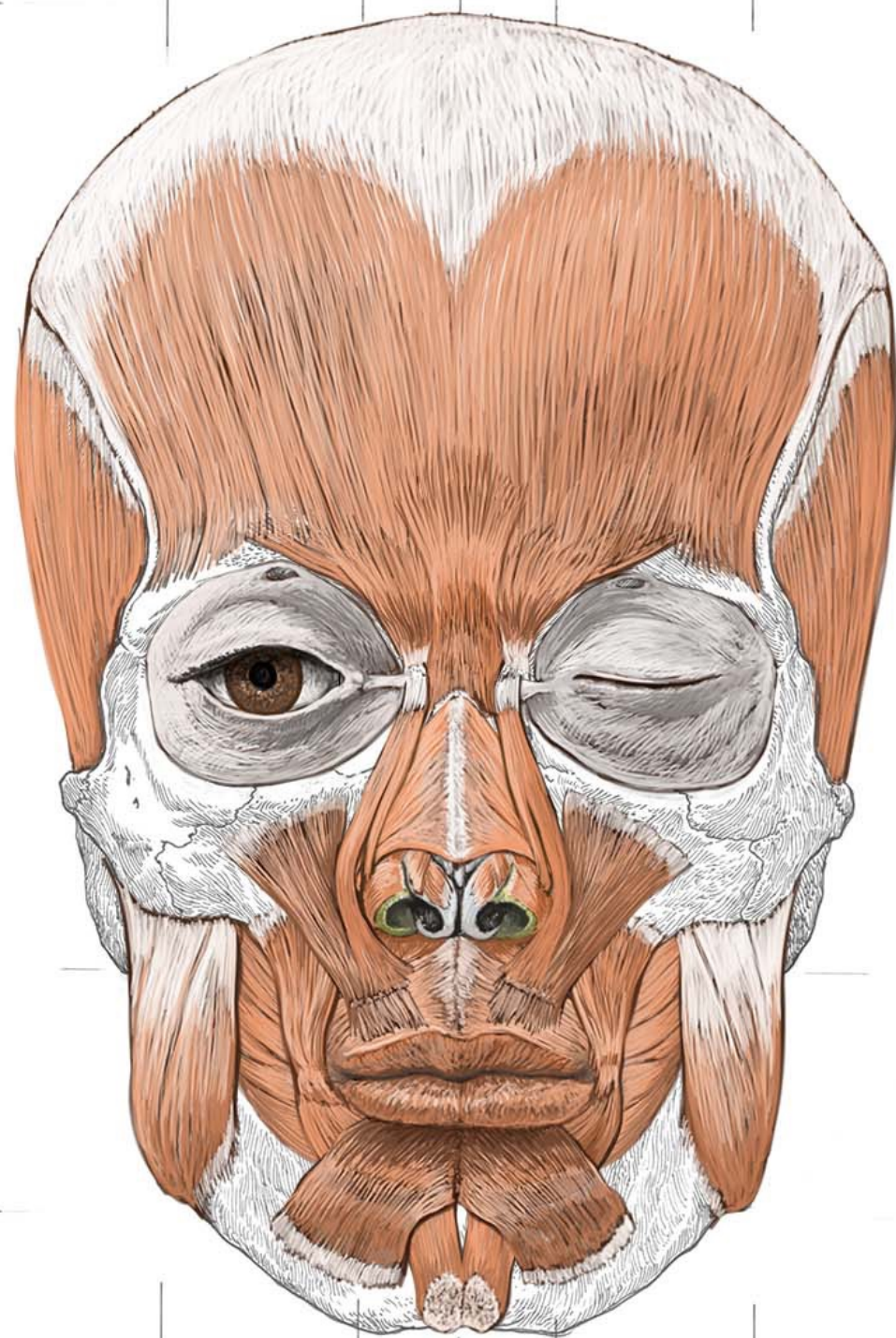

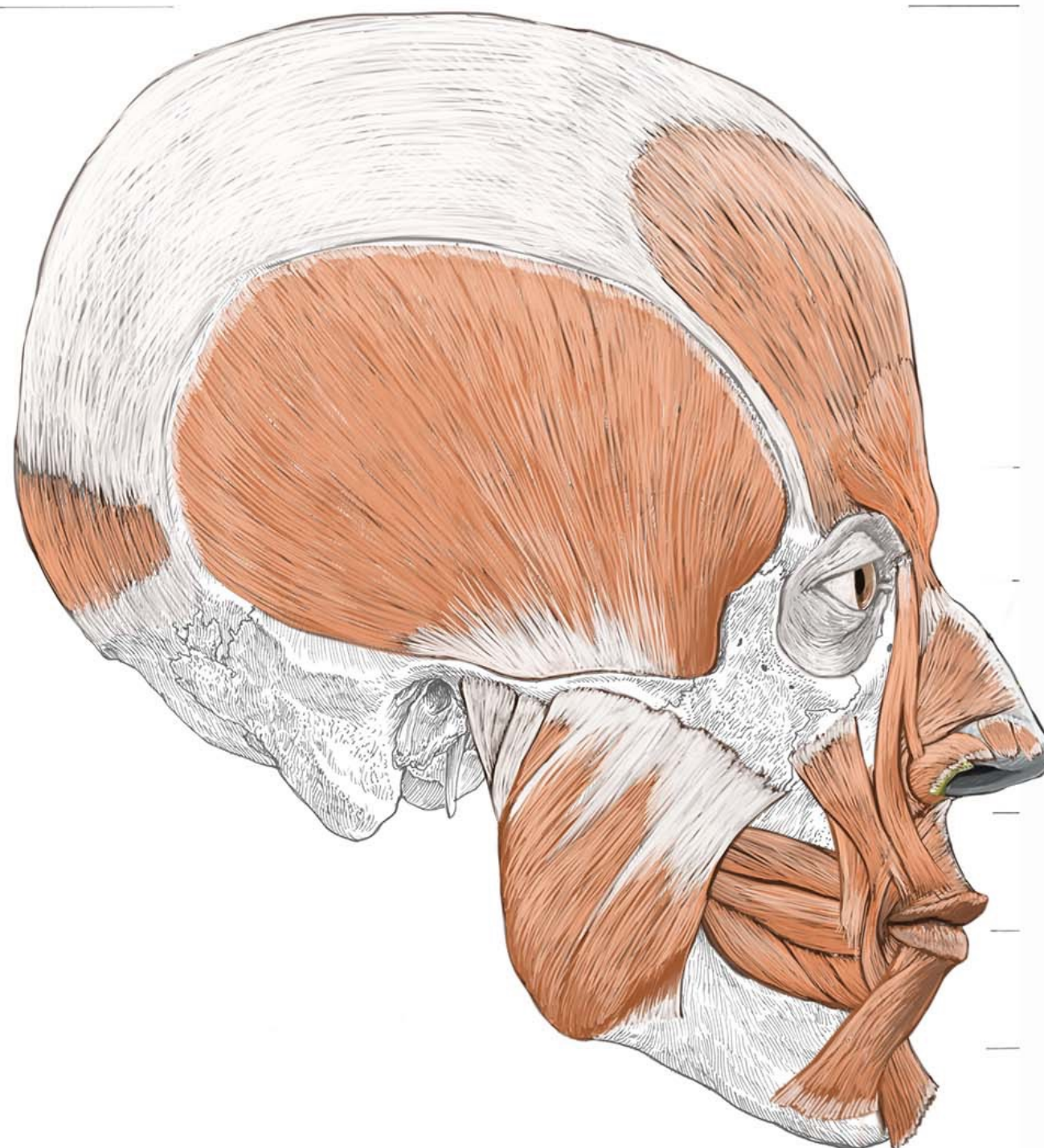

下唇下制筋

90%

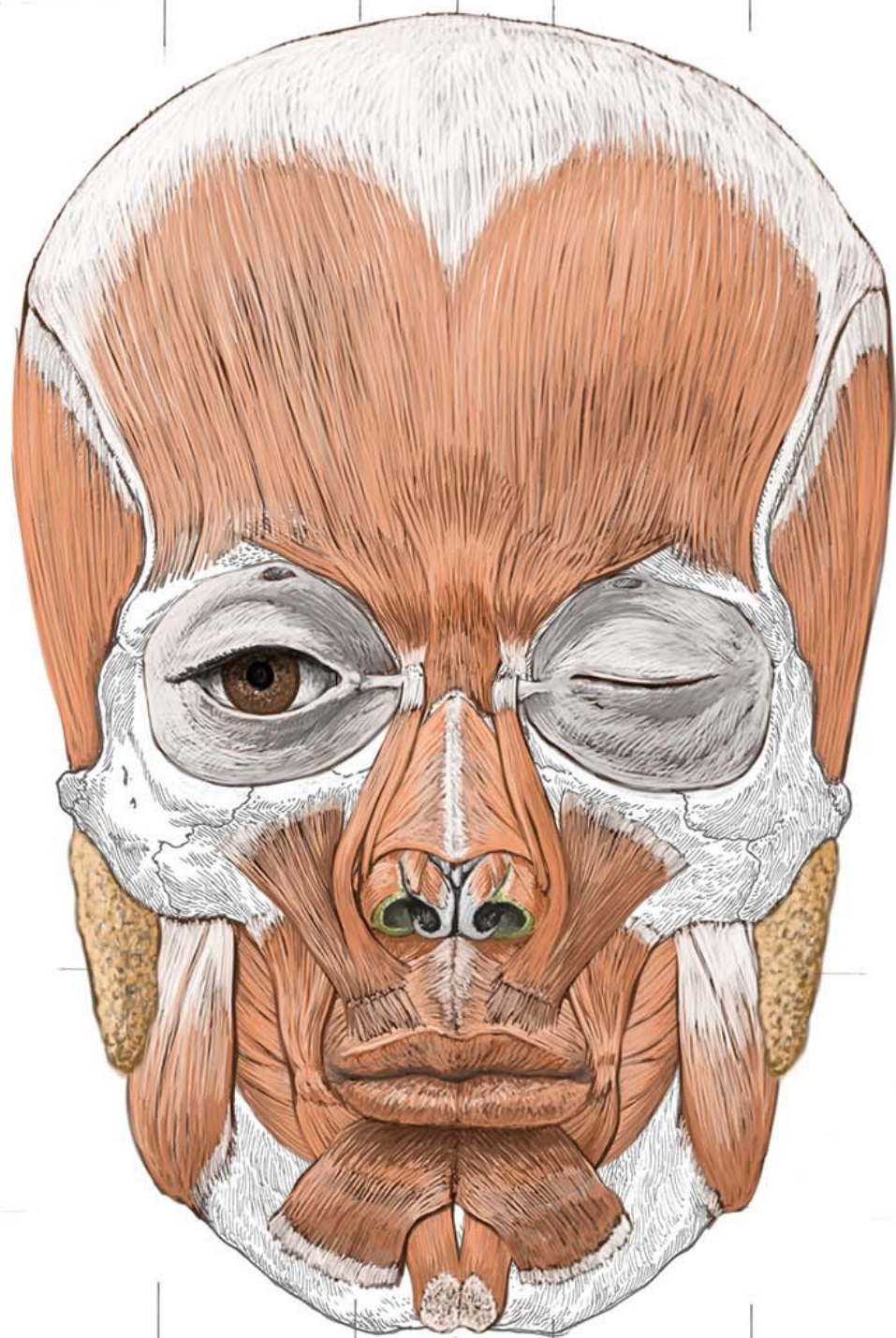

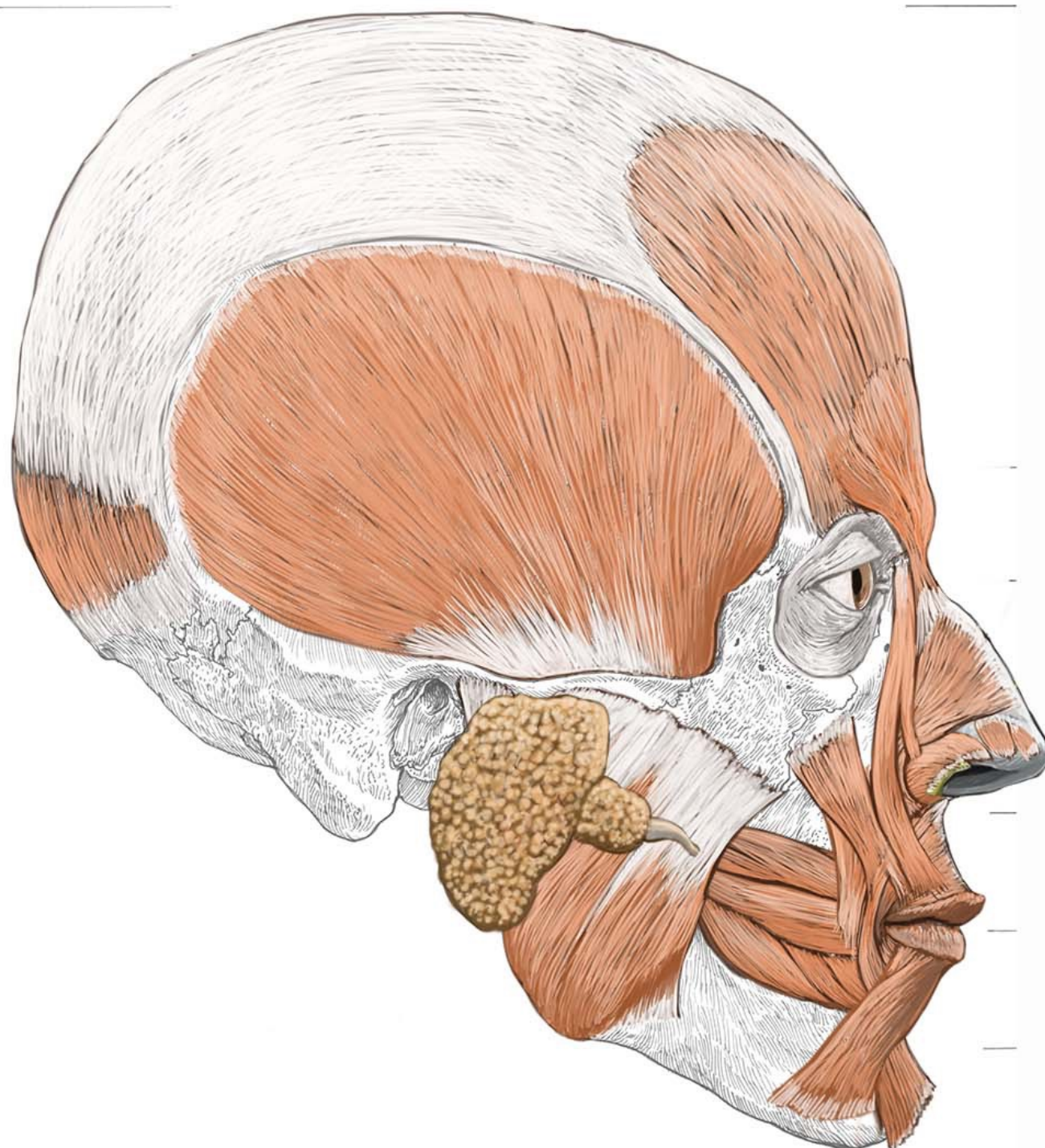

耳下腺

90%



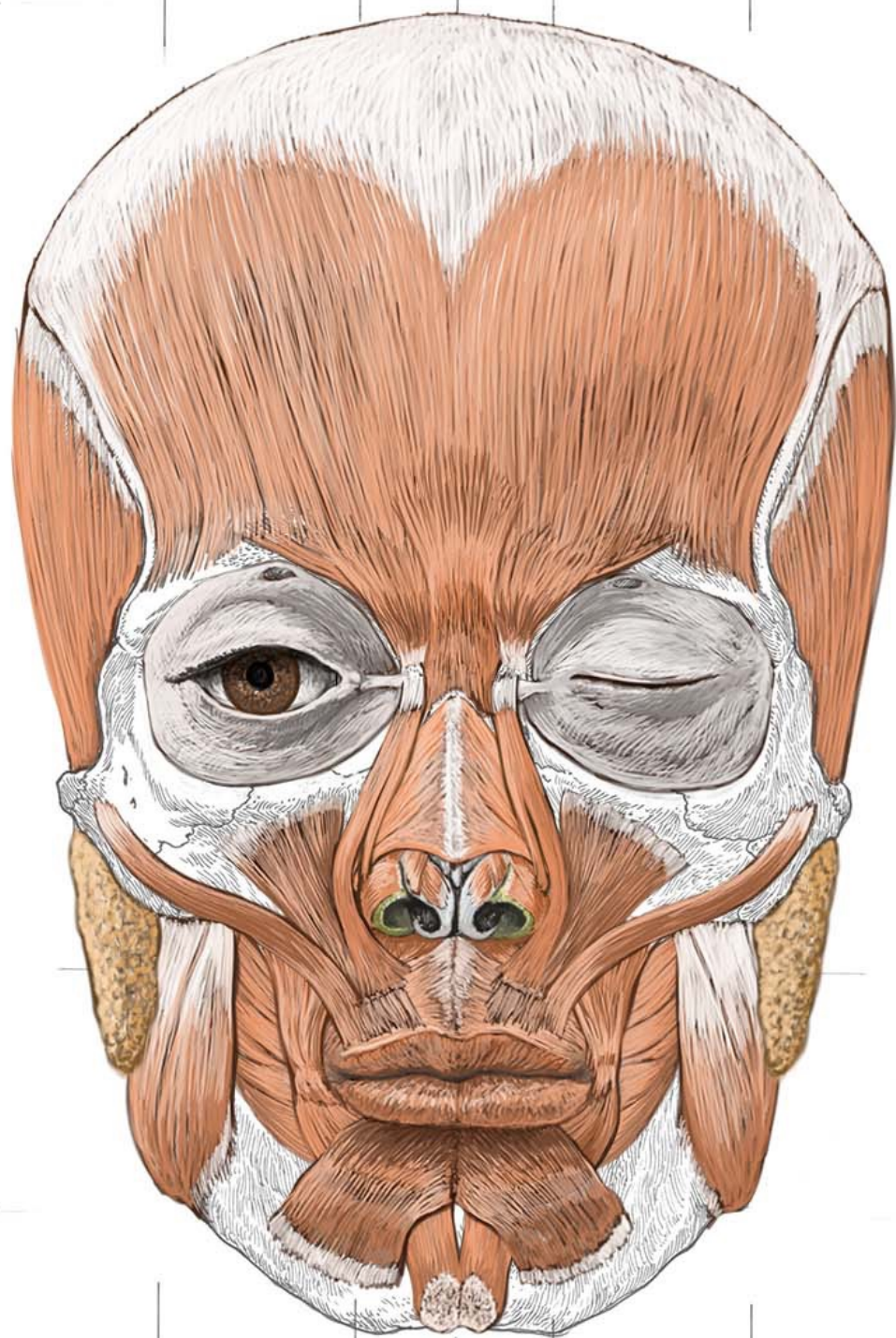

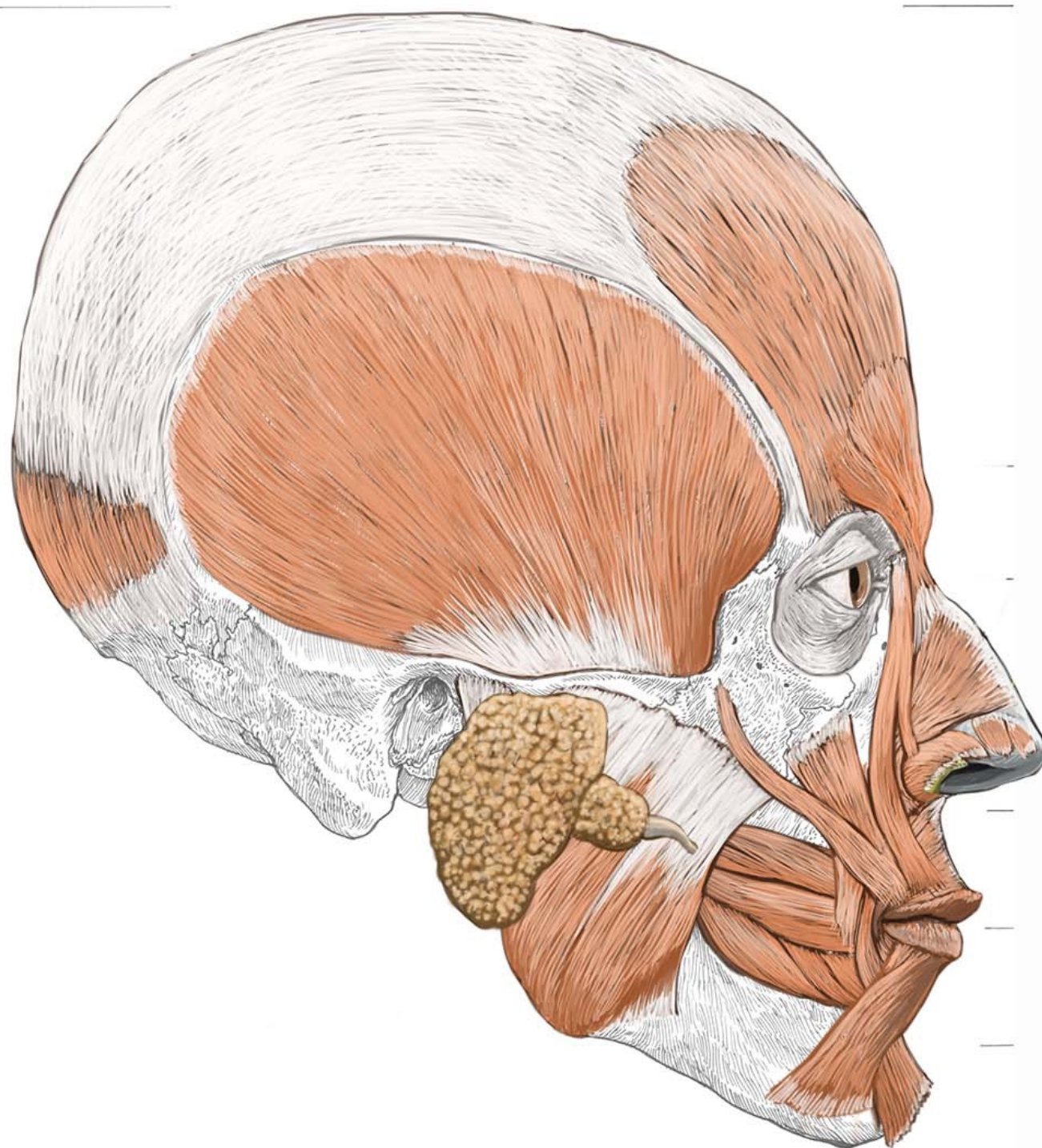

小頬骨筋



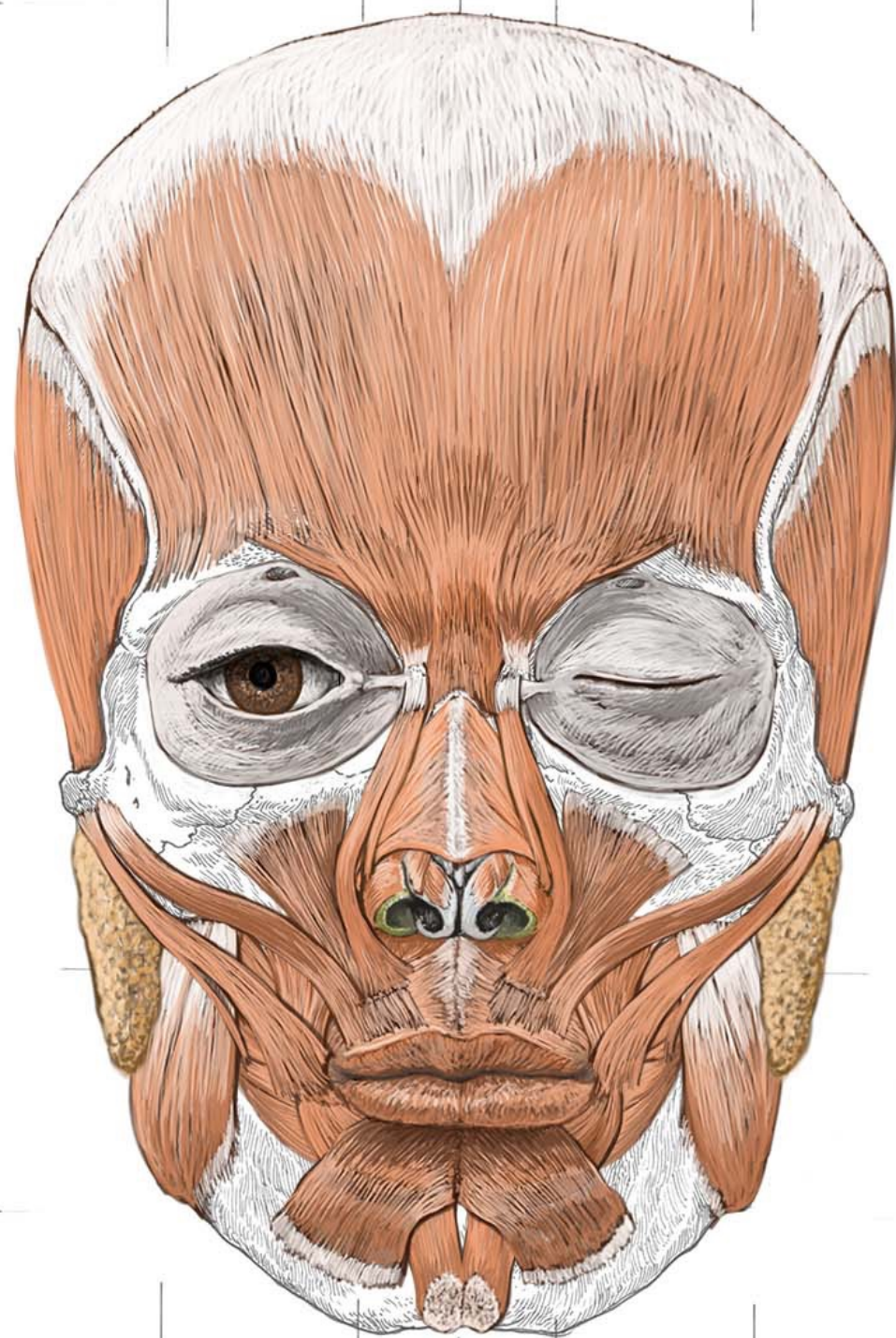

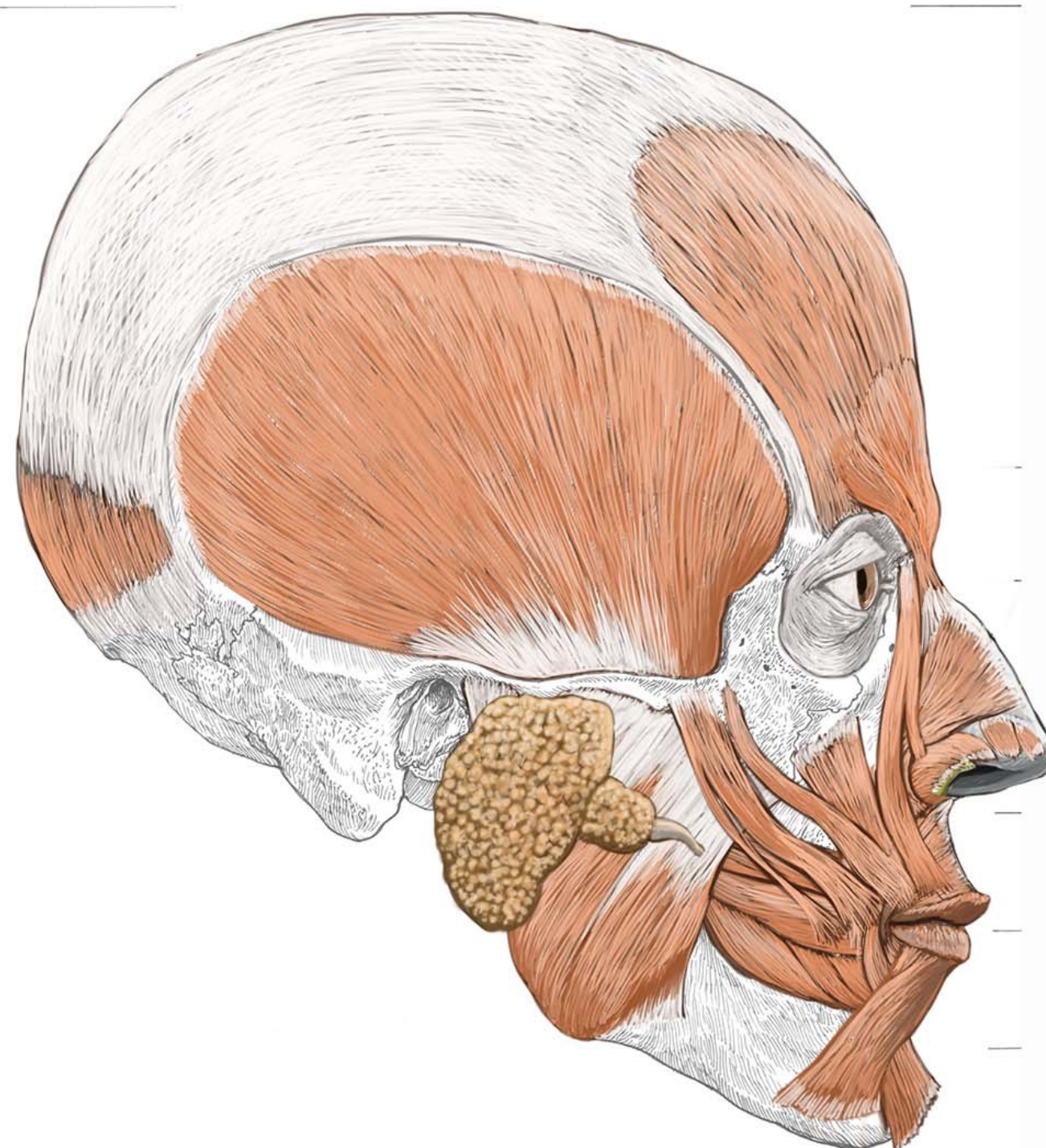

大頰骨筋



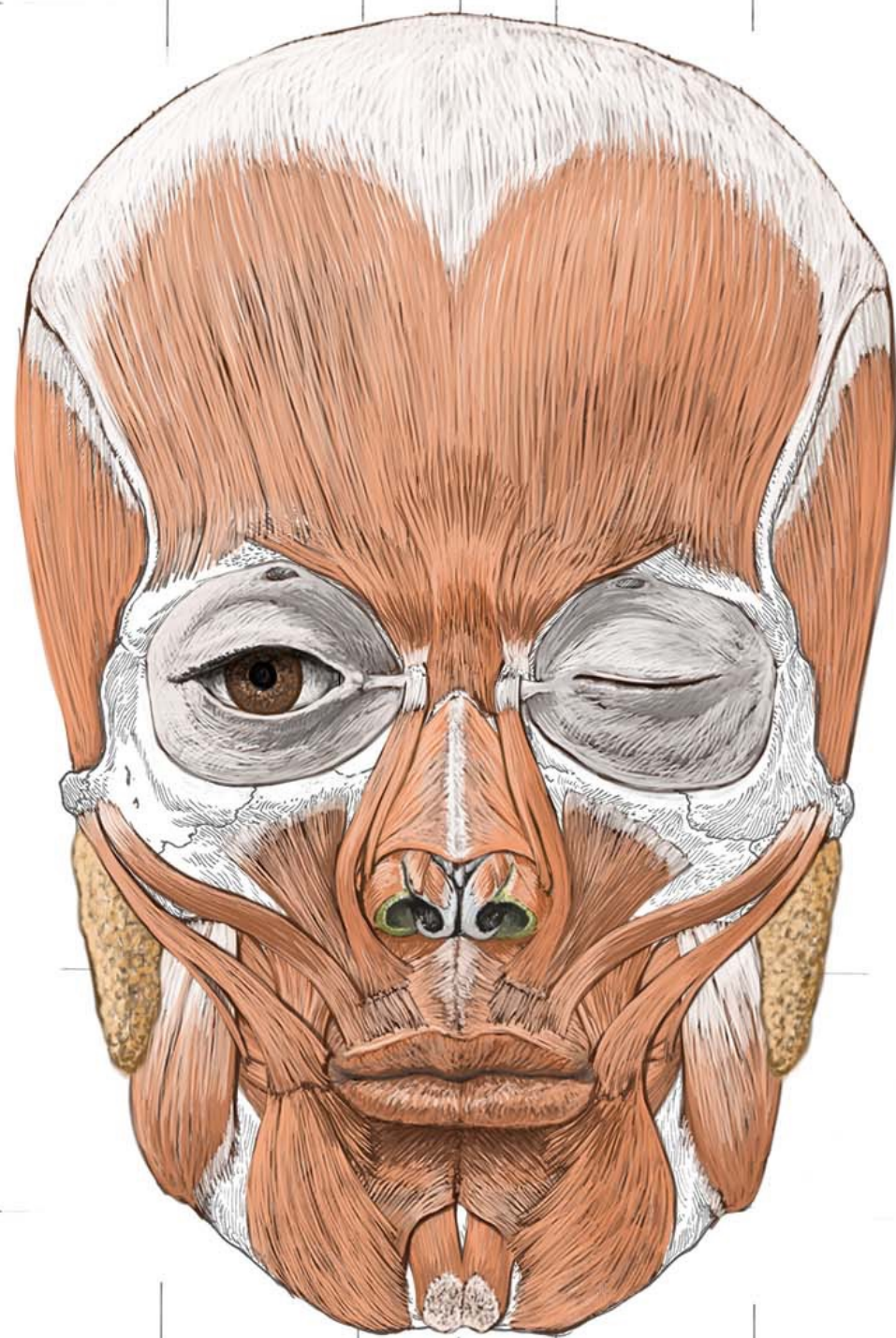

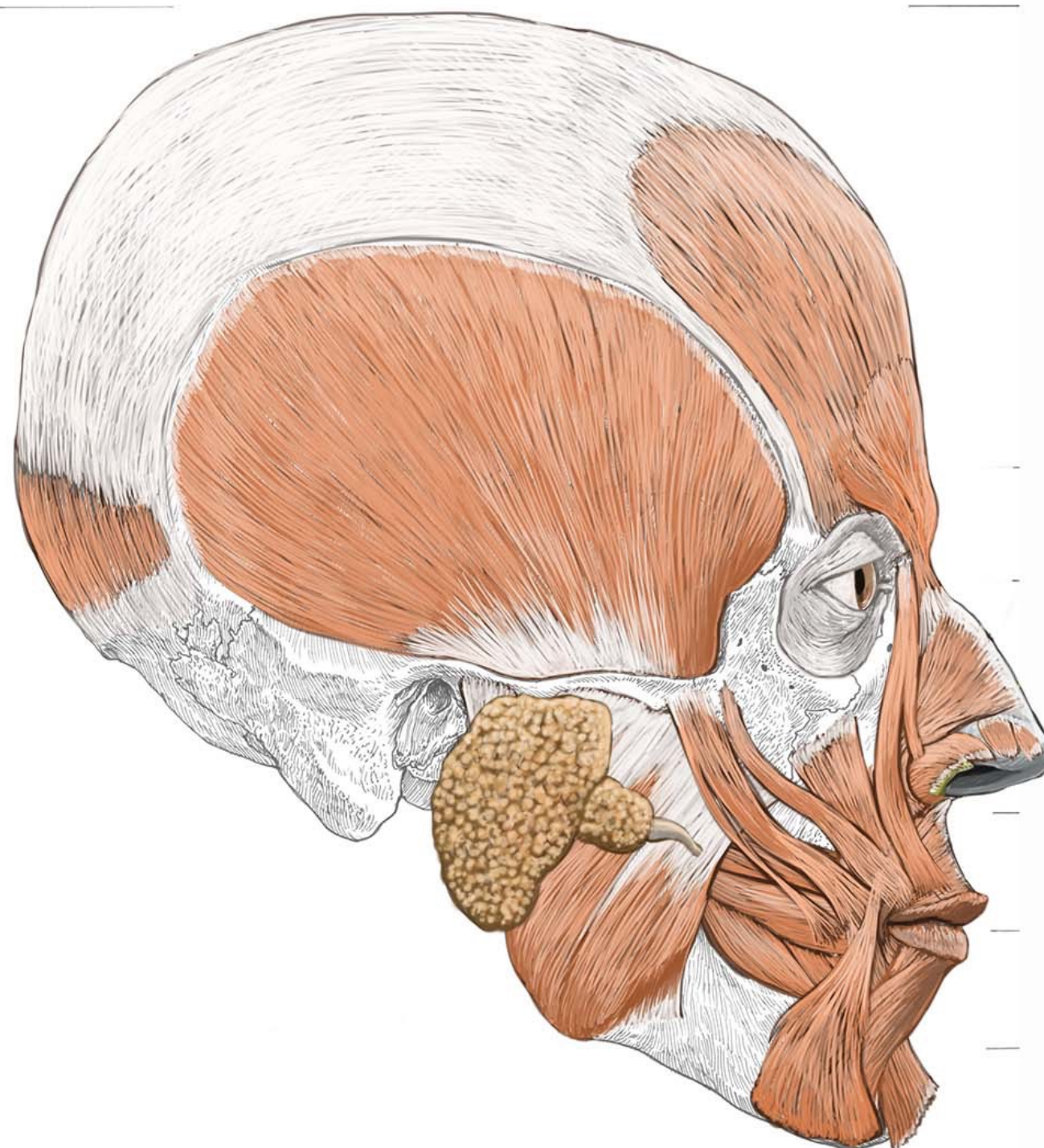

口角下制筋

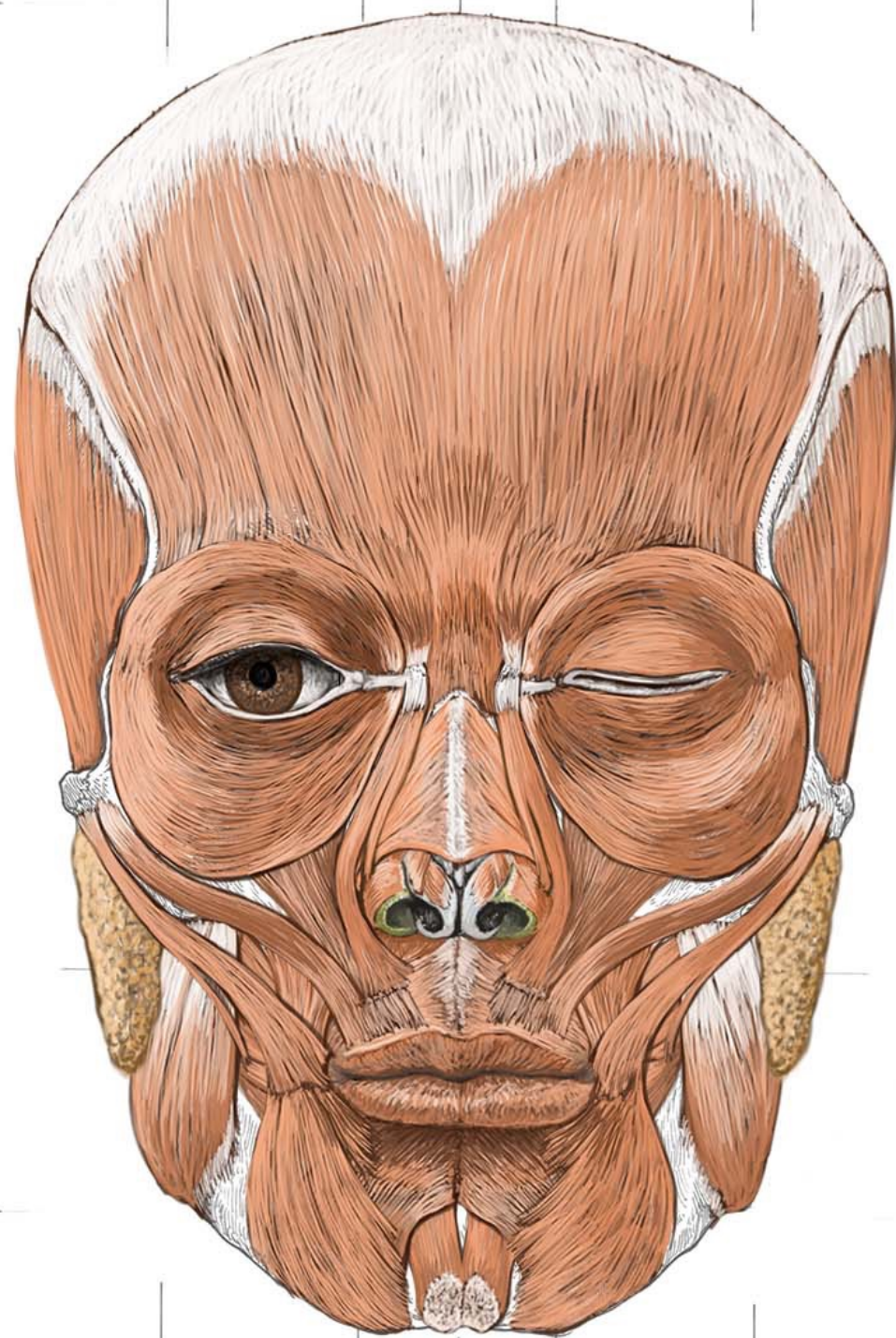

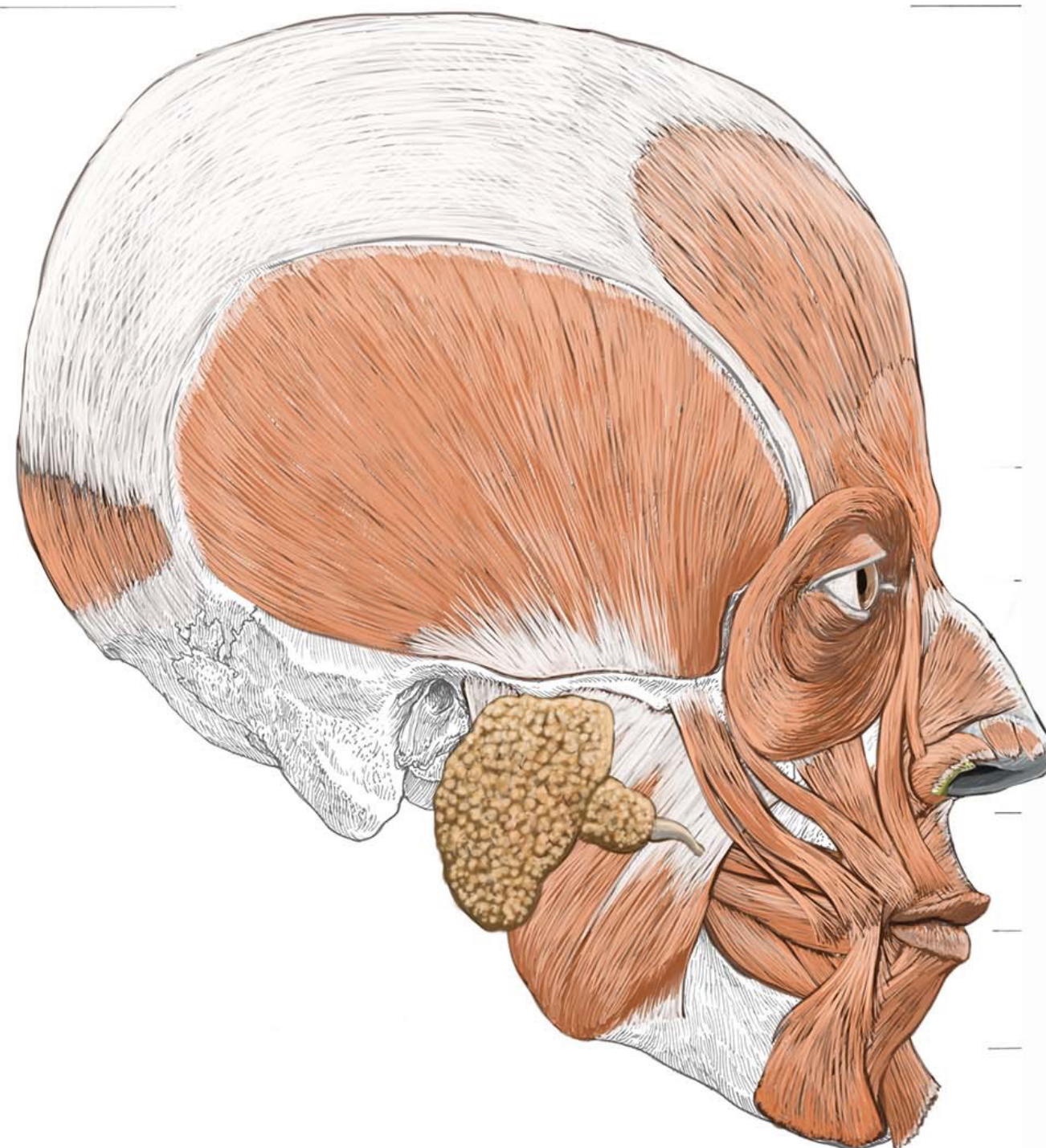

眼輪筋



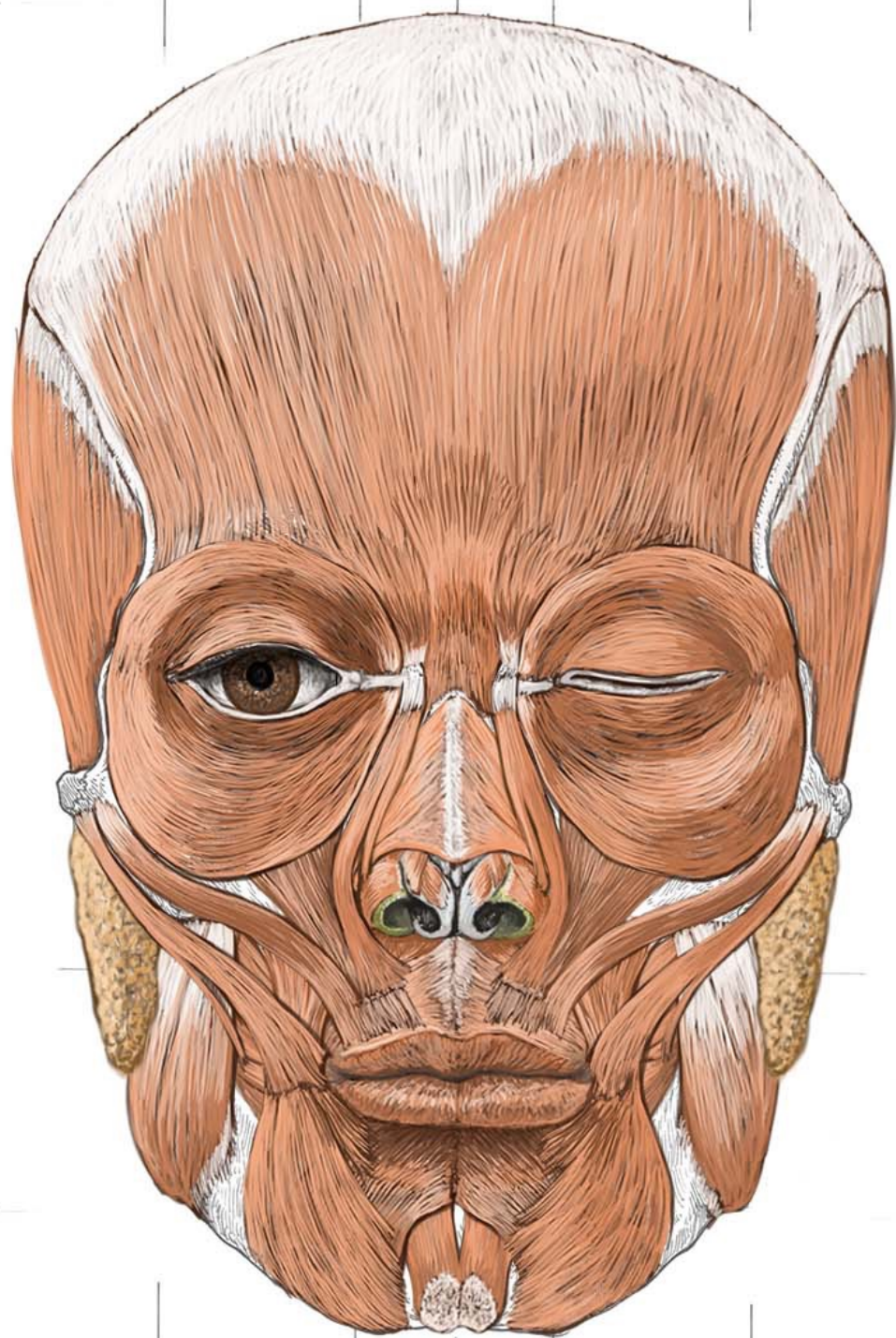

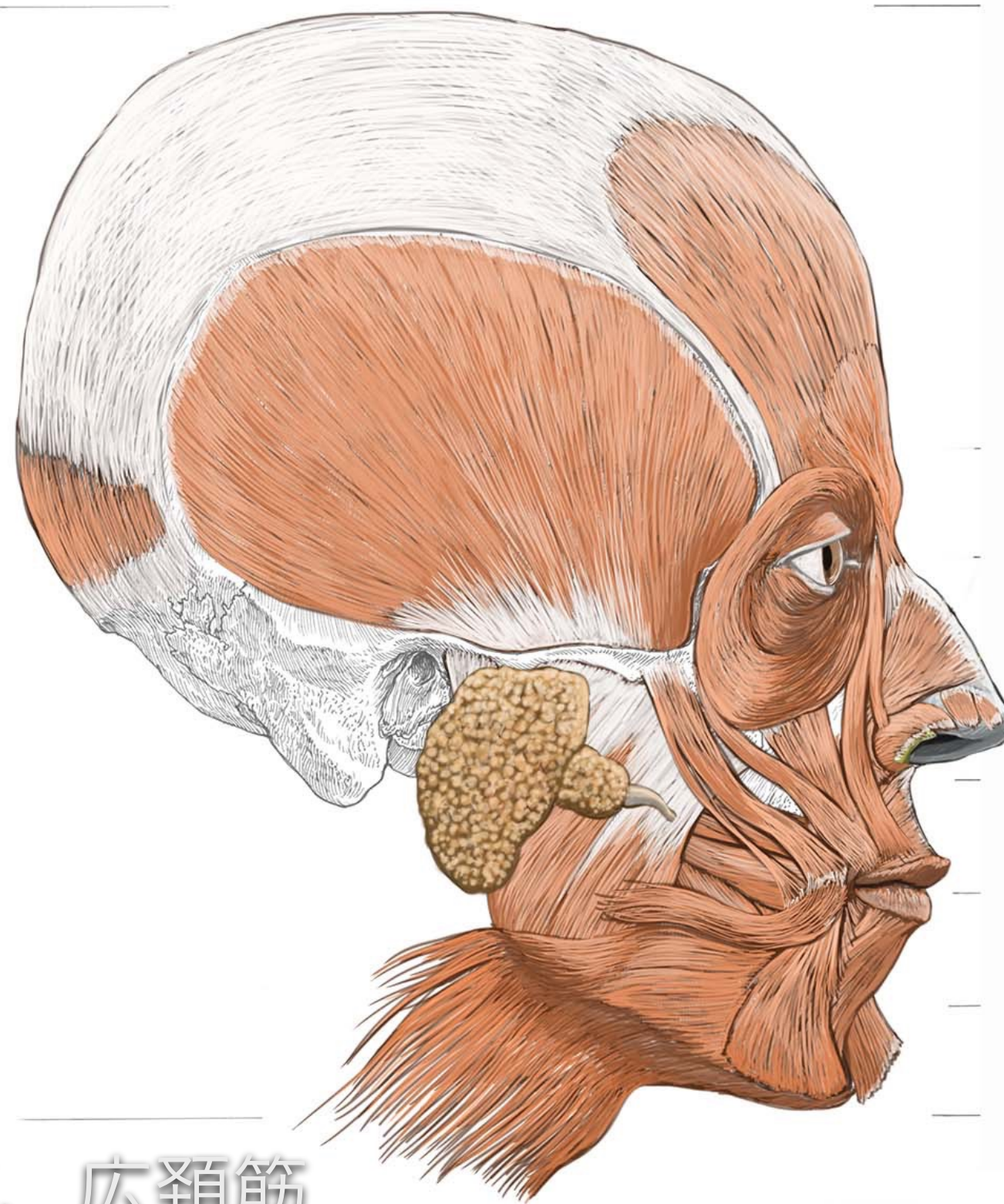

笑筋、広頸筋

90%



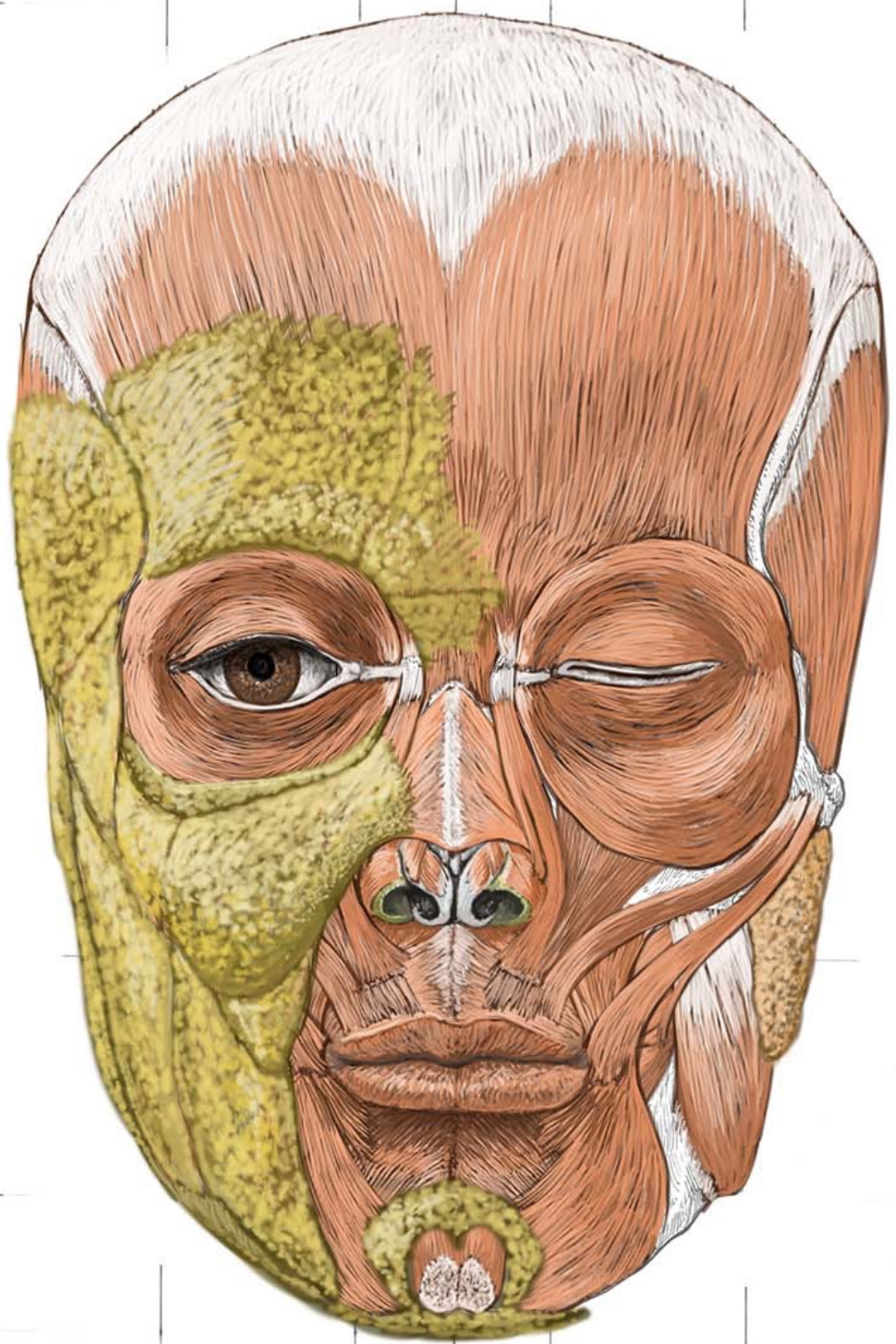

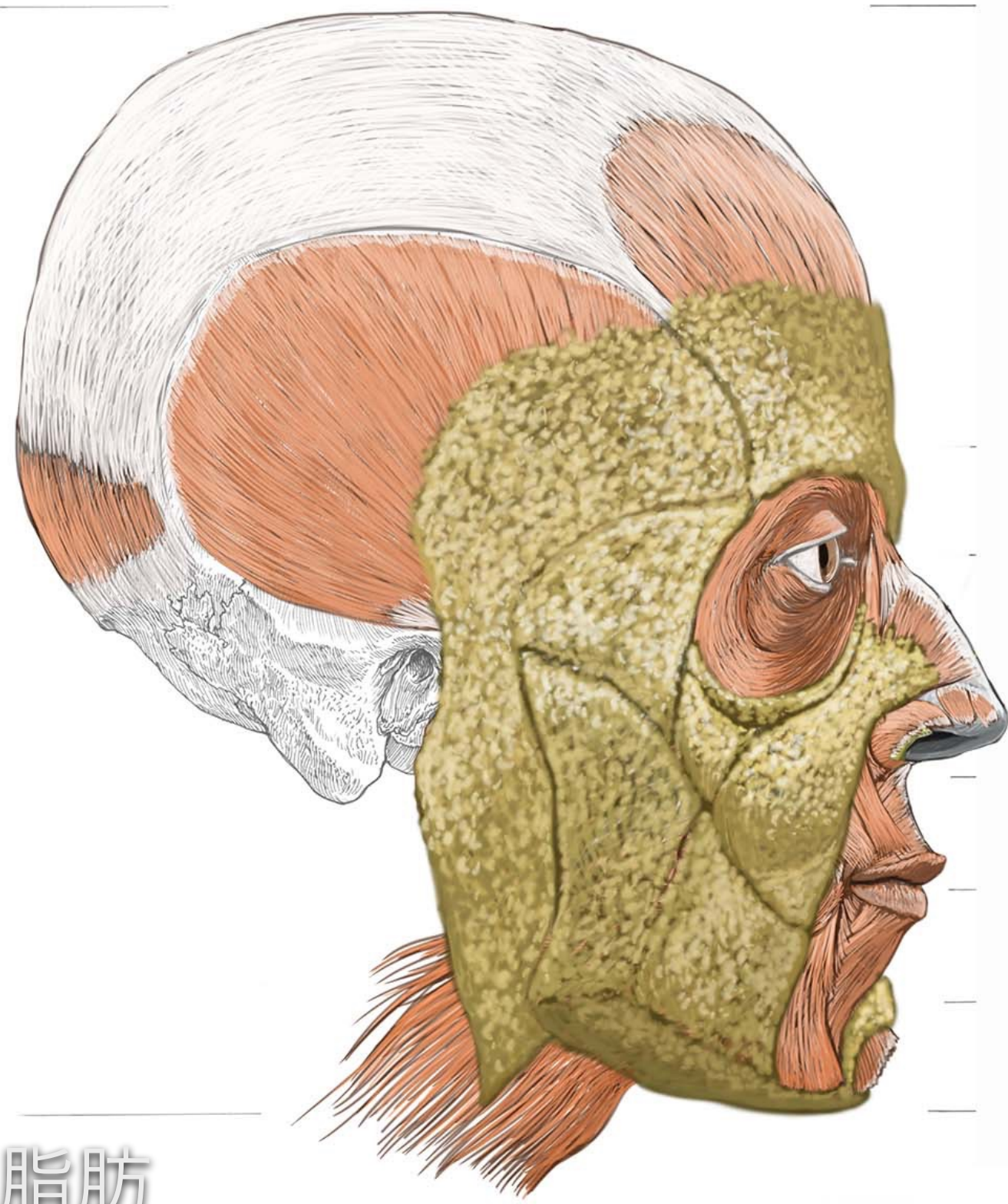

脂肪

90%



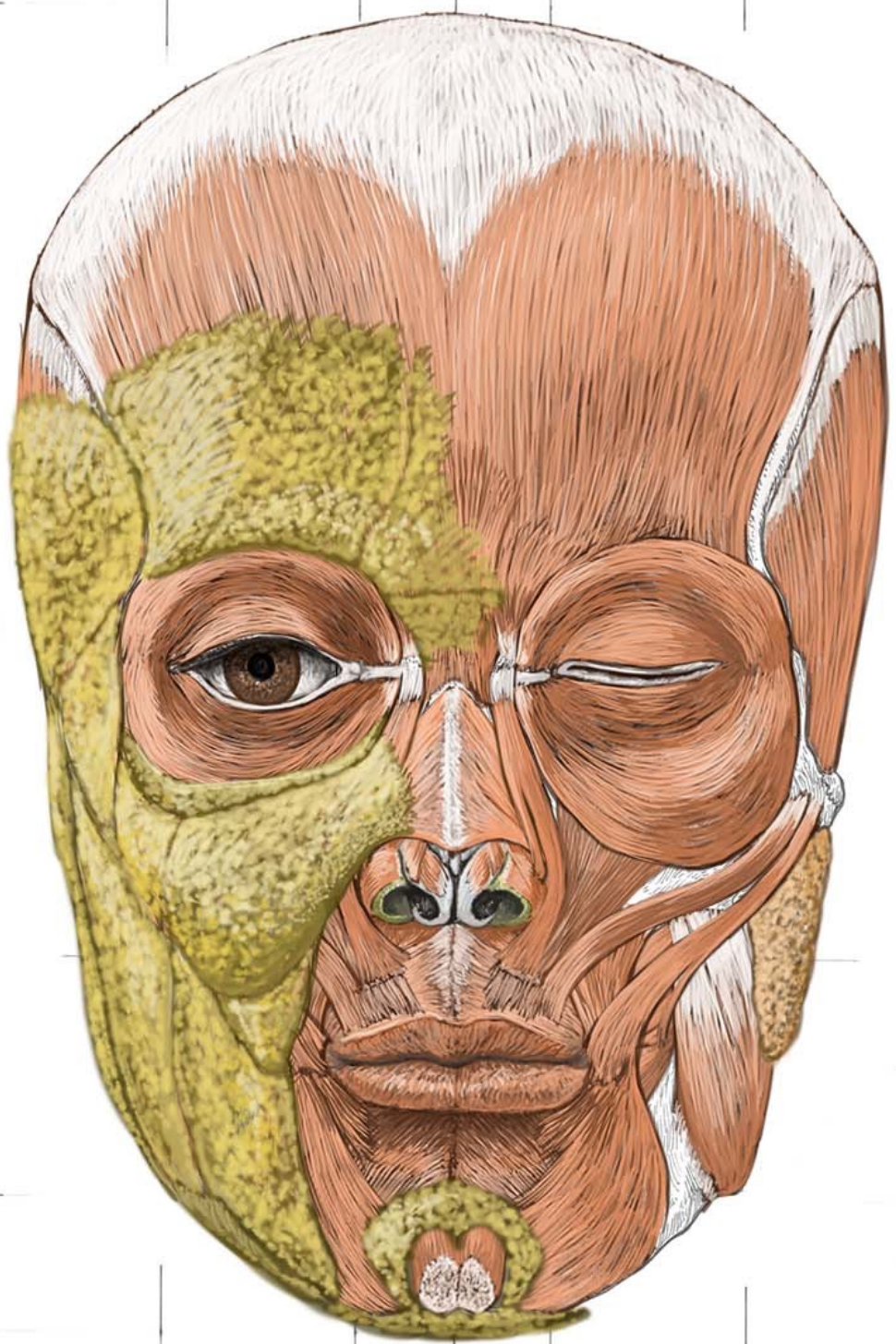

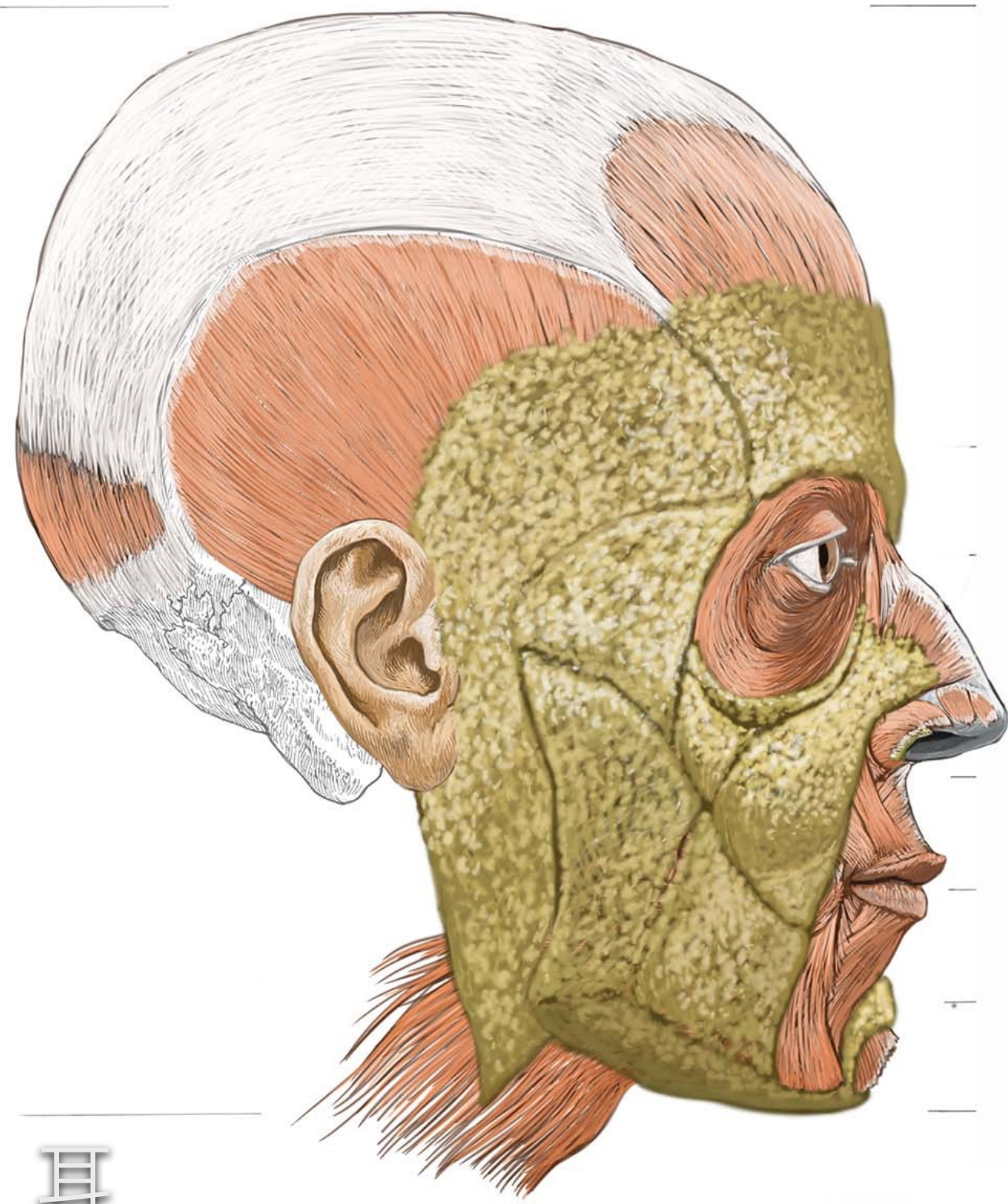

耳

90%



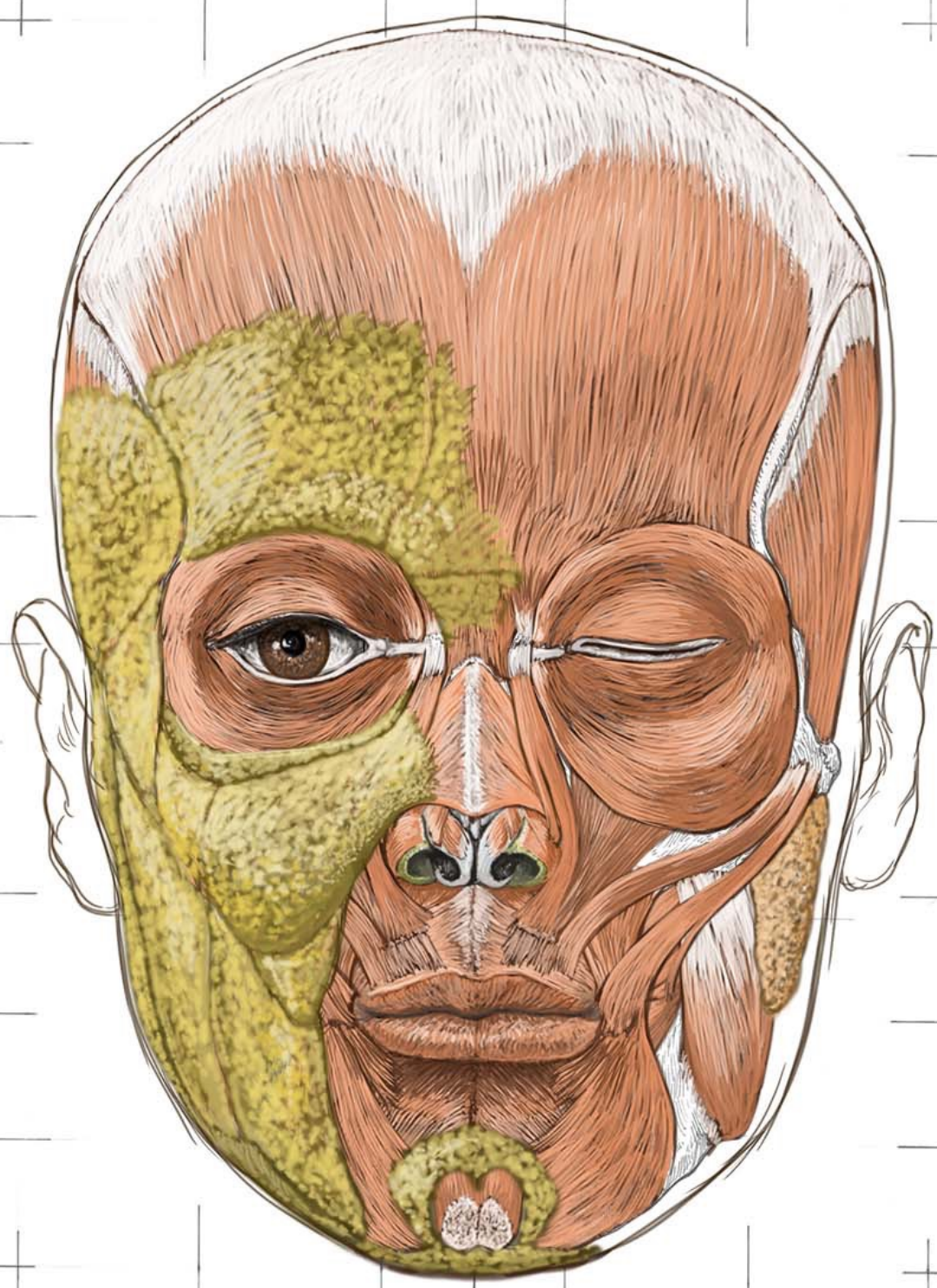

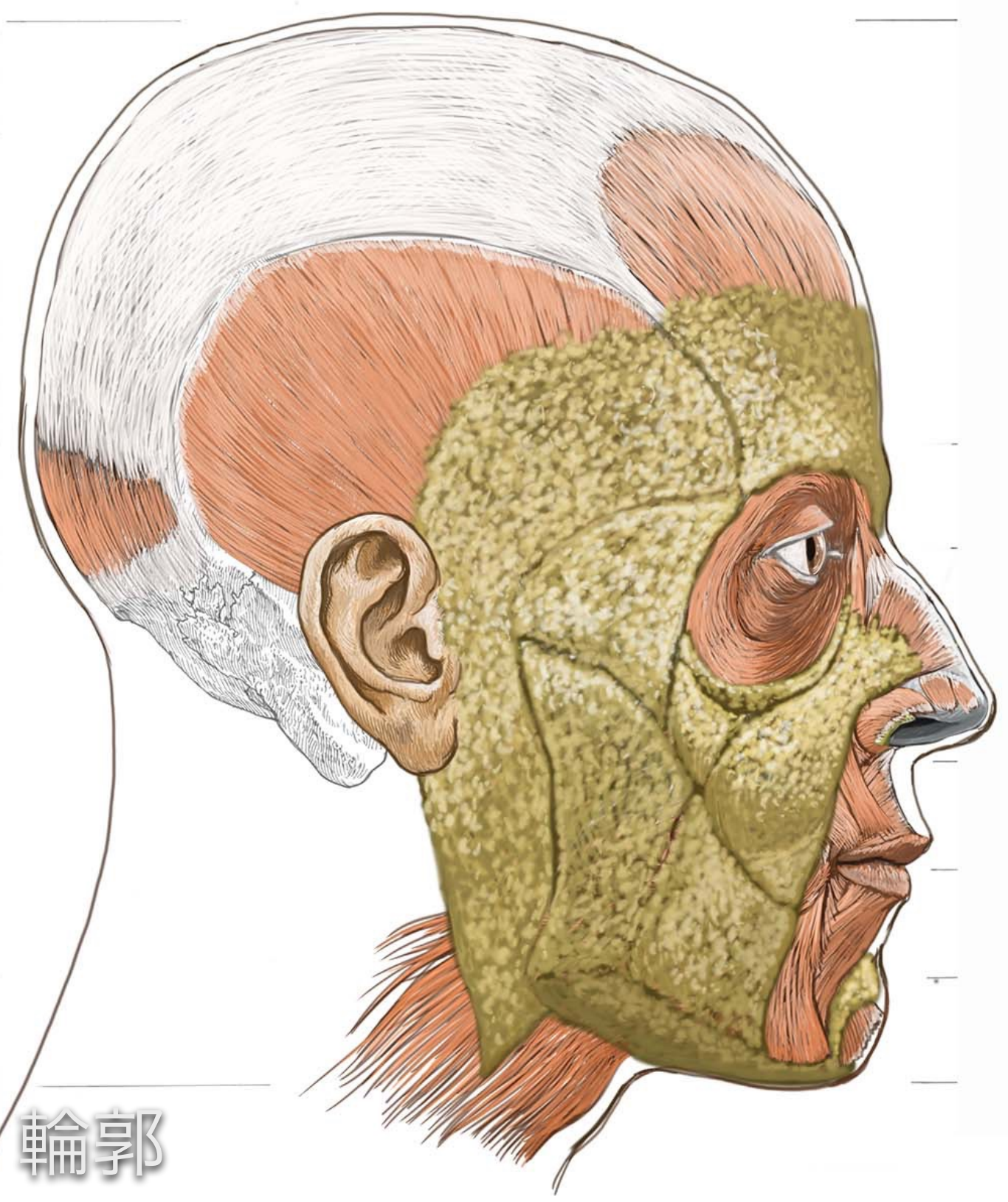

輪郭