人体 頭蓋骨

制作：小田 隆

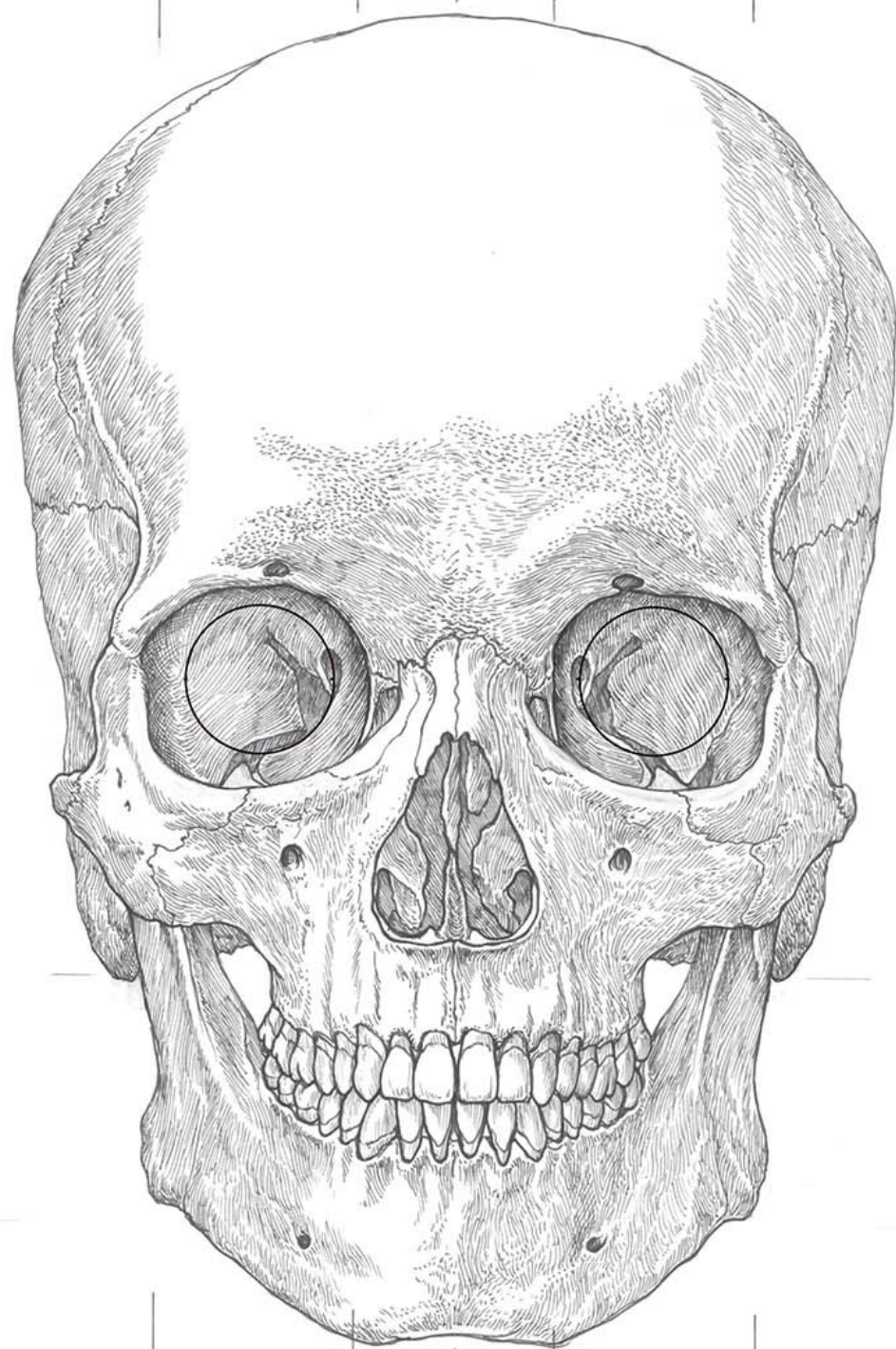

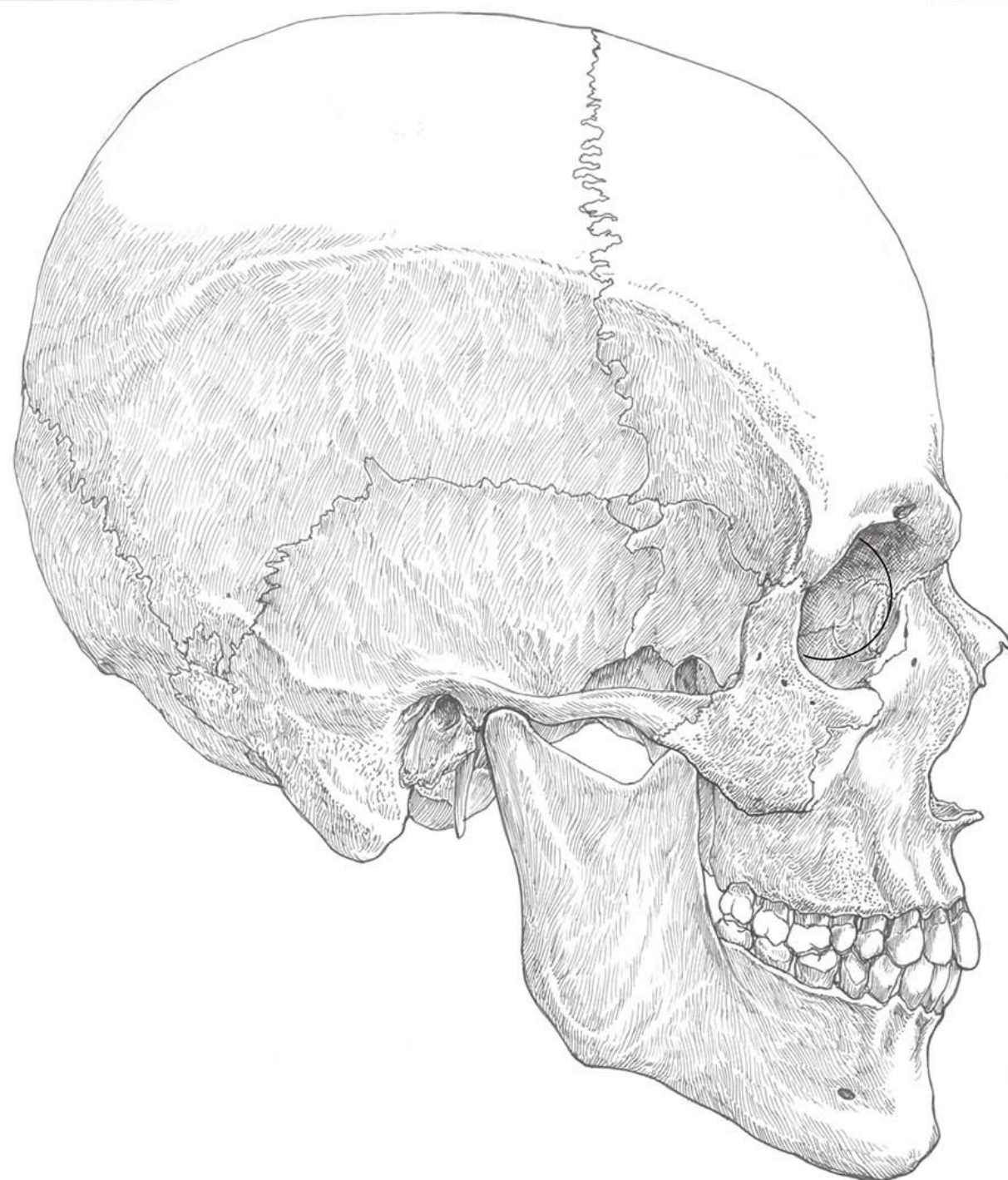

頭蓋骨



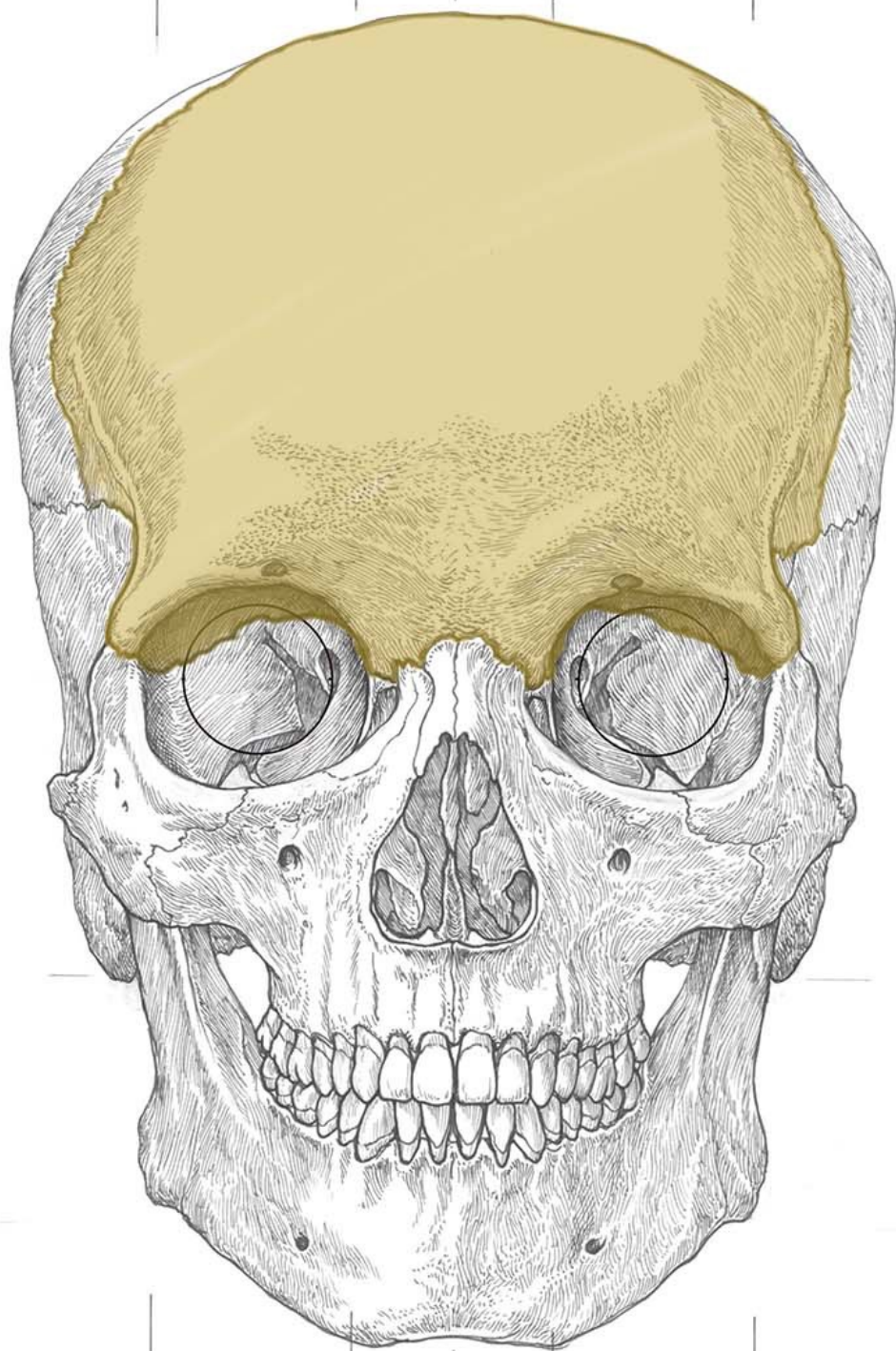

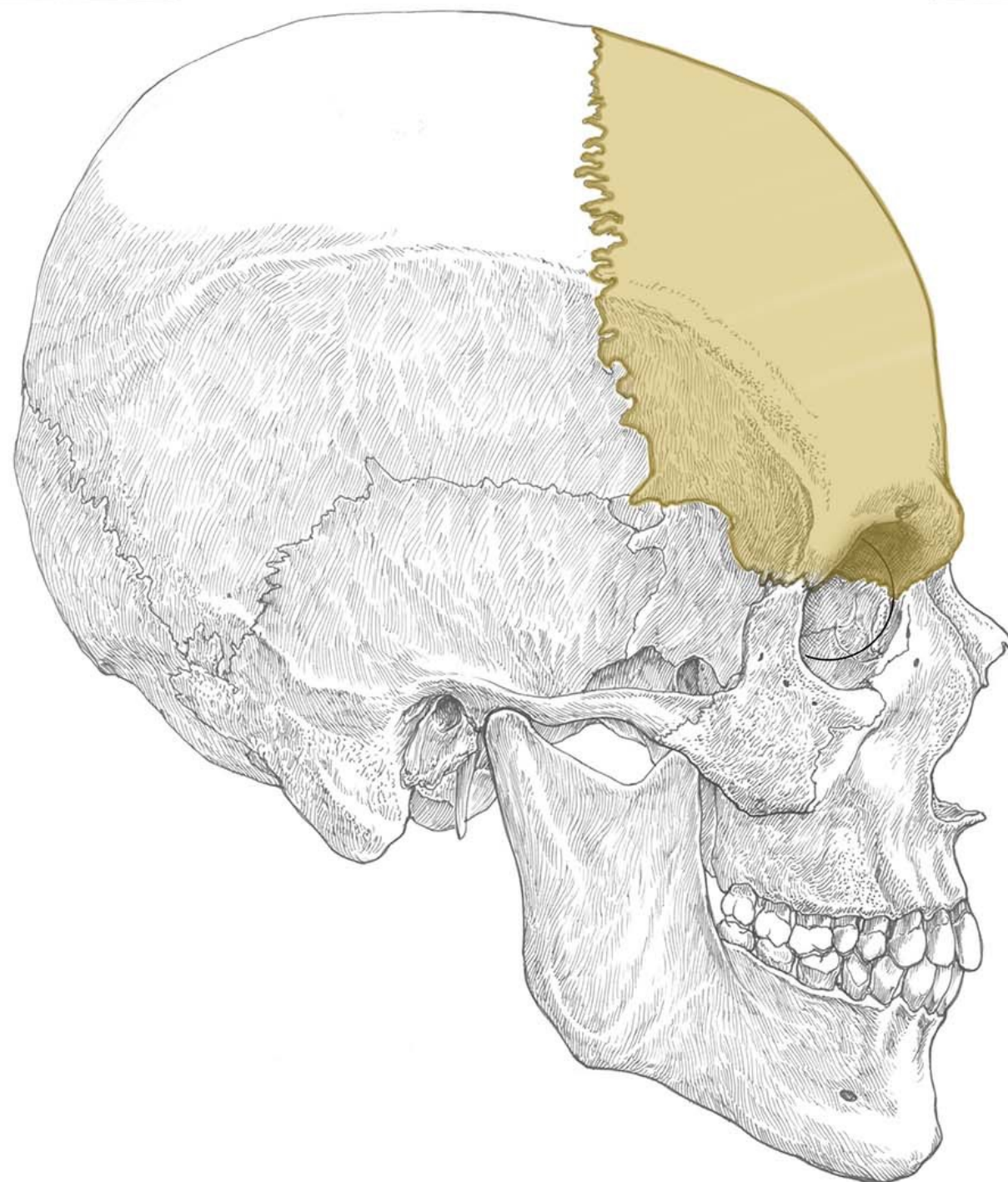

前頭骨

40%



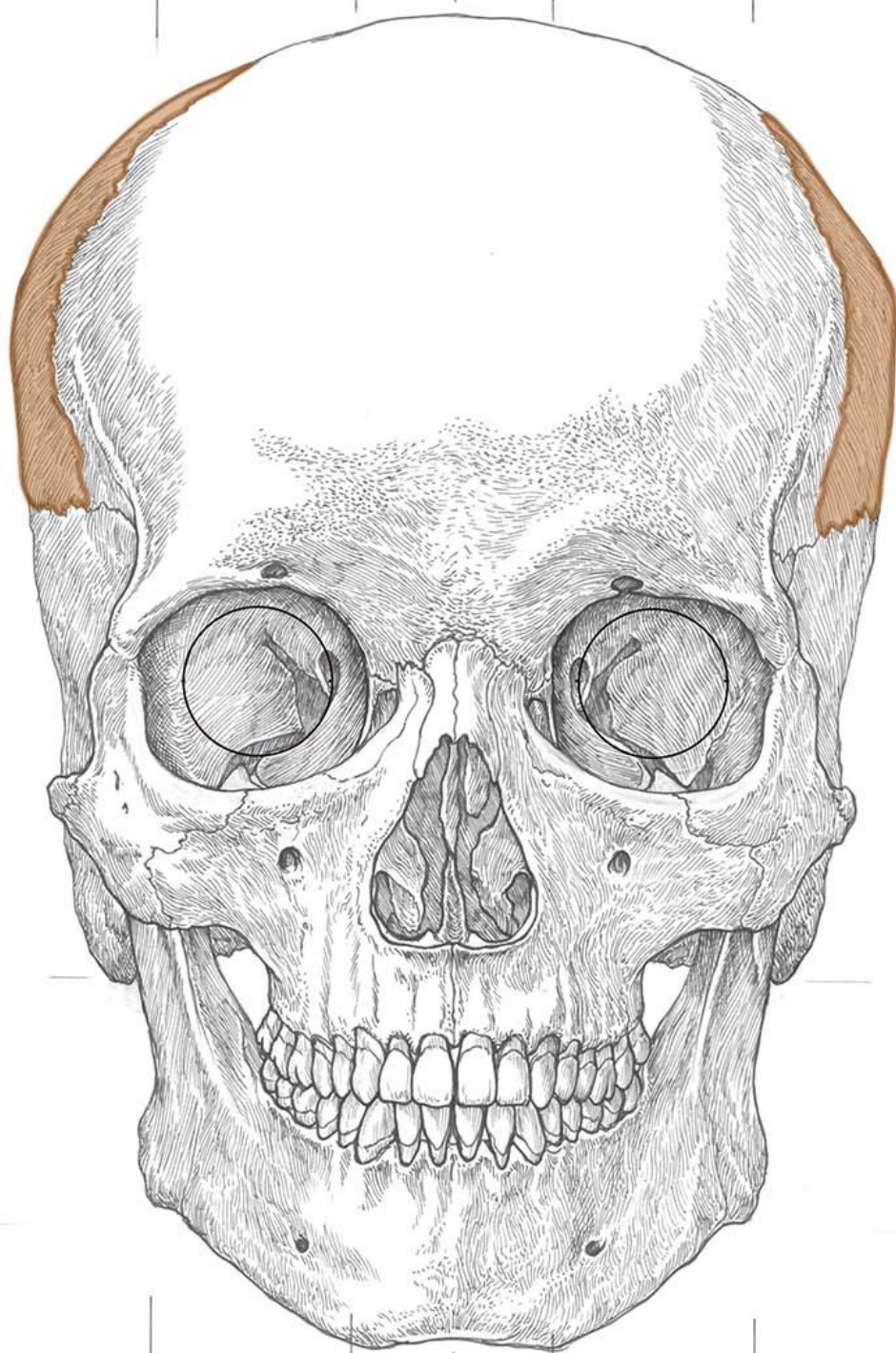

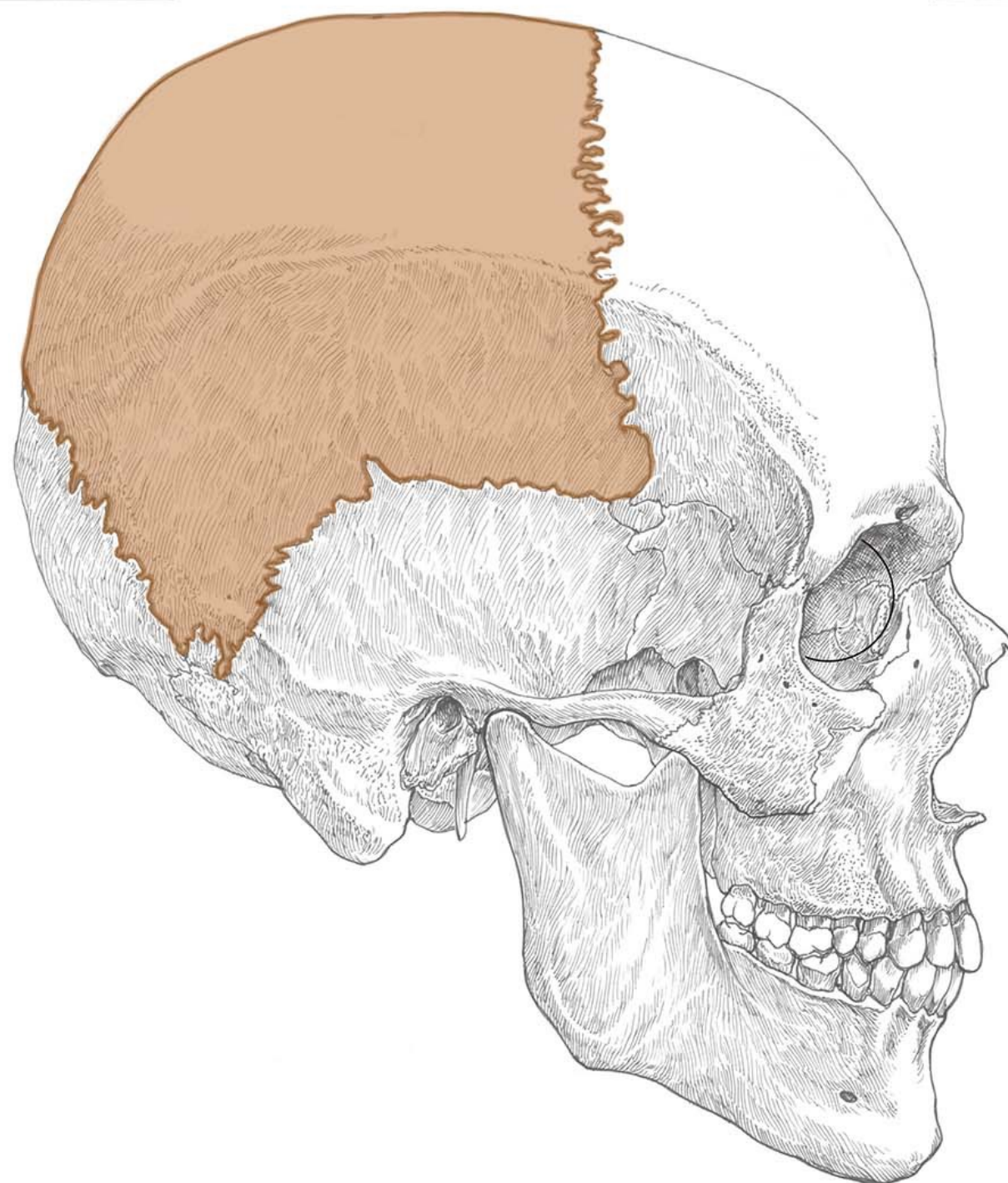

頭頂骨

40%

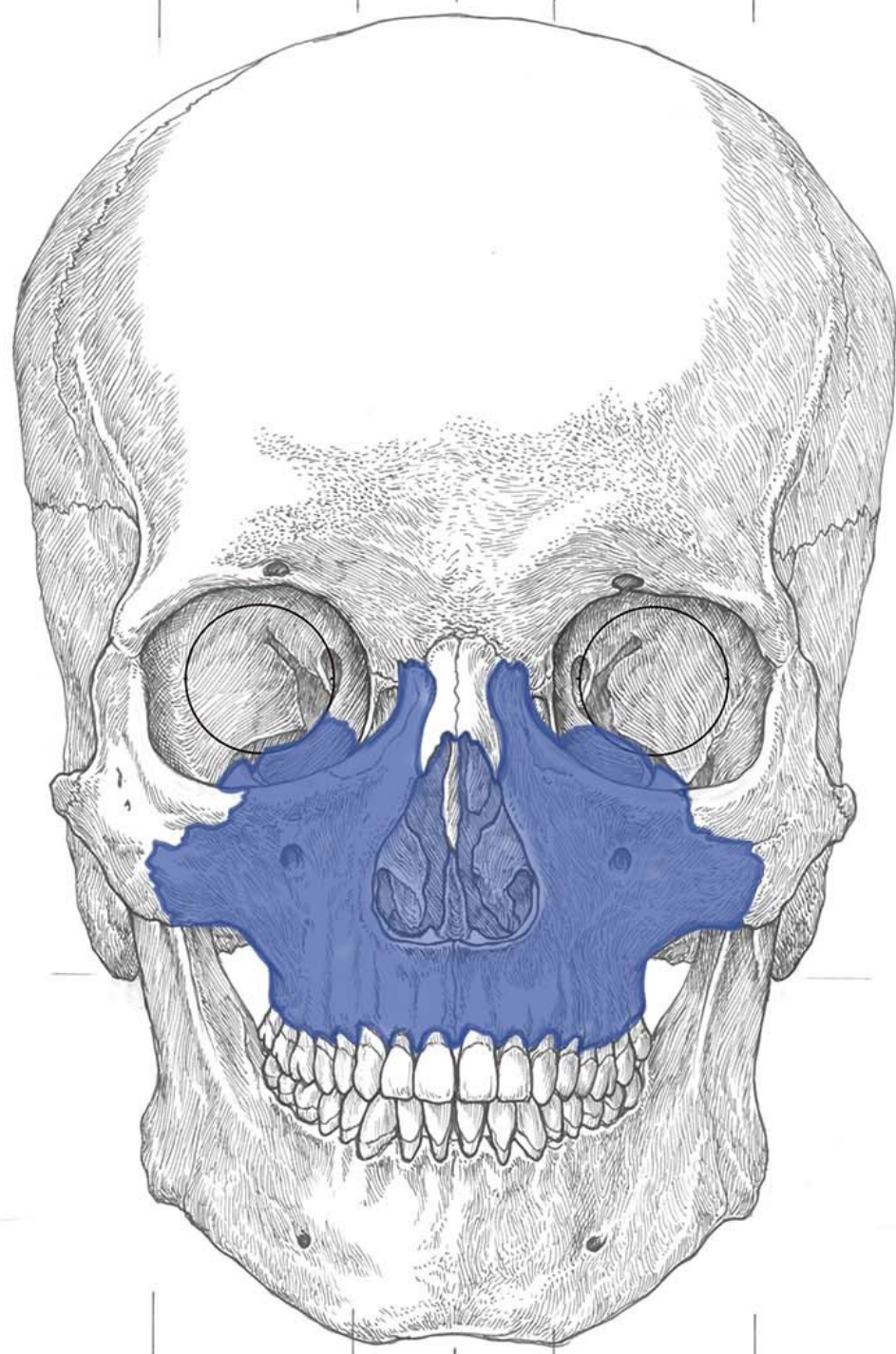

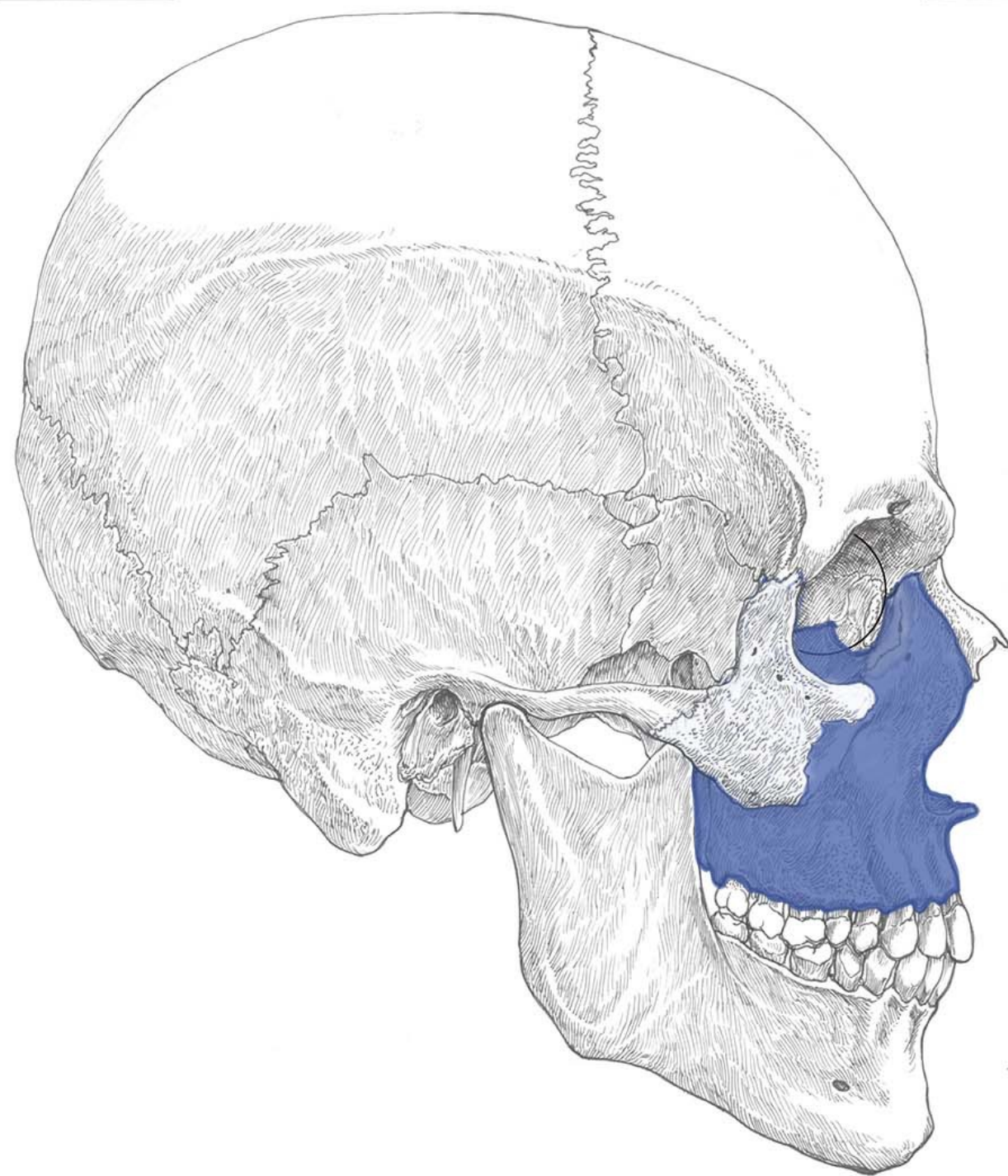

上顎骨

40%



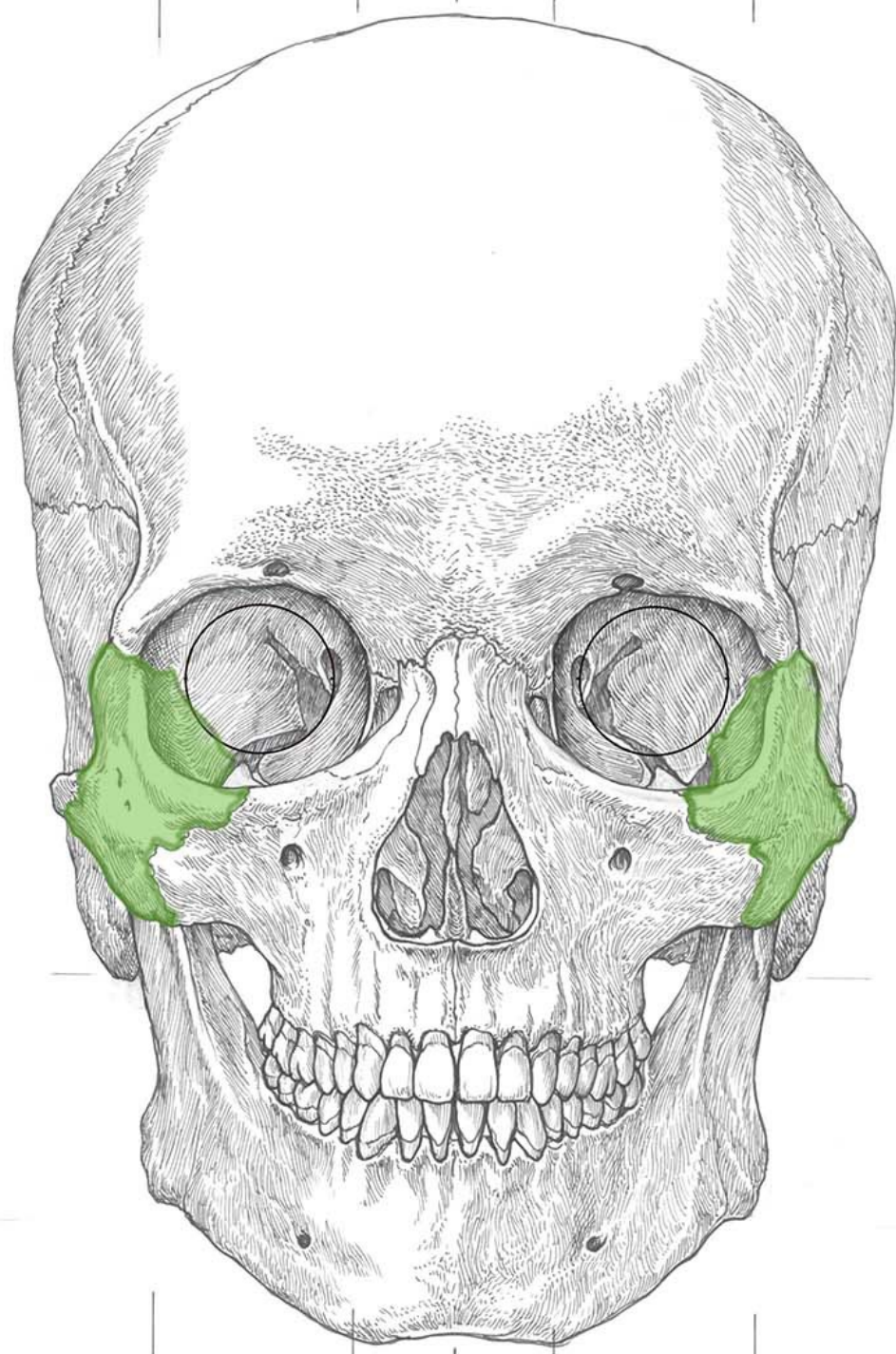

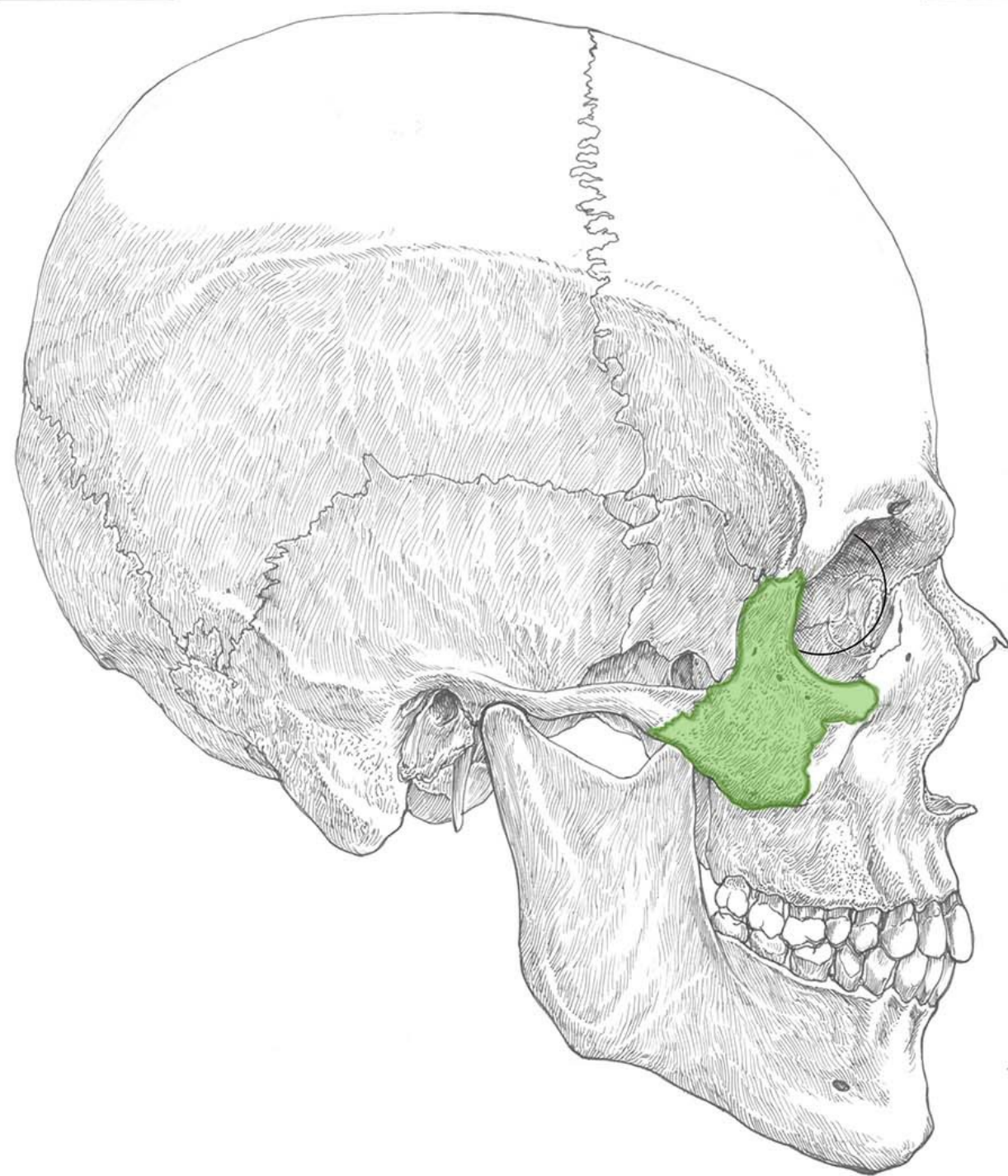

頰骨

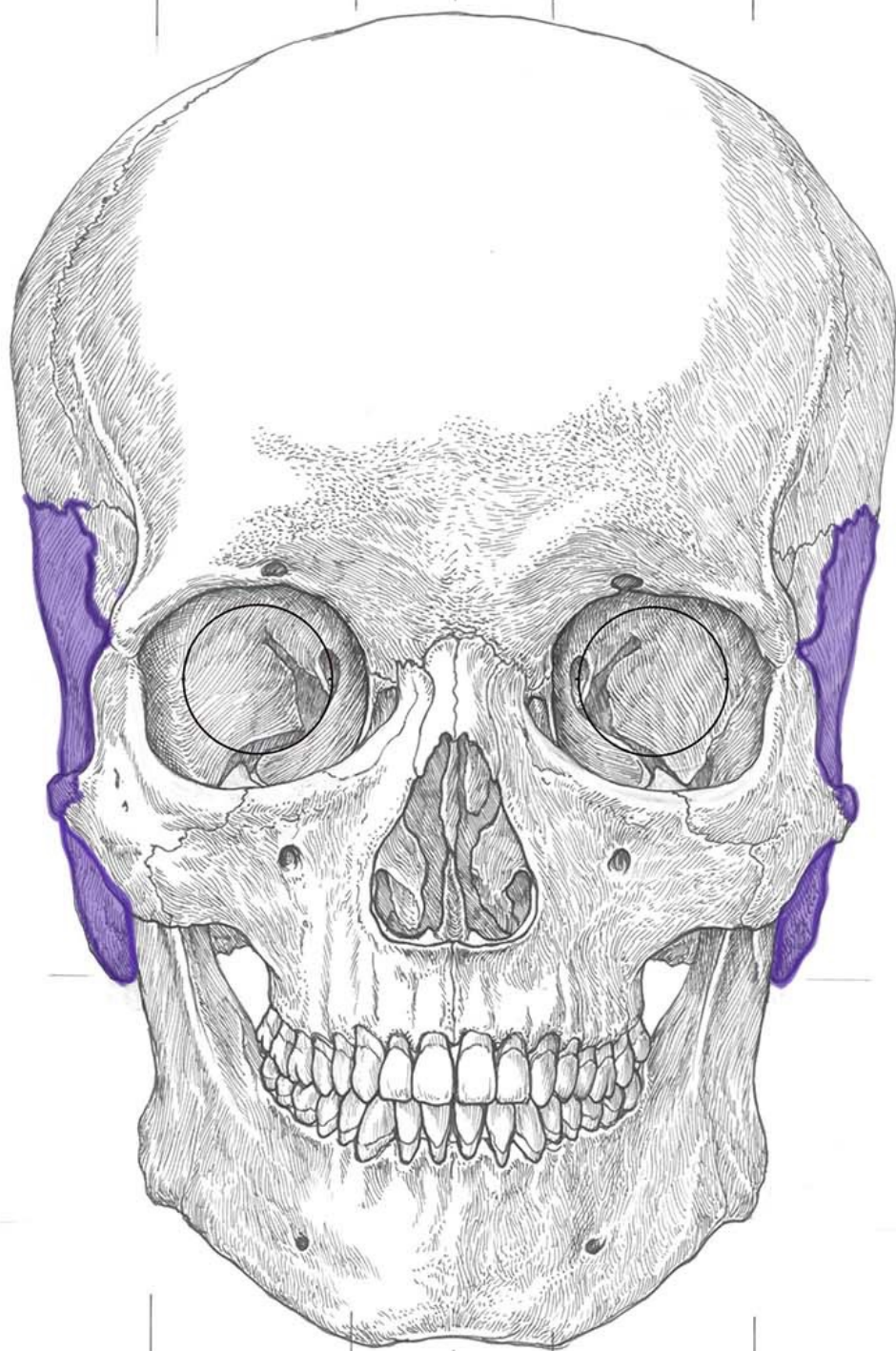

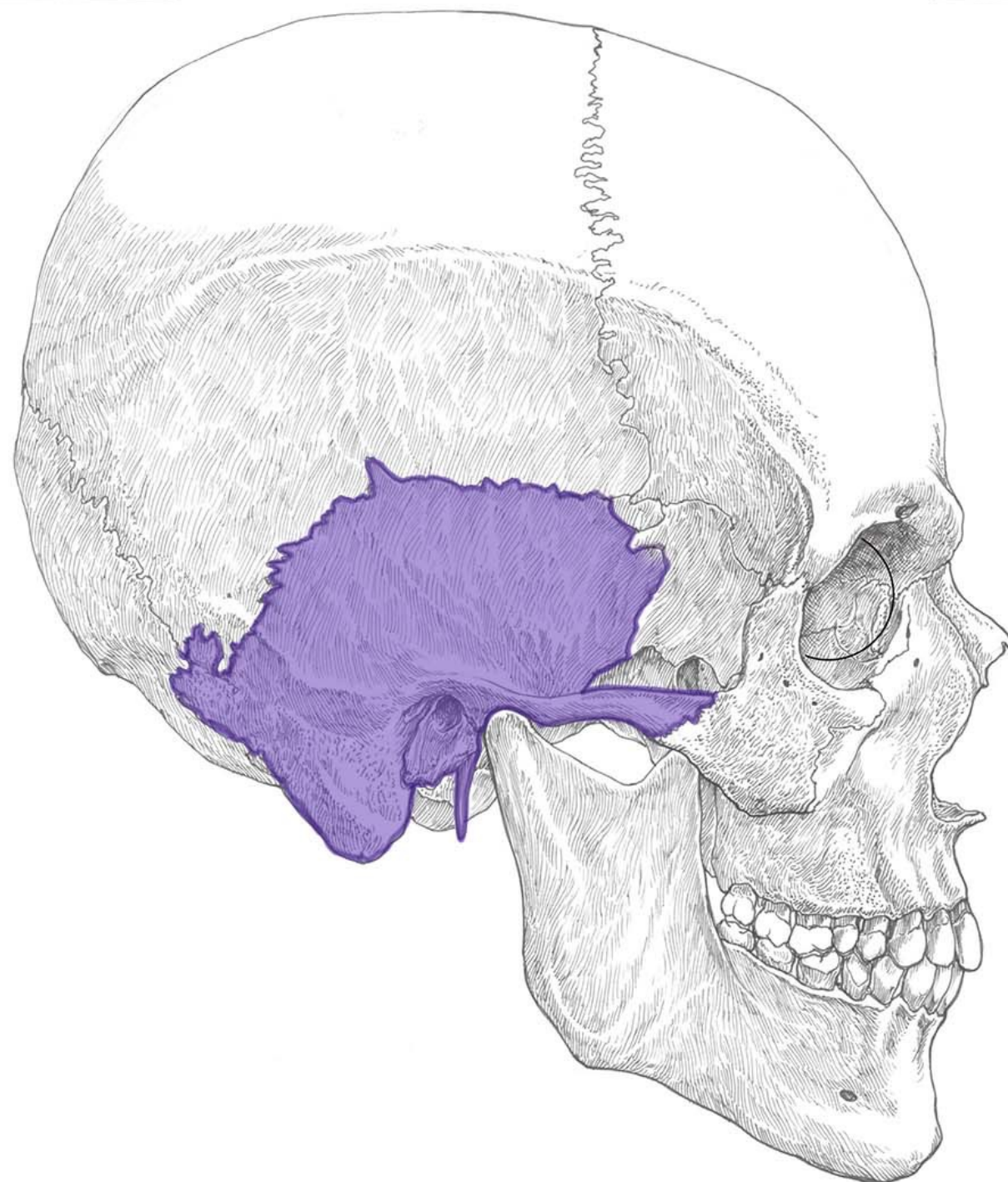

側頭骨



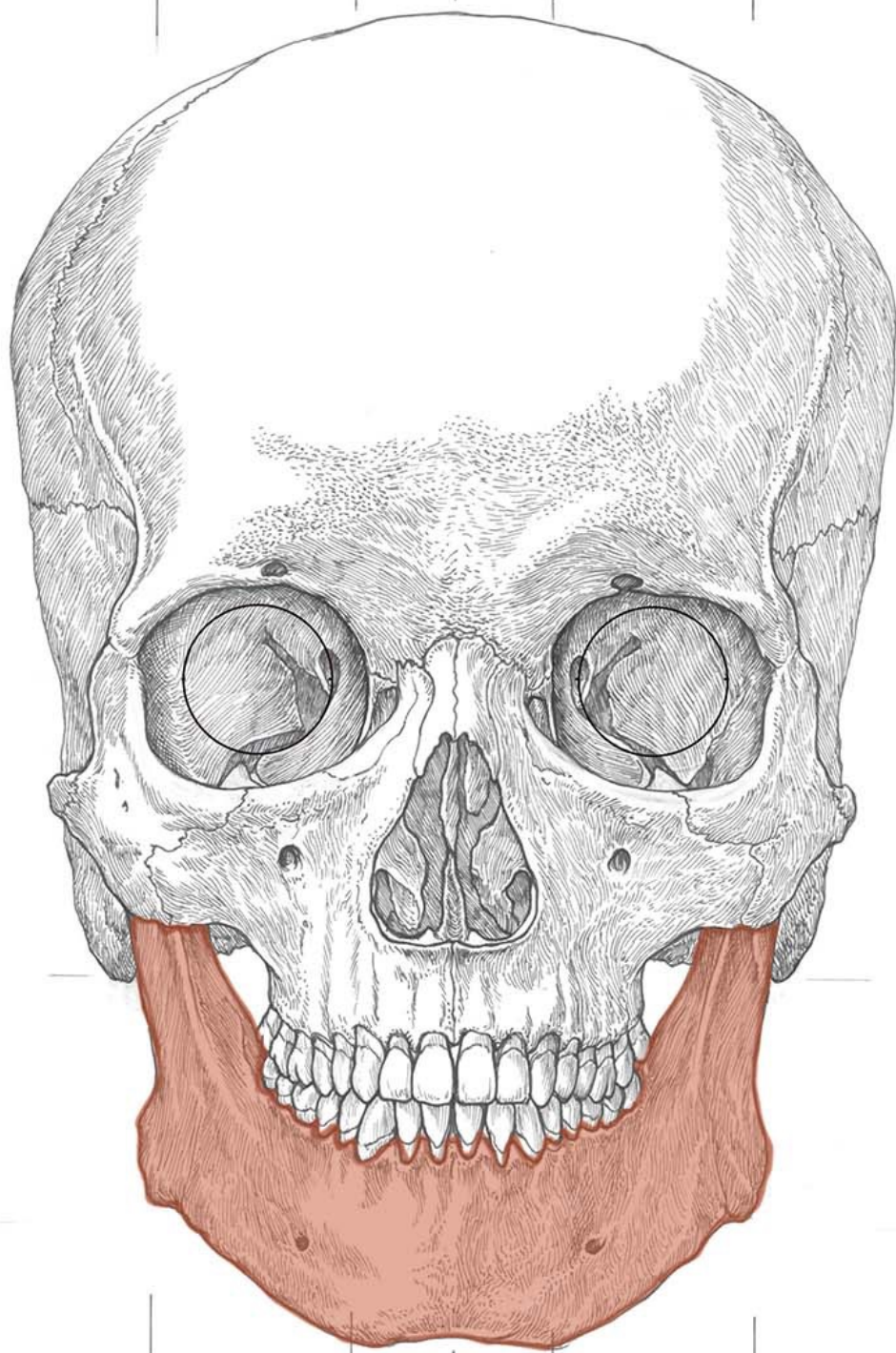

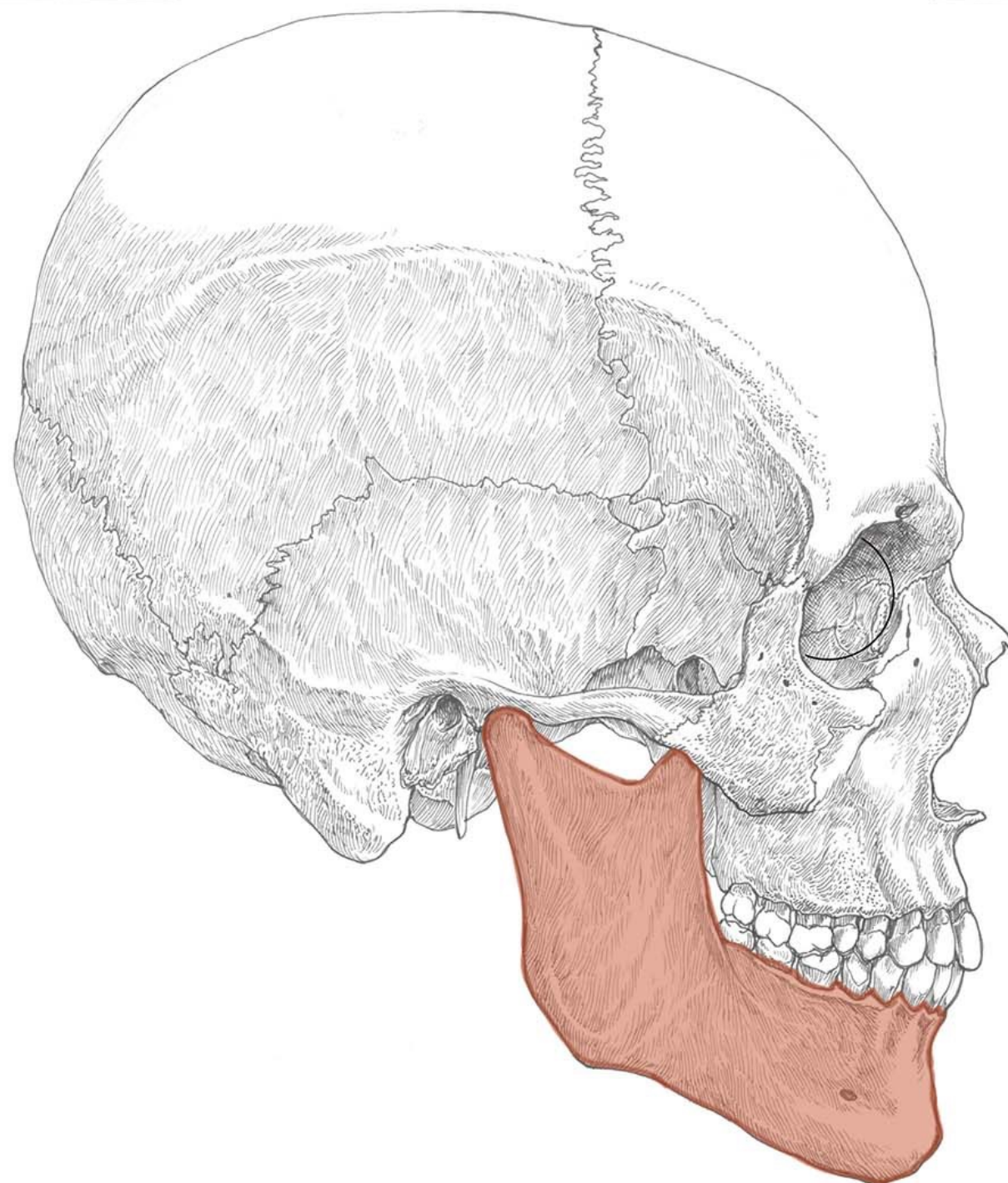

下顎骨

40%

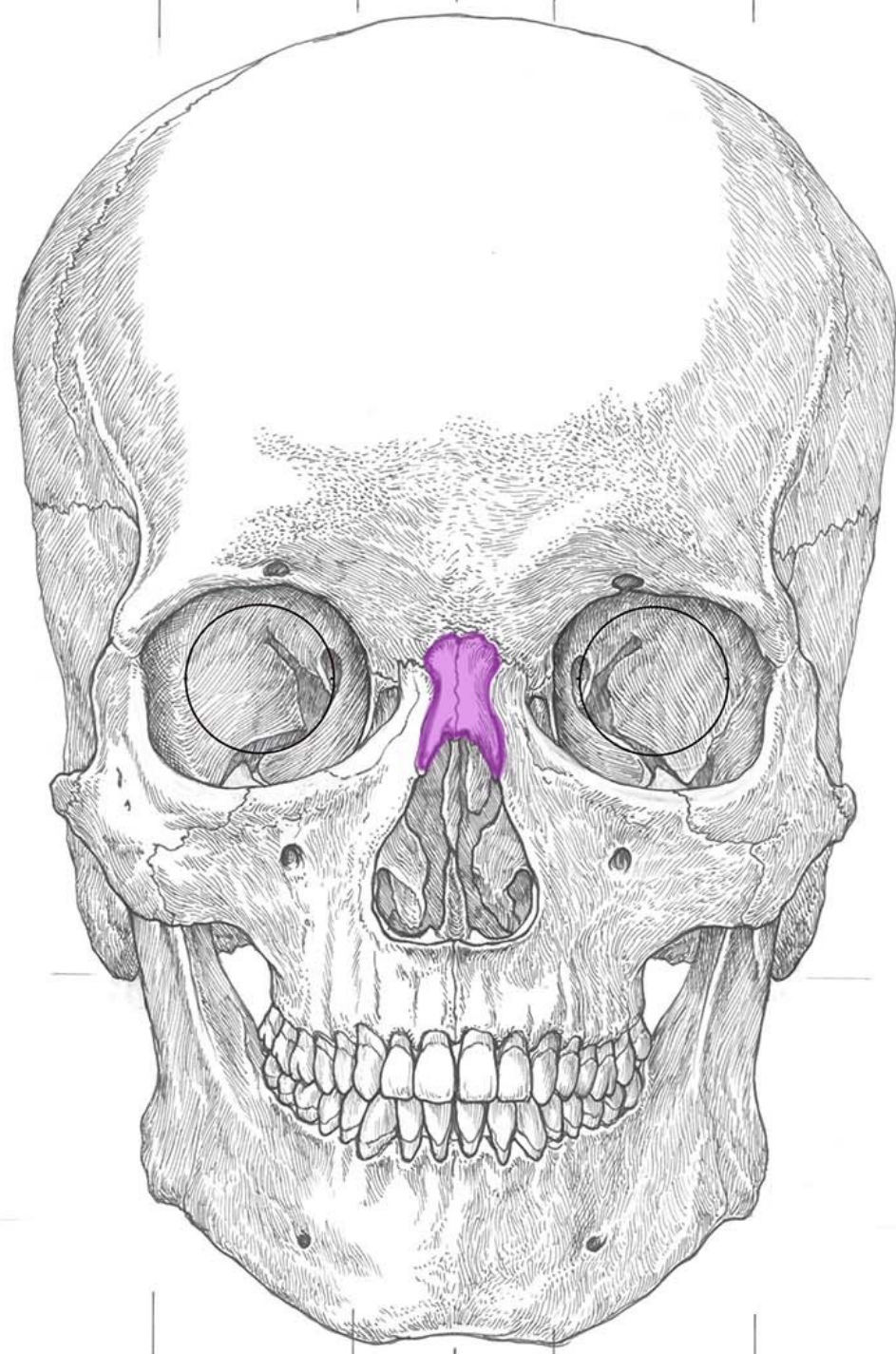

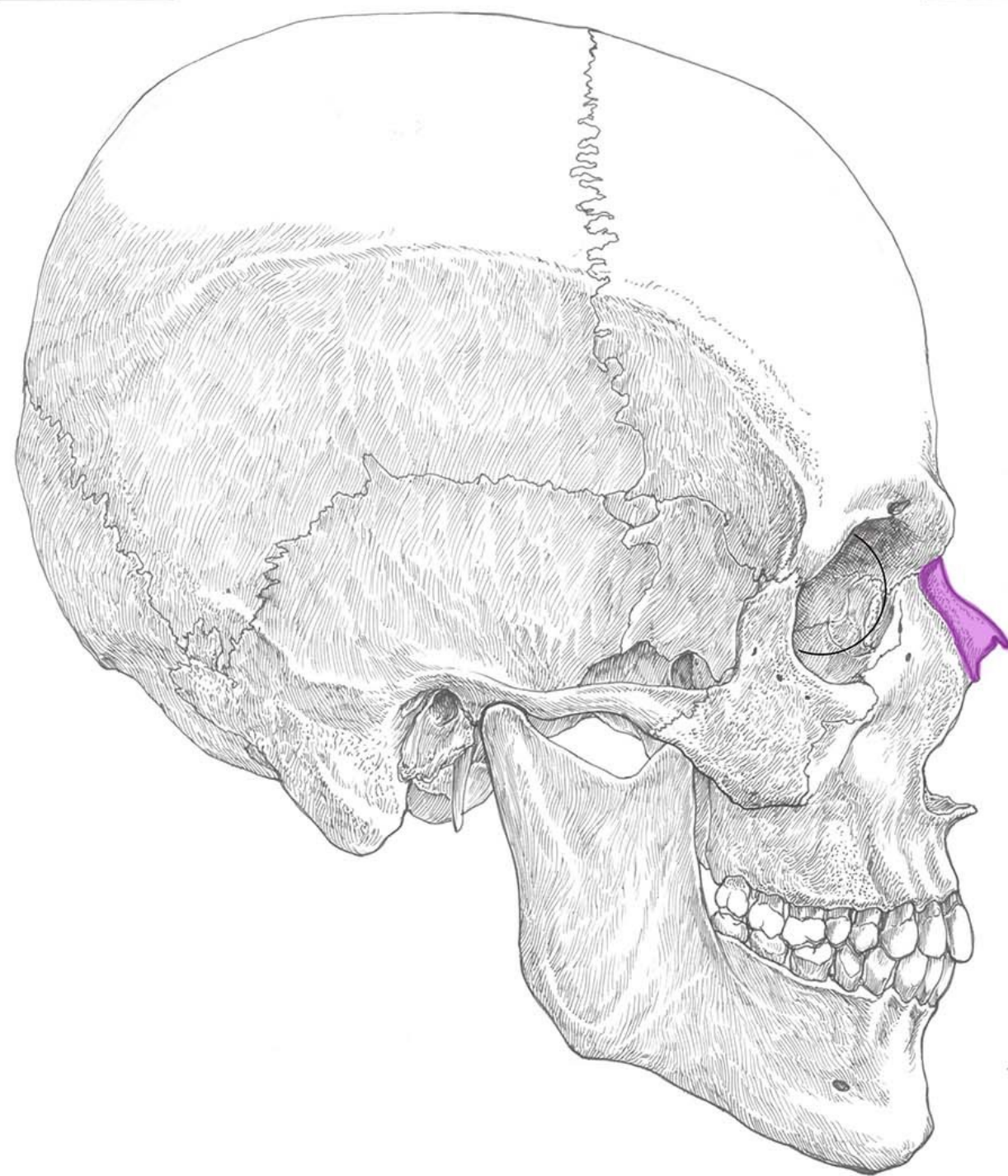

鼻骨

40%



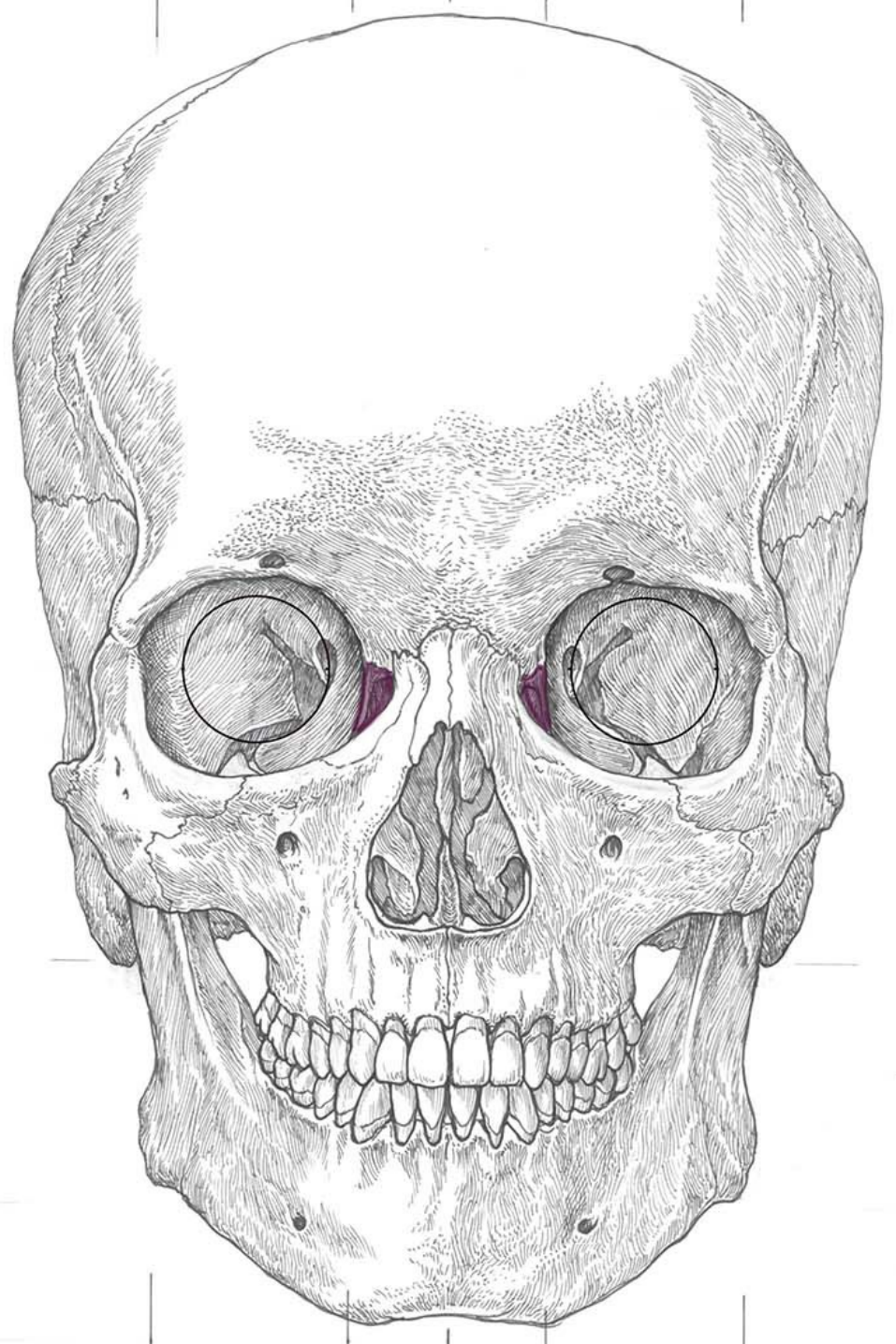

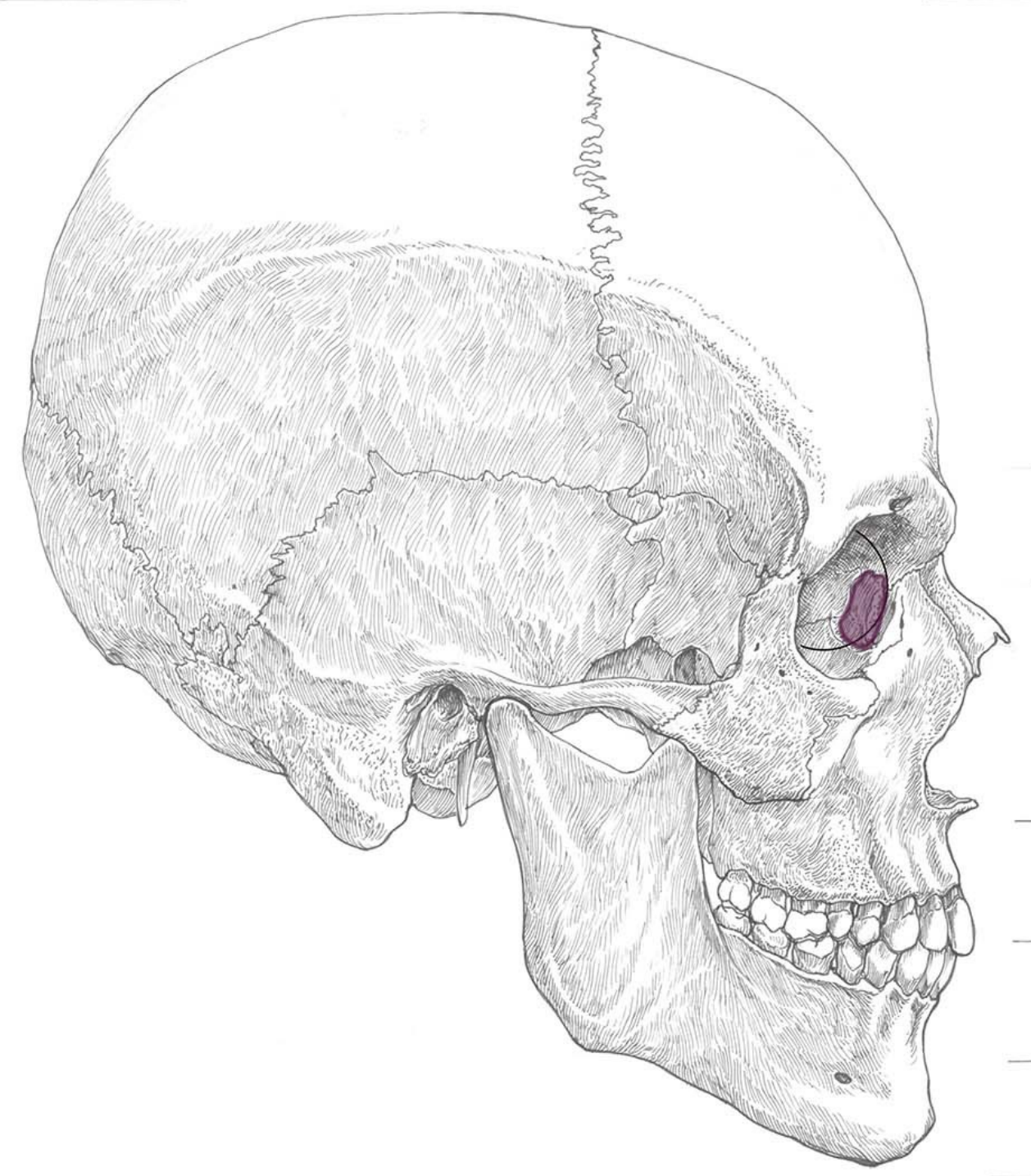

淚骨

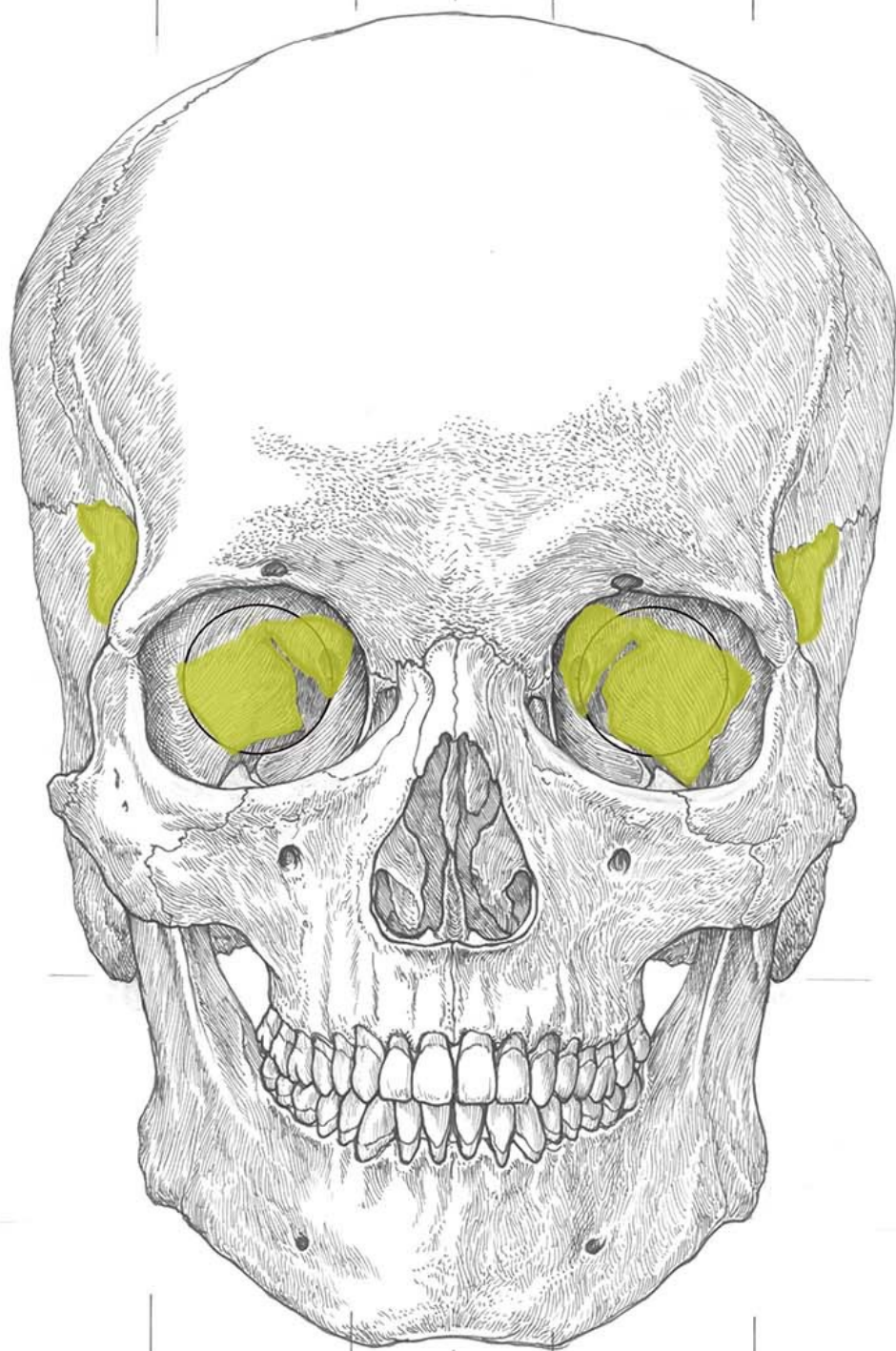

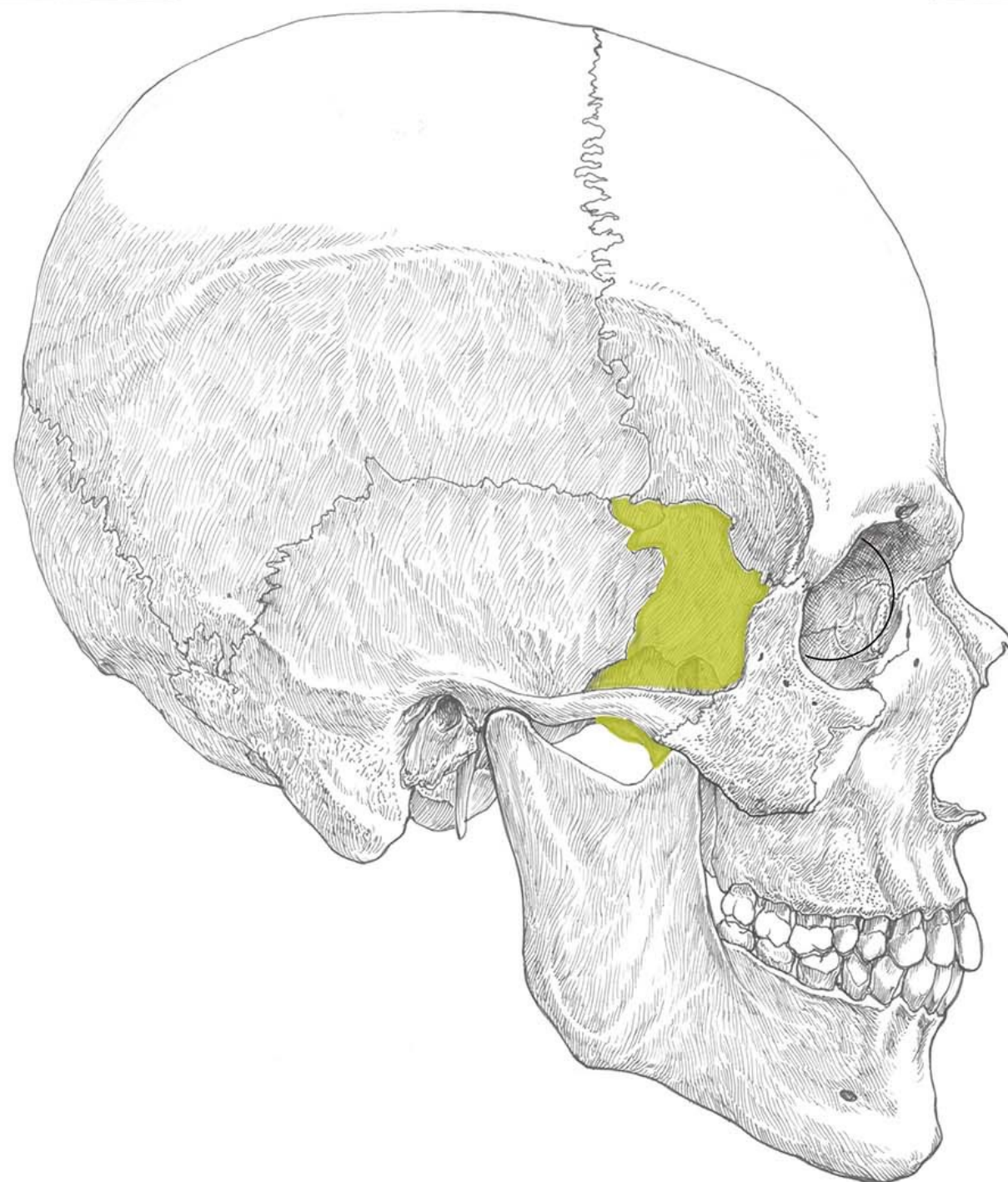

蝶形骨

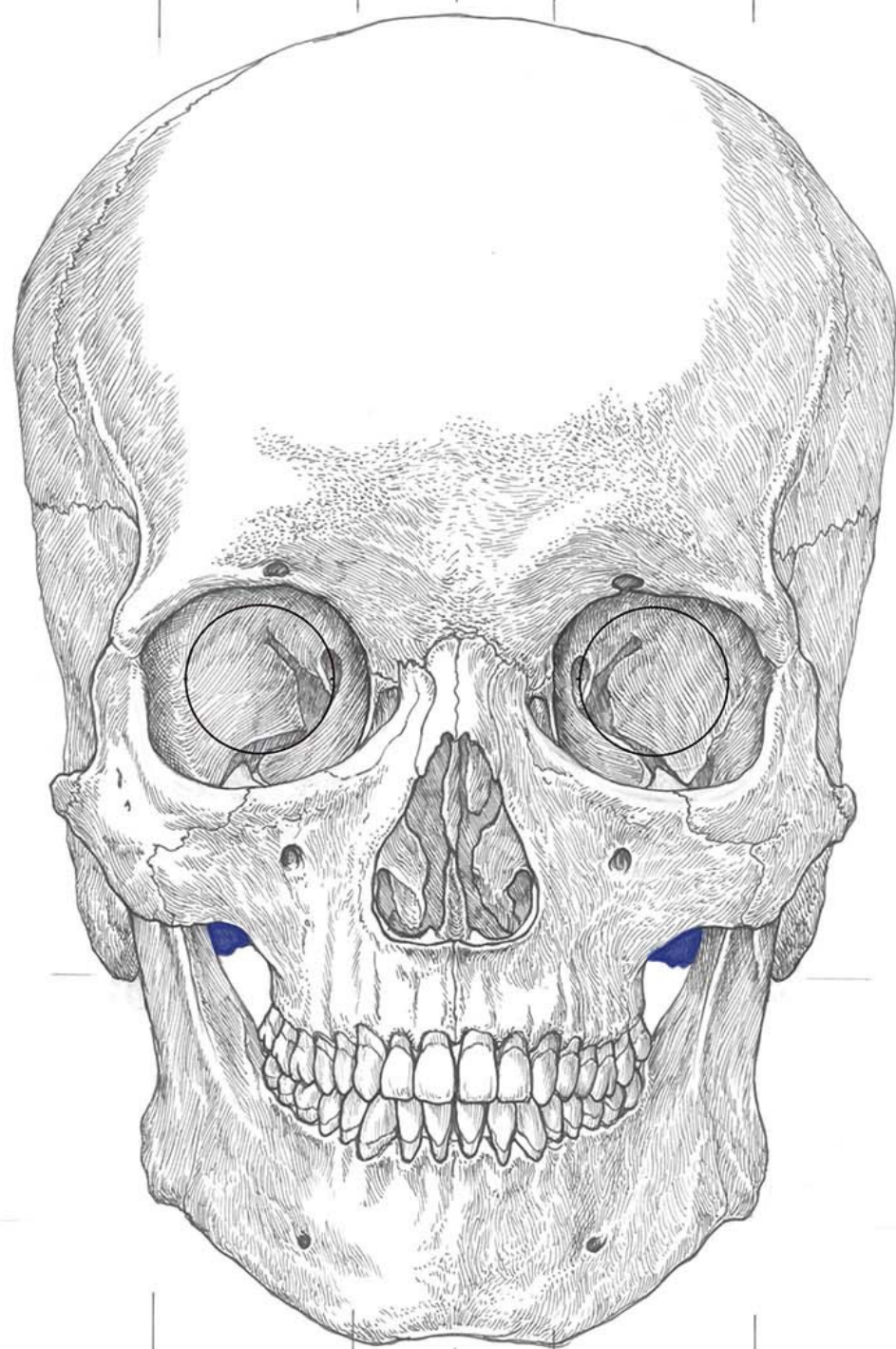

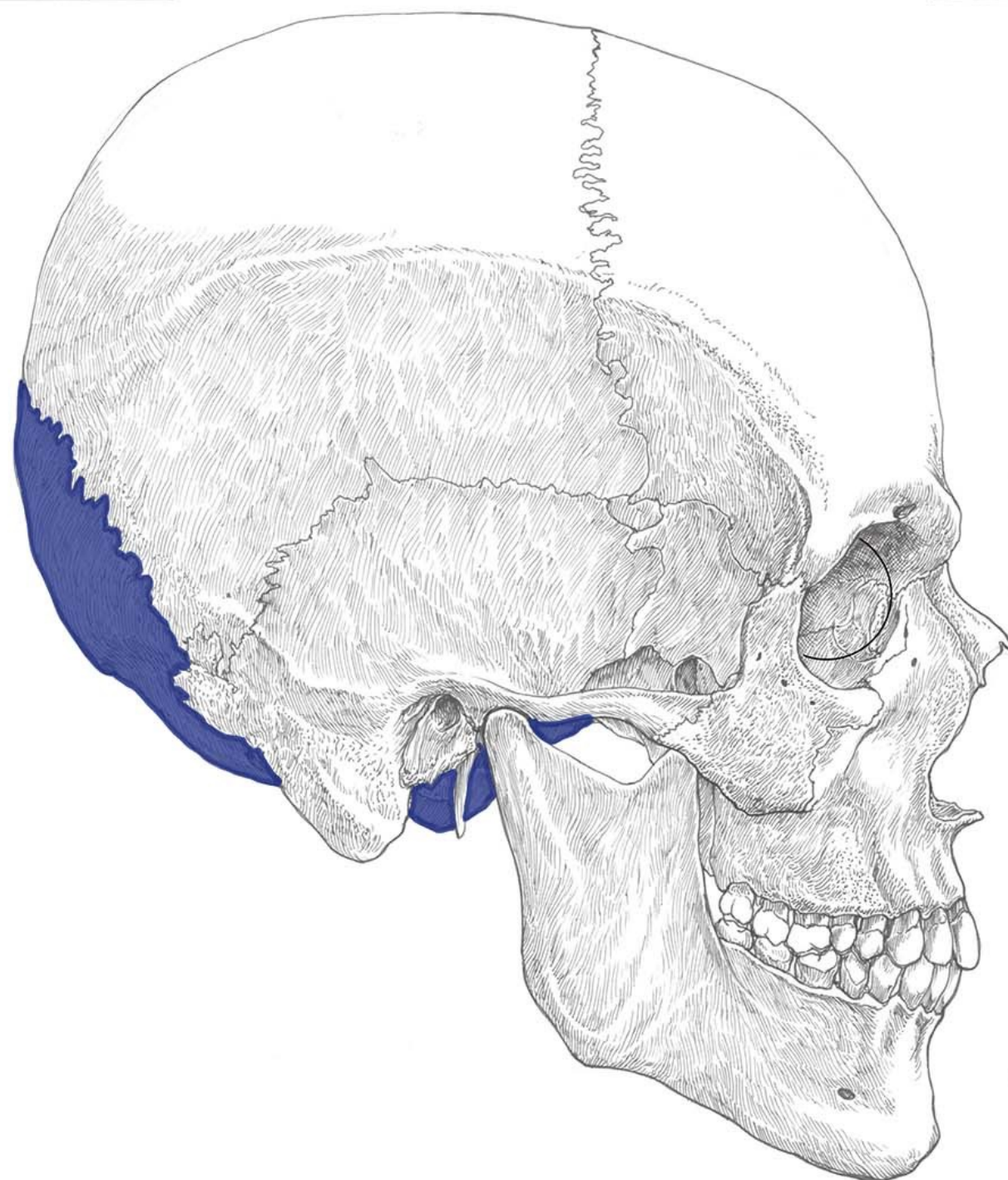

後頭骨

40%



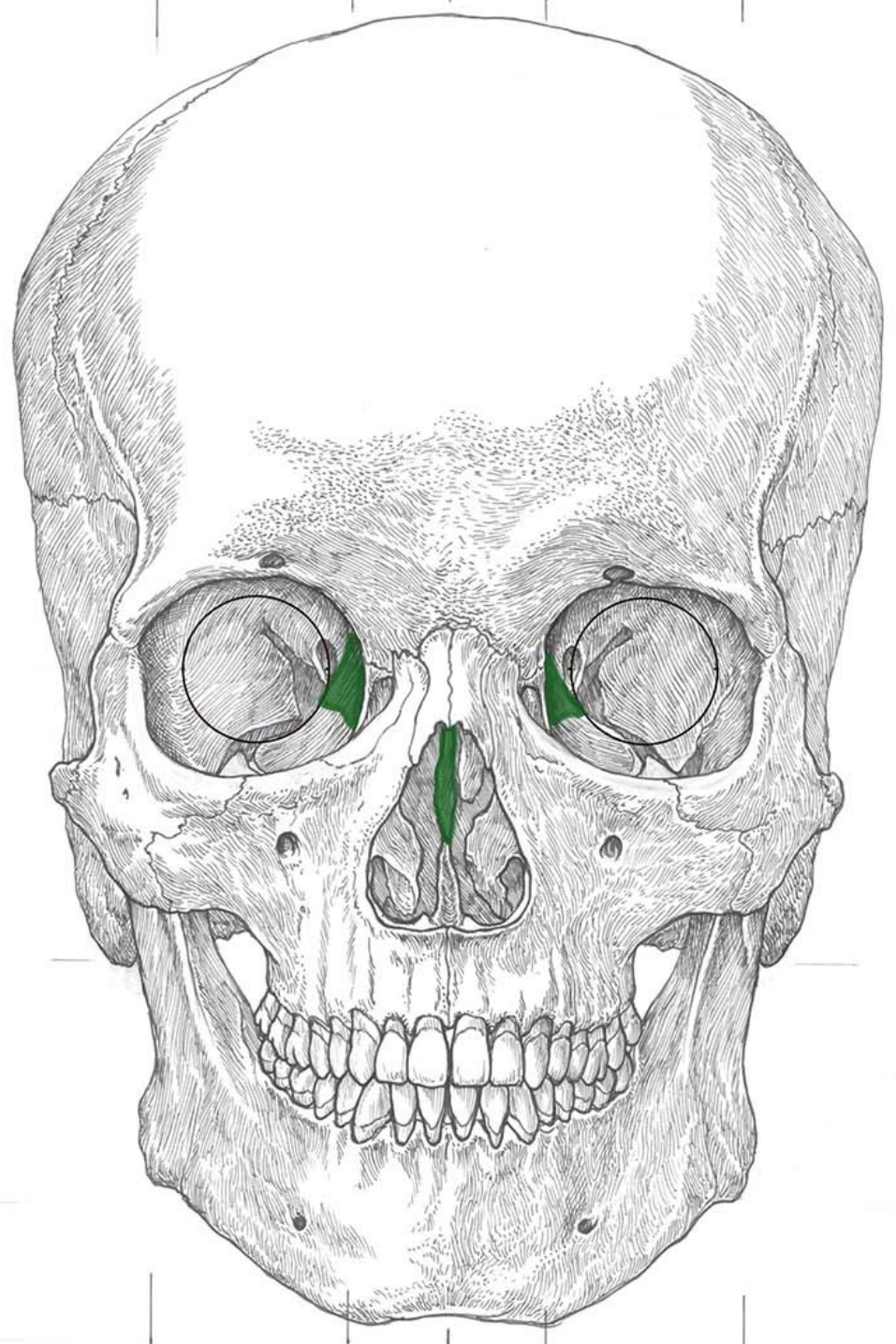

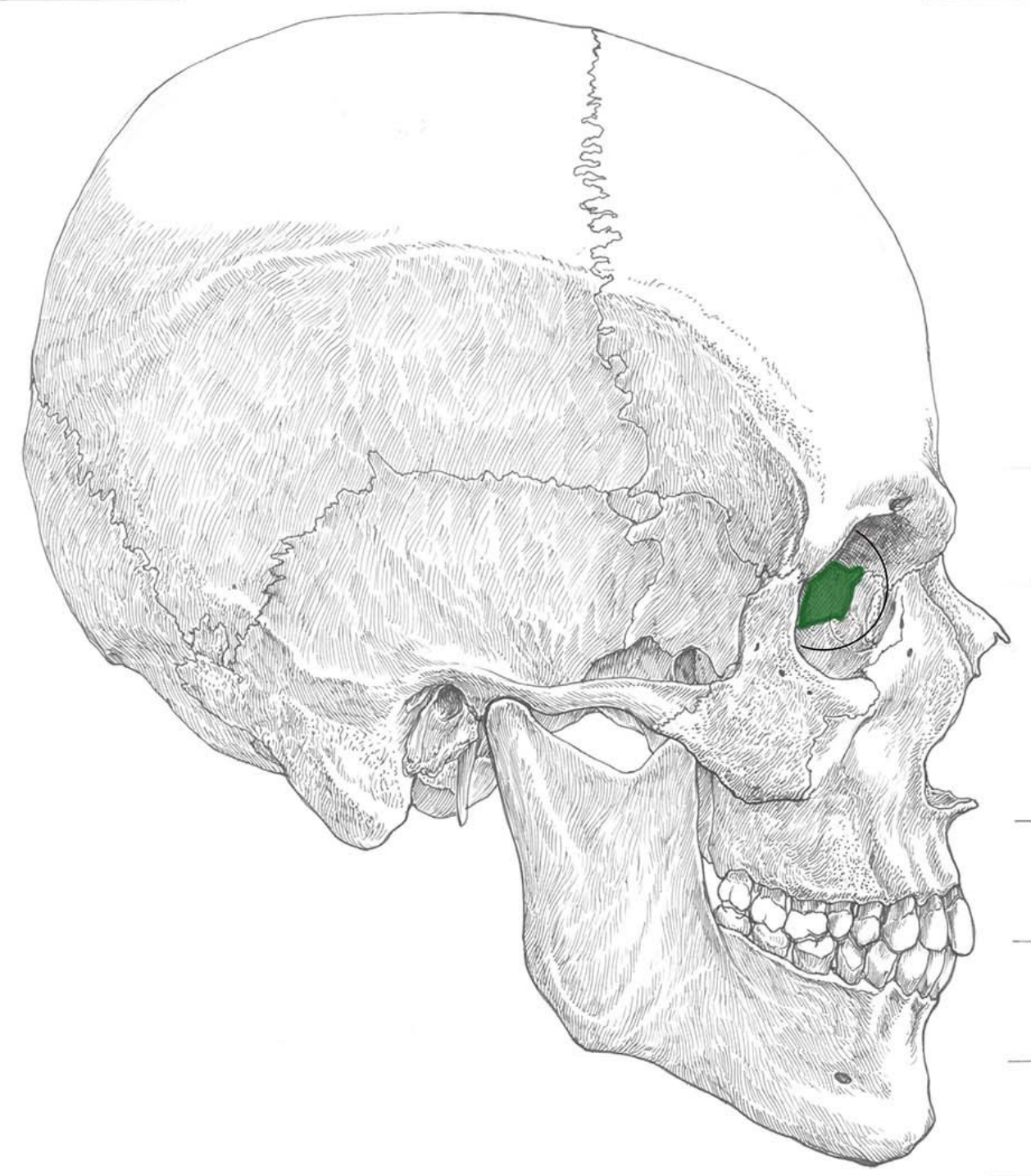

篩骨



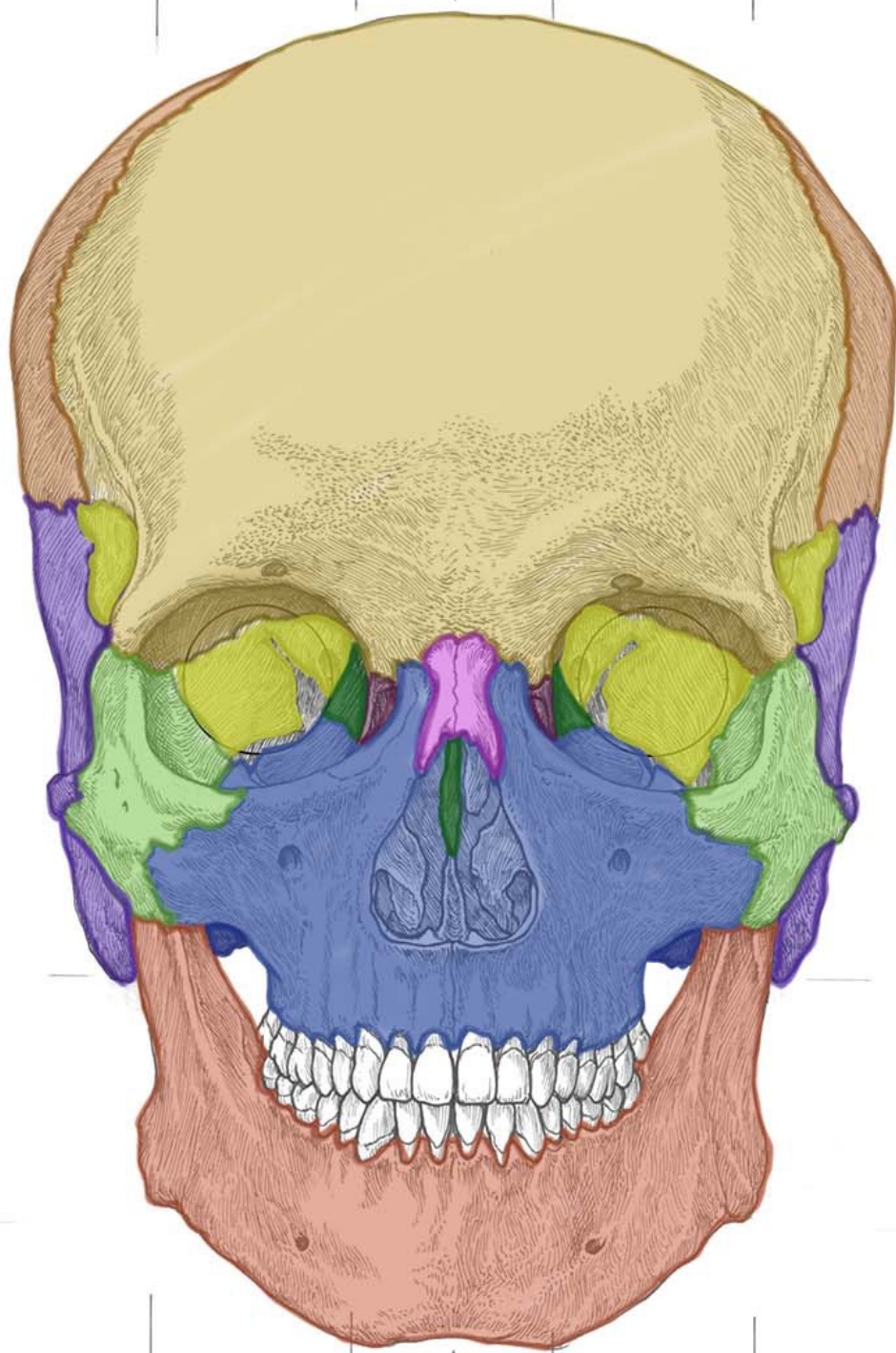

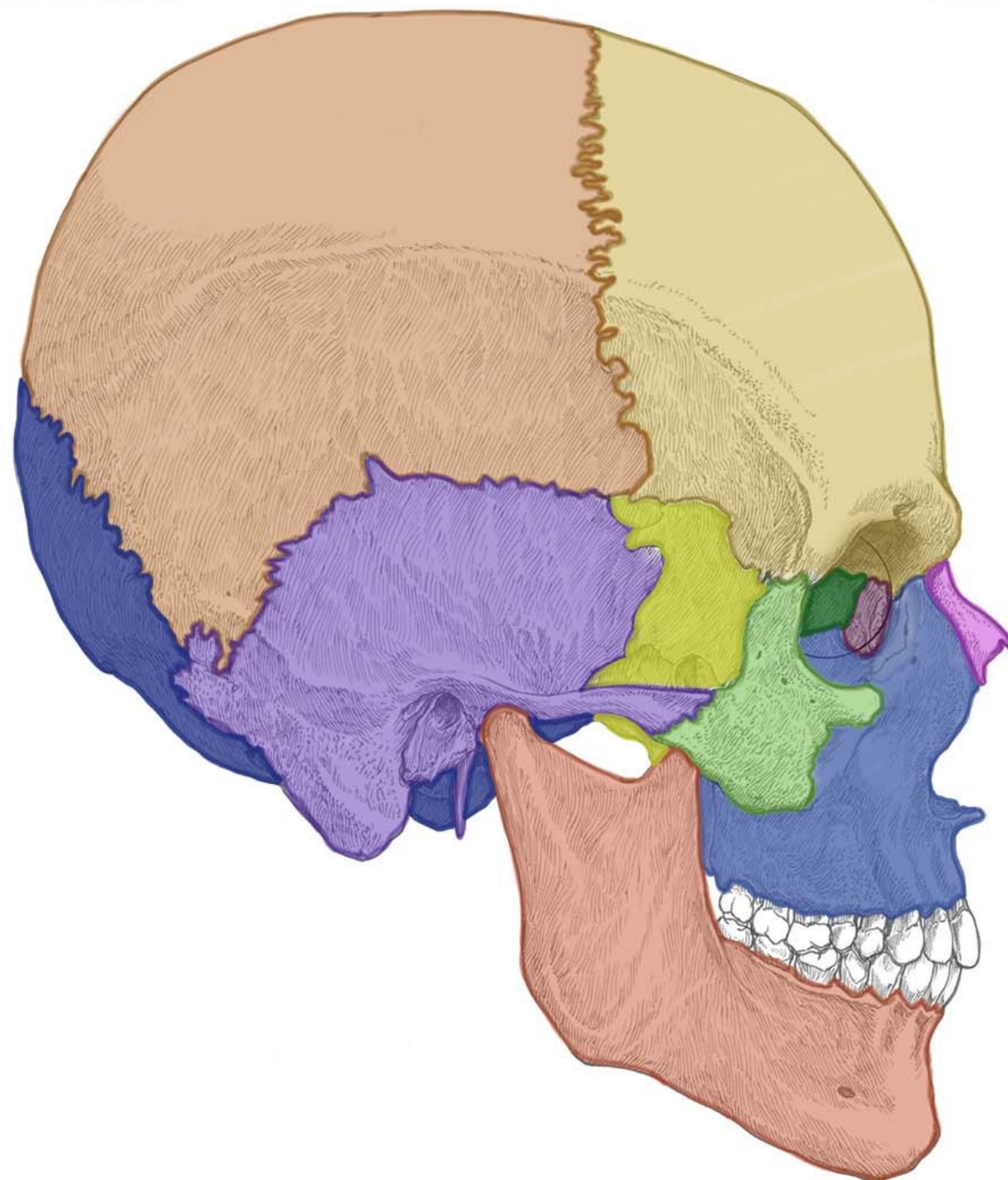

頭蓋骨の部位の色分け