# 人体 足の筋肉図

制作：小田 隆



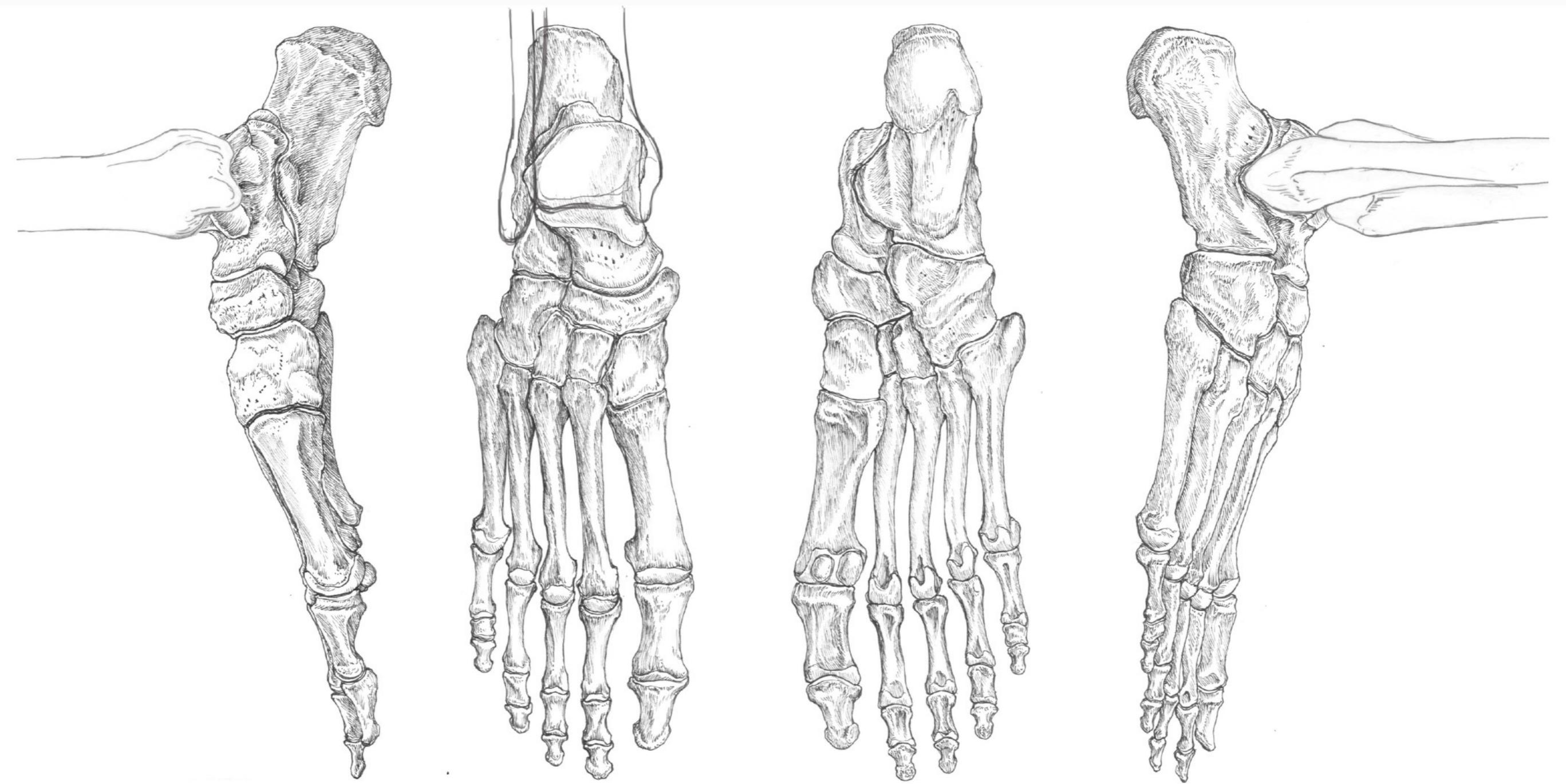

足の骨格



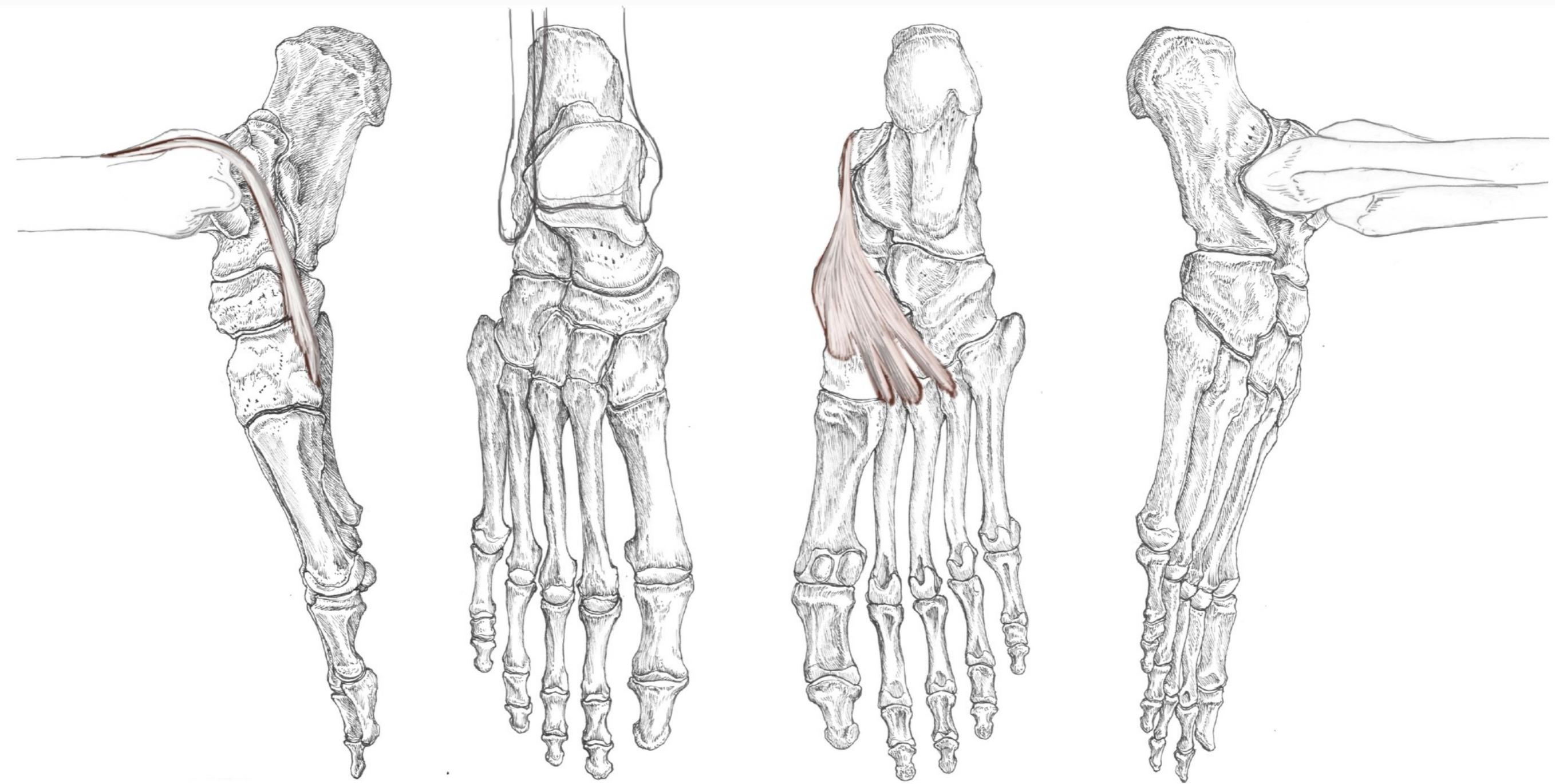

後脛骨筋の停止腱



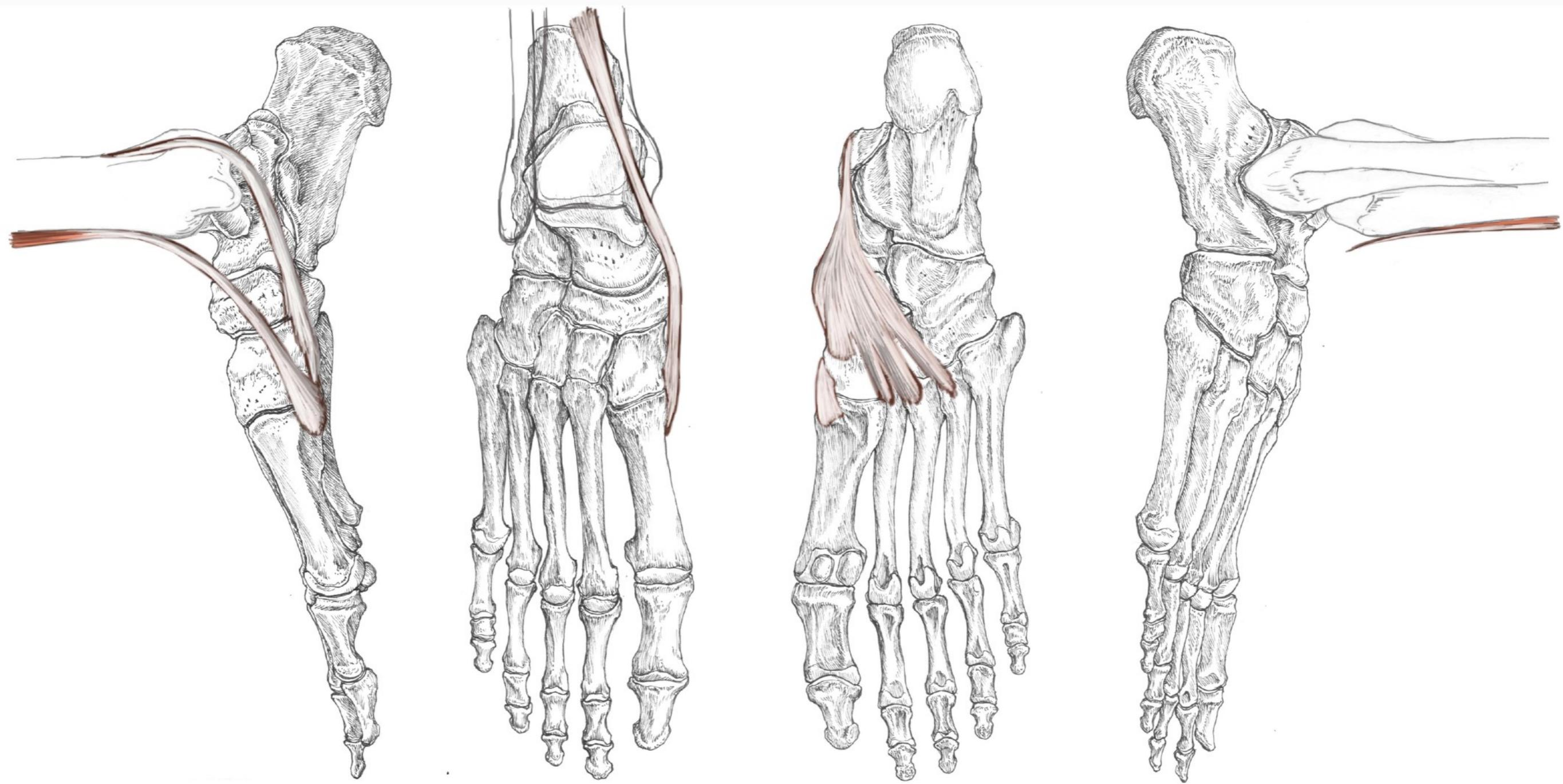

前脛骨筋の停止腱

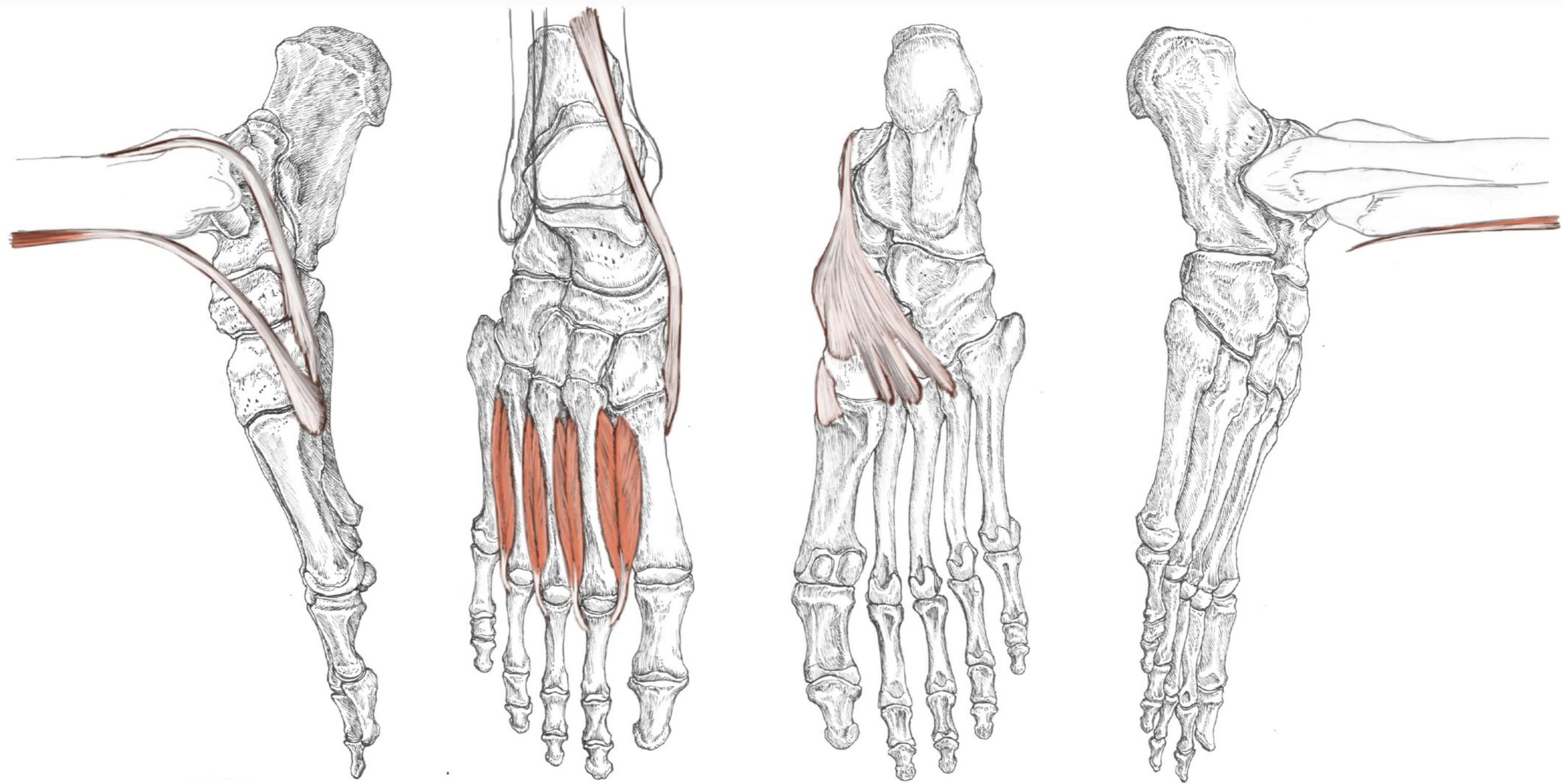

骨間筋

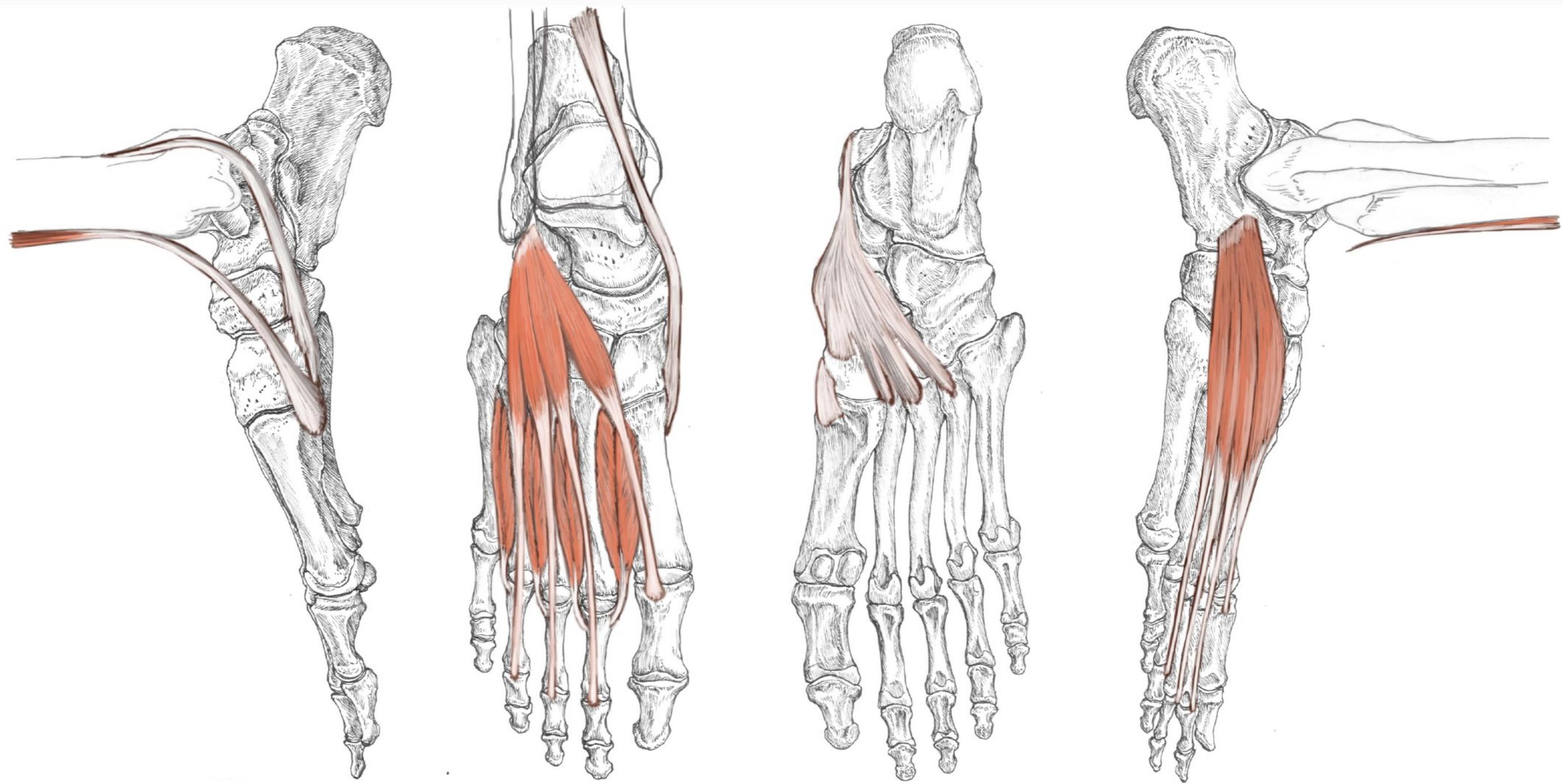

短母趾伸筋

短趾伸筋



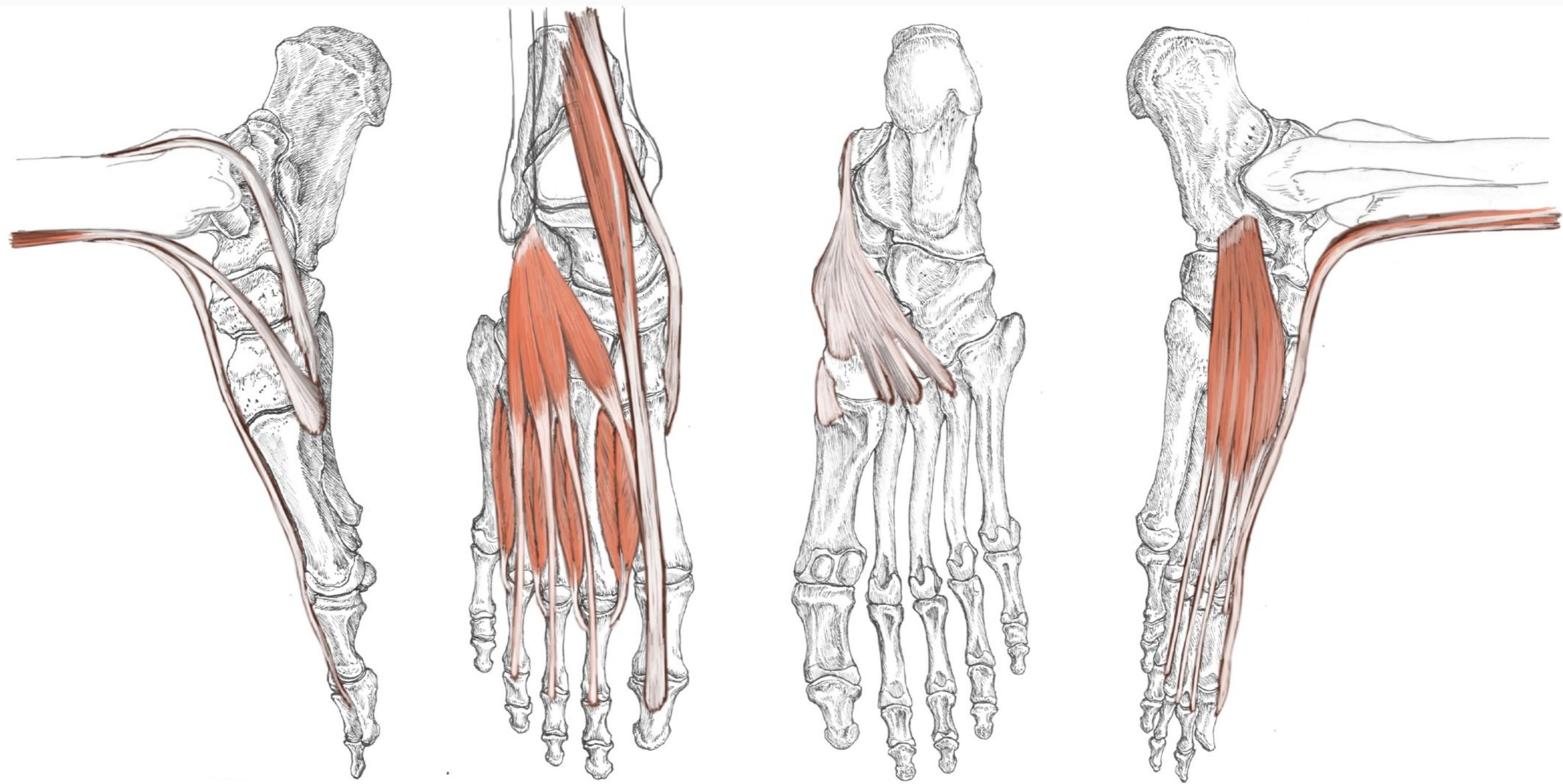

長母趾伸筋の停止腱



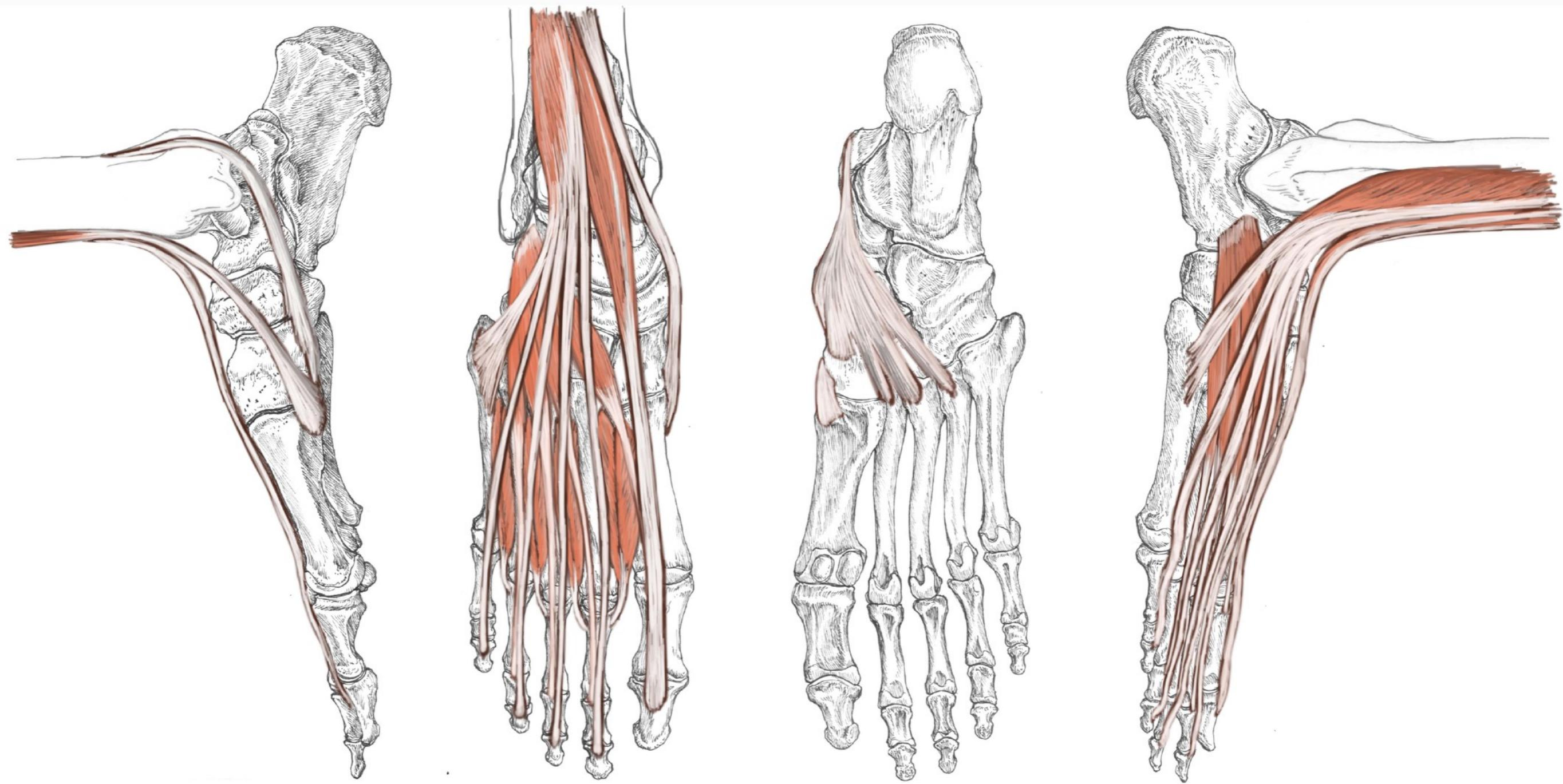

長趾伸筋・第三腓骨筋の停止腱



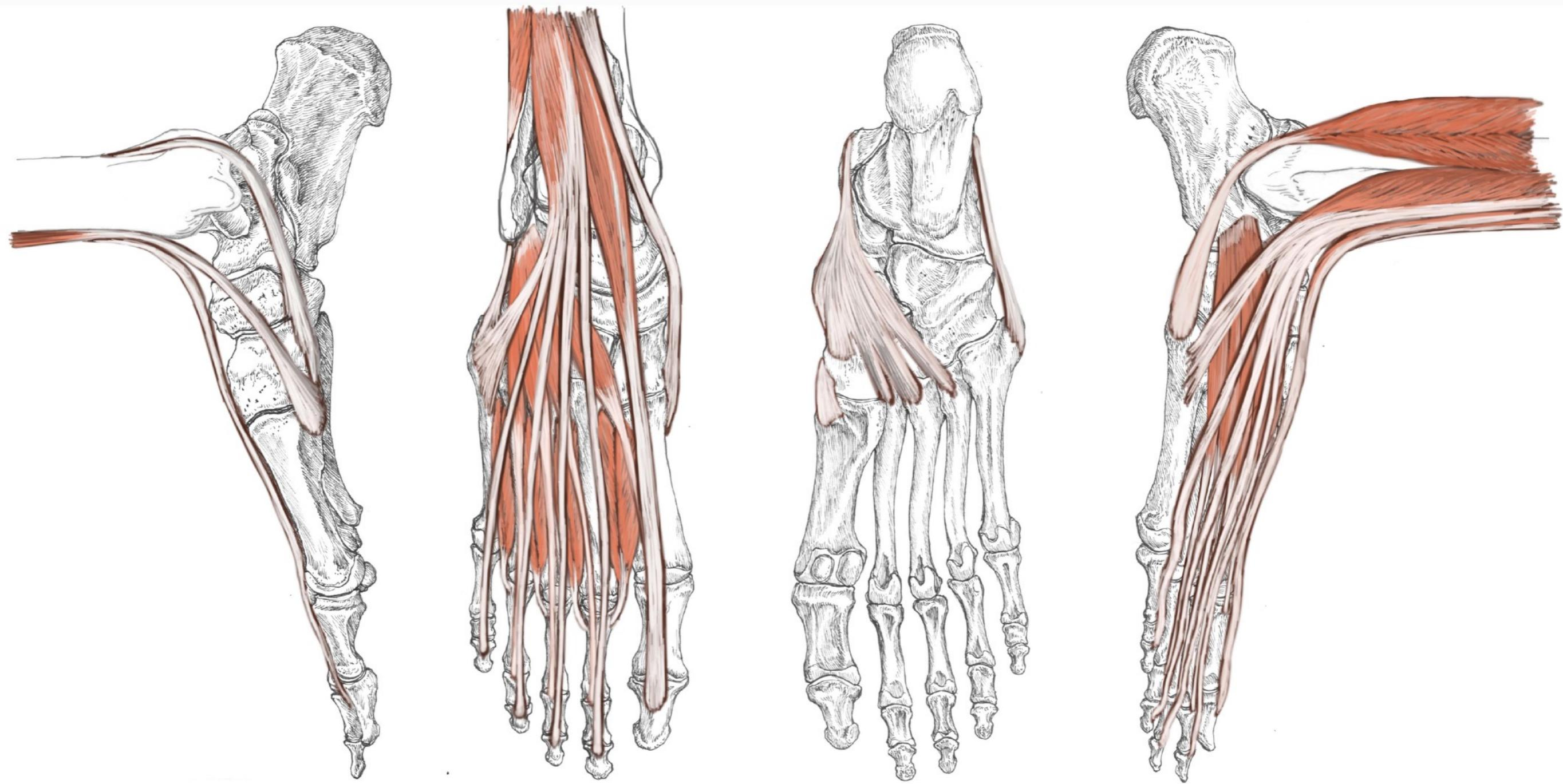

短腓骨筋の停止腱



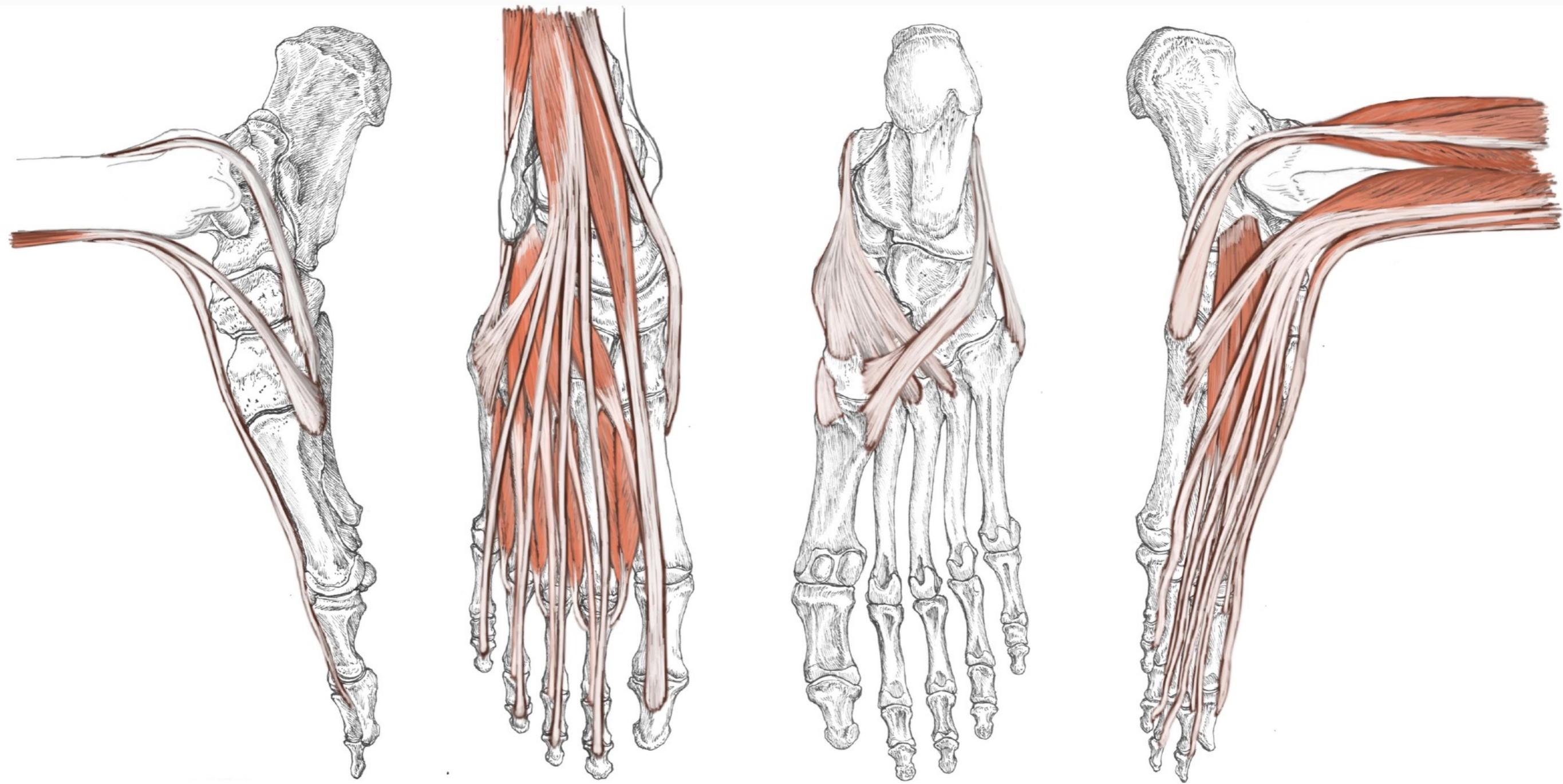

長腓骨筋の停止腱



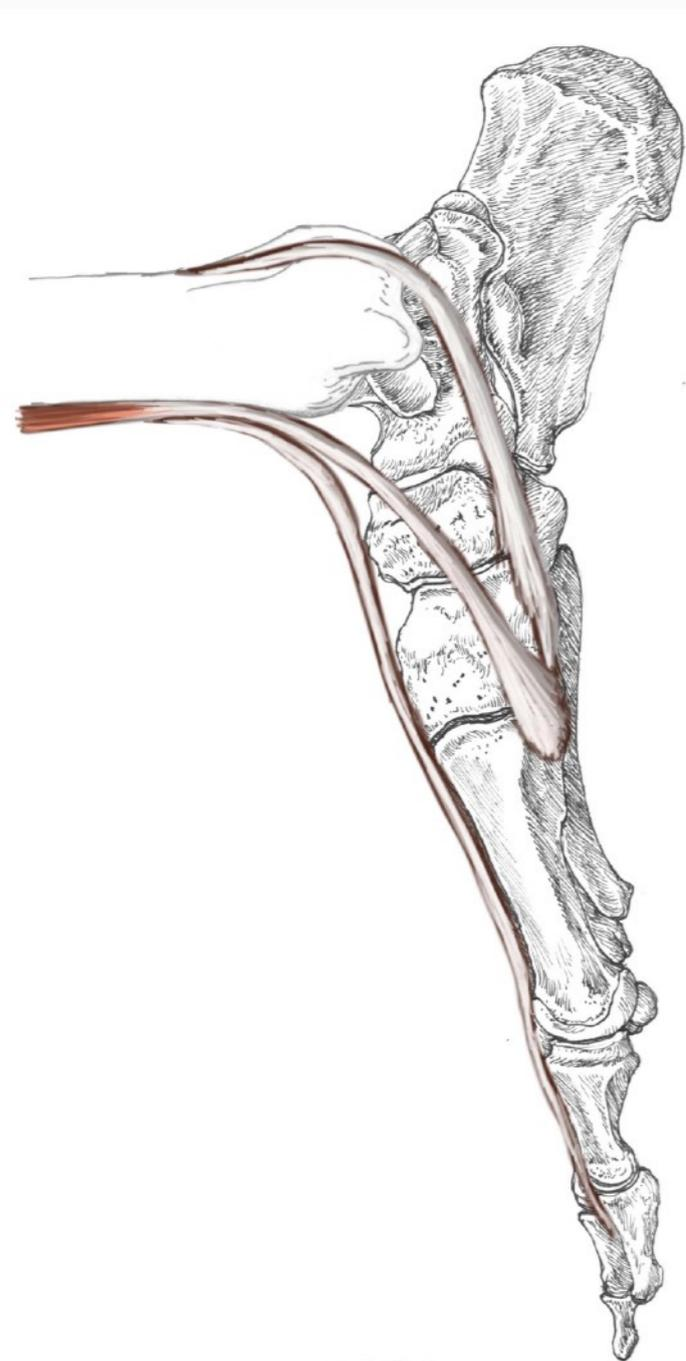

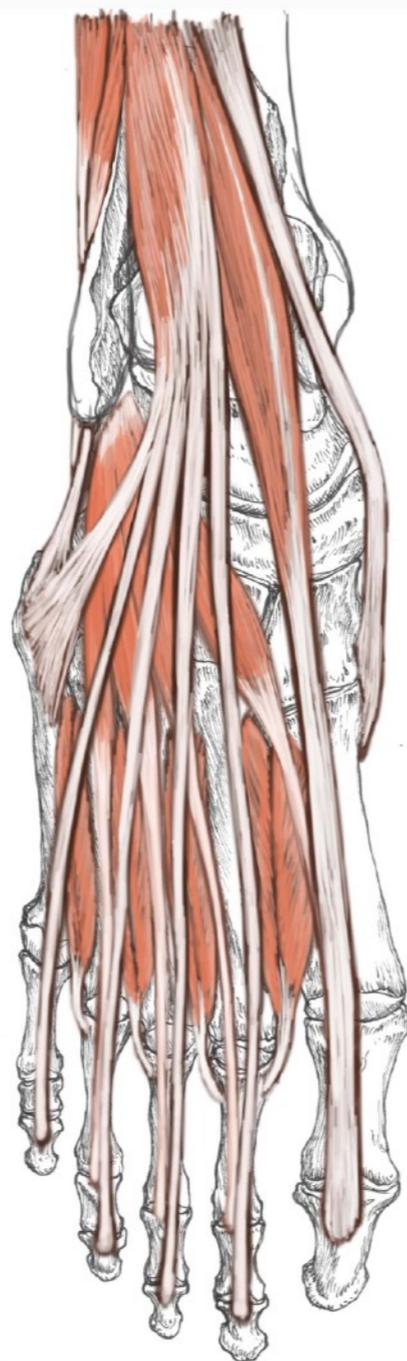

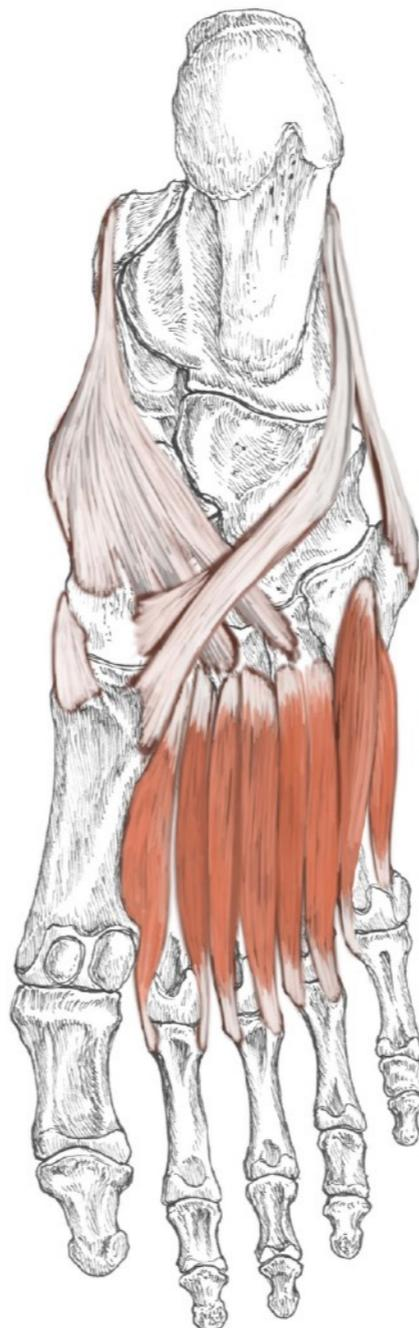

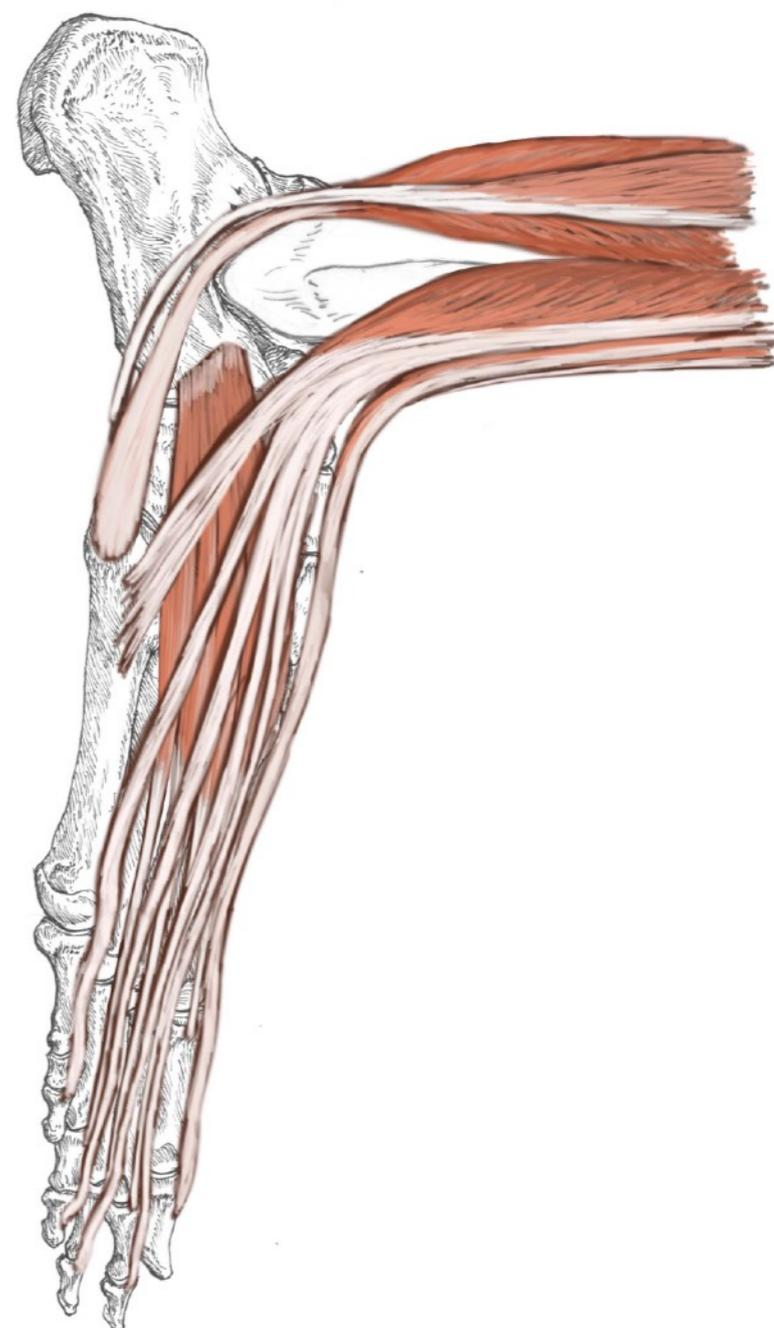

背側骨間筋

底側骨間筋

小趾對立筋



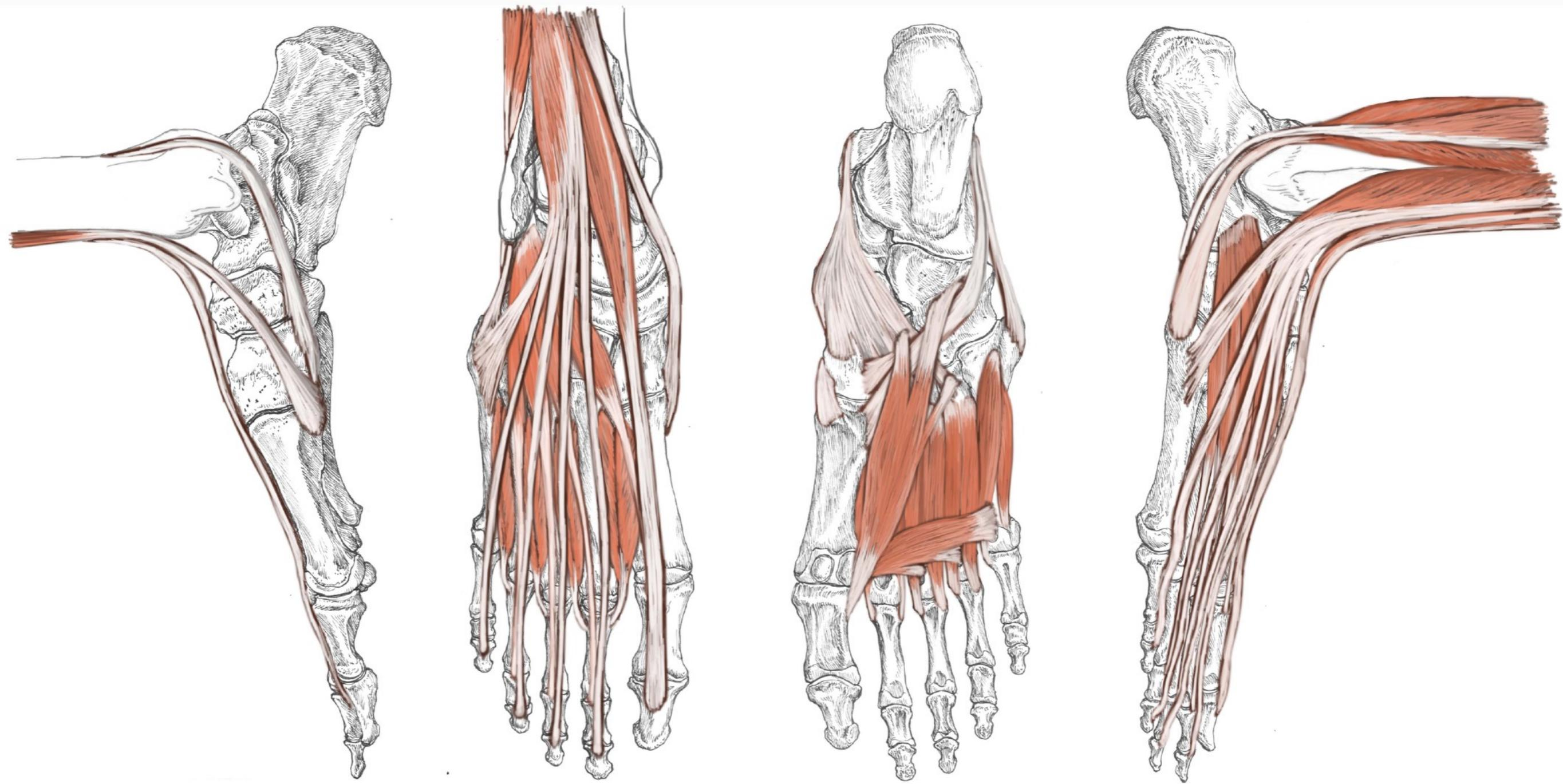

母趾内転筋



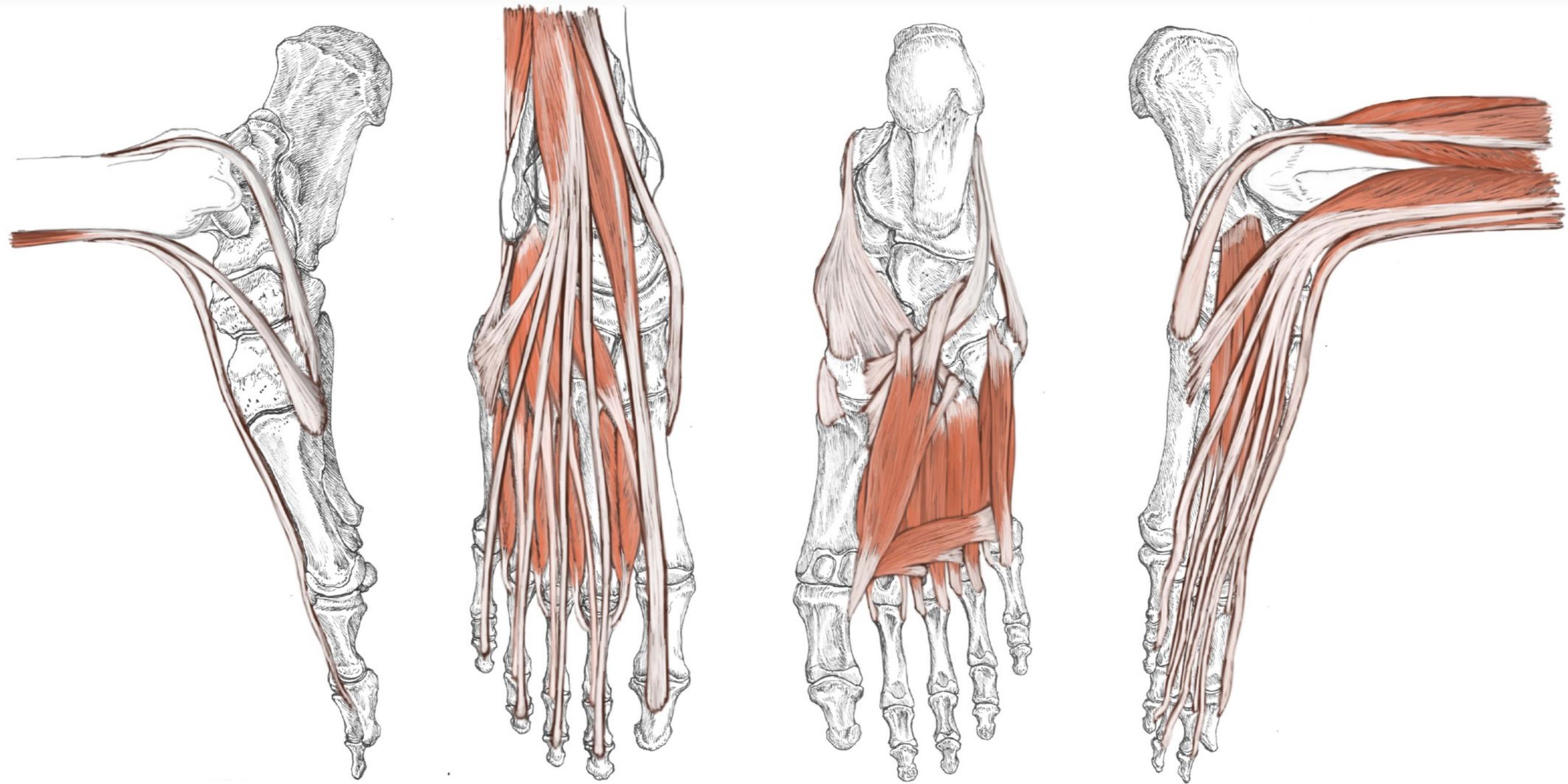

短小趾屈筋



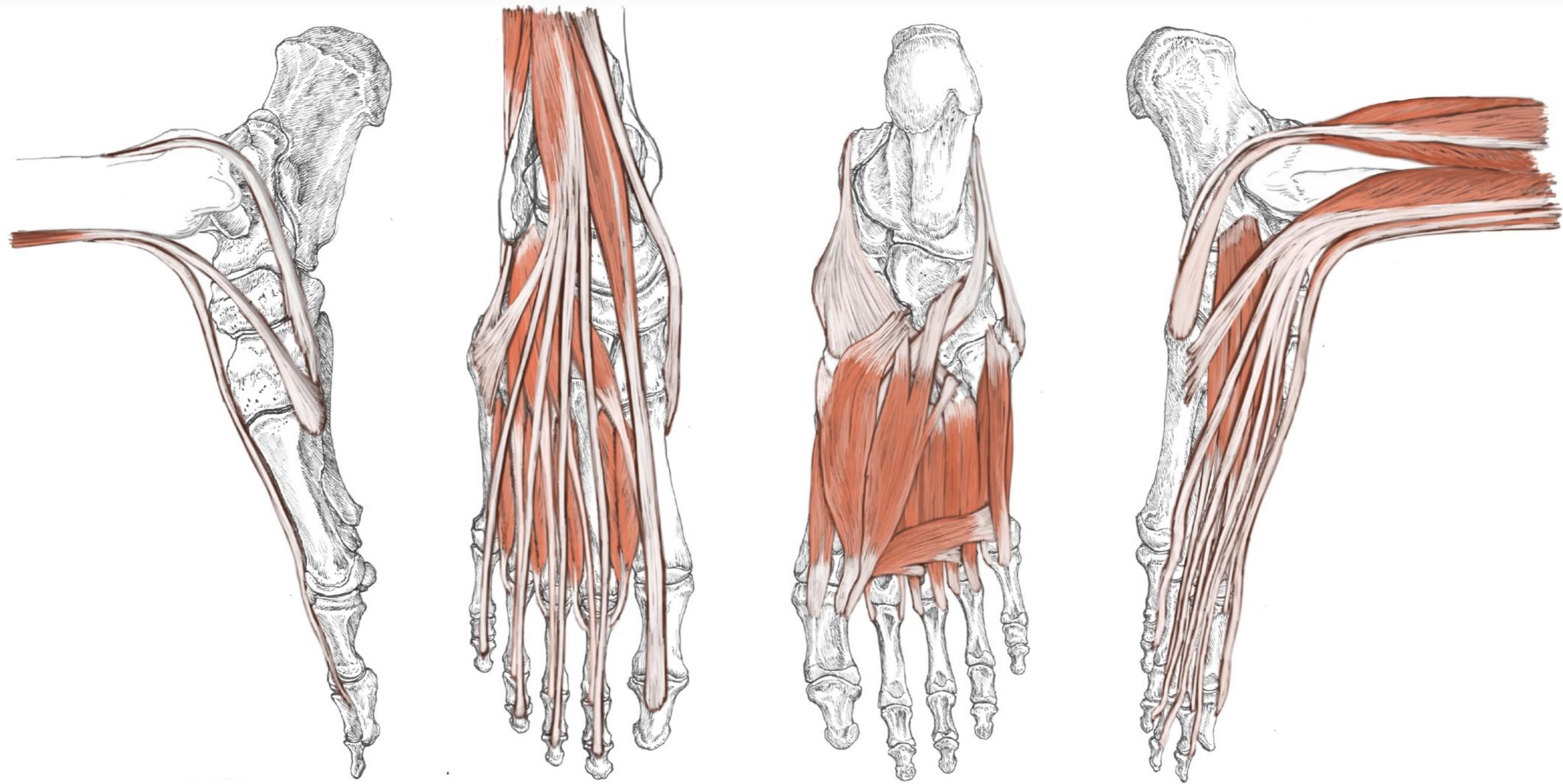

短母趾屈筋



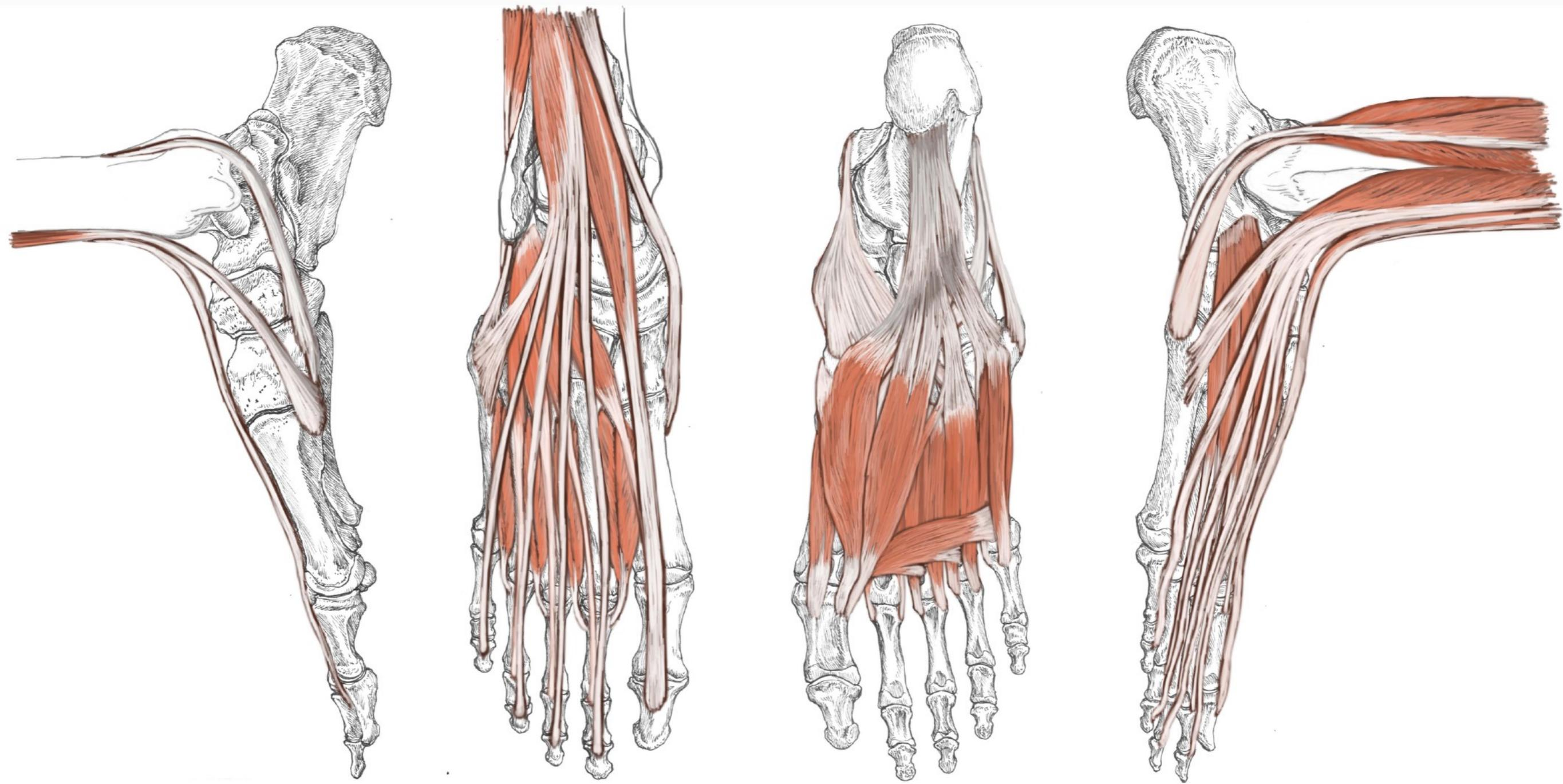

長足底靭帶



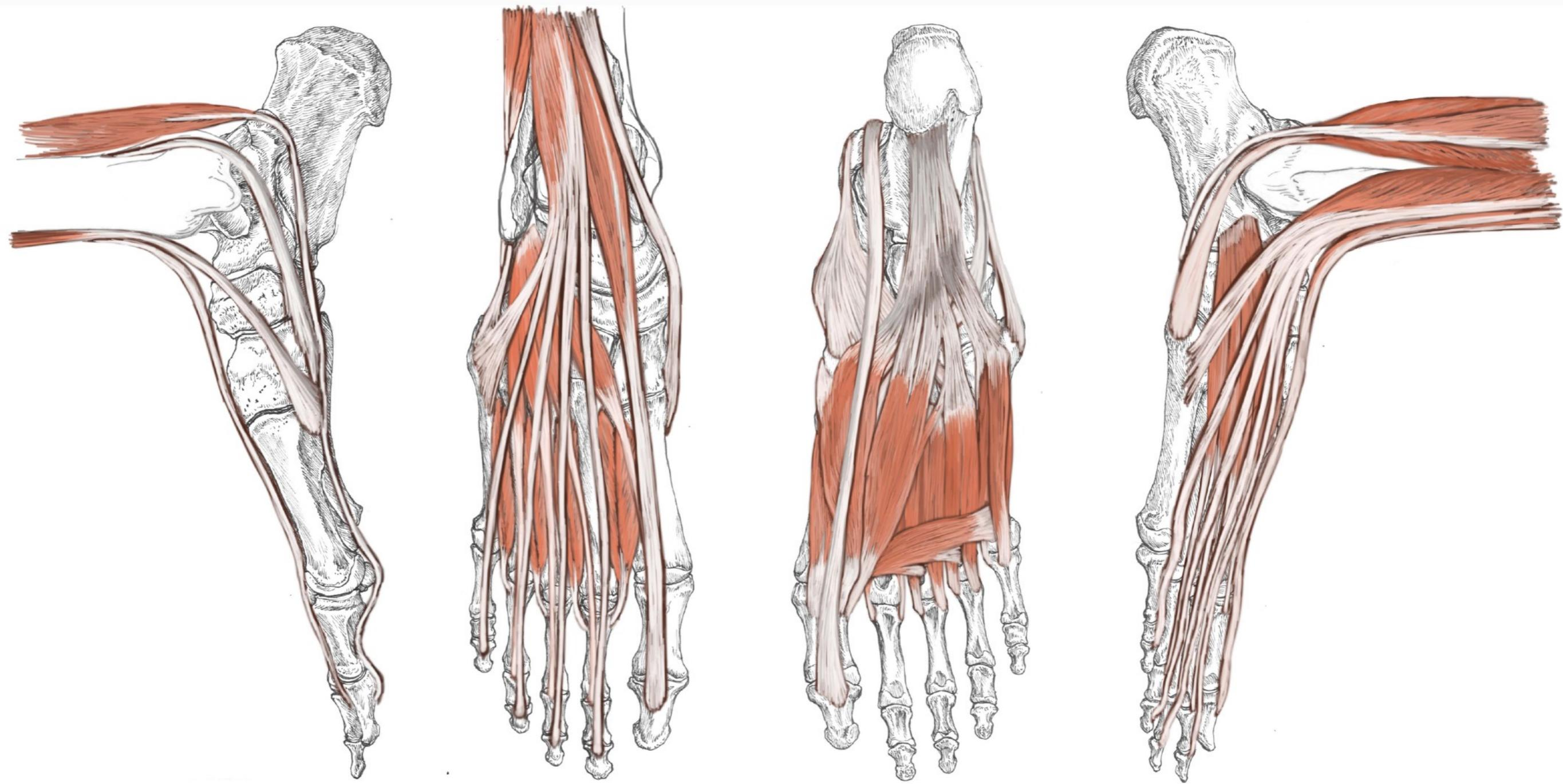

長母趾屈筋の停止腱



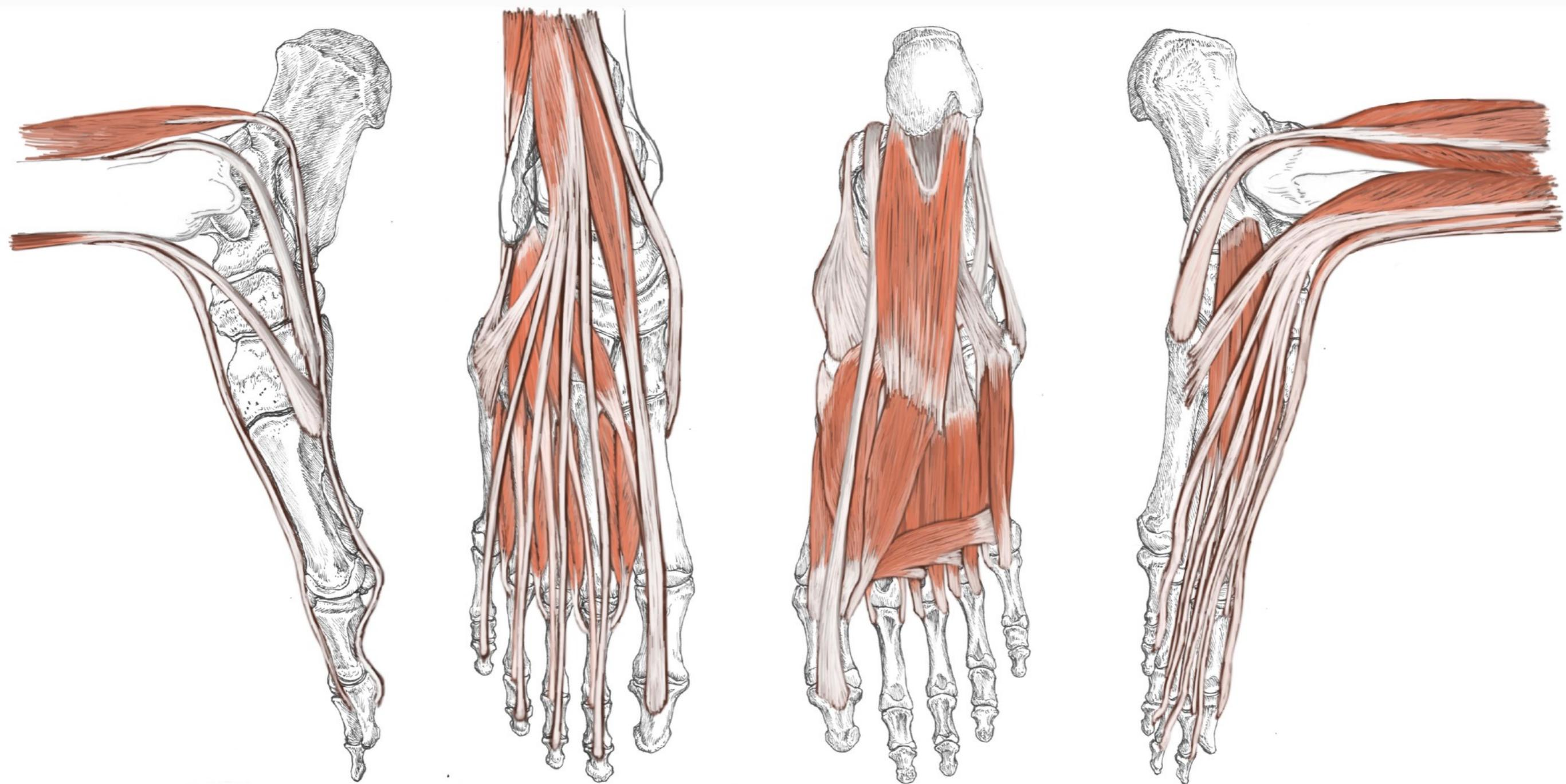

足底方形筋



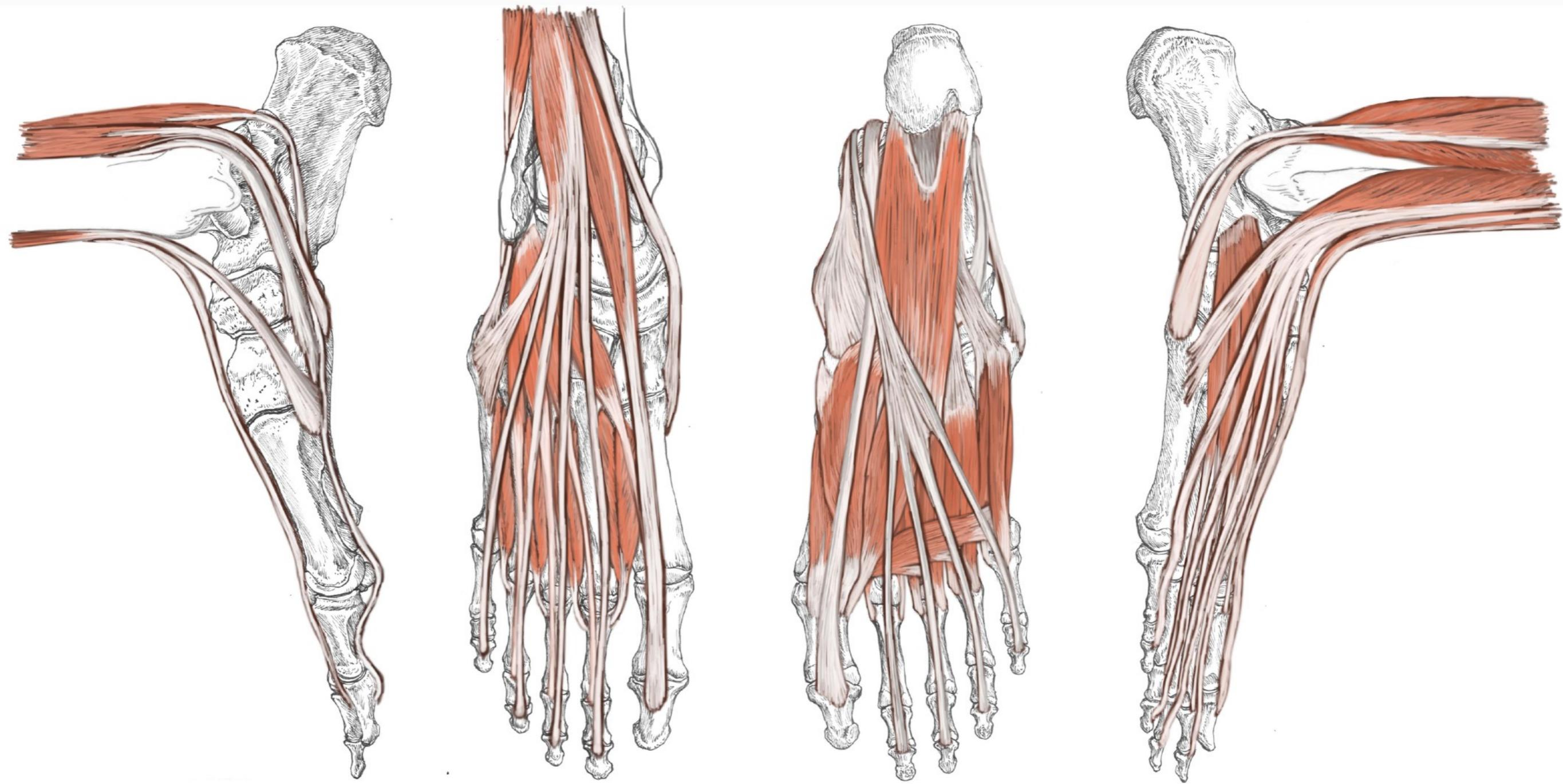

長趾屈筋の停止腱



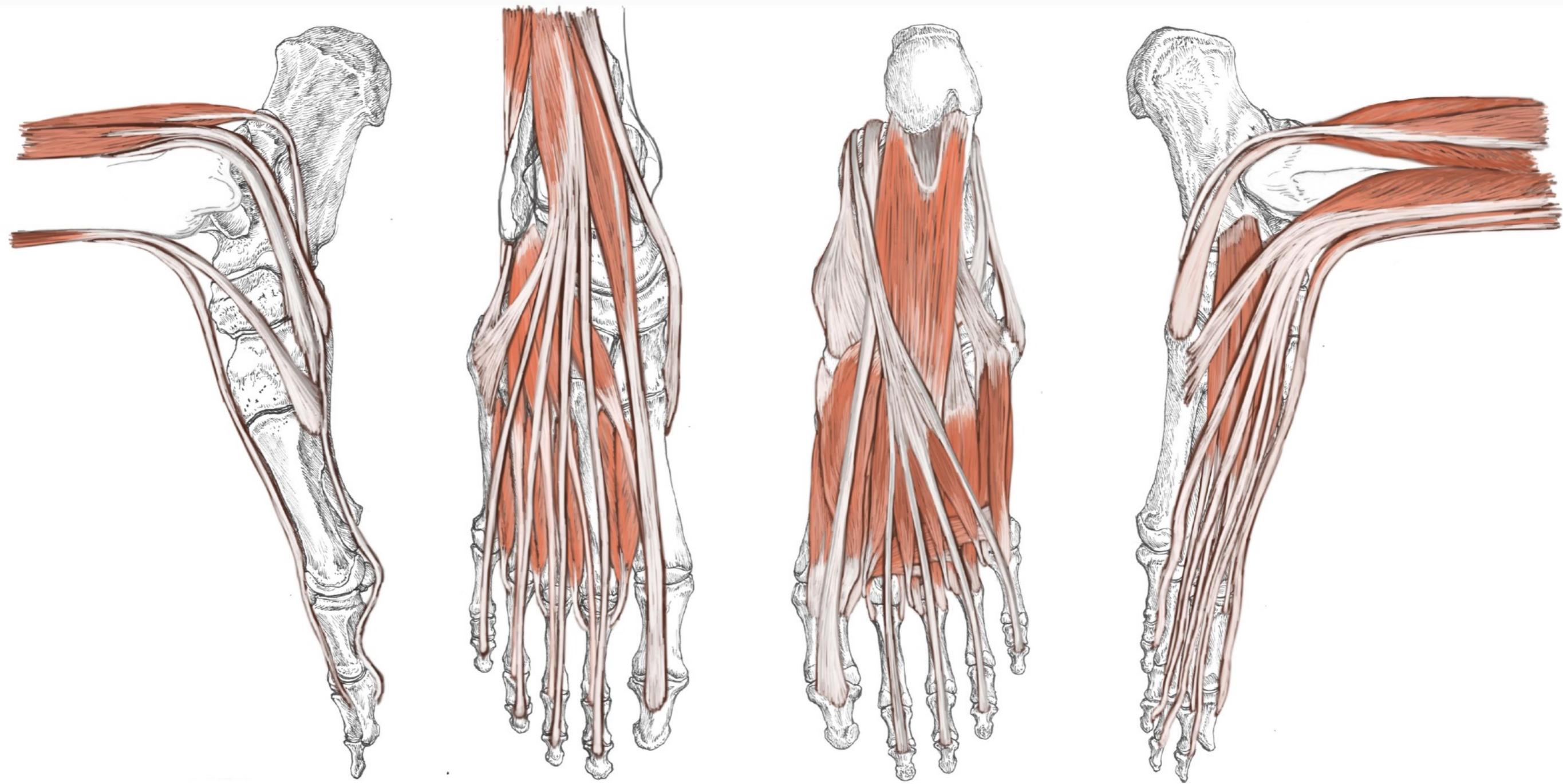

虫様筋



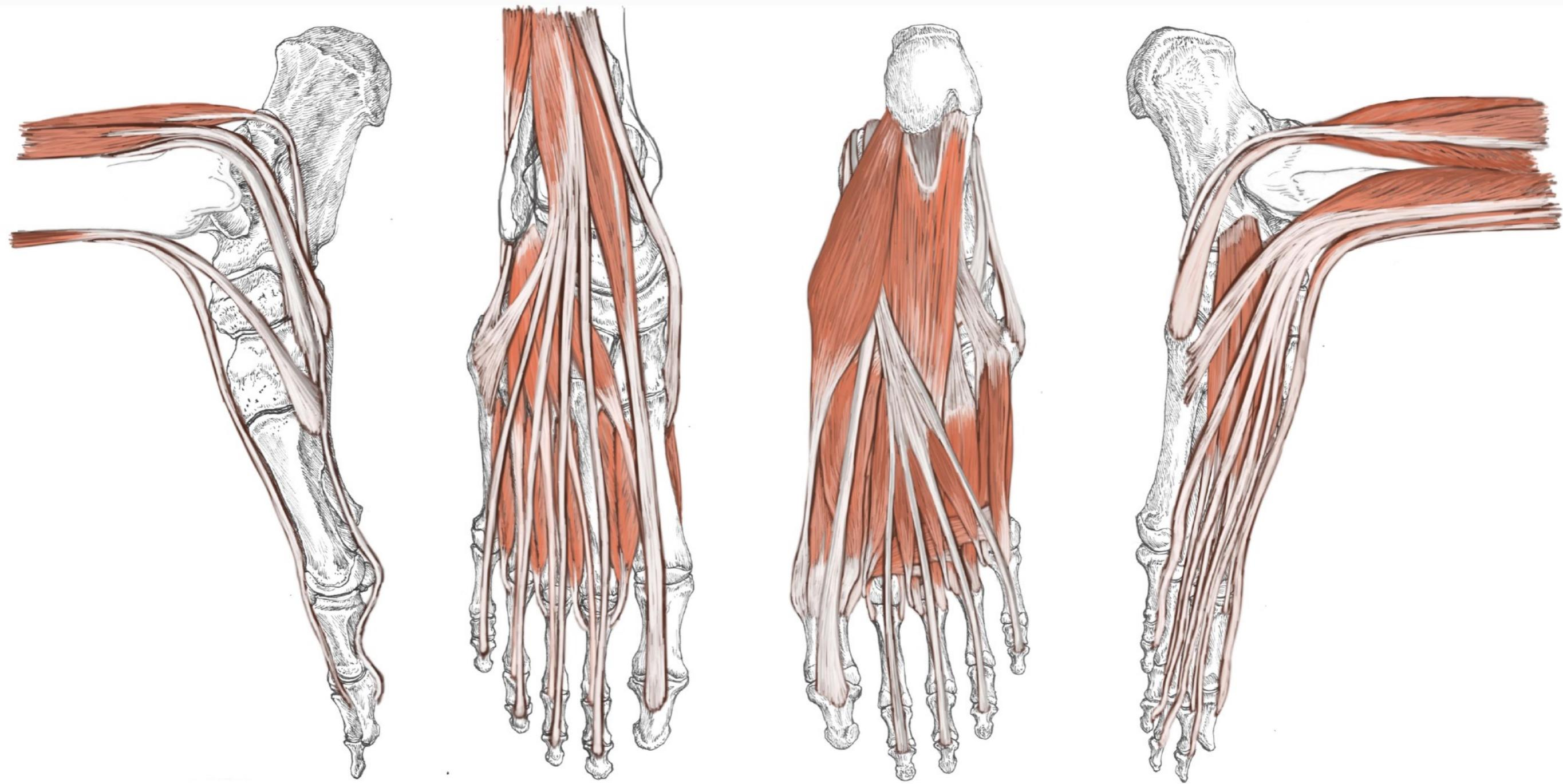

母趾外轉筋



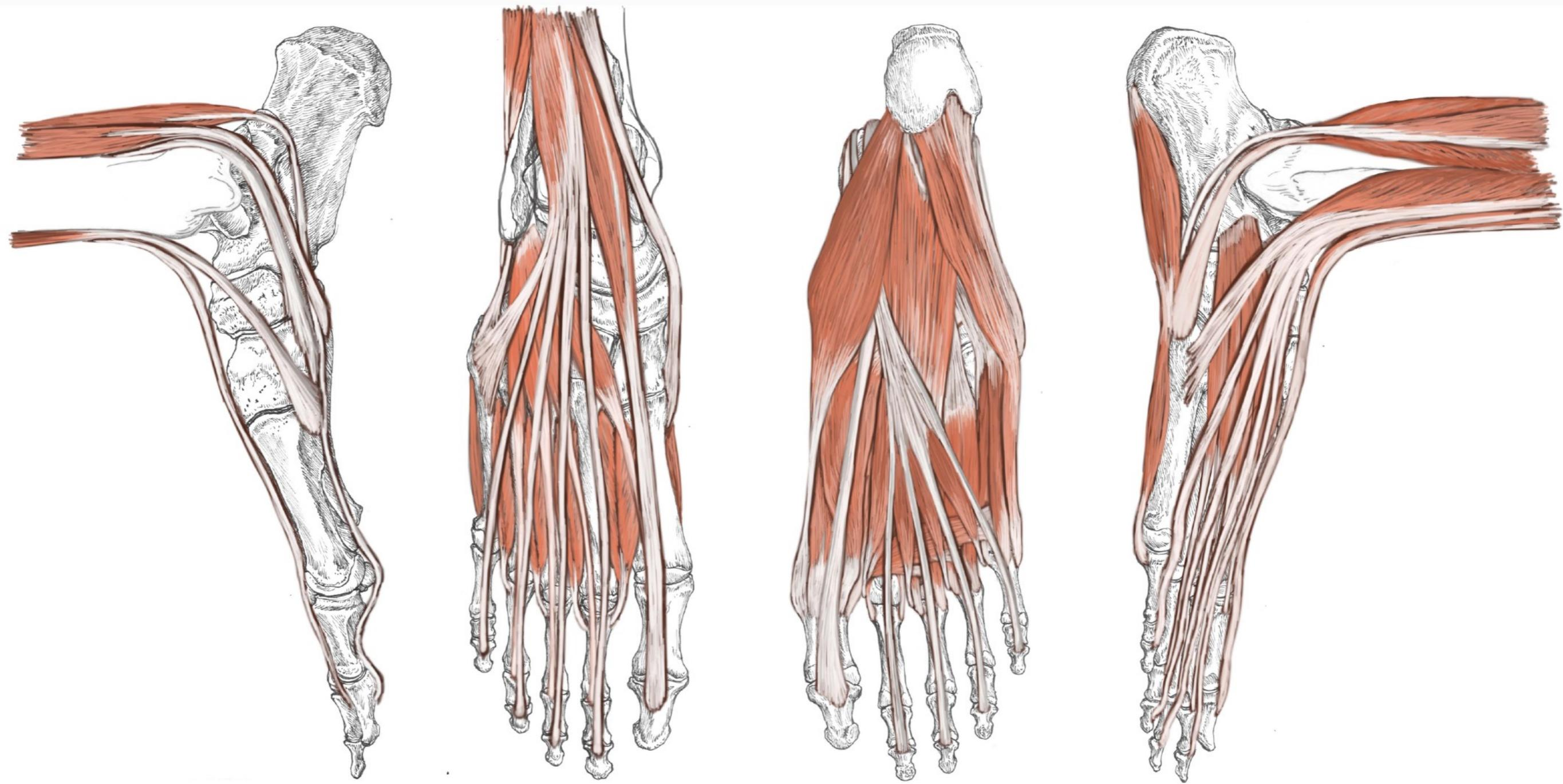

小趾外転筋



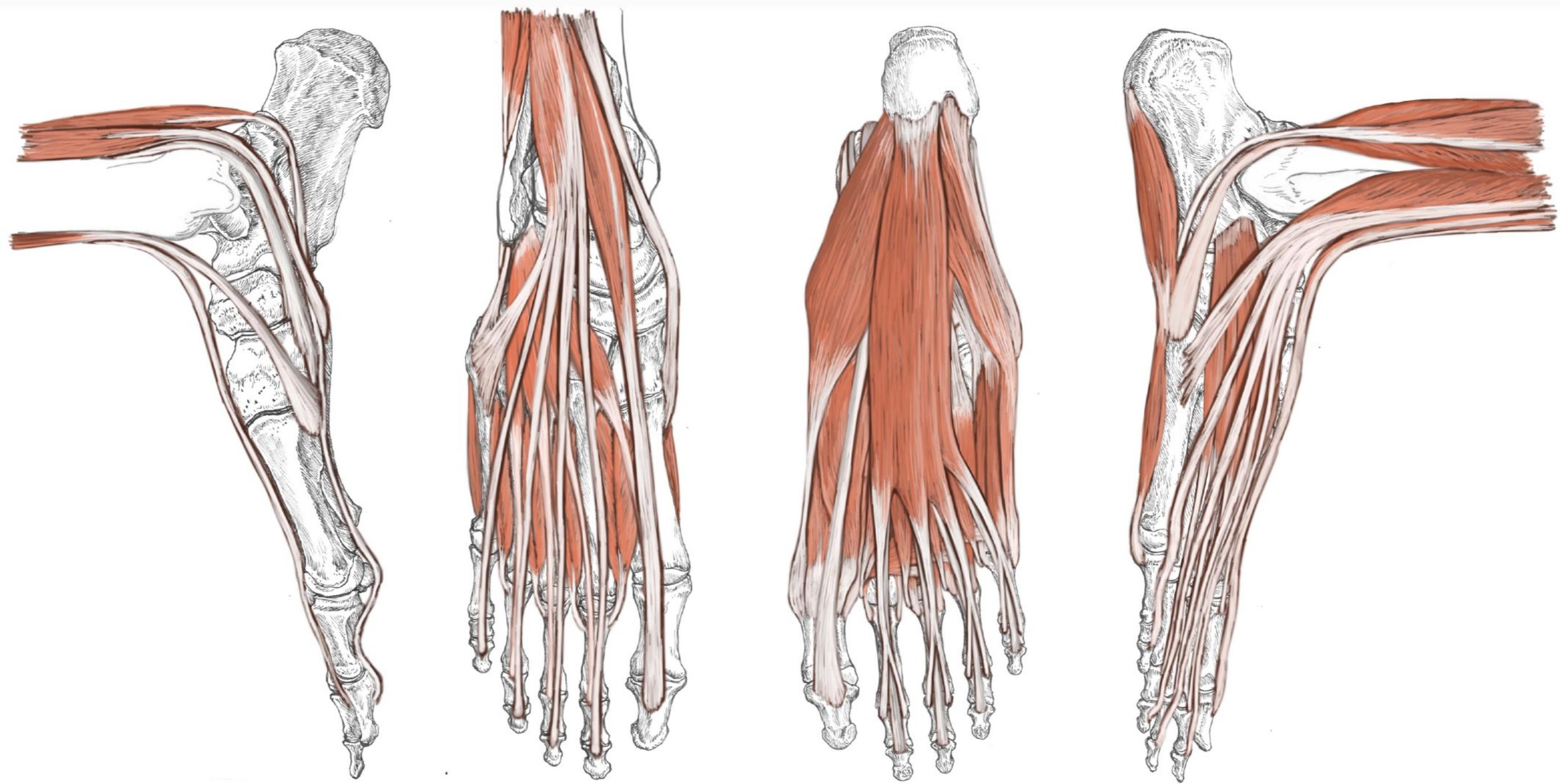

短趾屈筋



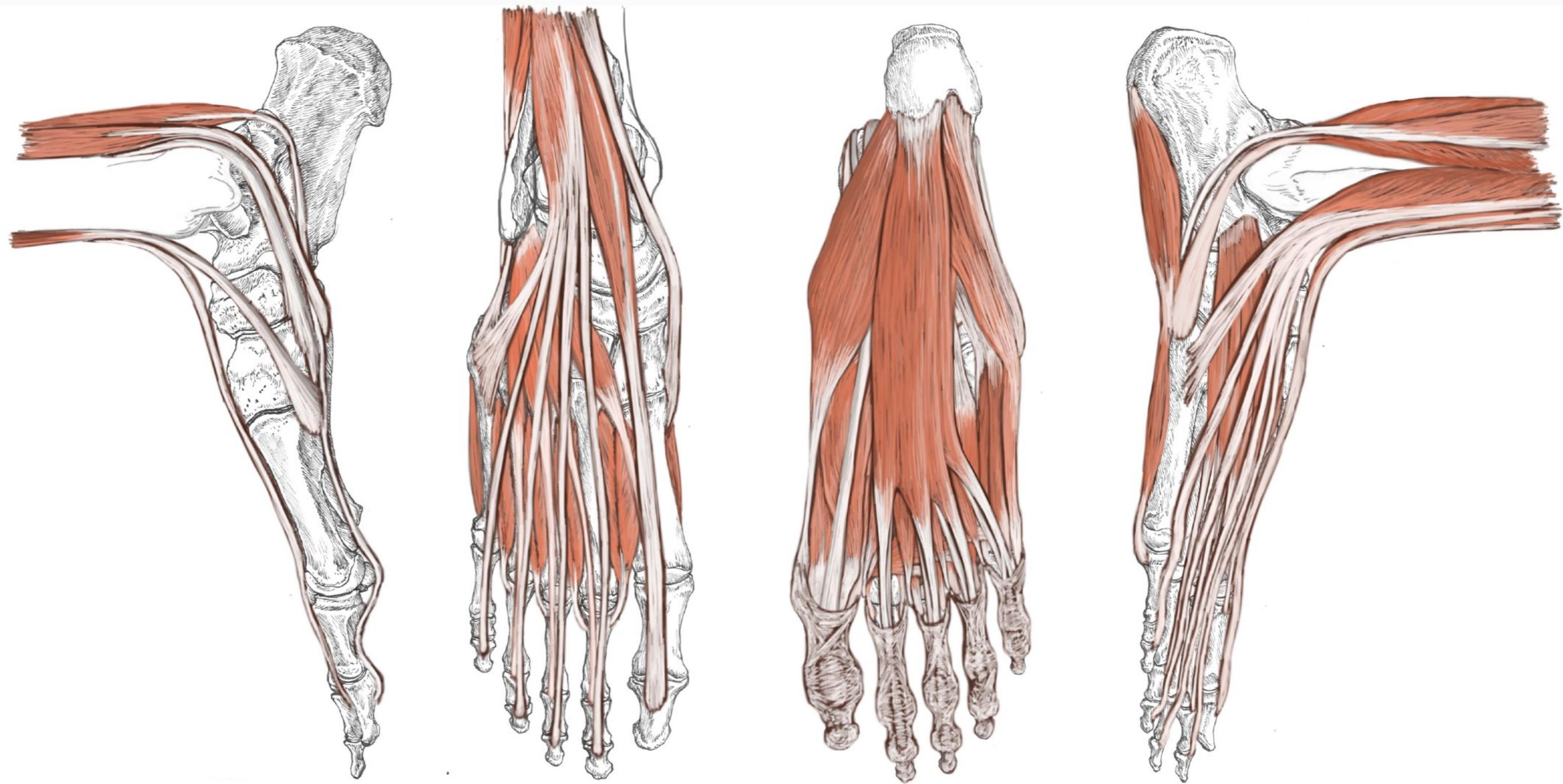

趾骨腱膜



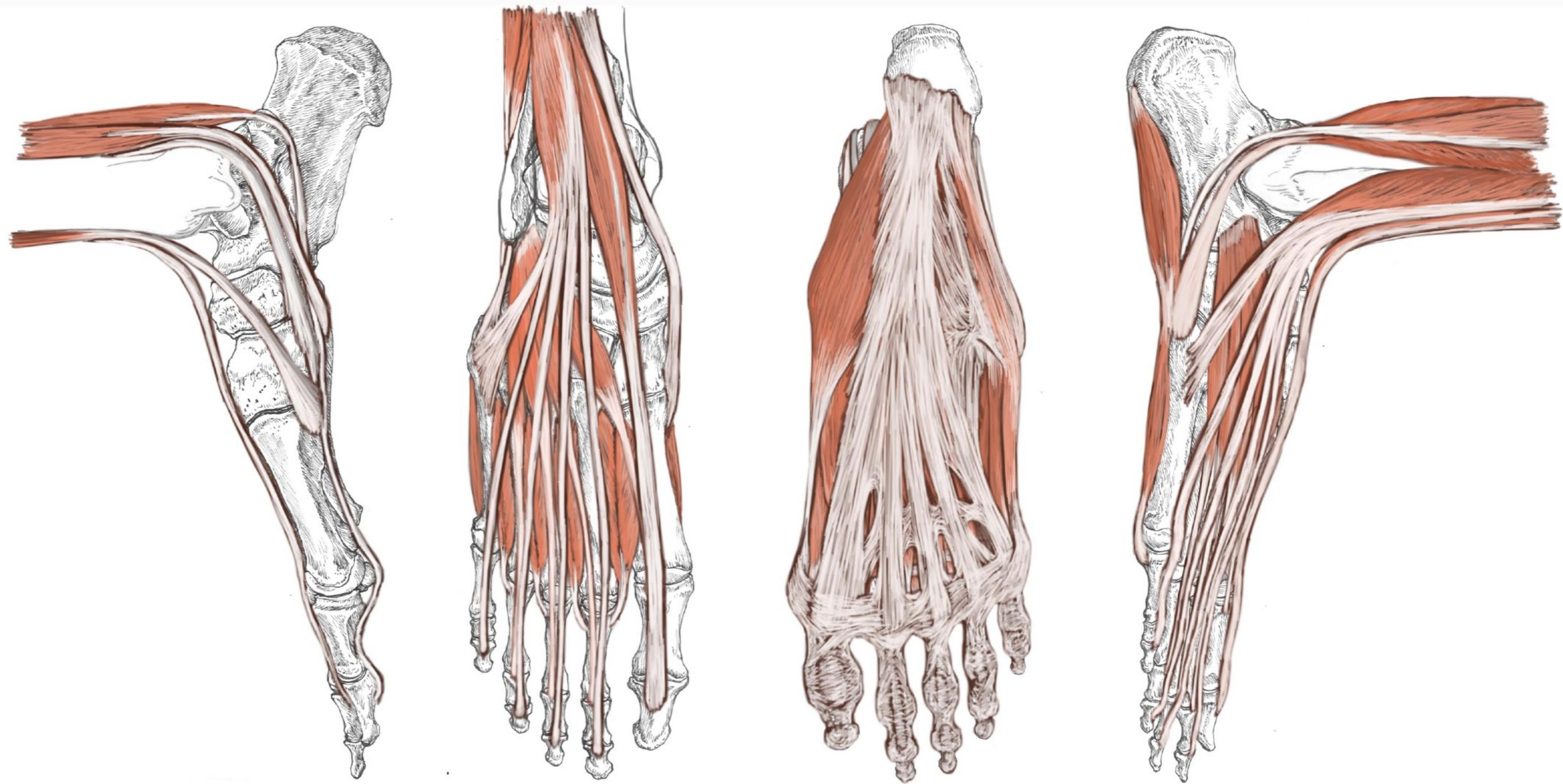

足底腱膜など



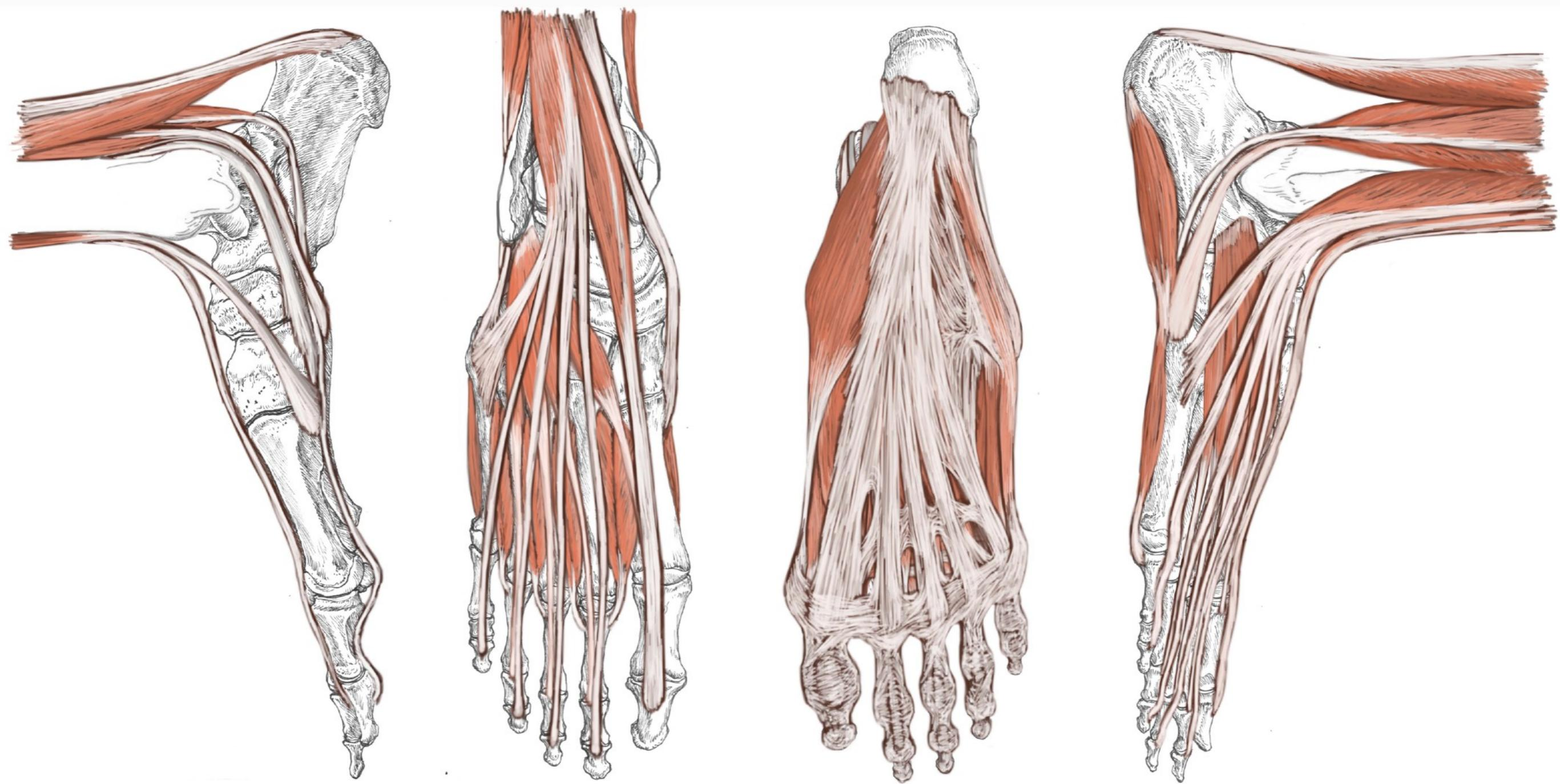

下腿三頭筋（ヒラメ筋とアキレス腱）



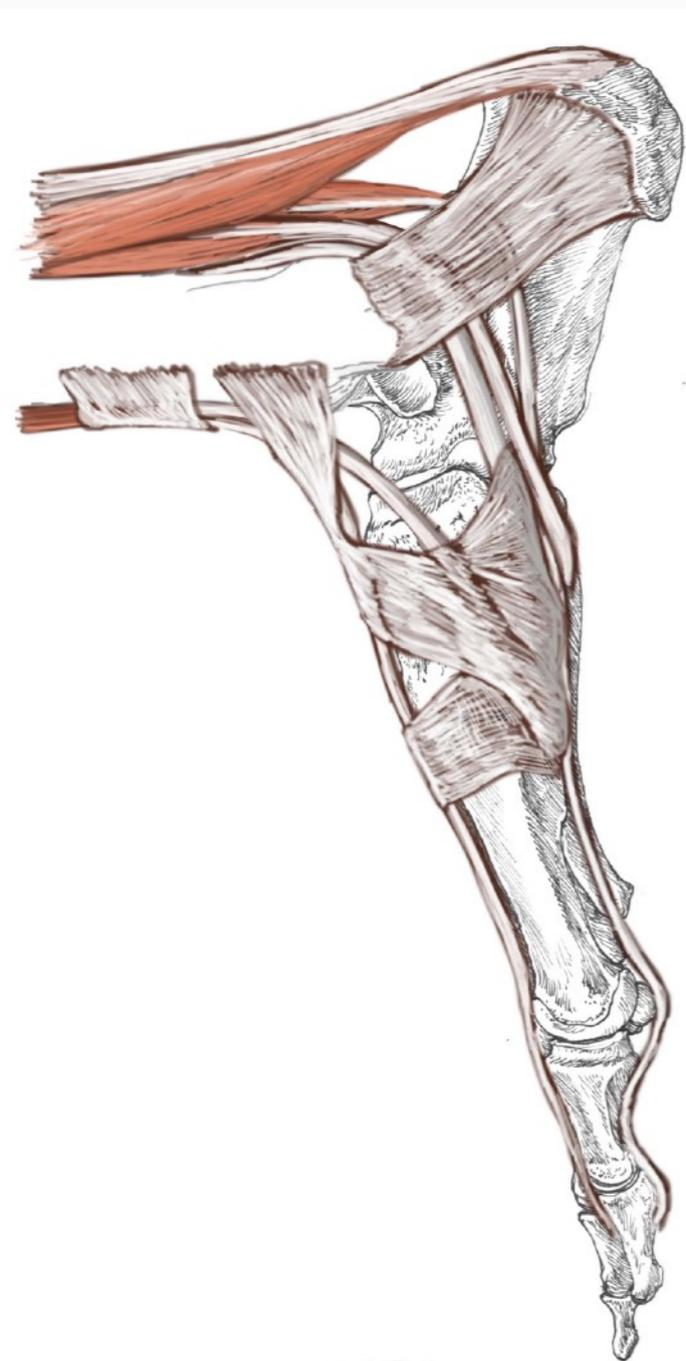

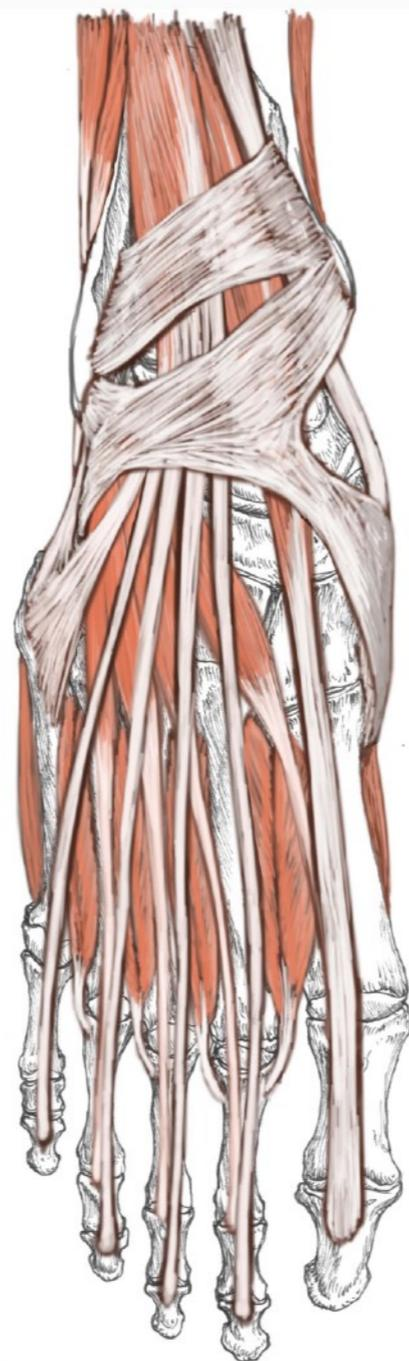

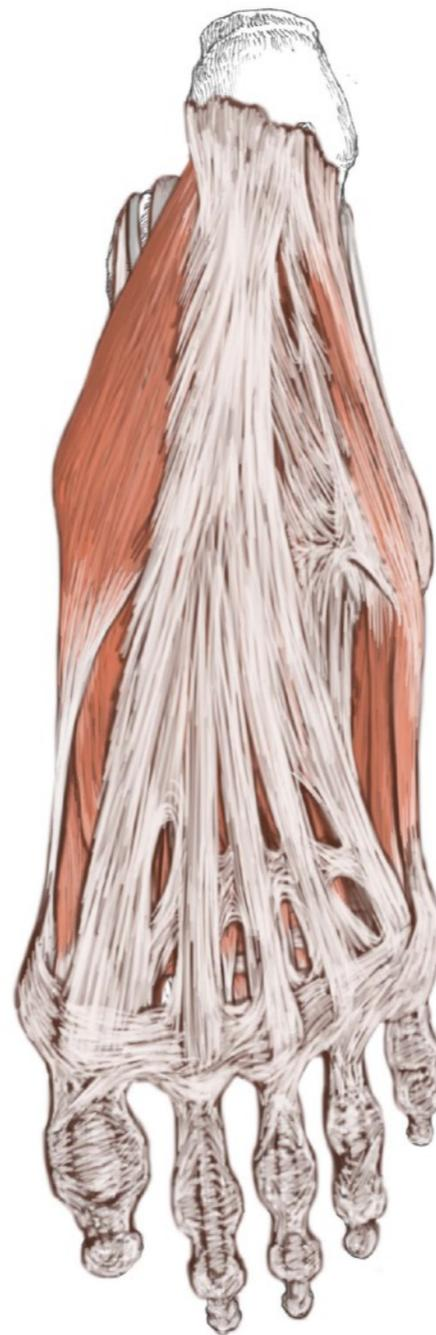

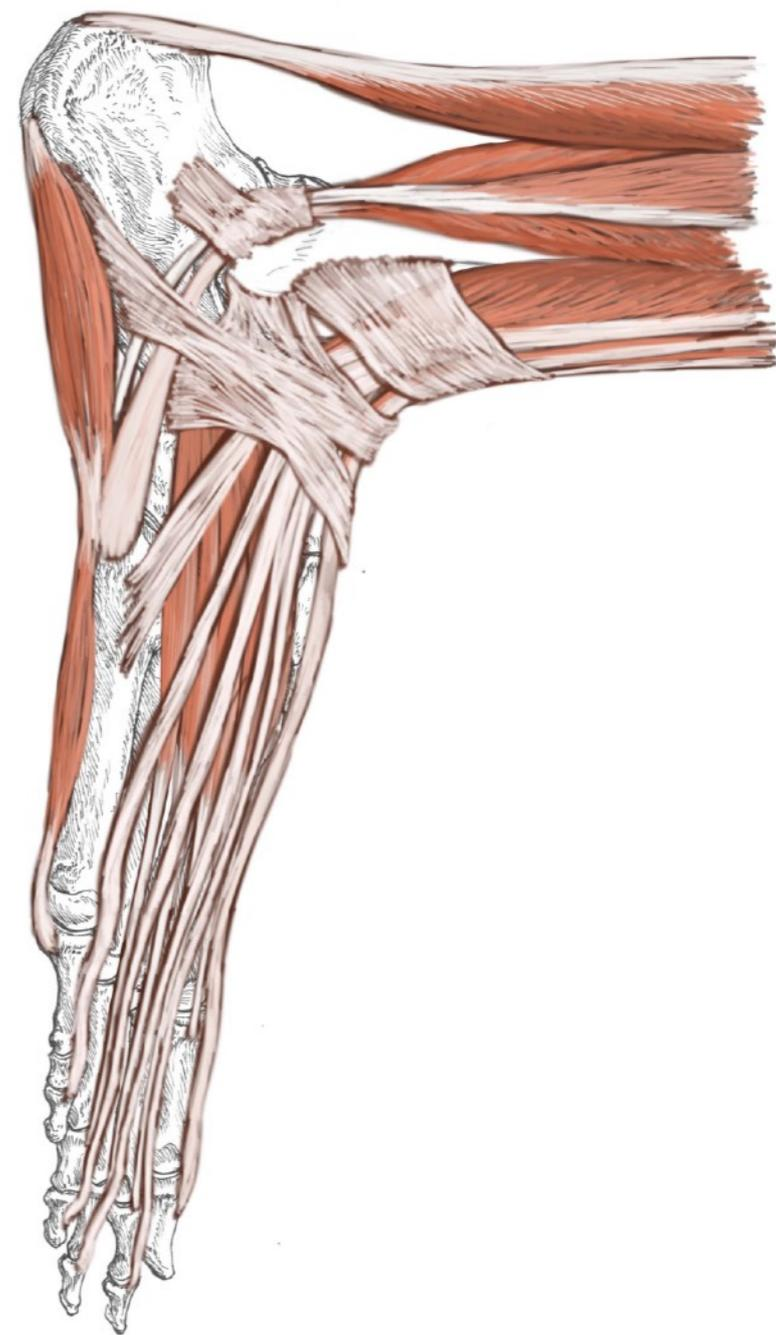

上伸筋支帶 下伸筋支帶