人体筋肉図正面

制作：小田　隆

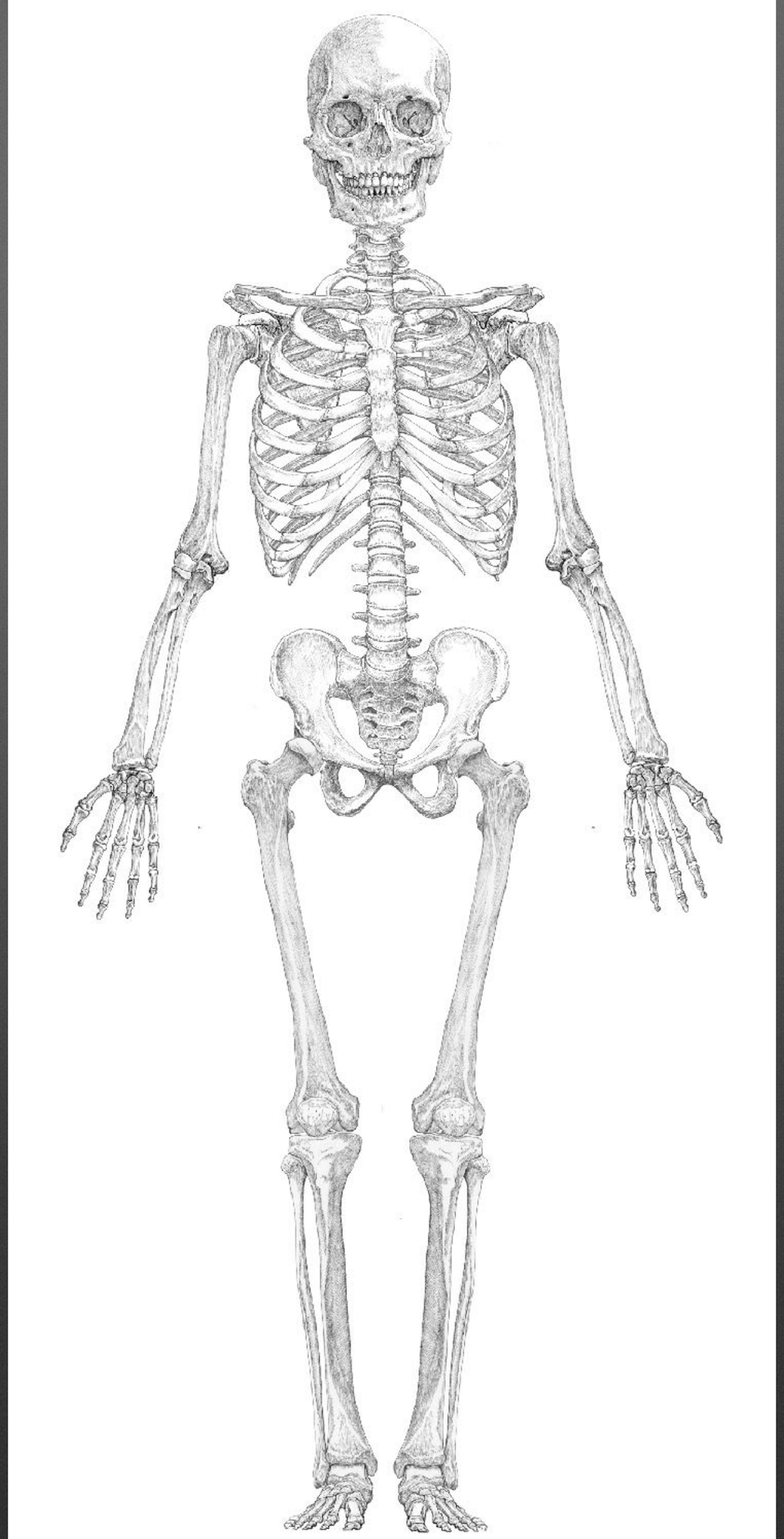

僧帽筋

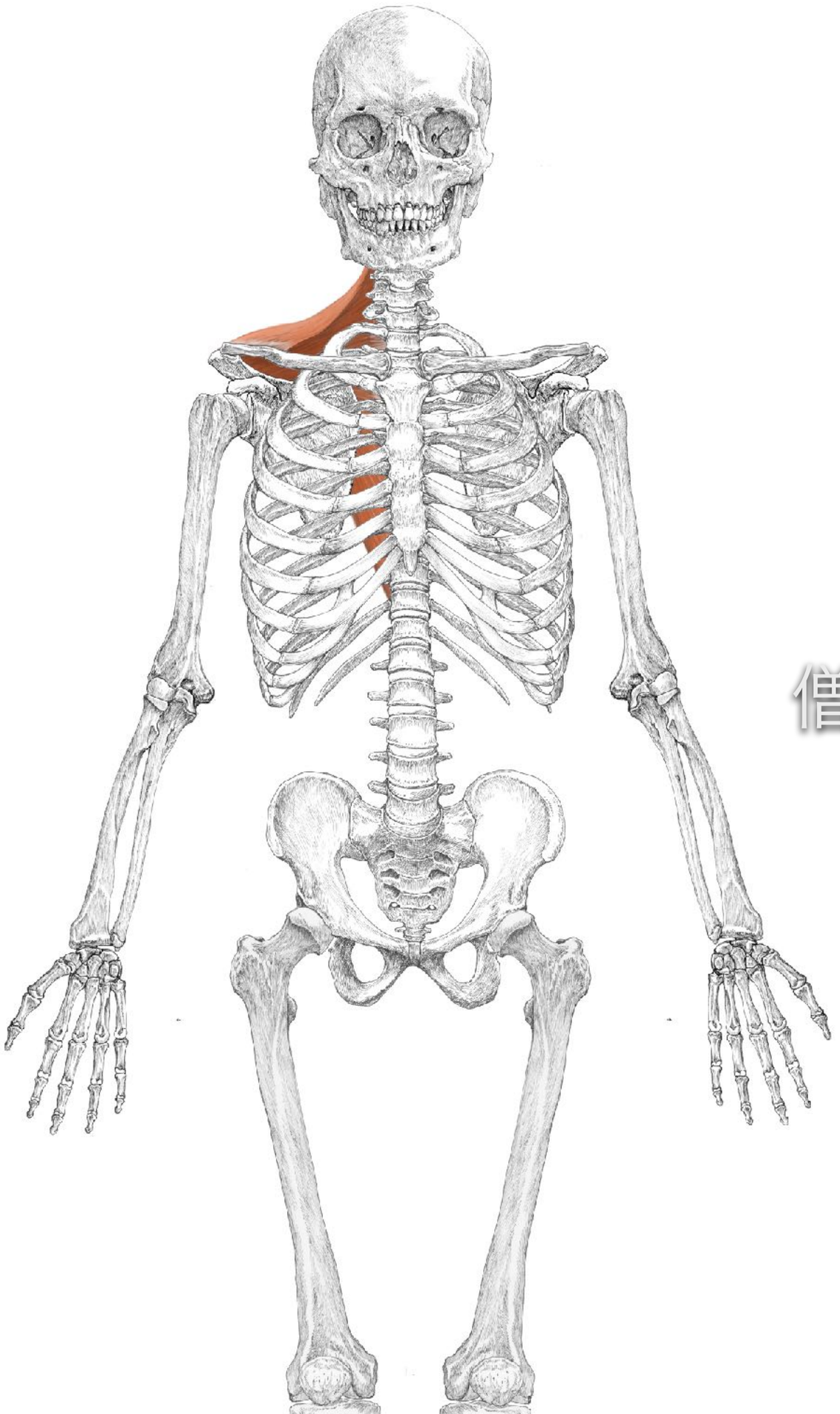

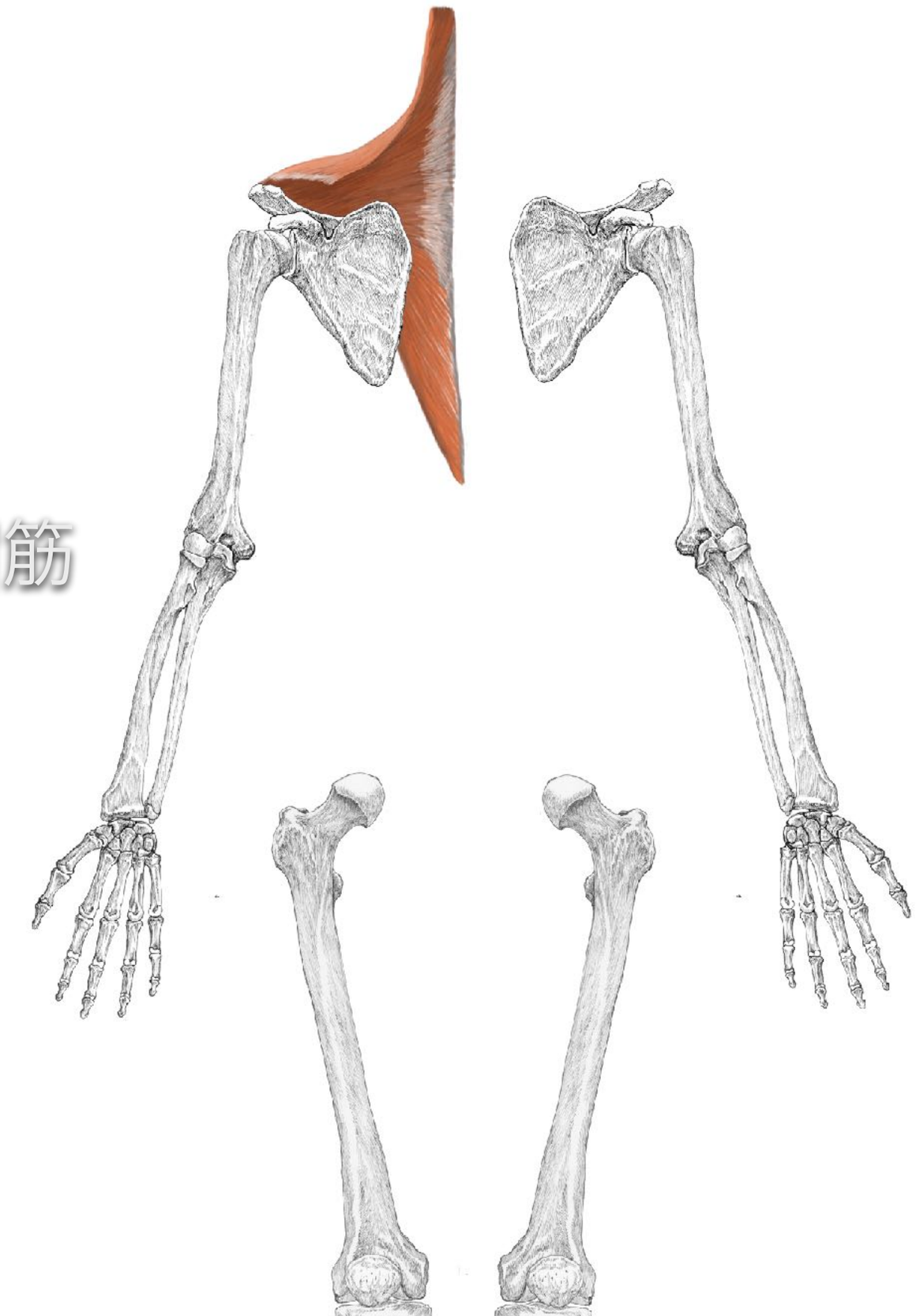

上腕三頭筋

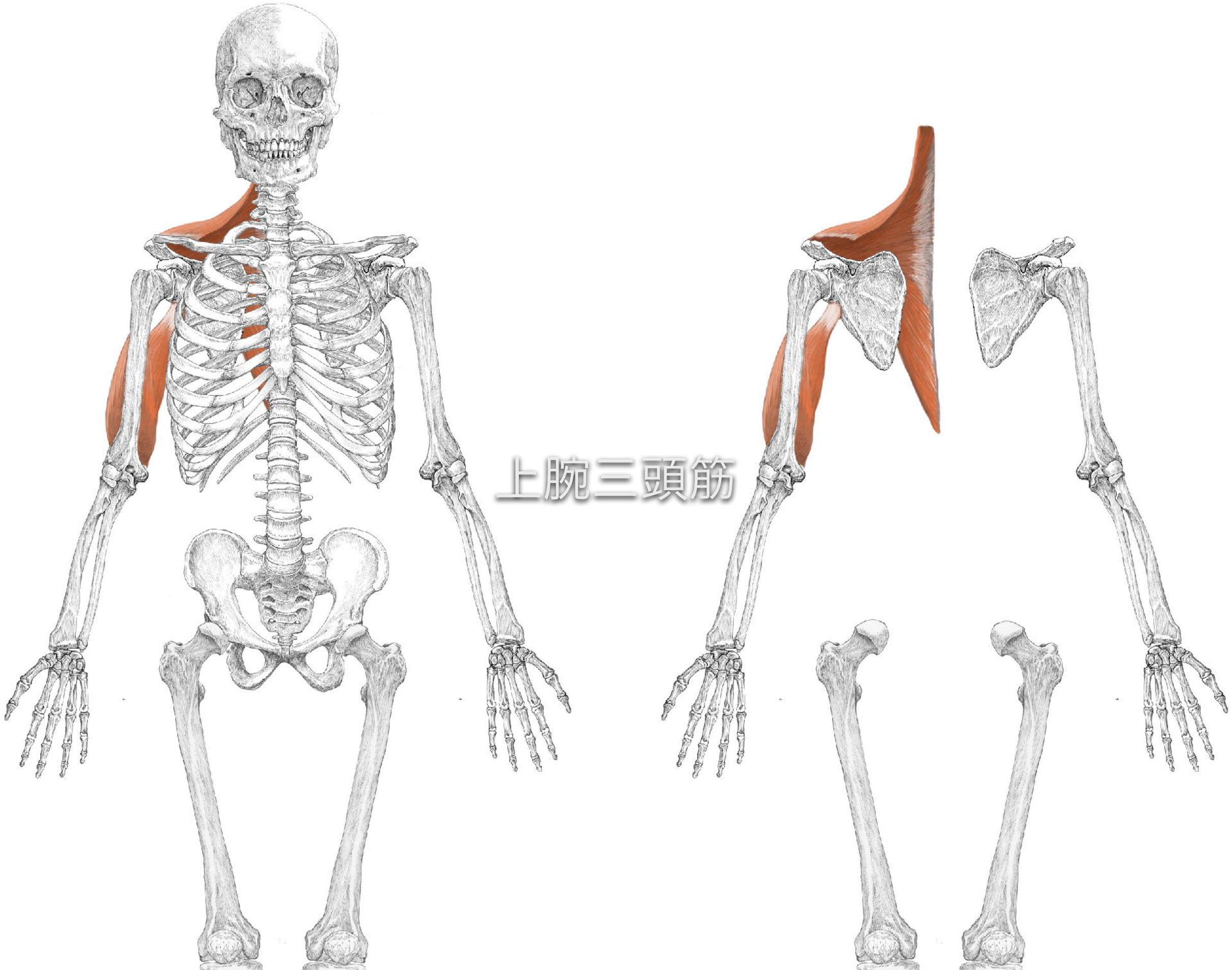

大円筋

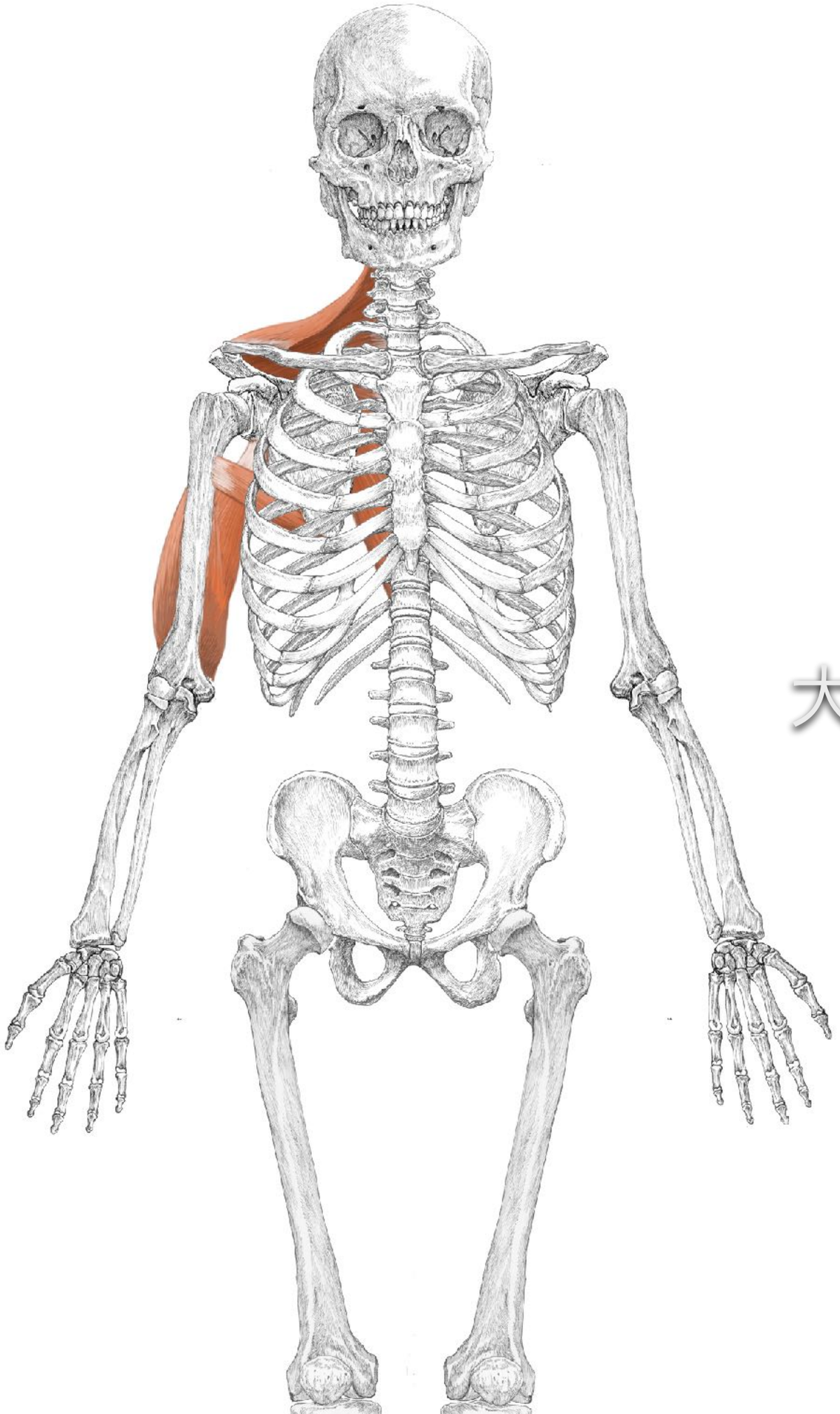

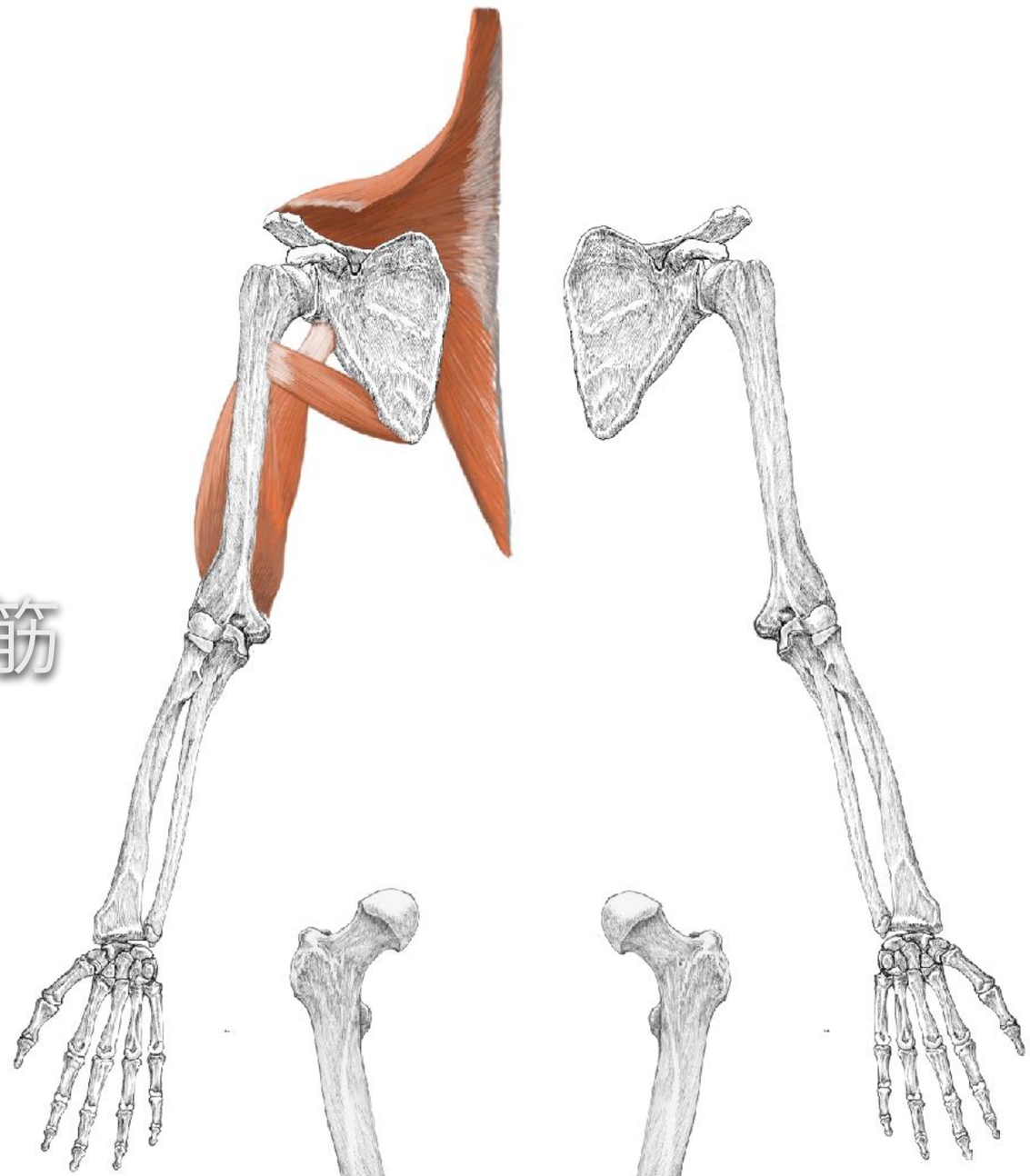

広背筋

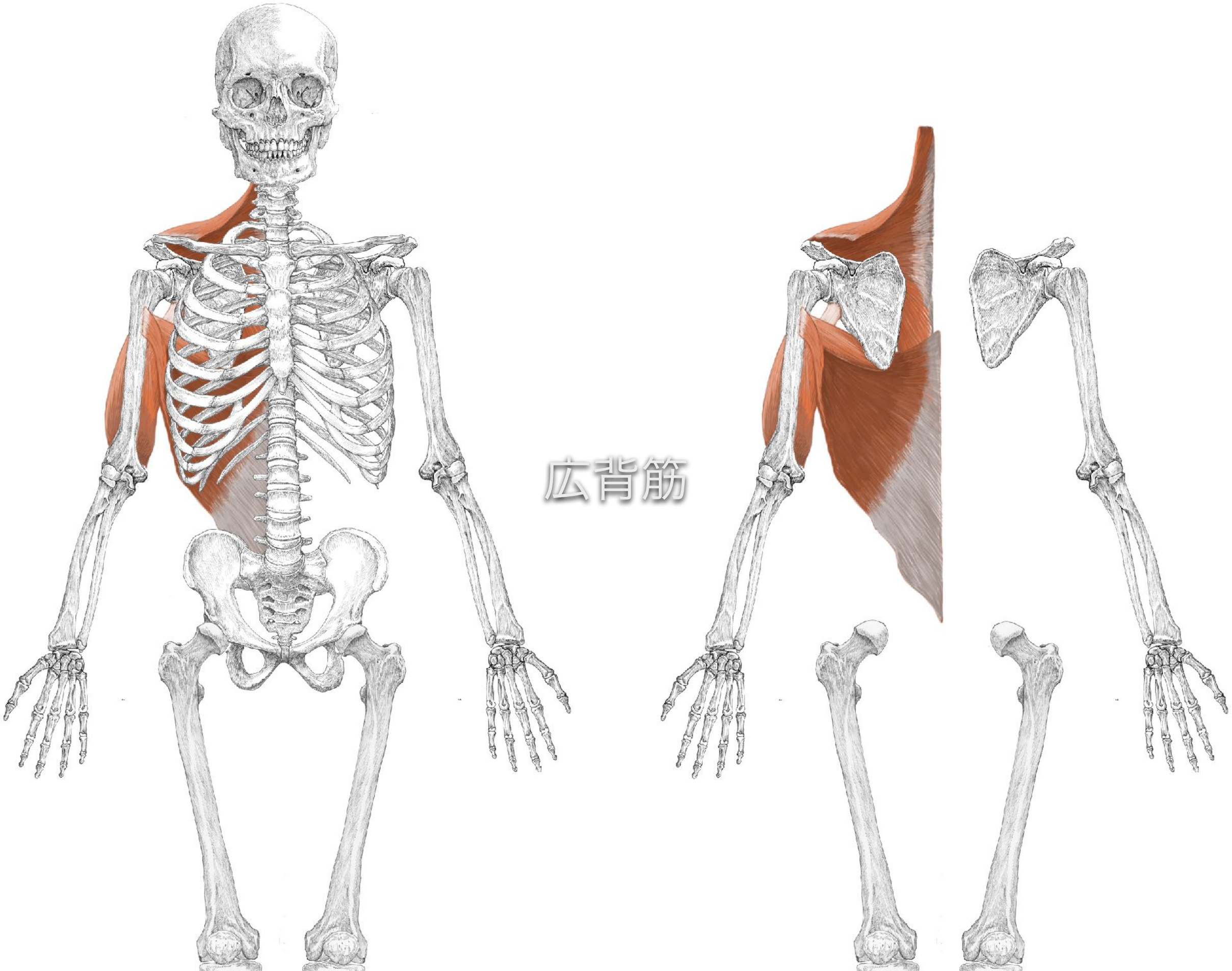

肩甲下筋

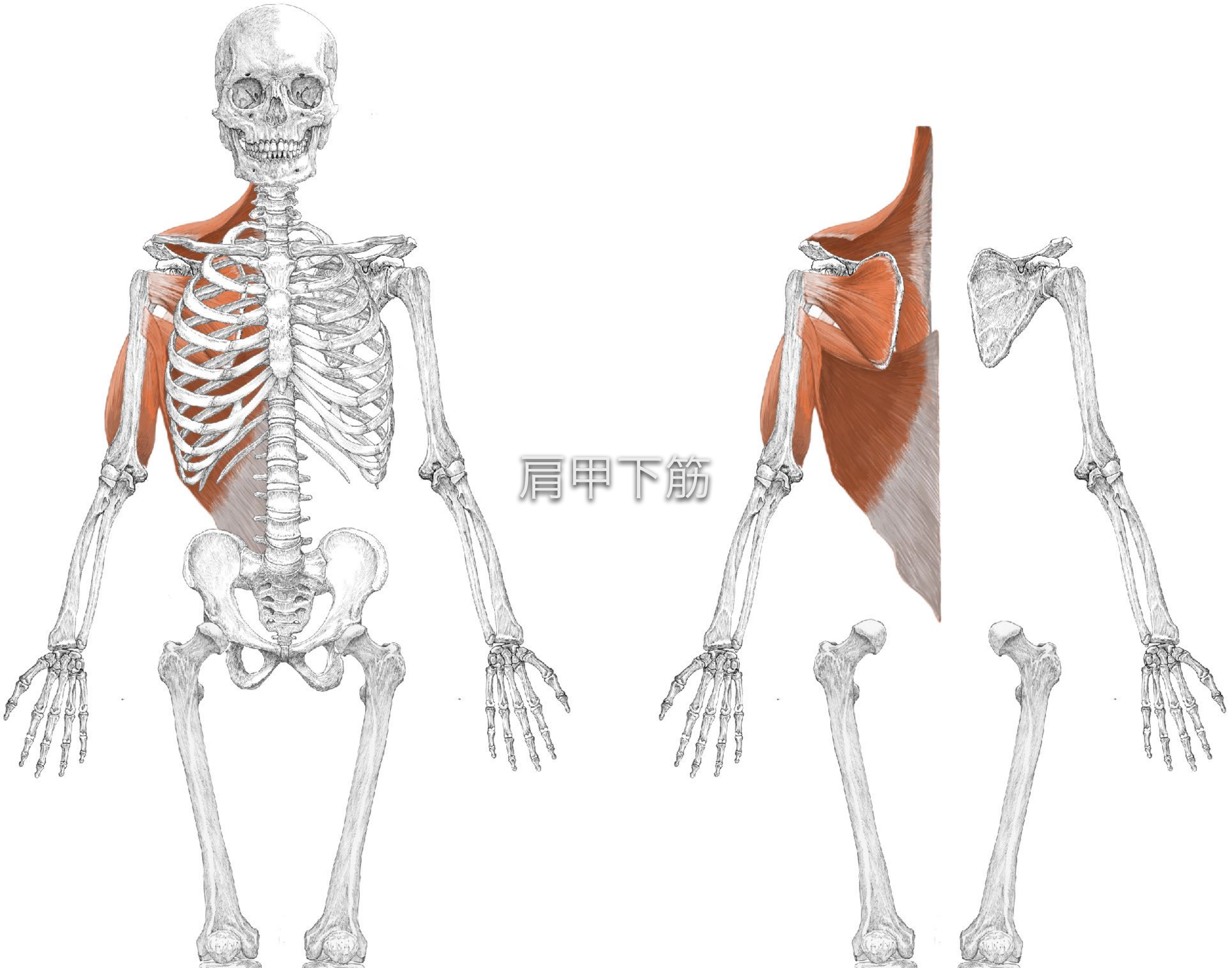

棘上筋

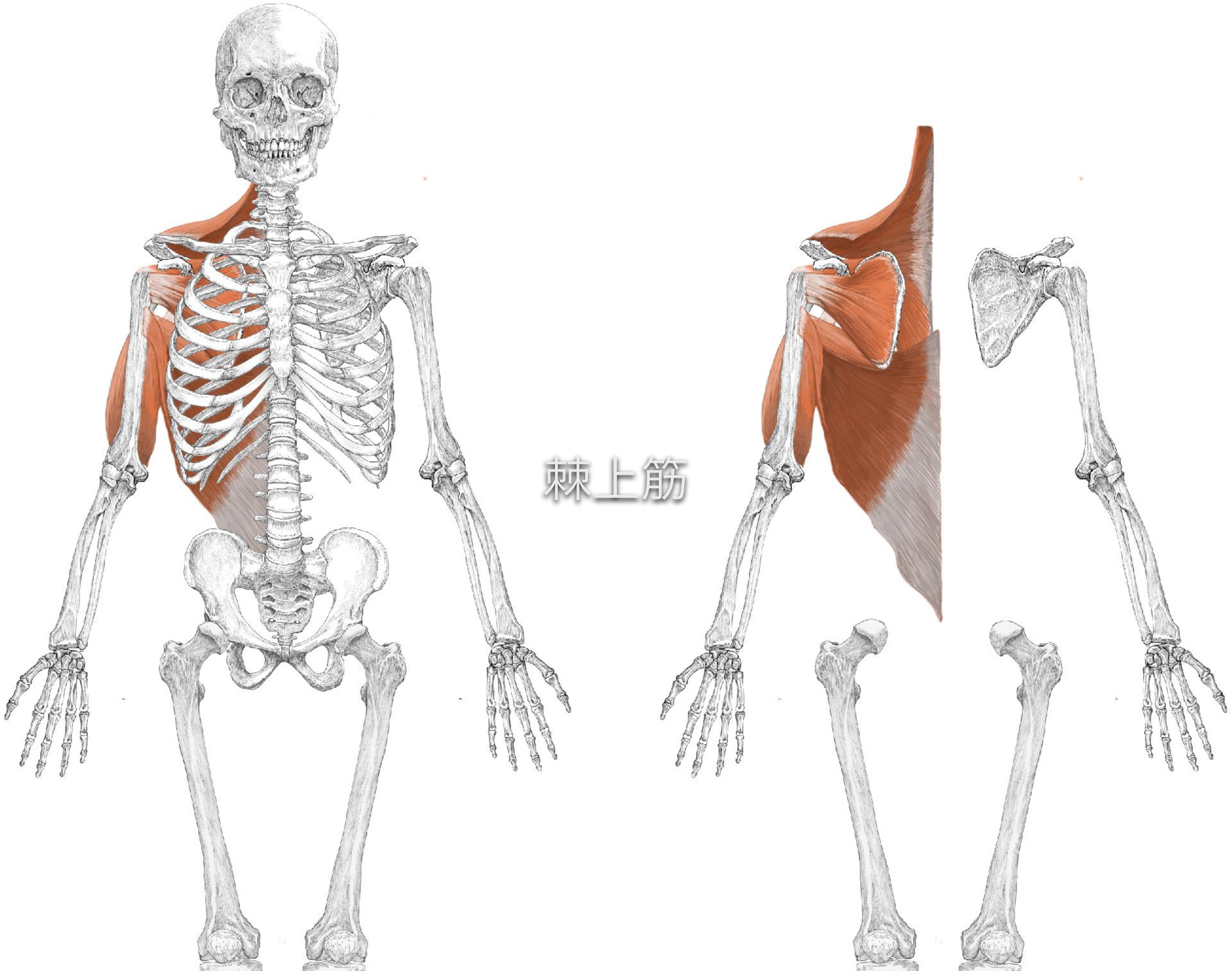

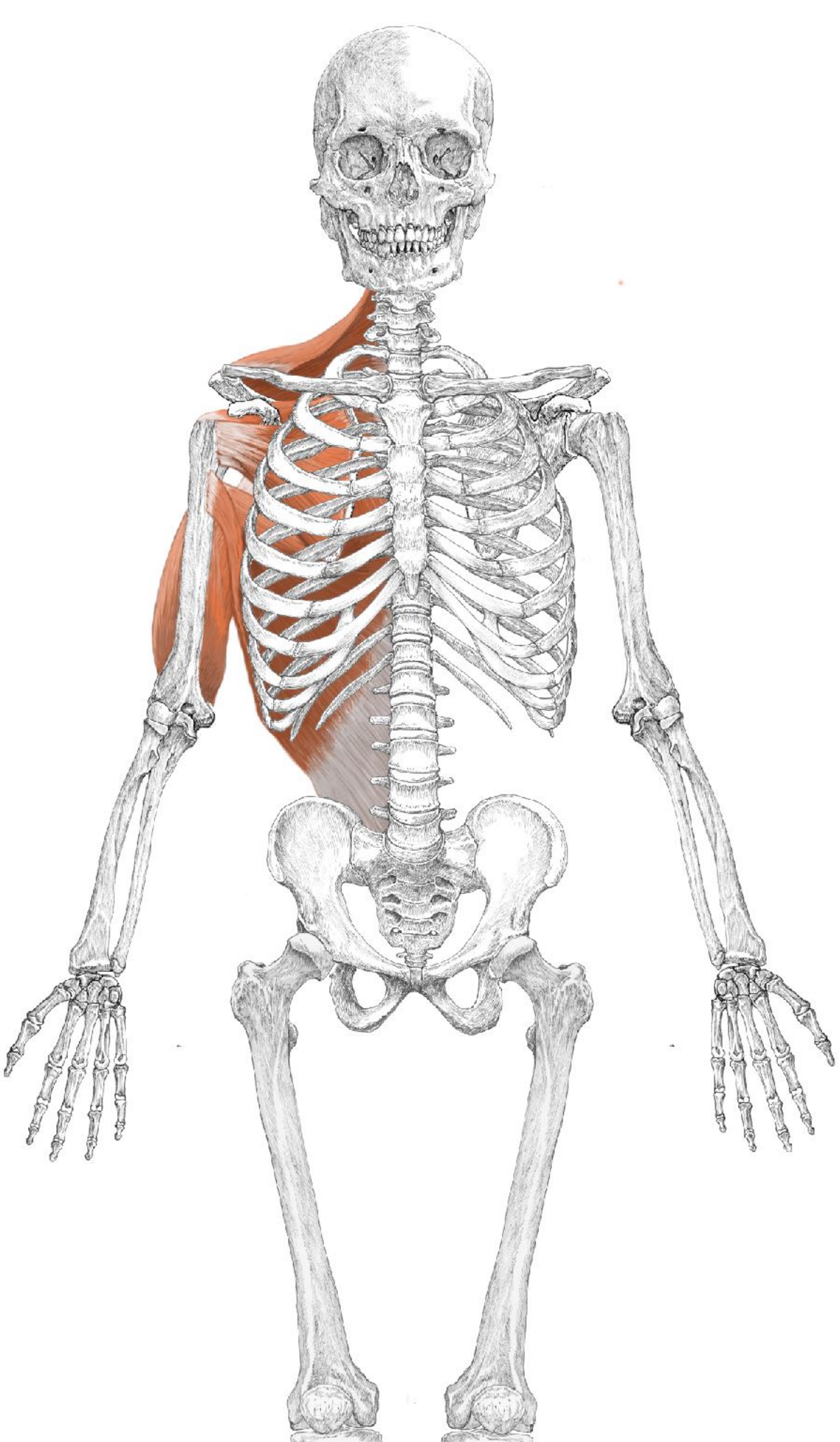

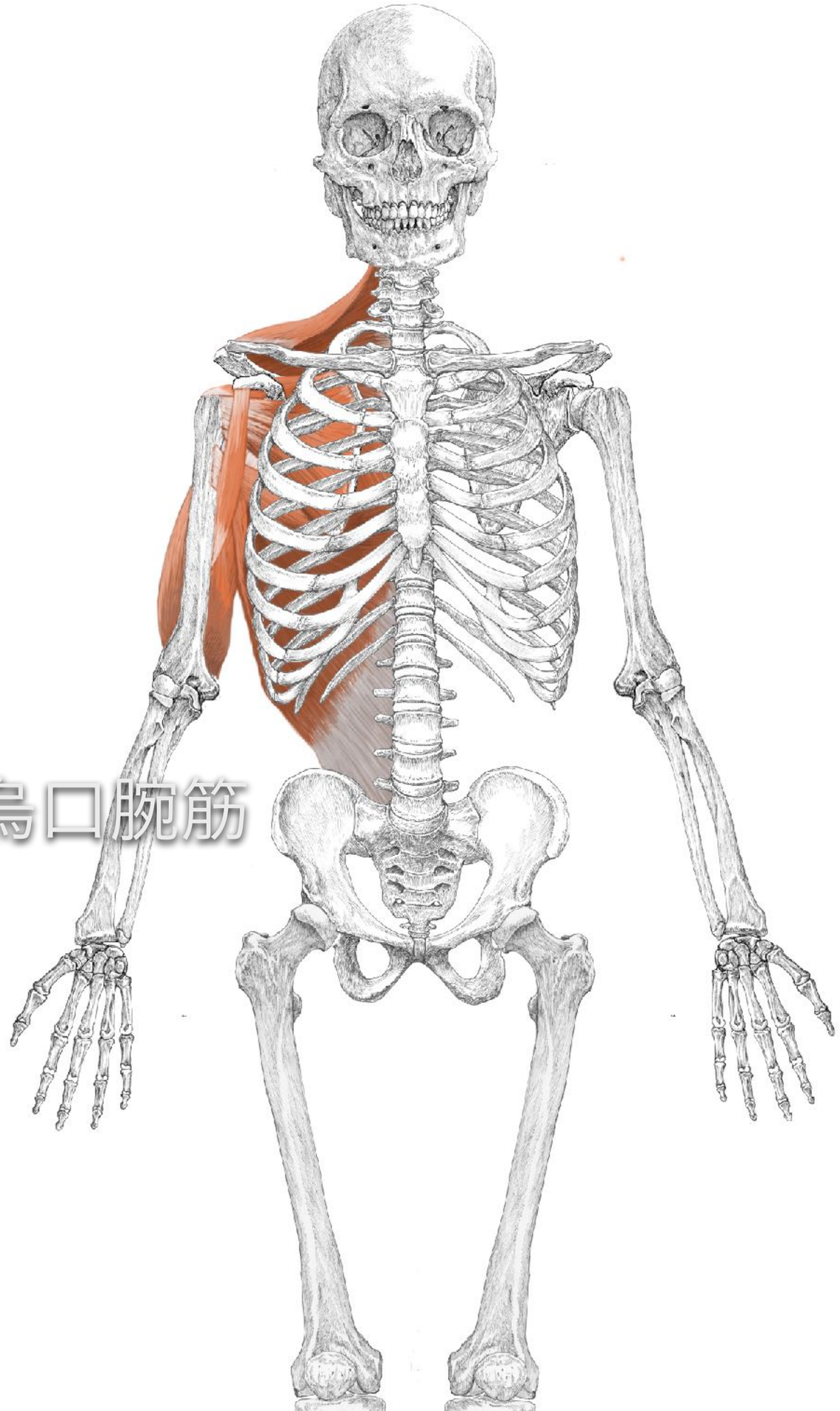

烏口腕筋

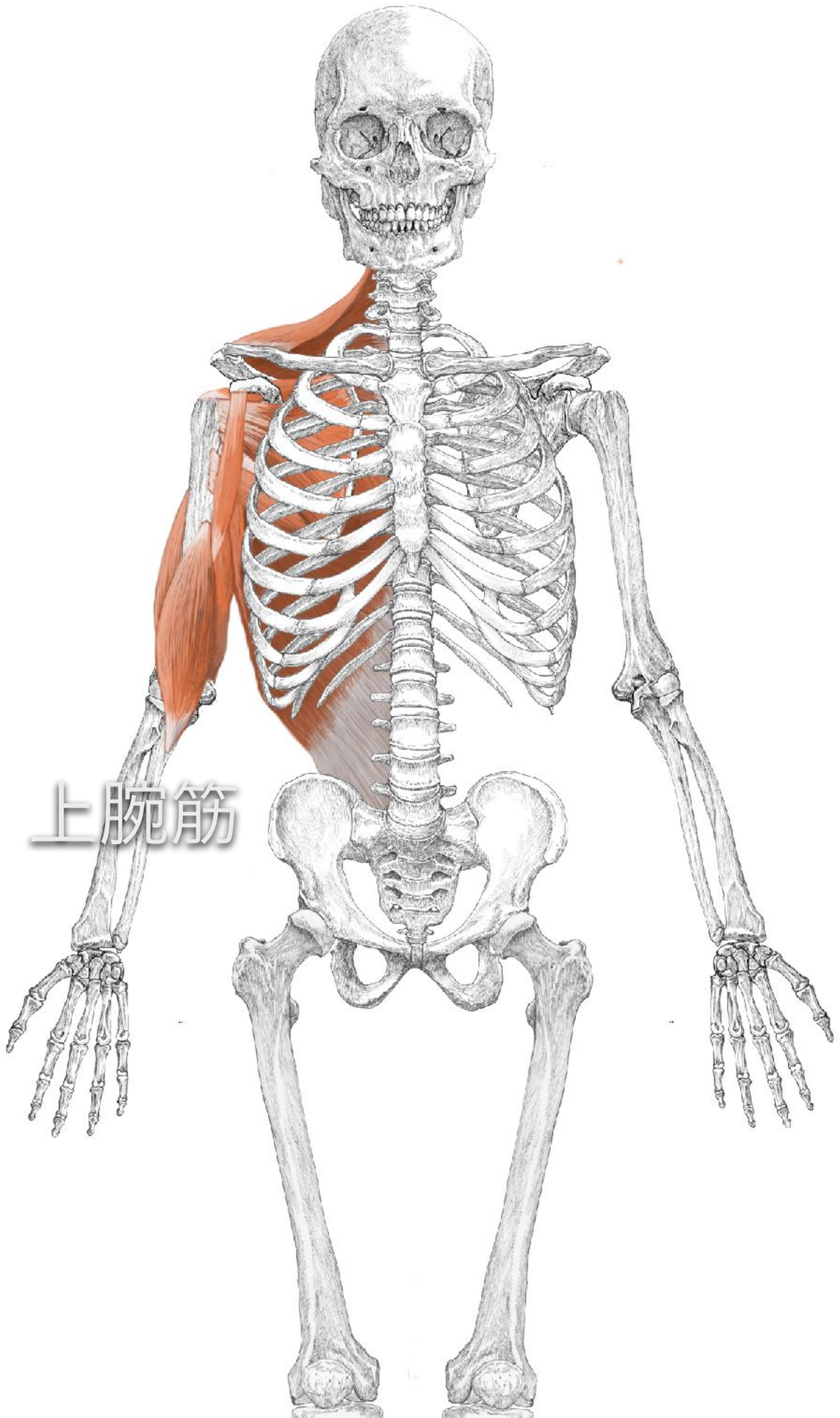

上腕筋

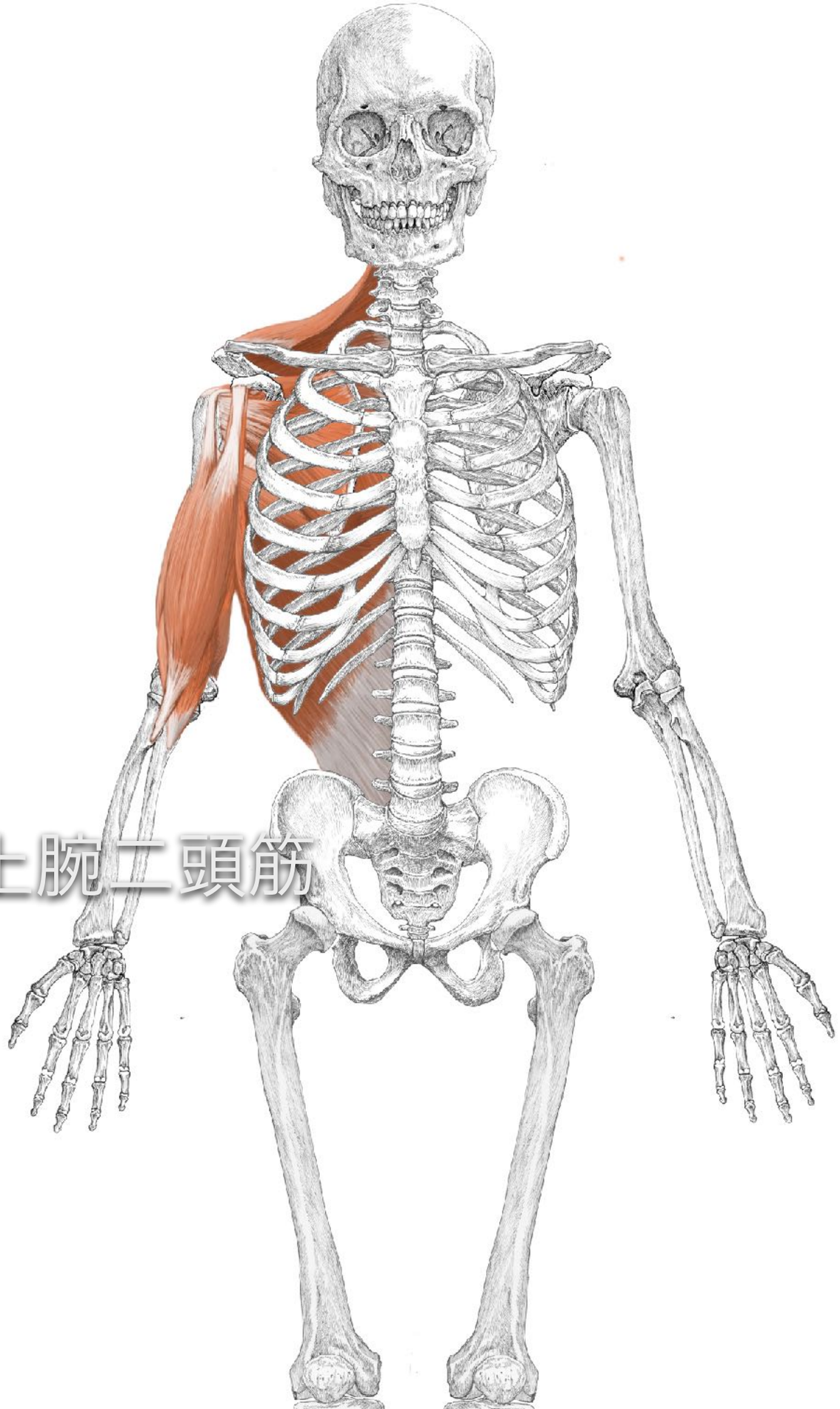

上腕二頭筋

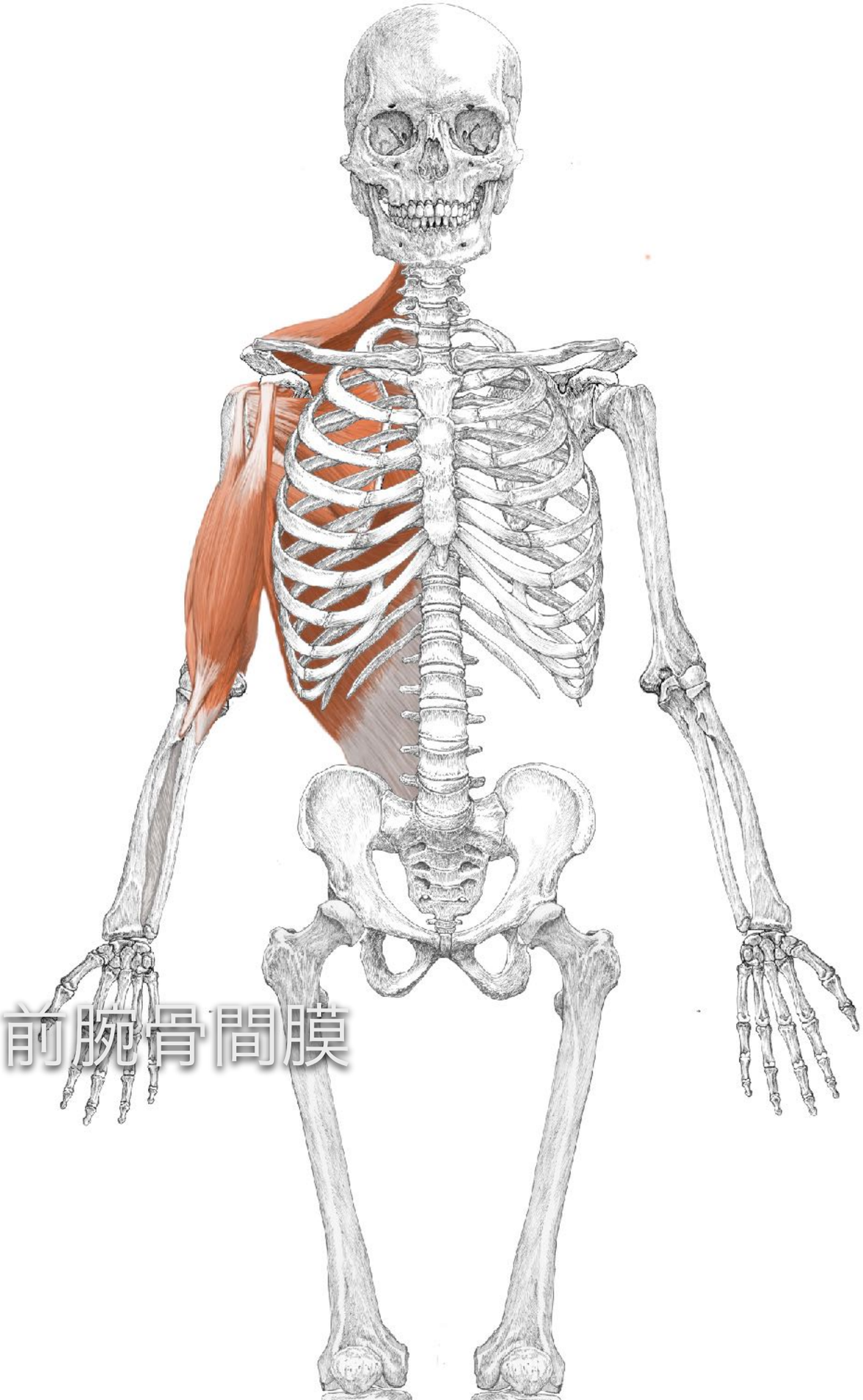

前腕骨間膜

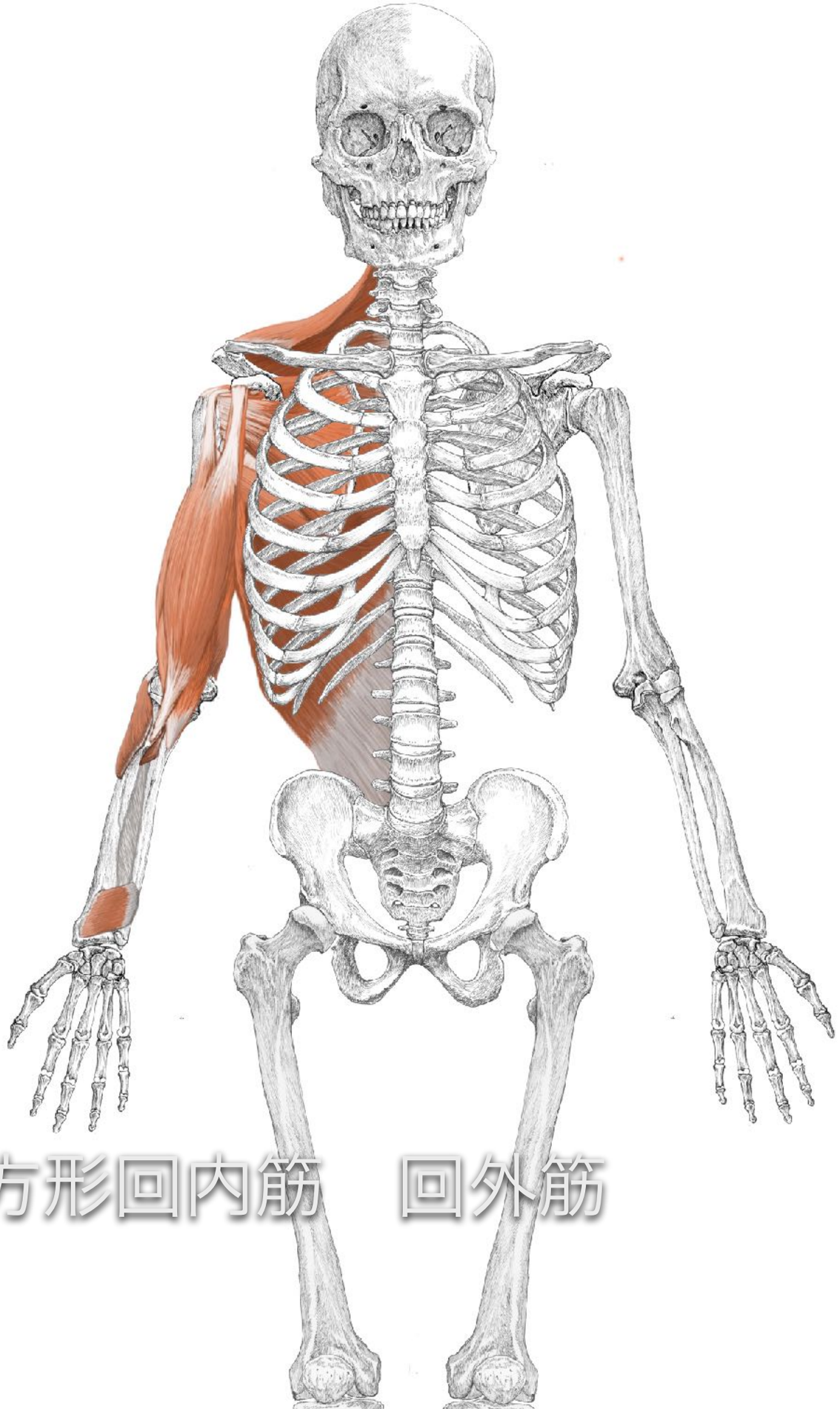

方形回内筋　回外筋

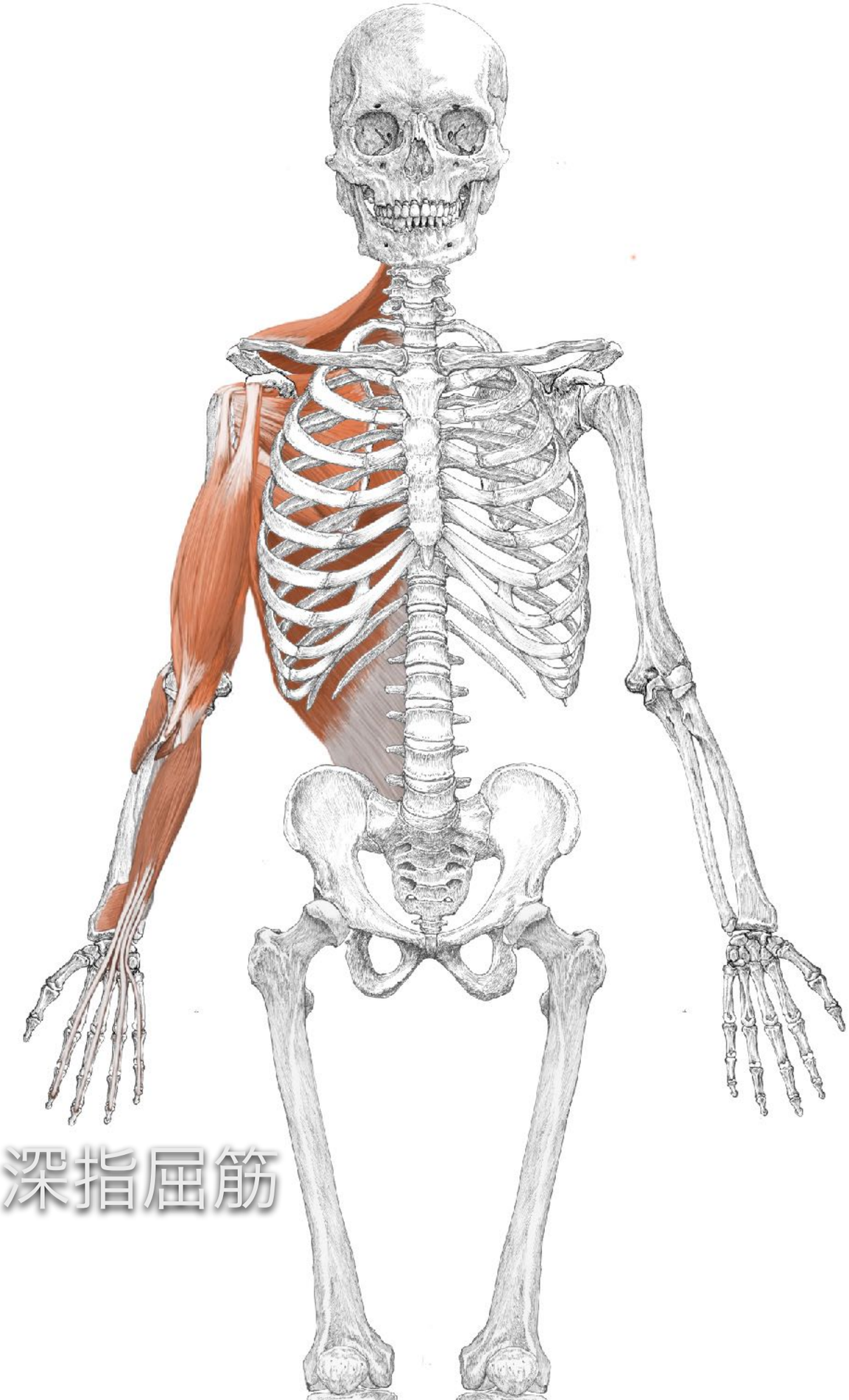

深指屈筋

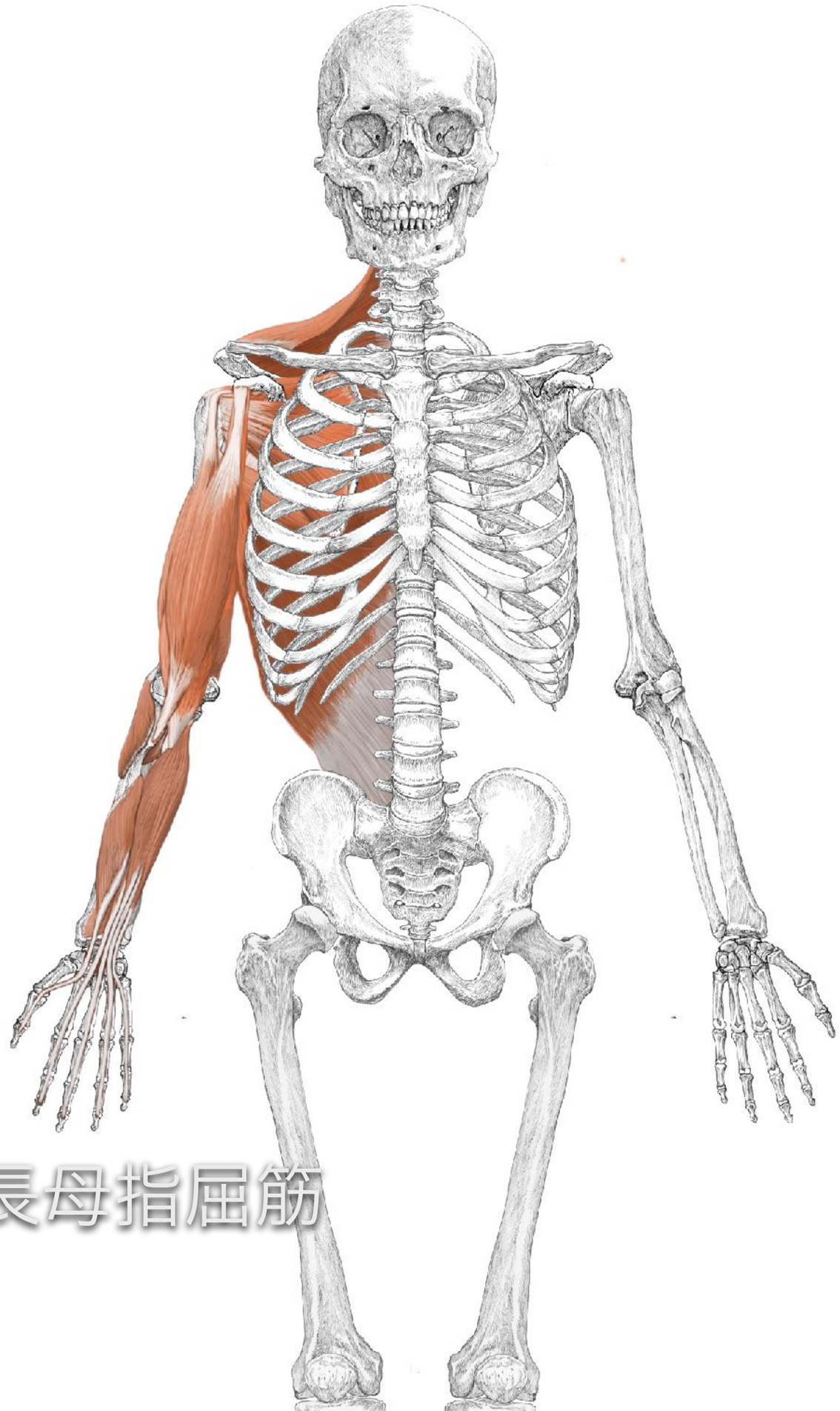

長母指屈筋

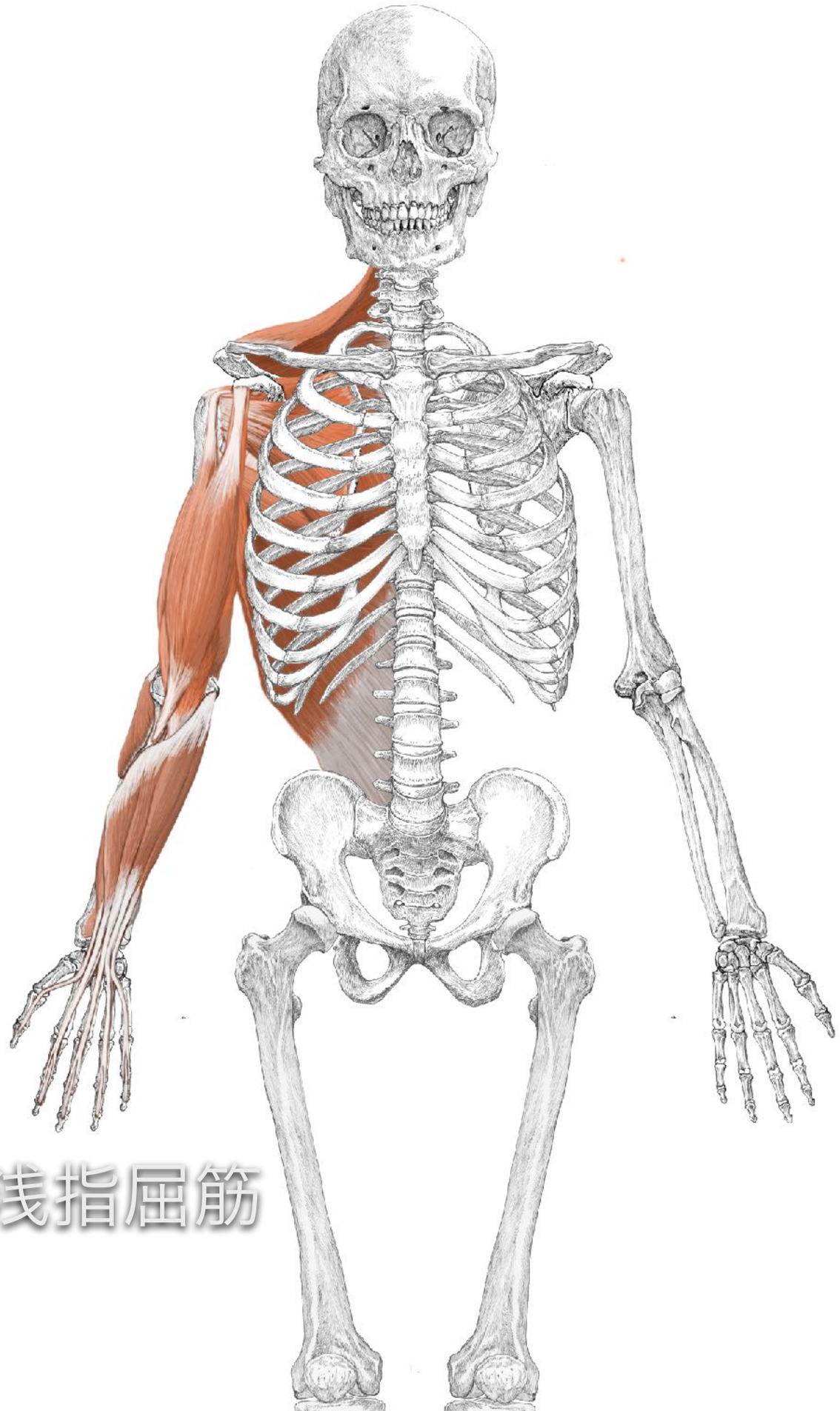

浅指屈筋

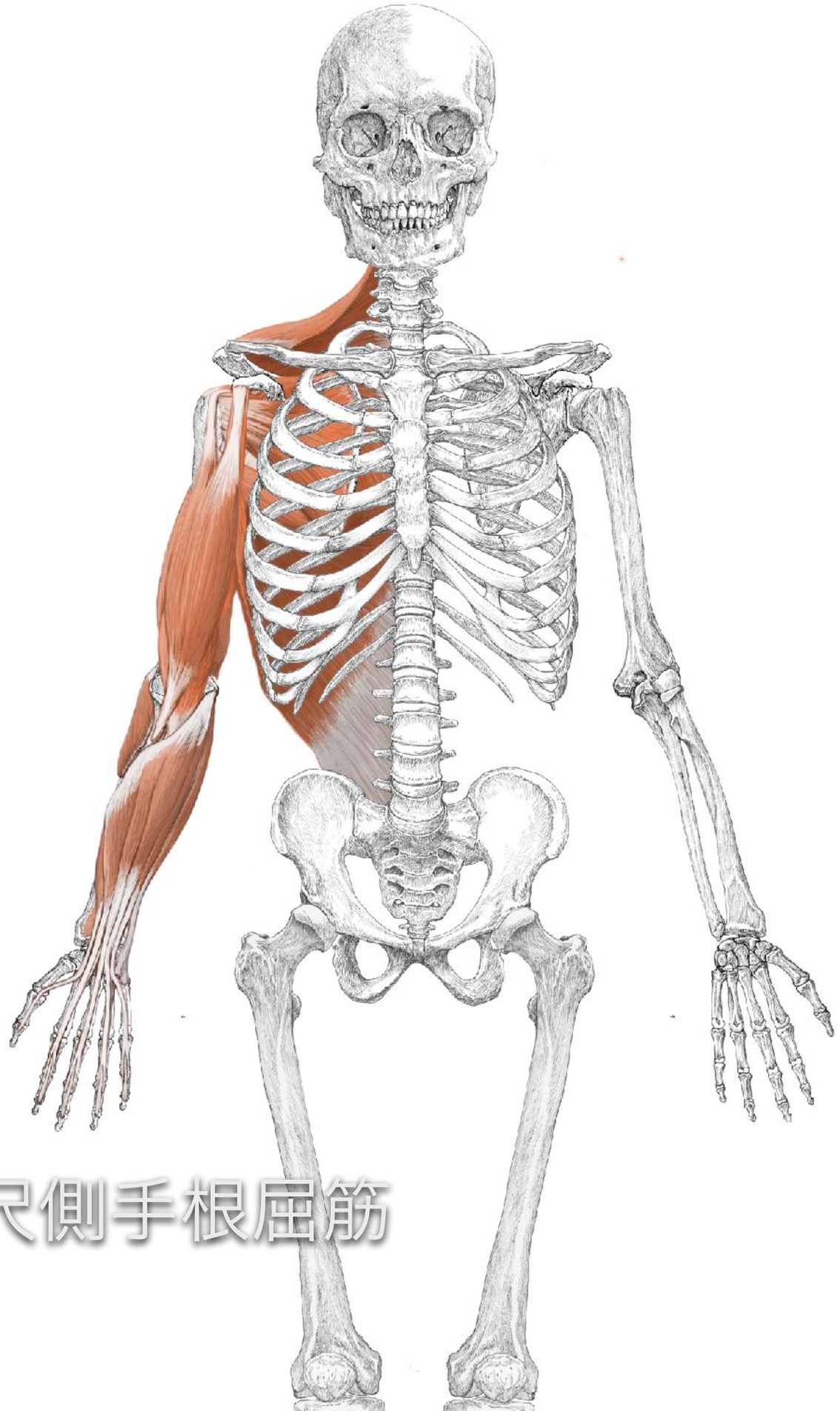

尺側手根屈筋

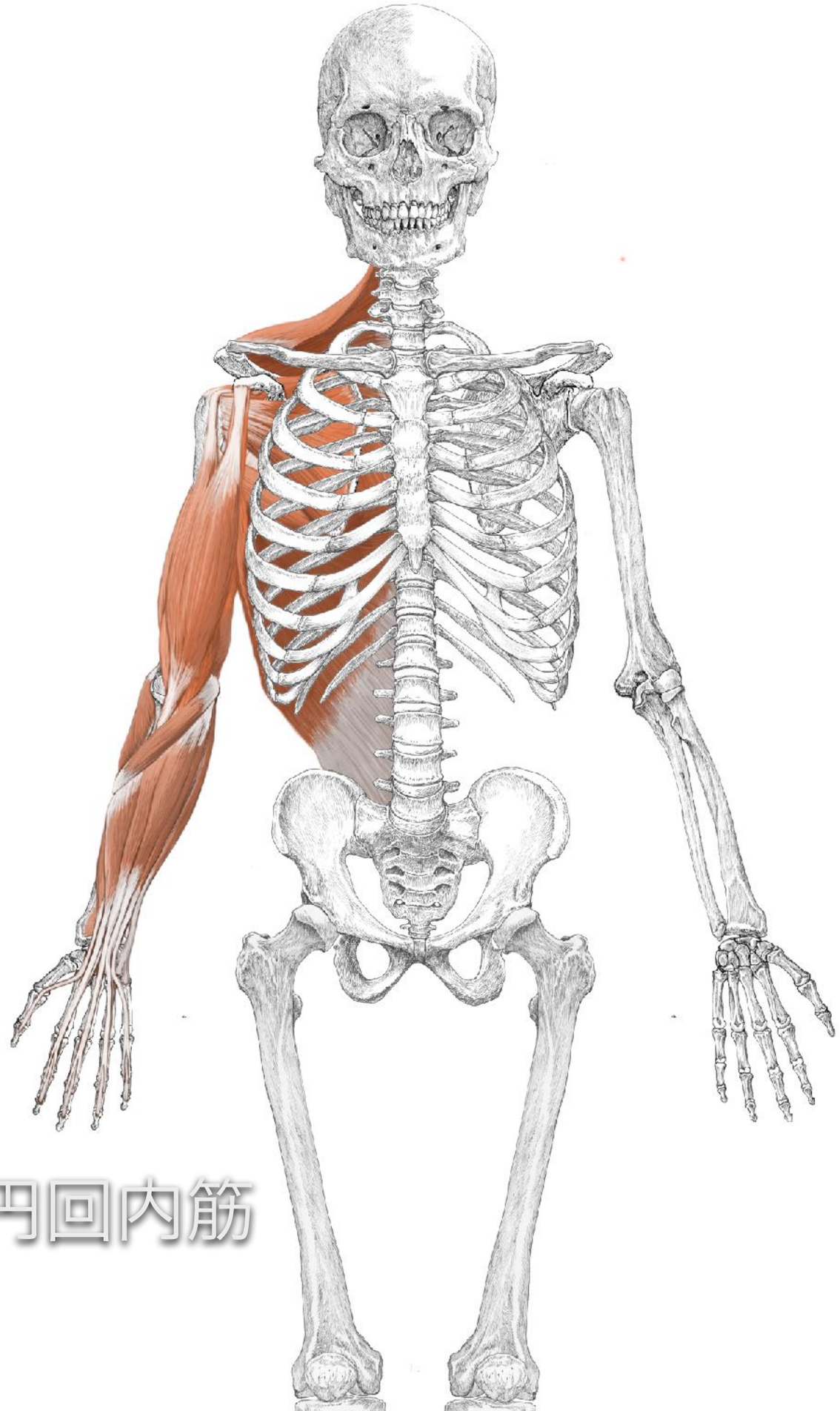

円回内筋

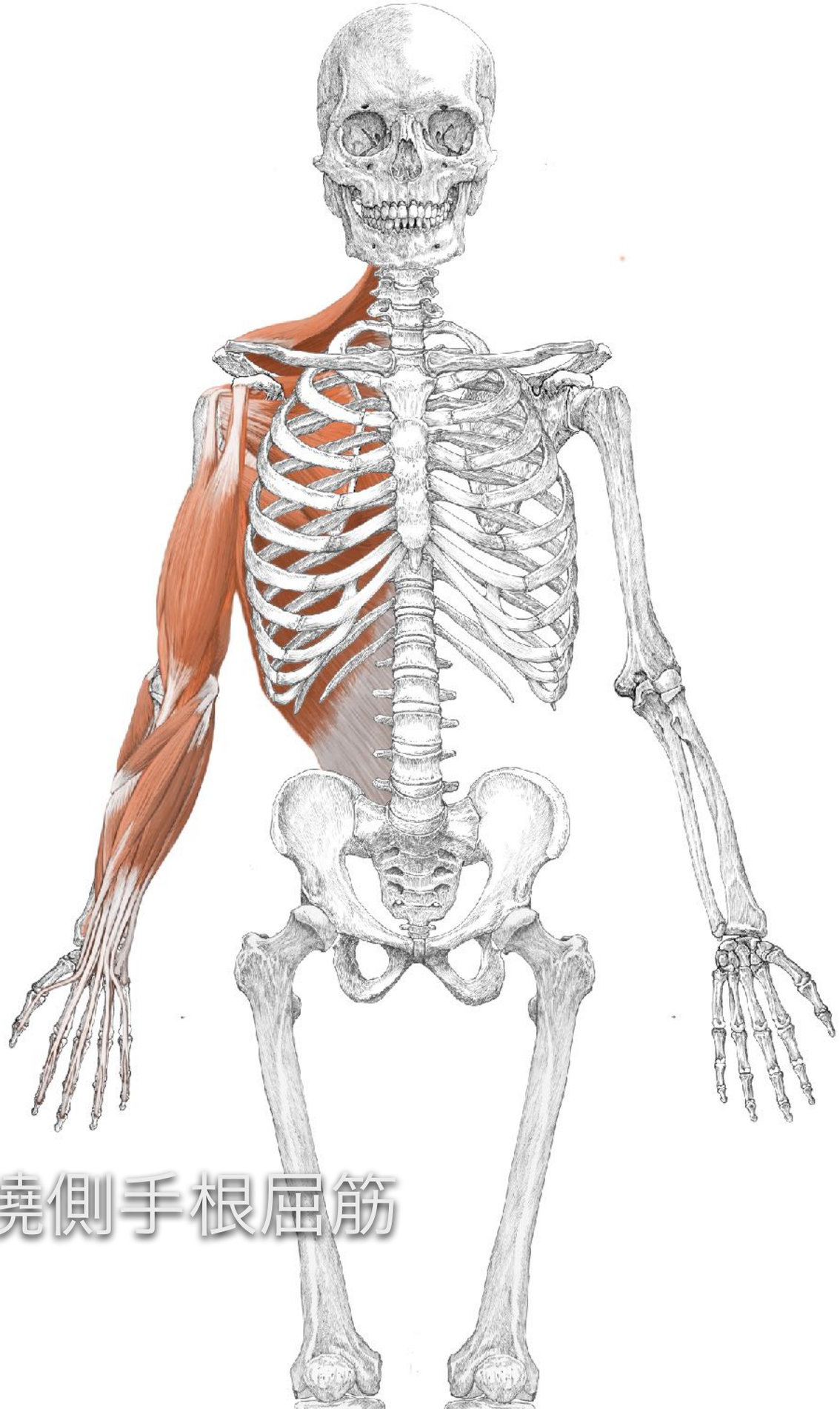

橈側手根屈筋

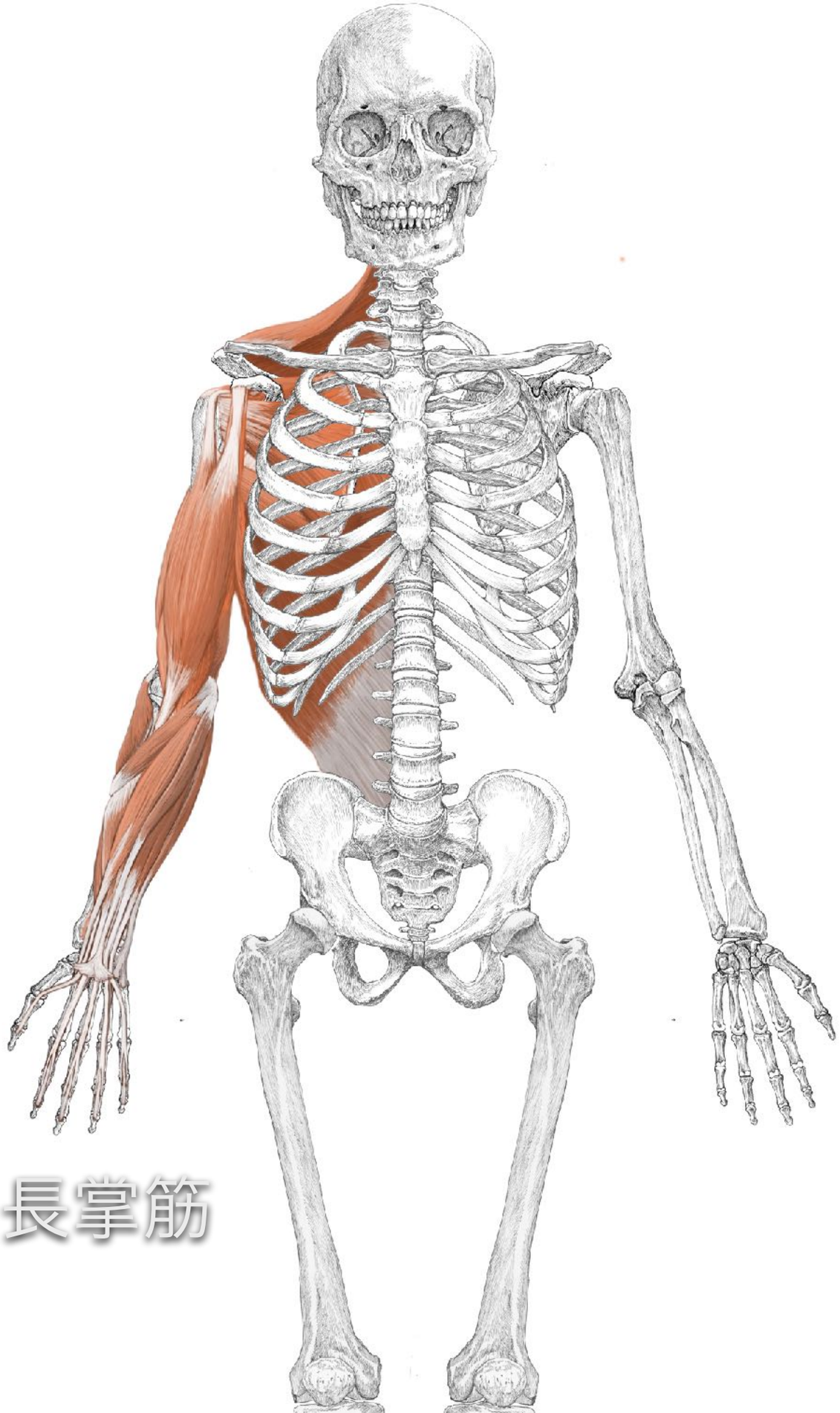

長掌筋

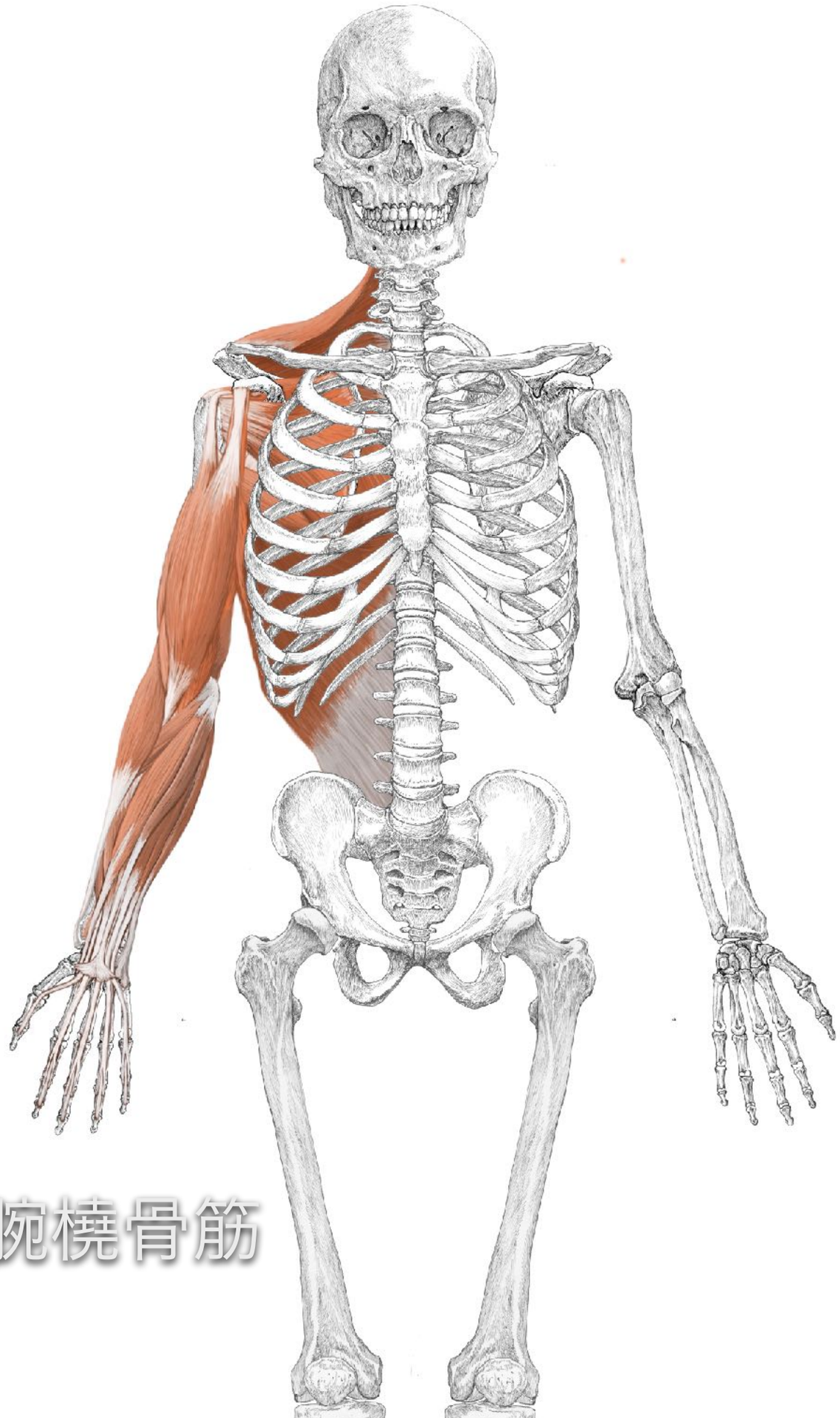

腕橈骨筋

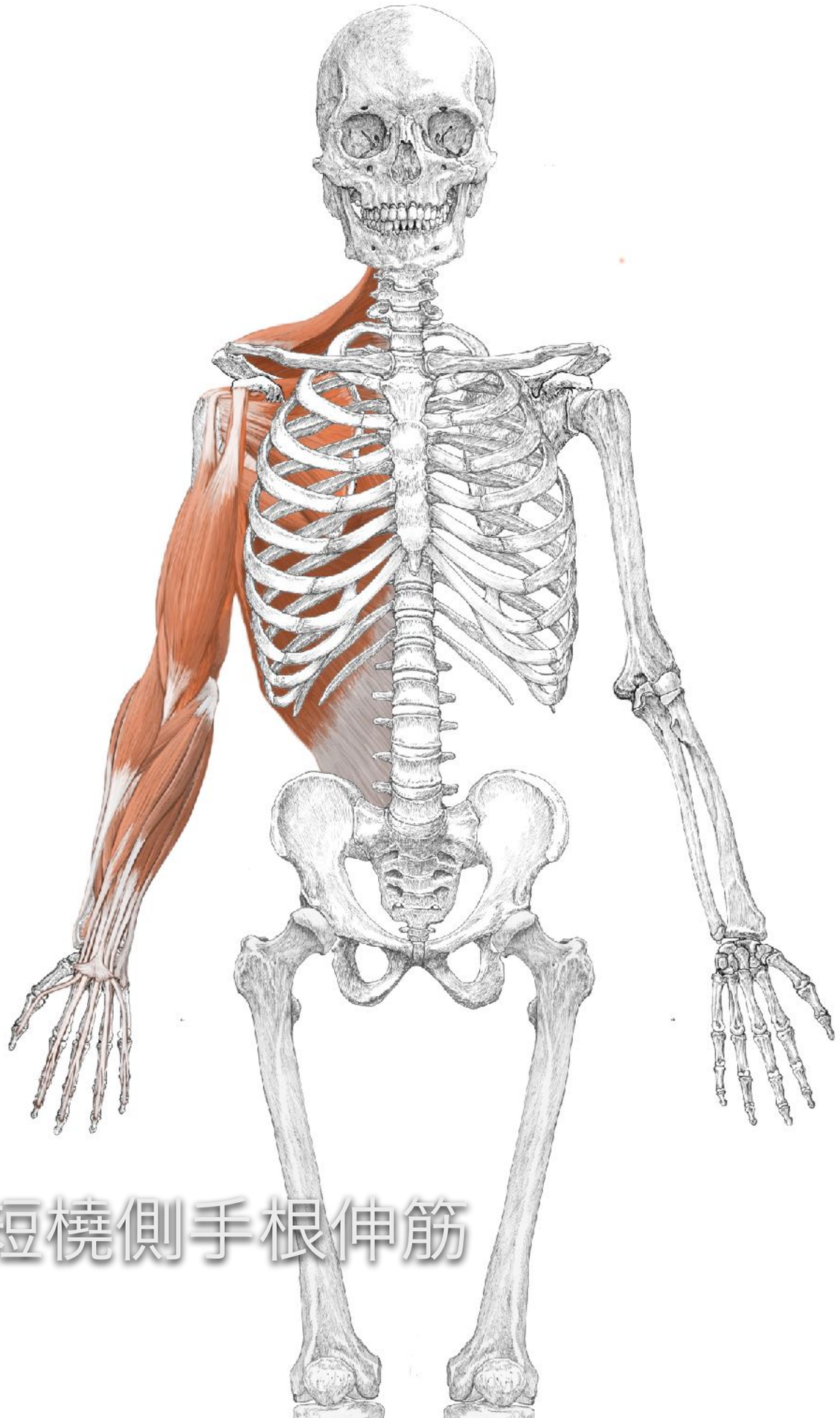

短橈側手根伸筋

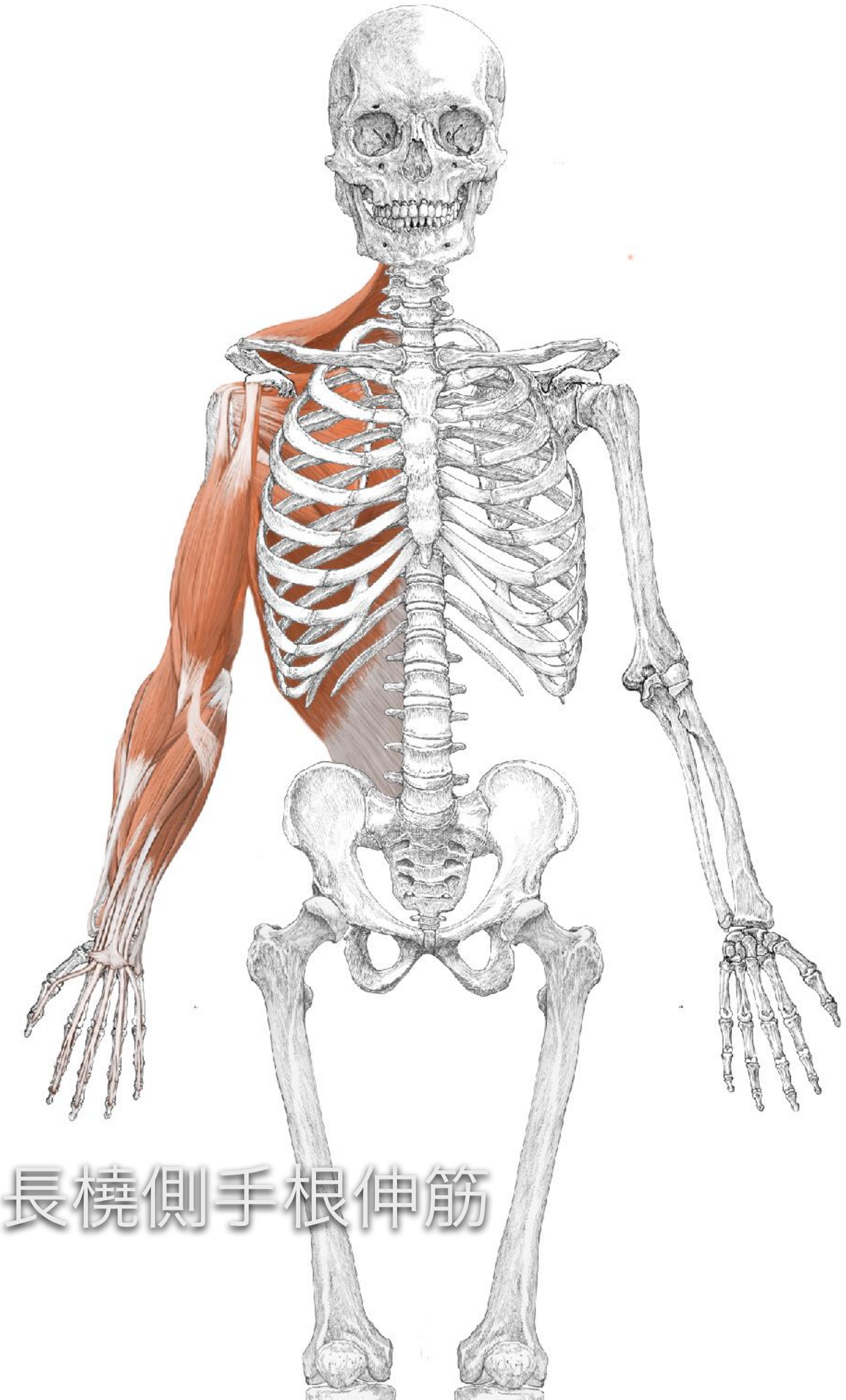

長橈側手根伸筋

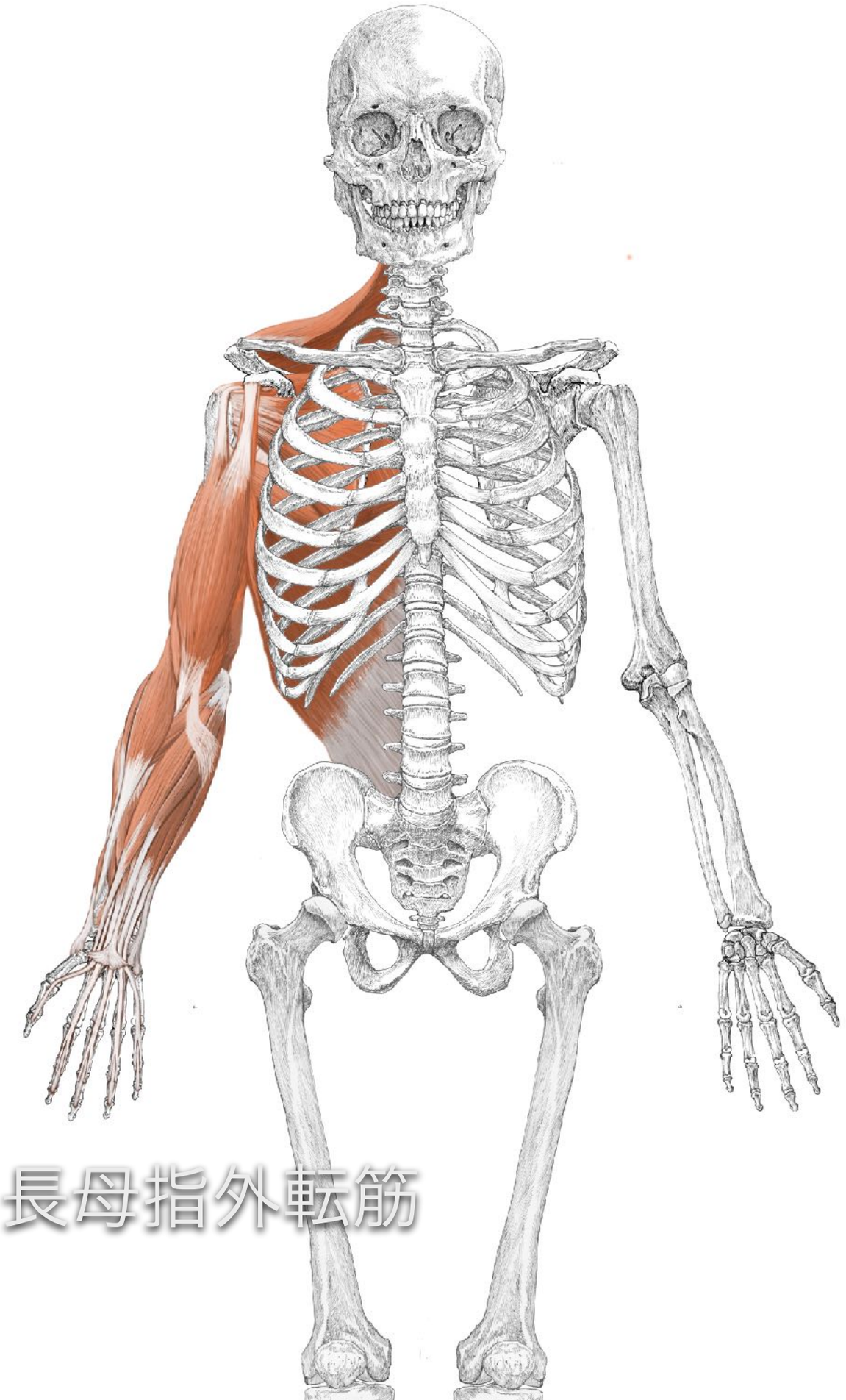

長母指外転筋

肋間筋

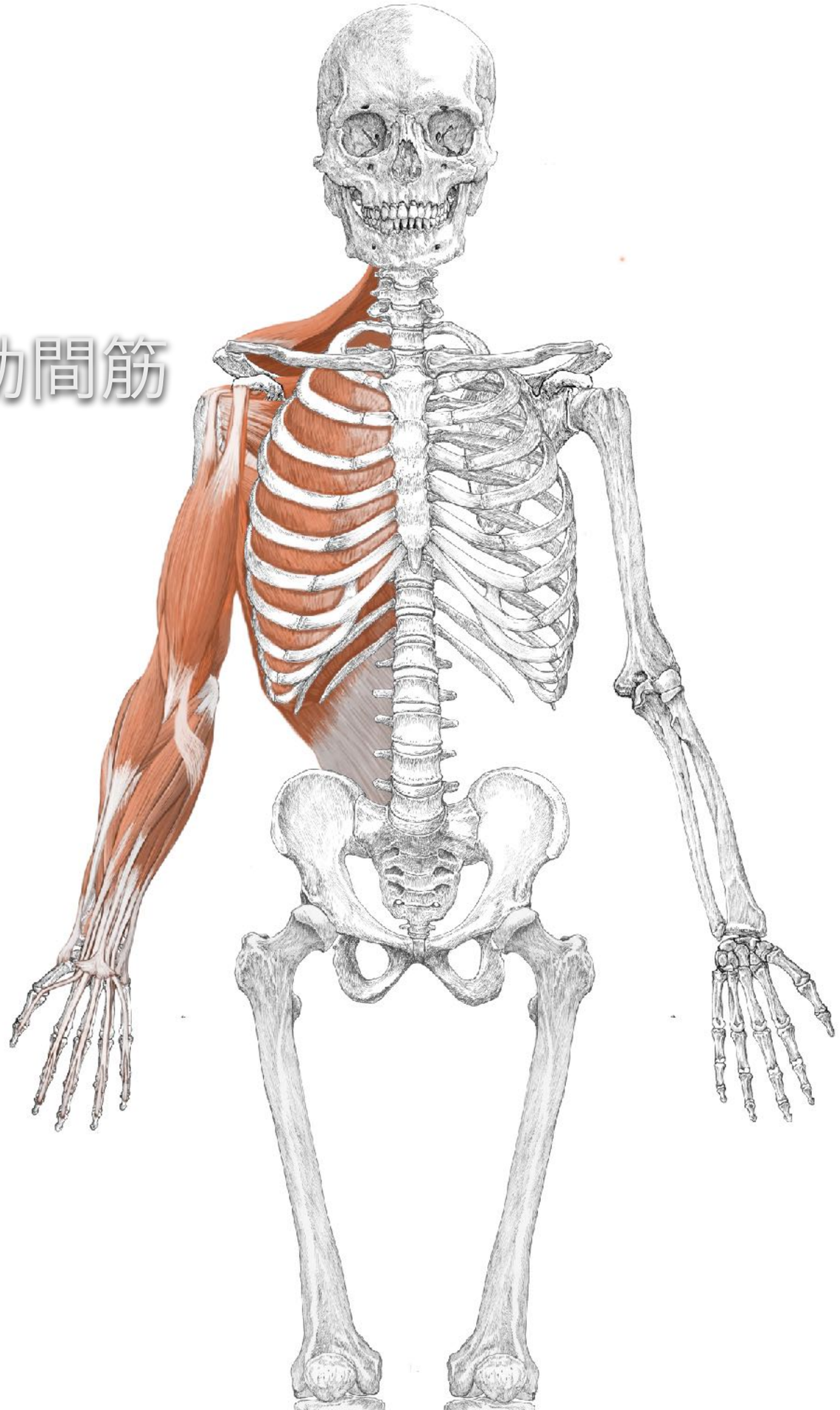

前鋸筋

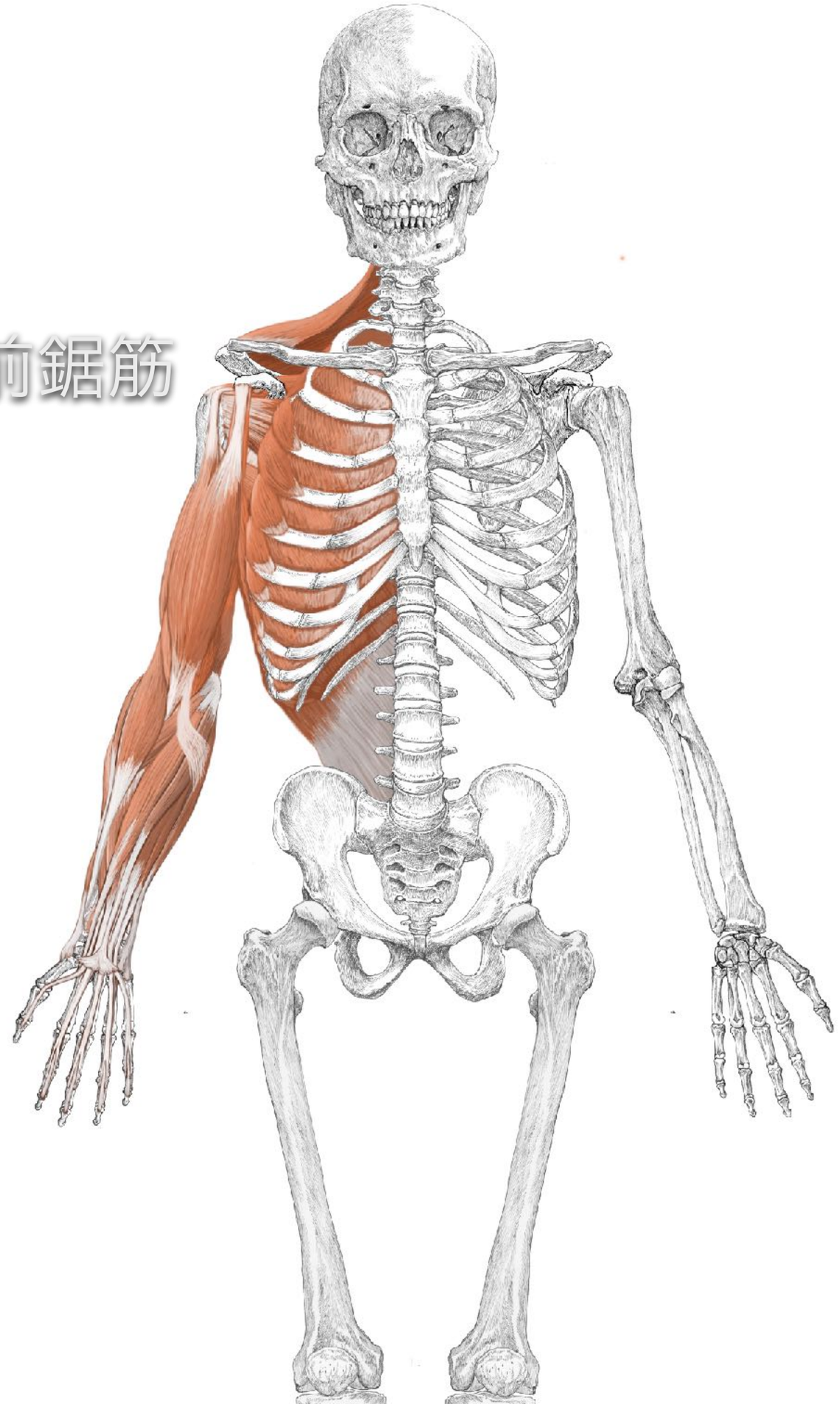

後斜角筋

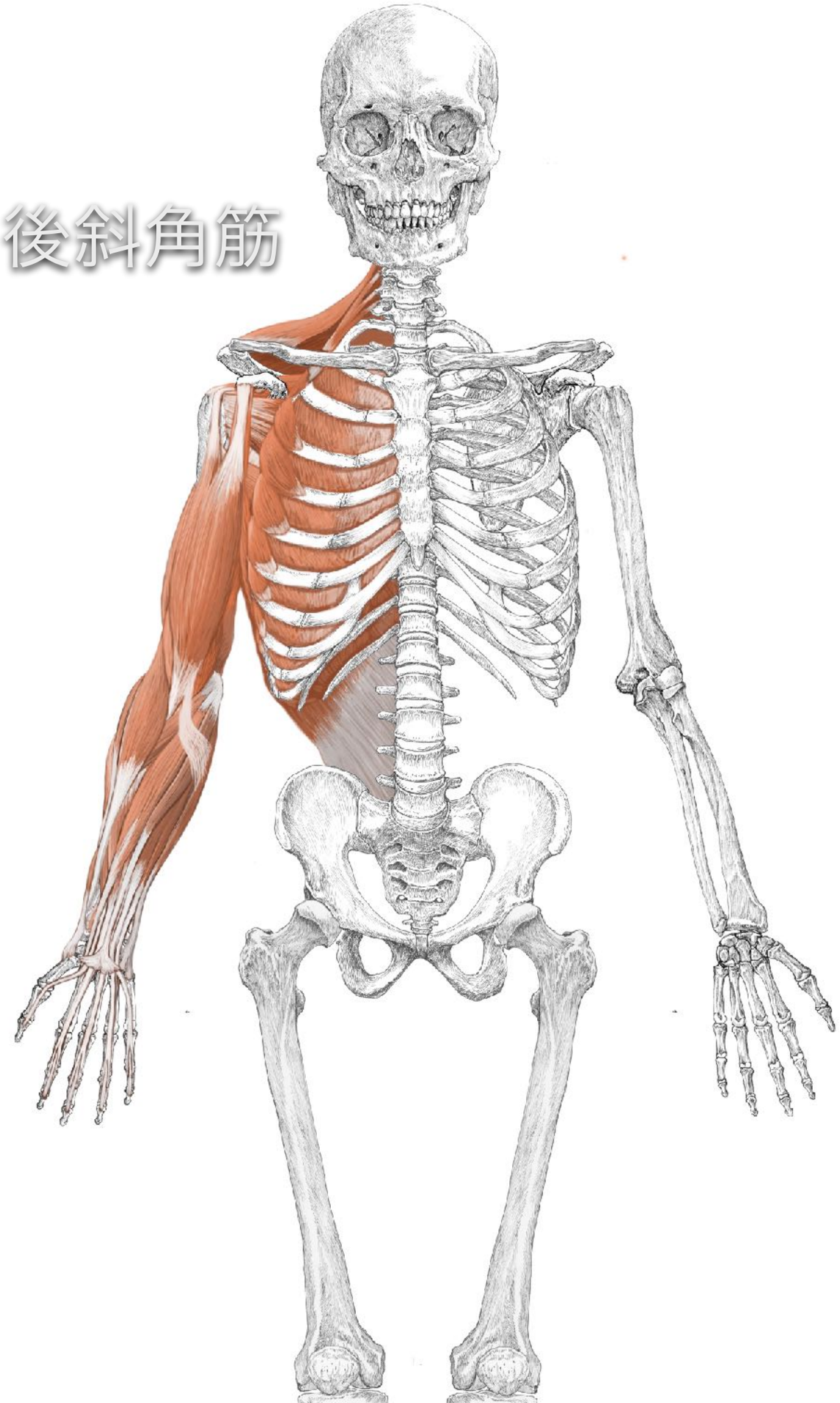

中斜角筋

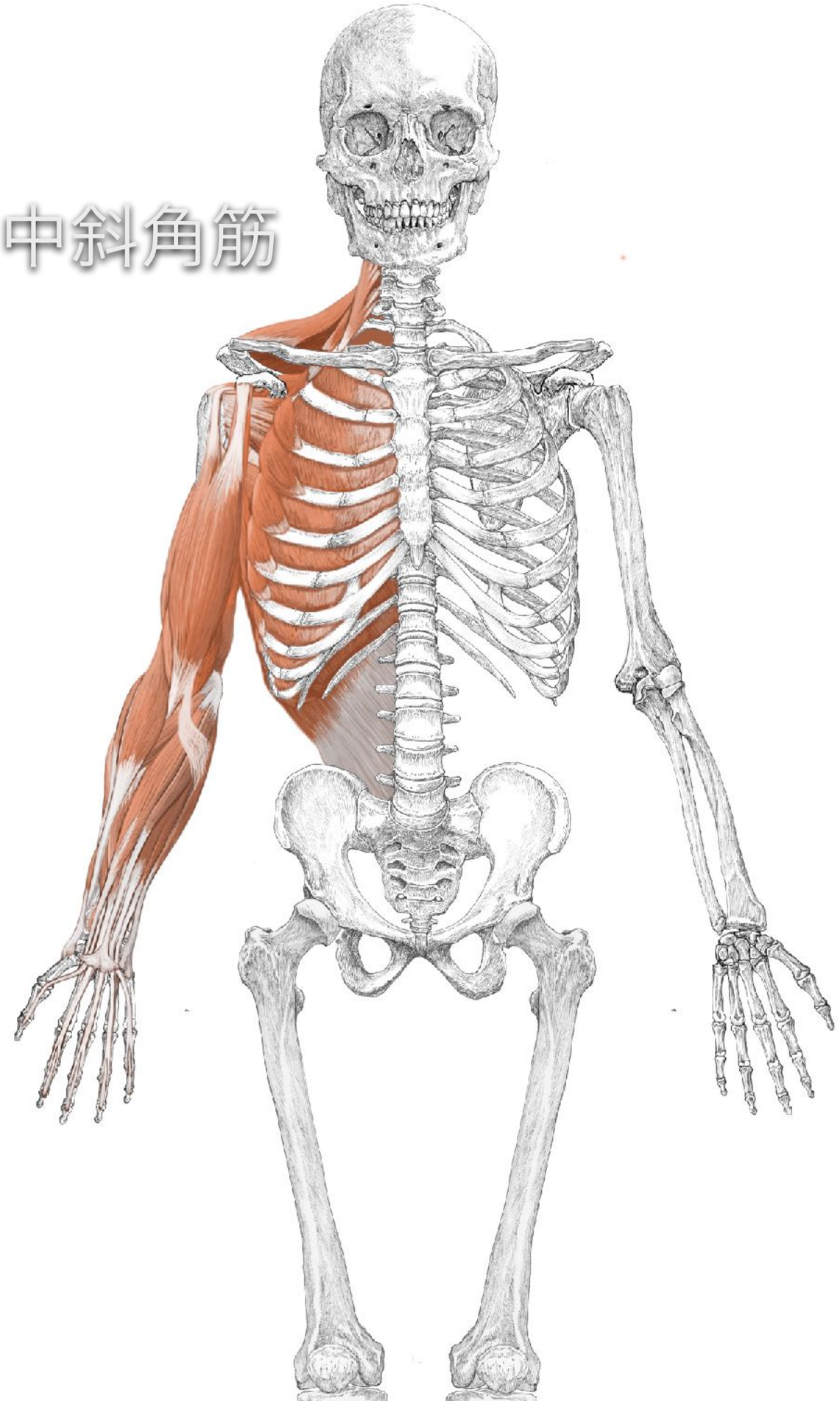

前斜角筋

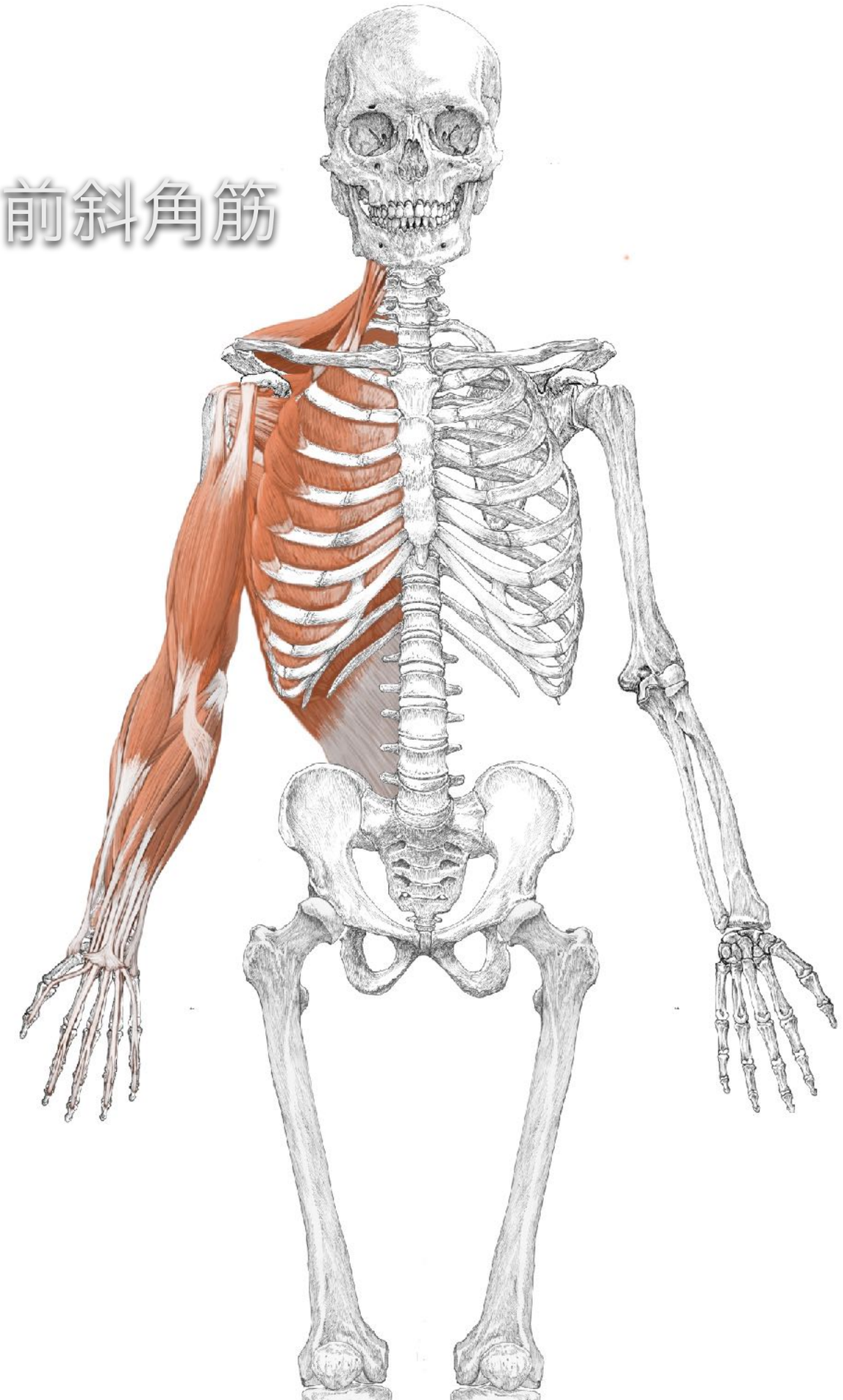

舌骨

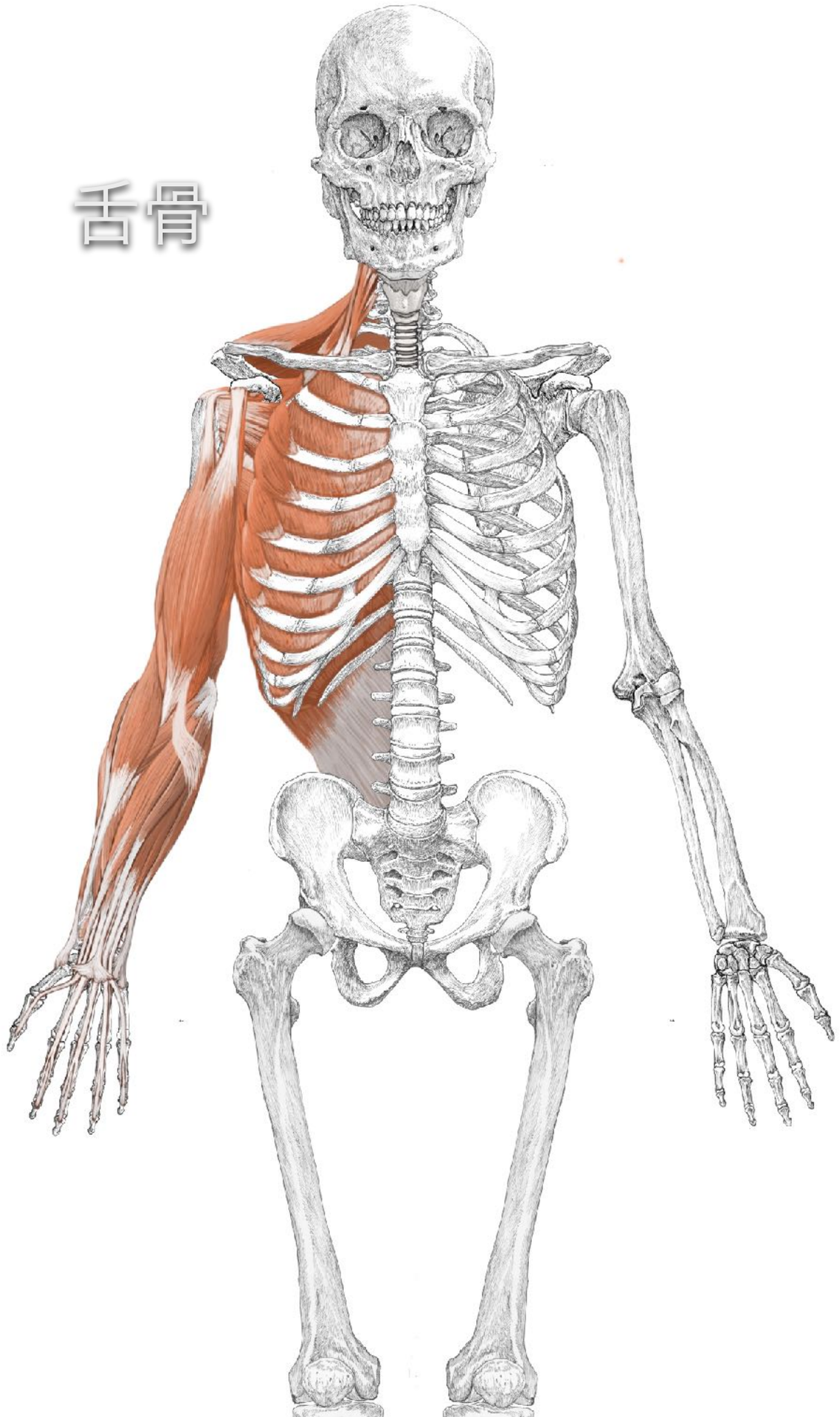

舌骨下筋群

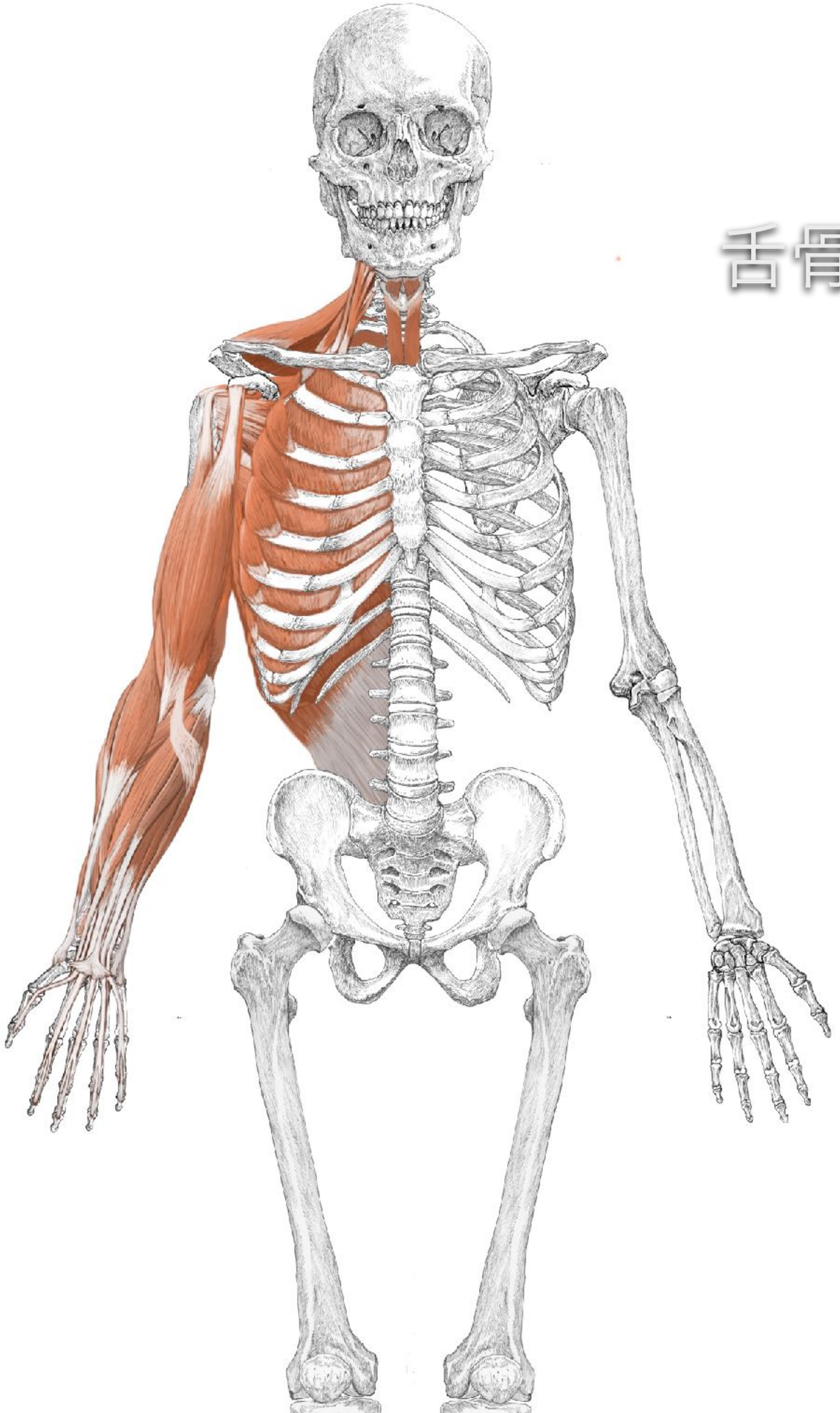

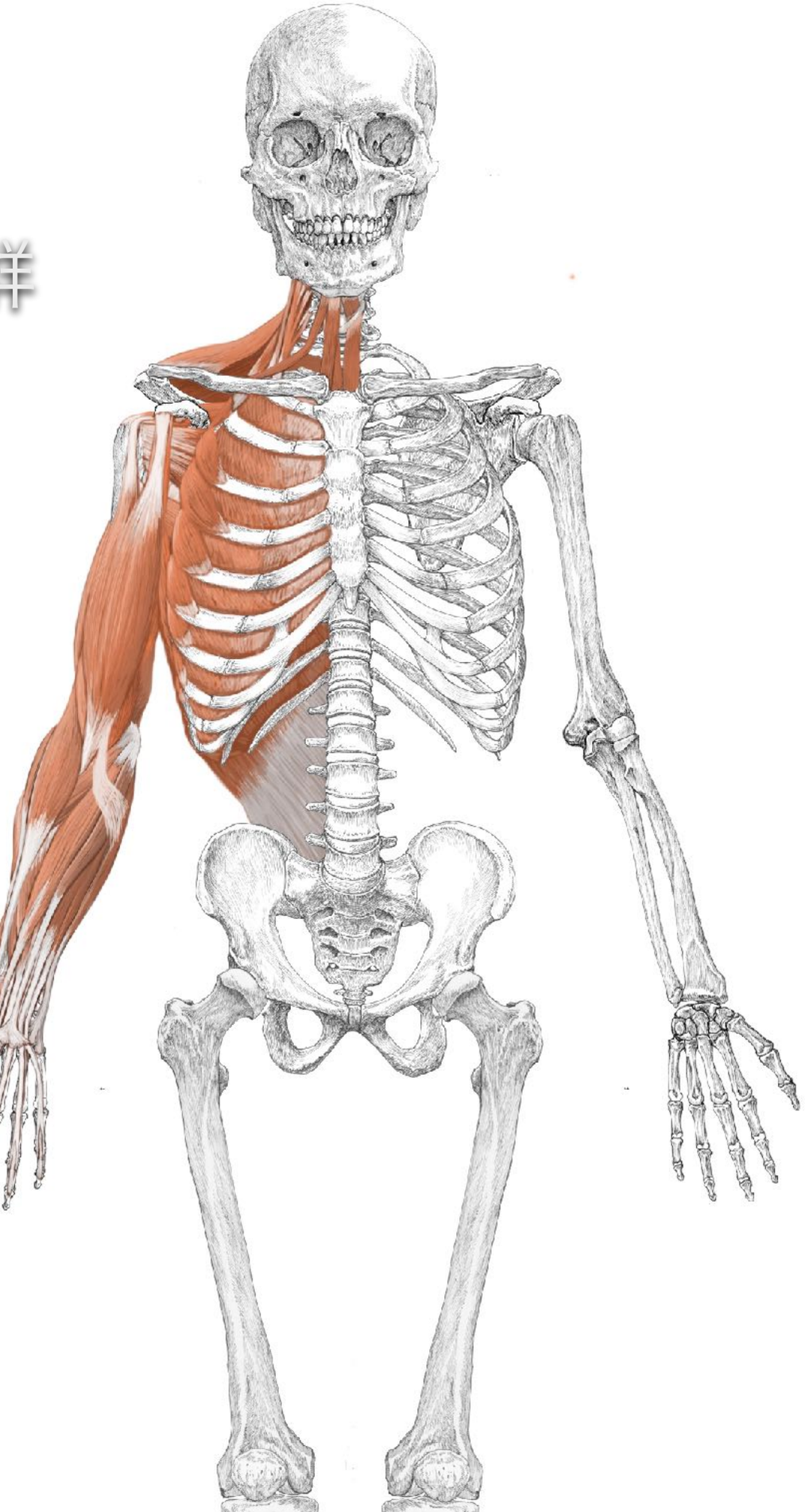

胸鎖乳突筋

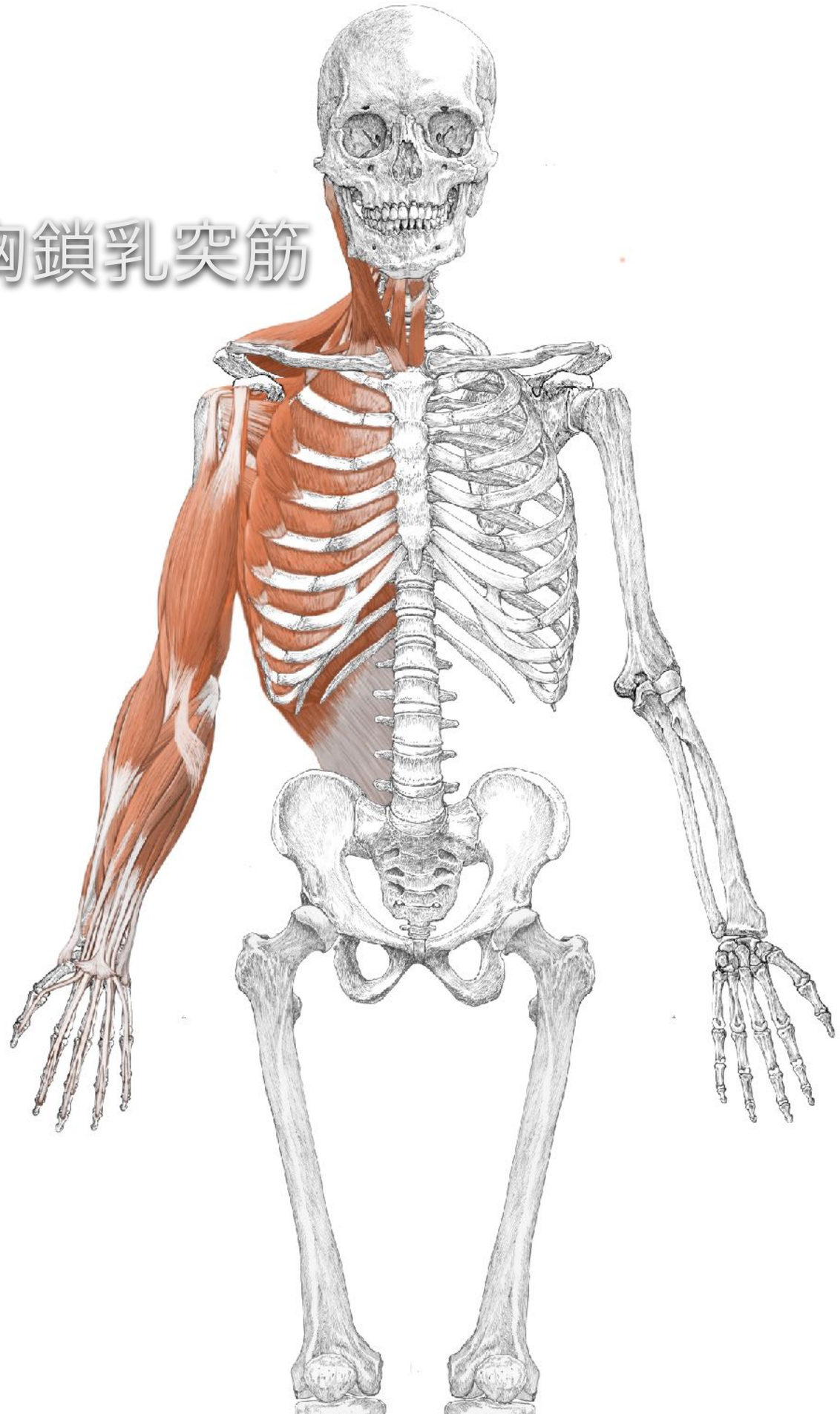

広背筋

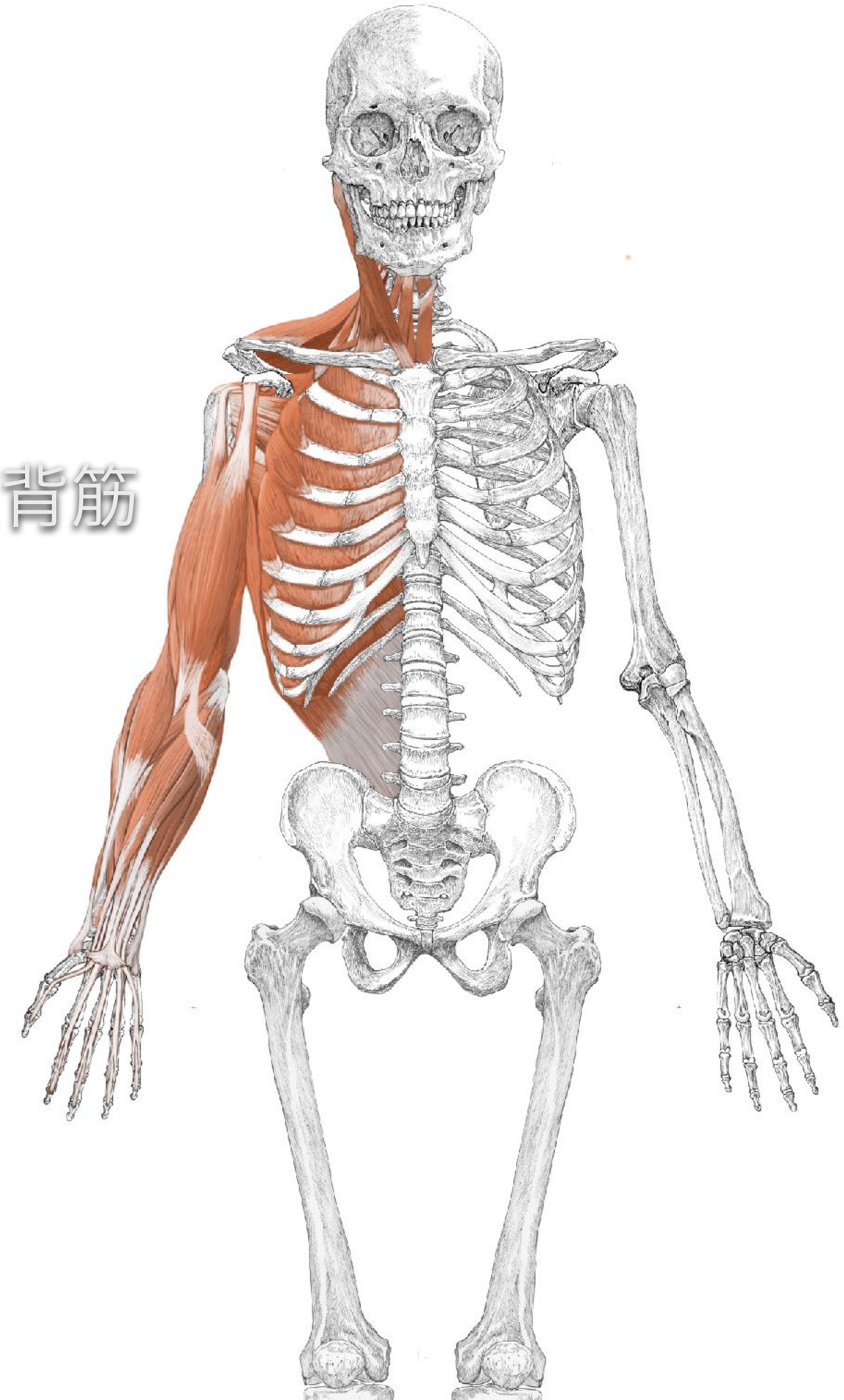

小胸筋

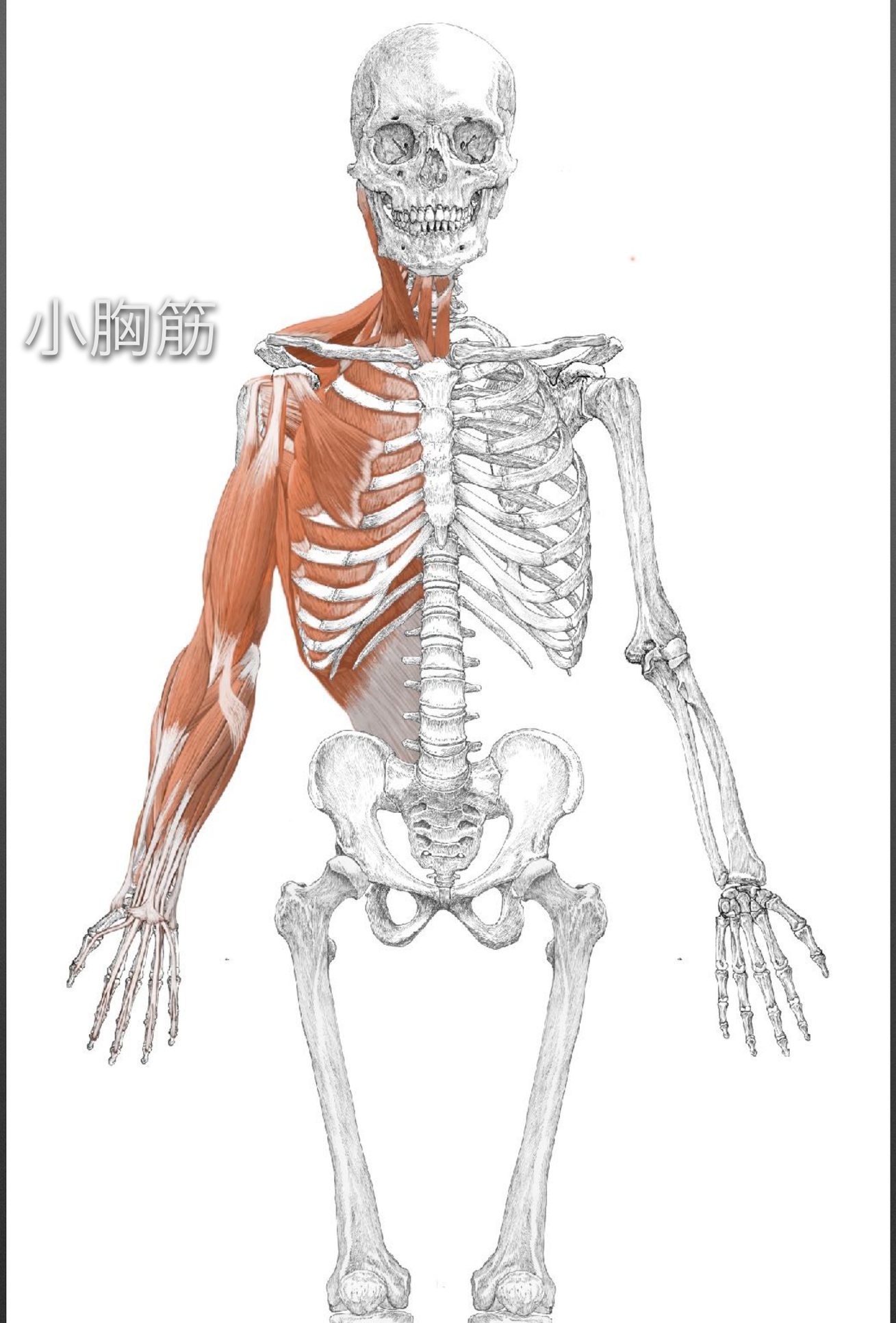

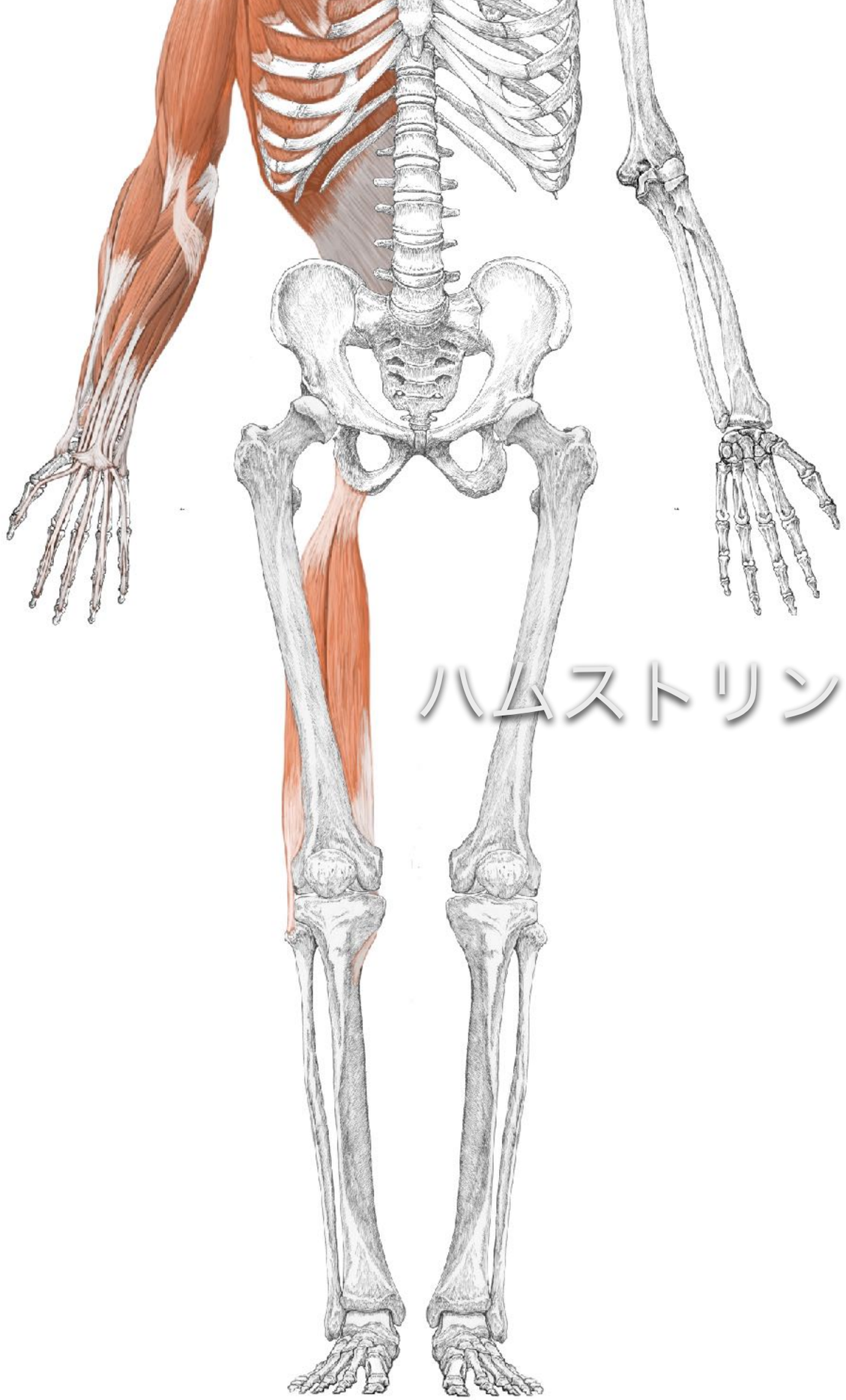
ハムストリングス

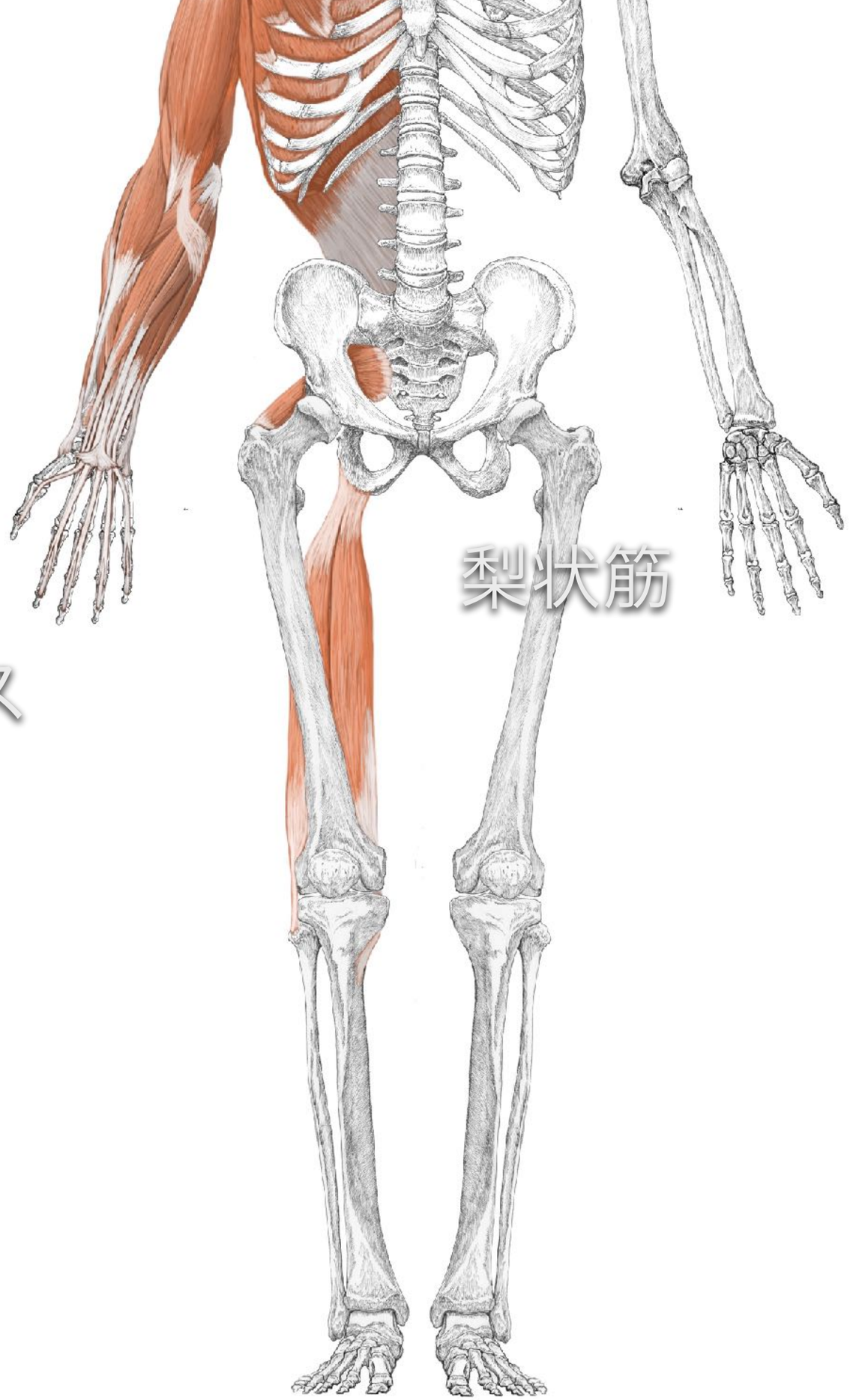
梨状筋

中臀筋

中臀筋

外閉鎖筋

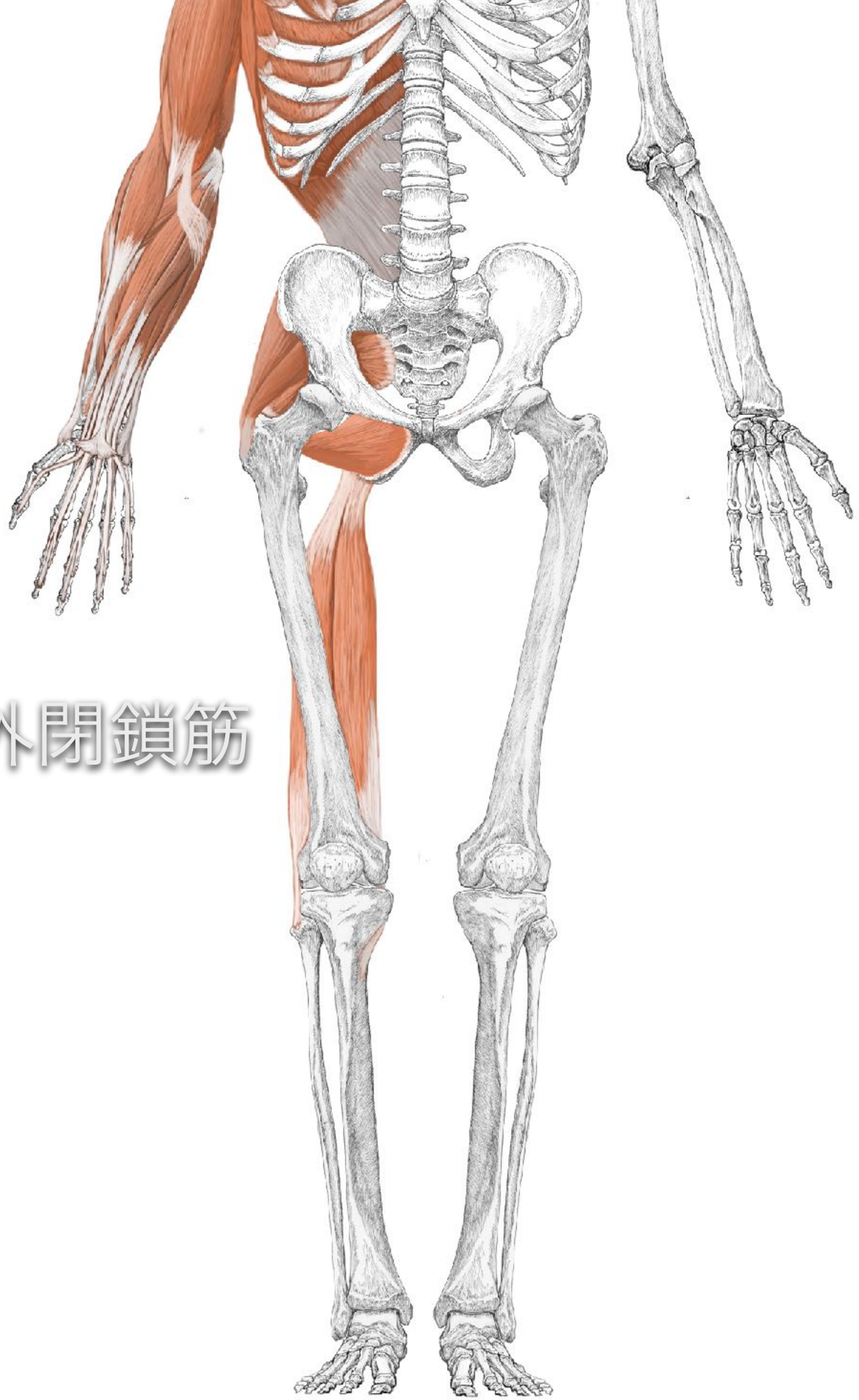

大内転筋

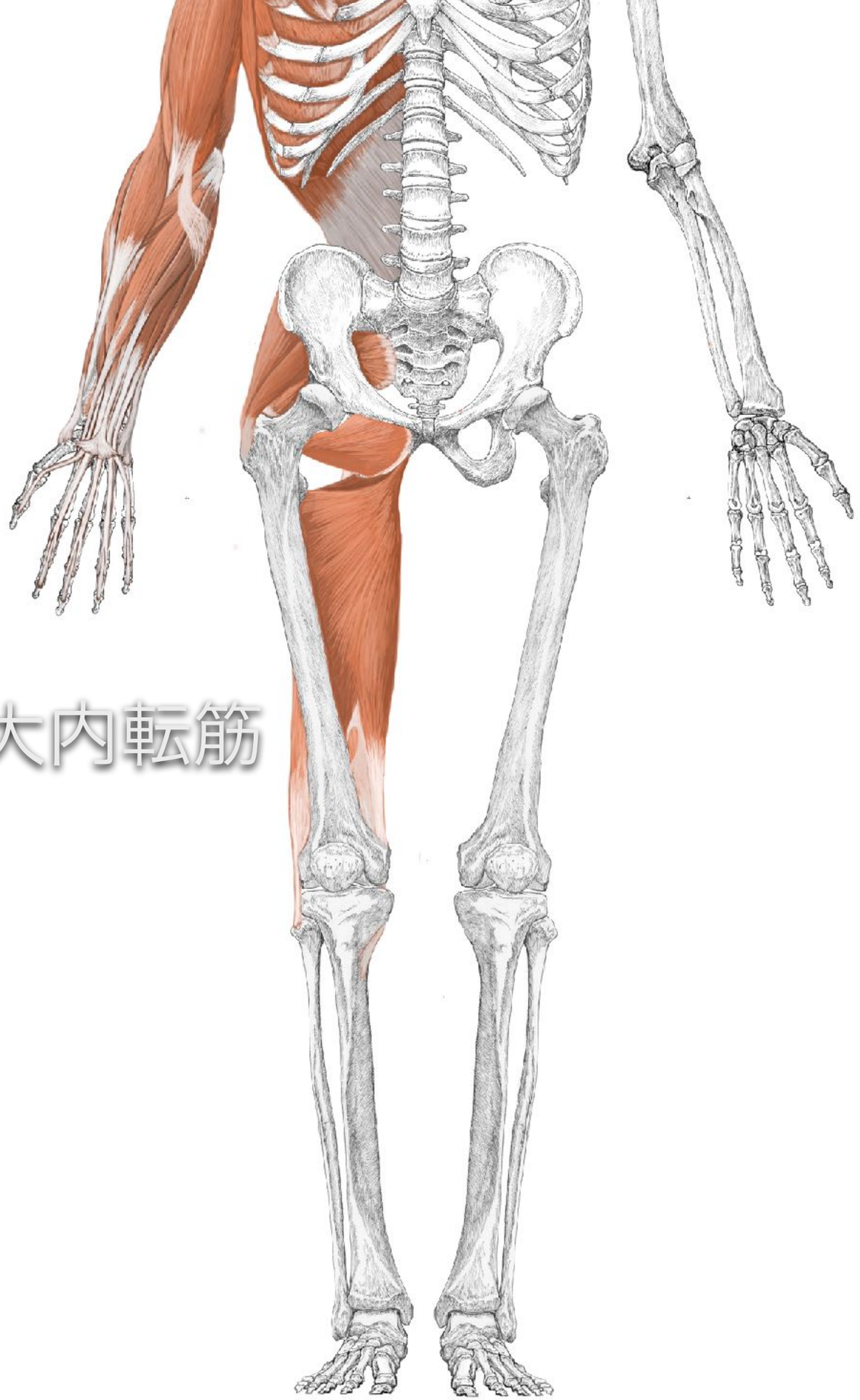

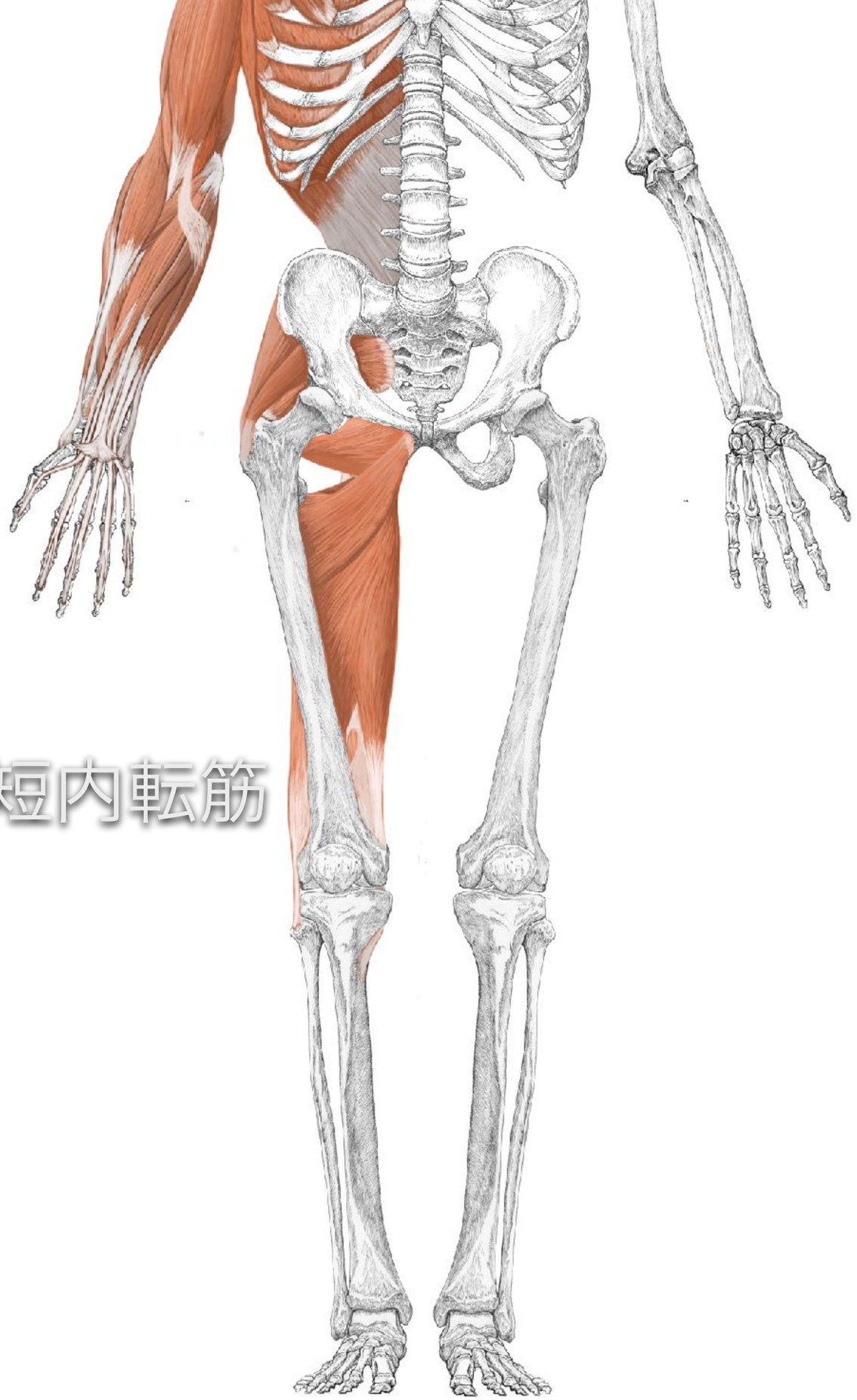

短内転筋

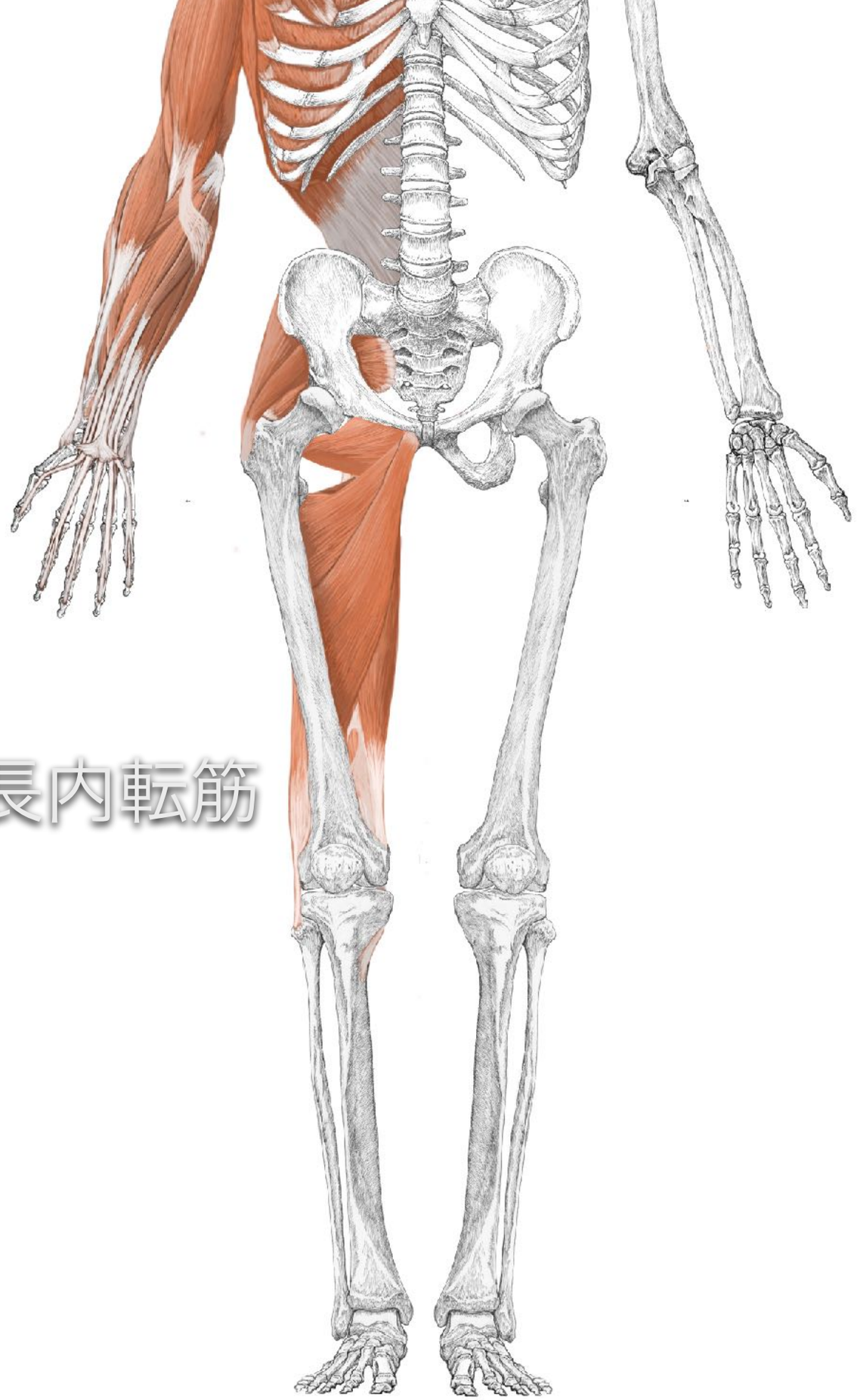

長内転筋

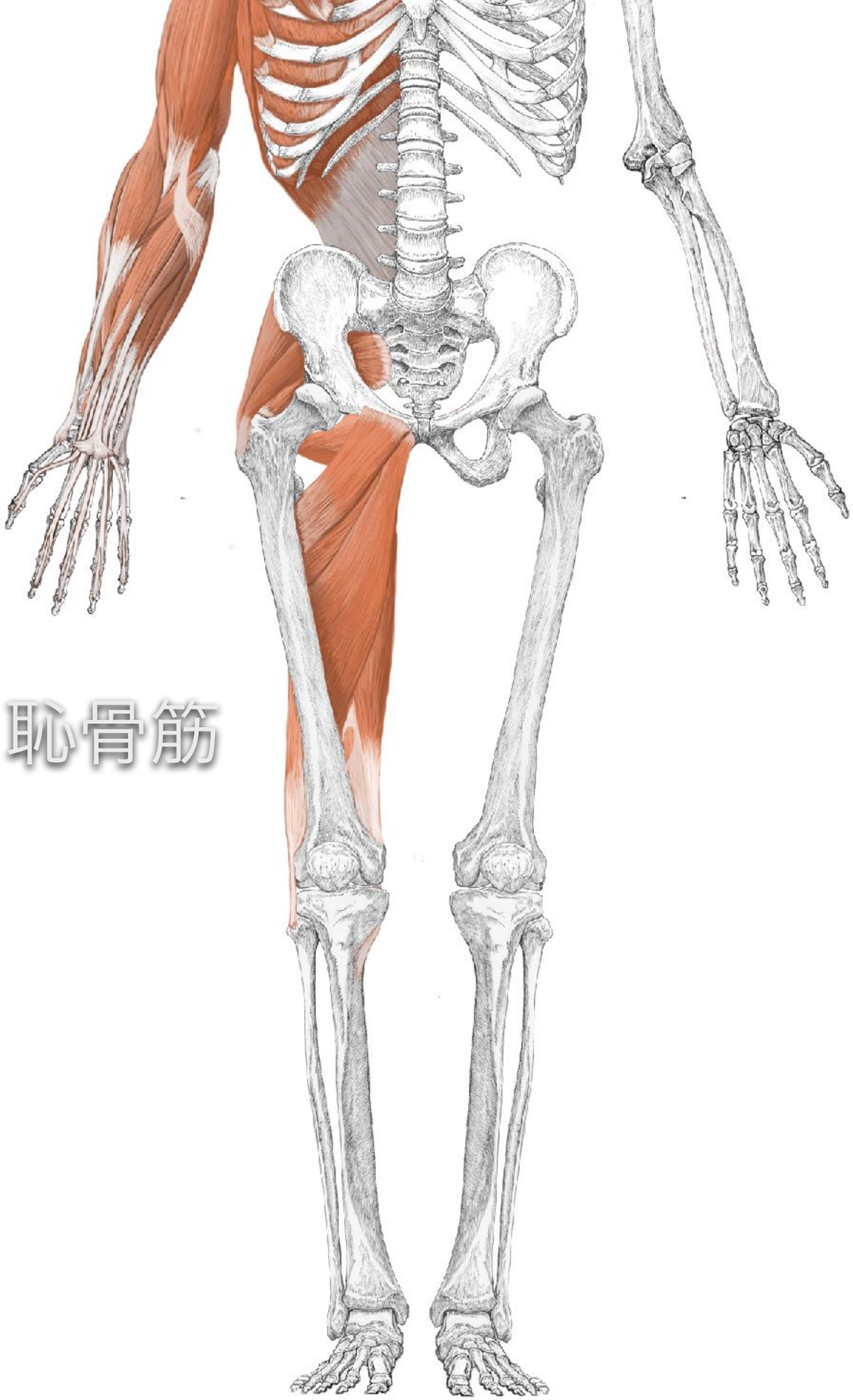
恥骨筋

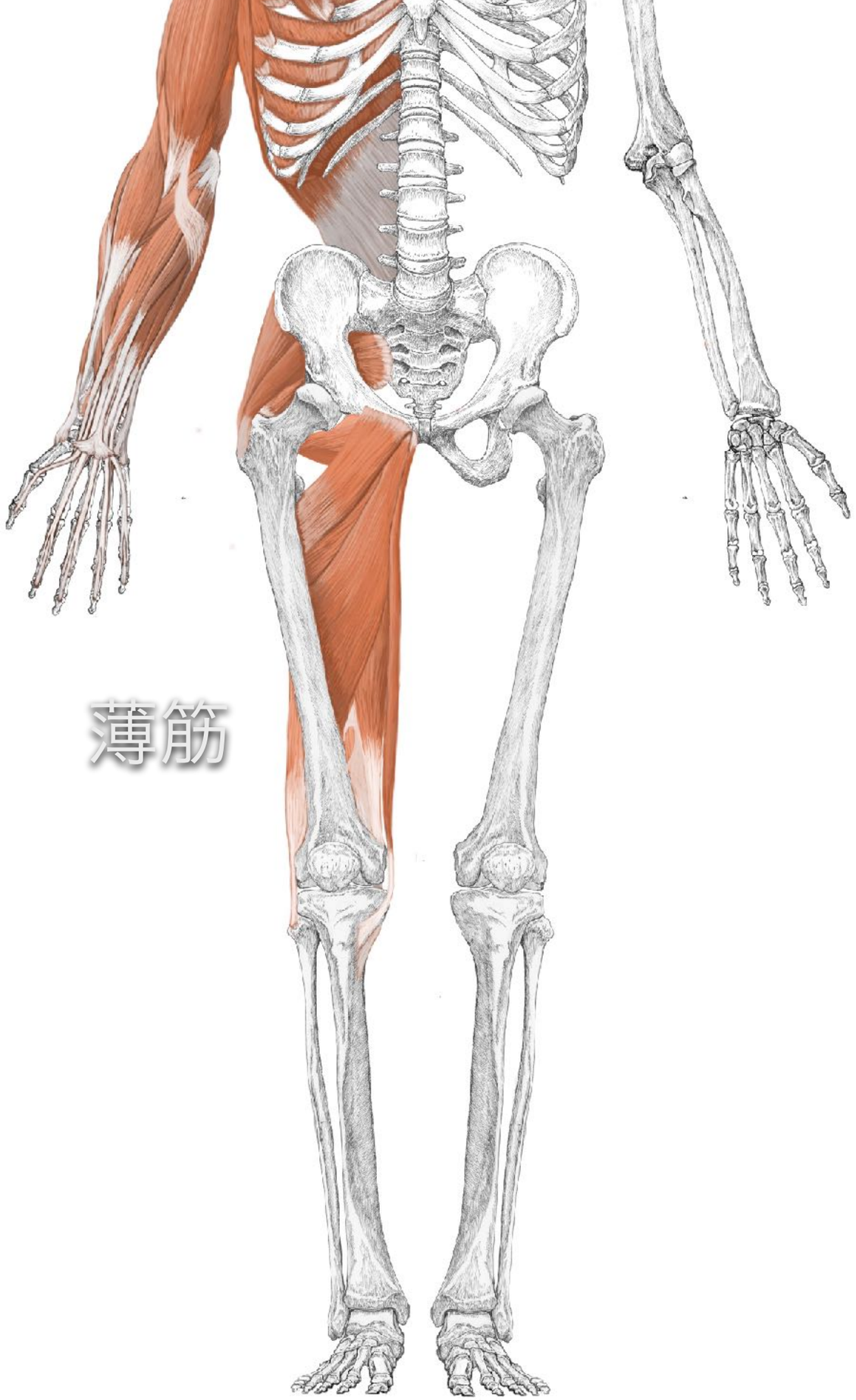
薄筋

腸骨筋

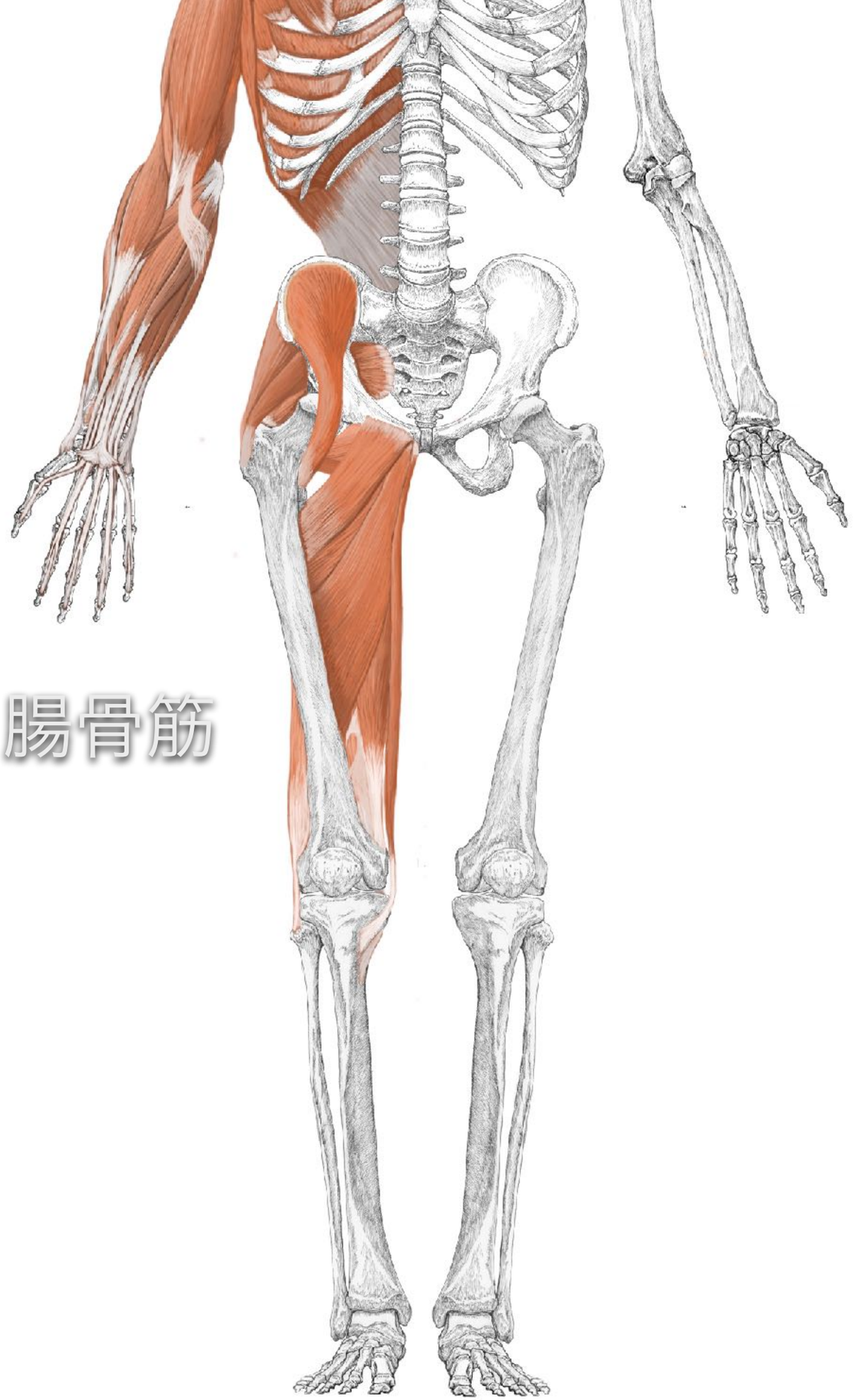

大腰筋

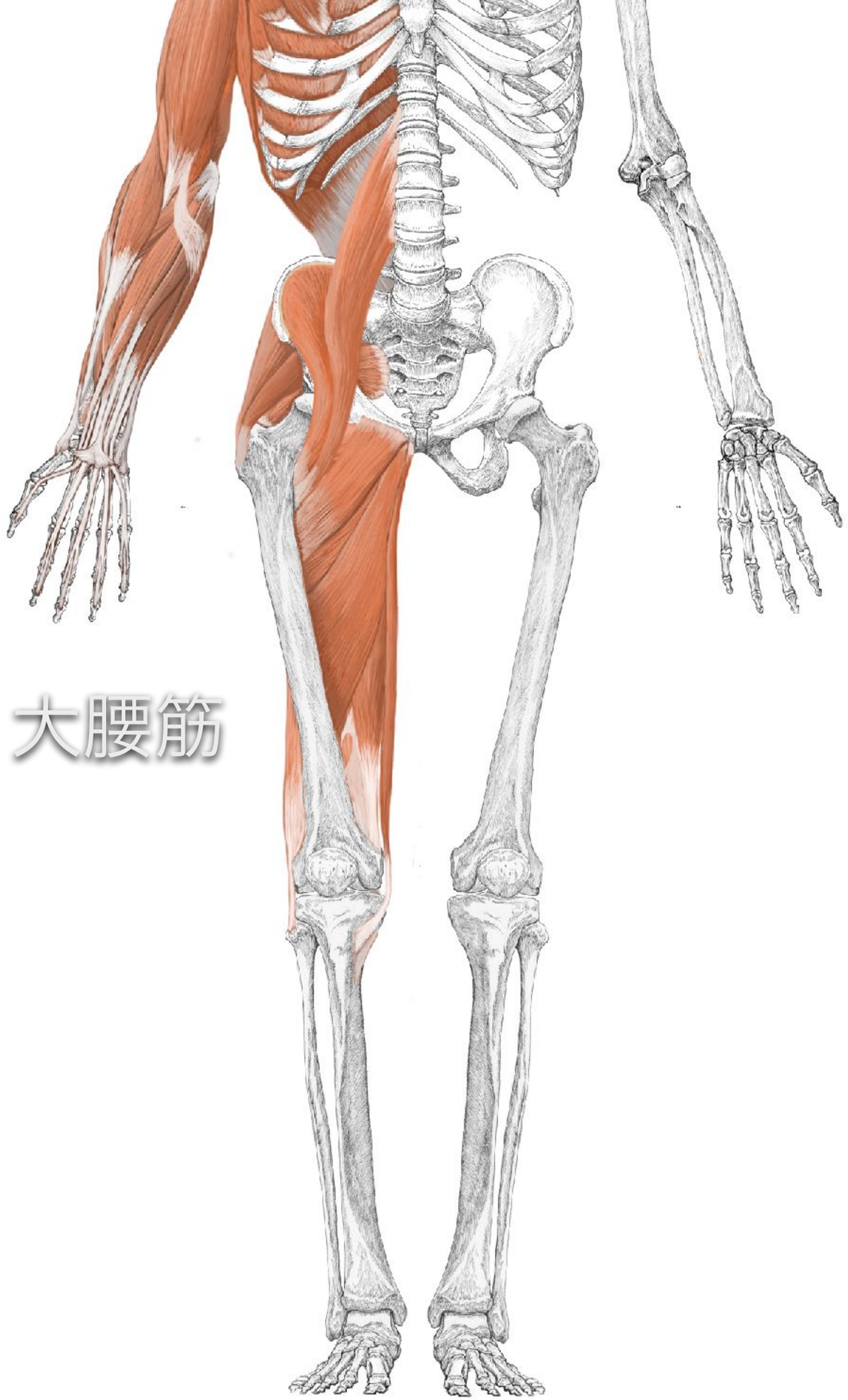

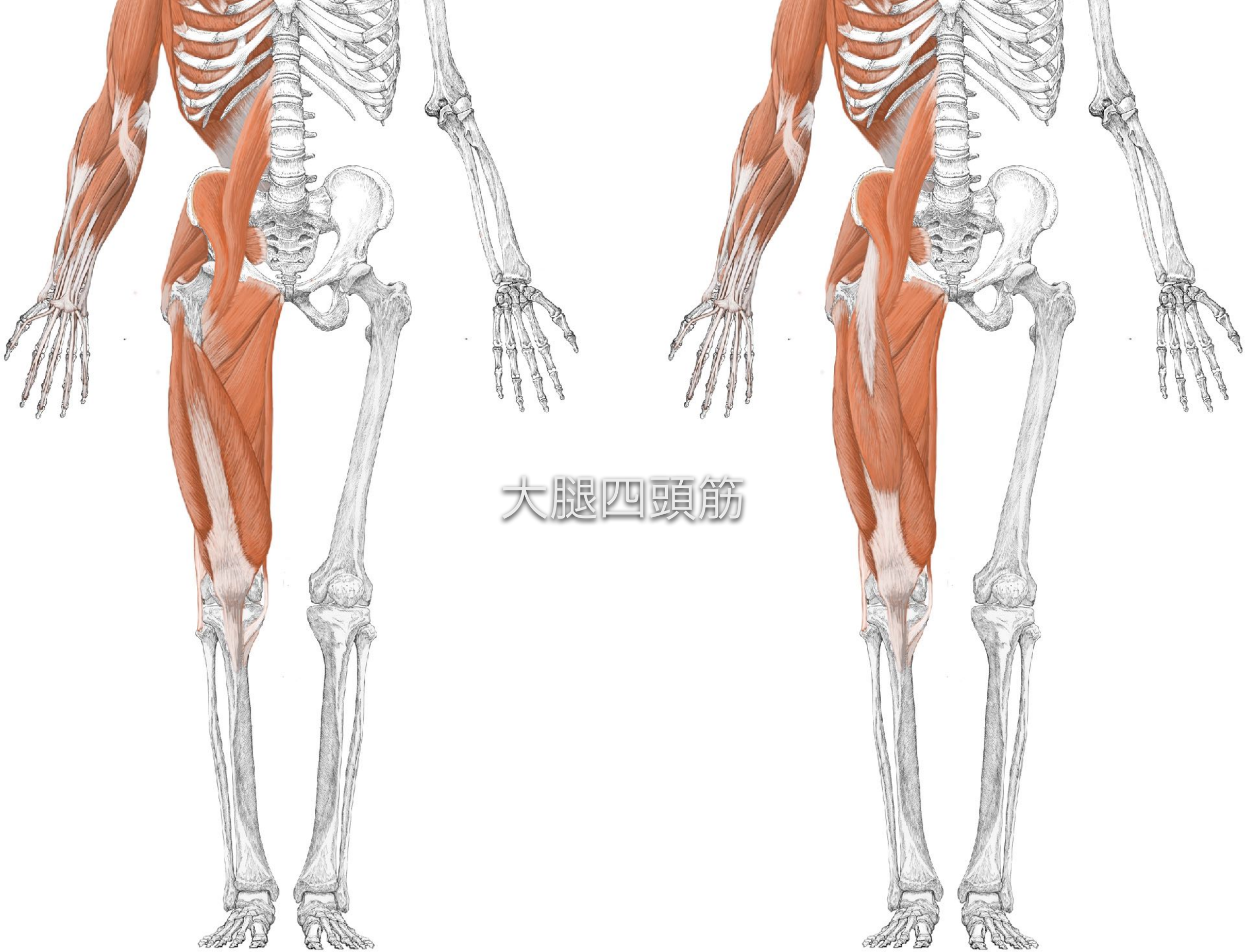

大腿四頭筋

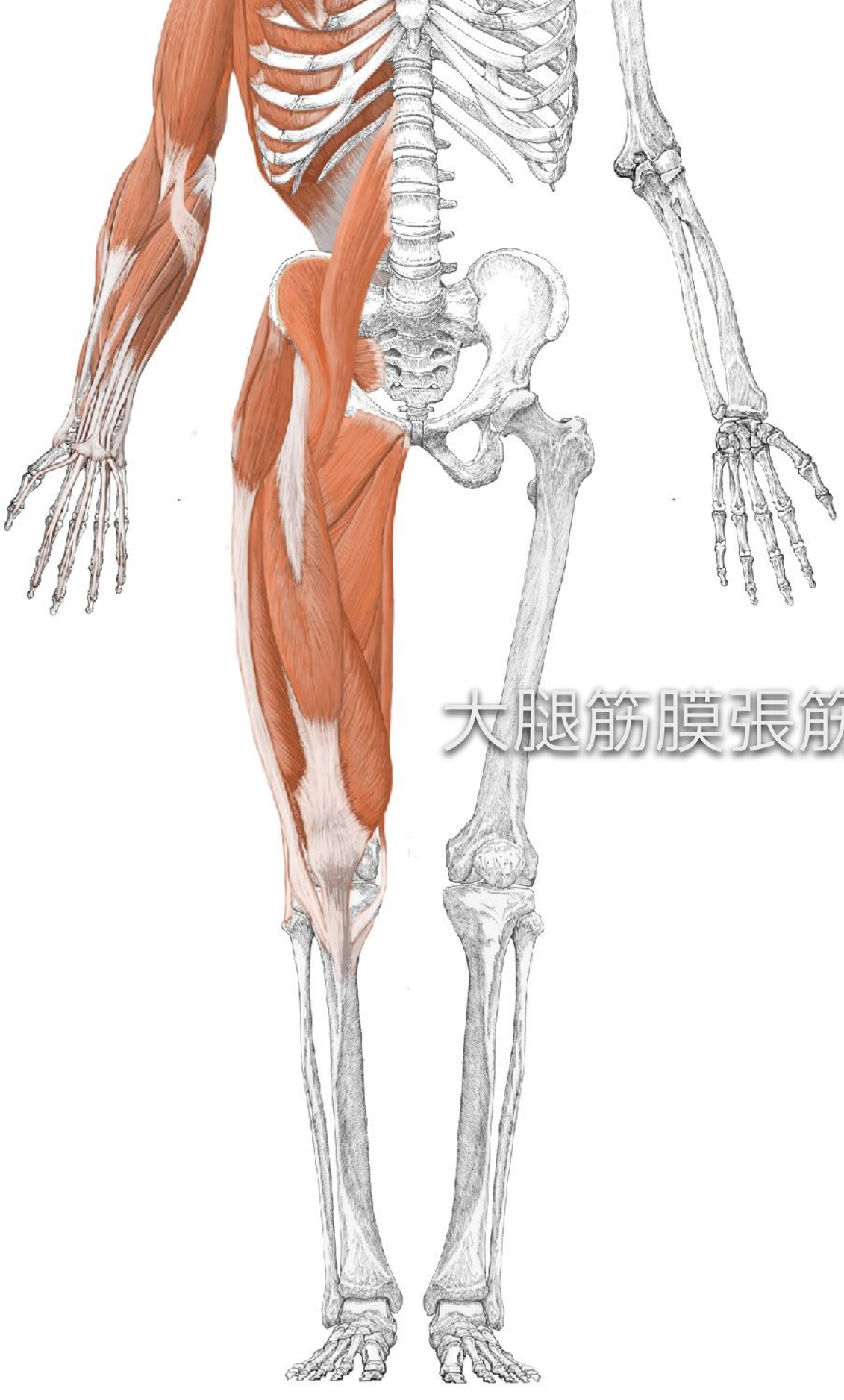

大腿筋膜張筋

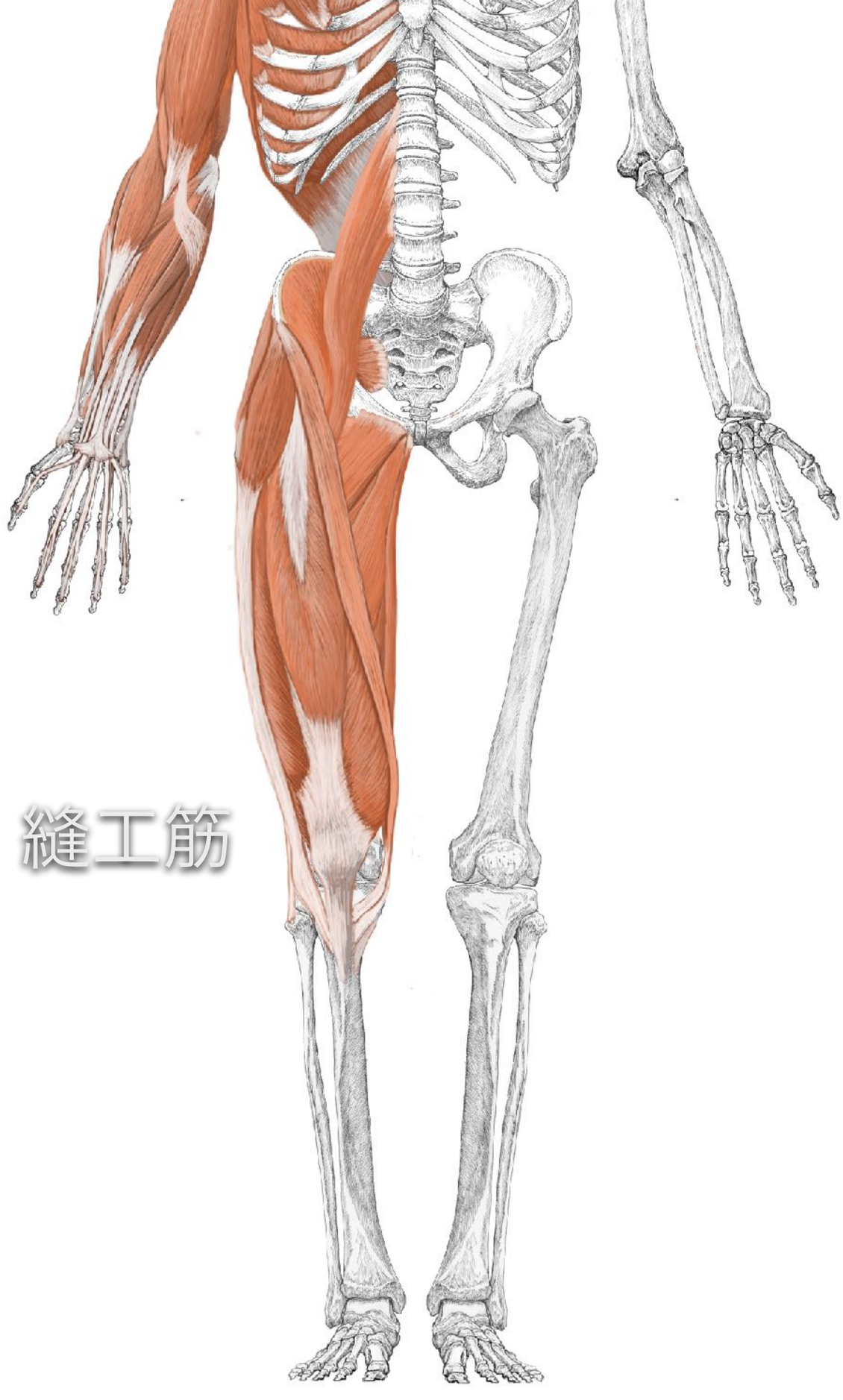

縫工筋

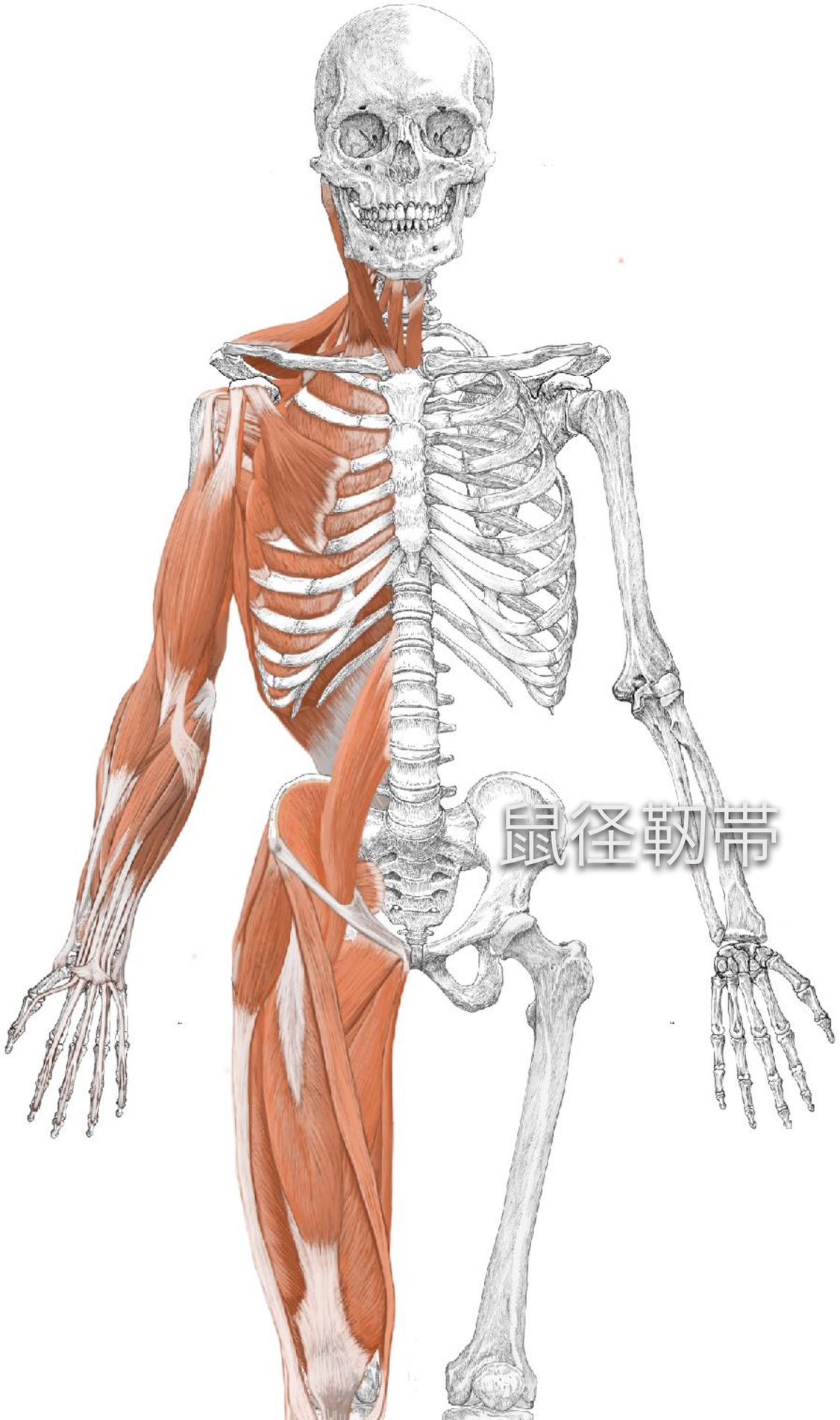
鼠径靭帯

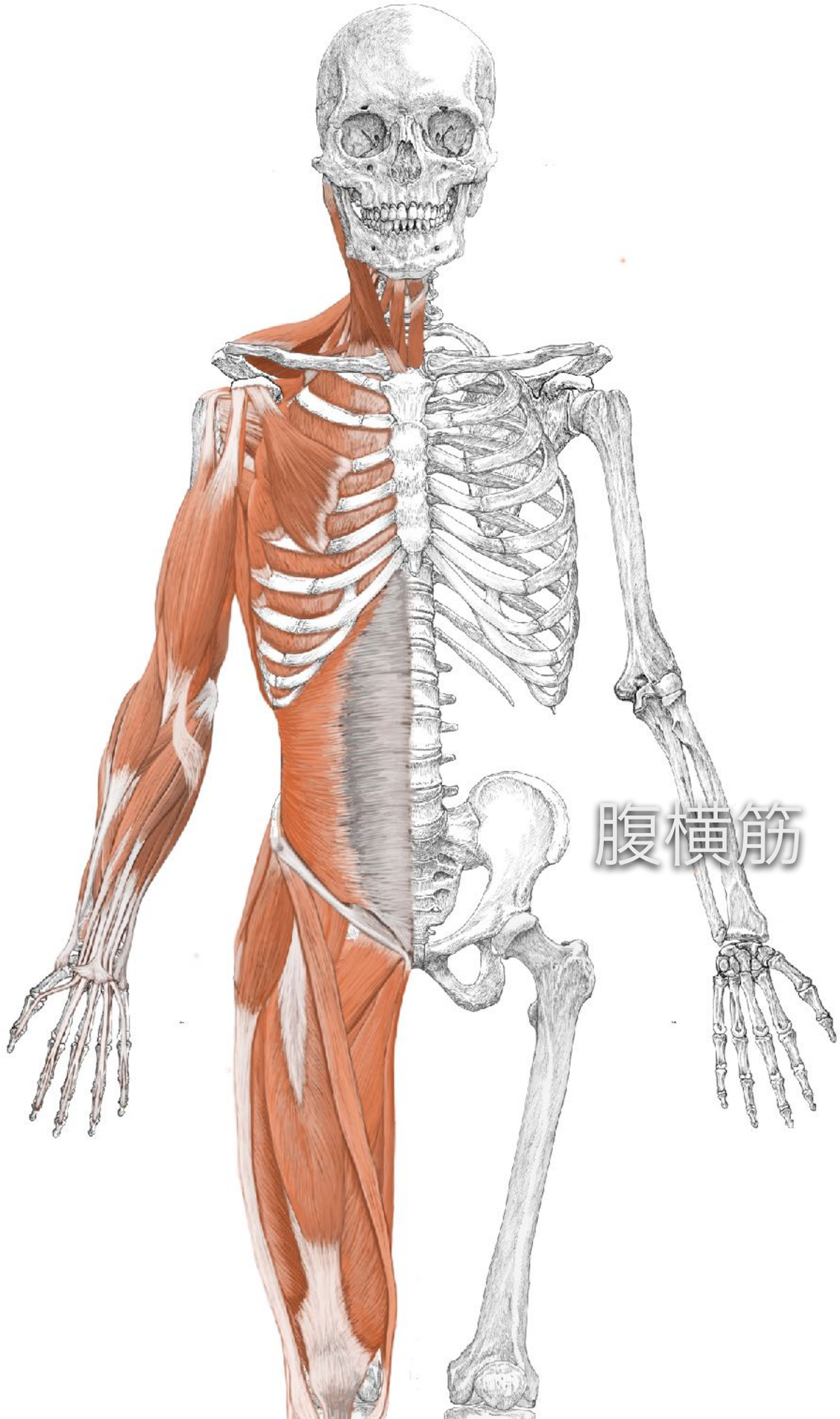
腹横筋

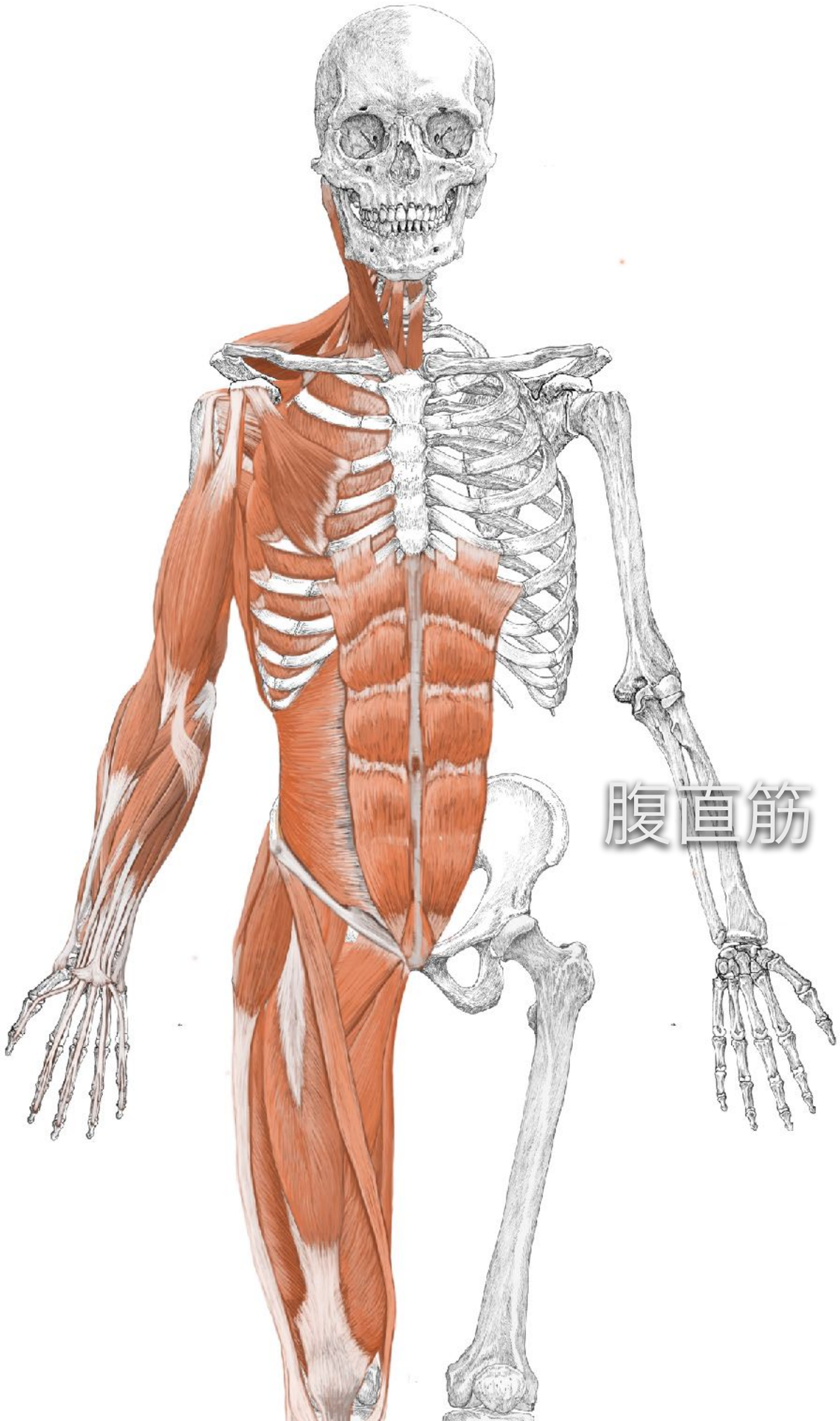

腹直筋

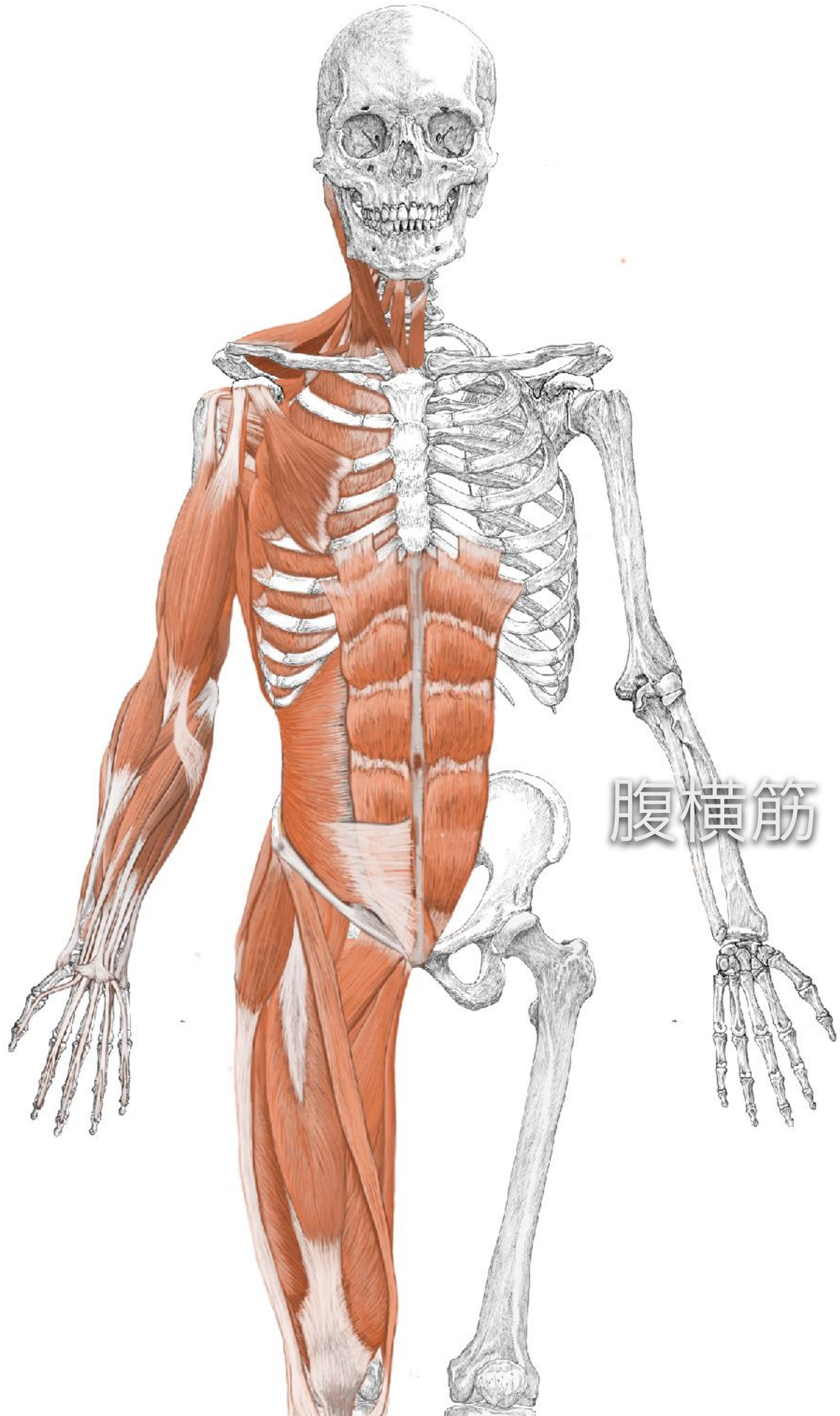

腹横筋

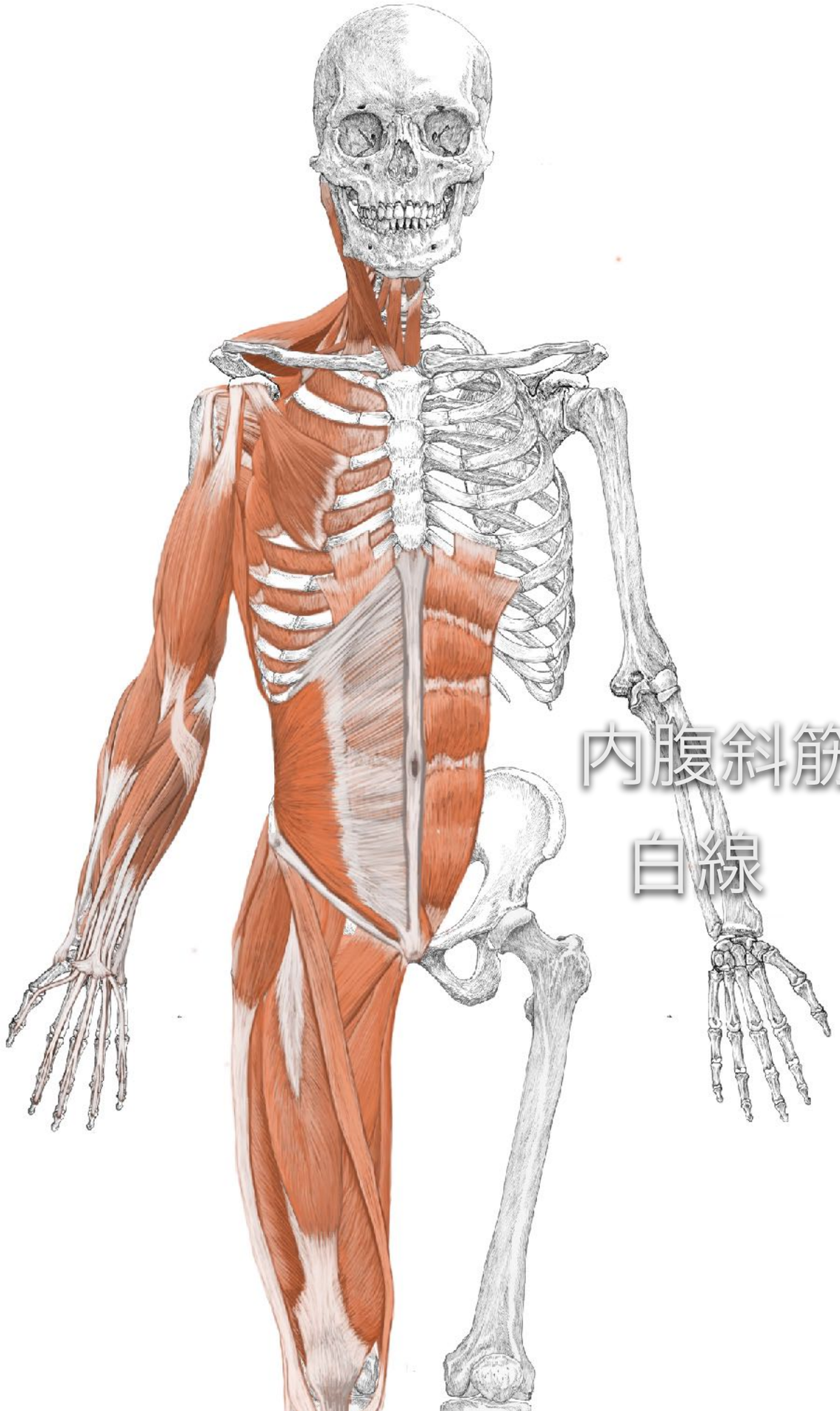
内腹斜筋
白線

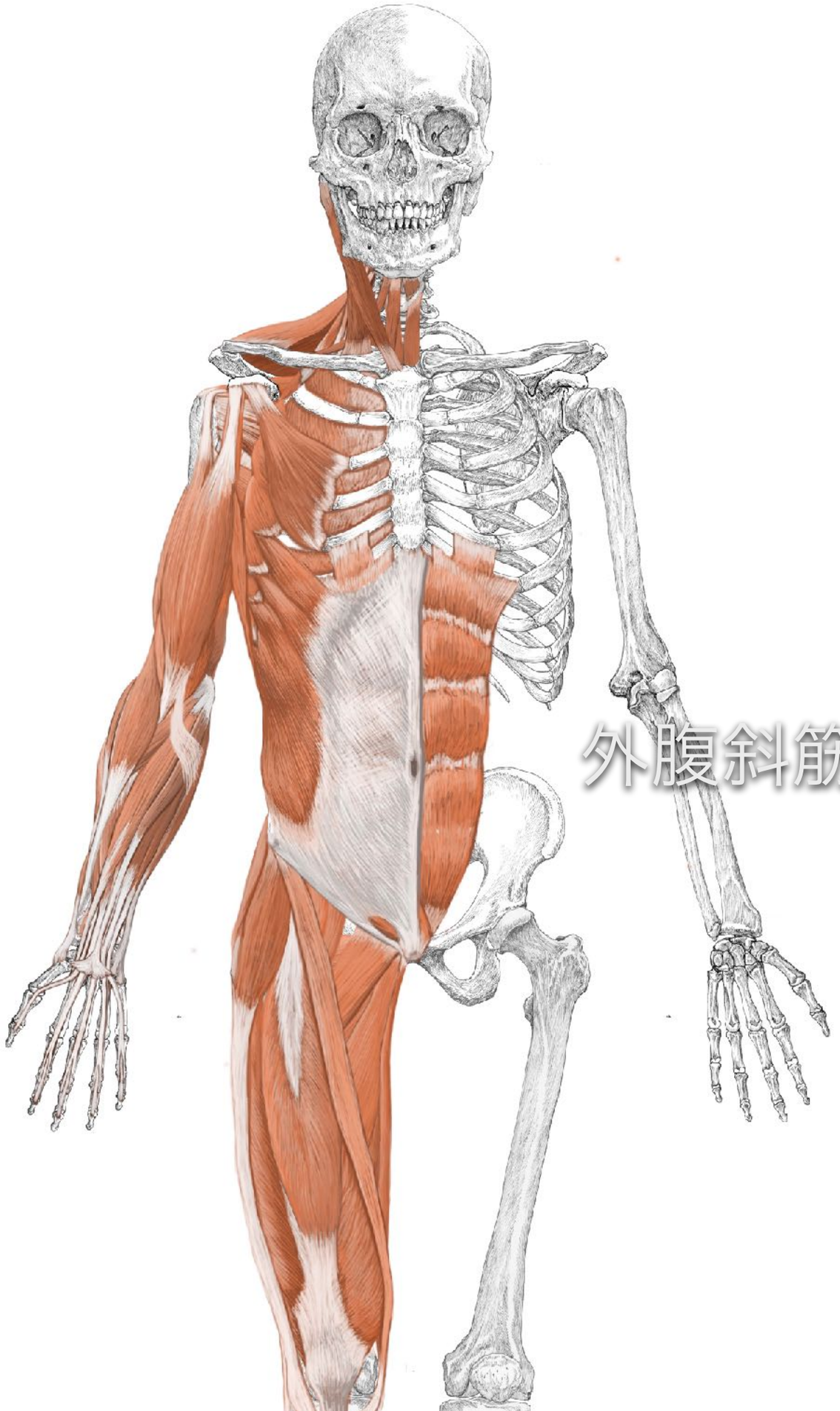
外腹斜筋

大胸筋腹部

大胸筋胸肋部

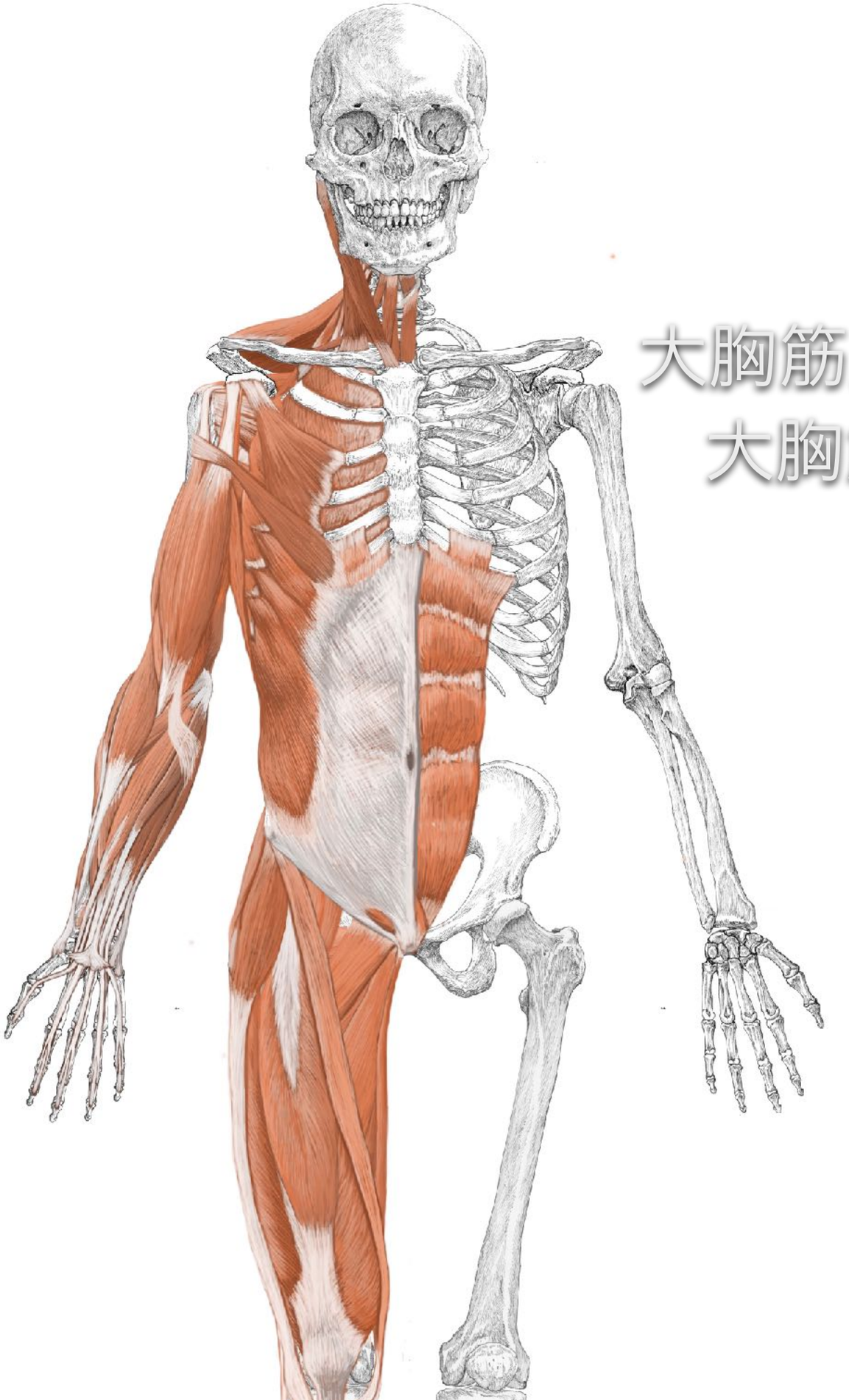

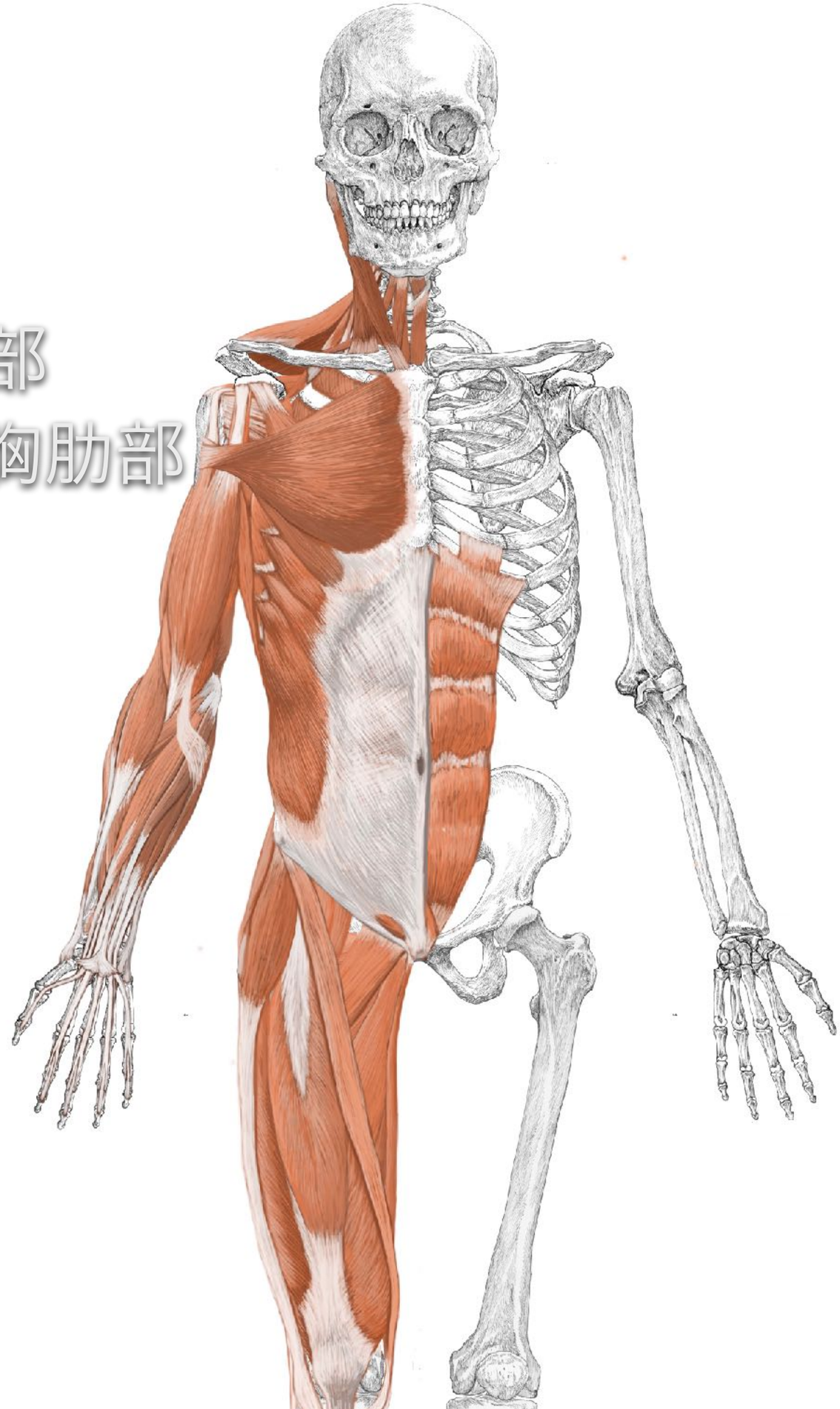

大胸筋鎖骨部

三角筋

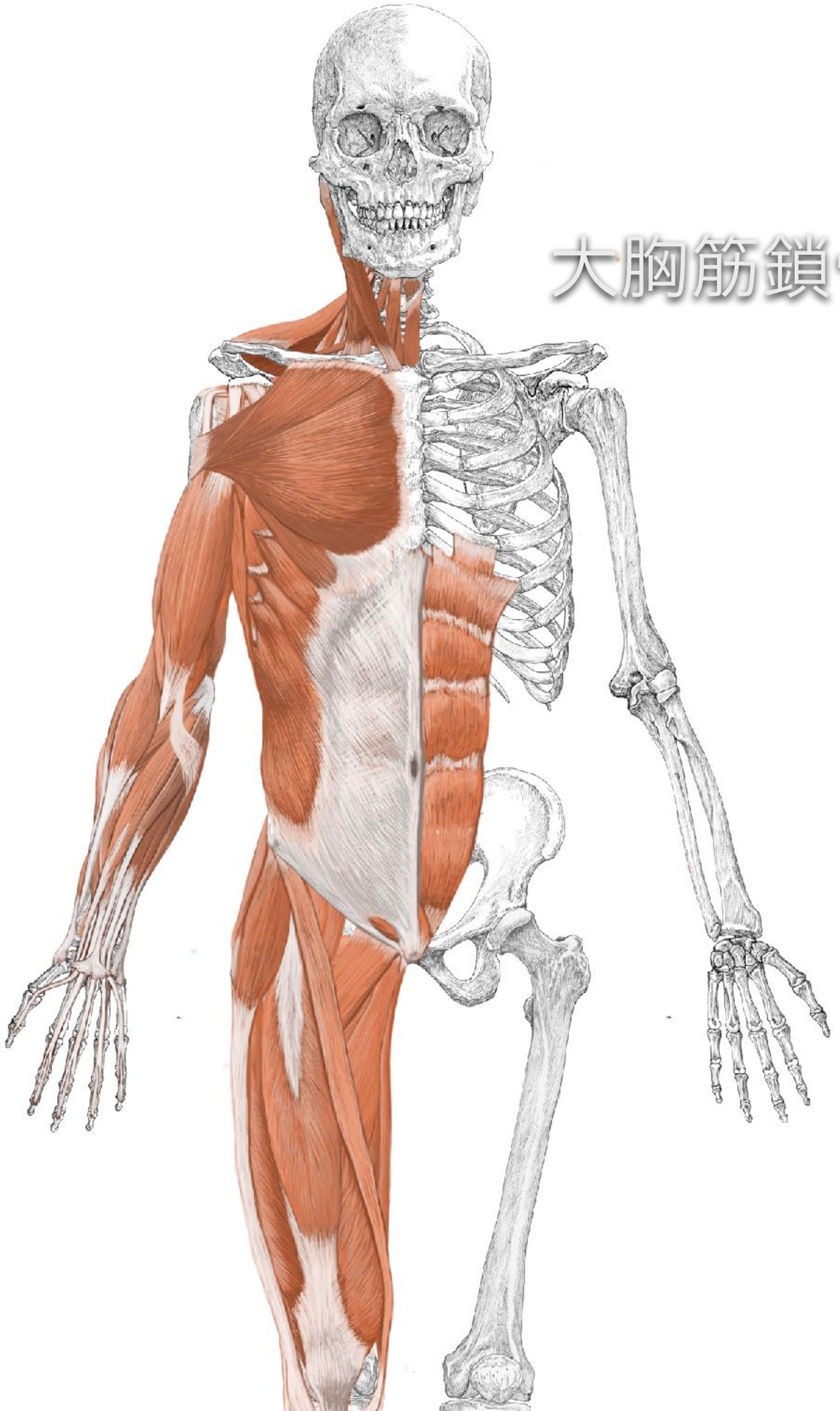

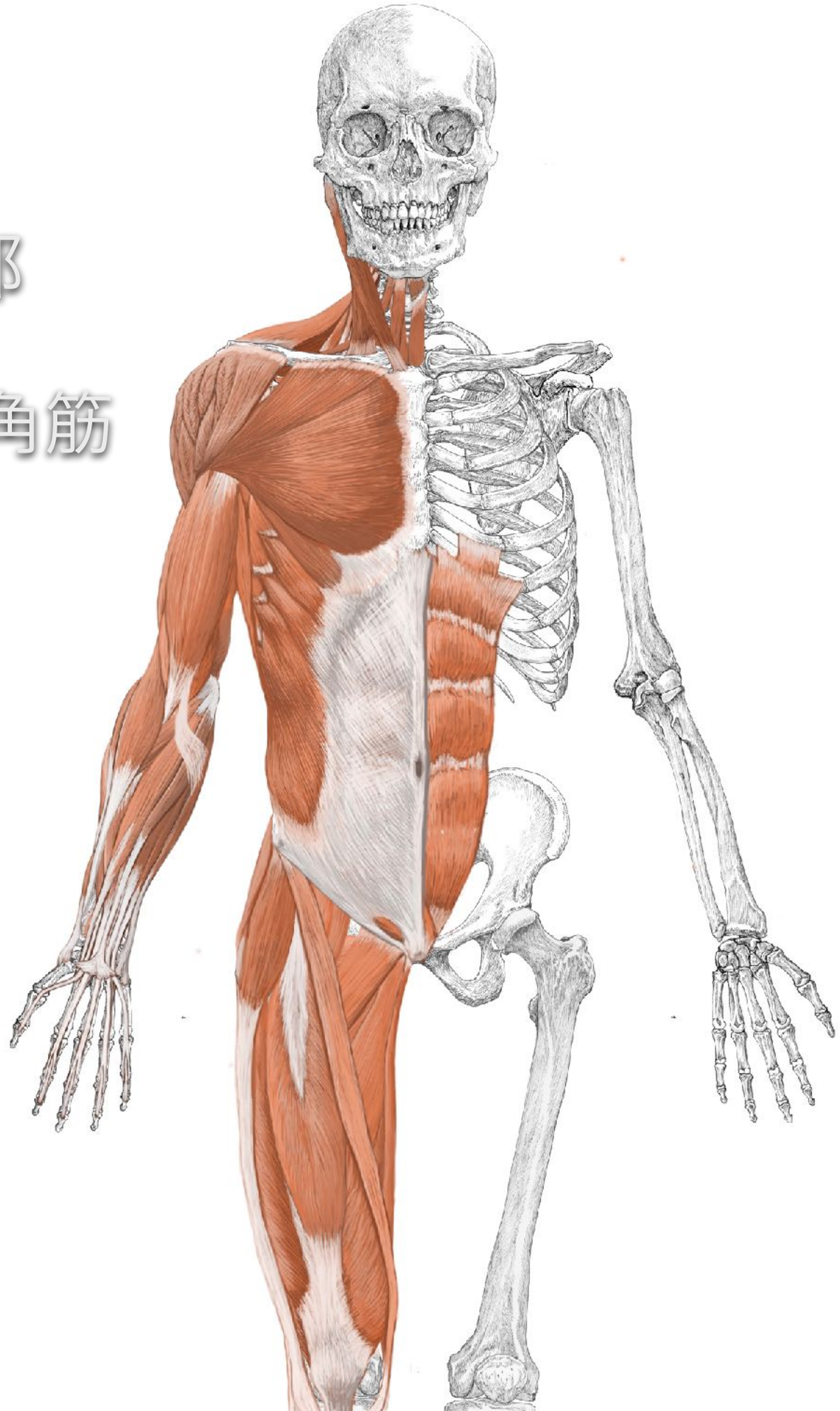

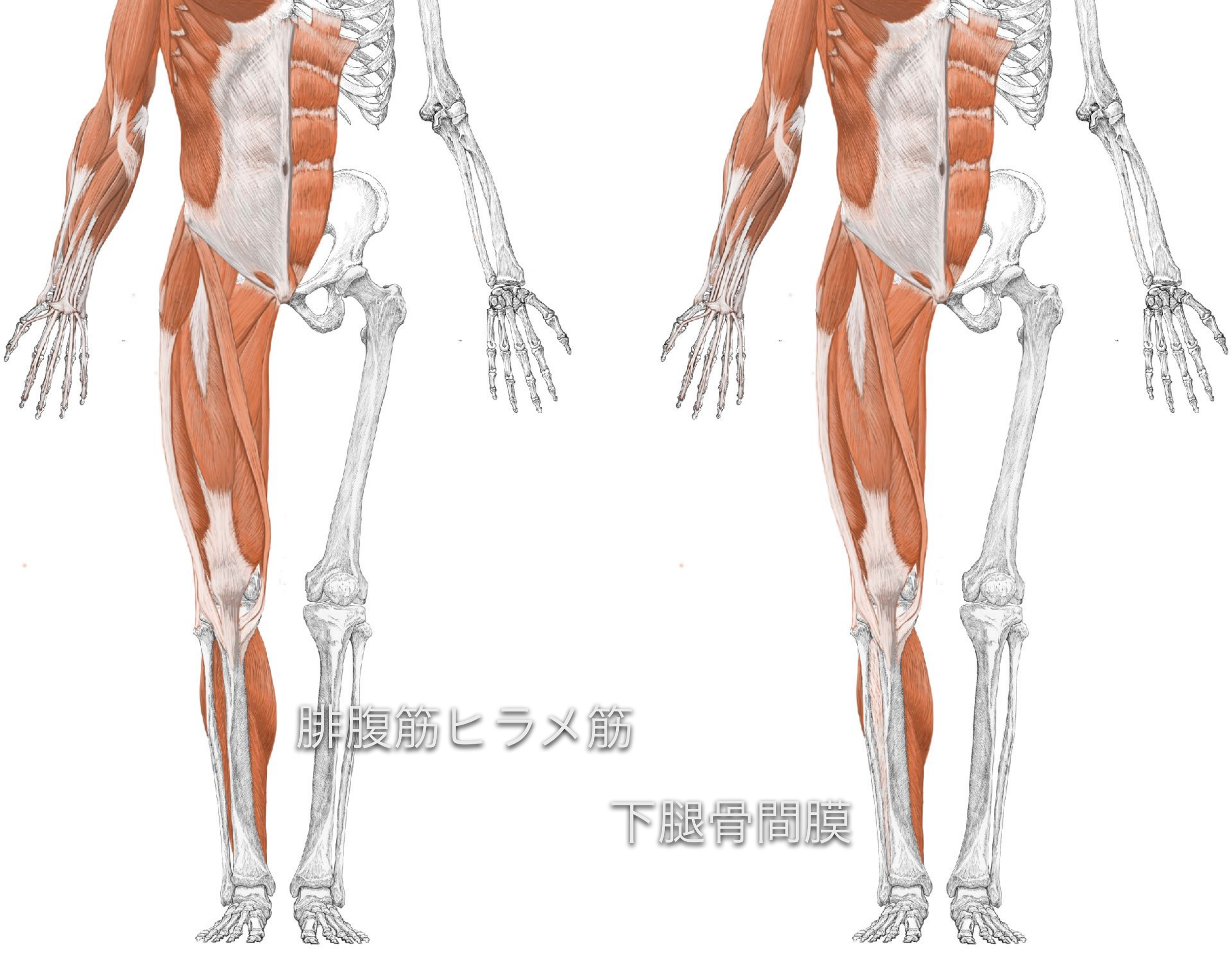
腓腹筋ヒラメ筋
下腿骨間膜

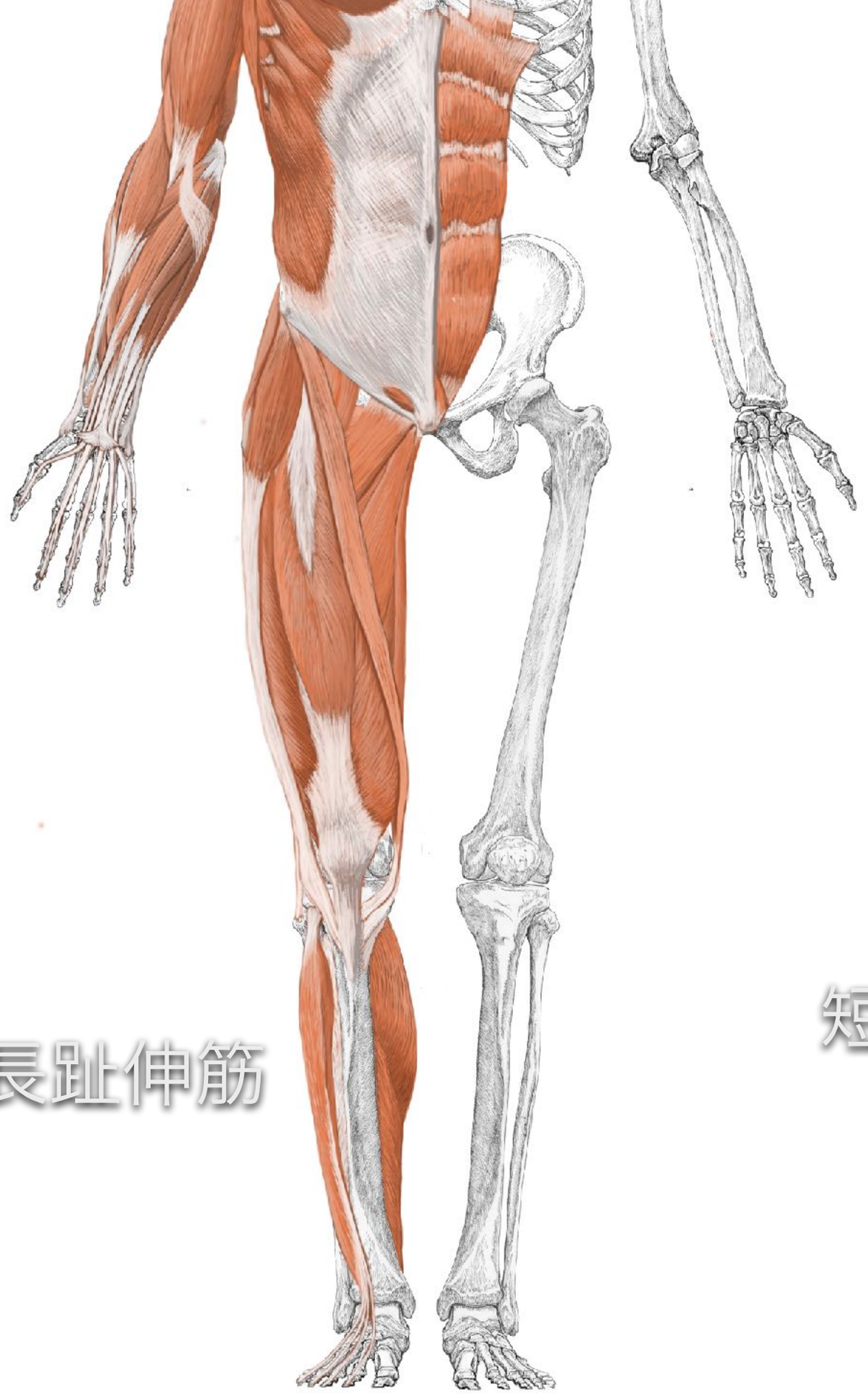

長趾伸筋

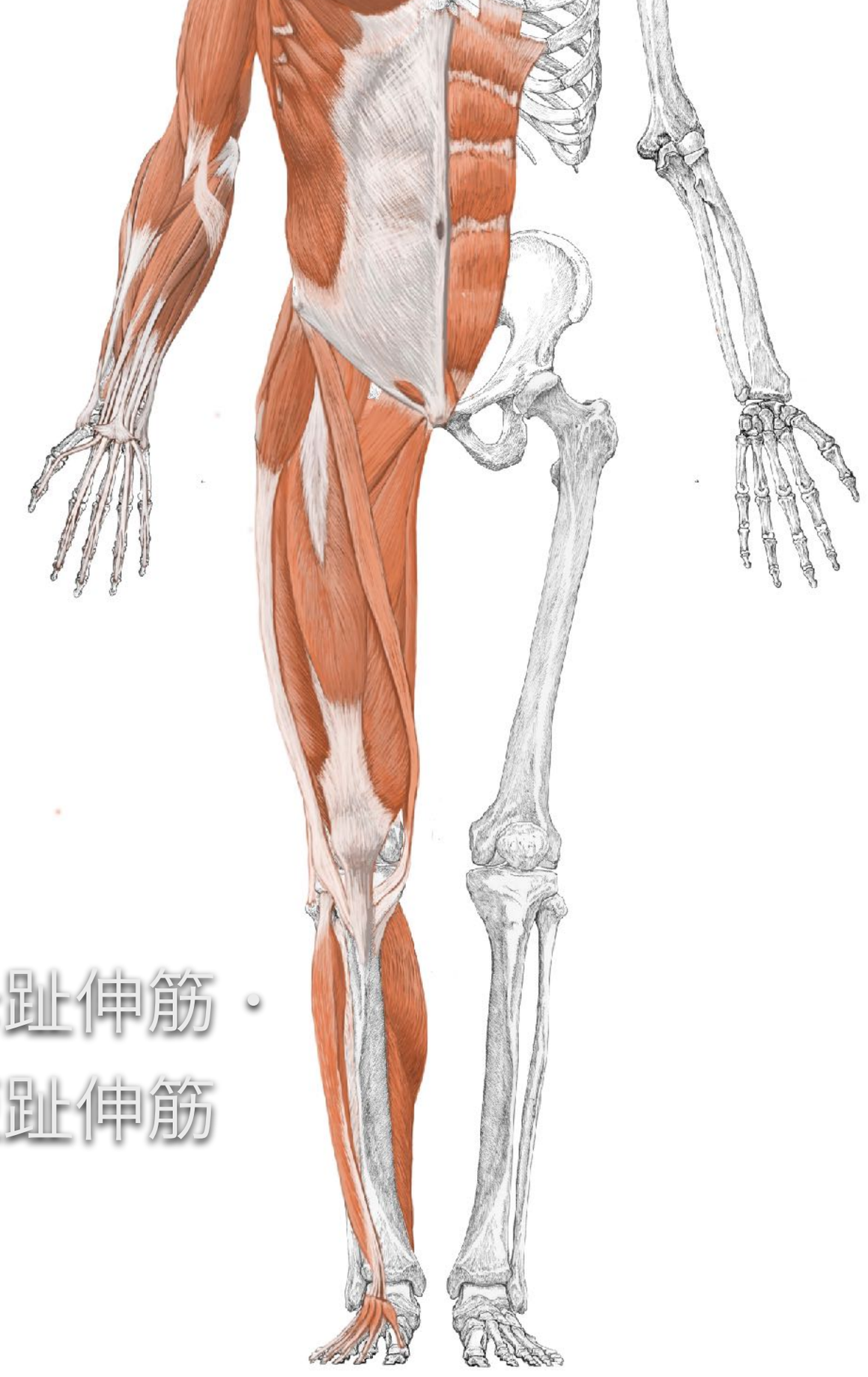

短母趾伸筋・
短趾伸筋

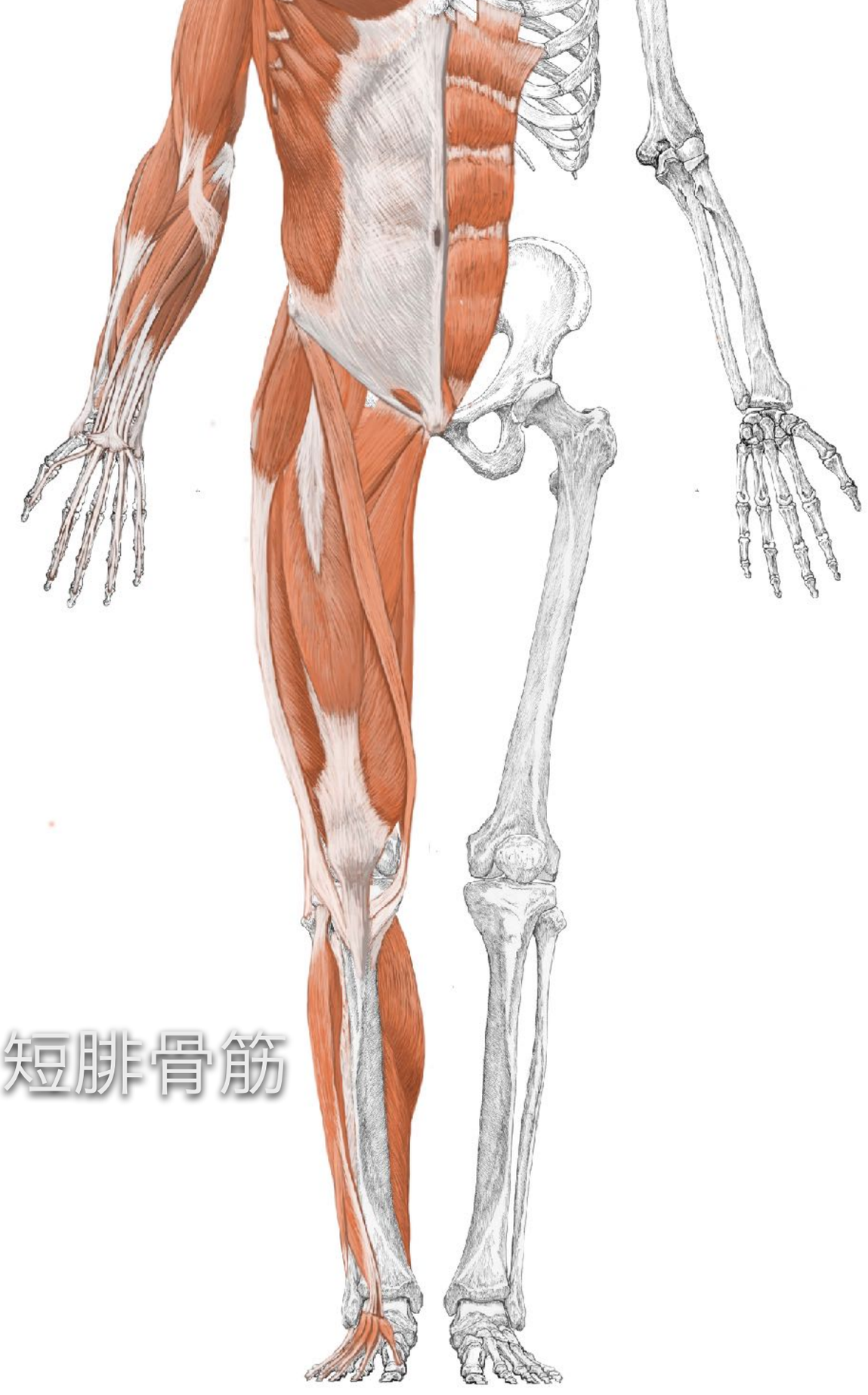

短腓骨筋

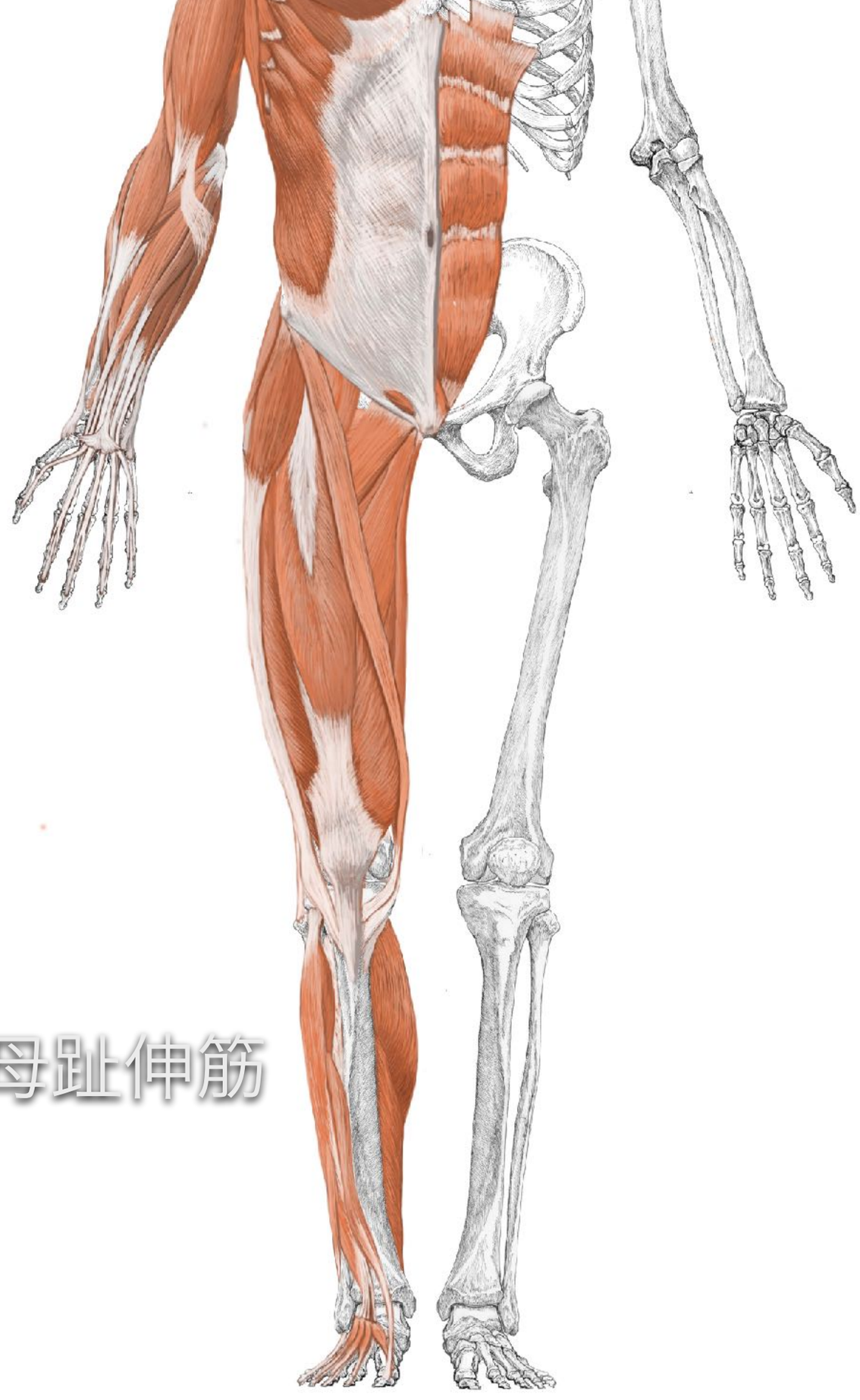

長母趾伸筋

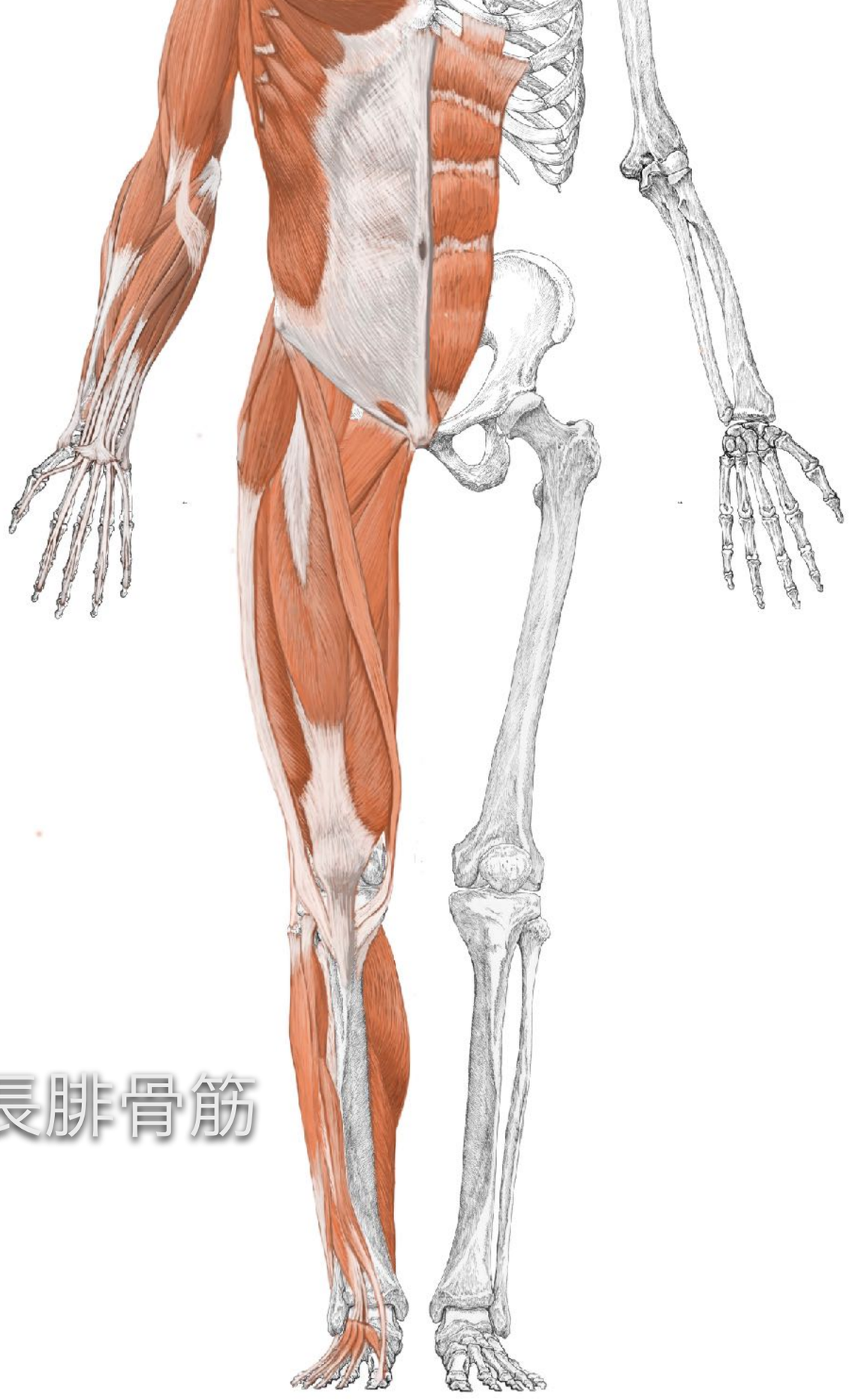

長腓骨筋

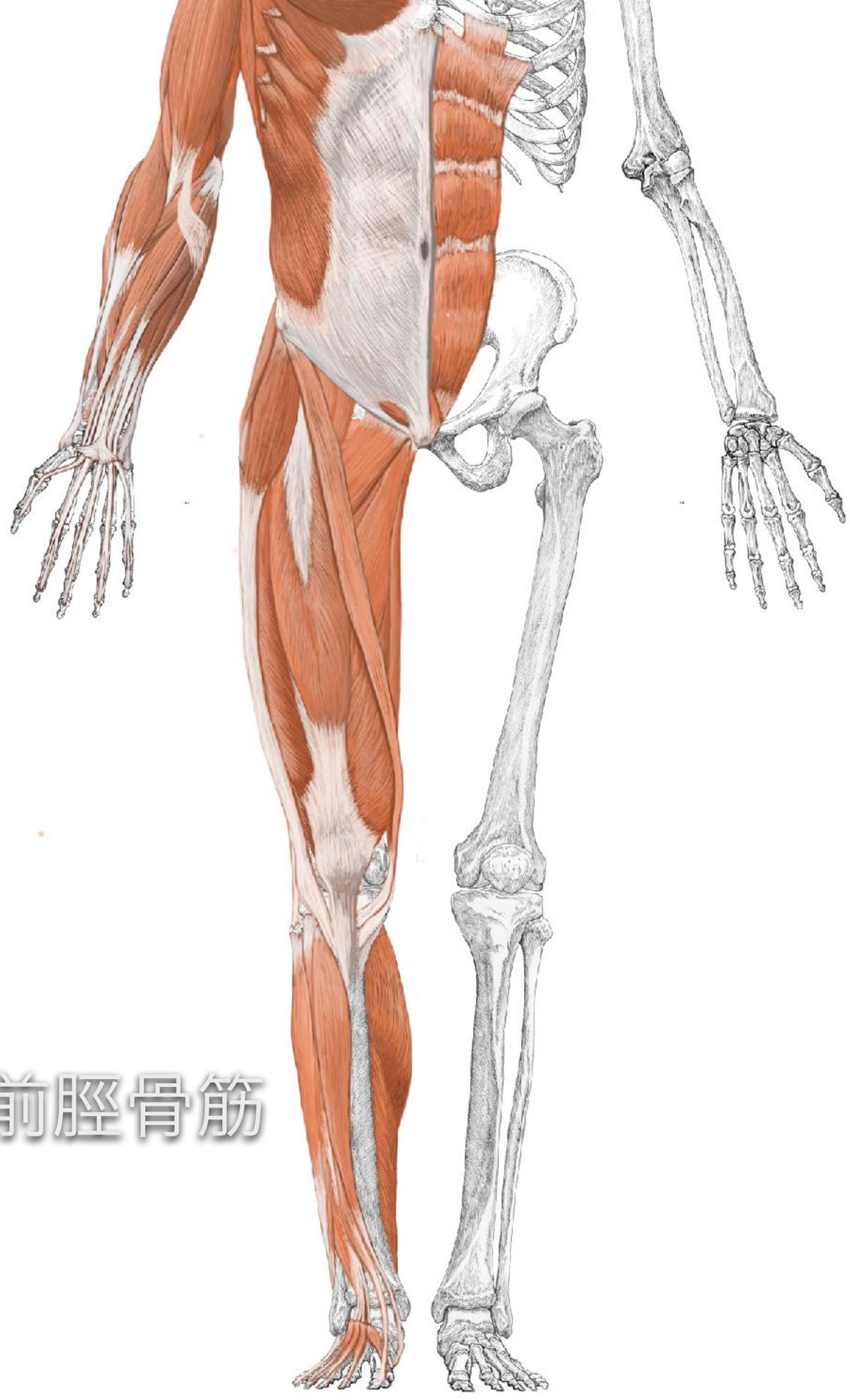
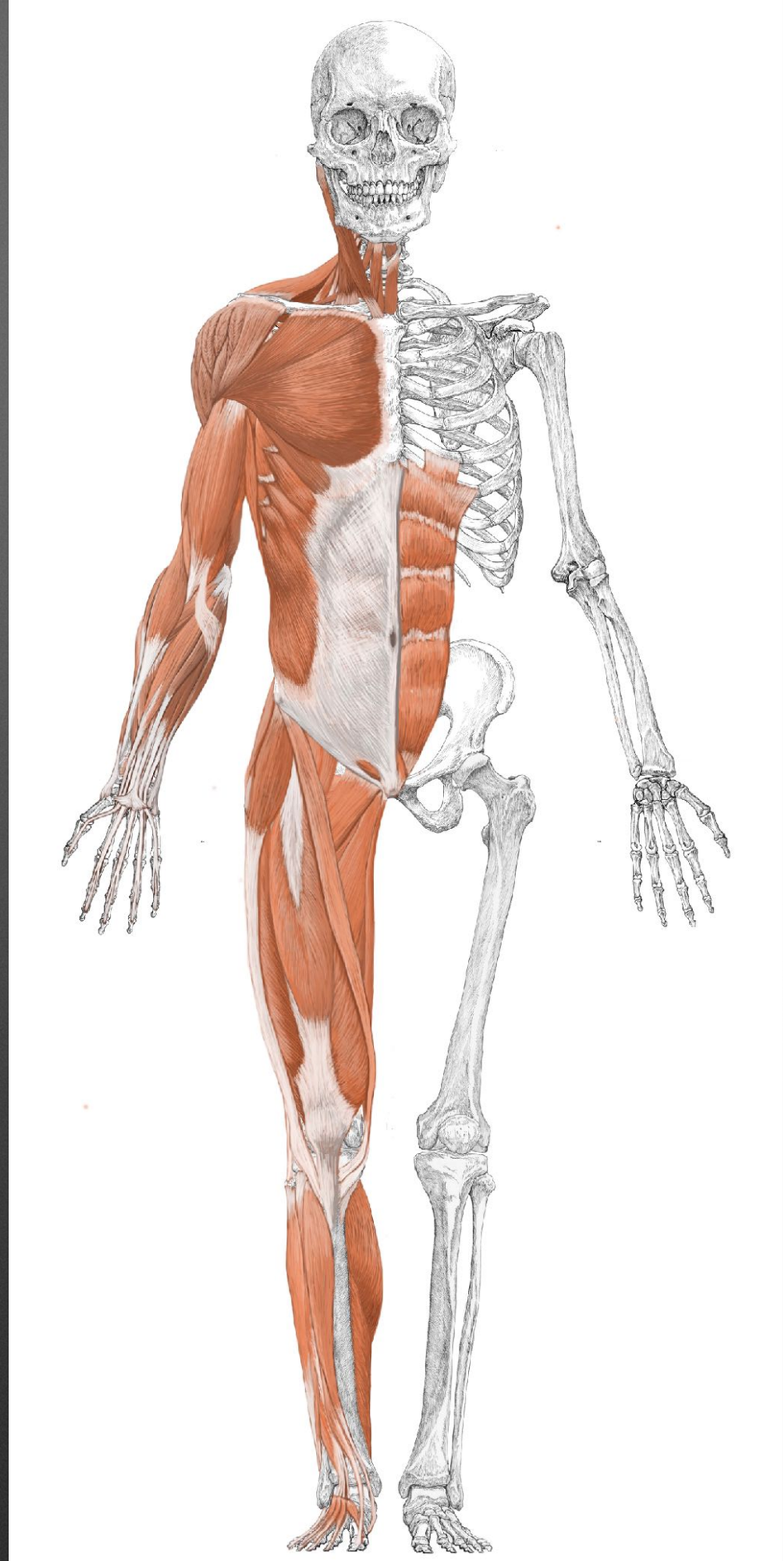
前脛骨筋