

# 体幹と上肢

















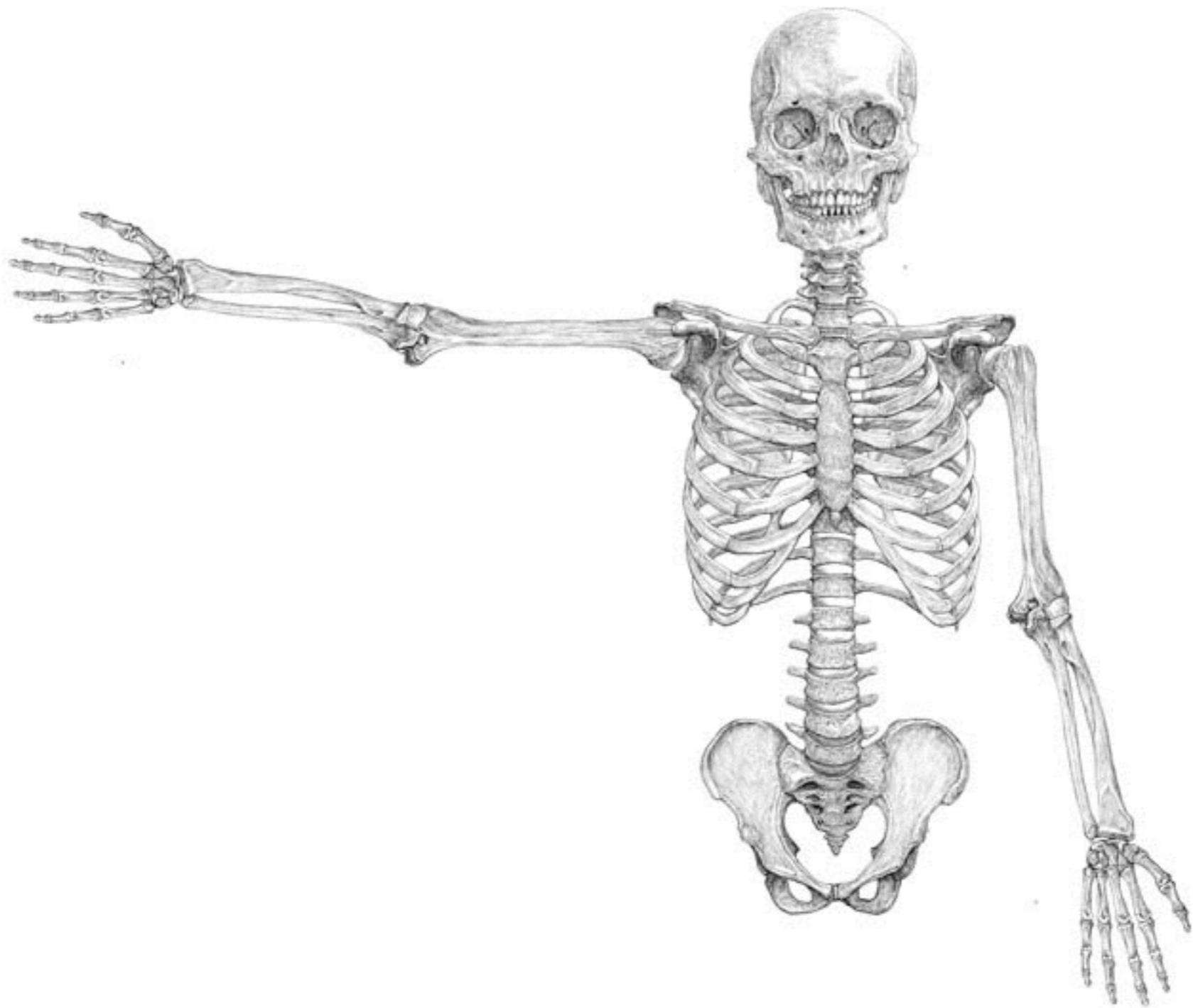

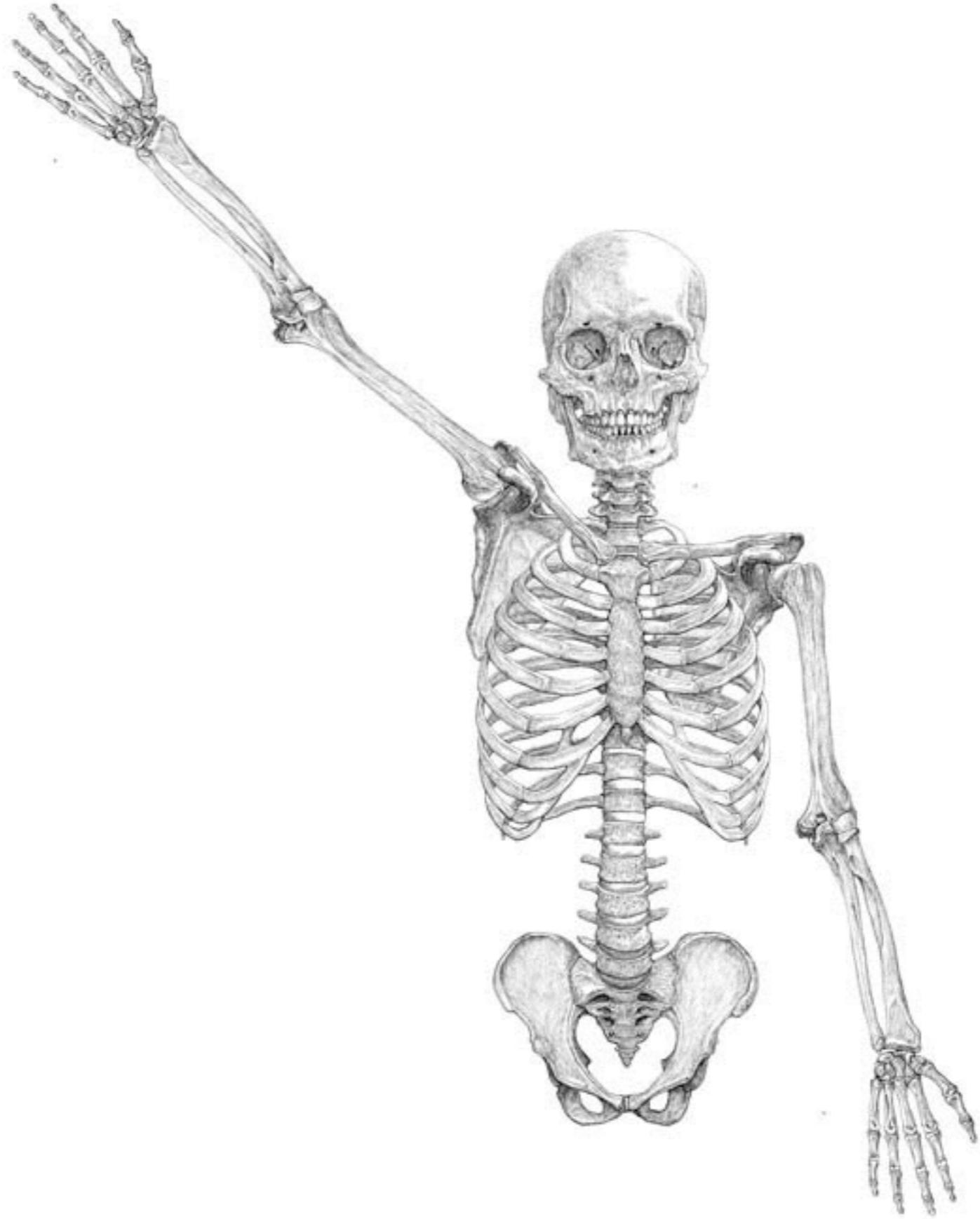

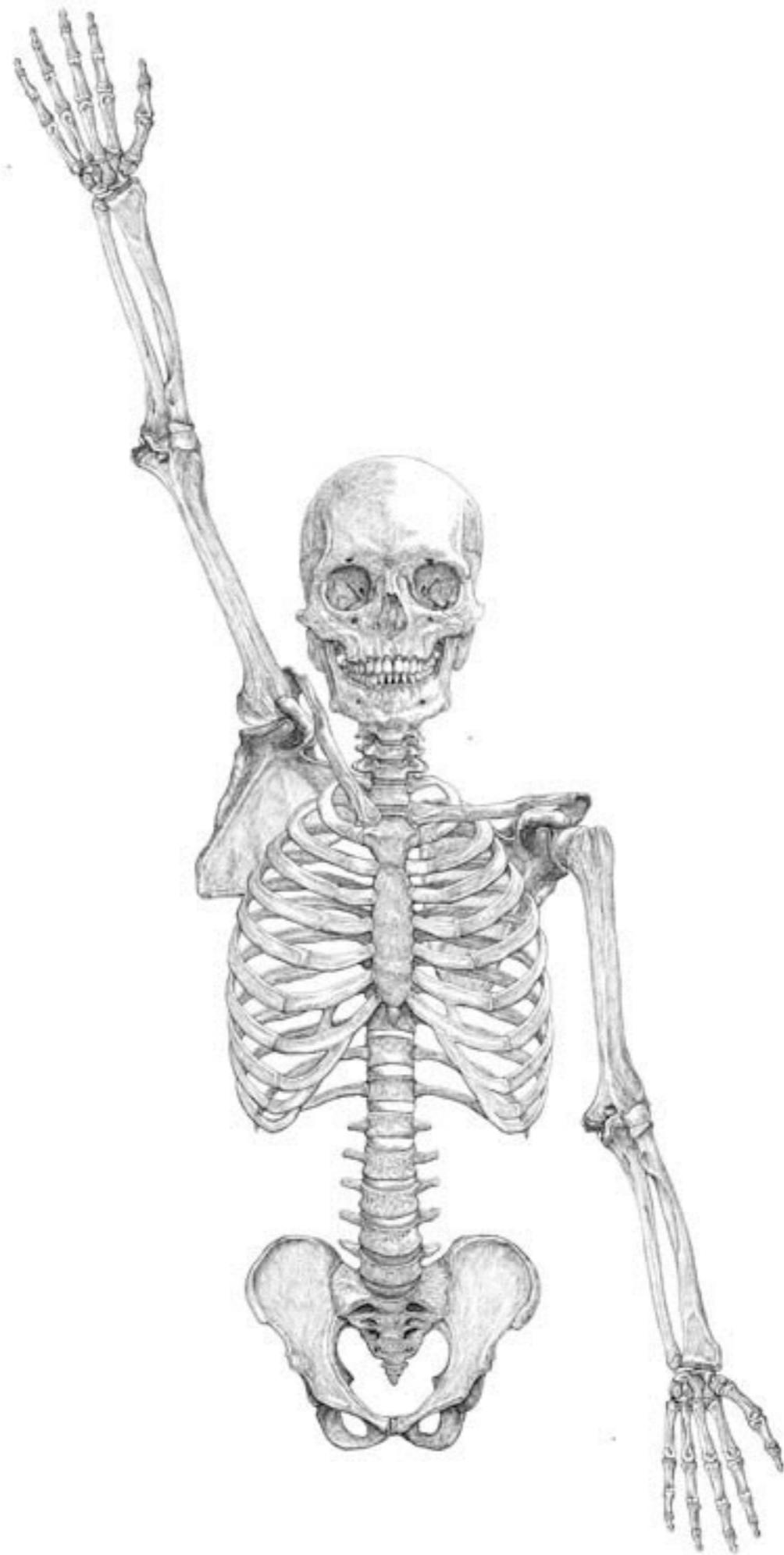

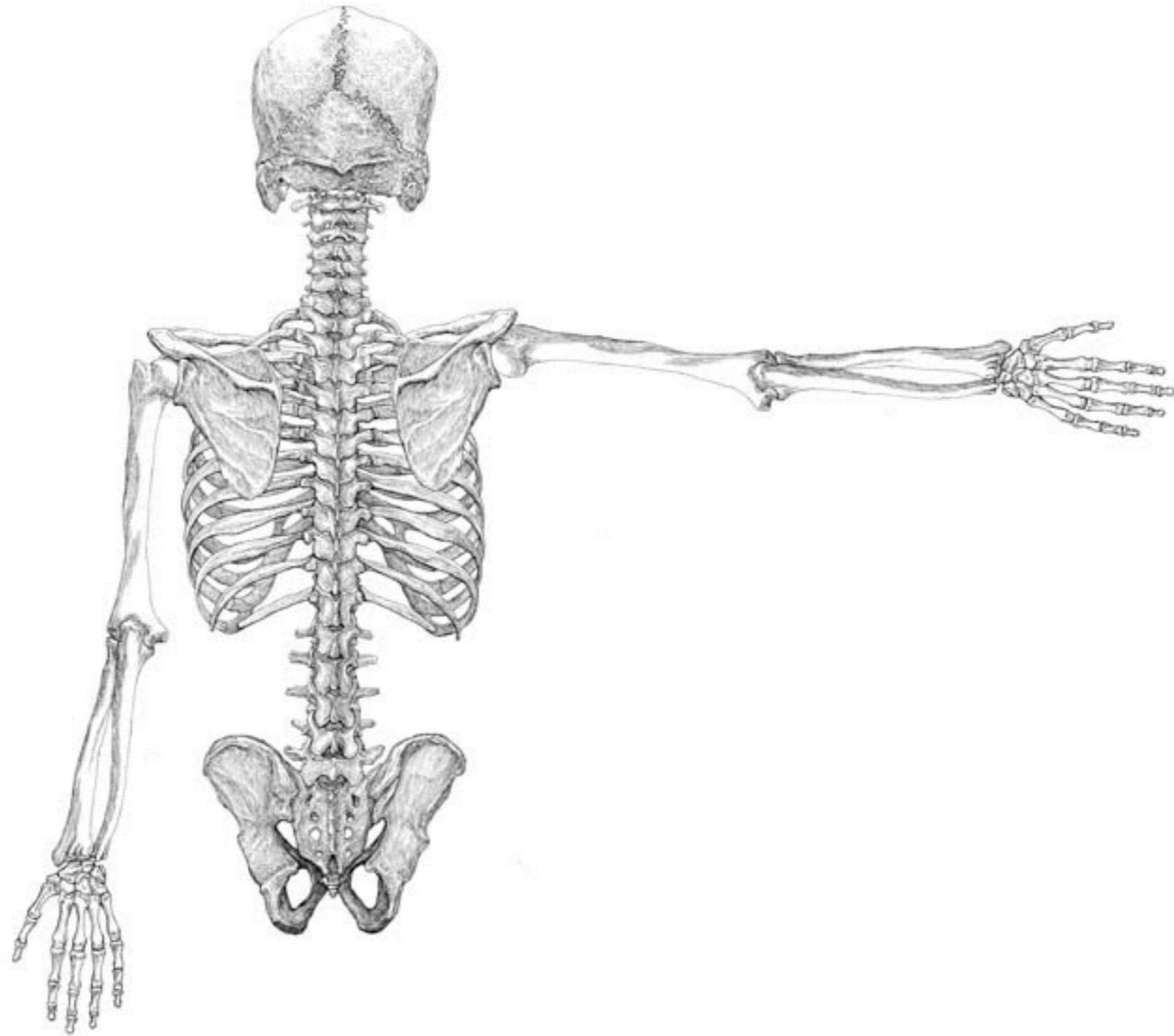

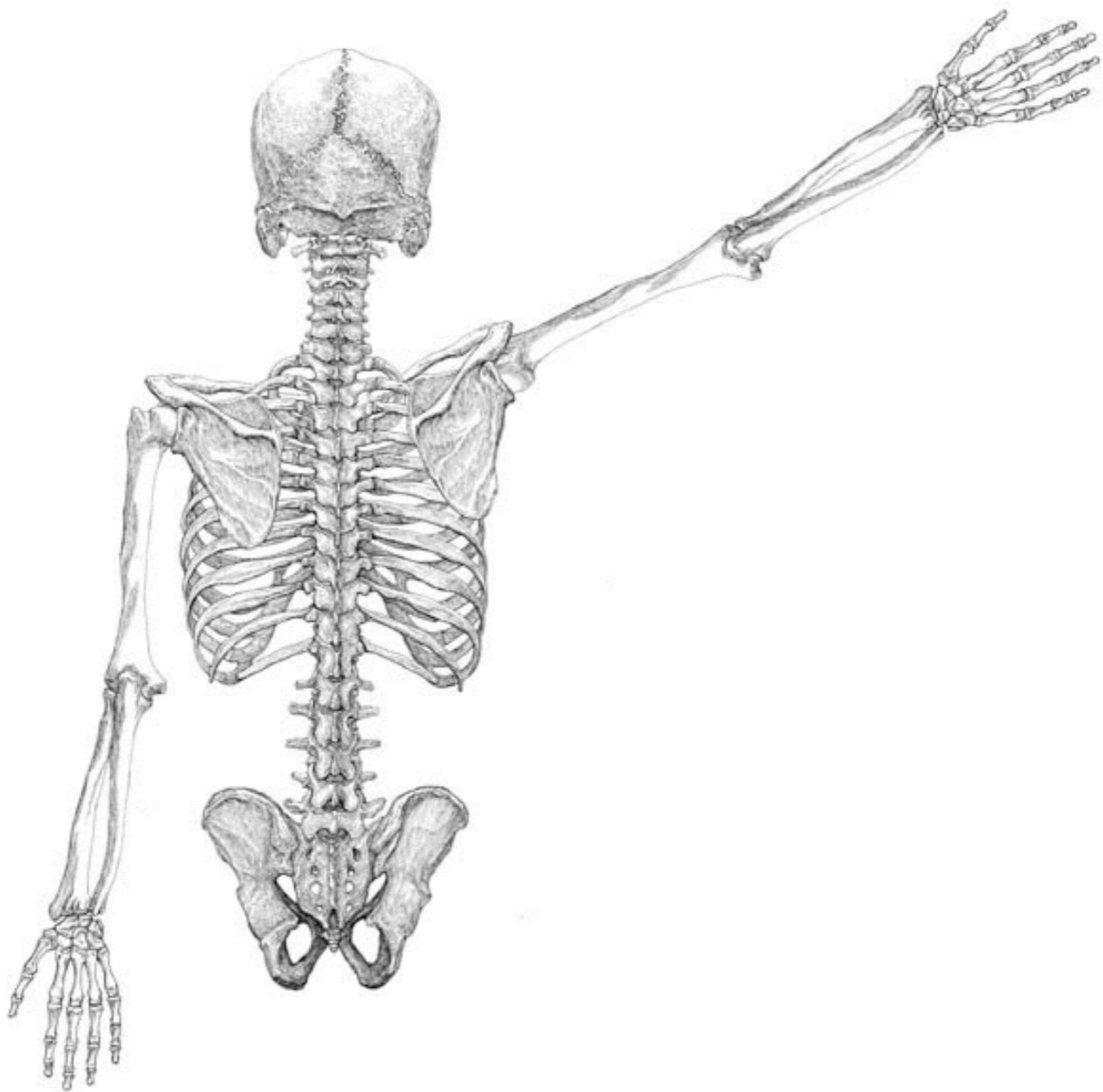

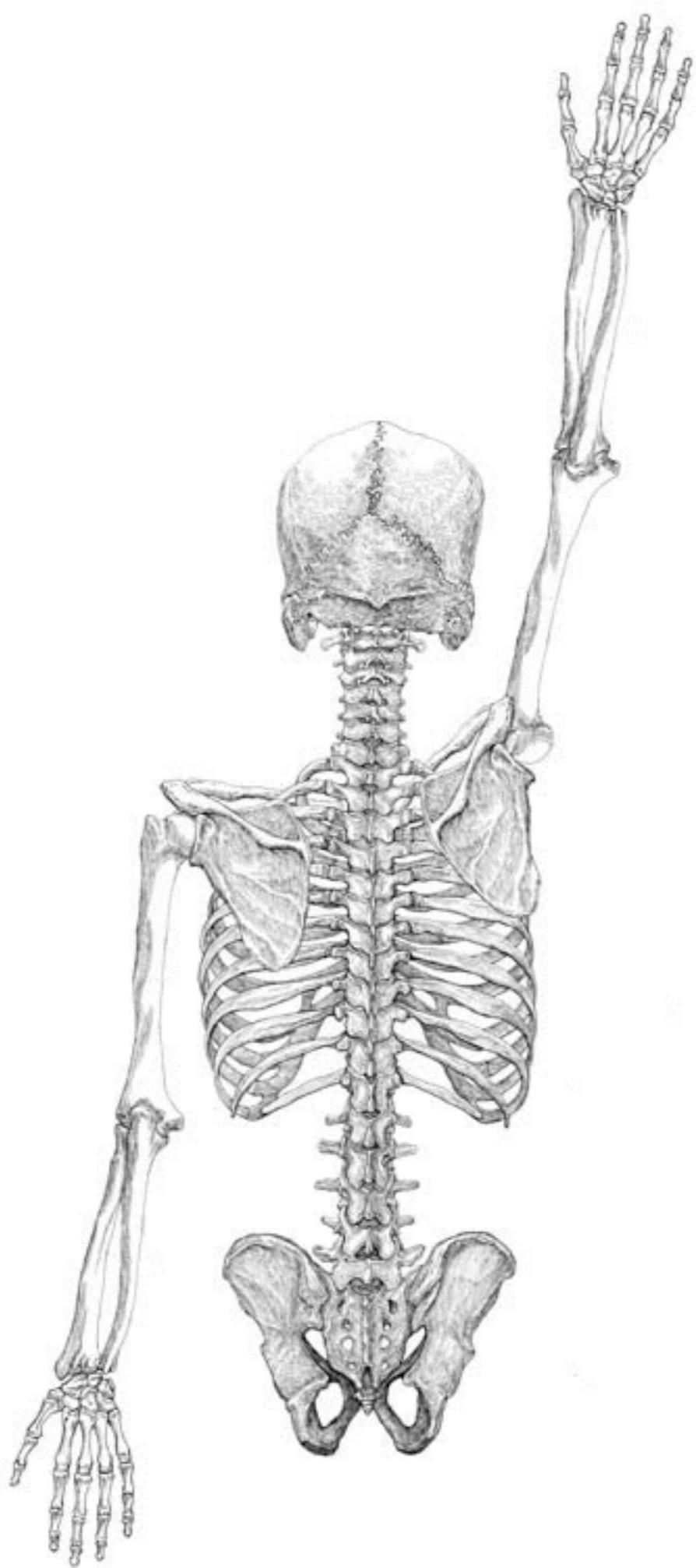

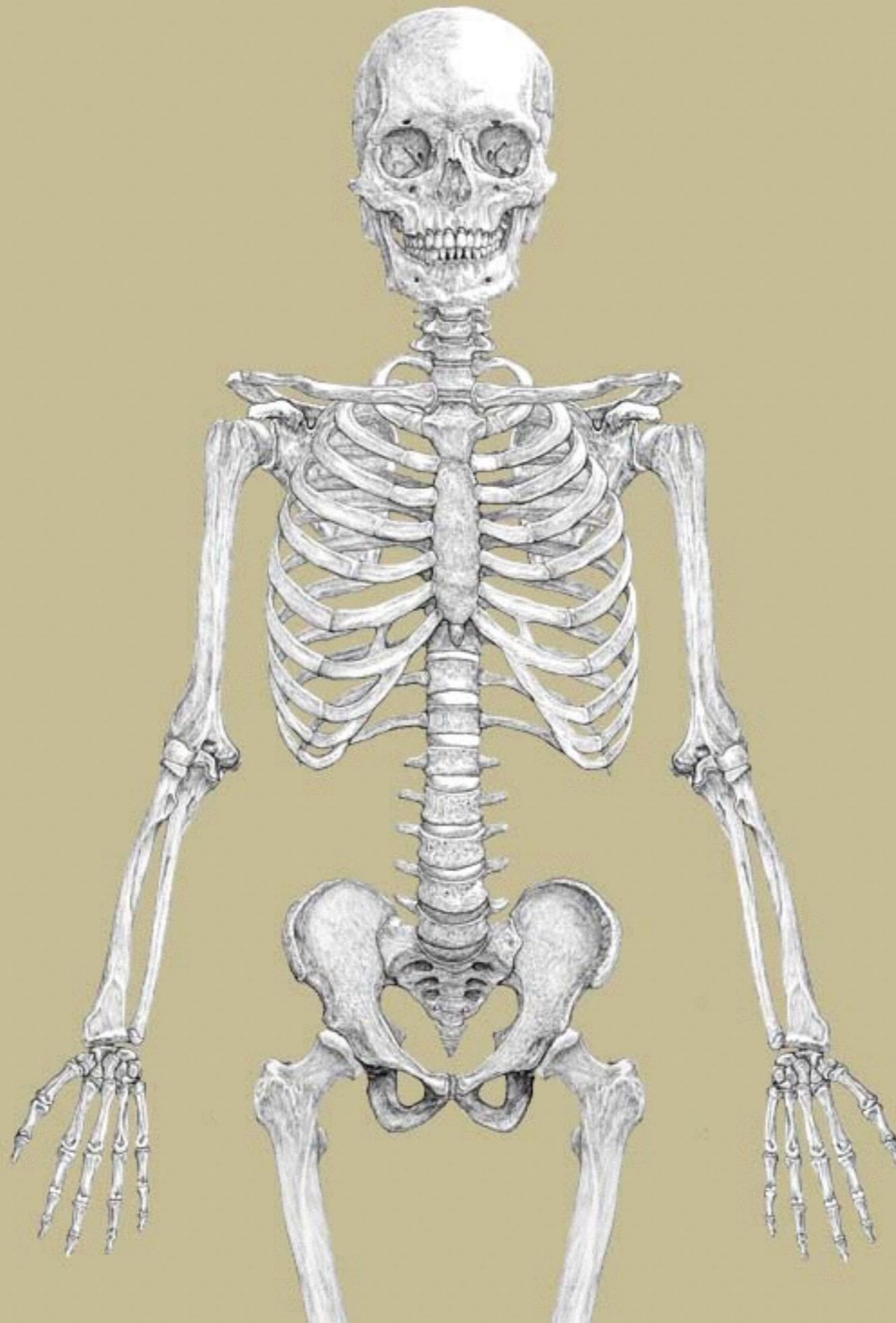

上腕三頭筋



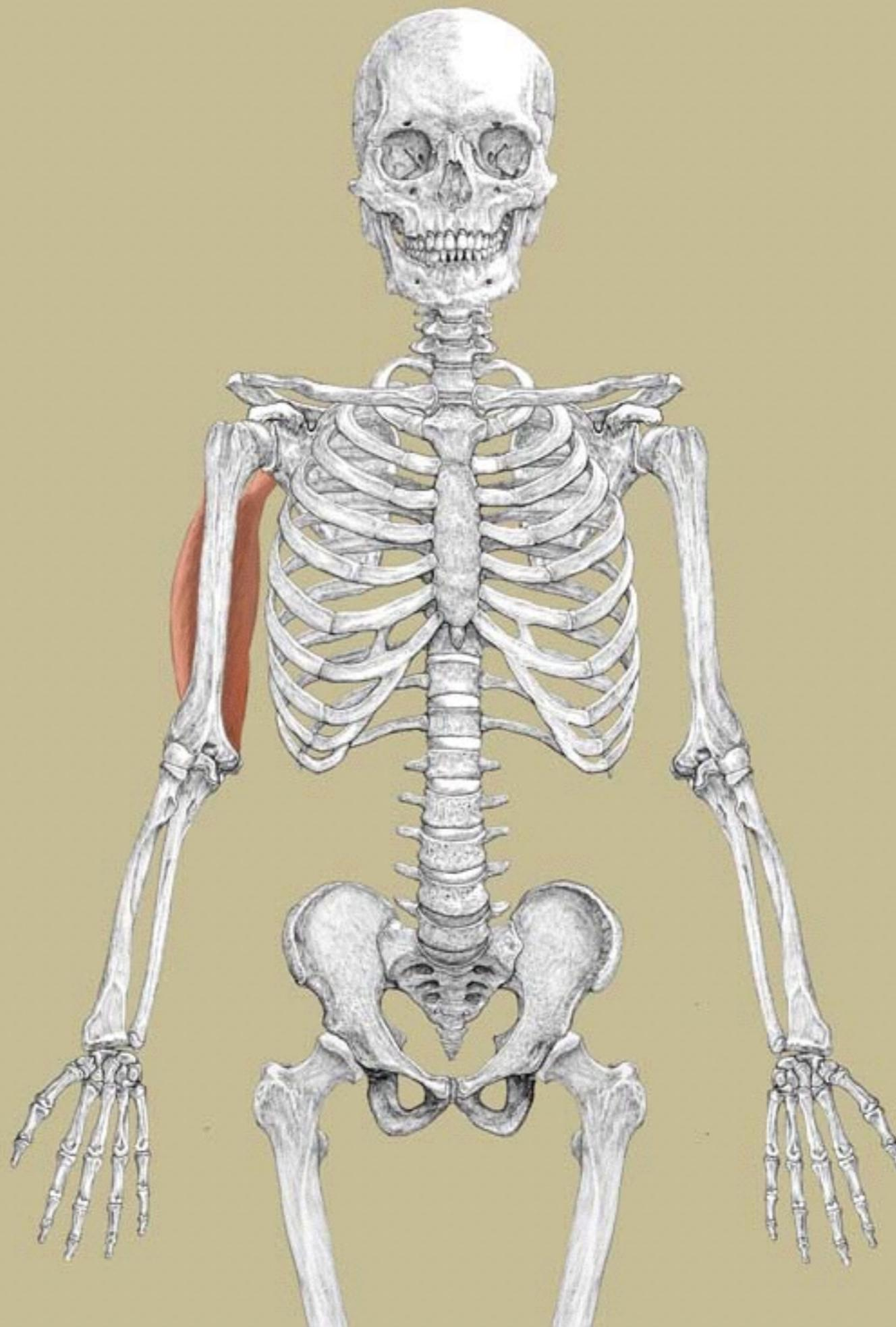

# 大円筋



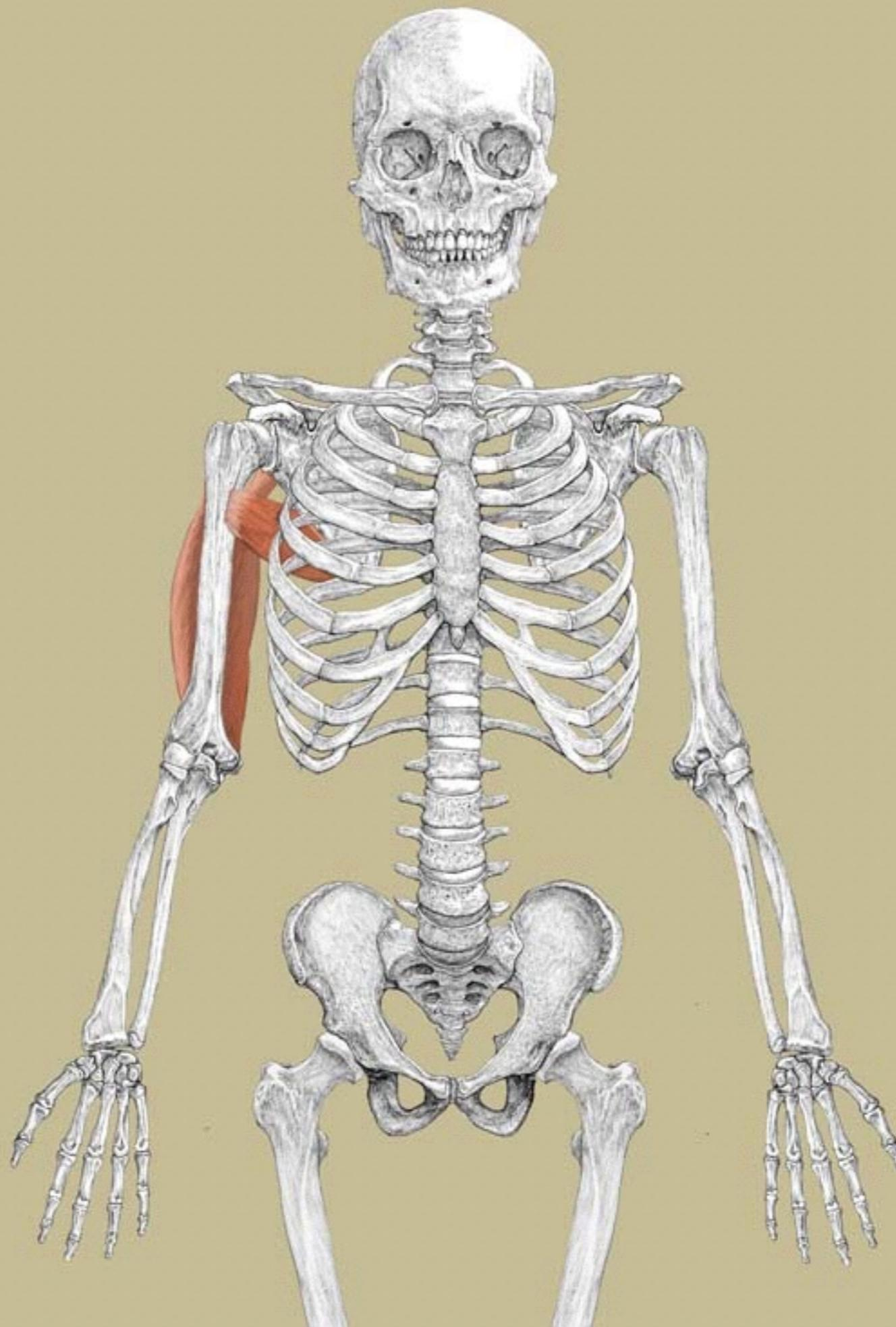

# 前鋸筋



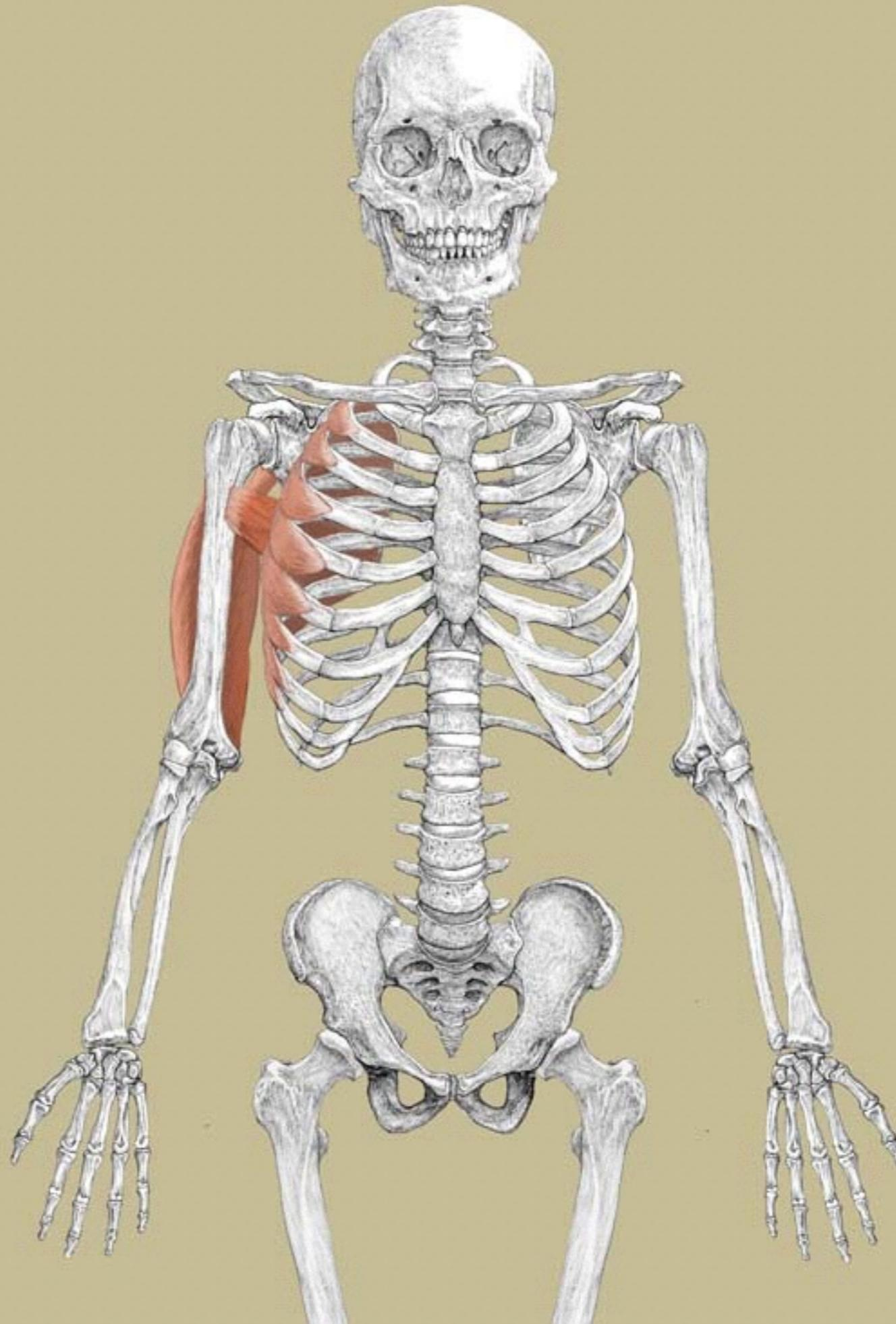

# 広背筋



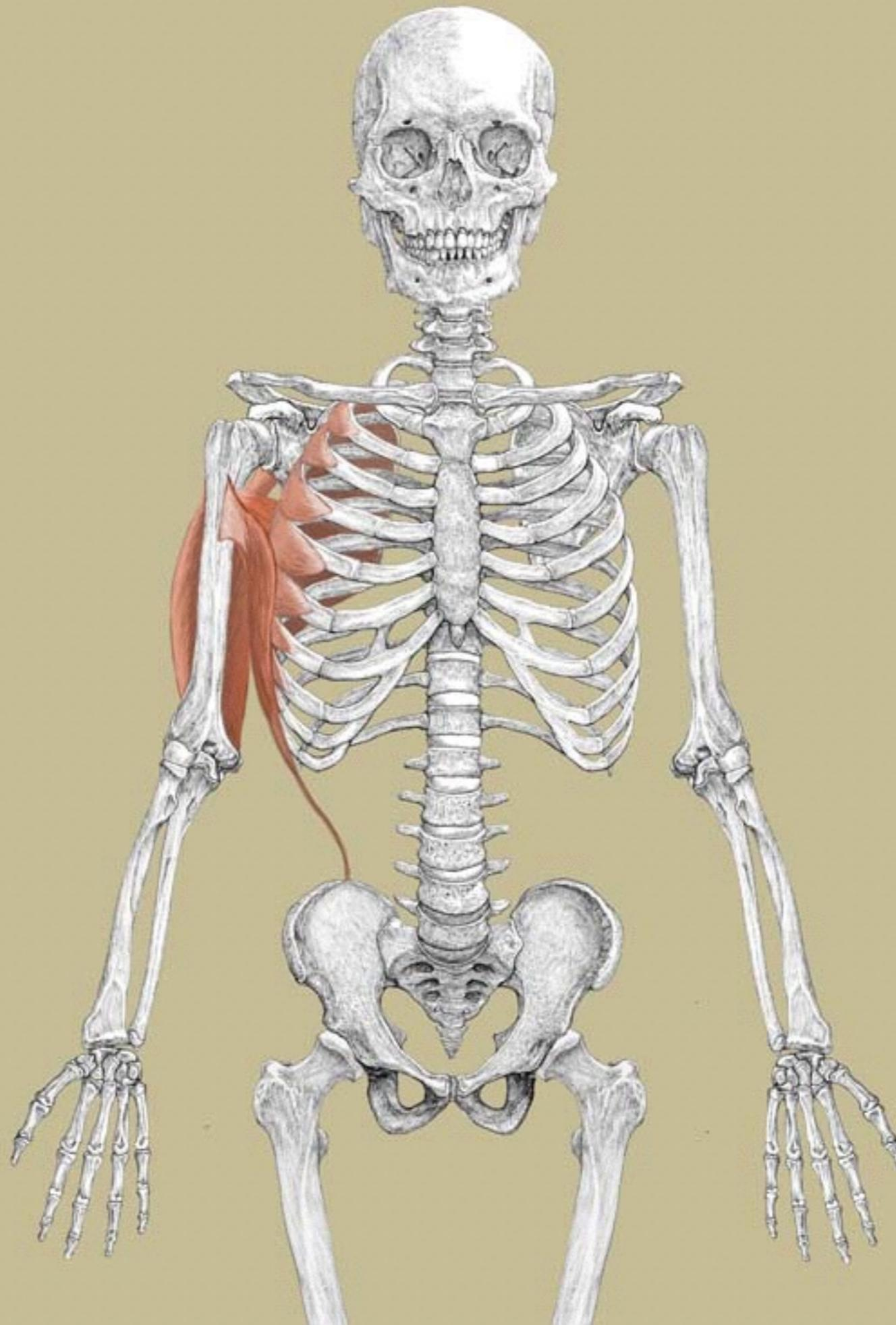

# 腹直筋



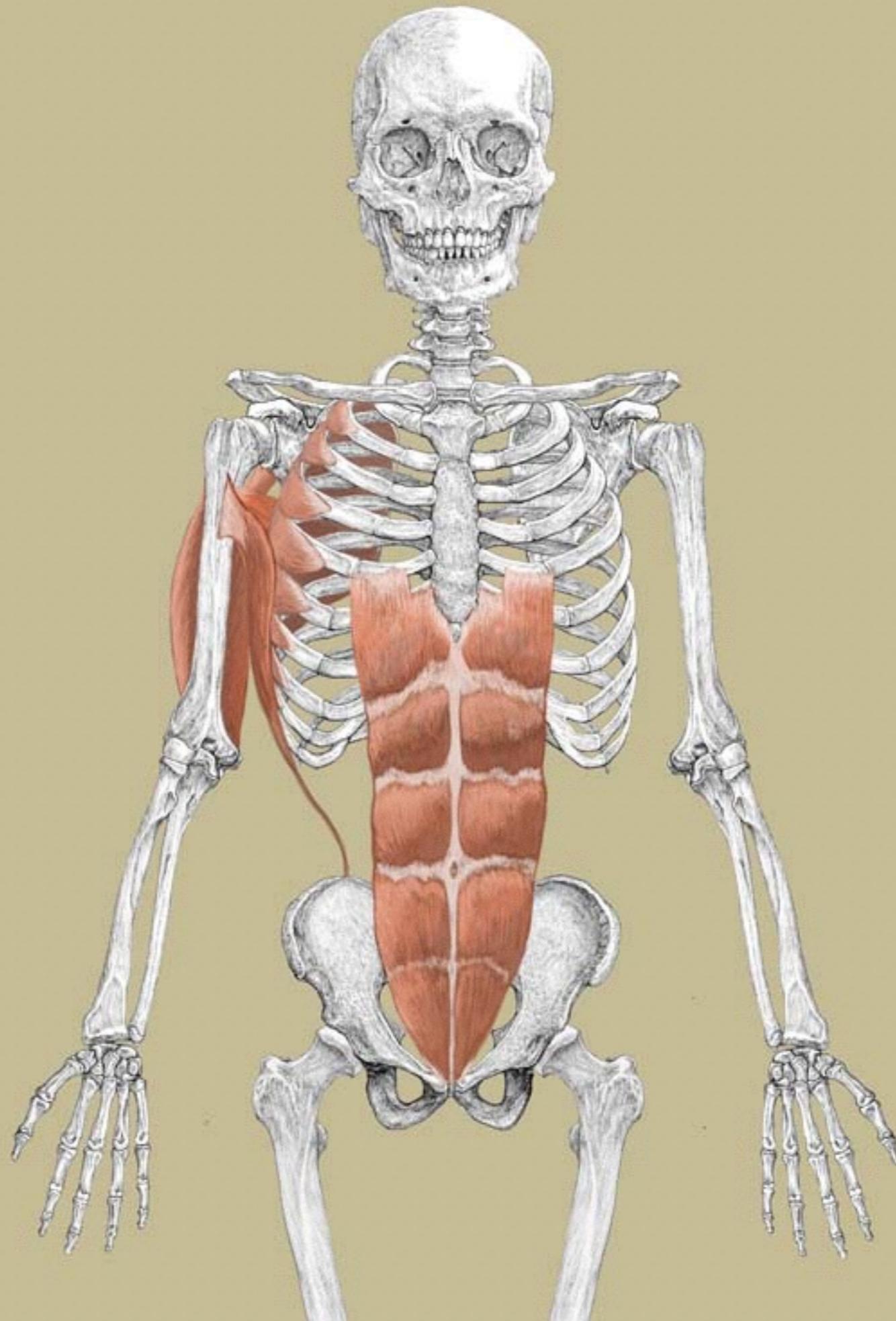

# 外腹斜筋

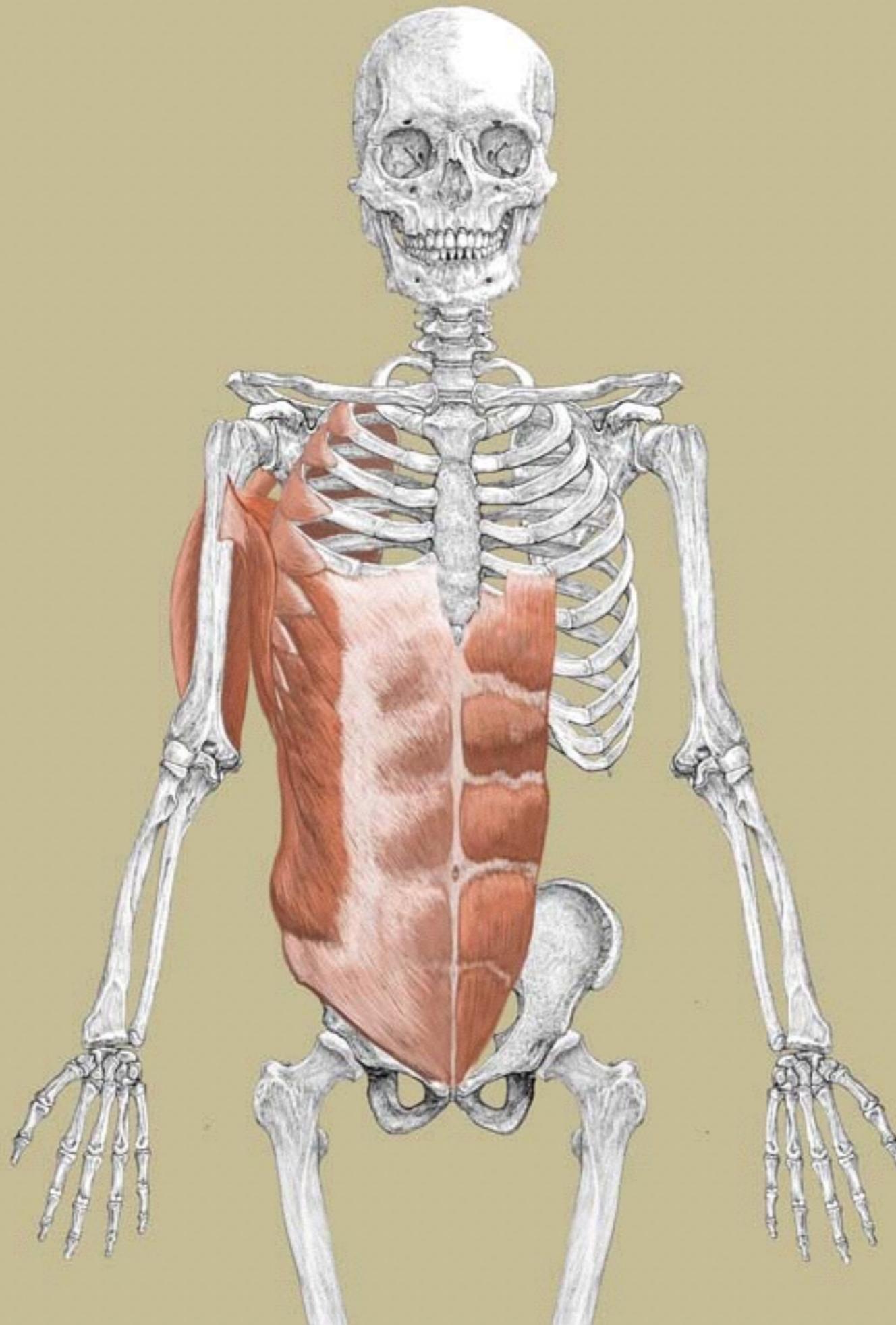

# 烏口腕筋

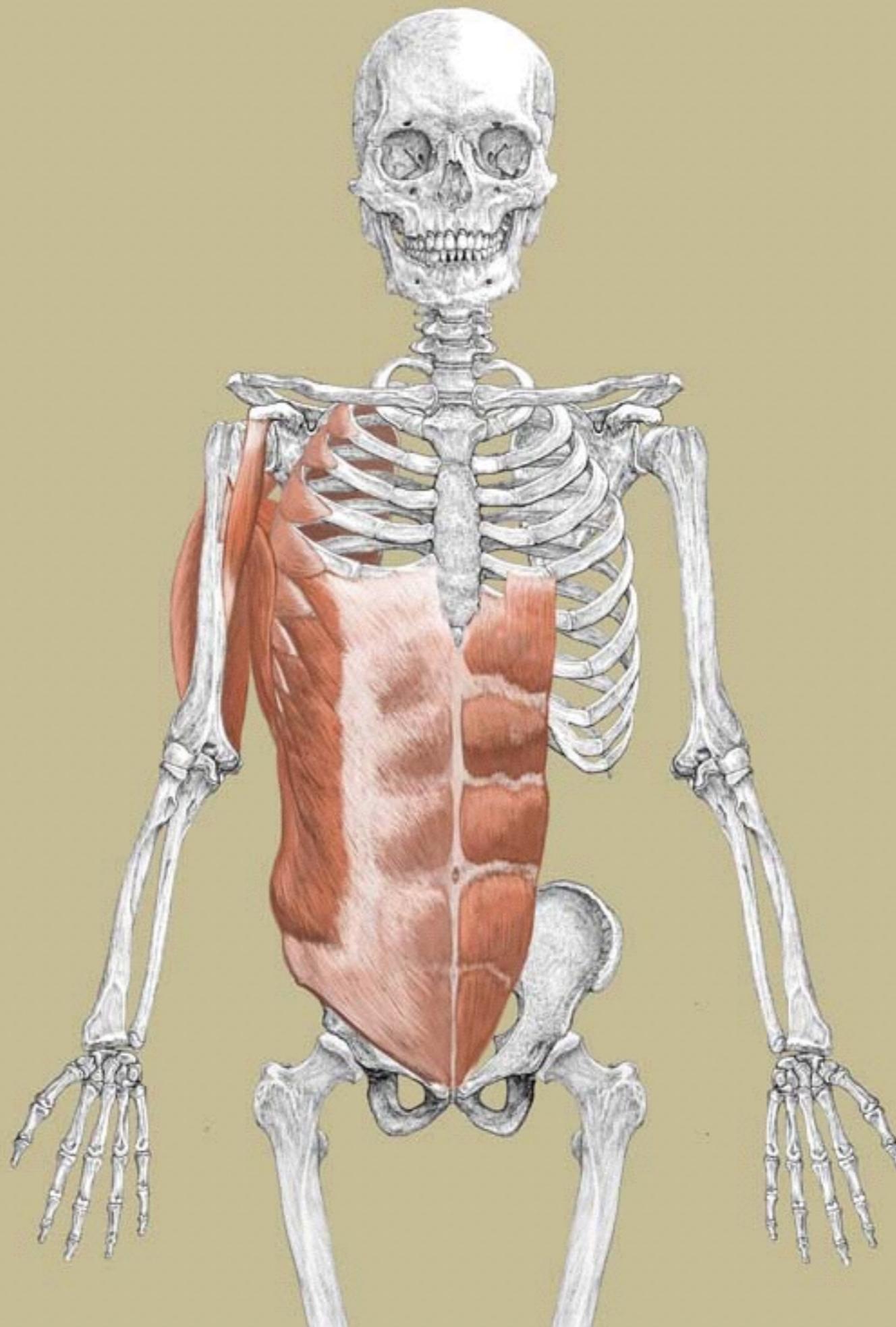

回外筋

方形回内筋

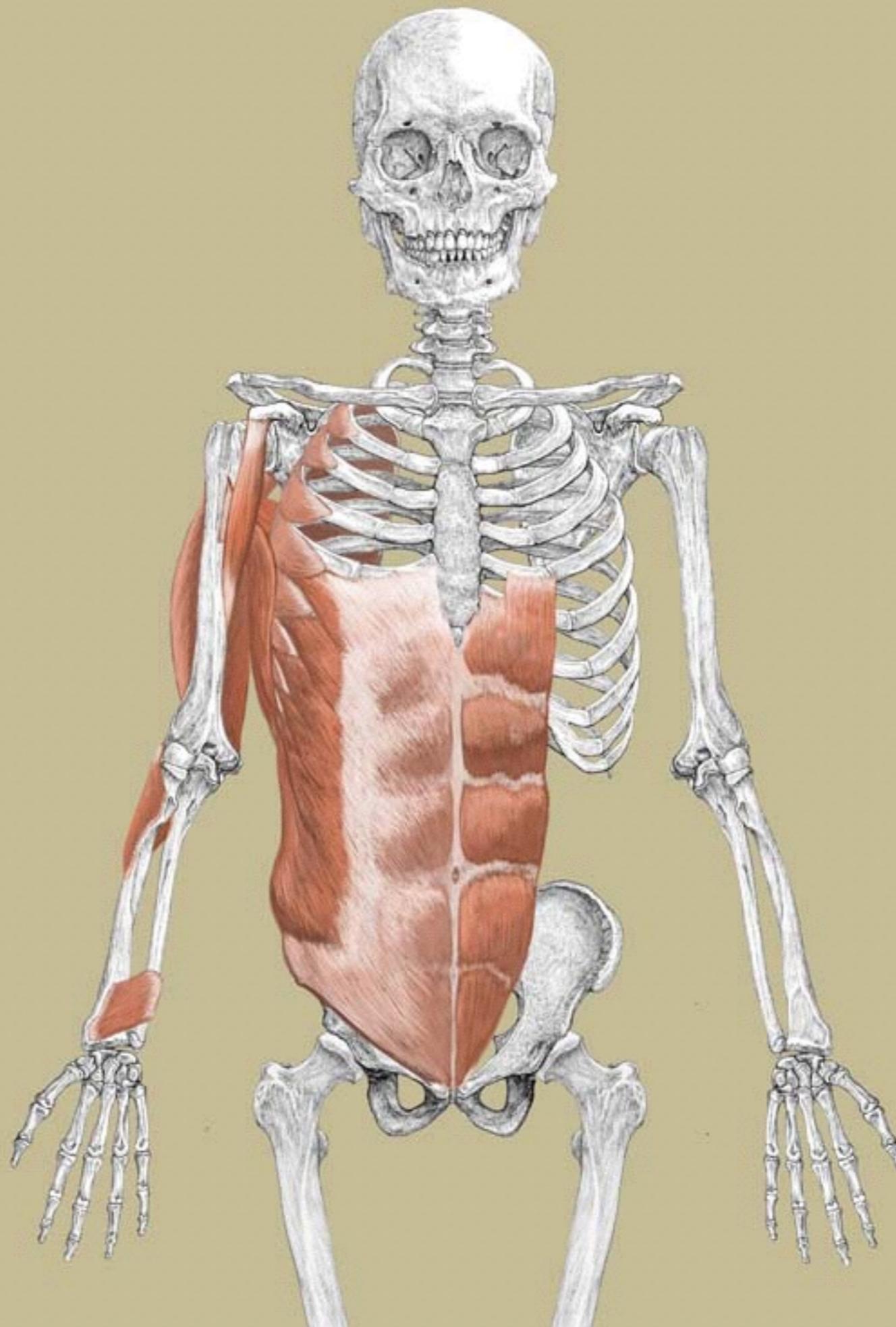

# 上腕筋



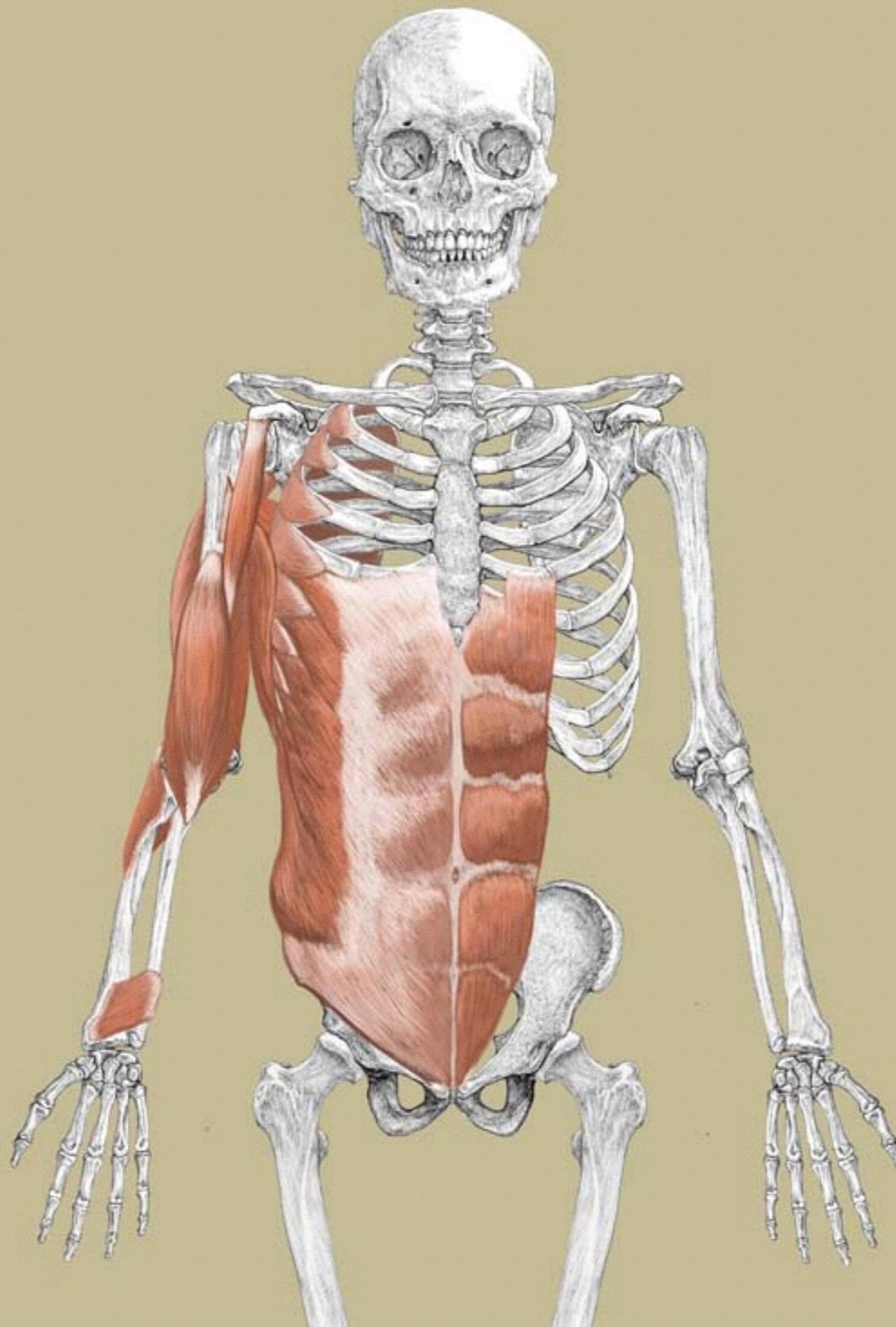

深指屈筋



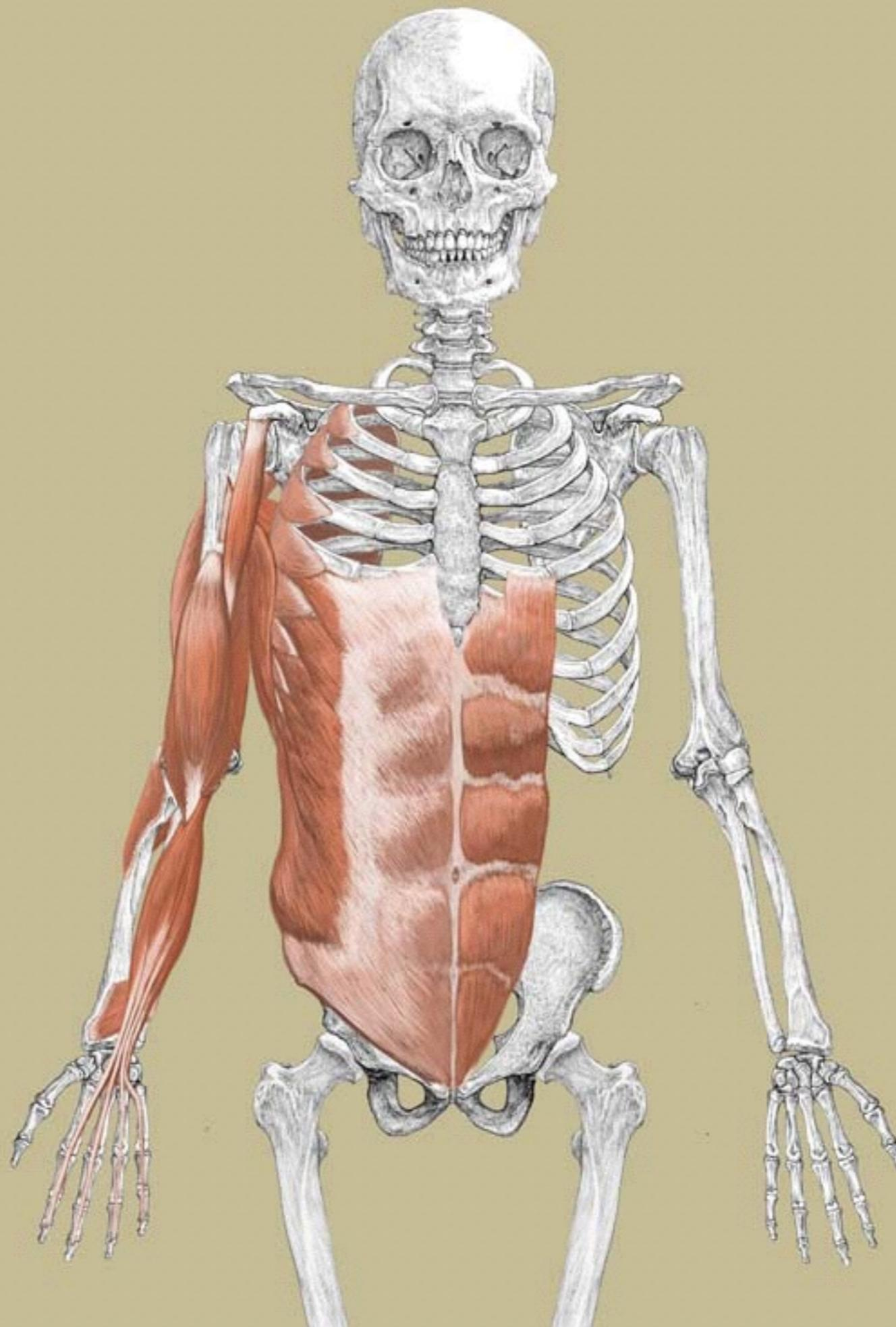

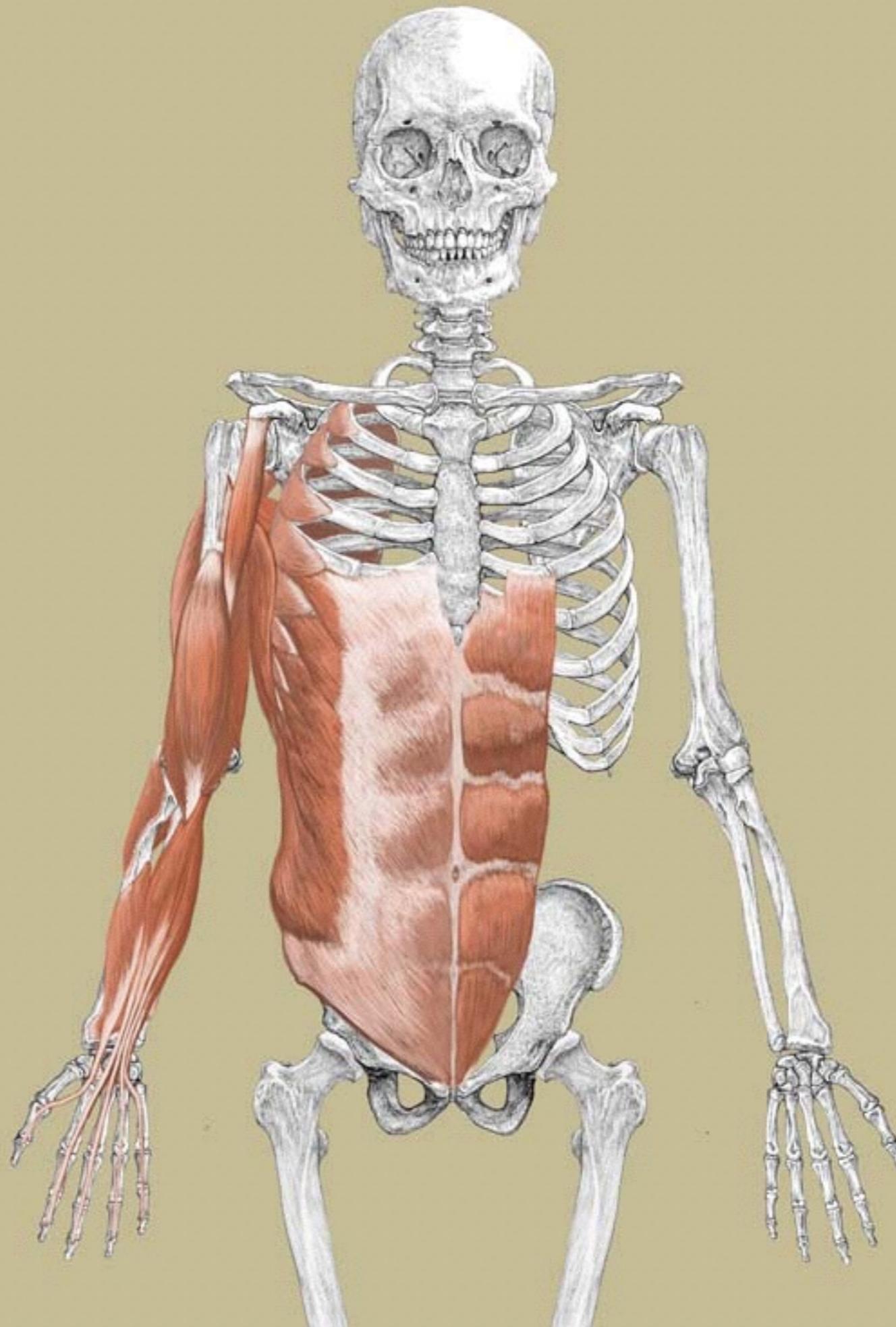

長母指屈筋

浅指屈筋



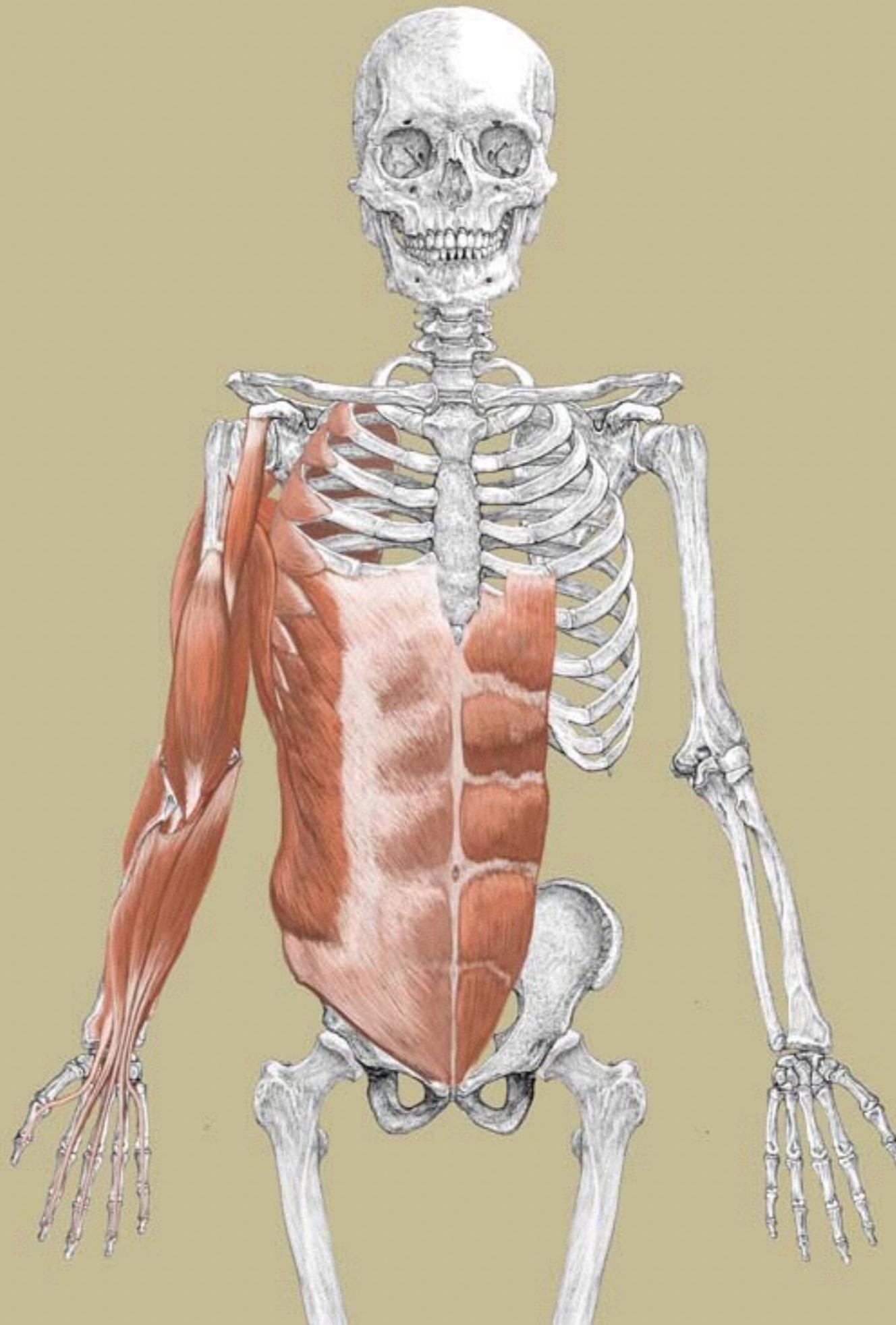

円回内筋





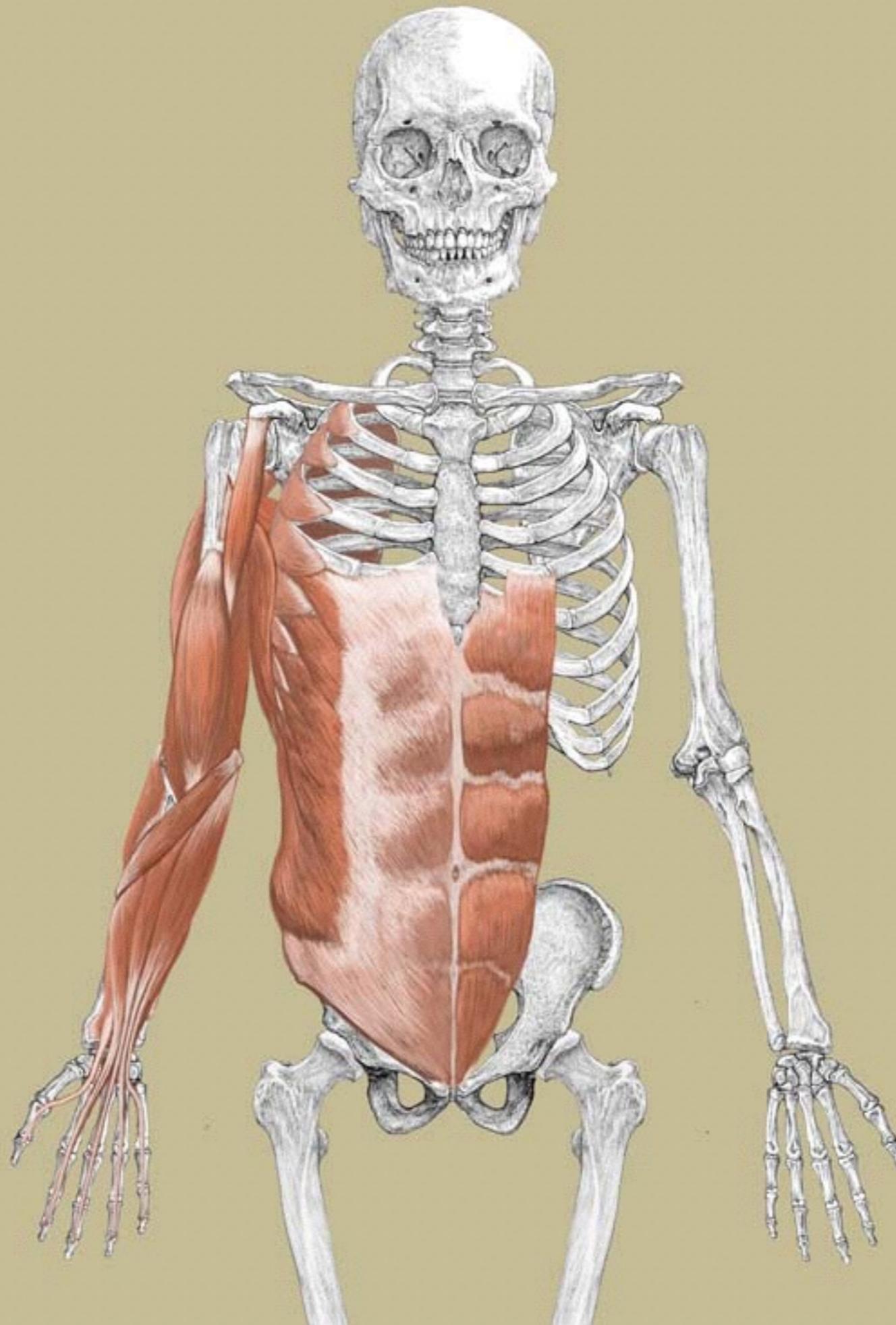

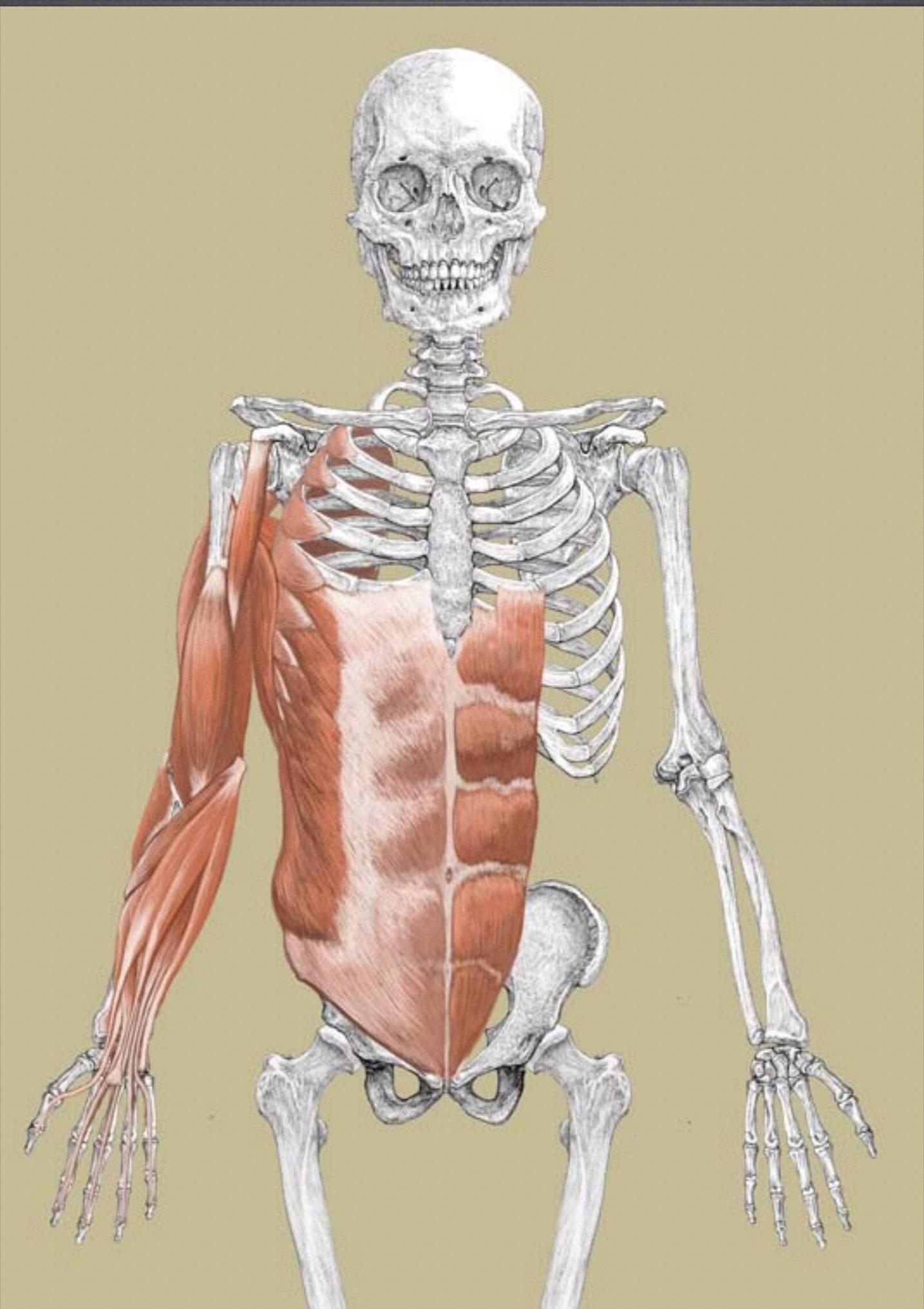

長掌筋

尺側手根屈筋

橈骨手根屈筋

# 上腕二頭筋



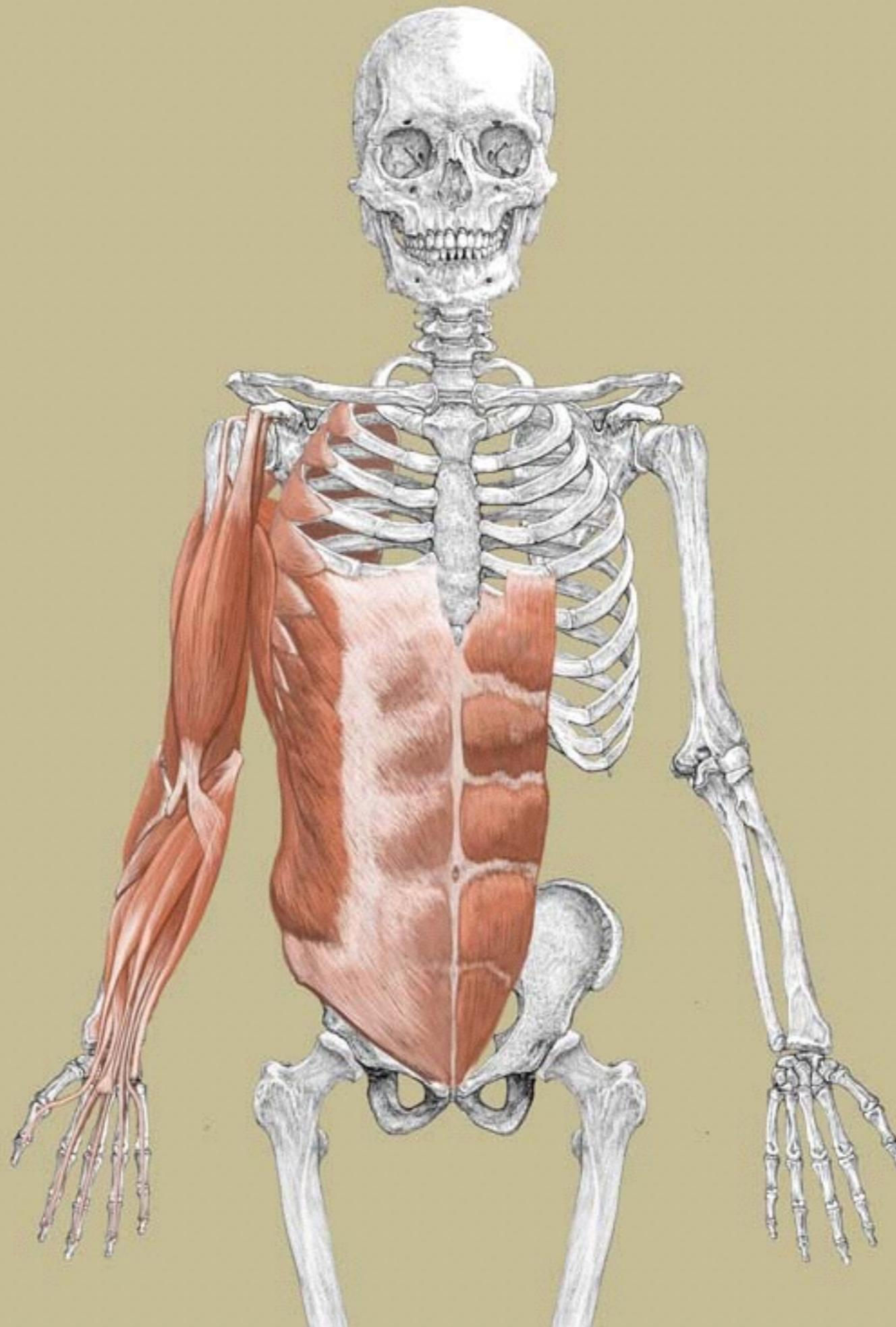

# 腕橈骨筋



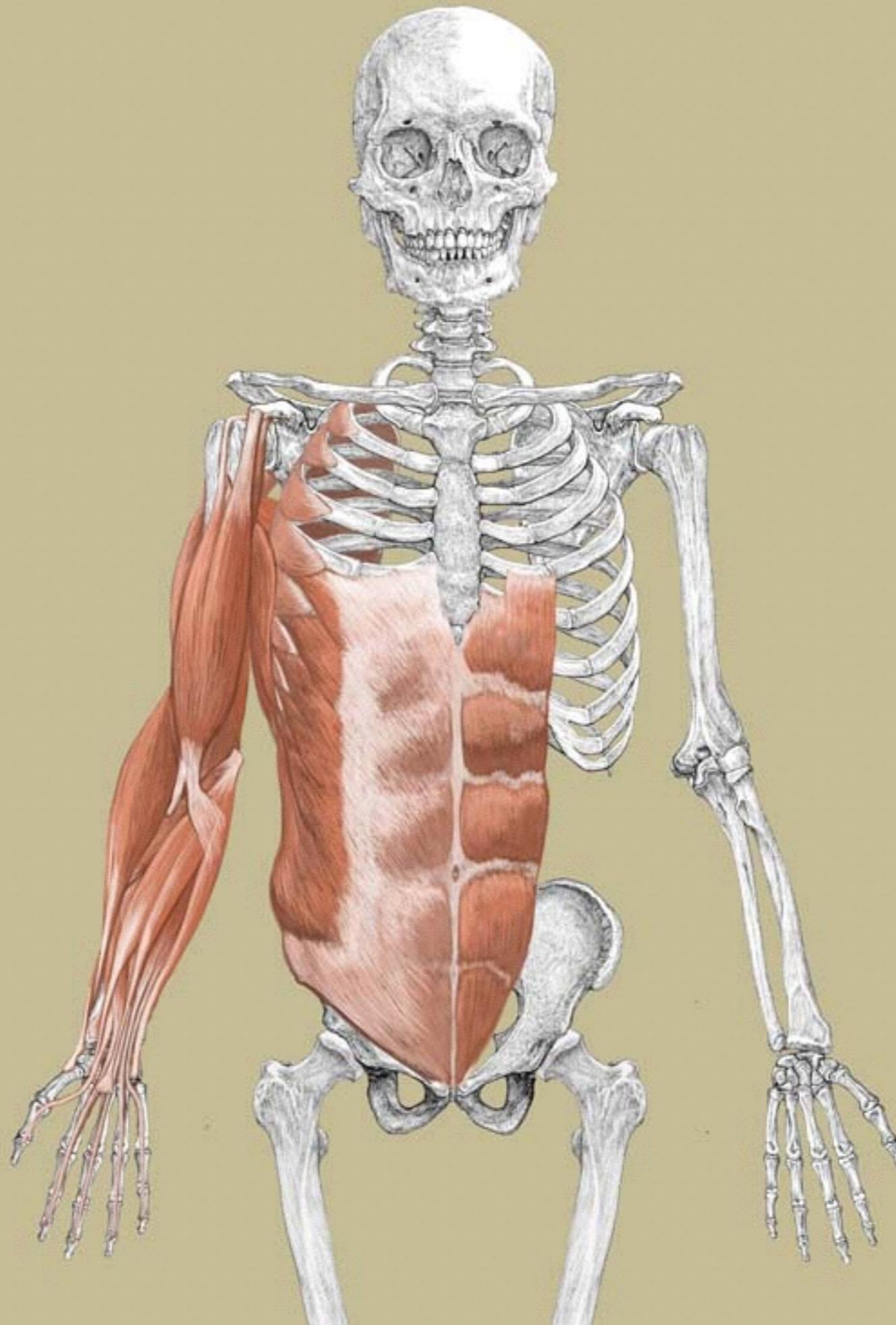

# 小胸筋



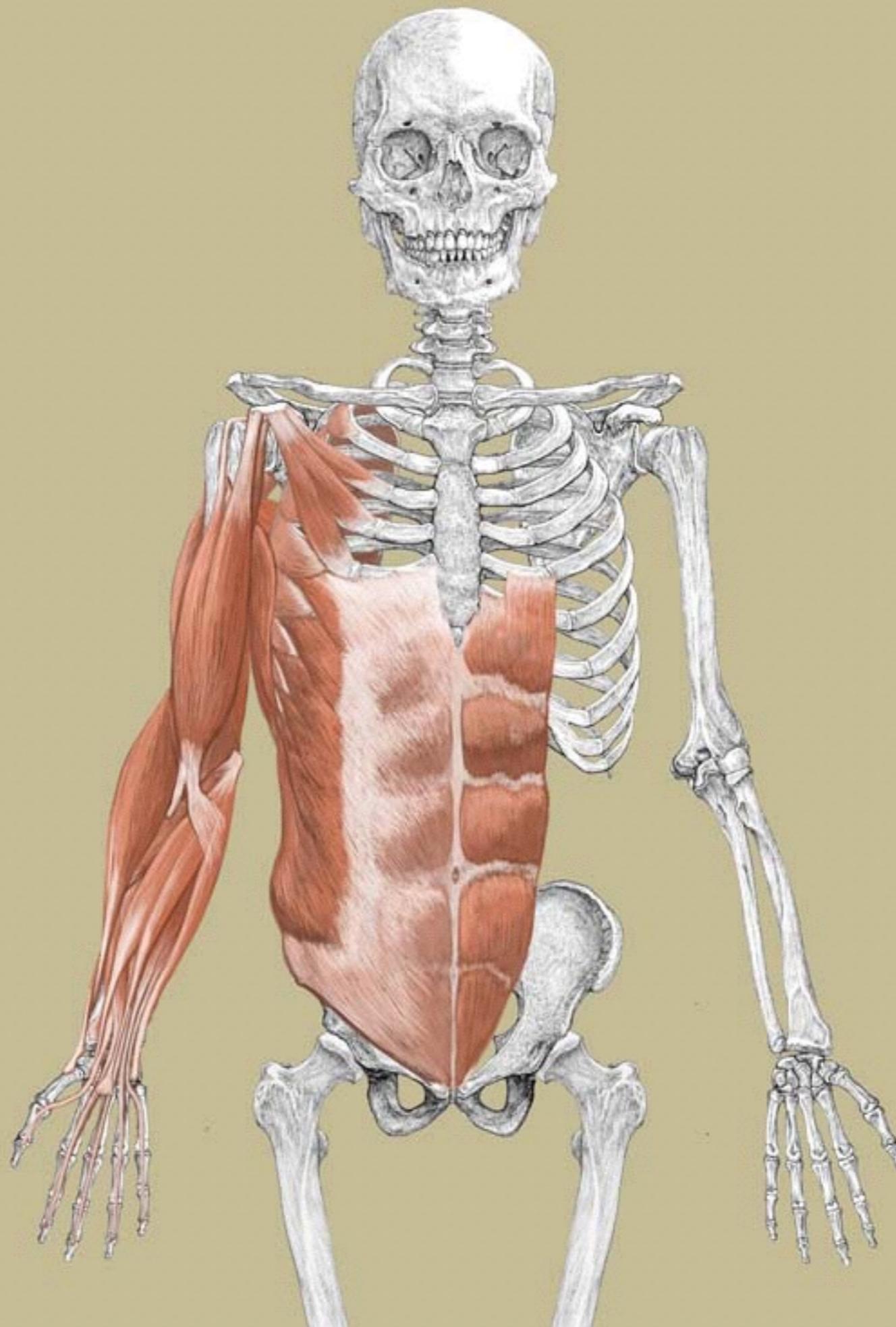

# 大胸筋腹部



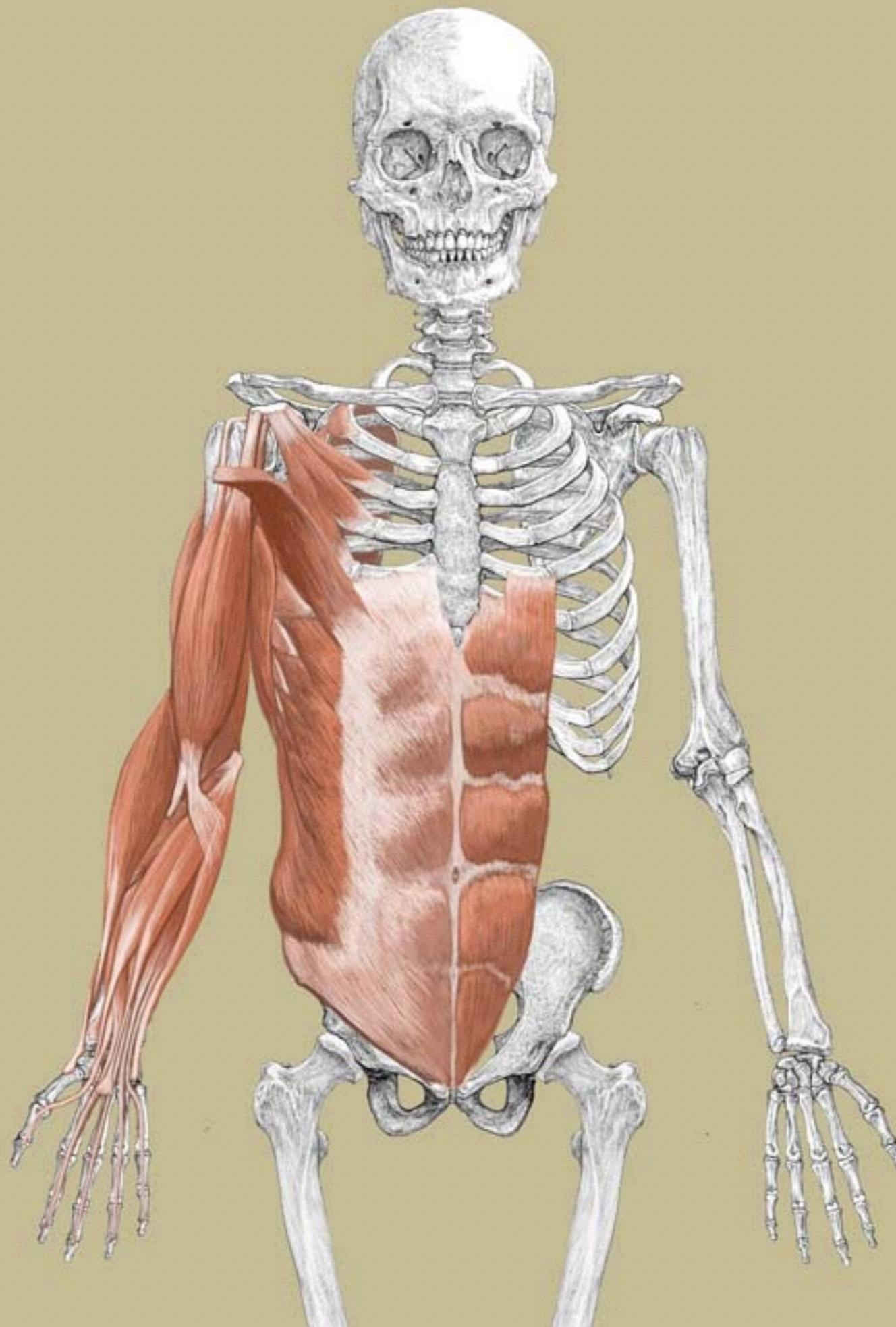

# 大胸筋胸肋部



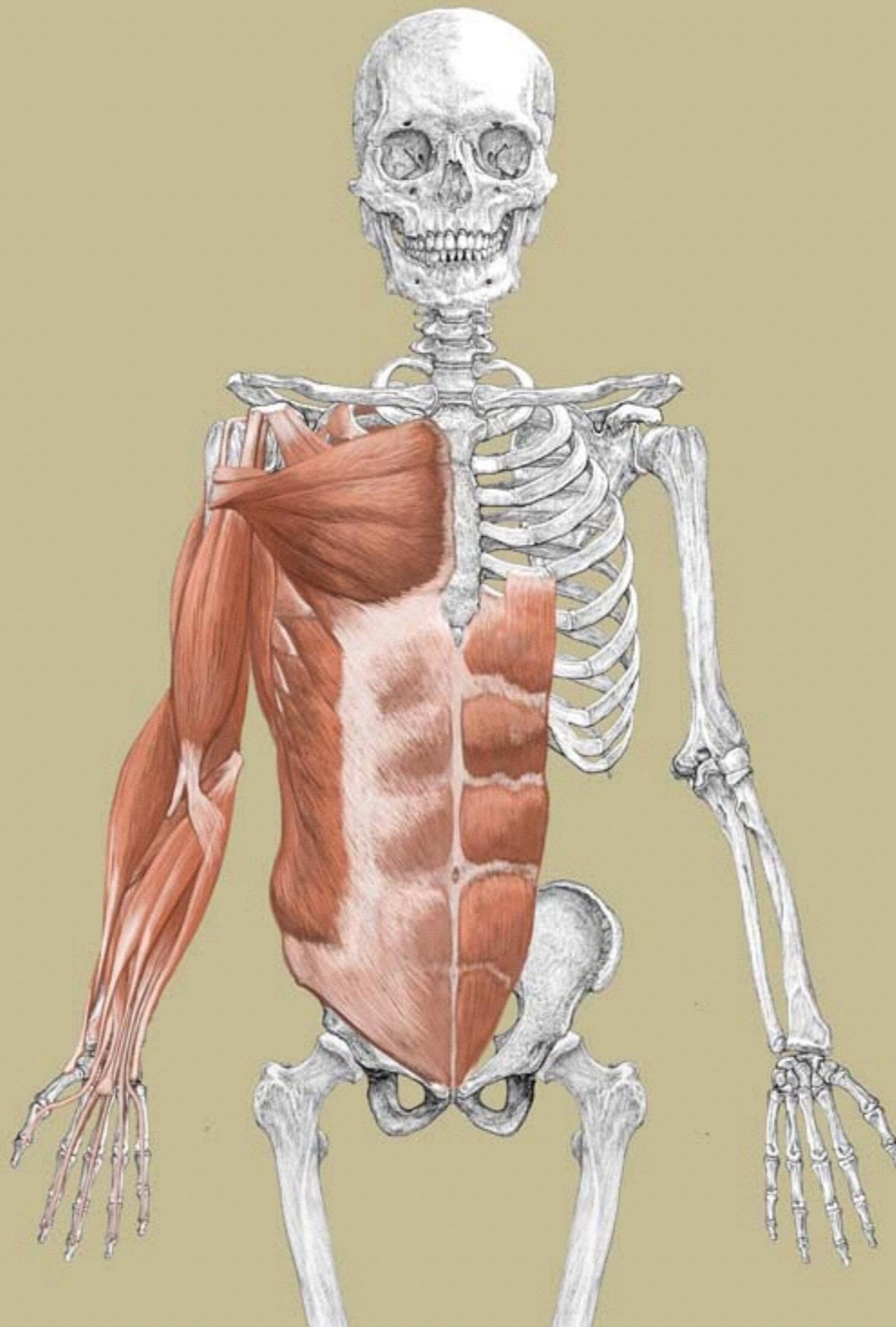

# 僧帽筋



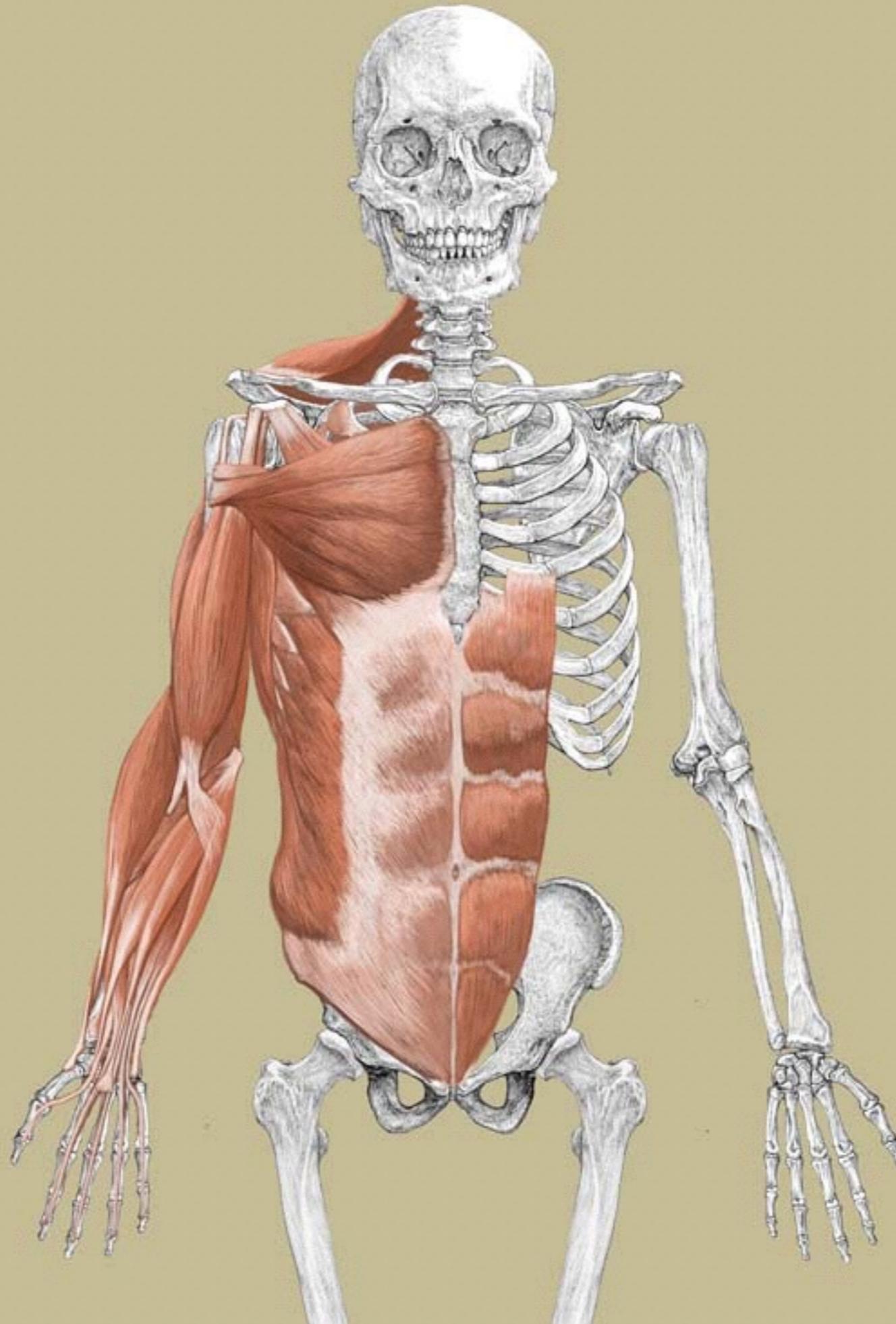

# 大胸筋鎖骨部

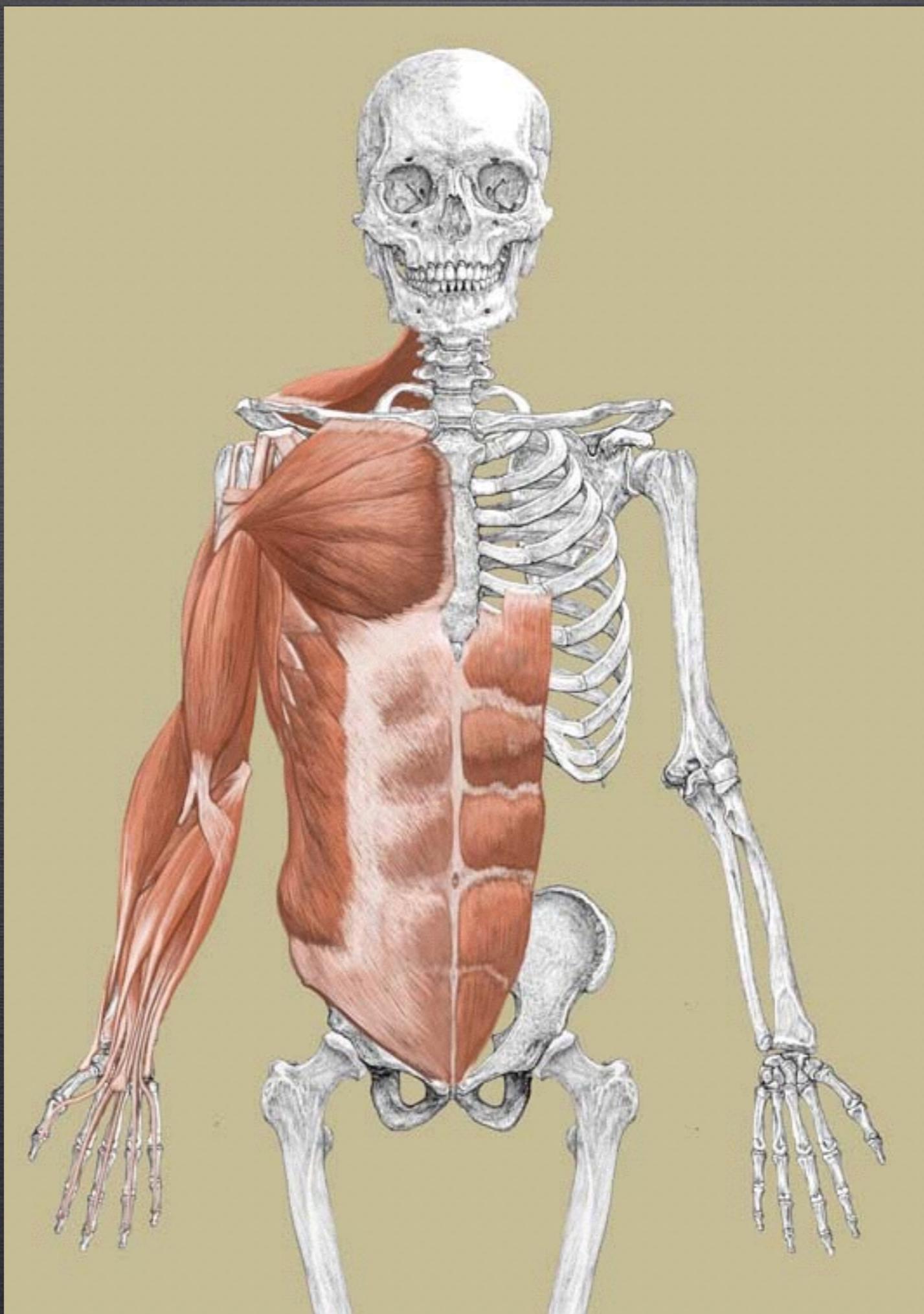

# 三角筋



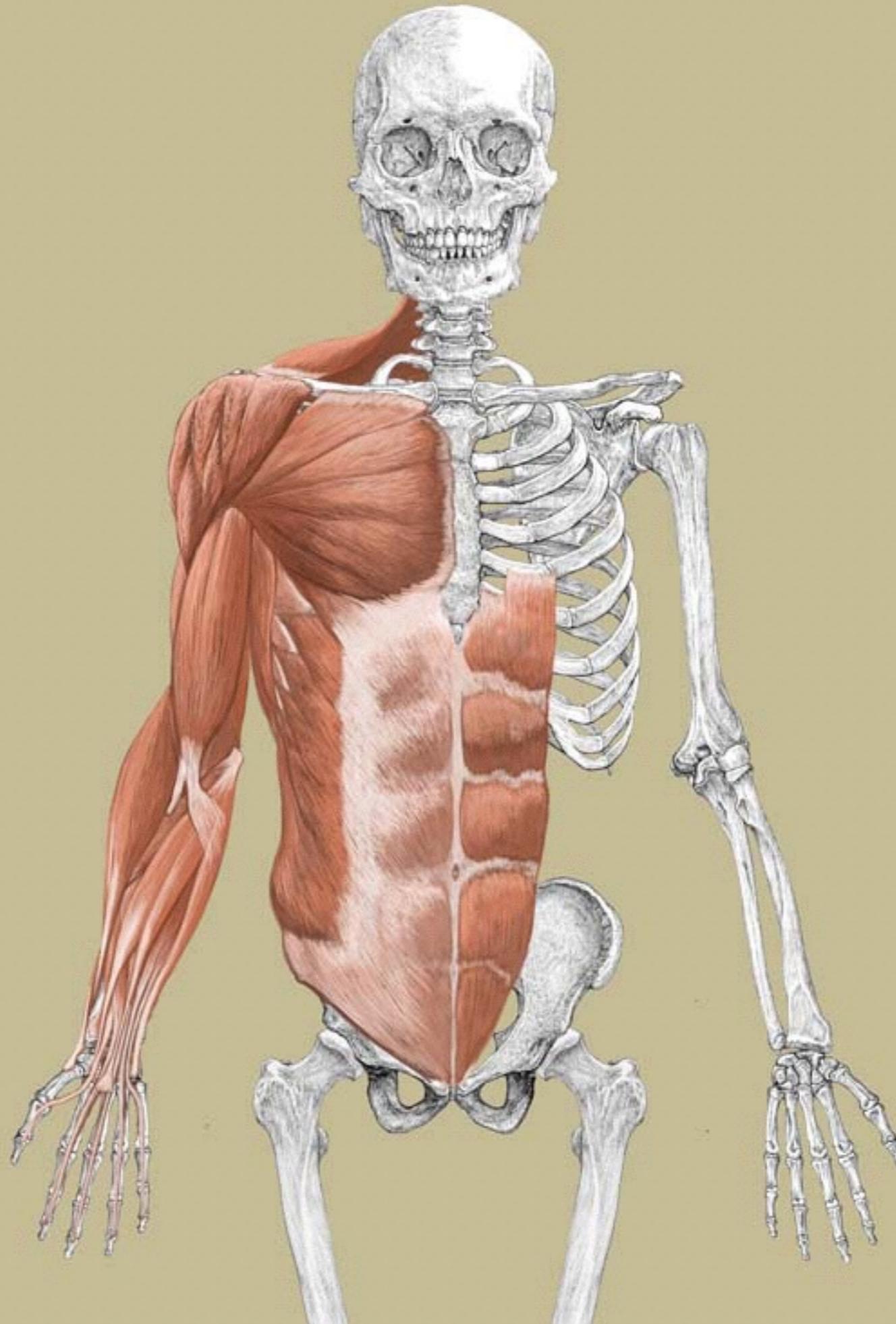

胸鎖乳突筋



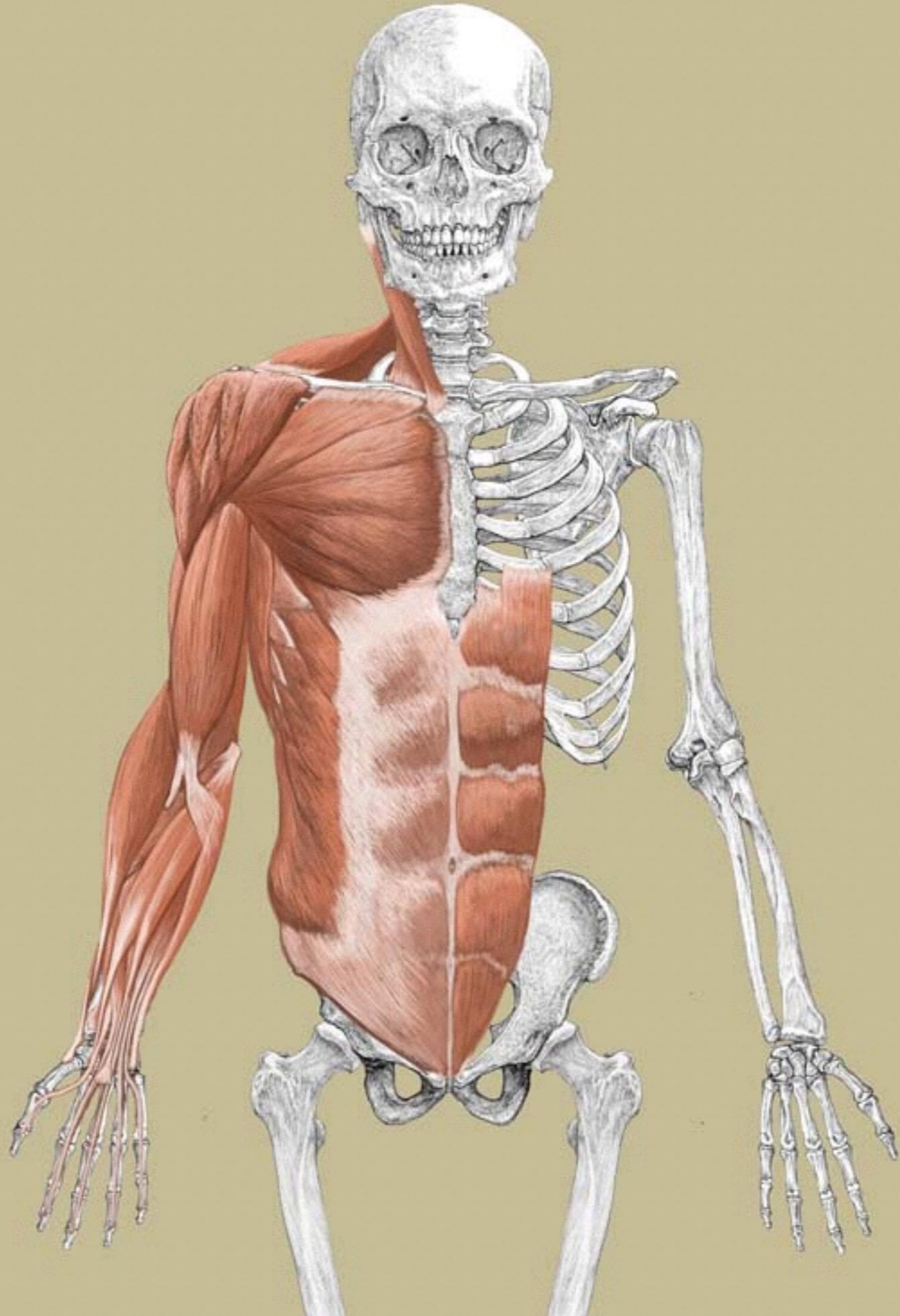

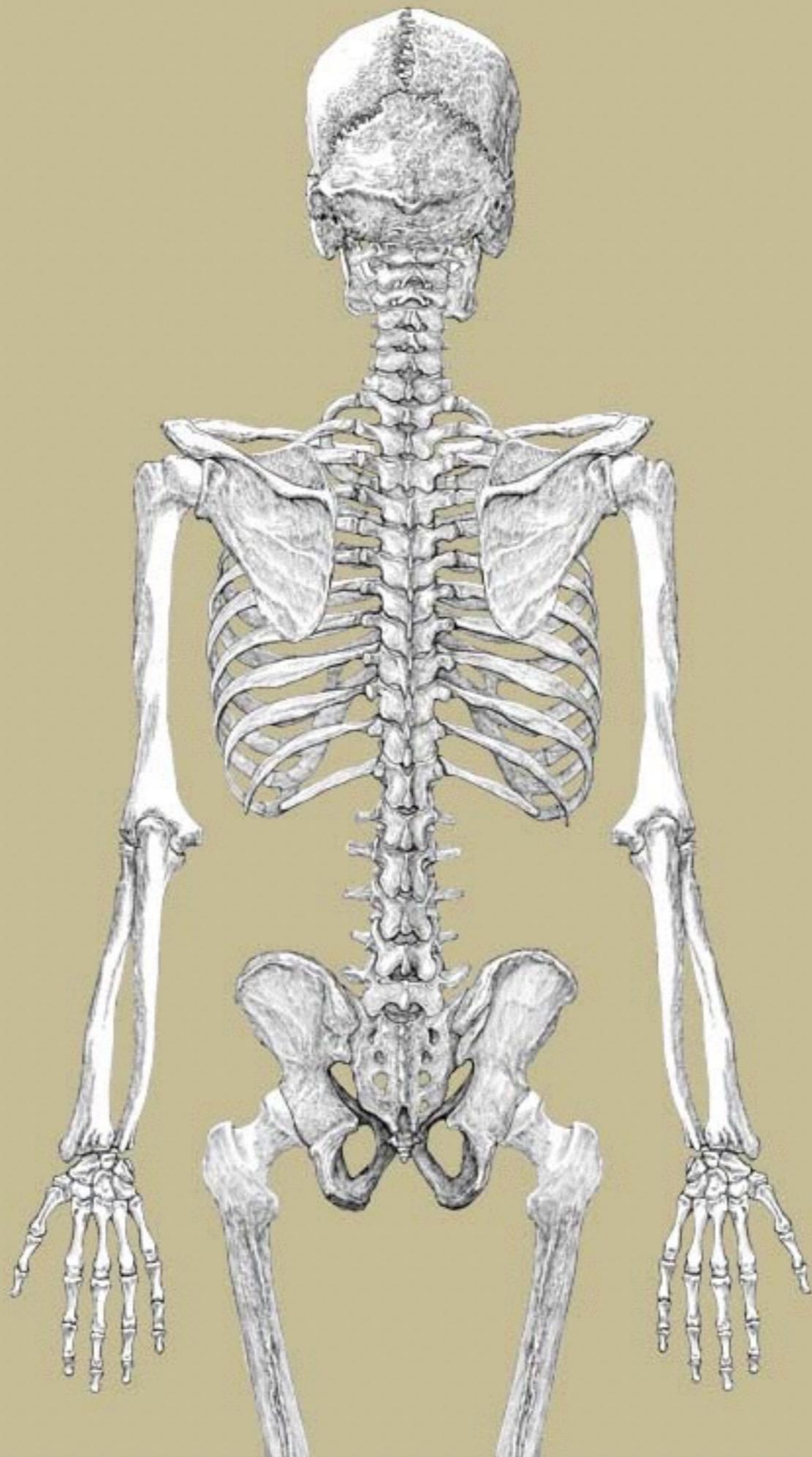

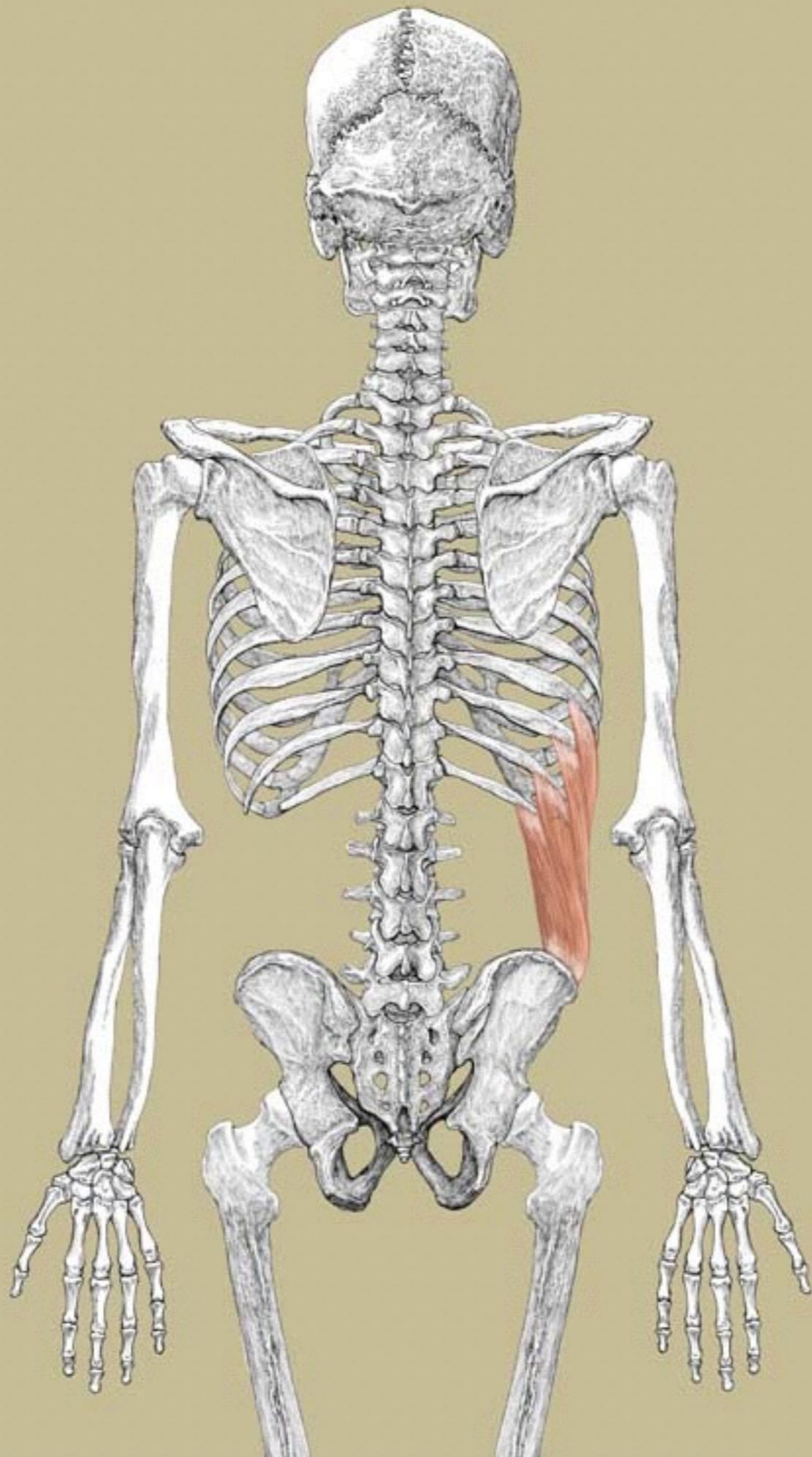

外腹斜筋



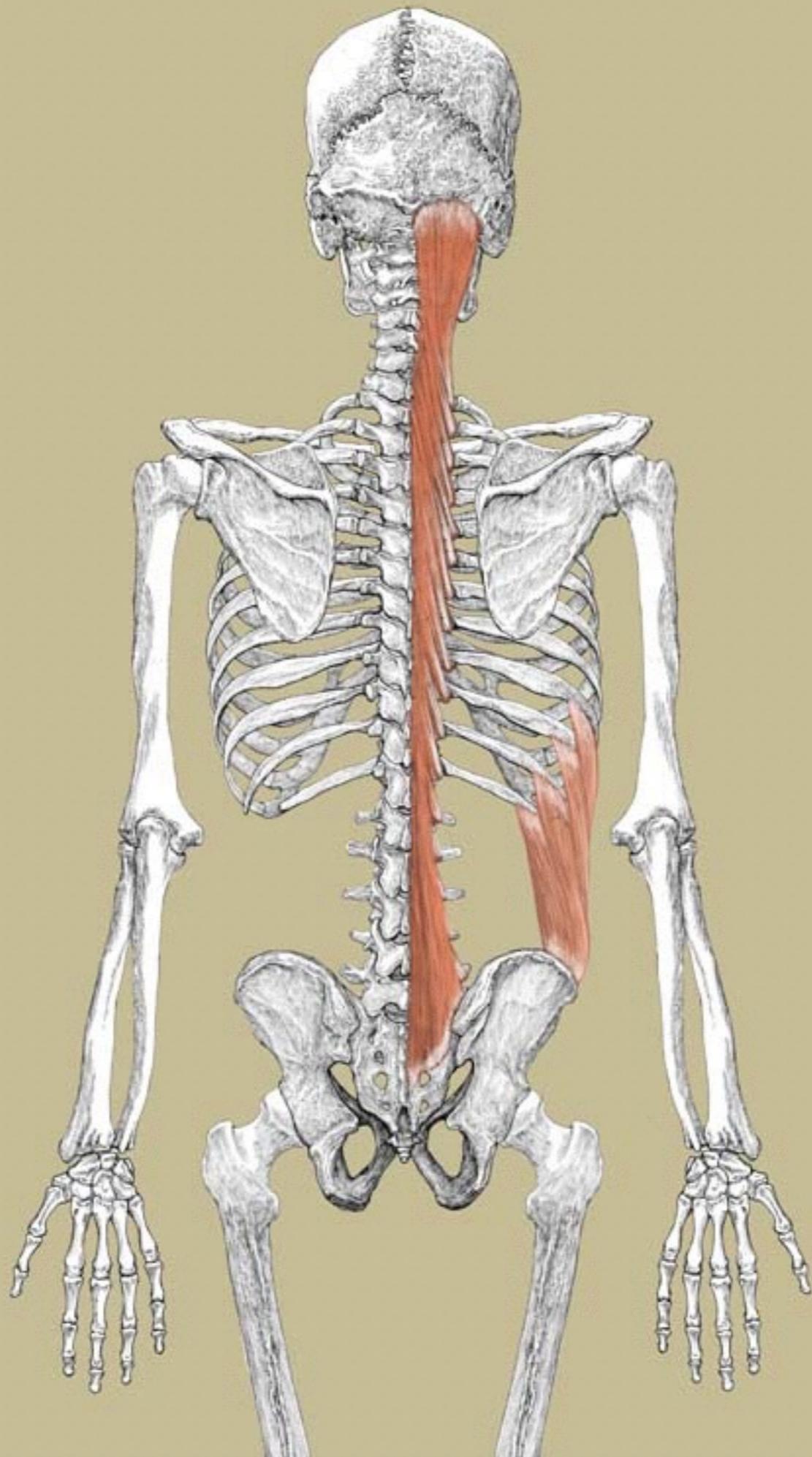

脊柱起立筋群



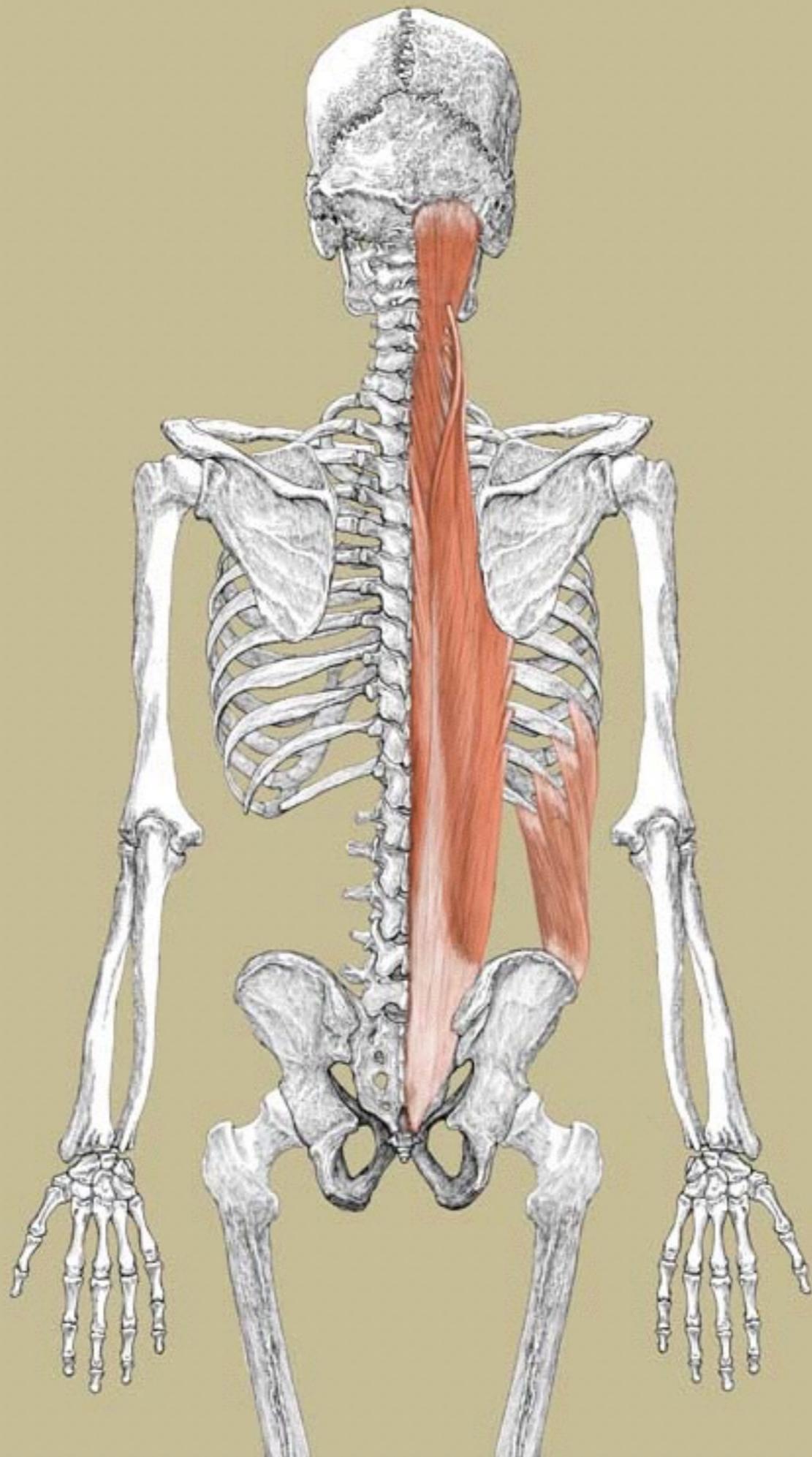

脊柱起立筋群



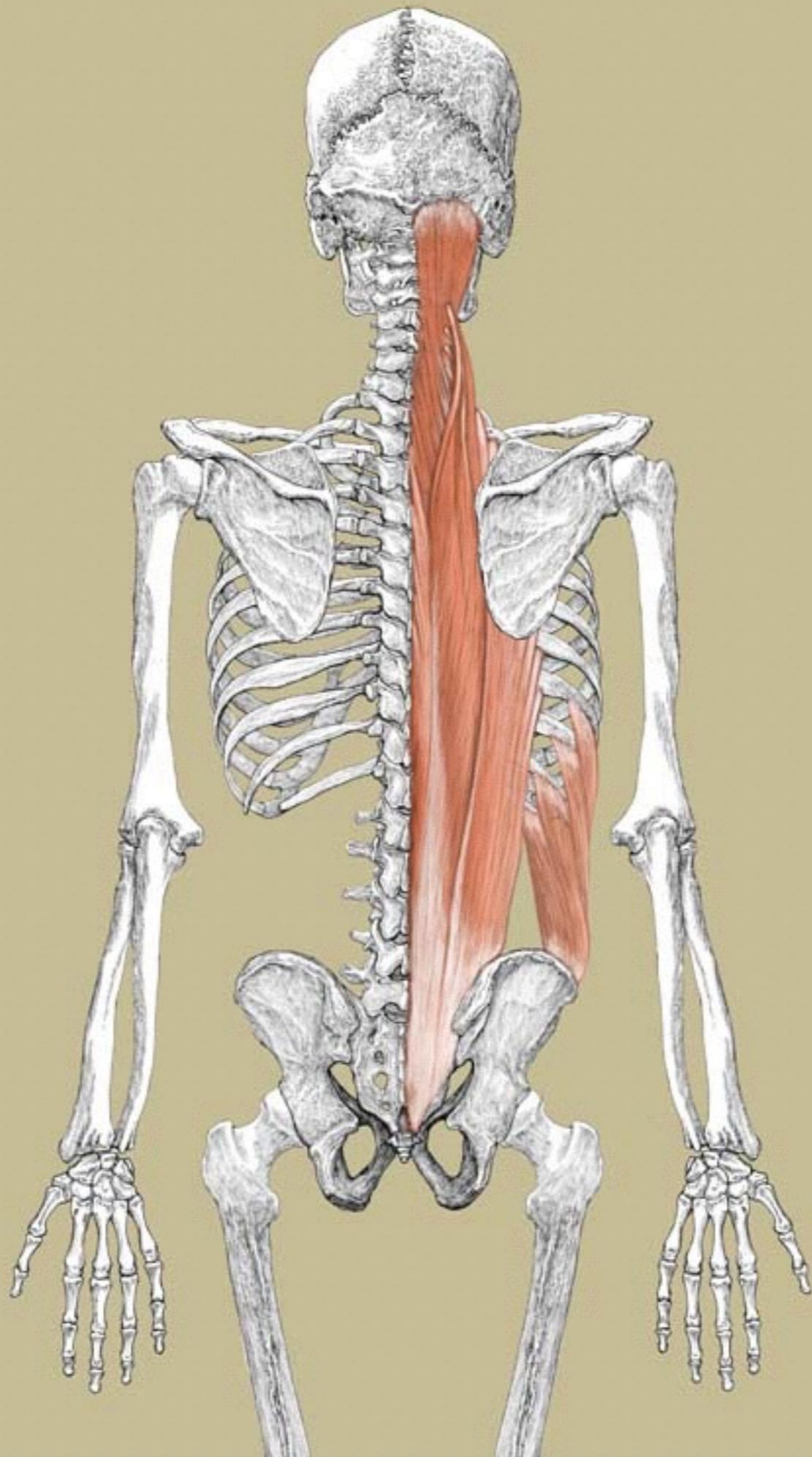

脊柱起立筋群



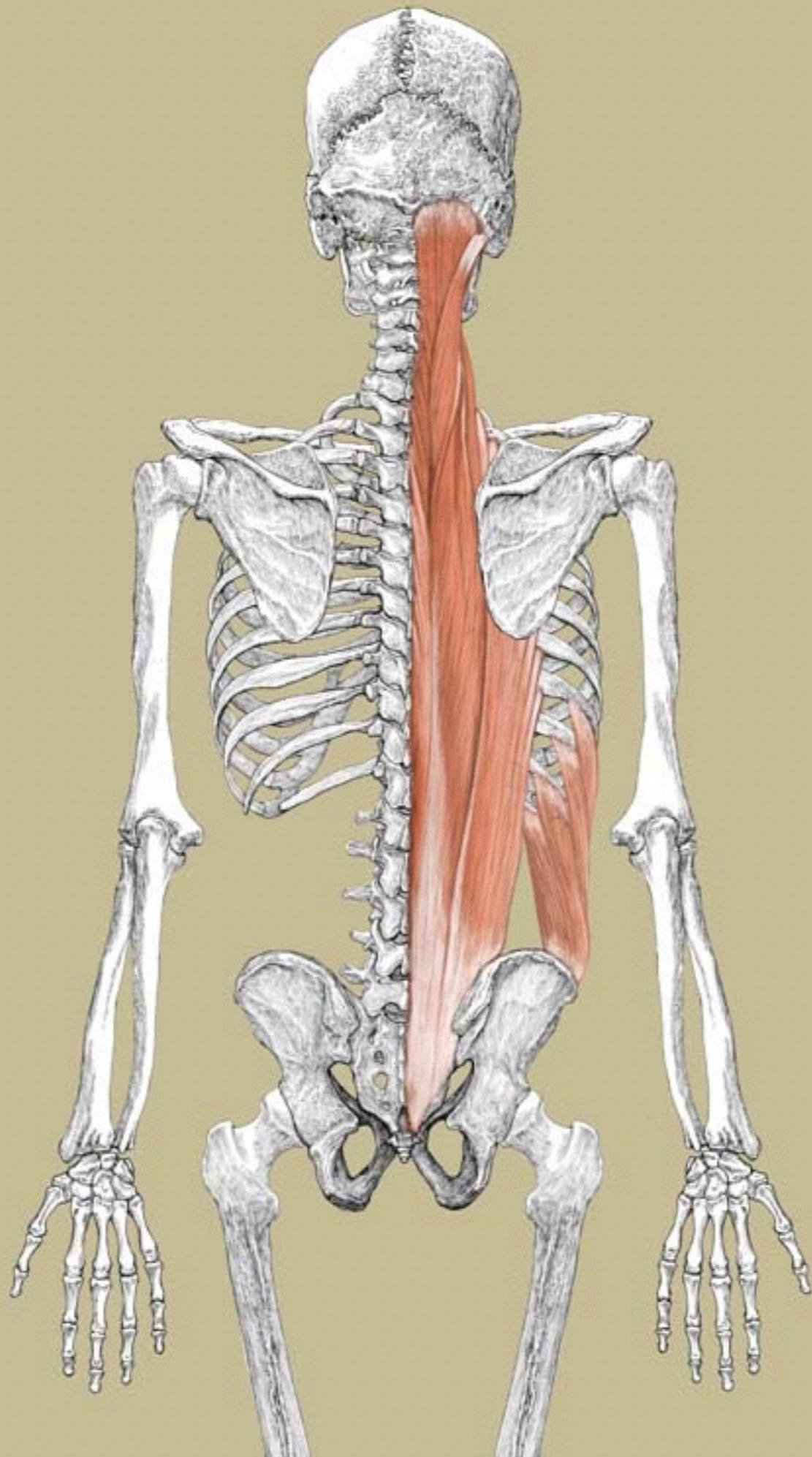

脊柱起立筋群



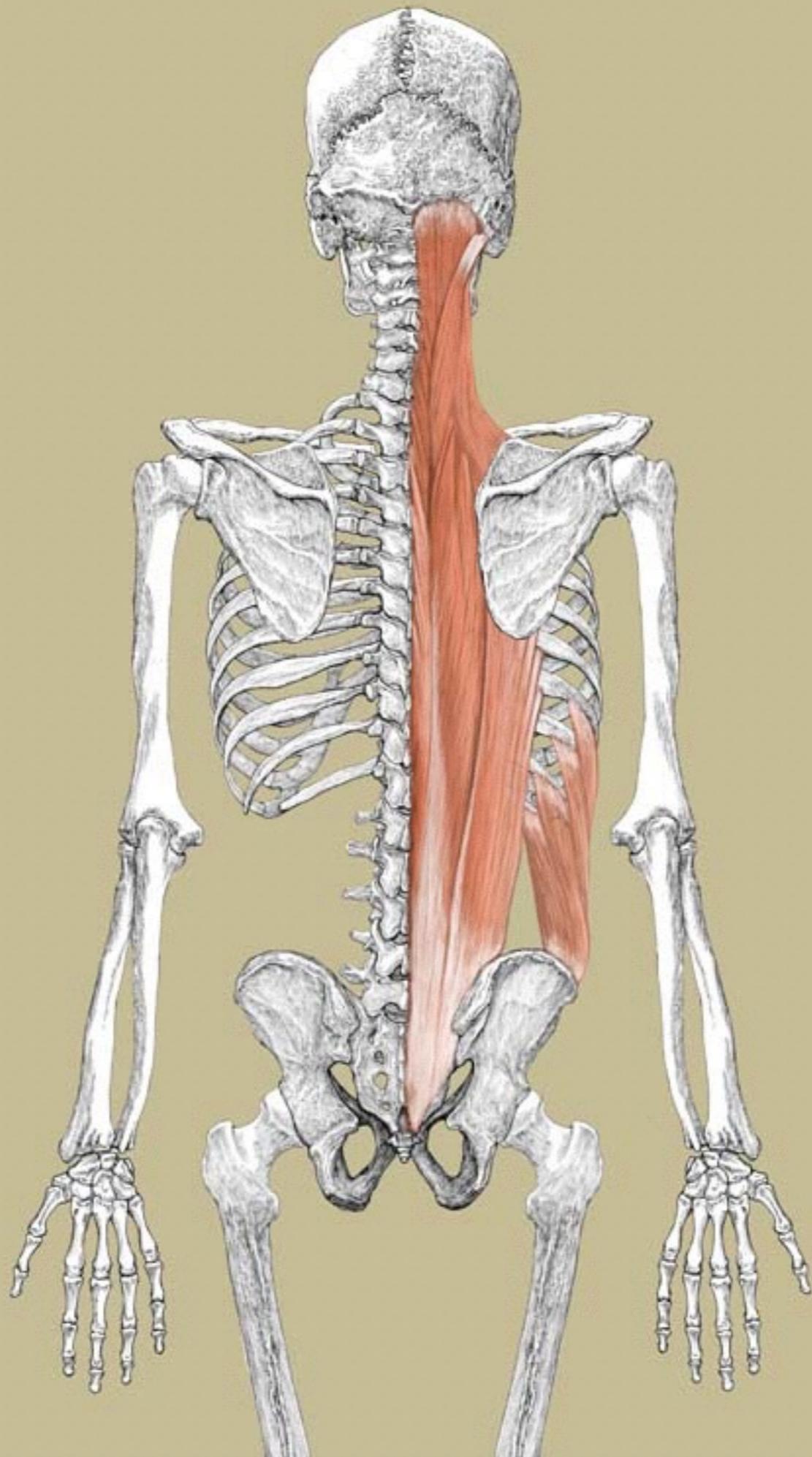

肩甲拳筋



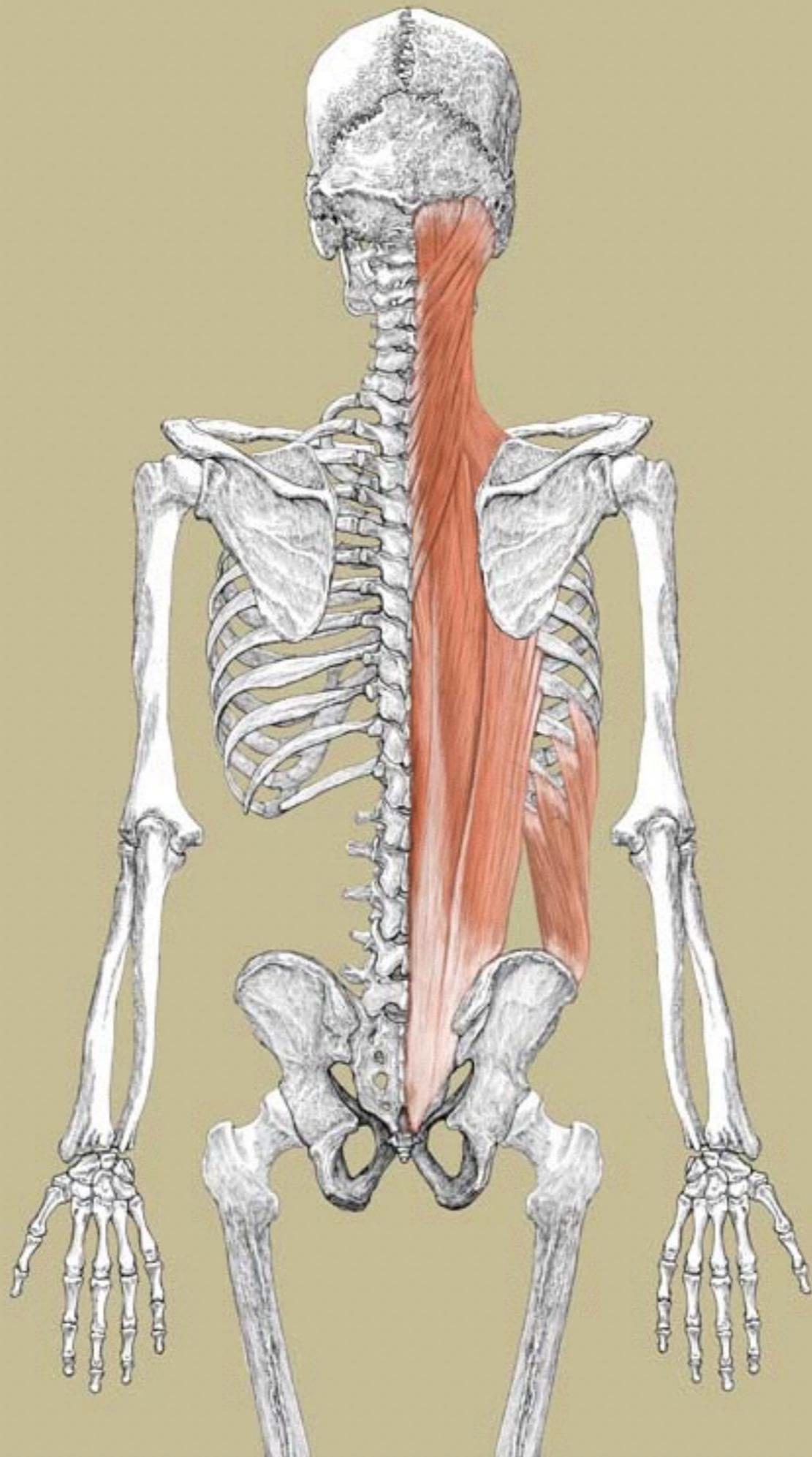

脊柱起立筋群



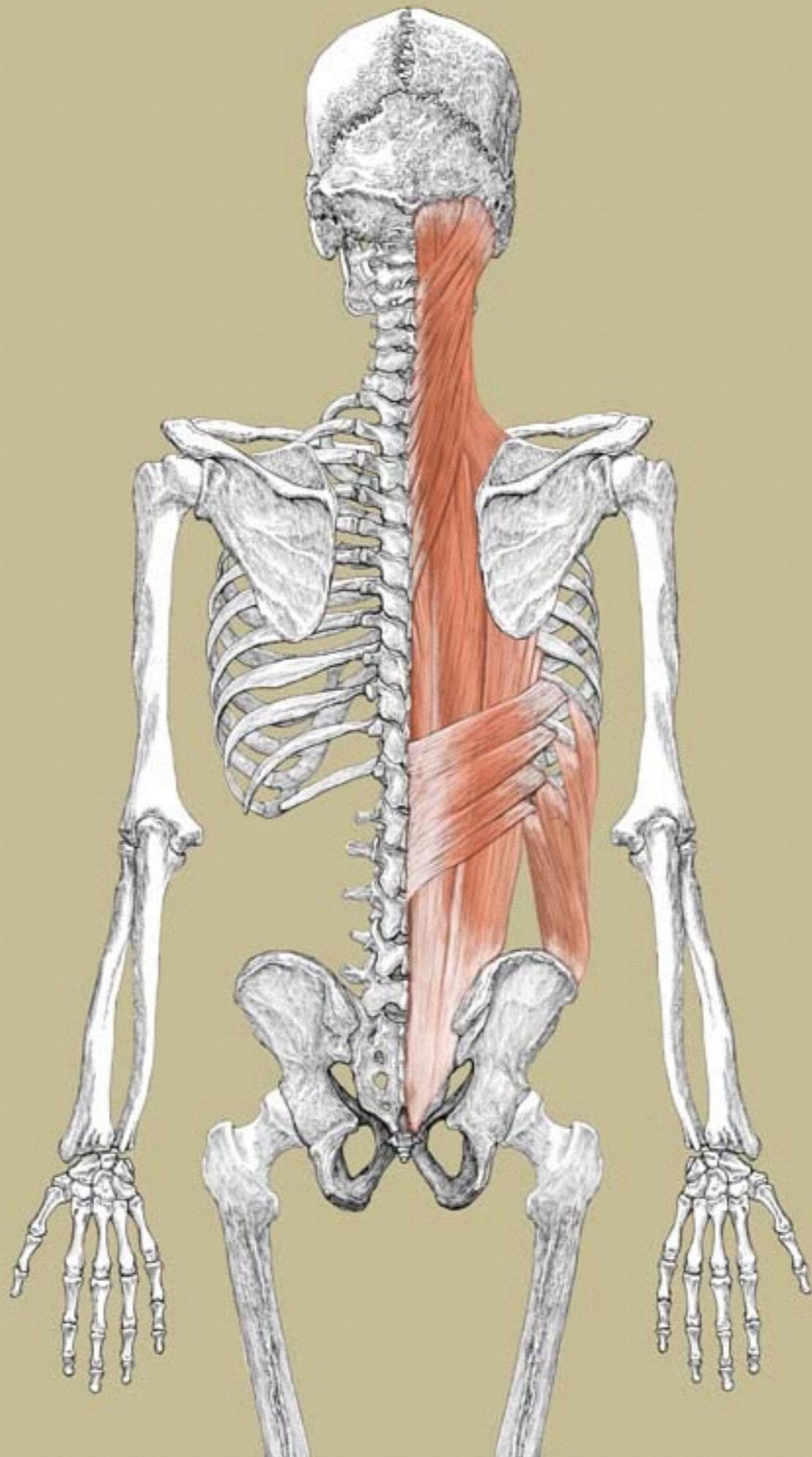

下後鋸筋



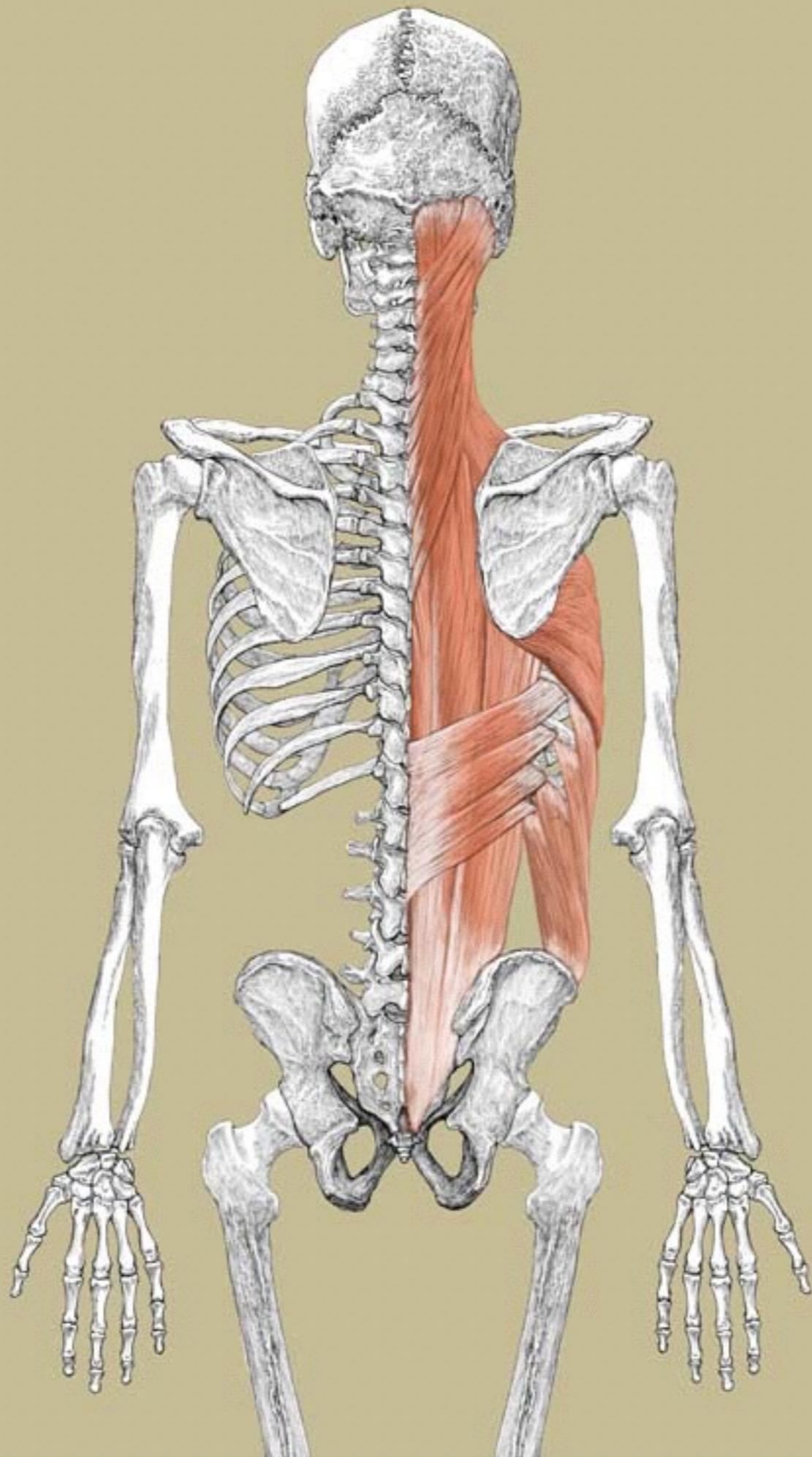

前鋸筋



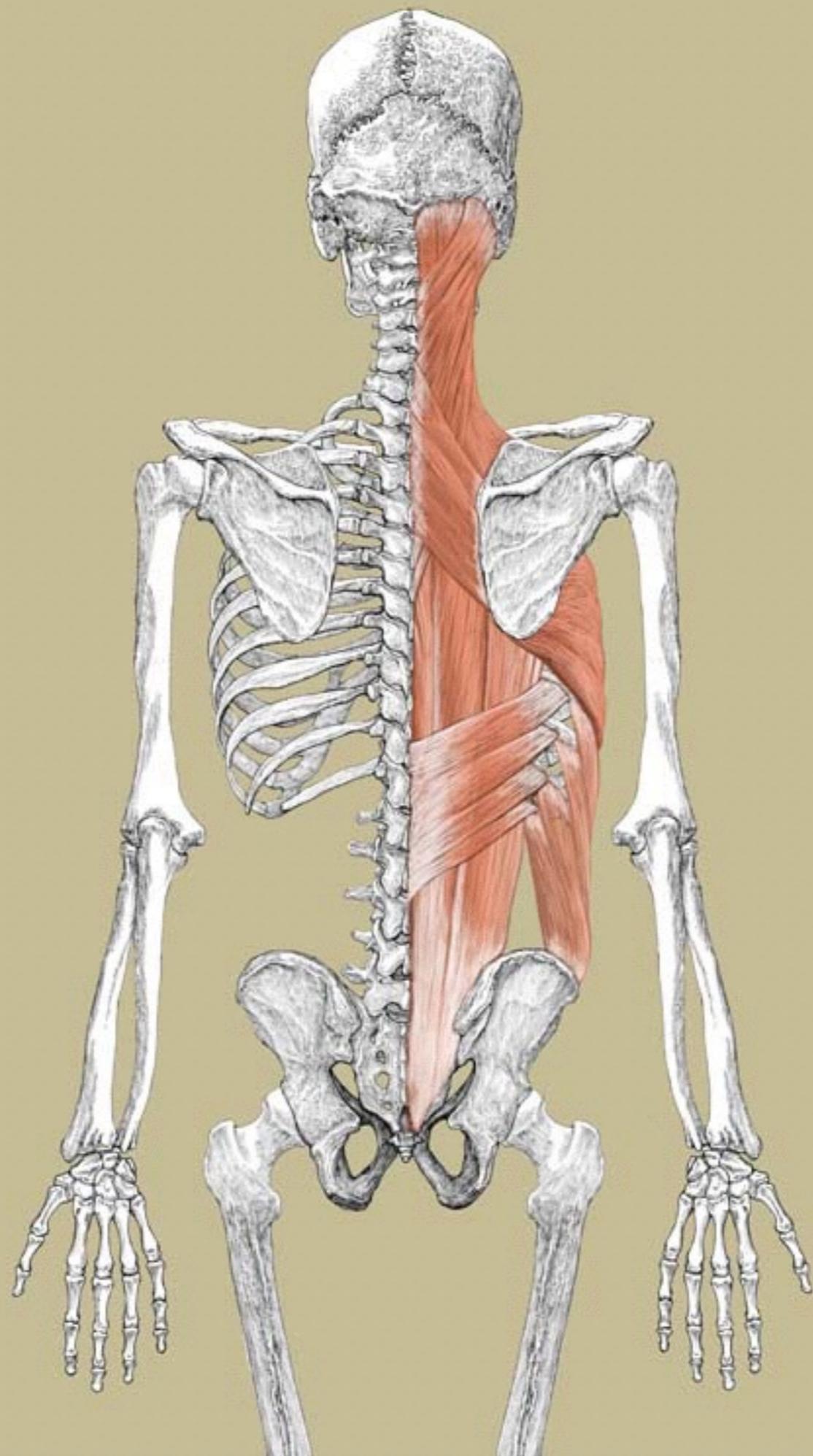

菱形筋



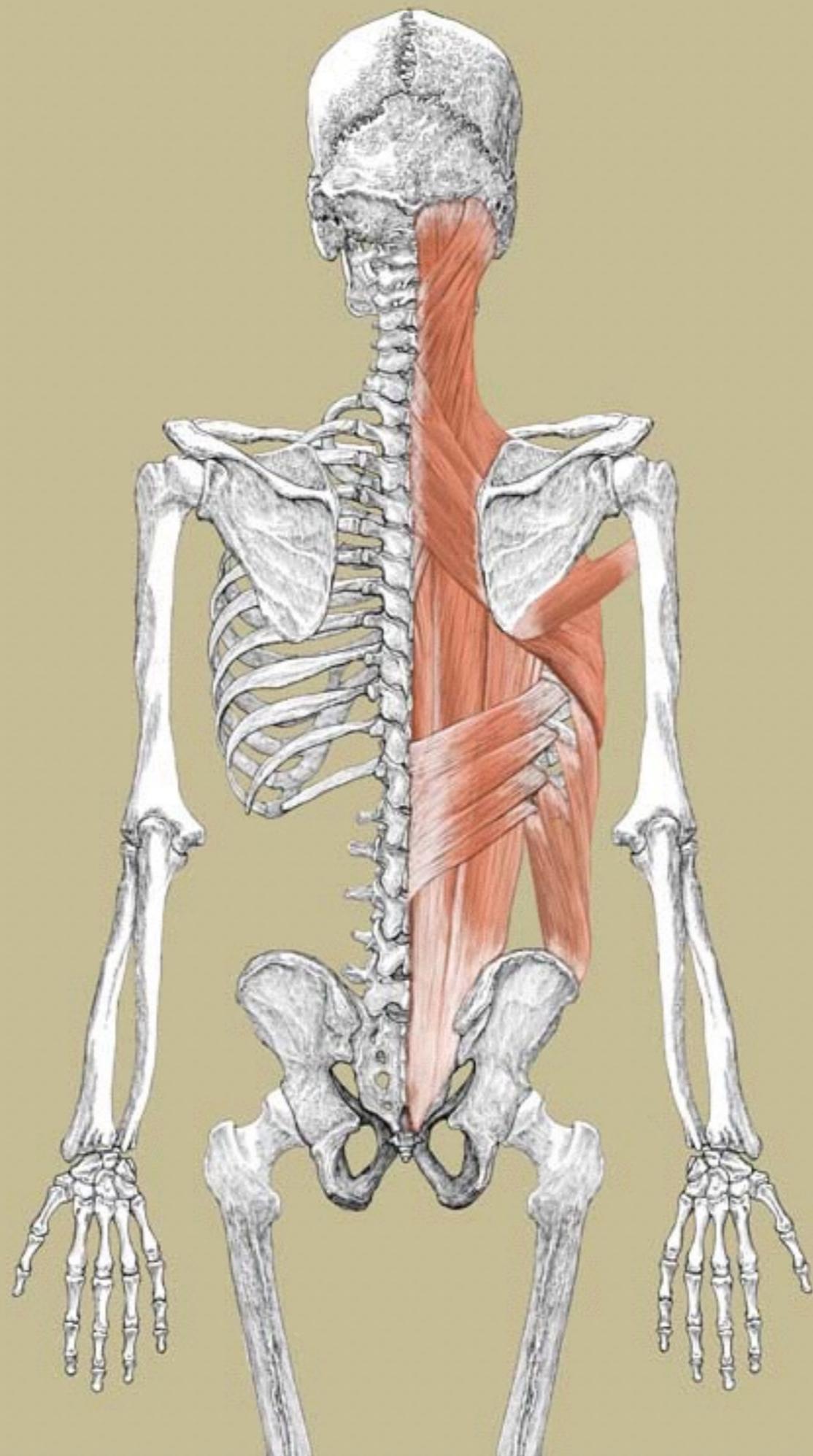

大円筋



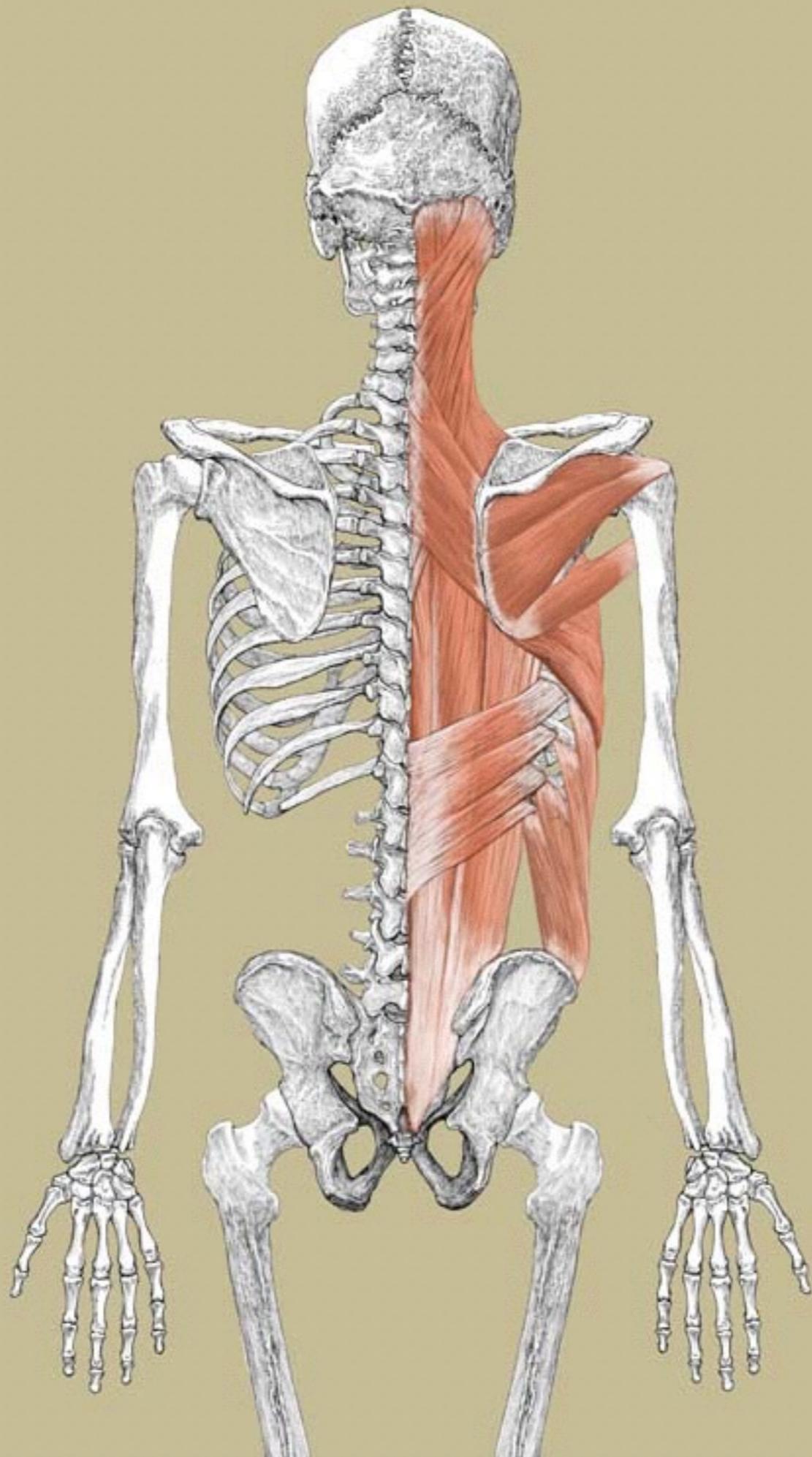

棘下筋

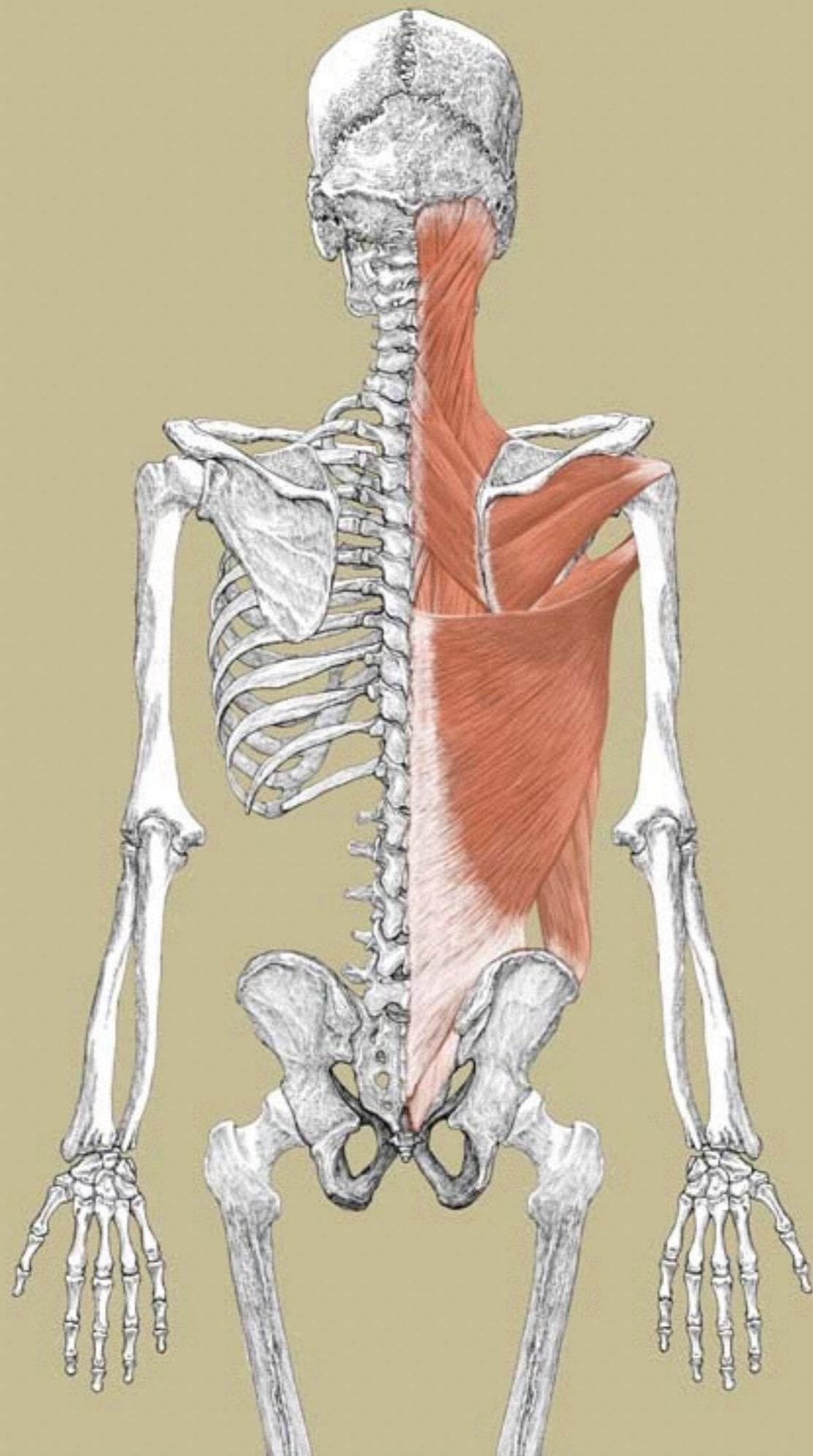

広背筋



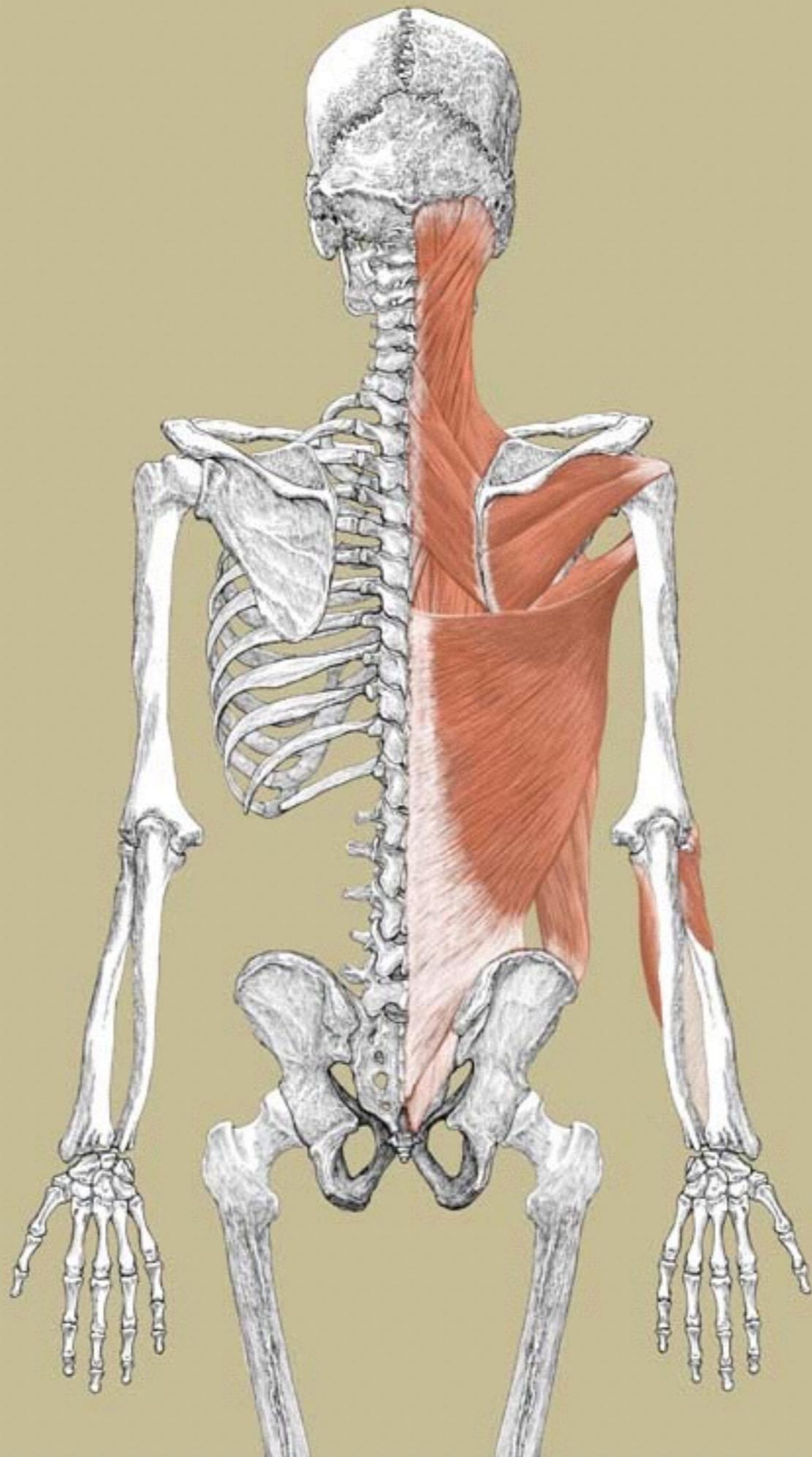

回外筋

深指屈筋



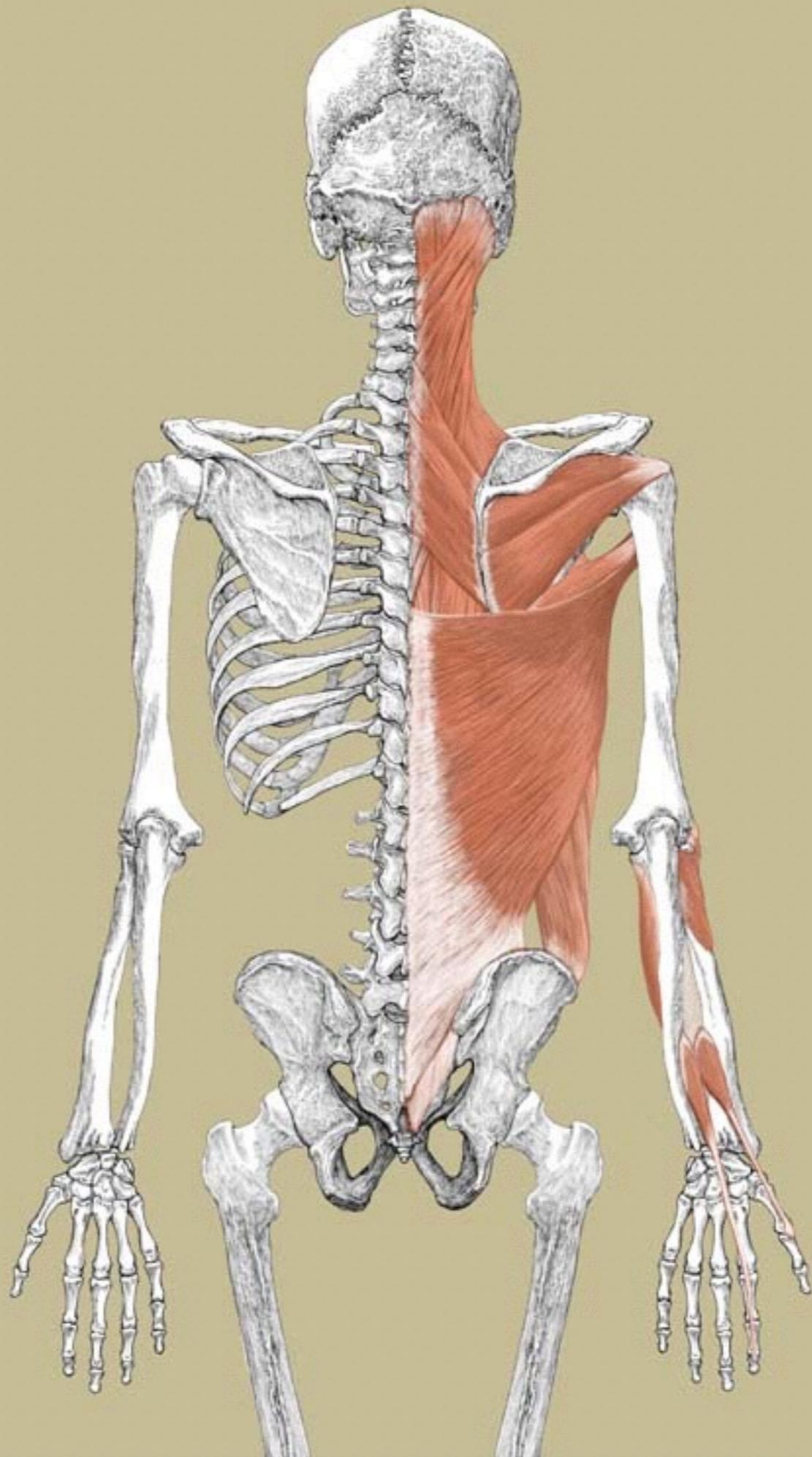

短母指伸筋

示指伸筋



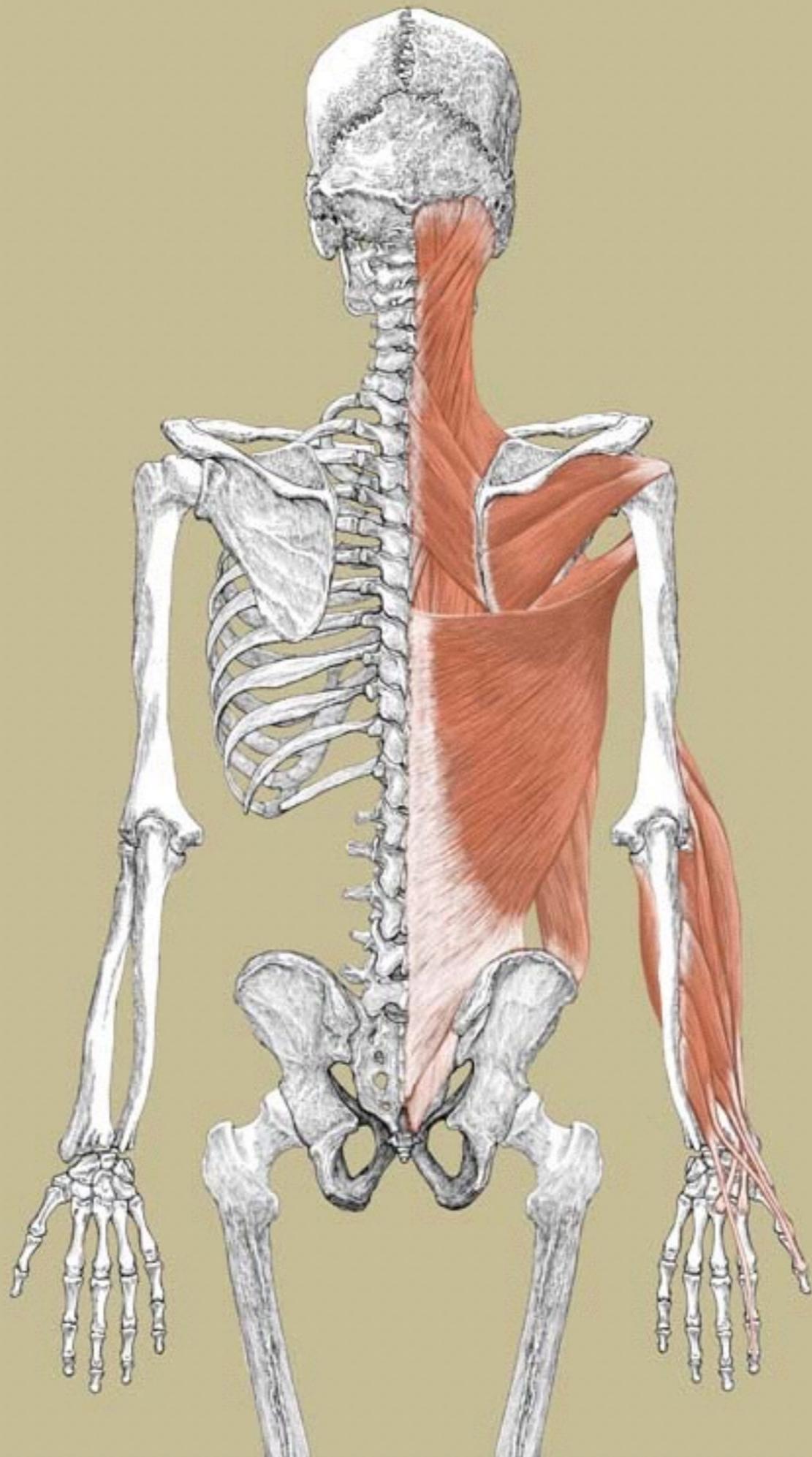

腕橈骨筋

長橈側手根伸筋

短橈側手根伸筋

長母指外轉筋

長母指伸筋



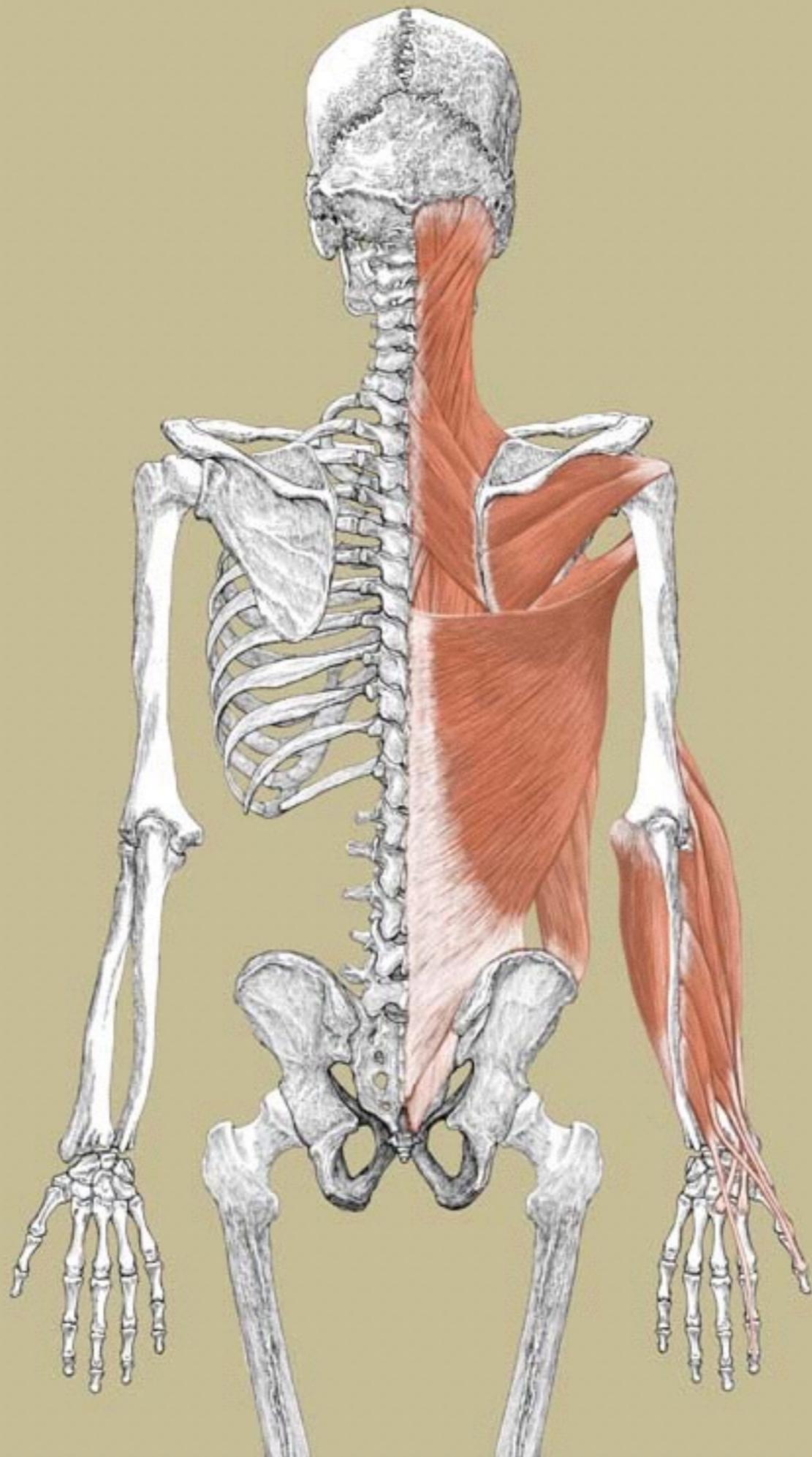

尺側手根屈筋



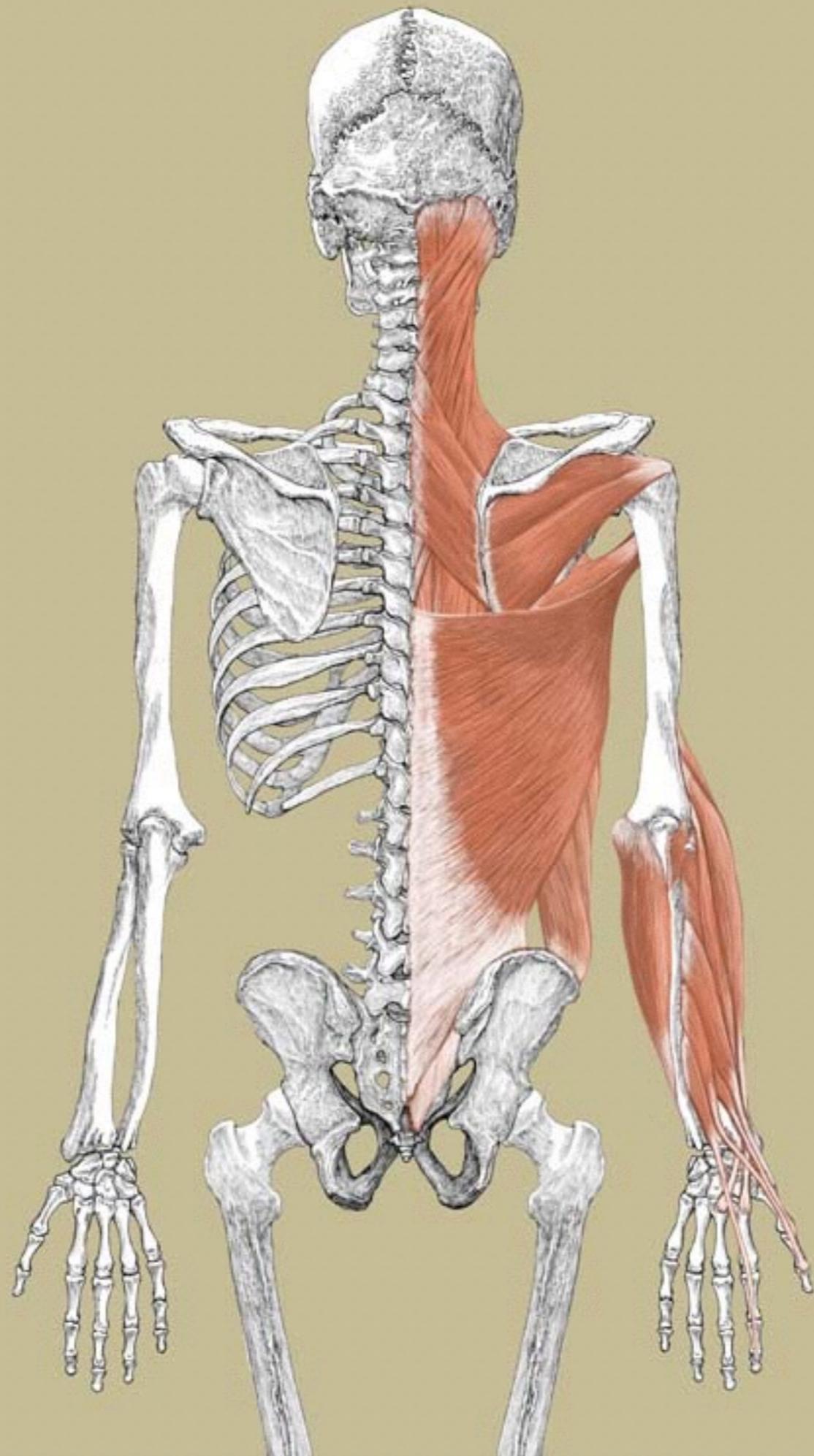

肘筋



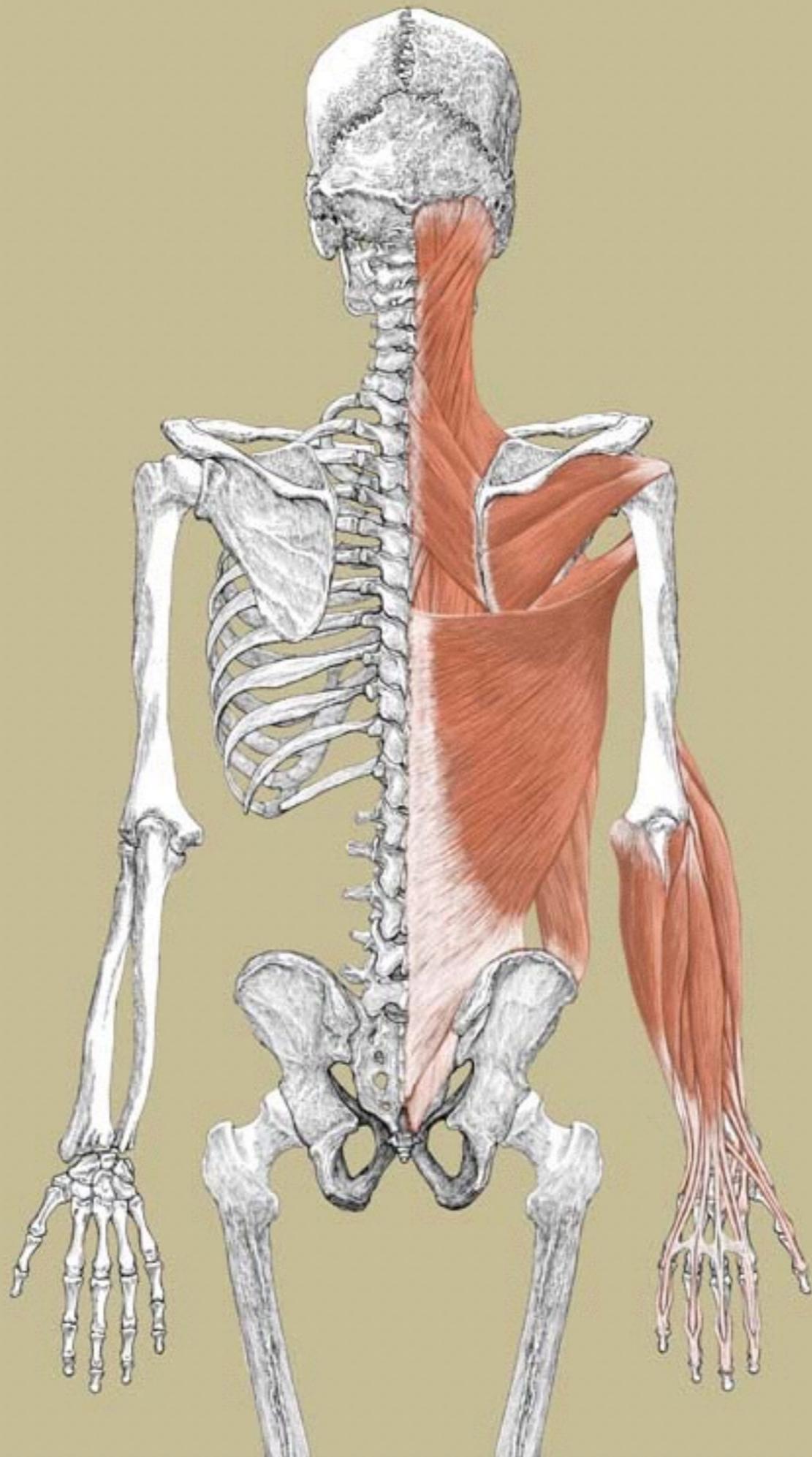

総指伸筋  
小指伸筋  
尺側手根伸筋



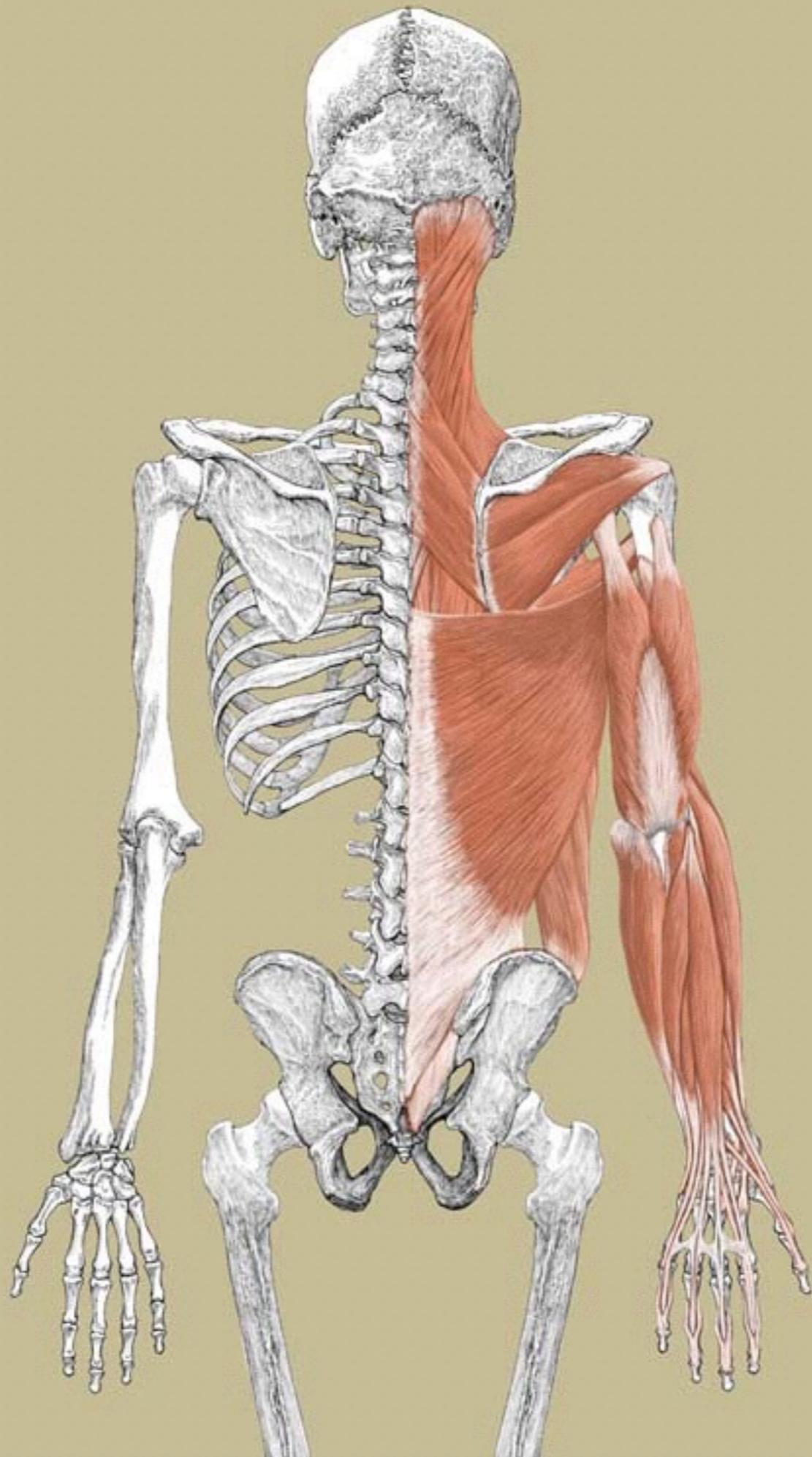

上腕三頭筋



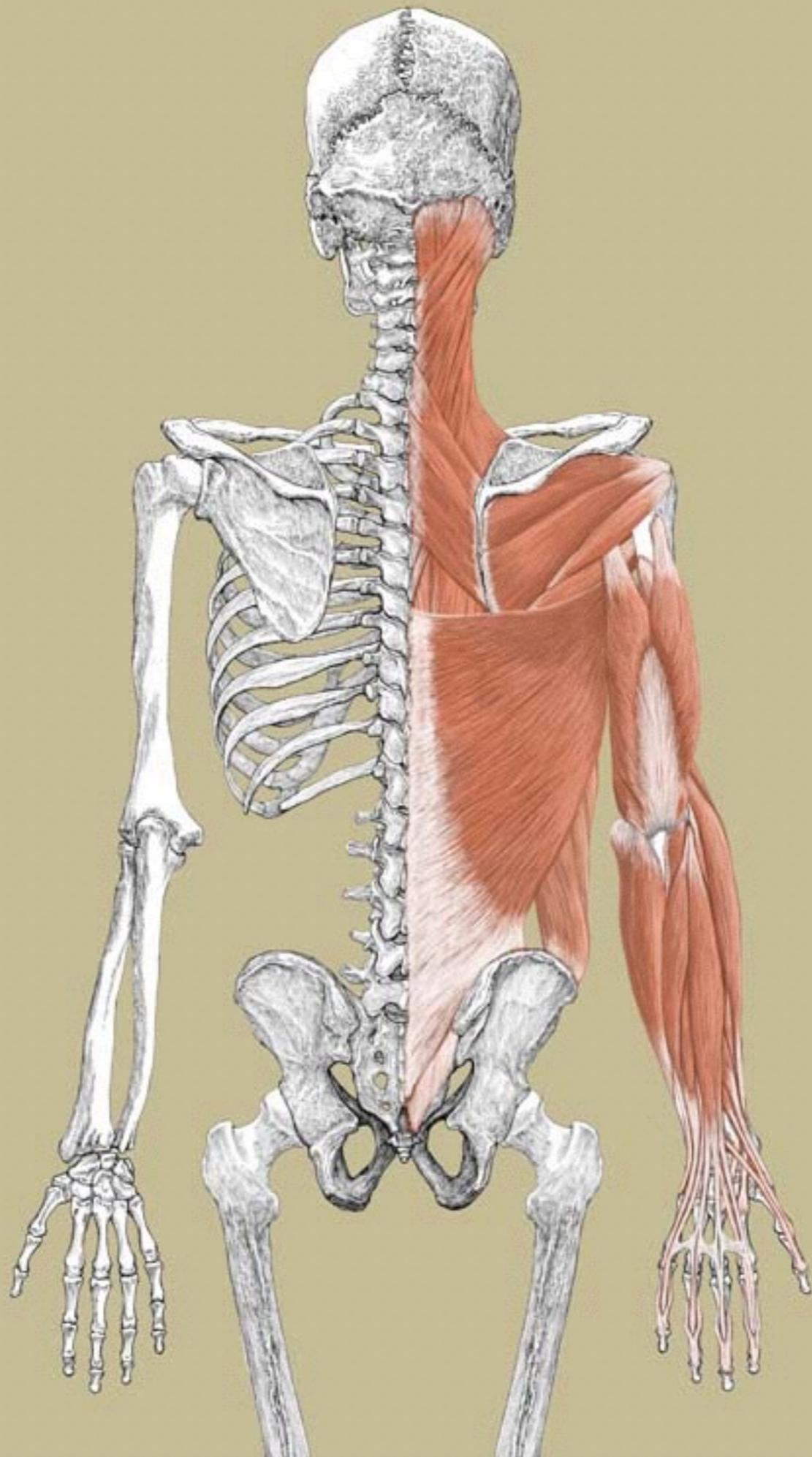

小円筋



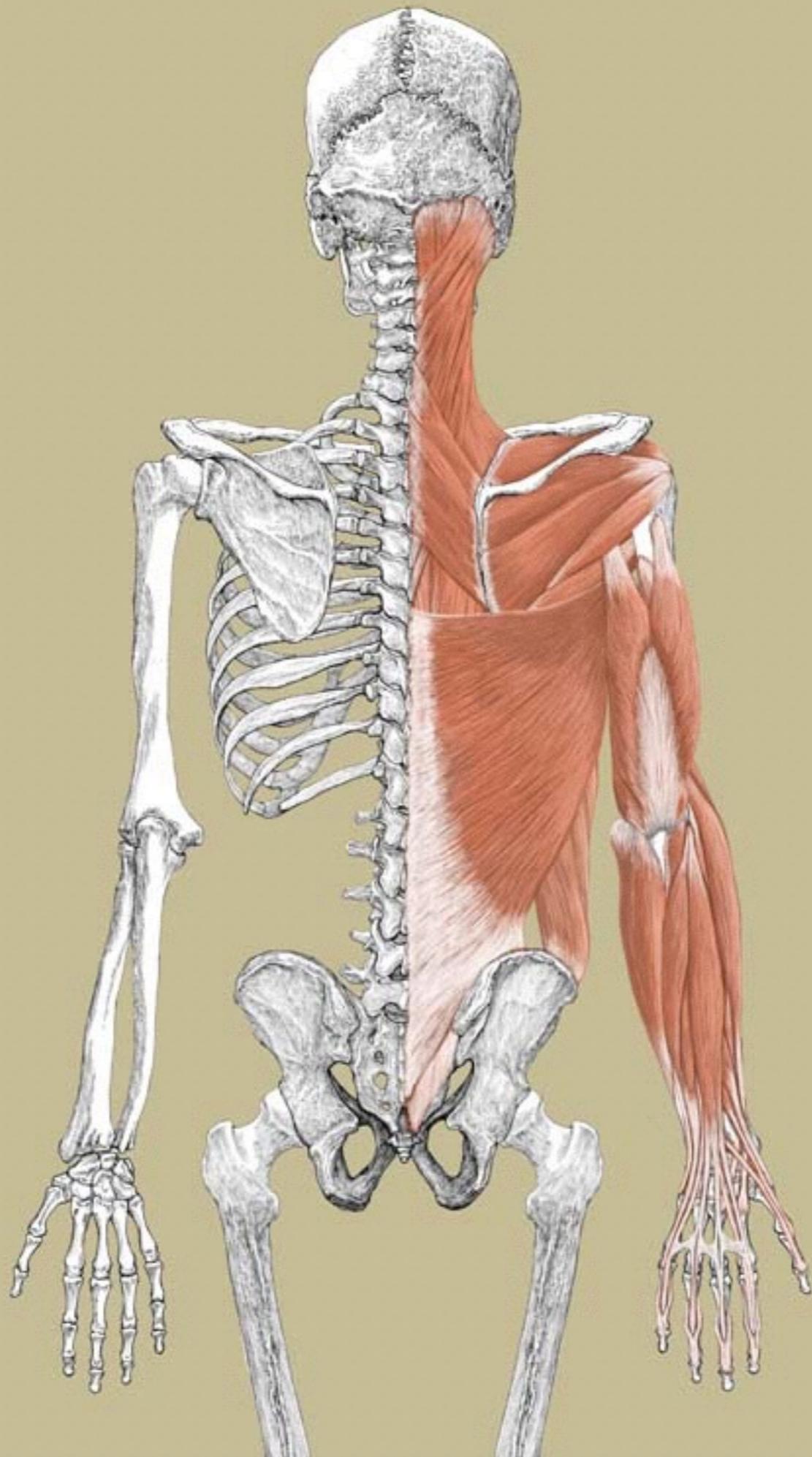

棘上筋



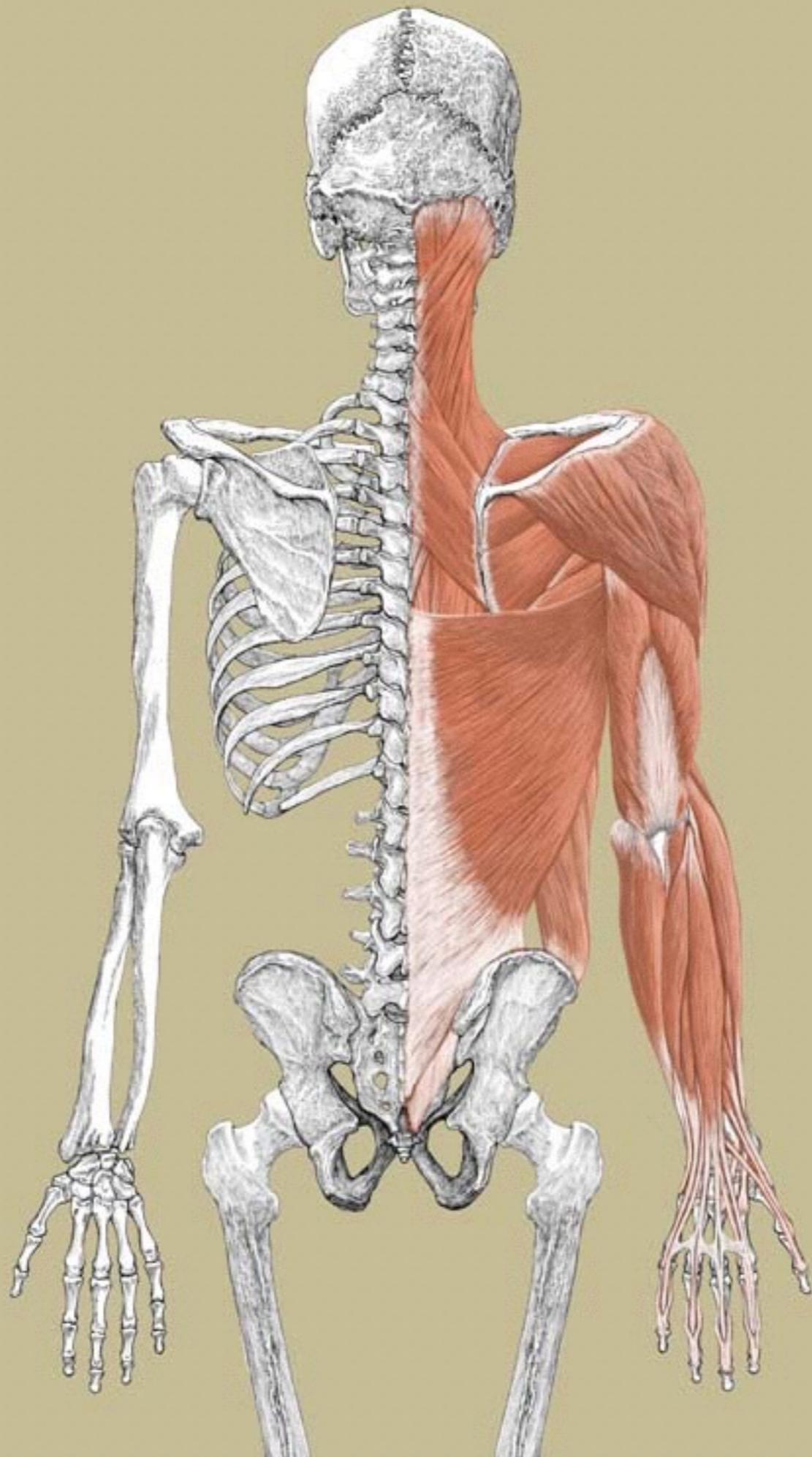

三角筋



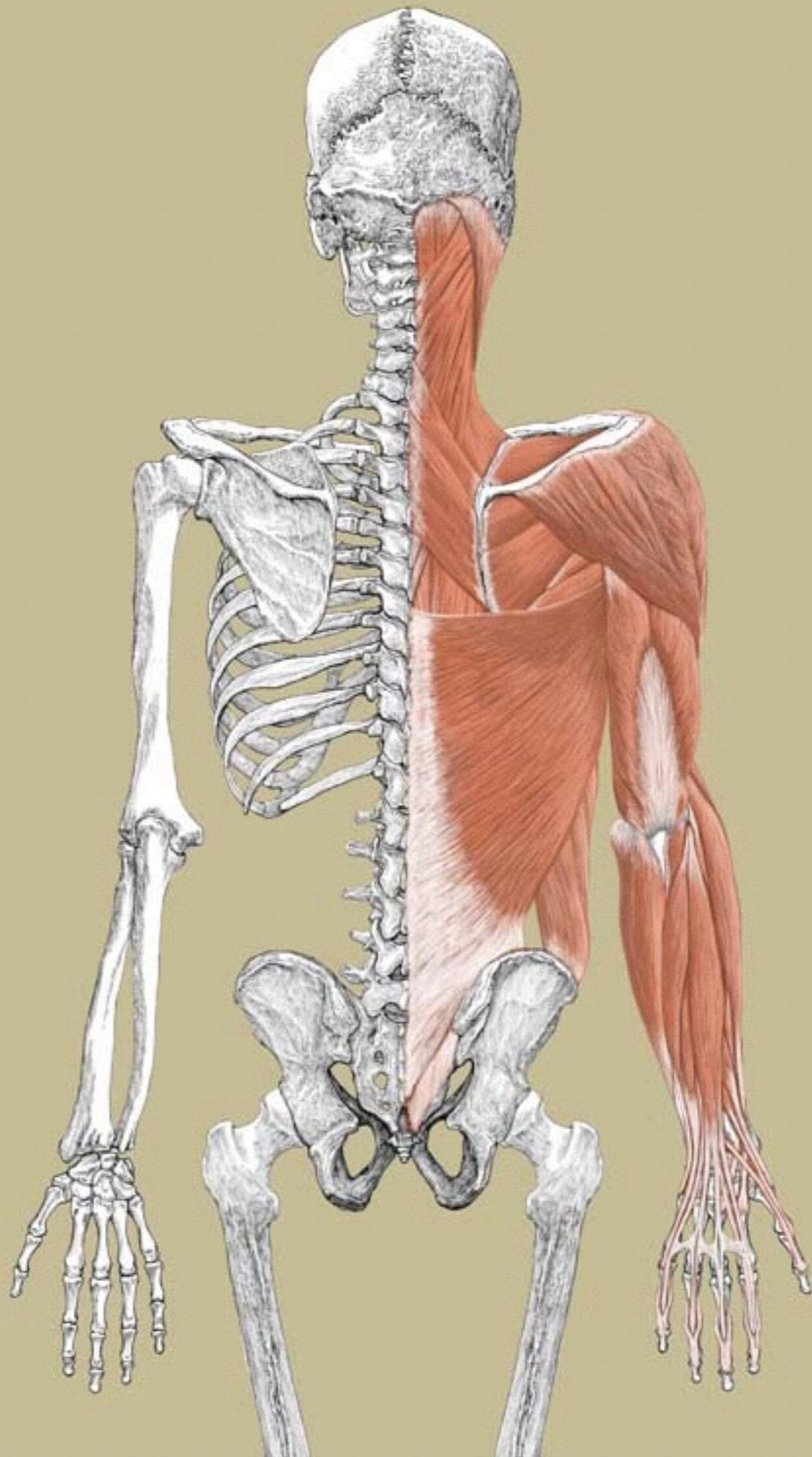

胸鎖乳突筋



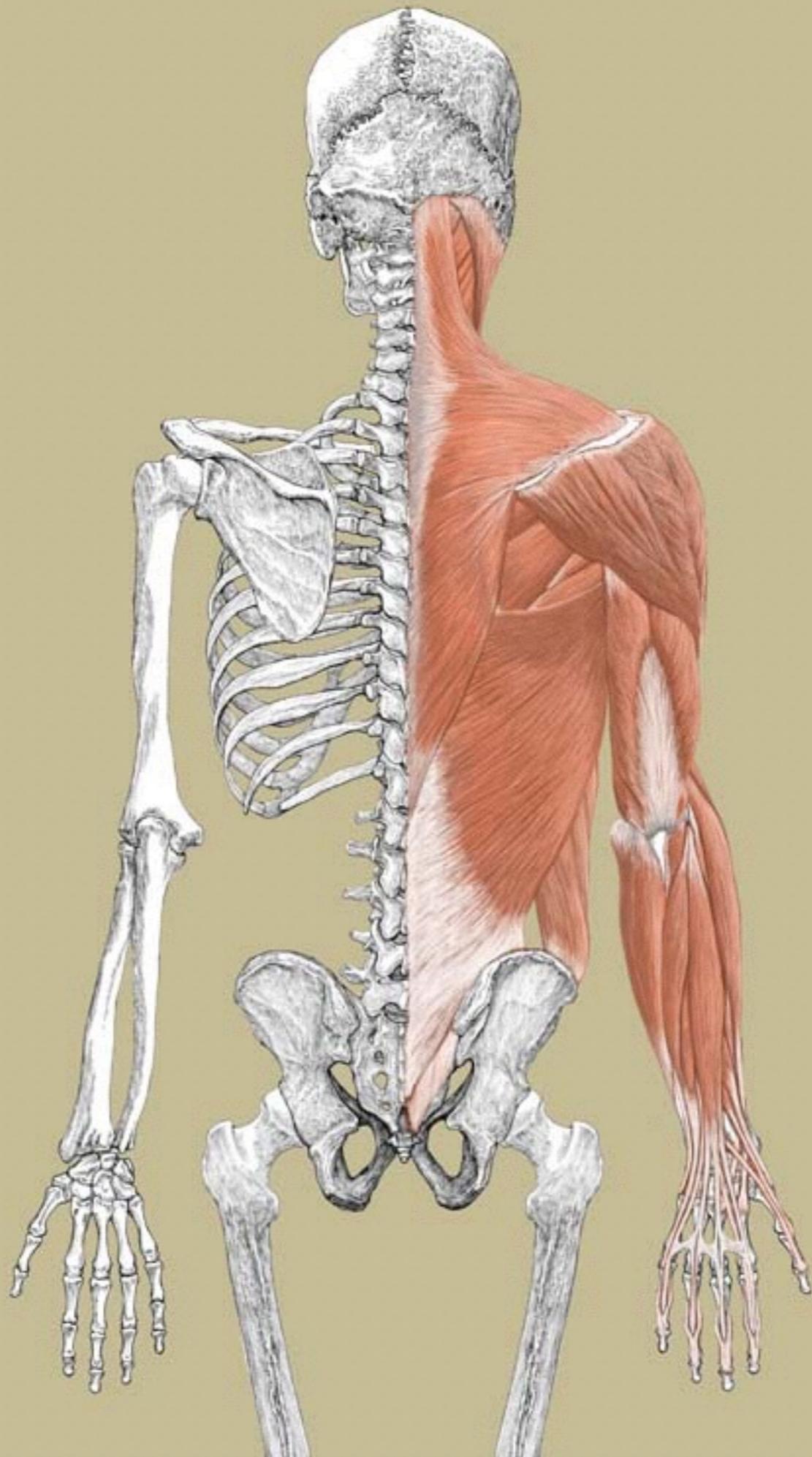

僧帽筋













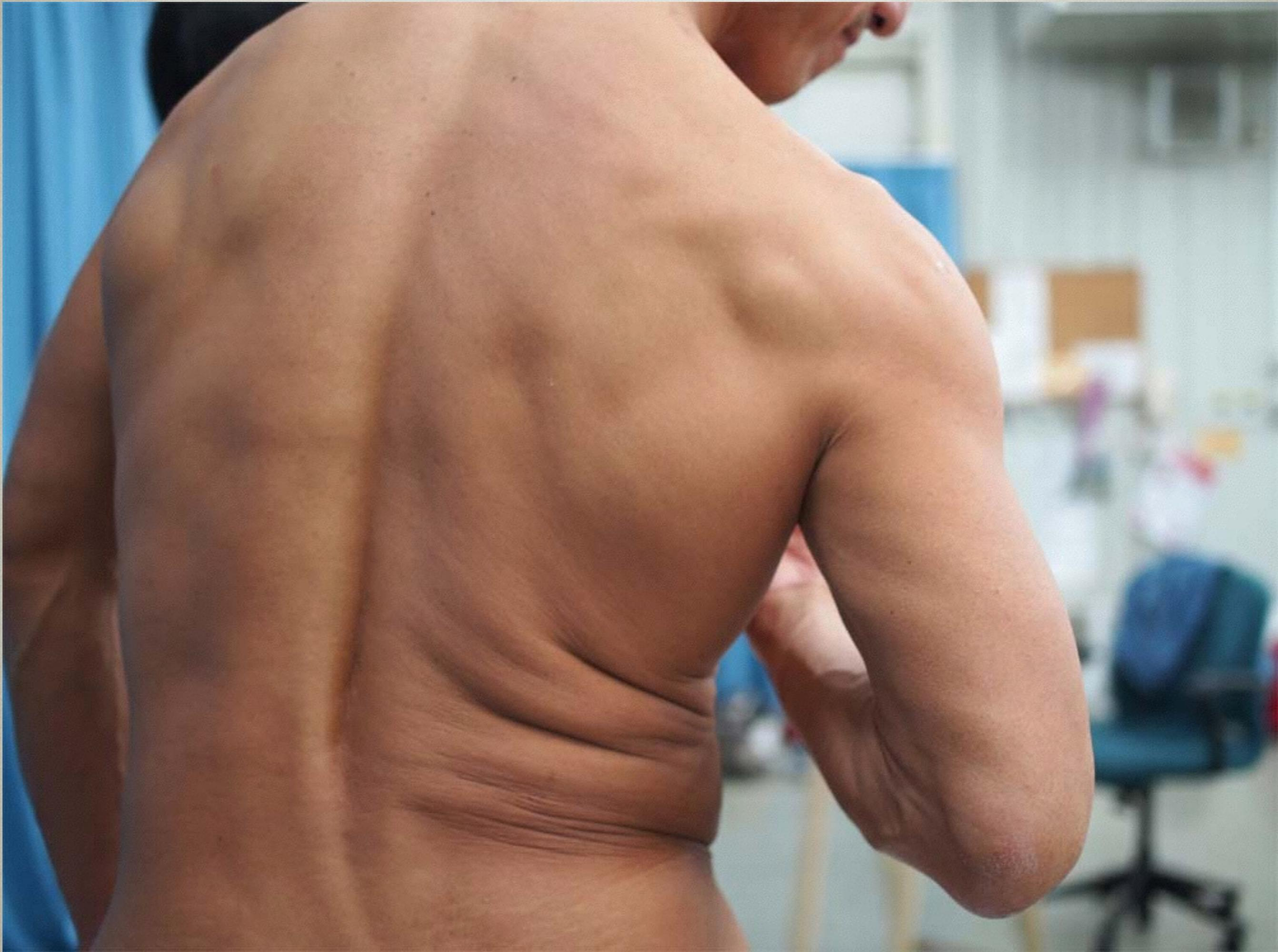

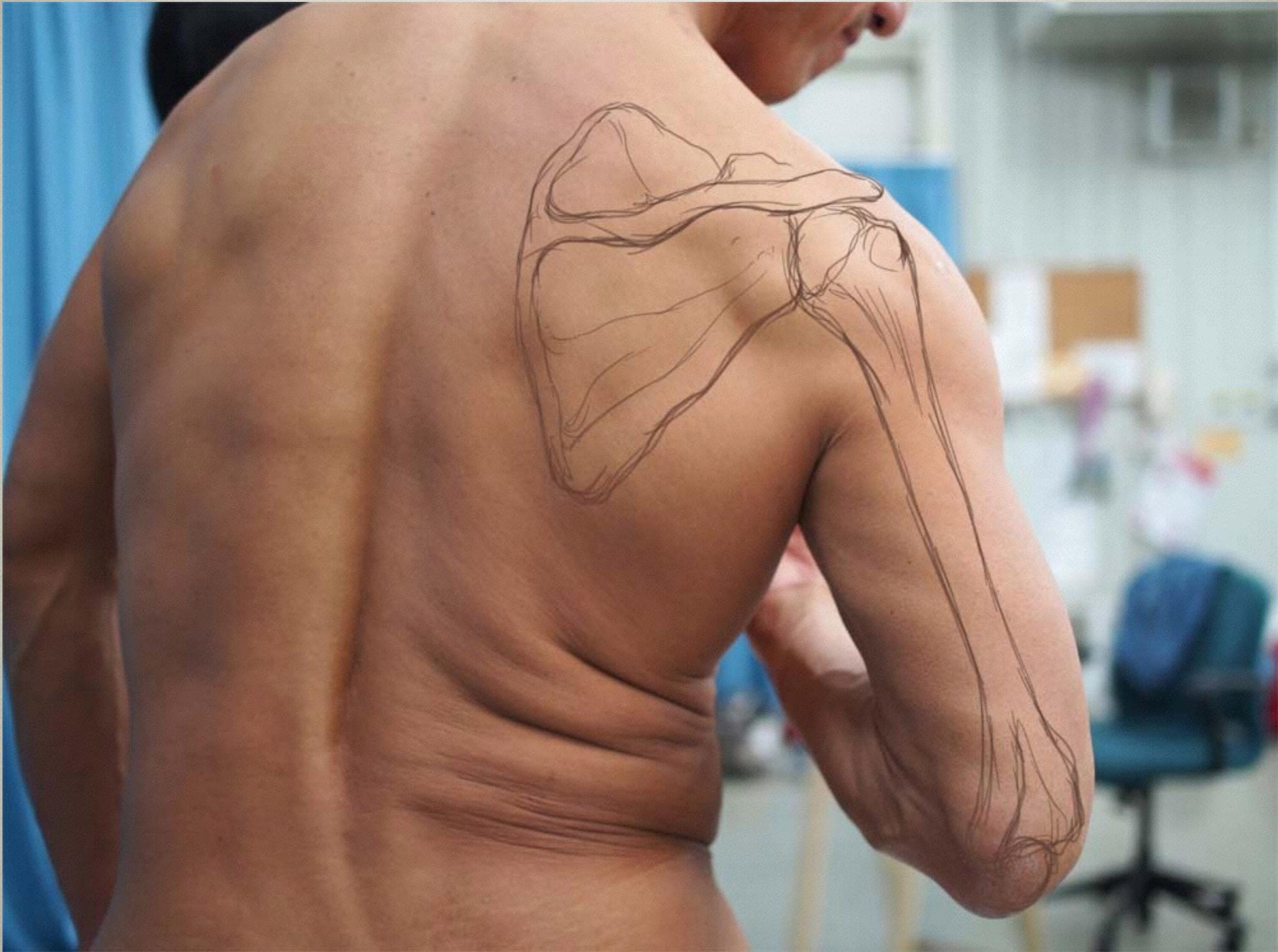

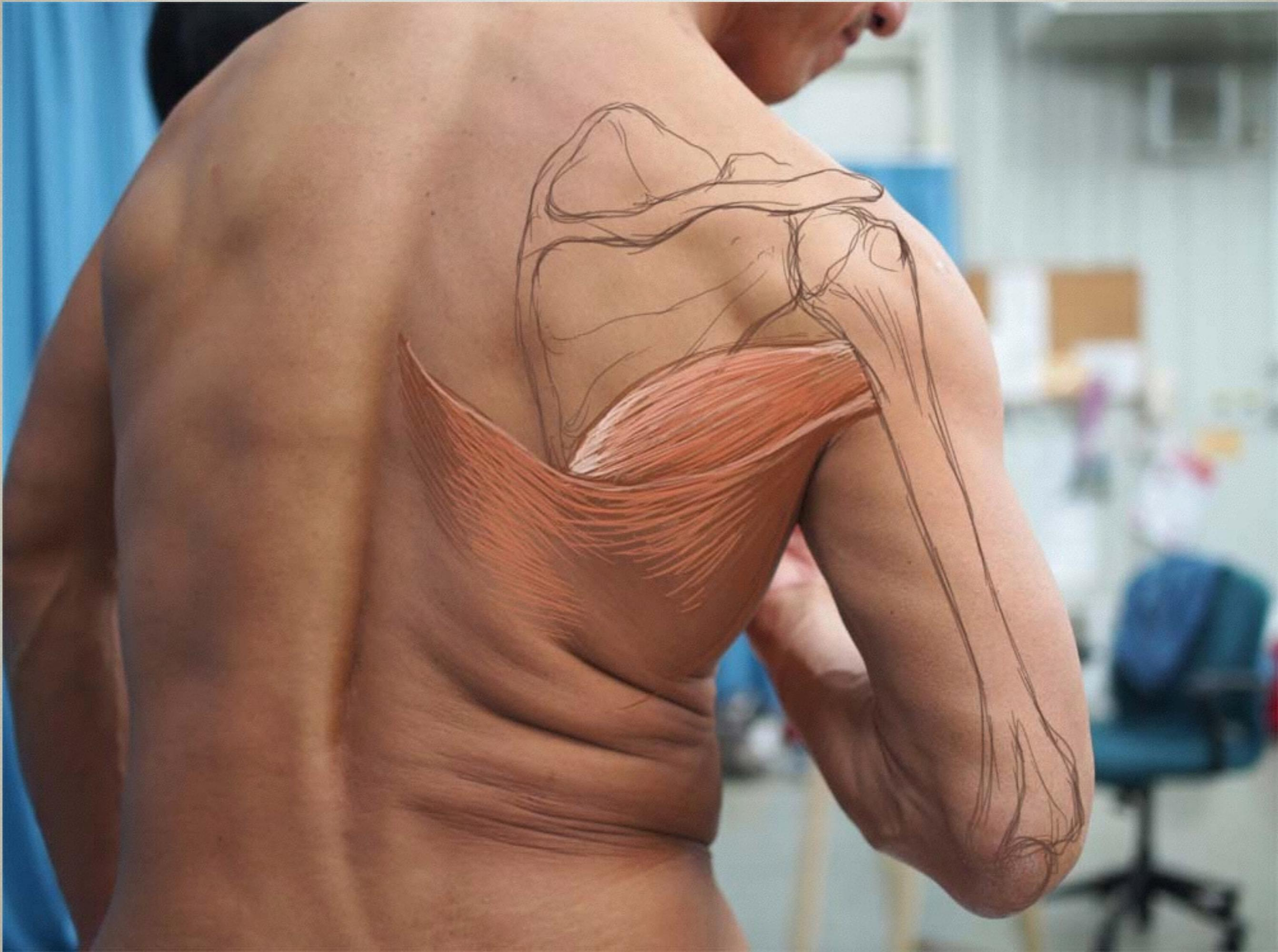

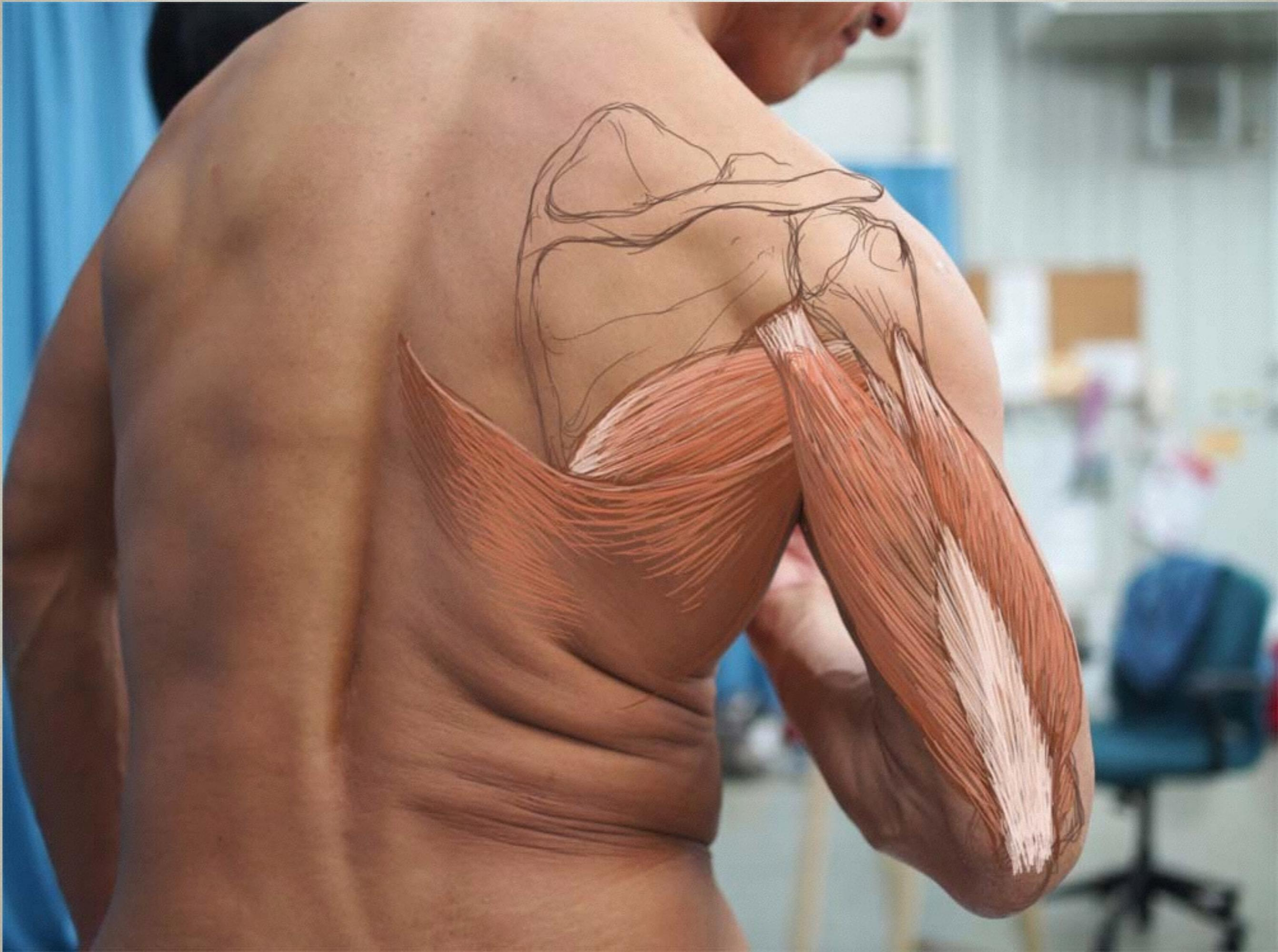

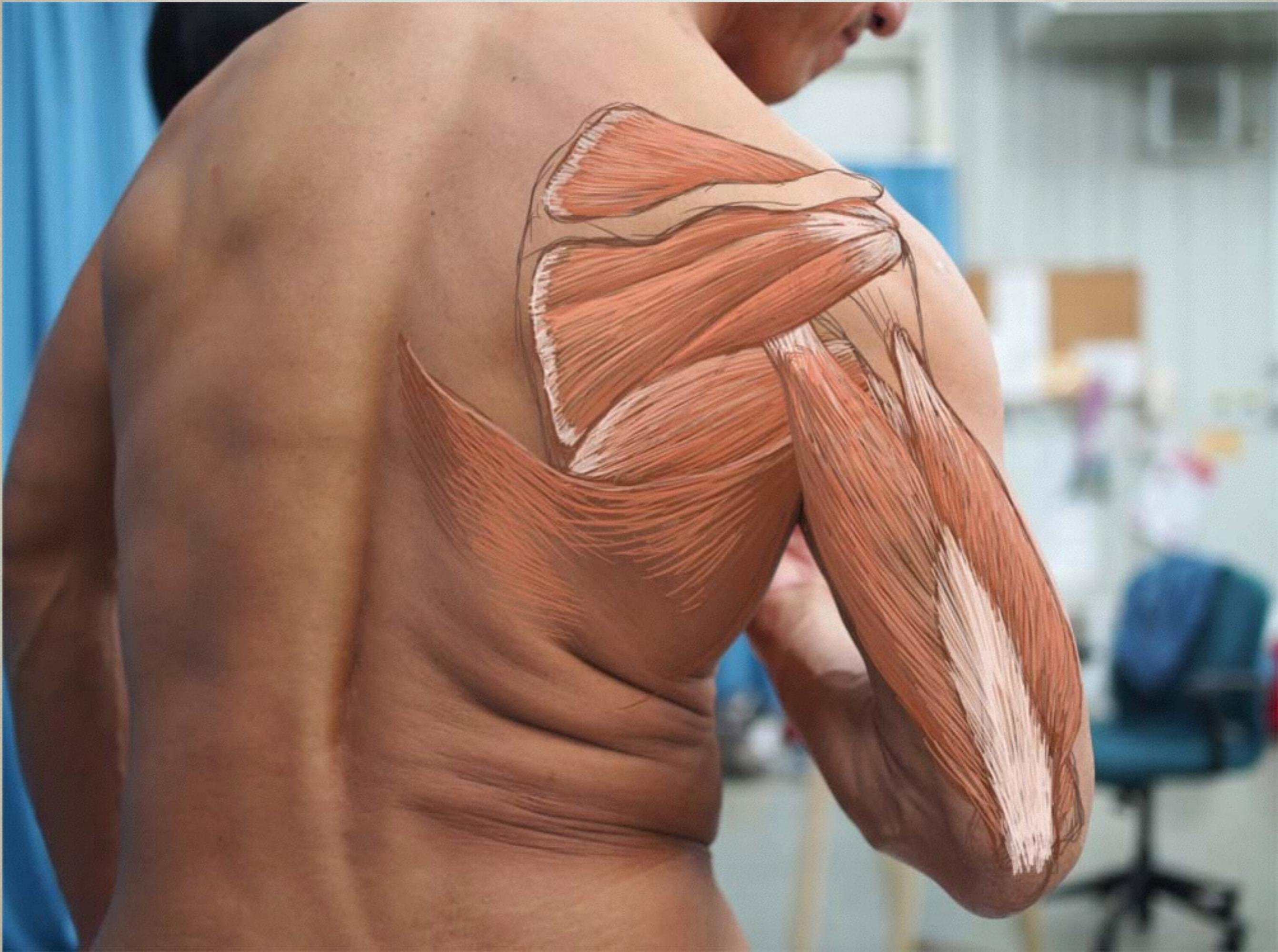

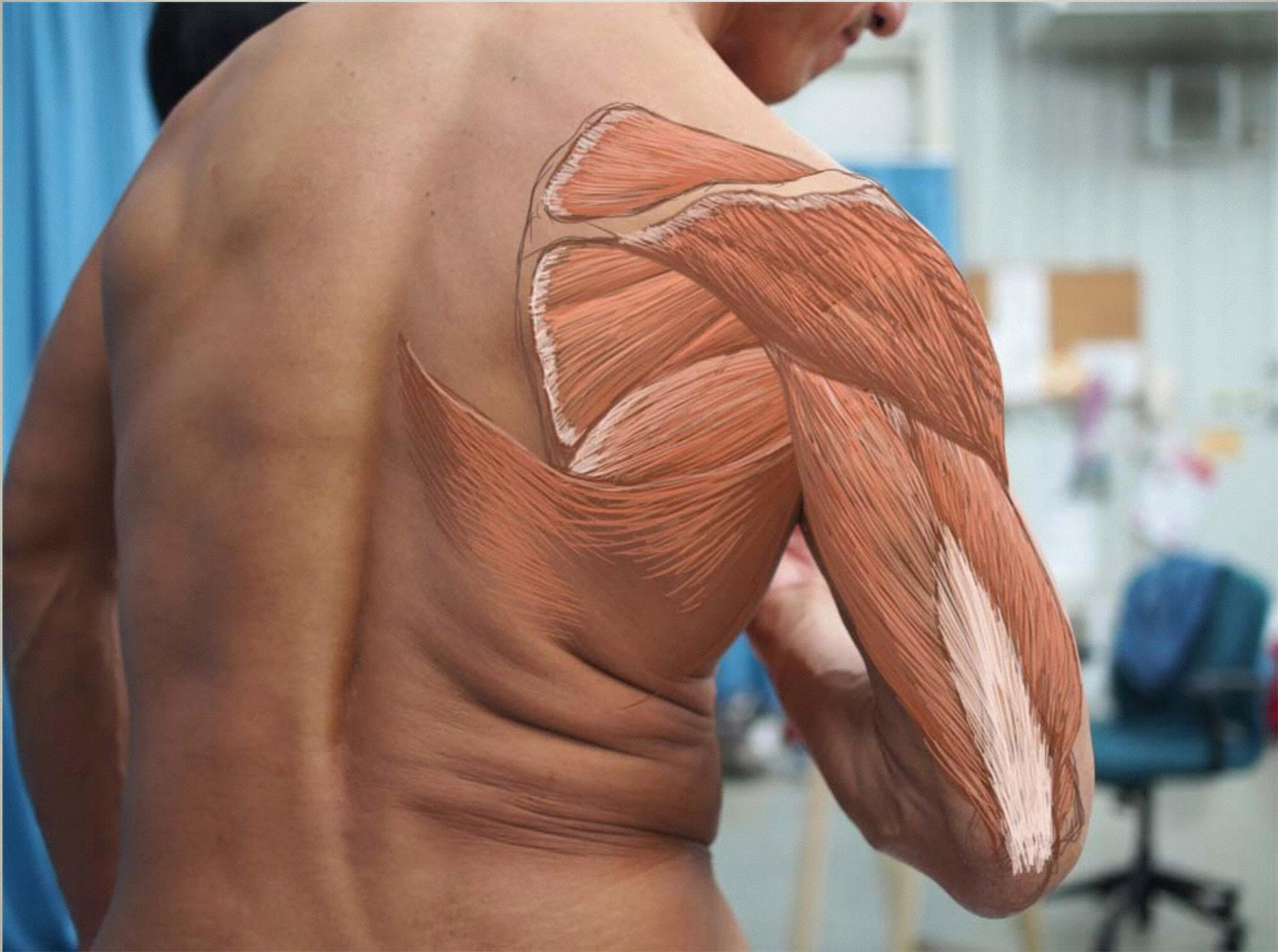

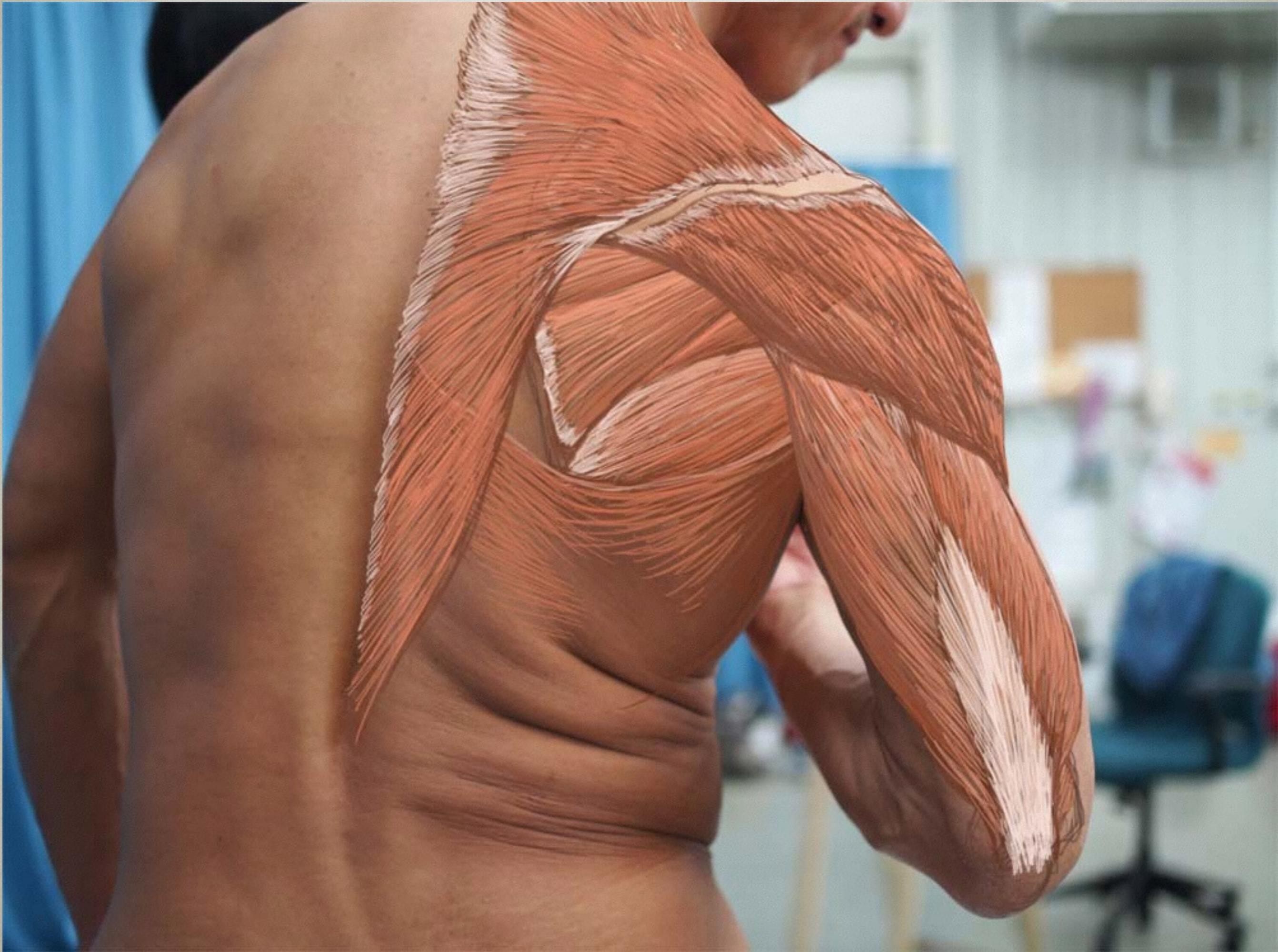

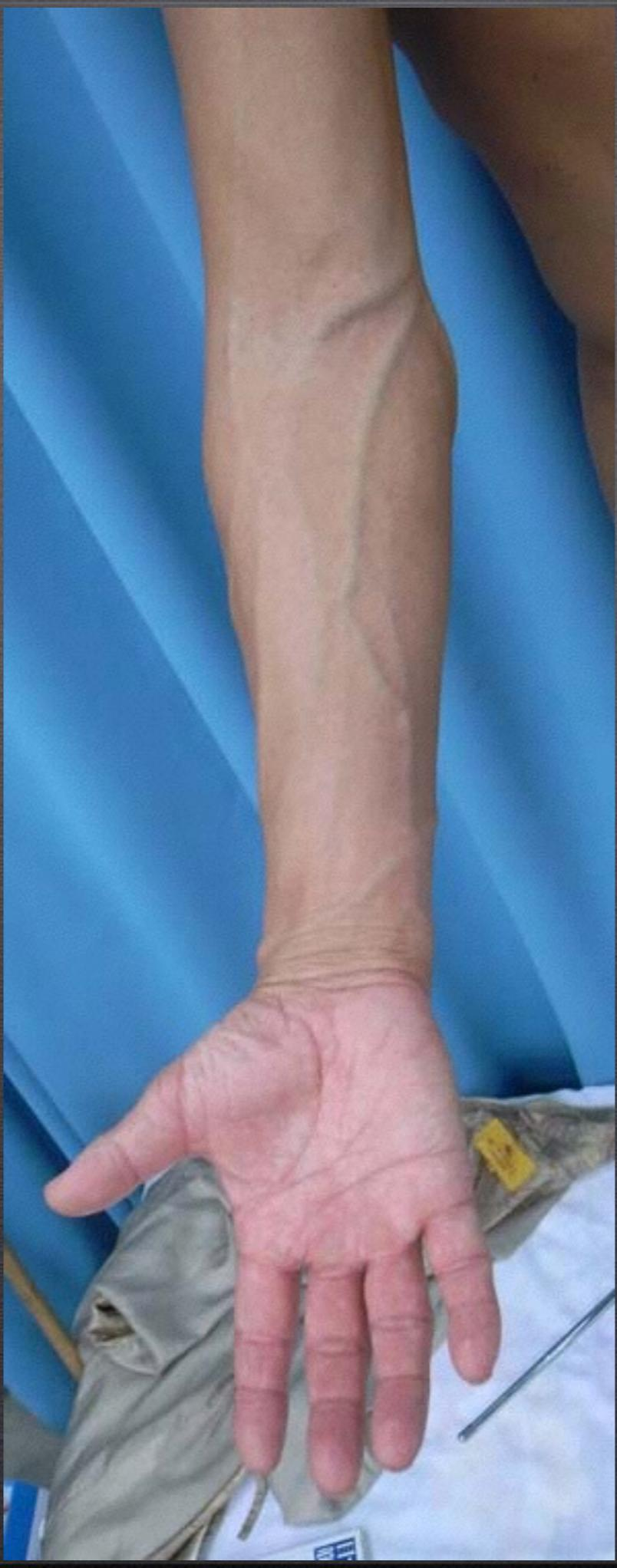

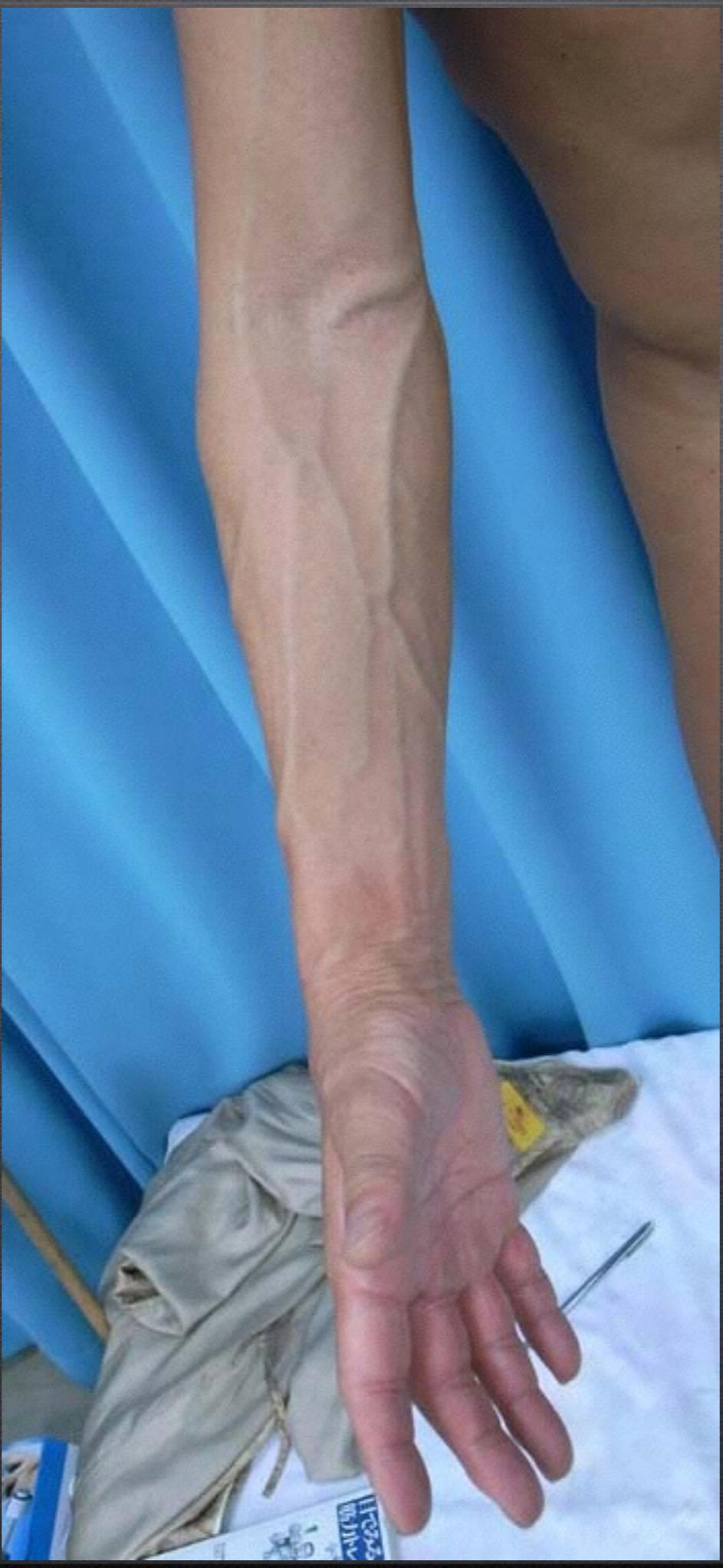

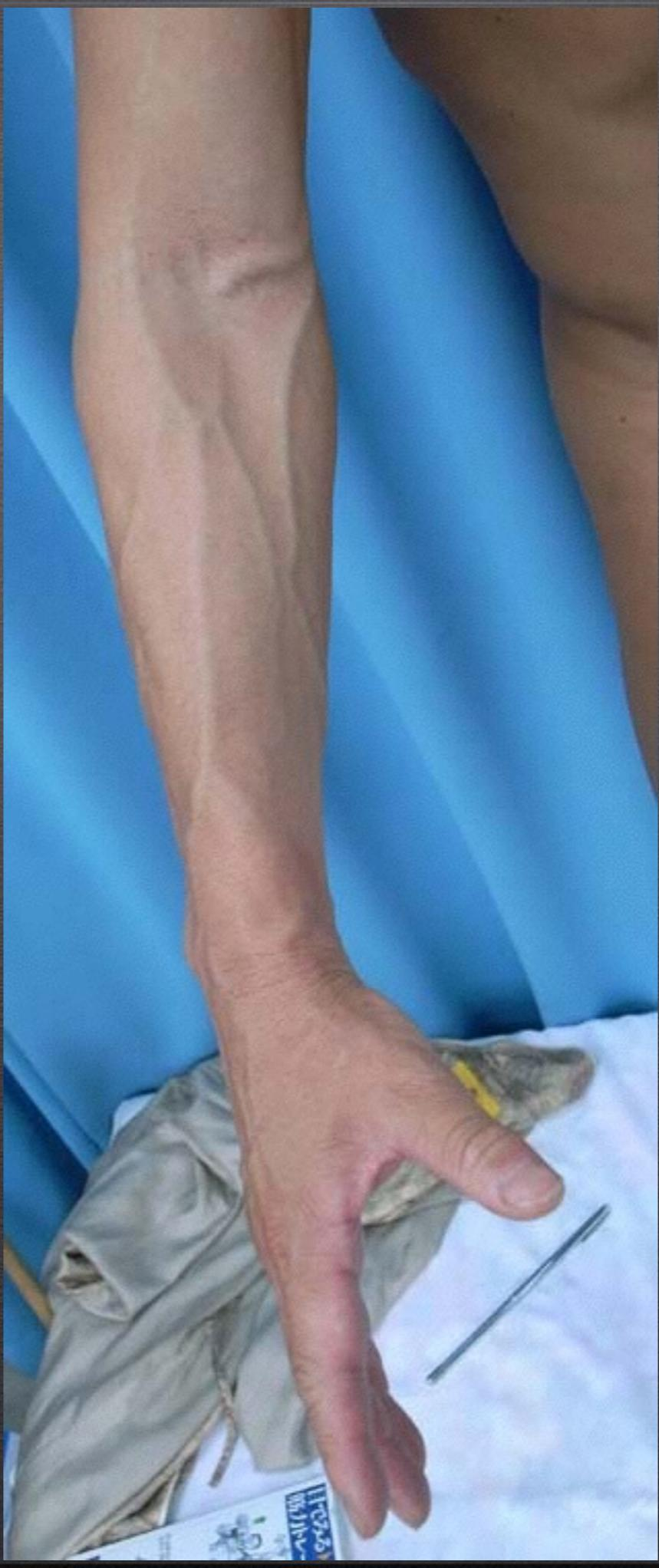

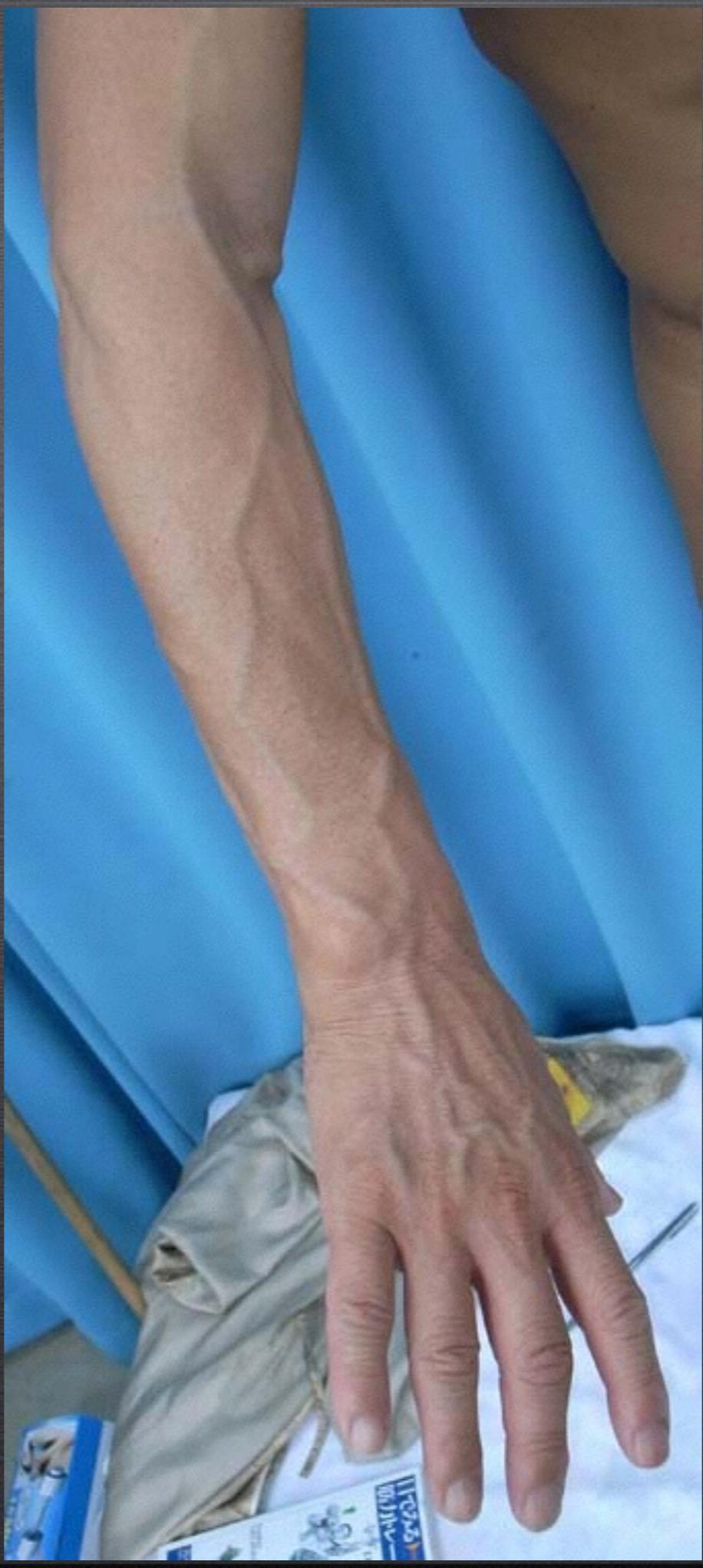

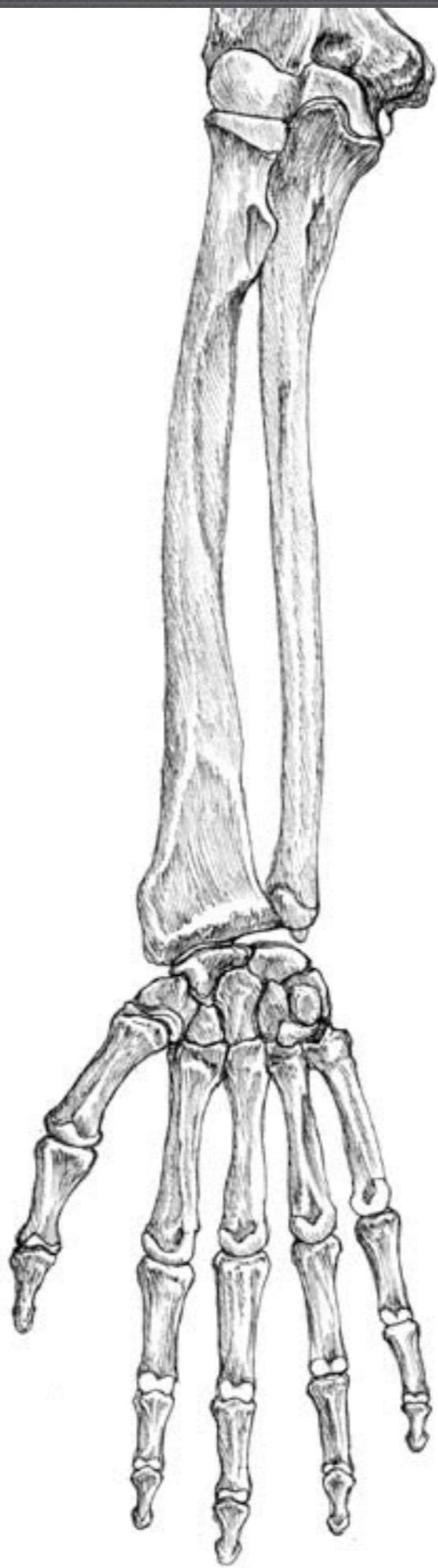

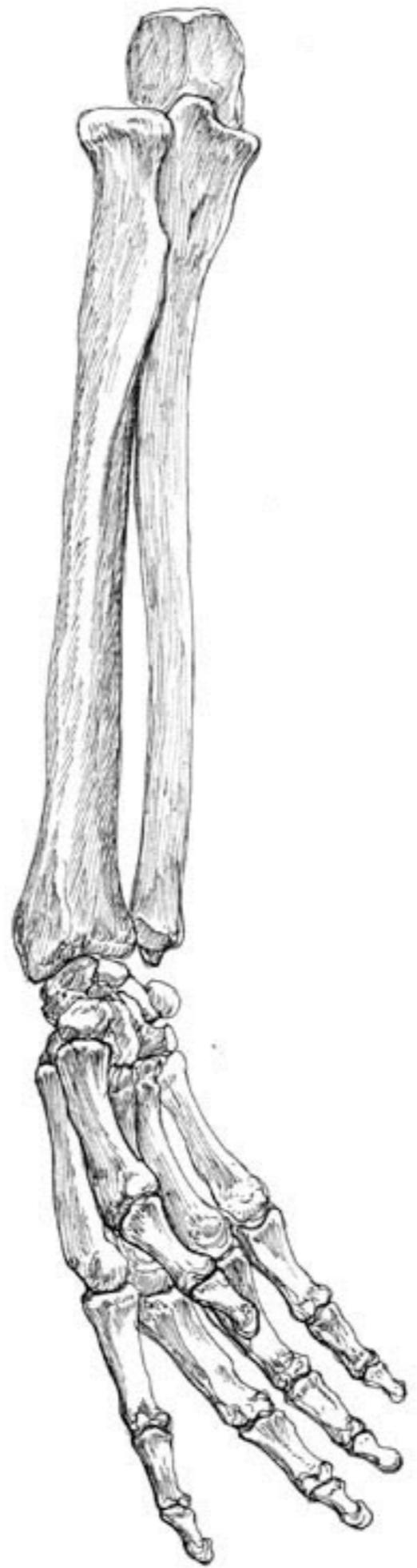

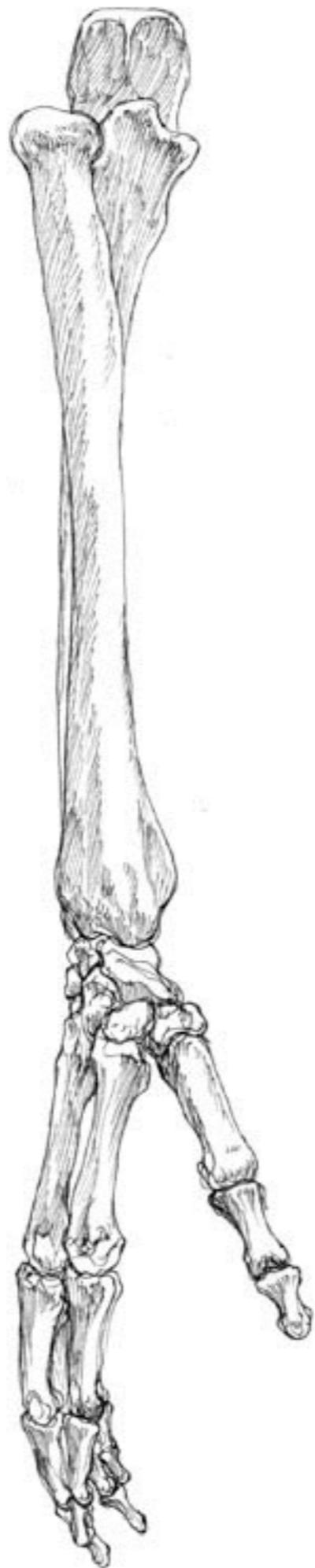

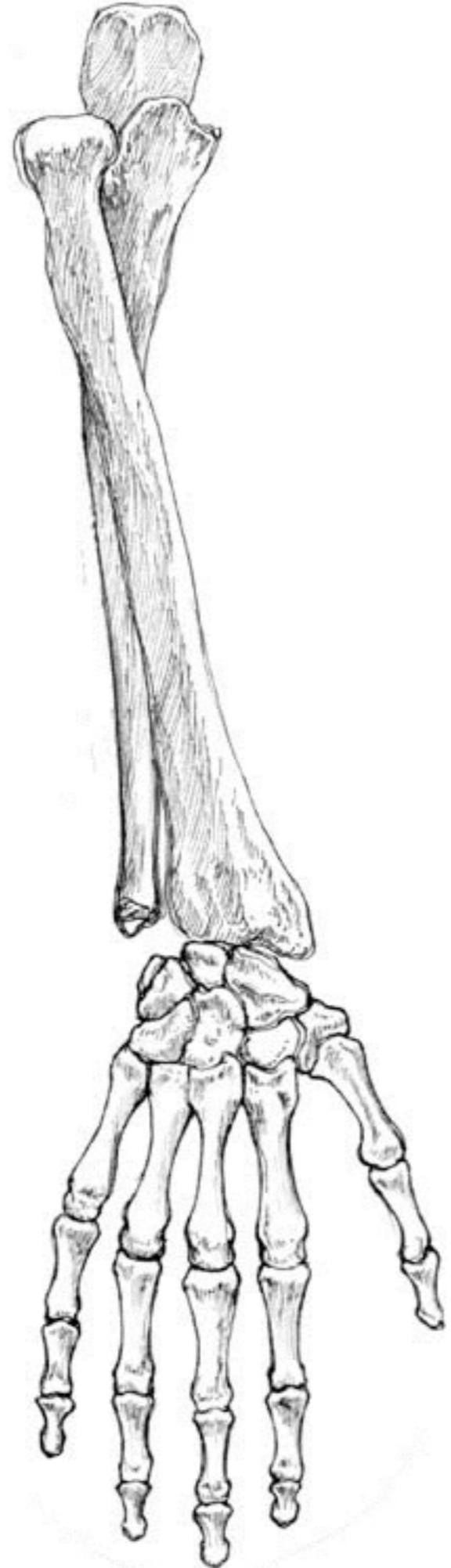

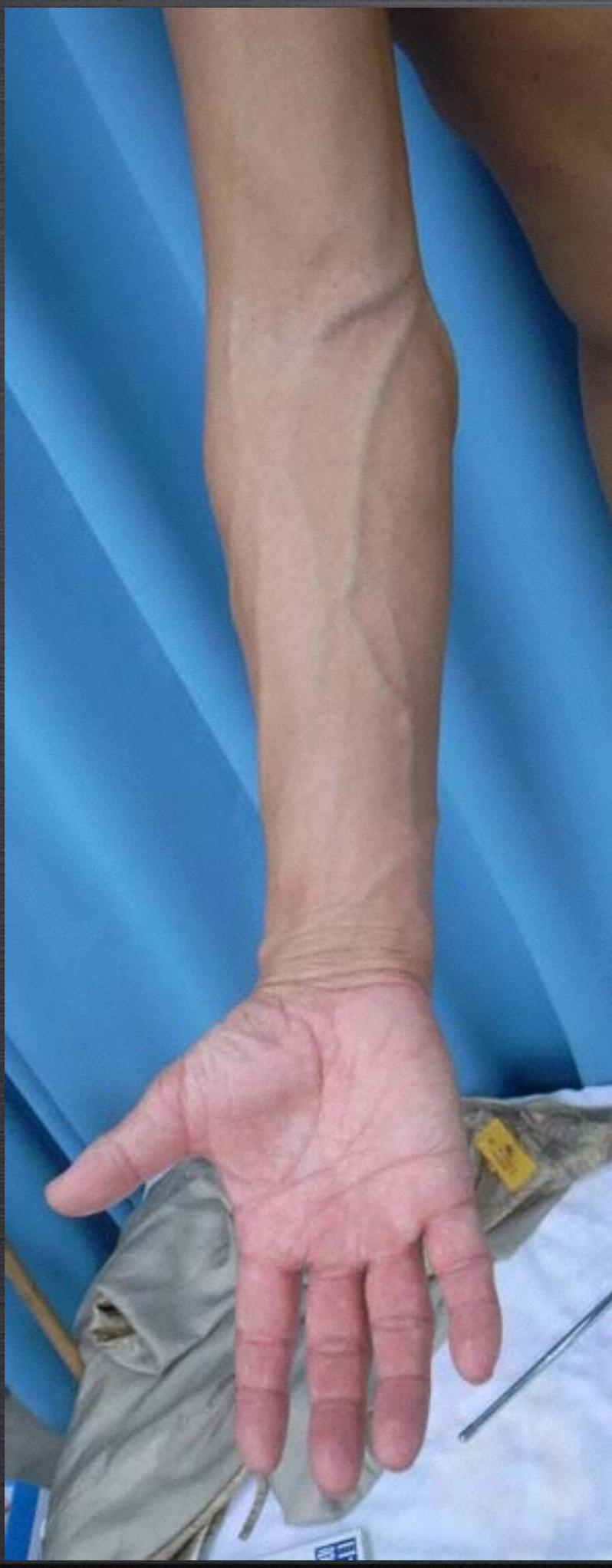

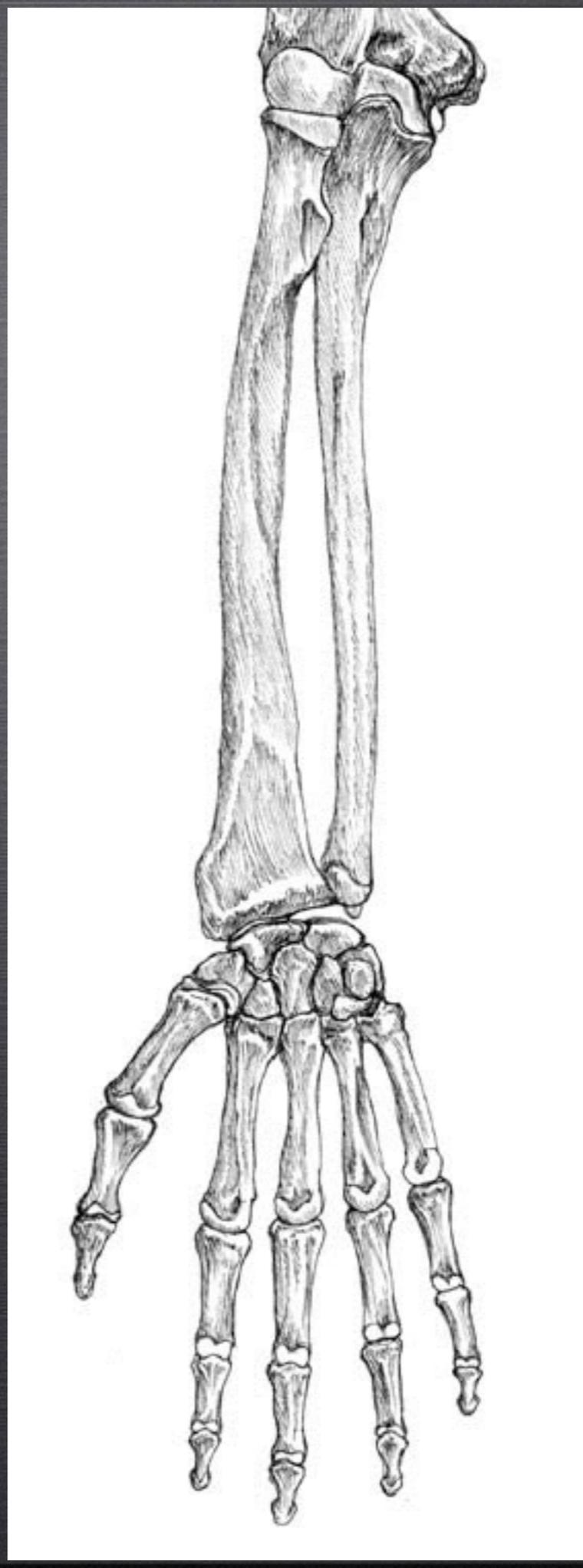

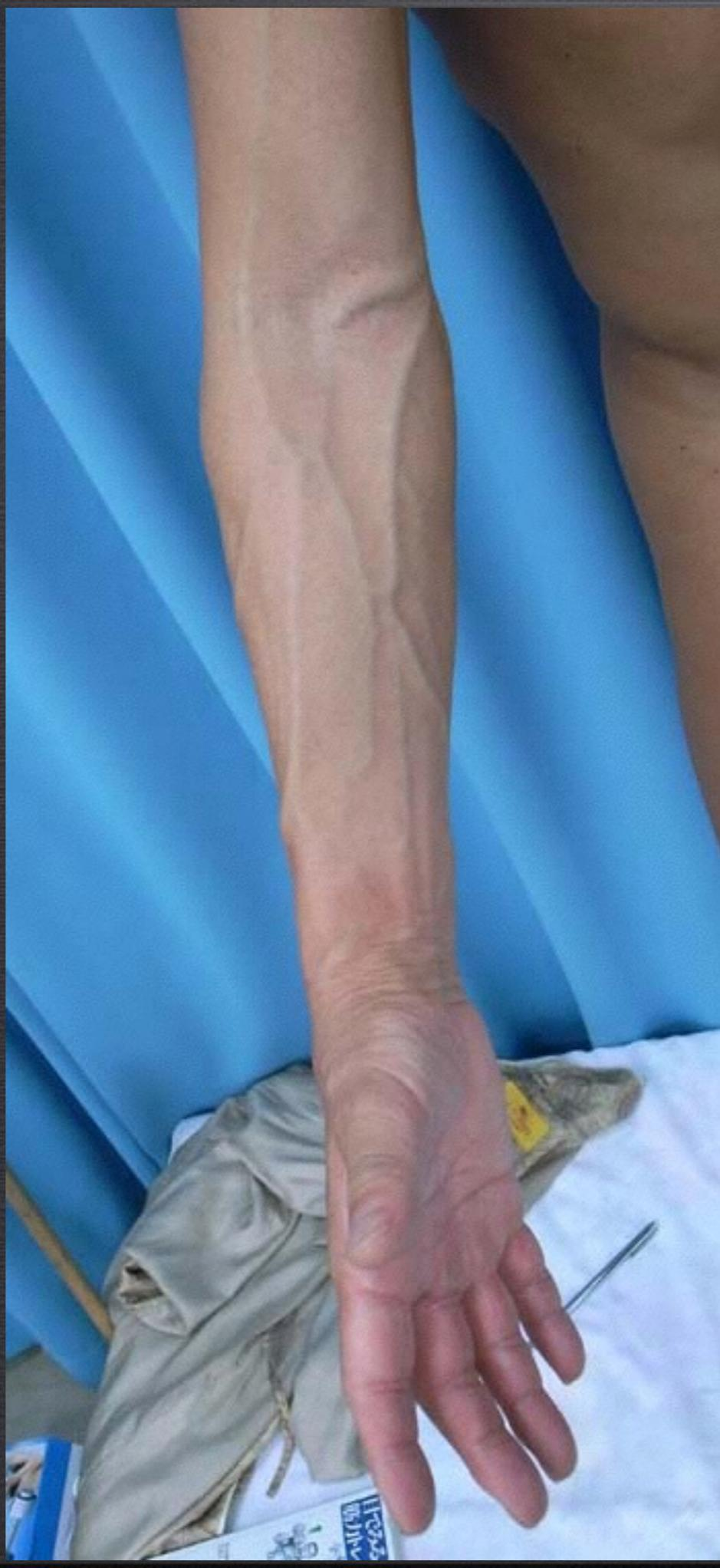

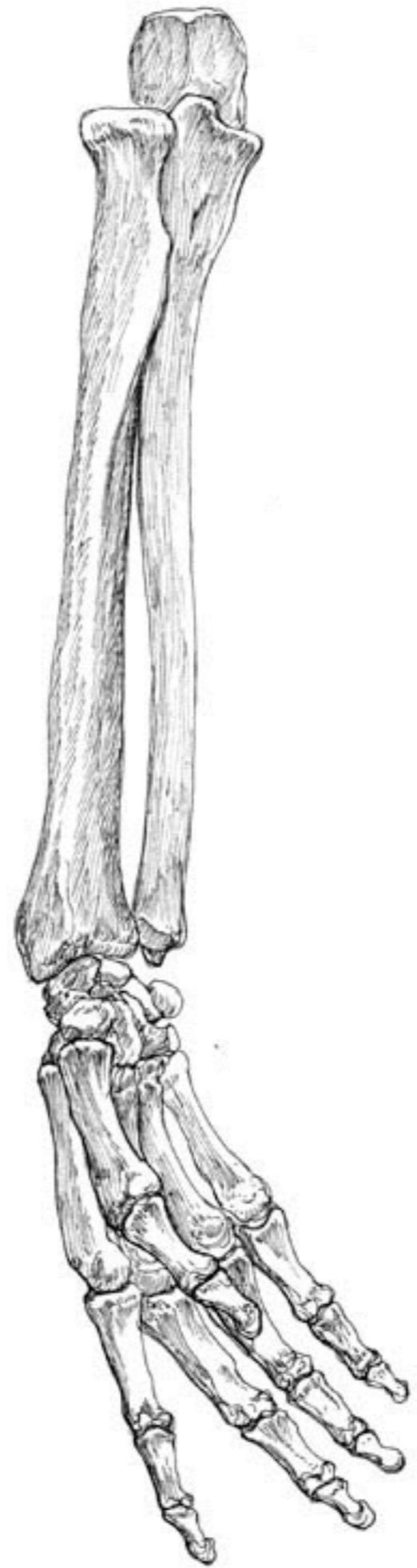

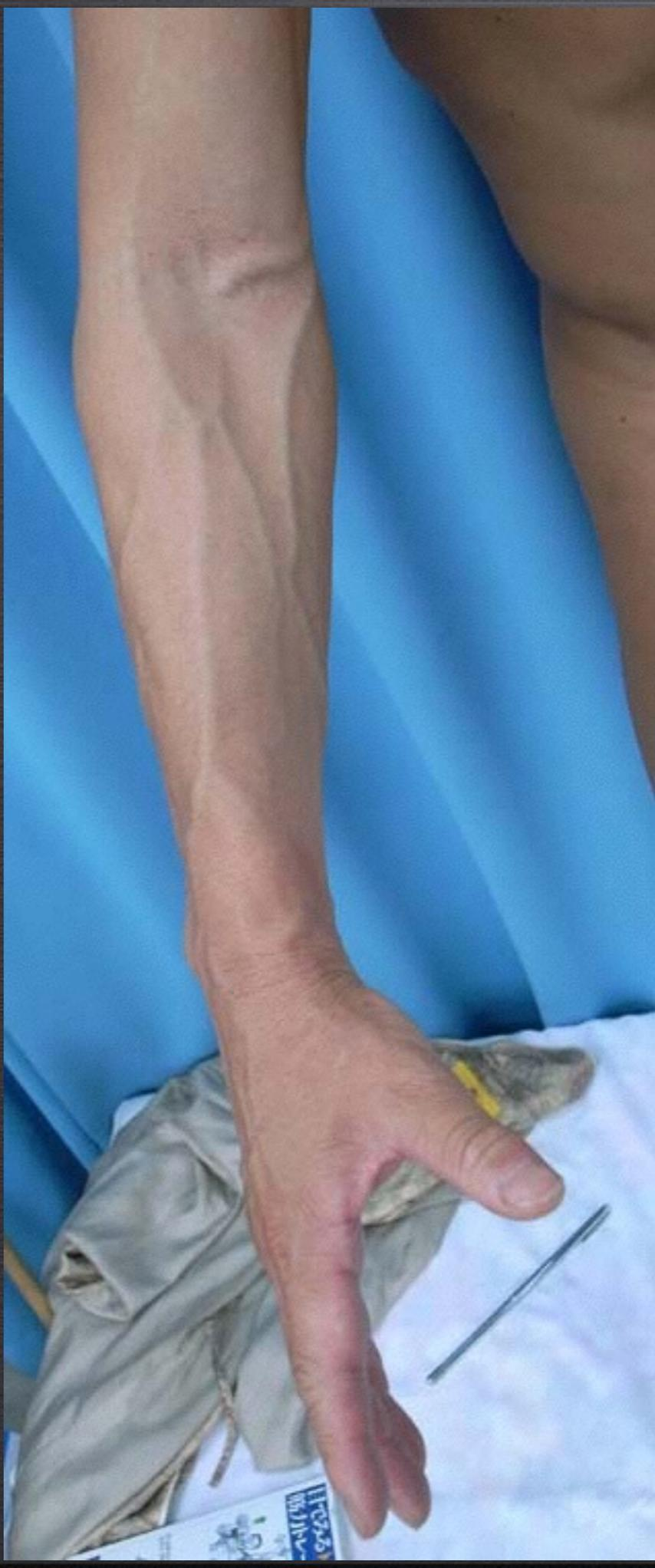

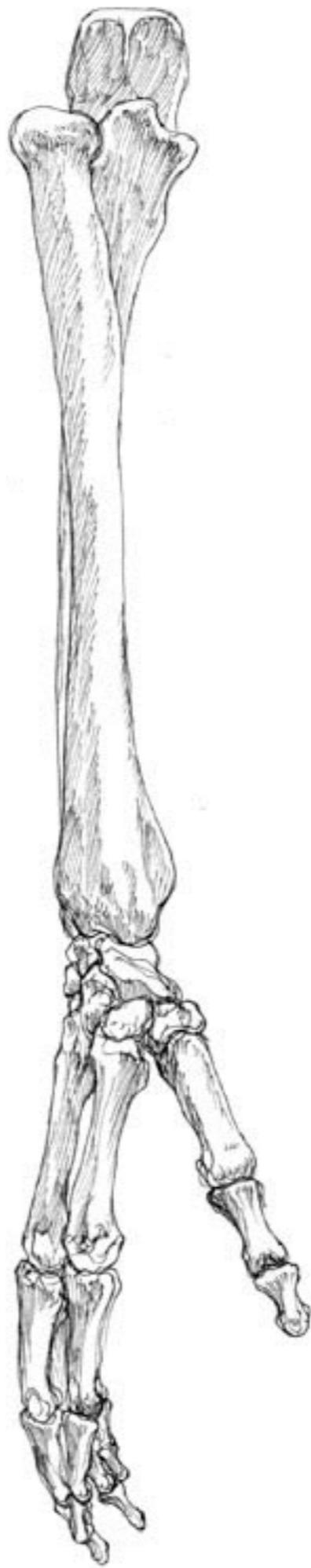

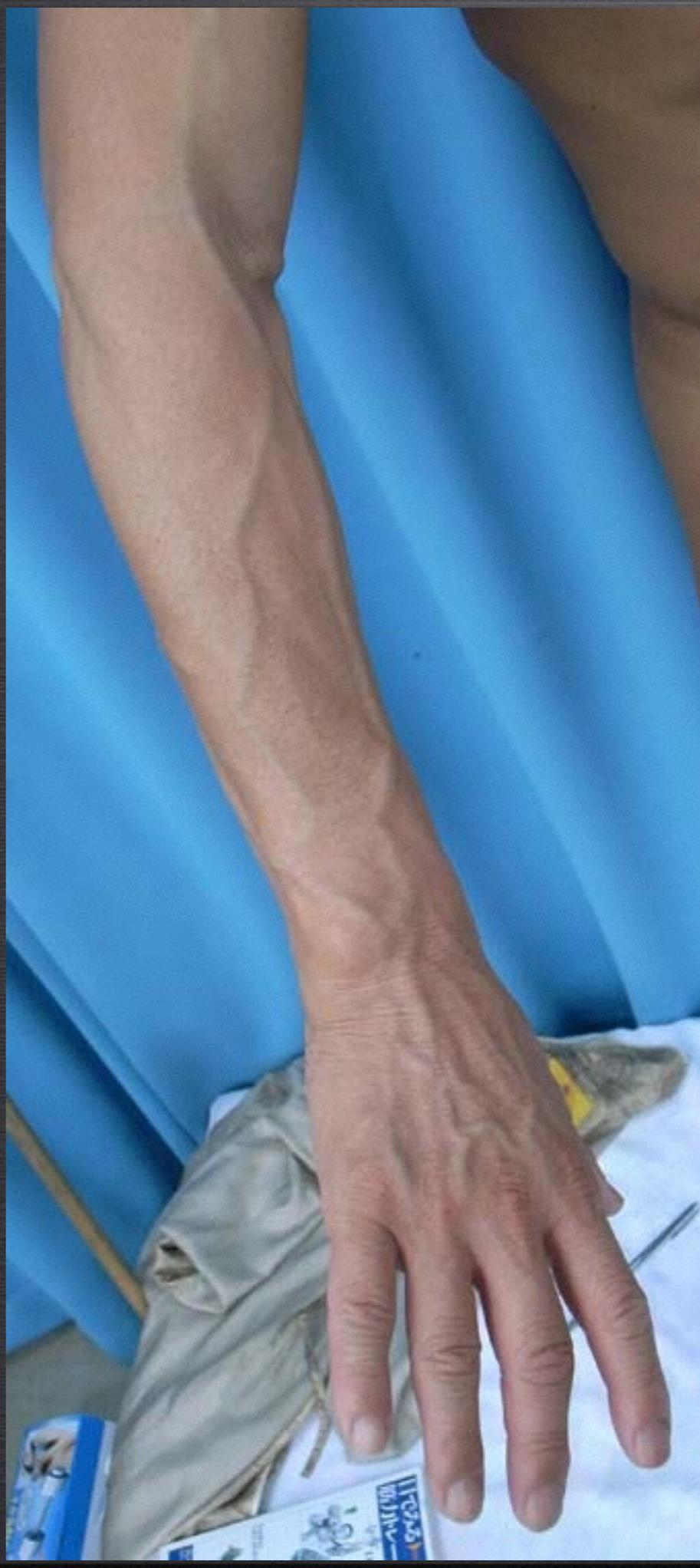

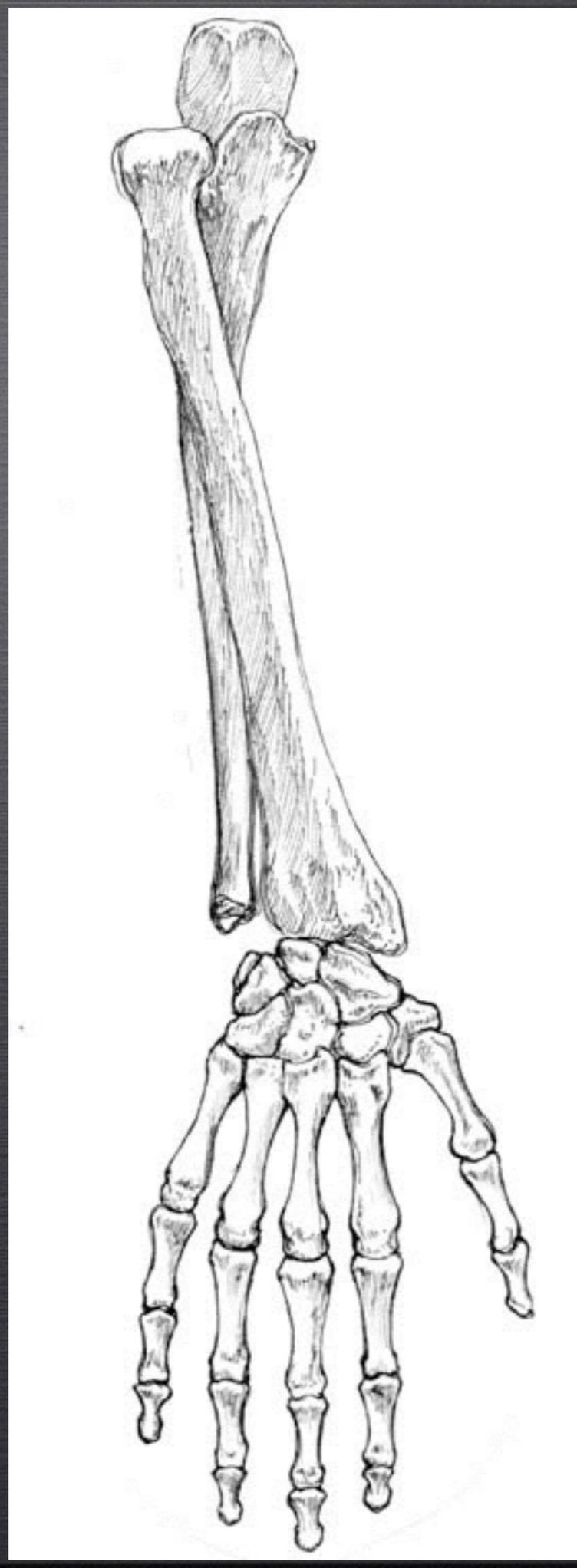

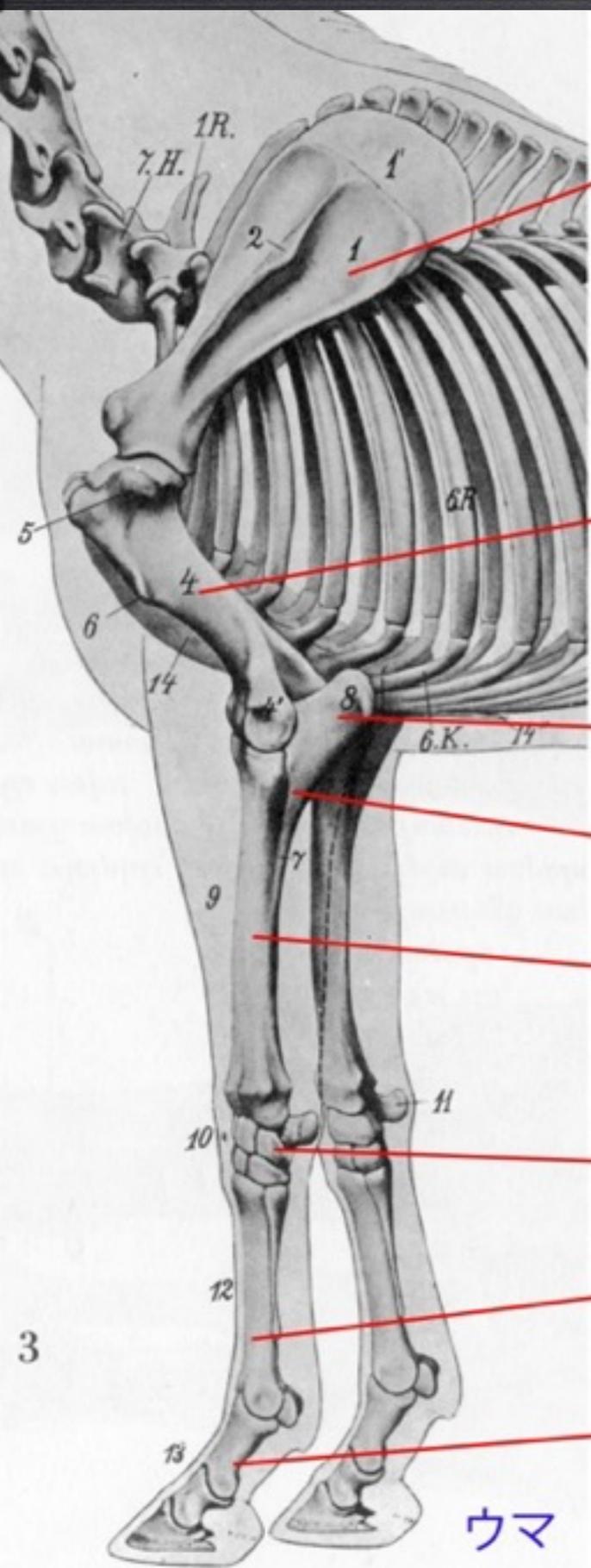

肩甲骨

上腕骨

肘頭

尺骨

橈骨

手根骨

中手骨

指骨

ウマ



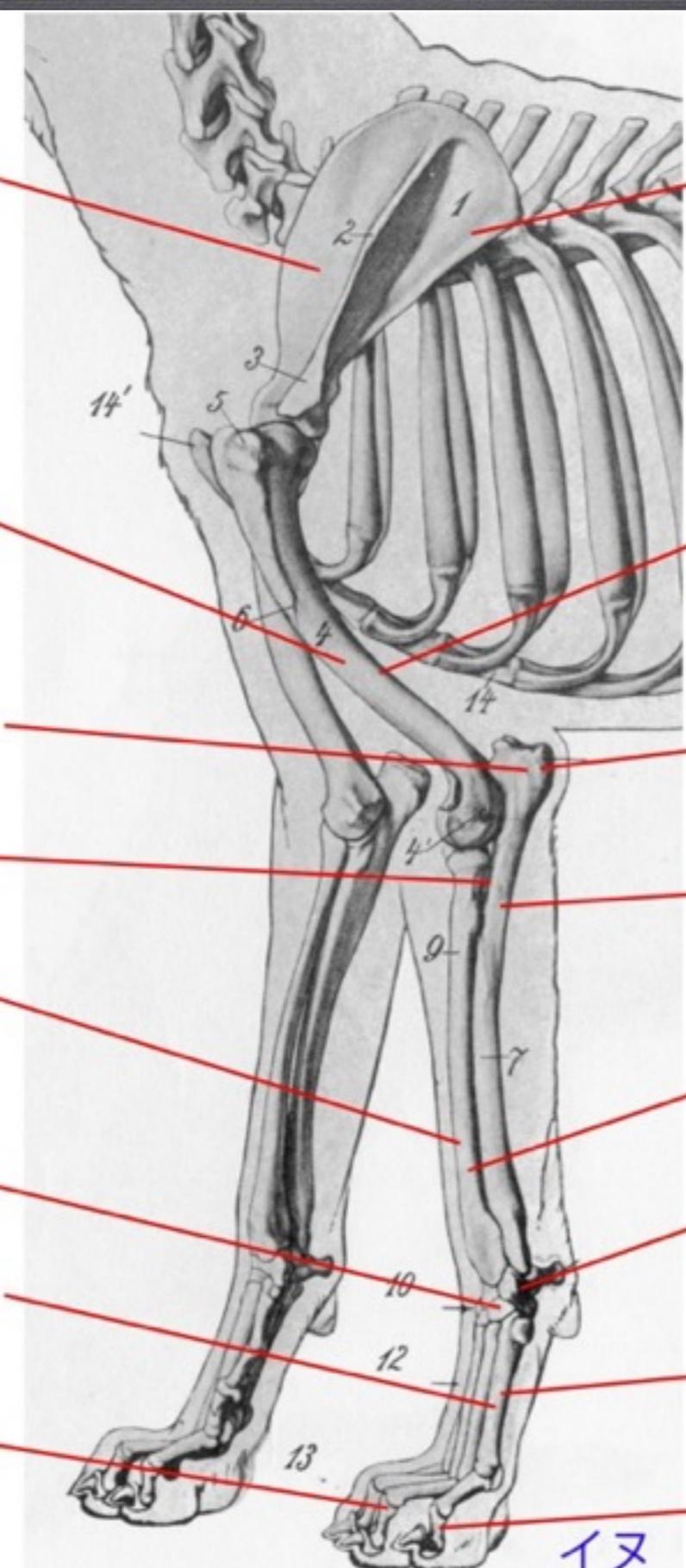

肩甲骨

上腕骨

肘頭

尺骨

橈骨

手根骨

中手骨

指骨

イヌ



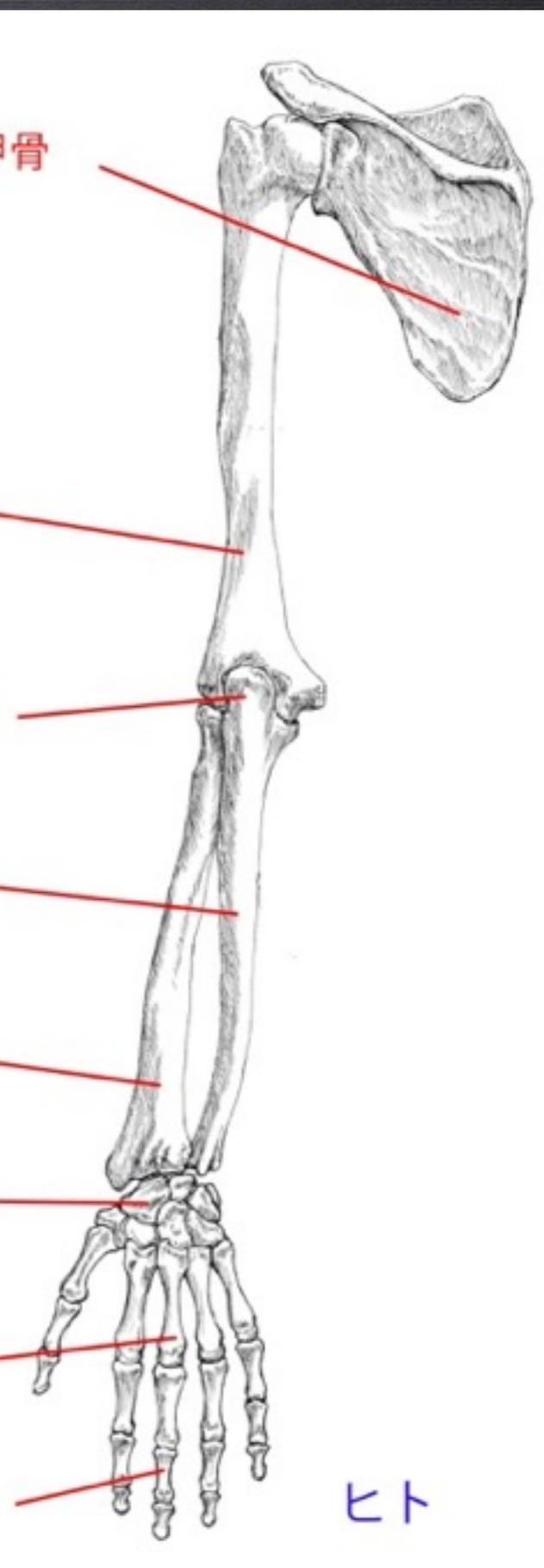

肩甲骨

上腕骨

肘頭

尺骨

橈骨

手根骨

中手骨

指骨

ヒト